



This is a digital copy of a book that was preserved for generations on library shelves before it was carefully scanned by Google as part of a project to make the world's books discoverable online.

It has survived long enough for the copyright to expire and the book to enter the public domain. A public domain book is one that was never subject to copyright or whose legal copyright term has expired. Whether a book is in the public domain may vary country to country. Public domain books are our gateways to the past, representing a wealth of history, culture and knowledge that's often difficult to discover.

Marks, notations and other marginalia present in the original volume will appear in this file - a reminder of this book's long journey from the publisher to a library and finally to you.

### Usage guidelines

Google is proud to partner with libraries to digitize public domain materials and make them widely accessible. Public domain books belong to the public and we are merely their custodians. Nevertheless, this work is expensive, so in order to keep providing this resource, we have taken steps to prevent abuse by commercial parties, including placing technical restrictions on automated querying.

We also ask that you:

- + *Make non-commercial use of the files* We designed Google Book Search for use by individuals, and we request that you use these files for personal, non-commercial purposes.
- + *Refrain from automated querying* Do not send automated queries of any sort to Google's system: If you are conducting research on machine translation, optical character recognition or other areas where access to a large amount of text is helpful, please contact us. We encourage the use of public domain materials for these purposes and may be able to help.
- + *Maintain attribution* The Google "watermark" you see on each file is essential for informing people about this project and helping them find additional materials through Google Book Search. Please do not remove it.
- + *Keep it legal* Whatever your use, remember that you are responsible for ensuring that what you are doing is legal. Do not assume that just because we believe a book is in the public domain for users in the United States, that the work is also in the public domain for users in other countries. Whether a book is still in copyright varies from country to country, and we can't offer guidance on whether any specific use of any specific book is allowed. Please do not assume that a book's appearance in Google Book Search means it can be used in any manner anywhere in the world. Copyright infringement liability can be quite severe.

### About Google Book Search

Google's mission is to organize the world's information and to make it universally accessible and useful. Google Book Search helps readers discover the world's books while helping authors and publishers reach new audiences. You can search through the full text of this book on the web at <http://books.google.com/>

LANE MEDICAL LIBRARY STAMFORD  
M201 .P803w 2 STOR  
A treatise on gynecology, medical and su



24503351887

**LANE**

**MEDICAL**



**LIBRARY**

**LEVI COOPER LANE FUND**











TREATISE  
ON  
GYNÆCOLOGY  
MEDICAL AND SURGICAL

BY  
S. POZZI, M.D.

Professor Agrégé à la Faculté de Médecine ; Chirurgien de l'Hôpital Lourcine-Pascal,  
Paris ; Honorary Fellow of the American Gynecological Society.

LANE LIBRARY

Translated from the French Edition under the Supervision of,  
and with Additions by

BROOKS H. WELLS, M.D.

Lecturer on Gynecology at the New York Polyclinic ; Fellow of the New York Obstetrical  
Society, and the New York Academy of Medicine.

VOLUME TWO

*With 174 Wood Engravings and 9 Full-page Plates in Color*



NEW YORK  
WILLIAM WOOD & COMPANY

1892

11

-01  
893 ✓  
882  
ol. 2.

# TABLE OF CONTENTS.

## VOLUME II.

### INFLAMMATION OF THE UTERINE ADNEXA.

#### CHAPTER I.

##### CLASSIFICATION OF TUBAL INFLAMMATIONS.

General Considerations.—Anatomy and Distribution of Lymphatics.—	PAGE
Course of Inflammation and Infection.—Classification, . . . . .	1-6

#### CHAPTER II.

##### NON-CYSTIC SALPINGITIS.

Pathogeny.—Etiology.—Hetero-infection.—Gonorrhœa. — Parturition and Abortion.—Mixed Infection. — Septic Exploration. — Auto-infection. — Tuberculosis.—Exceptional Causes.—Pathology: 1, Lesions of the Tubes; Catarrhal Salpingitis of the Catarrhal Variety; of the Purulent Variety; the Chronic Parenchymatous; the Hypertrophic; the Atrophic. 2, Lesions of the Ovary: Microcystic Degeneration; Sclerosis and Suppuration.—Symptoms; Ovarian Colic; Menstrual Disorders; Tumor of the Adnexa.—Diagnosis from Ovarian Trouble, Lumbo-Abdominal Neuralgia, and Metritis.—Diagnosis of the Predominance of Oöphoritis or of Salpingitis; of Cystic Salpingitis; of Peri-salpingitis.—Course and Prognosis. — Exacerbations.—Inflammatory Foci.—Peri-uterine Pseudo-Adenitis. — Oöphoro-Salpingotomy (Tait).—Simple Rupture of the Adhesions (Hadra).—Expression of the Tubes (Polk).—Mortality of Salpingotomy, . . . . .	7-33
---	------

#### CHAPTER III.

##### CYSTIC OÖPHORO-SALPINGITIS.

Pathology; Pyo-Salpinx; Hydro-Salpinx; Hæmato-Salpinx and Apoplexy into the Tube.—Symptoms. — Diagnosis of Hydro-Salpinx, Hæmato-Salpinx, and Pyo-Salpinx from each other.—Differential Diagnosis from Intra-Ligamentous Cyst; Tubal Pregnancy; Fibroma (Puncture and Exploratory Incision); Fibro-Cystic Tumor; Pregnancy, and Adhesive Enterocœle.—Courses.—Duration.—Termination.—Prognosis.—Relapse. — Rupture.—Fistula.—Propagation.—Residual Lesions.—Treatment.—Oöphoro-Salpingotomy.—Operative Technique.—Salpingotomy.—Immediate Results of the Operation.—Mortality, . . . . .	34-53
--	-------

## CHAPTER IV.

### PERIMETRO-SALPINGITIS.

**Definition.**—**Localization.**—**Clinical Types.**—**Historical Review of the Various Doctrines.**—Part Played by Cellular Tissue; by the Pelvic Peritoneum; by the Lymphatics; by Inflammation of the Uterine Appendages. — **Pathology.** — Serous Perimetro-Salpingitis. — **Edematous Inflammatory Foci** — Serous Collections. — Suppurative Perimetro-Salpingitis. — Pelvic Abscess. — Phlegmon of the Broad Ligament. — Late Residual Abscess. — Diffuse Pelvic Cellulitis. — General Etiology. — Symptoms and Diagnosis. — Edematous Inflammatory Foci. — **Diagnosis from Fibroma;** from Prolapse of the Ovary; Cysts and Fecal Collections. — Pelvic Abscess. — **Diagnosis from Pyo-Salpinx;** Phlegmon of the Broad Ligament; of Pelvic Hæmatocele. — Phlegmon of the Broad Ligament; **Diagnosis from Pelvic Abscess;** Abscess of the Iliac Fossa; Perityphlitis; Ossifluent Abscess and Cancer of the Iliac Bone. — **Prognosis.** — **Treatment.** — Puncture by the Vagina. — Incision by the Vagina. — Incision by the Rectum. — Incision by the Perineum. — Incision through the Peritoneum. — Subperitoneal Laparotomy. — Transperitoneal Laparotomy. — Incision in Two Sitzings. — Incision through the Abdominal Wall; of a Superficial Abscess. — Residua from Old Inflammations. — Massage. — Electricity. — Destruction of the Adhesions. — **Chronic Parametritis.** — **Chronic Atrophic Parametritis.** . . . . .

54-88

## NEOPLASMS OF THE UTERINE ADNEXA AND LIGAMENTS.

## CHAPTER V.

## PATHOLOGY OF OVARIAN CYSTS.

**Classification of Ovarian Tumors.**—Pathology of Ovarian Cysts.—Classification.—Cysts of Large Development.—Volume.—External Surface.—Interior Conformation.—Layers.—Internal Surface.—Epithelium.—Proliferating Glandular Cysts.—Proliferating Papillary Cysts.—Genesis.—Liquid Contents.—Dermoid Cysts; Mixed Tumors; Genesis.—Parovarian, Hyaline, and Papillary Cysts.—Cysts of Medium Size.—Small Residual Cysts.—Follicular Cysts.—Cystic Disease of the Ovary.—Sclero-Cystic Degeneration of the Ovary.—Cysts of the Corpus Luteum.—Tubo-Ovarian Cysts.—Pathology of the Pedicle.—Cysts Included in the Broad Ligament.—Retro-Peritoneal Cysts.—Adhesions.—Ascites.—Apoplexy.—Inflammation.—Torsion of the Pedicle.—Peritoneal Generalization.—Metastasis.—Metastasis by Spontaneous Infection.—Metastasis by Operative Infection.

## CHAPTER VI.

### ETIOLOGY, SYMPTOMS, COURSE, AND DIAGNOSIS OF CYSTS OF THE OVARY.

**Etiology.**—Symptoms; Latent Period; Uterine Syndrome; Period of Tumefaction; Period of Decline; Tumor; Pelvic Tumor; Cystic Disease of the Ovary; Abdominal Tumor; Menstruation; Sterility; Compression of the Rectum, Bladder, and Ureters; Cardiac Affections; Partial Peritonitis; General Condition; Facial Expression.—Accidents; Inflammation; Suppuration; Torsion of the Pedicle; Rupture of the Cyst;



## TABLE OF CONTENTS.

V

	PAGE
Internal Strangulation; Pleural Complications.—Prognosis.—Course.—Spontaneous Cure.—Prognostic Value of the Ascites.—Malignant Papillary Cysts.—Cancerous Degeneration of Glandular Cysts.—Diagnosis of Pelvic Tumors from Perimetritic Inflammatory Foci; Pelvic Hæmatocele; Tumors of the Tubes; Extra-Uterine Pregnancy; Retroflexion of the Gravid Uterus.—Diagnosis of Cystic Tumors which have become Abdominal from Pregnancy; Ascites; Tuberculous and Cancerous Peritonitis (Puncture); Fibroma of the Uterus; Hæmatocele; Vesical Distention.—Tumors of the Kidney; of the Liver; of the Spleen; of the Mesentery and Omentum; Echinococcus; Tumors of the Abdominal Wall; Pseudo-Cysts or Phantom Tumors (Exploratory Incision).—Diagnosis of the Variety of the Cyst and of its Adhesions,	125-145

## CHAPTER VII.

### TREATMENT OF OVARIAN CYSTS.

Medical Treatment.—Puncture through the Abdominal Wall, the Vagina, and by the Rectum.—Iodine Injection.—Drainage.—Ovariectomy; Historical Review; General Indications; Malignant Degeneration; Age; Operative Technique; Instruments; Assistants.—Various Steps of the Operation: 1, Opening the Abdomen; 2, Rupture of Adhesions and Evacuation; 3, Extraction of the Cyst and Ligation of the Pedicle; Toilette of the Peritoneum and Suture of the Wound.—Enucleation of Cysts included in the Broad Ligament or behind the Peritoneum.—Incomplete Operations.—Dressing and After-Treatment.—Accidents; Internal Hemorrhage; Intestinal Paralysis; Secondary Disunion of the Wound; Emphysema; Superficial Abscess; Deep Abscess; Parotiditis; Peritonitis; Intestinal Occlusion; Tetanus; Phlebitis; Embolism; Uræmia; Shock.—Mortality of the Operation.—Sequels; Results; Relapse.—Post-Operative Menstruation and Fecundity.—Mania.—Elytrotony; Perineotomy.—Cysts Complicating Pregnancy.—Ovariectomy during Pregnancy, . . . . .	146-177
--	---------

## CHAPTER VIII.

### SOLID TUMORS OF THE OVARY.

Definition, Classification.—Fibromata; Pathology; Symptoms; Course; Diagnosis; Prognosis; Treatment.—Sarcomata; Pathology; Symptoms; Course; Treatment.—Epitheliomata and Carcinomata; Pathology; Symptoms; Course; Diagnosis; Treatment, . . . . .	178-185
---	---------

## CHAPTER IX.

### TUMORS OF THE TUBES, THE BROAD LIGAMENTS, AND THE ROUND LIGAMENTS.

Tumors of the Tubes; Fibroma; Epithelioma or Carcinoma and Sarcoma; Papilloma.—Tumors of the Broad Ligament; Cysts; Fibroma; Lipoma; Epithelioma and Sarcoma; Varicocele and Phleboliths; Echinococcus.—Diagnosis.—Treatment.—Tumors of the Round Ligaments; Cysts or Hydroceles; Fibromata; Pathology; Symptoms; Diagnosis; Treatment, . . . . .	186-191
---	---------

**GENITAL TUBERCULOSIS, INTRA- AND EXTRA-PERITONEAL PELVIC  
HÆMATOCELE, EXTRA-UTERINE PREGNANCY.**

**CHAPTER X.**

**HISTORICAL REVIEW—ETIOLOGY AND PATHOGENY.**

<b>Primary Genital Tuberculosis.—Direct Infection.—Mixed Infection.—</b>	<b>PAGE</b>
<b>Secondary Genital Tuberculosis.—Secondary Metastatic Infection.—</b>	
<b>Tuberculosis of the Vulva, Vagina, and Cervix.—Pathology.—Diag-</b>	
<b>nosis.—Treatment.—Tuberculosis of the Uterus.—Pathology.—Diagno-</b>	
<b>sis.—Treatment.—Tuberculosis of the Ovaries and Tubes.—Pathology.</b>	
<b>—Symptoms and Diagnosis.—Treatment, . . . . .</b>	<b>192-221</b>

**CHAPTER XI.**

**PELVIC HÆMATOCELE, INTRA- AND EXTRA-PERITONEAL.**

<b>Definition.—Classification: 1, Intra-peritoneal Pelvic Hæmatocele.—Syn-</b>	
<b>onyms.—Historical Review.—Etiology.—Pathogeny.—Rupture of</b>	
<b>Varix.—Disorders of Ovulation.—Reflux from the Tubes.—Ovarian Ap-</b>	
<b>oplexy.—Pachy-Peritonitis.—Extra-uterine Pregnancy with Rupture</b>	
<b>of the Fœtal Envelopes.—Pathology.—Symptoms.—Diagnosis.—Prog-</b>	
<b>nosis.—Treatment.—Incision of the Vagina; Subperitoneal Laparotomy;</b>	
<b>Transperitoneal Laparotomy.—2, Extra-peritoneal Hæmatocele.—Syn-</b>	
<b>onyms.—Etiology.—Pathogeny.—Pathology.—Symptoms.—Diagnosis.</b>	
<b>—Treatment, . . . . .</b>	<b>222-237</b>

**CHAPTER XII.**

**EXTRA-UTERINE PREGNANCY.**

<b>Definition.—Etiology.—Pathogeny.—Classification.—Pathology.—Tubal</b>
<b>Pregnancy.—Interstitial Pregnancy.—Ovarian Pregnancy.—Pregnancy</b>
<b>in a Rudimentary Uterine Cornu.—Condition of the Uterus in Extra-</b>
<b>uterine Pregnancy.—Anatomical Changes following the Death of the</b>
<b>Child.—Lithopædia.—Symptoms.—Diagnosis of Pregnancy before the</b>
<b>Fifth Month from Normal Pregnancy; Abortion; Fibroma; Hydro-</b>
<b>Hæmato-, and Pyo-Salpinx; Retroversion of the Gravid Uterus;</b>
<b>Pregnancy in a Rudimentary Cornu.—Diagnosis After the Fifth</b>
<b>Month from Normal Pregnancy.—Diagnosis of the Variety.—Diagno-</b>
<b>sis between False Labor and Rupture of the Fœtal Sac.—Diagnosis</b>
<b>between the Dead Ovum and Fibroma of the Uterus; Pelvic Hæmat-</b>
<b>ocele; Dermoid Cyst of the Ovary; and Cancer of the Peritoneum.—</b>
<b>Diagnosis of Fistulæ; of Complications.—Prognosis.—Treatment.—Va-</b>
<b>rious Methods.—Morphine Injections.—Electricity.—Extraction of the</b>
<b>Fœtus: 1, Pregnancy Before the Fifth Month without Rupture; 2, Be-</b>
<b>fore the Fifth Month After Rupture; 3, After the Fifth Month with a</b>
<b>Living Child; 4, After the Fifth Month with a Child Latey Dead;</b>
<b>5, After the Fifth Month with a Child Dead a Long Time; 6, Old Sup-</b>
<b>purating Fœtal Cyst; 7, Pregnancy in a Rudimentary Cornu.—Tech-</b>
<b>nique of the Laparotomy.—Preservation of the Sac.—Total Ablation of</b>

## CHAPTER XVI.

## VAGINISMUS.

<b>Definition.</b> — <b>Classification.</b> — <b>Historical Review.</b> — <b>Etiology.</b> — <b>Symptoms.</b>	<b>PAGE</b>
— <b>Hyperæsthesia with Contraction.</b> — <b>Hyperæsthesia without Contraction.</b> — <b>Diagnosis.</b> — <b>Superior Vaginismus.</b> — <b>Contraction without Hyperæsthesia.</b> — <b>Treatment.</b> — <b>Antispasmodics.</b> — <b>Excision of the Hymen.</b>	
— <b>Dilatation.</b> — <b>Section of the Sphincter Vaginæ,</b> . . . . .	348-353

## DISEASES OF THE VULVA.

## CHAPTER XVII.

## LACERATION OF THE PERINEUM.

<b>Etiology.</b> — <b>Pathogeny.</b> — <b>Pathology.</b> — <b>Symptoms.</b> — <b>Diagnosis.</b> — <b>Prognosis.</b>	
— <b>Treatment.</b> — <b>Recent Laceration; Immediate Suture; Immediate Secondary Suture.</b> — <b>Old Laceration.</b> — <b>Historical Review of Perineorrhaphy.</b>	
— <b>Incomplete Laceration and Relaxation of the Perineum.</b> — <b>Methods of Simon, Emmet, and Tait.</b> — <b>Complete Laceration; Methods of Simon and Hegar, Freund, Hildebrandt, Heppner, Lauenstein, Martin, Le Fort, Richet, Emmet, Tait, Simpson, and Fritsch.</b> — <b>After-Treatment of Perineorrhaphy.</b> — <b>Prognosis and Results.</b> — <b>Choice of Method,</b> . . . . .	354-389

## CHAPTER XVIII.

## INFLAMMATION, ŒDEMA, GANGRENE, ERYSIPELAS, ECZEMA, AND HERPES OF THE VULVA.

<b>Vulvitis.</b> — <b>Pathology.</b> — <b>Symptoms.</b> — <b>Diagnosis.</b> — <b>Etiology.</b> — <b>Treatment.</b> — <b>Œdema and Gangrene of the Vulva.</b> — <b>Erysipelas.</b> — <b>Eczema.</b> — <b>Herpes.</b>	
— <b>Symptoms.</b> — <b>Discrete Form; Confluent Form.</b> — <b>Diagnosis from Mucous Patches, Syphilitic Chancre, Chancroid, and Syphilides.</b> — <b>Treatment,</b> . . . . .	390-396

## CHAPTER XIX.

## LUPUS OF THE VULVA.

<b>Definition.</b> — <b>Classification.</b> — <b>Pathology.</b> — <b>Symptoms.</b> — <b>Ulcerating Form.</b>	
— <b>Hypertrophic Form.</b> — <b>Diagnosis.</b> — <b>Prognosis.</b> — <b>Etiology.</b> — <b>Treatment,</b> . . . . .	397-400

## CHAPTER XX.

## TUMORS OF THE VULVA.

<b>Varicose Tumors.</b> — <b>Hæmatoma or Thrombus.</b> — <b>Simple Vegetations.</b> — <b>Elephantiasis.</b> — <b>Pathology.</b> — <b>Symptoms.</b> — <b>Etiology.</b> — <b>Treatment.</b> — <b>Fibroma and Fibromyoma.</b> — <b>Myxoma.</b> — <b>Lipoma.</b> — <b>Enchondroma.</b> — <b>Neuroma.</b> — <b>Cysts of the Vulva, Vascular Tumors of the Meatus.</b> — <b>Pathology.</b>	
— <b>Polypi.</b> — <b>Prolapse of the Mucous Membrane.</b> — <b>Etiology.</b> — <b>Symptoms.</b> — <b>Diagnosis.</b> — <b>Treatment.</b> — <b>Cancer of the Vulva.</b> — <b>Pathology.</b> — <b>Etiology.</b> — <b>Symptoms.</b> — <b>Course and Prognosis.</b> — <b>Diagnosis from Papillary Vegetations, Chancre, Syphilides, Chancroid, and Lupus.</b> — <b>Treatment,</b> 401-414	

## CHAPTER XXI.

## INFLAMMATION AND CYSTS OF BARTHOLIN'S GLANDS.

	PAGE
General Etiology and Pathology.—Cysts.—Symptoms.—Superficial and Deep Cysts.—Diagnosis from Hydrocele, Irreducible Enterocele, and Epiplocele, Ovarian Hernia.—Treatment.—Abscess.—Symptoms.—Fistulæ.—Chronic Inflammation.—Diagnosis from Fecal Abscess; Phlegmon of the Labium Majus; Furuncle and Chancroid.—Treatment.—Incision.—Extirpation of the Gland, . . . . .	415-420

## CHAPTER XXII.

## PRURITUS VULVÆ. COCCYGODYNIA.

Pruritus Vulva.—Definition.—Etiology.—Symptoms.—Diagnosis.—Prognosis.—Treatment.—Coccygodynia.—Definition.—Etiology.—Symptoms.—Treatment.—Electricity.—Myomotomy.—Extirpation of the Coccyx, . . . . .	421-424
--	---------

## CHAPTER XXIII.

## WOUNDS OF THE VULVA AND THE VAGINA, ACQUIRED ATRESIA AND STENOSIS, FOREIGN BODIES.

Wounds of the Vulva and the Vagina.—Etiology.—Rape.—Parturition.—Traumatism.—Symptoms.—Hemorrhage.—Issue of Intestine.—Diagnosis.—Prognosis.—Inflammatory and Septic Complications.—Treatment.—Acquired Stenosis and Atresia.—Etiology.—Labor; Wound; Foreign Body; Cauterization; Gangrene; Lupus; Syphilitic Ulceration; Pelvic Suppuration; Vaginitis; Senile Atrophy.—Symptoms.—Obstructive Dysmenorrhœa; Hæmatocolpos; Hæmatometra; Hæmato-Salpinx.—Cicatrices.—Uterine Deviation.—Metritis.—Treatment: 1, In the Non-pregnant; Section: Dilatation; Autoplastic Operation. 2, During Pregnancy: Induced Abortion and Premature Labor; Progressive Section of the Cicatrices. 3, At the Time of Parturition.—Vaginal Incisions, Craniotomy, Porro's Operation, and Cæsarean Section.—Foreign Bodies.—Etiology.—Symptoms and Course.—Accidents.—Inflammation and Ulceration.—Pelvic Suppuration.—Peritonitis.—Leucorrhœa.—Hemorrhage.—Diagnosis.—Treatment, . . . . .	425-432
---	---------

## MALFORMATIONS OF THE GENITAL ORGANS.

## CHAPTER XXIV.

## MALFORMATIONS OF THE VULVA AND HERMAPHRODISM.

Review of the Development of the Genital Apparatus.—Differentiation of the Sexes.—Homologies of the External Genitals in the Sexes.—Arrests of Development.—Complete Atresia of Vulva and Urethra.—Ano-Vulvar and Ano-Vaginal Atresia.—Hypospadias in the Female.—Epispadias.—Exit of the Urethra in Vulva or Vagina.—Total Absence of the Vulva.—Partial Absence of the Vulva.—Hypertrophy of the Clitoris.—Union of the Nymphæ.—Malformations of the Hymen; Anomaly of Situation; of Form.—Atresia; Congenital Absence.—Hermaphrodisism:
--

## LIST OF ILLUSTRATIONS.

---

	PAGE
1. Section Showing Appearance of Normal Fallopian Tube.....	2
2. Lymphatics of the Uterus (Poirier).....	8
3. Vertical Section of the Pelvis, showing the Superior Pelvi-Rectal Space and the Ischio-Rectal Fossa.....	4
4. Acute Catarrhal Salpingitis (Cornil).....	12
5. Acute Purulent Salpingitis (Cornil).....	14
6. Acute Purulent Salpingitis (Cornil).....	15
7. Hypertrophic Pachy-Salpingitis and Sclerosed Ovary.....	16
8. Chronic Hypertrophic Salpingitis.....	17
9. Atrophic Form of Chronic Salpingitis.....	18
10. Sclerocystic Degeneration of the Ovary.....	19
11. Pyo-Salpinx.....	35
12. Pyo-Salpinx. Section (Wyder).....	36
13. Suppurating Hæmato-Salpinx.....	39
14. Hæmato-Salpinx. Section (Wyder).....	40
15. Serous Peri-metro-Salpingitis.....	57
16. Laroyenne's Trocar and Canula.....	70
17. Vertical Perineotomy (Hegar).....	72
18. Transverse Perineotomy (Zuckermandl).....	73
19. Vertical Section of the Ovary of a Bitch (Waldeyer).....	85
20. Schema of Tubo-Ovarian Apparatus, to Show the Various Points of Origin of Cystic Growths (Doran).....	86
21. Proligerous Glandular Ovarian Cyst of Areolar Appearance.....	87
22. Small Glandular Multilocular Proliferous Cyst (Doran).....	89
23. Glandular Proliferous Cysts of the Ovary (Waldeyer).....	90
24. Papillary Ovarian Cyst (Wyder).....	91
25. Papillary Cyst Starting from the Hilum of the Ovary (Doran).....	92
26. Papillary Ovarian Tumor Covering the Whole of Both Broad Ligaments.....	93
27. Dermoid Cyst of the Ovary.....	97
28. Dermoid Cyst of the Ovary. Section (Wyder).....	98
29. Switch of Hair Five Feet Long Taken from Dermoid Cyst (Mundé).....	99
30. Balls of Sebaceous Matter from Dermoid Cyst (Mundé).....	99
31. Unilocular Parovarian Cyst of the Broad Ligament (Doran).....	103
32. Cystic Disease of the Ovaries (Barnes).....	107
33. Cystic Disease of the Ovaries.....	107
34. Cystic Disease of the Ovaries. Section.....	108
35. Follicular Cyst of the Ovary, with Myxomatous Degeneration..	109
36. Cyst of the Corpus Luteum. Nat. Size (Nagel).....	111

	PAGE
37. Cyst of the Corpus Luteum. Magnified (Nagel).....	110
38. Pedicle of an Ovarian Cyst.....	111
39. Multiple Follicular Cysts within the Broad Ligament. ....	112
40. Retro-peritoneal Dermoid Cysts (Sänger).....	114
41. Ovarian Cyst Complicated by Pregnancy.....	136
42. Outline of Area of Dulness in Ascites.....	137
43. Outline of Area of Dulness in Ovarian Cyst.....	137
44. Arrangement of Assistants and Furniture for Laparatomy.....	151
45. Trocar with Rounded Point and Lateral Discharge Tube.....	156
46. Galante's Refrigerating Coil.....	165
47, 48, 49, 50. Endothelioma of the Ovary (Pomorski).....	180, 181
51. Tuberculosis of the Uterus, Vagina, and Tubes (Barnes).....	196
52. Tubercle Bacilli.....	197
53, 54, 55. Tuberculosis of the Cervix Uteri (Cornil).....	198, 200
56. Tuberculosis of the Uterus and Tubes (Barnes).....	203
57. Primary Tuberculosis of Tubes and Ovaries (Katschau).....	207
58. Tuberculosis of the Fallopian Tube (Munster).....	208
59. Giant Cells in Genital Tuberculosis.....	209
60. Retro-uterine Hæmatocele.....	227
61. Retro-uterine Hæmatocele. Diagram.....	229
62. Tubal Pregnancy of Two and a Half Months, Sac Closed (Bouilly).....	239
63. Tubal Pregnancy of Two and a Half Months, Sac Opened (Bouilly).....	240
64. Tubal Pregnancy in which Rupture has Occurred.....	241
65. Interstitial Pregnancy, Ruptured.....	243
66. Ectopic Pregnancy in a Rudimentary Horn of the Uterus.....	246
67. Neisser's Gonococcus.....	273
68. Granular Vaginitis (Ruge).....	276
69. Simple Vaginitis (Ruge). ....	277
70. Section of the Wall of a Cyst of the Vagina (Schröder).....	287
71. Neugebauer's Speculum for the Operation of Vesico-Vaginal Fistula.....	308
72. Neugebauer's Speculum in Place.....	308
73. Neugebauer's Speculum and Hooks for Retraction in Place.....	309
74. Instruments Used for Vivification and Suture in Vesico-Vaginal Fistula... ..	310
75, 76. Vivification in Vesico-Vaginal Fistula.....	311, 312
77. Suture of Vesico-Vaginal Fistula. Sutures in Place.....	313
78. Suture of Vesico-Vaginal Fistula. Sutures Tied.....	313
79. Operation for Vesico-vaginal Fistula Situated near the Cervix.....	314
80, 81. Extensive Vesico-Vaginal Fistula, Before and After Freshening and Suture.....	315
82. Flap-Splitting Operation in Vesico-Vaginal Fistula.....	316
83. Schema of Flap-Splitting Operation.....	316
84. Sims' Twister and Shield.....	317
85. Introduction of Suture and Use of Bozeman's Adjuster.....	318
86. Neugebauer's Needles.....	318
87. Neugebauer's Needle-Holder.....	319
88. Occlusion of the Vagina, or Colpocleisis.....	321
89. Schema of Colpocleisis.....	321
90. Juxta-cervical Fistula. Vivification.....	322



	PAGE
91. Juxta-cervical Fistula. Suture.....	323
92. Superficial Juxta-cervical Fistula.....	324
93, 94. Deep Juxta-cervical Fistula.....	324, 325
95. Intra-cervical Fistula, Hystero-Stomatocleisis.....	325
96. Operation for Intra-cervical Urinary Fistula.....	326
97. Landau's Operation for Uretero-Vaginal Fistula.....	327
98. Schede's Operation for Uretero-Vaginal Fistula.....	328
99. Operation by Spitting for Uretero-vaginal Fistula.....	328
100. Pawlik's Operation for Diminishing the Calibre of the Urethra.....	333
101. Complete Rupture of the Perineum, Involving the Recto-Vaginal Septum.....	356
102. Incomplete Rupture of the Perineum, Simon's Method of Perineorrhaphy.....	360
103, 104. Incomplete Perineal Rupture, Tait's Flap-Splitting Operation.....	364
105, 106, 107. Complete Perineal Rupture, Simon-Hegar Operation.....	367, 369
108, 109, 110, 111. Freund's Method of Perineorrhaphy.....	371
112, 113. Hildebrandt's Method of Perineorrhaphy.....	372, 373
114. Heppner's Suture in Perineorrhaphy.....	373
115, 116. Lauenstein's Suture in Perineorrhaphy.....	374
117. Martin's Perineorrhaphy.....	375
118. Le Fort's Operation for Complete Perineal Laceration.....	376
119, 120, 121, 122. Emmet's Operation for Complete Perineal Laceration....	379, 381
123. Tait's Operation for Complete Perineal Laceration.....	382
124, 125. Simpson's Operation for Complete Perineal Laceration.....	383
126, 127. Operation of Fritsch-Walzberg.....	384, 385
128. Hard Hypertrophic Œdema of the Nymphæ.....	393
129, 130. Lupus of the Vulva (Thin).....	397, 398
131. Lupus of the Vulva (MacClintock).....	399
132. Simple Vegetations of the Vulva (Tarnier).....	402
133. Elephantiasis of the Vulva.....	403
134. Cyst of Bartholin's Gland.....	416
135. Falciform Cicatricial Band from the Vaginal Wall to the Cervix (Barnes).....	428
136. Diagram of the Development of the Genito-Urinary Apparatus (Henle)....	434
137. Development of the External Genital Organs (Ecker).....	435
138. Diagram of the Development of the External Genital Organs (Schröder)....	483
139. Diagram of Malformations of the External Genital Organs (Schröder)....	439
140. Infundibuliform Hymen and Frænum Masculinum in the New-Born.....	442
141. Remains of Infundibuliform Hymen and Frænum in a Woman who had Borne Children.....	442
142. Fleshy Sculptured Hymen in a Virgin.....	442
143. Vulva and Vagina Opened on the Side in a Fœtus of Eight Months.....	447
144. Pseudo-hermaphrodisim in a Female by Hypertrophy of the Clitoris; Gynandry.....	449
145. Pseudo-hermaphrodisim in the Male; Androgyny.....	449
146, 147, 148, 149, 150, 151. Pseudo-hermaphrodisim by Hypospadias.....	451, 456
152. Absence of Vagina and Uterus, with Well-Developed Hymen.....	470
153. Rudimentary Uterus (Veit).....	477
154. Bipartate Rudimentary Uterus (Rokitansky).....	477
155. Diagram of an Infantile Unicorn Uterus (Müller).....	478
156. Unicorn Uterus (Schröder).....	479

	PAGE
157, 158. Bicorn Uterus (Barnes).....	479, 480
159. Arcuate Bicorn Uterus (Barnes).....	481
160. Bilocular Uterus and Vaginal Septum (Kussmaul).....	483
161. Didelphic Uterus and Vagina (Olivier).....	483
162. Infantile Uterus (Schröder).....	484
163. Congenital Obliquity of the Uterus (Tiedeman).....	485
164. Hæmatocolpos from Atresia of the Hymen (Schröder).....	490
165. Hæmatometra from Atresia of the Internal Os.....	490
166. Hæmatocolpos and Hæmatometra from Atresia of the Inferior Portion of the Vagina (Barnes).....	491
167. Lateral Hæmatocolpos and Hæmatometra from Complete Atresia of One of the Vaginæ and Imperforate Septum in the Genital Canal (Martin),	493
168. Lateral Hæmatometra in a Segment of a Double Uterus (Staude). . . . .	494
169. Prolapsed Internal Hemorrhoids, showing Line of Junction of Skin and Mucous Membrane.....	539
170. Mucous Polyp.....	542
171. Glandular Polyp. . . . .	542
172, 173, 174. Rectal Fistulæ . . . . .	555

## LIST OF PLATES.

---

- Plate I.**  
 Hæmato-Salpinx Simulating Tubal Pregnancy. Occlusion of Tube at  
 Fimbriated Extremity by Adherent Omentum. (Price.).....page 38
- Plate II.**  
 Fig. 1. Pyo-Salpinx. Fig. 2. Pyo-Salpinx and Ovarian Abscess, Both  
 Showing Universal Adhesions. (Price.).....page 42
- Plate III.**  
 Flap-Splitting Operation for Complete Perineal Laceration. (Mundé.)  
 Fig. 1. Lines of Incision. Fig. 2. Introduction of Sutures.....page 382
- Plate IV.**  
 Fig. 1. Rectocele and Cystocele. Fig. 2. Stoltz's Operation for Cysto-  
 cele. Fig. 3. Hegar's Operation for Rectocele. (Mundé.).....page 386
- Plate V.**  
 Fibromata (more probably Chronic Indurated Œdema) of Labia Minora.  
 (Collyer.).....page 402
- Plate VI.**  
 Cystic Tumor of Clitoris. (Peckham.).....page 406
- Plate VII.**  
 Fig. 1. Prolapse of the Urethra in a Child. Fig. 2. True Cystocele.  
 (Mundé.).....page 408
- Plate VIII.**  
 Fig. 1. Epithelioma of the Labium Majus. Fig. 2. Epithelioma of Va-  
 gina. (Mundé.).....page 412
- Plate IX.**  
 Pseudo-external Bilateral Hermaphroditism; Gynandry. (Krug.)....page 448



continuous with each other—a fact which explains the possibility of ascending salpingitis following endometritis, just as an ascending pyelitis may follow chronic cystitis. The ovary, which is connected with the tube by the tubo-ovarian ligament and is almost directly in contact with the ampulla, may also be easily infected by continuity.



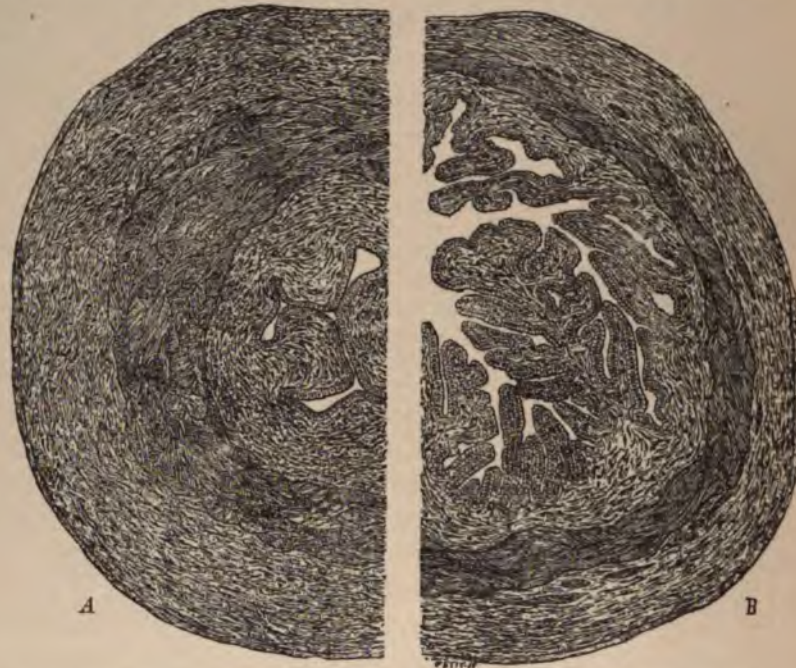

FIG. 1.—FALLOPIAN TUBES, NORMAL CONDITION. *A*, Transverse section of tube near the uterus. *B*, Section from the ampulla (Wyder). Layers of the Fallopian tube: 1, Upper and outermost layer, serous coat; 2, layer of loose connective tissue, richly supplied with blood-vessels; 3, muscular coat, much thicker near the uterus (uterine segment) than near the ampulla (abdominal segment). It is principally made up of circular fibres. Above and within it is reinforced by longitudinal fibres, some of which spread into the mucous layer, others (the most external) penetrate between the layers of the broad ligament; still others go to the hilum of the ovary or are prolonged to the fundus of the uterus; a few fibres penetrate to the inner layer; 4, mucous coat. The framework of this layer is embryonic connective tissue, rich in fusiform cells; it projects into the lumen of the tube in longitudinal folds which have been cut through obliquely in the section shown above. Near the uterus these folds are radiating and give a star-shaped appearance to the lumen in the section. Near the ampulla they are longer and reduplicated, which gives the lumen a jagged and toothed appearance on section. The whole surface of the mucous membrane is lined with simple columnar ciliated epithelium; the movement of the cilia is in the direction of the uterus.

Moreover, these organs are bound together by important vascular and lymphatic vessels. I will remind you of the anastomoses of the utero-ovarian arteries and veins with the uterine vessels. More important still are the lymphatic connections. To Lucas Championnière, after Cruikshank and Cruveilhier, belongs the credit of having called attention to it.<sup>3</sup>



He described with especial care the superficial lymphatics, at the angles of the uterus, which are lost in the broad ligaments behind and below the tubes, between the tube and the round ligament, and especially below the ovary and tube. There are also deep lymphatics which can be demonstrated only by making a longitudinal section of the uterine angle; here a group of lymphatics is situated in the hollow between the tube and the ovarian ligament. Thus important

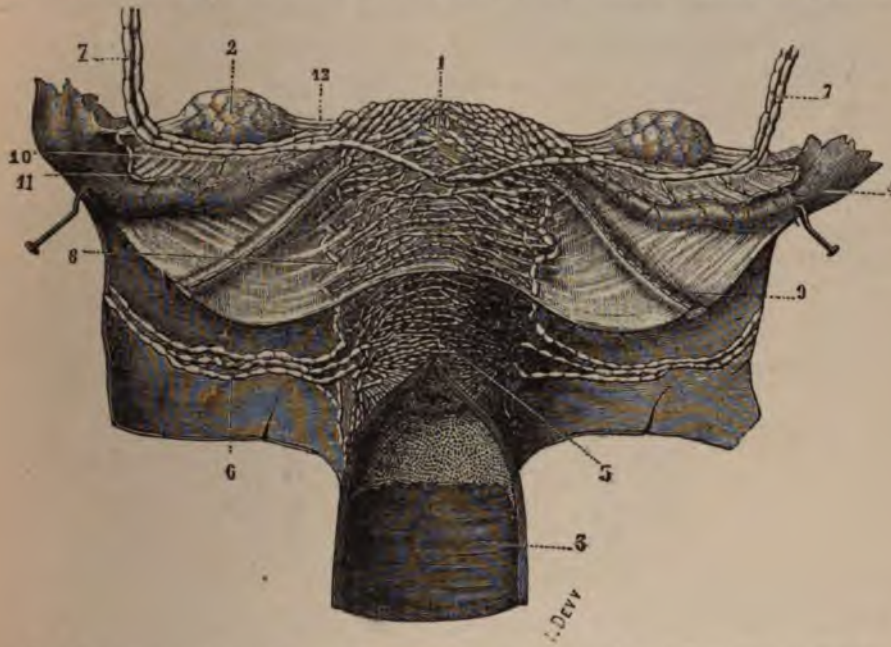

FIG. 2.—LYMPHATICS OF THE UTERUS (POIRIER).—1, Lymphatics from the body and fundus of the uterus; 2, ovary; 3, vagina; 4, Fallopian tube; 5, lymphatics from the cervix; 6, lymphatic vessels from the cervix going to the iliac ganglia; 7, lymphatic vessels from the body and fundus going to the lumbar ganglia; 8, anastomosis of cervical and uterine vessels; 9, small lymphatic vessel in the round ligament going to the inguinal glands; 10, 11, lymphatic vessels of the tubes which empty into the large lymphatic vessels from the body of the uterus; 12, ovarian ligament.

lymphatic communications are established between the ovaries and tubes, which have such a close anatomical connection. There is scarcely ever an ovaritis uncomplicated by salpingitis, or a salpingitis unaccompanied by ovaritis.

As a rule, inflammation passes by direct contact and adhesion from the tube to the ovary. Sometimes, however, there is suppuration of the ovary without continuity of the inflammatory condition of the tube; this is explained by the lymphatic supply. The vessels from the ampulla follow the broad ligament to the outer side of the ovary, and join the larger lymphatic network called the subovarian plexus.



It is not hard to understand that an abscess of the ovary may coincide with relatively unimportant lesions of the oviduct.<sup>4</sup> Adhesions, which are rich in lymphatics, as Poirier has shown, may also transmit inflammation.\*

Again, the network of lymphatics which covers the surface of the ovary communicates with the lymphatics of the peritoneum. According to Waldeyer,<sup>5</sup> if a lymphatic injection tube is inserted into the ovary, the whole network of lymphatics in the abdominal serous

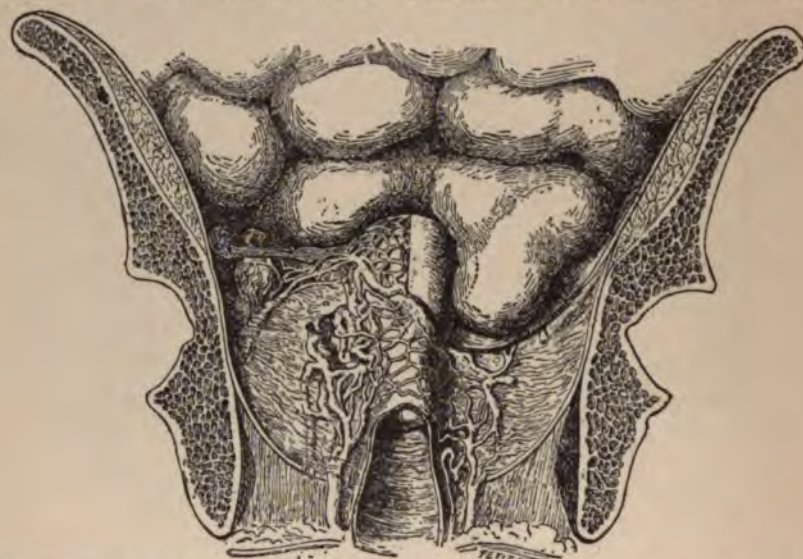

FIG. 3.—VERTICAL SECTION OF THE PELVIS, SHOWING THE SUPERIOR PELVI-RECTAL SPACE AND THE ISCHIO-RECTAL FOSSA. (On the left the section is on a level with the broad ligament; on the right it is a little in front.)

membrane may be filled from it. The fact that peritonitis following inflammation of these organs usually remains circumscribed in extent is probably because the first stage of the process consists in a plastic obliteration, a sort of adhesive lymphatic thrombosis. Finally, the subperitoneal cellular tissue in the fimbriæ of the tube and in the ovary is a sort of appendage to that of the broad ligament, which is continued below on to the pelvic floor, and on the sides is continuous with the laminated tissue more or less infiltrated with fat, which lines the peritoneum, and which is especially loose in front of the bladder

\* I shall use the terms *peri-uterine*, *peri-ovaritis*, *peri-salpingitis*, which usage has sanctioned, although they are of defective composition, since they are formed by the union of a Greek and a Latin word. The correct terms would be: circum-uterine, circum-ovarian, tubo-ovaritis, or else peri-metritis, peri-oöphoritis, oöphoro-salpingitis.

in the pseudo-cavity of Retzius (Fig. 3). A knowledge of these details is absolutely necessary in explanation of the deep and superficial transmission of inflammation.

Various widely differing classifications of salpingitis have been made.

Cornil and Terrillon<sup>6</sup> give the following:

1. Catarrhal vegetative salpingitis.
2. Purulent salpingitis (pyo-salpinx).
3. Hemorrhagic salpingitis (hæmatoma of the tube; hæmato-salpinx).
4. Blenorrhagic salpingitis.
5. Tubercular salpingitis.

This division is incomplete, for it ignores certain forms of diffuse interstitial inflammation found in chronic disease. It is a little defective in that it separates purulent from tubercular and blenorrhagic salpingitis, which are merely varieties of the first. Orthman<sup>7</sup> makes this division:

1. Catarrhal salpingitis with its varieties: simple, diffuse, interstitial, hemorrhagic, follicular.
2. Purulent salpingitis, which may be septic, blenorrhagic, or tubercular.
3. Hæmato-salpinx.
4. Hydro-salpinx.

5. Pyo-salpinx (or purulent cystic salpingitis). From both a clinical and an anatomical standpoint, I think it of importance to classify the inflammations of the tubes according to whether they terminate or not in the formation of an encysted tumor. We should thus have:

- |                            |   |  |   |  |
|----------------------------|---|--|---|--|
| I. Non-cystic salpingitis. | { | <ol style="list-style-type: none"> <li>a. Acute catarrhal.</li> <li>b. Acute purulent.</li> <li>c. Chronic parenchymatous (pachy-salpingitis).</li> </ol>    | { | <ol style="list-style-type: none"> <li>Hypertrophic or vegetative variety.</li> <li>Atrophic or sclerous variety.</li> </ol> |
| II. Cystic salpingitis.    | { | <ol style="list-style-type: none"> <li>a. Hydro-salpinx, or serous.</li> <li>b. Hæmato-salpinx, or hæmatic.</li> <li>c. Pyo-salpinx, or purulent.</li> </ol> |   |  |

I do not bring in the factor of etiology; for a blenorrhagic salpingitis, for example, may develop in one of several widely differing ways into a purulent non-cystic, or purulent cystic salpingitis or pyo-salpinx, which may be converted into hydro-salpinx or form a parenchymatous salpingitis.

## BIBLIOGRAPHY.

1. Aran : *Leçons Cliniques sur les Maladies de l'Utérus et de les Annexes*, Paris, 1858. Siredey : *De la Fréquence des Altérations des Annexes de l'Utérus dans les Maladies dites Uterines*. Thèse de Paris, 1860. Even in the last century, it was well understood that inflammation is oftentimes carried to the uterus from the ovary and tubes. Astruc : *Traité des Maladies*, 1770, vol. vi., p. 46. Lieutaud : *Précis de Médecine Pratique*, 1776, vol. ii., p. 462.
2. Lawson Tait : *The Pathology and Treatment of Diseases of the Ovaries*, Birmingham, 1st edit., 1873 ; 4th edit., 1883. French trans. by Ollivier. Hegar claims priority in the operations of pyosalpingotomy. See Wiedow : *Zur operat. Behandl. der Pyosalpinx*. *Centr. f. Gyn.*, 1885, No. 10.
3. J. L. Championnière : *Lymphatiques Uterins*, etc. Thèse de Paris, 1870. As to Cruveilhier, we must look in his *Pathological Anatomy* and not in his *Descriptive Anatomy* for a description of the lymphatics of the Uterus. The reason for this is that it is much easier to pursue researches upon pathological cases, and upon women who have died of puerperal fever, the lymphatic vessels being rendered much more prominent by pregnancy and inflammation. See account of Porier's interesting researches : *Du Rôle des Lymph. dans les Inflam. de l'Utérus*. *Progrès Médical*, 1888, Nos. 47, 48, 49, 51, and 1890, Nos. 3 and 4.
4. Quénu : *Bull. Soc. de Chir.*, December 12th, 1888, p. 954.
5. Waldeyer : *Eierstock und Ei*, Leipsic, 1870.
6. Cornil and Terrillon : *Archives de Physiologie*, 1882, No. 8.
7. E. G. Orthmann : *Beitr. z. norm. Histol. und zur Pathol. der Tuben*. *Virchow's Archiv*, Bd. cviii., p. 165, 1887.

## CHAPTER II.

### OÖPHORO-SALPINGITIS WITHOUT CYSTIC TUMOR.

(*Acute Catarrhal and Purulent Salpingitis, Non-cystic. Chronic Parenchymatous Salpingitis.*)

*Pathology—Etiology.*—Is there such a thing as primary ovaritis, an idiopathic lesion connected with menstrual disorders and venereal excesses, and quite independent of all infection or preceding lesion of the uterus and tubes? Dalché and Prochownick<sup>1</sup> have recently upheld this view, but scarcely with convincing proofs. It seems to me very doubtful. I do not think that there are any cases of ovaritis, properly so called, that are not preceded by endometritis and salpingitis. It is true that one or the other of these conditions may have existed without leaving any permanent anatomical traces, but a study of previous symptoms will prove that they did exist.

I shall therefore use the terms tubo-ovaritis or oöphoro-salpingitis, and if for the sake of brevity I say salpingitis or ovaritis it will be understood that the word signifies a mixed lesion. Inflammatory conditions of the uterus are, without doubt, the chief cause of inflammations of the appendages. Postello<sup>2</sup> long ago compared the extremity of the tube to the epididymis, and Bernutz<sup>3</sup> clearly defined the analogy between tubo-ovaritis of blennorrhœal origin in the female and epididymo-orchitis in the male. In specific and other inflammations, the infection is carried from one place to another by means of the continuity of the mucous tissues. Schröder considers this the only method of infection, and in a recent discussion at the Surgical Society the majority of speakers held the same opinion.<sup>4</sup> J. L. Championnière<sup>5</sup> was almost the only one to advance the view that the lymphatics carried infection, although he himself formerly considered this the case only in the puerperal condition. He lays especial stress upon the relative integrity of the uterine extremity of the tubes, even when two-thirds of the external portion are much affected. We may say in reply that the integrity is only apparent: the microscope reveals an inflamed condition of the tube when the naked eye is unable to perceive any trace of it. Moreover, analogous interruptions in the con-

tinuity of inflammations occur in the series of lesions carried from the bladder to the ureters and kidneys. Yet the part played by the lymphatics must not be ignored. Adhesions very often bind the fundus of the uterus to the appendages. As Poirier has shown, these adhesions are almost entirely composed of lymphatics which connect the sub-endothelial uterine plexus with the lymphatics of the appendages. These adhesions are without doubt the result of the action of a previously existing endometritis upon the deep lymphatic plexus of which the sub-endothelial plexus is merely a continuation. Inflammation from the body of the uterus may be carried along this channel to the tubes and ovaries, especially if some new pathological influence comes to accelerate the process.

However this may be, if a catarrhal endometritis last any time, the tubes are always affected, but the symptoms caused are so slight that this epiphenomenon does not attract the attention of the clinician. In aggravated cases of endometritis with slight salpingitis, only the former condition is recognized and treated. On the other hand, in marked salpingitis, a slight endometritis, though it may be the cause of the tubal affection, may easily be overlooked.

The frequency of endometritis quite explains that of salpingitis, the more so that a temporary endometritis is usually followed by a permanent lesion in the tubes. Winckel<sup>6</sup> found, upon 575 female cadavers, 182 more or less pronounced lesions of the appendages. Arthur Lewers,<sup>7</sup> in 100 autopsies at the London Hospital, found 17 times lesions of hydro-, pyo-, or hemato-salpinx. Galabin, from the year 1883 to 1886, in Guy's Hospital, found 12 cases out of 302 autopsies, or 4%. As Lawson Tait remarked, patients in this hospital come from a class more well to do than those of the London Hospital, and gonorrhœal and puerperal infection are consequently less frequent.

*Gonorrhœal infection* is the most usual cause of inflammation of the tubes, if one is to believe Noeggerath, who took up the study of this subject after Ricord, Requin, and Bernutz.<sup>8</sup> He lays especial stress upon inoculation with the gonorrhœal virus which is, so to speak, attenuated in strength, a vestige of an old gonorrhœa, which is often neglected because considered at the same time incurable and harmless (gleet). Many newly married women may be infected in this way, and the fatigues of the wedding journey thus accounted for. Slight endometritis and intense catarrhal salpingitis are often caused; abortion follows and aggravates the condition of the patient, who may long remain an invalid and sterile.

Gonorrhœal infection often leads to graver diseases, causing a sudden suppuration of the tubes, which becomes encysted or extends to the pelvis.<sup>9</sup> This is the form described by Bernutz, and that I have also frequently seen at Lourcine. In one case I witnessed an overwhelming onset of gonorrhœal pyæmia, with multiple foci of suppuration scattered about in the subperitoneal cellular tissue and in the substance of the mesentery. There was intense vaginitis and pyo-salpinx. Neisser's gonococcus cannot always be identified, even when the gonorrhœal origin of the affection is undisputed. It has, however, often been found.<sup>10</sup>

*Puerperal infection* following labor, and especially abortion under septic conditions, should be placed among the chief causes of inflammation of the appendages. In women who are suffering from gonorrhœa at the time of parturition, a *mixed infection*<sup>11</sup> is produced, puerpero-gonorrhœal, which explains the frequency of metro-salpingitis in these cases. Lesions of the tube are especially to be feared in post-abortion endometritis with retention of placental débris, which is a strong argument in favor of energetic interference (cleansing with a blunt curette, and irrigation) instead of the expectant treatment or timid interference recommended by some authorities. The cures obtained by these last methods are only apparent. Any patient in whose uterine cavity gangrenous placental débris remains for several days, is sure to develop a metro-salpingitis.

*Contamination from Obstetrico-surgical Exploration and Interference.*—I refer the reader to what has already been said upon this subject in the chapter on Endometritis.

The uterine sound has had many victims, and also discission of the cervix, before the days of antiseptics. Even at the present day, we must bear in mind that, in order to secure intra-uterine exploration from danger, not only must the instrument and the finger be free from germs, but the cervical canal must, by repeated washings, have been freed from the organisms which it normally contains.<sup>12</sup> The presence of a constant source of infection in the cervical canal (Winter) may account for the existence of some cases of endometritis and salpingitis which have no other apparent cause than a difficulty experienced in the evacuation of the cervical secretions, from some displacement or stenosis; the normal drainage of this mucus filled with microbes that are virtually pathogenic being interfered with, there is a reflux into the uterine cavity, after marked dilatation of the cervical canal itself. Might not an auto-infection be thus produced? It is



very certain that inflammation of the uterus and adnexa is rarely absent in this condition.<sup>13</sup>

Tubercular salpingitis may coexist with other affections of the genital apparatus of the same nature, and be lost, so to speak, among the graver lesions. But tubercular salpingitis has often been observed as an isolated lesion.<sup>14</sup> Are these cases of tubercular salpingitis, which are of more frequent occurrence than is generally supposed, to be attributed to auto-infection or to hetero-infection (by the introduction of tubercular semen into the genital tract)? The point of entrance of Koch's bacillus seems in many cases to have been the genital tract (Cohnheim, Verneuil).<sup>15</sup> But there are frequent instances of tuberculosis of the appendages in virgins which are quite unaccounted for by this explanation; it is very likely that they are in the first place due to an ordinary auto-infection caused by cervical stenosis, and that the bacilli introduced into the circulation through the pulmonary or digestive tract fix upon the inflamed tubes as the point of least resistance. This hypothesis harmonizes with the prevalent ideas of general pathology upon what is called pre-tubercular inflammations. Malformations or congenital atrophy of the tubes would also cause a morbid predisposition of these organs, as Lawson Tait<sup>16</sup> has pointed out, and upon which Freund<sup>17</sup> has dwelt with, perhaps, too much emphasis.

I will merely mention as of passing interest the rare causative influence of eruptive fevers,<sup>18</sup> especially scarlatina or variola, which Lawson Tait has demonstrated, and the very problematic influence of genital papillomata<sup>19</sup> mentioned by Alban Doran to explain a papillomatous salpingitis whose exact nature was undetermined.

The cases of syphilitic salpingitis which have been reported will not bear investigation.<sup>20</sup> Further observations upon this subject are needed. The salpingitis due to actinomycosis<sup>21</sup> is a mere anatomical curiosity.

*Pathological Anatomy.*—I. *Lesions of the Tubes.*—These are in the acute variety at least more constant and more characteristic than those of the ovaries, the mucous lining being more vulnerable than the serous membrane surrounding the uterus.

The comprehensive term catarrhal salpingitis has been much abused. A glance at the records published on the subject will show that it has been applied to the most varied pathological conditions. Every non-purulent inflammation of the tubes, from a simple and slight salpingitis accompanying an endometritis and simultaneously

cured with it, to a hypertrophic pachy-salpingitis with abundant vegetations on the folds of the mucous membrane, and excessive thickening of the walls has been placed pellmell in this class. This confused classification makes it extremely difficult to properly estimate the therapeutic value of the various operations recently performed in France and other countries. The knowledge that a slight increase in size and a trifling congestion of the Fallopian tubes constitute a salpingitis in the eyes of some surgeons, and call for removal by operation, causes one to hesitate before indorsing the value of the brilliant series of operations, which really demonstrate only the incontestable simplicity and innocuousness of ovariectomy performed with aseptic precautions. To form an exact opinion it would be necessary to have each report of extirpation of the appendages accompanied by a condensed but accurate description of the lesion, instead of being labelled as vaguely as it is at present. I believe, moreover, that acute catarrhal salpingitis should be carefully distinguished from chronic parenchymatous salpingitis with acute exacerbations; they have often been confounded under the common name of catarrhal vegetative salpingitis, because a sufficiently detailed clinical history has not been secured in regard to the patients from whom the histological specimens were obtained. This confusion is made easier by the fact that many women are operated upon for a lesion of long standing after an acute exacerbation which puts one on the wrong track as to its exact duration. Finally, acute purulent, non-cystic salpingitis must not be confounded with purulent cystic salpingitis or pyosalpinx, in which indeed it may terminate if of long duration, but which is as distinct from it as pyelo-nephritis is from pyo-nephritis.

In acute catarrhal salpingitis we find in the first place a hypertrophy of the organ, which is swollen cylindrically from about the size of the little finger to that of the thumb, this being due as much to an infiltration of the walls as to that of the subserous tissue. As the lower border of the tube is bound to the broad ligament, it is obliged to twist and bend until it presents a lumpy and moniliform appearance. The fimbriated extremity is sometimes patulous and turgescent, more often folded up like an unopened daisy. False membranes which are usually fine, soft, lamellated or filamentous, and transparent enough to show the blood-vessels in their substance, often bind the tubes to the ovaries and adjacent structures.

The external surface of the tube is of a pinkish tint, somewhat deeper in color near the outer extremity. On section, the cavity is

seen to be filled with the normal but hypertrophied folds of mucous membrane, which are pinkish or silvery gray in color, giving the appearance of vegetations; mucus sometimes is seen on the surface.

A histological examination<sup>22</sup> shows that the lesions are especially marked in the mucous membrane; the folds are covered with lateral, newly-formed vegetations; instead of being thin, they are thick and club-shaped. Many of them anastomose at the internal extremity, which gives a reticulated appearance to the section. The framework



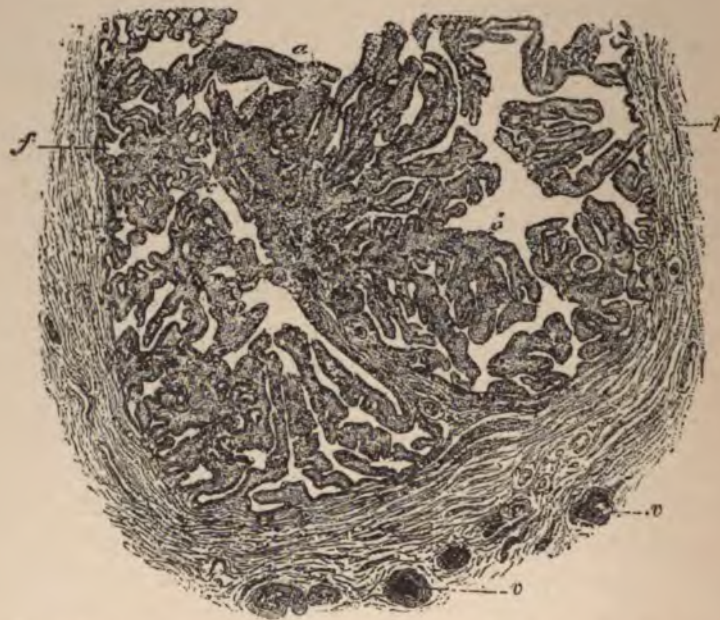

FIG. 4.—ACUTE CATARRHAL SALPINGITIS. (Transverse section of median portion of tube; enlarged ten diameters.) *a, b*, Follaceous vegetations springing from a thickened fibro-vascular partition which rises from the wall and projects to the centre of the lumen. The villi and parietal folds by frequent anastomoses form the walls of pseudo-glandular cavities (*f*); *p*, fibro-muscular walls of the tube; *v, v*, blood-vessels (Cornil).

of these vegetations is cellulo-vascular, infiltrated with embryonic cells; they are lined in some places by a layer of columnar, ciliated epithelial cells. The fibro-muscular coat is, as a rule, but slightly affected, there being only a hyperplasia of its substance.

*Acute purulent, non-cystic salpingitis* is more rarely met with than the encysted form, pyo-salpinx, in which, however, it invariably terminates if it lasts long and if the pus cannot be evacuated through the uterine cavity. According to Freund,<sup>23</sup> this unfavorable result is largely dependent upon incomplete development of the oviduct. He

claims that two forms of Fallopian tube exist normally—one almost straight and of normal calibre; the other much twisted and with diminished calibre in some spots, this being the remains of an infantile condition. In the first class of cases, tubular affections develop rapidly and tend to a spontaneous cure. In the second, from the atresia of the oviduct, suppurative inflammations necessarily result in encysted collections of pus. This condition of things is to be looked for in persons of delicate constitution in whom dysmenorrhœa accompanies the onset of menstruation. This view of the case may be correct, but, as a rule, it is only necessary that the inflammation be very intense in its nature, to produce, in addition to the protective occlusion of the ostium abdominale, a swelling and infiltration of the walls so marked that the lumen is obliterated, or ceases to be permeable at the uterine orifice. This is what often occurs in gonorrhœal affections. However that may be, the transformation into a pyosalpinx is always preceded by an acute purulent, profluent salpingitis, if the term be permitted, which means that the ostium uterinum is permeable and permits of a free evacuation of the purulent secretion. If an operation be performed at this stage, we shall observe all the external signs of intense inflammation of the tubes: swelling, a twisted, knotty, lumpy condition of the oviduct, with the fimbriæ so agglutinated as to close the abdominal orifice. On section the tube is found to be filled with pus, the cavity often resembling a string of beads, owing to the contractions.

The pus, which is creamy like all pus of recent formation, can easily be evacuated through the uterine cavity, as the ostium uterinum is not occluded like the ostium abdominale. The mucous membrane is downy and of a grayish tint. Under the microscope a transverse section shows very thick reduplications covered with anastomosing vegetations, forming a system of primary and secondary folds, enclosing irregular cavities that look like glands. This thickening is due to the infiltration of migratory cells in the connective tissue.

The ciliated cells are destroyed, and the epithelial cells are changed in shape, becoming cubical or flat, and preserving their normal shape only in the sinuses, whose pouch-like endings are lined with a basement membrane of columnar cells which still further increases their resemblance to glands (Fig. 5). The whole thickness of the wall is also infiltrated with these round migratory cells, and the blood-vessels are dilated (Cornil).

If purulent salpingitis does not go on to the formation of pyo-



salpinx it may, as clinical experience has demonstrated, be spontaneously cured.

This retrogressive process is rare, however, and during its progress the patient is at any moment liable to a return of the acute phenomena. When it does occur, the cure takes place by induration, as it used to be called; that is, by the formation of embryonic connective tissue which, temporarily at least, results in a hypertrophy of the



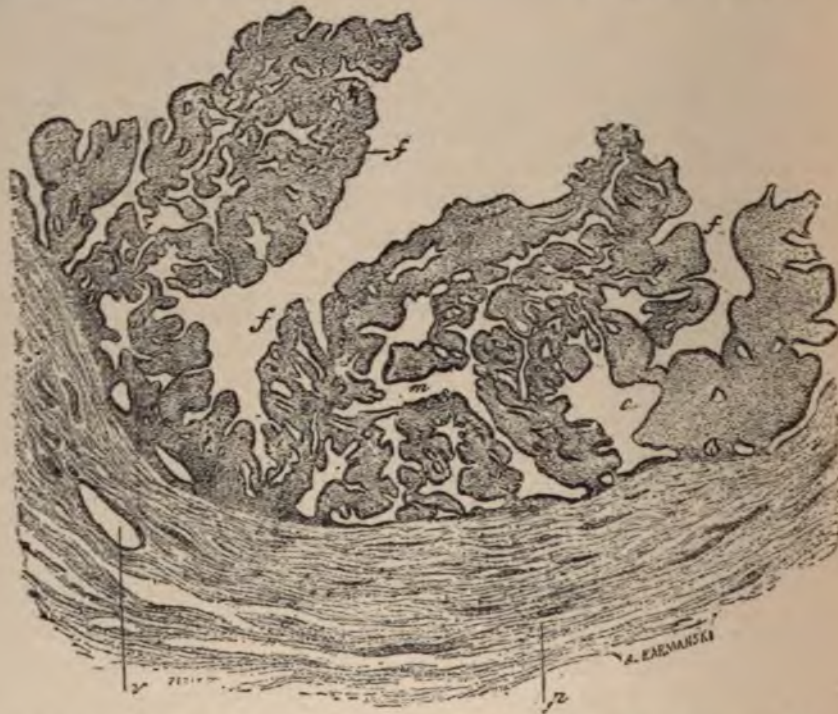

FIG. 5.—ACUTE PURULENT SALPINGITIS. Transverse section (magnified 12 diameters). *f, f*, Thickened vegetations, for the most part joined to each other in such a way as to form narrow openings of glandular appearance; *p*, wall of tube; *v*, blood-vessel (Cornil).

organ, a pachy-salpingitis (Cornil). Fig. 6 gives an excellent representation of purulent salpingitis, which seems to be in process of development. The vegetations which were at first isolated are now united and form an embryonic tissue which at first sight seems to be homogeneous. This new layer of tissue lines the walls of the tube and diminishes its calibre by projecting into the lumen in the form of papillomata formed of embryonic tissue. If the pus disappears and these perishable vegetations become organized, a chronic salpingitis will be established. In chronic parenchymatous salpingitis it is usual

to find both tubes involved, whereas acute and unimportant lesions may be unilateral. This circumstance has given rise to Lawson Tait's <sup>24</sup> rule of always removing the annexa of both sides, as, if left, the sound side usually succumbs later. The ovary is usually implicated as well, being affected with sclerosis or peri-ovaritis. Strong adhesions, as a rule, bind the appendages to the pelvic walls or to Douglas' cul-de-sac. These adhesions may even become so tough that the ovary and

FIG. 6.—ACUTE PURULENT SALPINGITIS. Transverse section (magnified 12 diameters). *t*, Connective tissue of the walls. Above the connective tissue is a thick layer of embryonic tissue *b, b*, filled with cavities *a, a, a*, covered with epithelial cells and narrower crevices *f, f*, which also contain epithelial cells; *d*, similar cavities nearer to the walls (Cornil).

tubes, which have become quite friable, cannot be detached without being torn to pieces. The thickened tube is often hard and cordlike.

The lesions, instead of being limited to the mucous membrane as in the preceding forms of salpingitis, include the whole thickness of the walls. The middle layer, the parenchyma, is even more altered than the other coats; so that chronic salpingitis, even more than chronic endometritis, may be called parenchymatous. On section we recognize the great thickness of all the walls. The mucous membrane is slate-colored. The external orifice is always obliterated and some-



times adheres rather loosely to the ovary. The uterine orifice, on the contrary, is usually permeable. The lesion has also been called pachy-salpingitis, or interstitial salpingitis because of the increase in connective tissue as shown by the microscope. It is analogous to chronic epididymitis with sclerotic degeneration of the spermatic cord. Two anatomical varieties of this affection may be recognized, which correspond with those of parenchymatous endometritis. In the first, which was ably described by Kaltenbach, and then by Schauta and Sawinoff,<sup>25</sup> and of which I have seen examples, there is a chronic hypertrophic salpingitis. The tube, about as large as the little finger or the index, is the color of wine-dregs, purple, and of fleshy consistency. Upon cutting it, we find a thick shell of hypertrophied muscular tissue, or of newly formed connective tissue; and beneath, filling

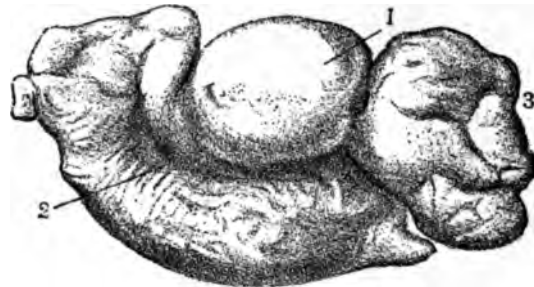

FIG. 7.—HYPERTROPHIC PACHY-SALPINGITIS AND SCLEROSED OVARY. 1, Small parovarian cyst of the broad ligament; 2, thickened tube; 3, sclerotic ovary fused with the fimbriated end of the tube. (Specimen removed by laparotomy.)

the interior of the obliterated lumen, as the marrow fills bone, is a pulpy substance of brilliant silvery appearance, formed by the mucous membrane whose epithelium is greatly altered. In Kaltenbach's case the vessels were much dilated, and there were a number of hemorrhagic spots on the walls. The abdominal end of the tube was obliterated, the uterine extremity merely narrowed. These cases seem to me to point to the previous existence of a purulent salpingitis, which was saved from cystic dilatation by the permeability of the ostium uterinum. In the cases observed by me, and by Kaltenbach and Schauta, there was every proof of previously existing gonorrhœa.

These authorities attribute too much importance to the muscular hypertrophy in the production of the colicky pains of salpingitis; the same pains are noticed when the hypertrophy is confined to the connective tissue, and seem to be due to compression of the nerve filaments, to a perineuritis which Sawinoff has conclusively demon-

strated. There is another variety of chronic salpingitis which may be called atrophic. The cellular infiltration of the walls of the tube, instead of giving rise to a permanent product, is reabsorbed, and by a



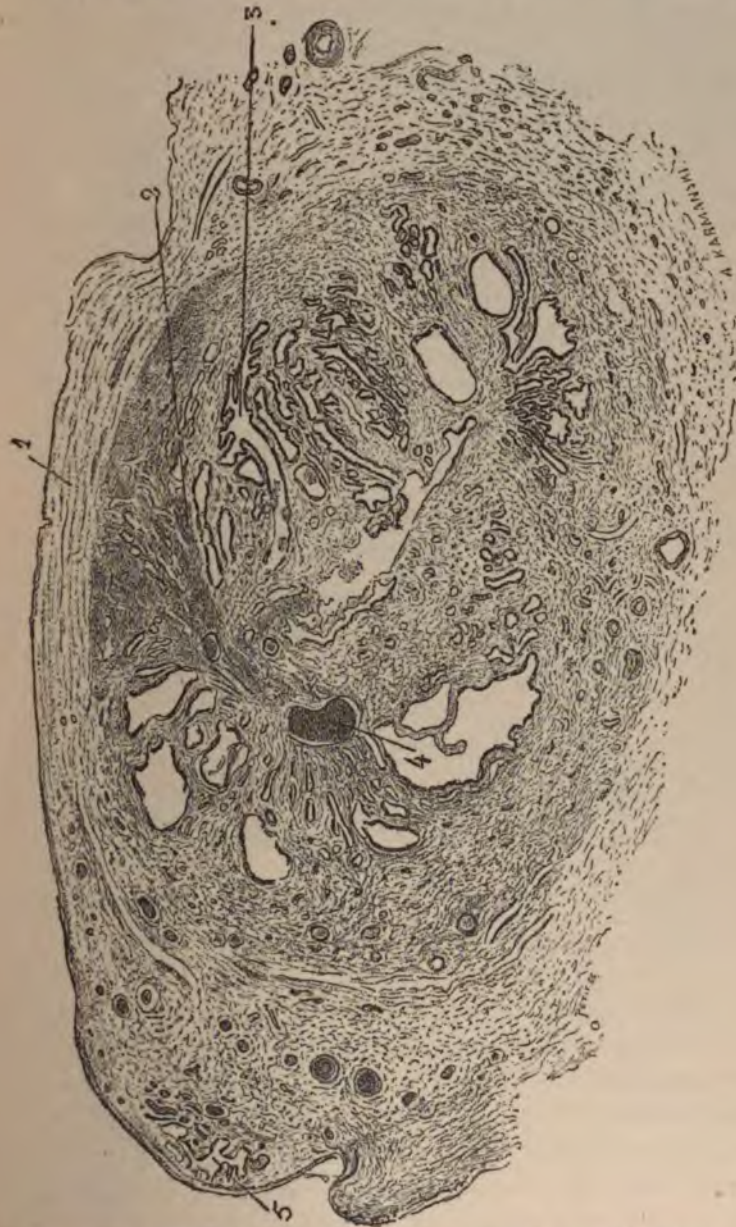

FIG. 8.—CHRONIC HYPERTROPHIC SALPINGITIS. Transverse section of the tube shown in Fig. 7. (Magnified 10 diameters.) 1, Thickened and sclerosed wall of the tube; 2, thickened and united villi; 3, pseudo-glandular structures; 4, blood-vessel; 5, accessory duct of the tube.



formation of cicatricial tissue causes contraction. This is probably a more advanced state of the hypertrophic pachy-salpingitis which has gone on to cirrhosis of the Fallopian tubes. The muscular tissue disappears before the fibrous tissue, the whole organ contracts, and, in extreme cases, is changed to a hard and impermeable cord. Boldt<sup>2</sup> has carefully studied and described these lesions. He has often seen the lumen of the tube completely obliterated by agglutination of the



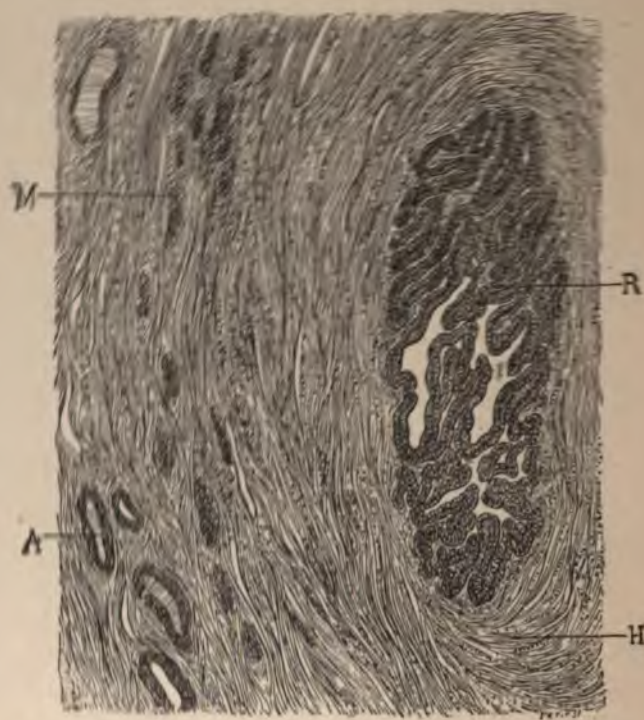

FIG. 9.—ATROPHIC FORM OF CHRONIC SALPINGITIS (BOLDT). Slight enlargement. Remains of mucous folds and obliterated lumen. *H*, Hypertrophy of submucous connective tissue and of the middle coat; *M*, scattered muscular fibres cut transversely; *A*, arterioles near the peritoneal surface.

walls. He compares the destruction of the epithelium which occurs under those circumstances to cirrhosis of the liver and kidneys. Orthmann describes, under the name of follicular salpingitis, an anatomical lesion which scarcely merits a special classification. It is distinguished by cystic cavities in the walls, giving it an areolar appearance, but this pseudo-glandular character is common to all the varieties of tubal inflammation (Figs. 5 and 6.)

In all the varieties that I have described, the tube may continue to

form a canal open at both ends, and the permeability of the ostium uterinum allows of an evacuation of the mucus as soon as it is formed. This of course prevents ampullar or cystic dilatation.

II. *Lesions of the Ovary.*—The ovary, which often preserves its integrity in catarrhal salpingitis, is usually affected in acute purulent and in chronic salpingitis. It is generally displaced, fixed by adhesions in Douglas' cul-de-sac or to the sides of the pelvis. It may suppurate independently of the tube, but quite exceptionally. As a rule, ovarian lesions follow, rather than precede, those of the tubes; when they do exist alone, it is under the form of chronic sclero-cystic ovaritis.

Little is known in regard to the initial lesions of acute ovaritis;<sup>27</sup> the advanced lesions most often met with are: 1st, adventitious membranes (adhesion tissue, which I shall not describe); 2d, micro-cystic degeneration; 3d, sclerosis; 4th, suppuration.

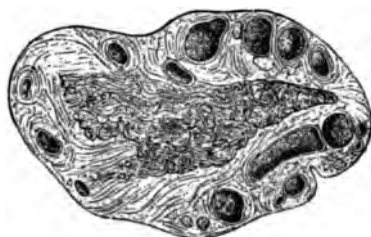

FIG. 10.—SCLERO-CYSTIC DEGENERATION OF THE OVARY.

*Micro-cystic Degeneration.*—This name, or that of chronic follicular oöphoritis, has been given to a lesion characterized by the presence of a great number of small cavities, varying in size from that of a millet-seed to a pea, which are scattered over the surface of the ovary, and which have often been found when castration was performed merely to relieve pain (Battey's operation). These cavities contain a clear, serous fluid and occasionally clots.

Some authorities consider that this constitutes a pathological condition,<sup>28</sup> but the majority believe there is nothing morbid about it.<sup>29</sup> It is certainly reasonable to suppose that these small follicular dropsies are in themselves non-inflammatory, and they are often met with when no symptoms pointed to their existence. Nevertheless they may by their number impair the integrity of the organ; interstitial sclerosis, as a matter of fact, is often met with in ovaries thus affected. In some cases it would seem as though we had to do not with follicular dropsy, but with hydrops of the ovules. When this is

the case, according to Toupet we can clearly distinguish the following layers from the periphery to the centre of the cyst; first the layer of cubical cells of the wall, then a narrow granular zone formed probably of the detritus of cells, a second epithelial peri-ovular layer, a more or less distinct hyaline membrane corresponding to the vitelline membrane, a granular mass representing the vitellus which has become dropsical, and showing in its centre a nucleus with nucleolus.<sup>30</sup>

*Sclerosis of the ovary*, or interstitial ovaritis, is the lesion most usually found in subacute or chronic inflammations. In the early stages it is compatible with ovulation, but, if it be at all advanced, the follicles are compressed and choked (Slavjansky). The compression of the nerve filaments,<sup>31</sup> which is due to the same cause, has been considered the chief reason of the nervous symptoms for which Battey's operation is performed.<sup>32</sup> In the majority of cases the immediate cause of the cirrhosis seems to be a localized peritonitis, a peri-oöphoritis which progresses from the periphery to the centre. This peri-oöphoritis may, however, be absent (Nagel) and the starting-point of the process be in the interstitial tissue of the ovary itself. In these cases the hypertrophied ovary may attain the size of a hen's egg, and show the mammillated, mulberry-like surface of a cirrhotic ovary (Fig. 7). Jones<sup>33</sup> found a most interesting lesion in such an ovary, which was of the size of an egg, granular on the surface, which was prolapsed and had been removed by operation. The lesion (to which I have already referred under the head of chronic endometritis) consisted in a dilatation of the lymphatics. The lacunæ were filled with a nearly homogeneous lymph containing a few lymph-corpuscles; an elastic coat and a thick endothelial lining could be clearly seen.

Cirrrosis of the ovary usually accompanies micro-cystic degeneration, thus forming a mixed lesion, sclero-cystic ovaritis, which is more frequent in occurrence than either lesion alone.

*Suppuration* of the ovary, as a rule, coexists with that of the Fallopian tube; the two are, so to speak, amalgamated, and form the wall of the same purulent pouch, so that pyo-salpinx is in reality a pyo-oöphoro-salpingitis.

It sometimes happens that, while the tube shows signs of a chronic interstitial inflammation, the ovary alone becomes transformed into a purulent cavity or contains a number of circumscribed abscesses.<sup>34</sup> In such cases the inflammation is usually propagated by means of adhesions or by inoculation from the tubes which are the first to be affected and which, after evacuating their contents into the uterus, go

on to the establishment of a chronic inflammation, while the suppurative process continues in the ovary. Or, again, when these organs remain far apart, the ovary may be indirectly affected through the lymphatics. However this may be, it is very probable that the formation of an abscess in the ovary is usually favored by the pre-existence of a small cyst, either of a follicle or of the corpus luteum or perhaps simply by micro-cystic degeneration. If this predisposition do not exist, then an acute inflammation will be more likely to give rise to peri-oöphoritis.

*Symptoms.*—It is rare to find an acute salpingitis without coincident inflammation of the uterus, so that it is difficult to decide with precision to which lesion the symptoms are due. The uterine symptoms (uterine syndroma) which I have fully described are usually most marked, yet there are a few special signs by which we may know that the tubes and ovaries have become inflamed.

*Pain* is characterized by pseudo-neuralgic crises situated in the neighborhood of the appendages or in the lumbar region; it radiates upward to the epigastrium and downward to the thighs. Sometimes, but not always, the pain is of a colicky nature, called salpingeal, and its cessation is characterized by the evacuation of muco-pus, which comes not so much from the tubes as from the cavity of the uterus which has been reflexly stimulated to contract.

Pressure, whether it be abdominal or vaginal, near the appendages causes pain. If the inflamed ovary be pressed between the two hands, the pain is exquisite,<sup>35</sup> especially on the left side, for the left ovary is the one most often affected, just as in the male the left testicle is the one most liable to disease (varicocele, epididymitis, etc.). This may be due to the greater frequency of laceration of the cervix on the left side with direct propagation of inflammation either by an ascending endometritis or through the lymphatics.

The pain in the sides and in the lumbar region is often accompanied by gastralgia and vomiting; it is most marked at the menstrual period. Quite exceptionally we may see a case where there is relief from pain during the menstrual period, and crises in the intervals (inter-menstrual dysmenorrhœa). Menorrhagia is an almost constant symptom, but there may also be long periods of amenorrhœa; thus we may have great irregularity in menstruation.

An examination of the inflamed organs is difficult in acute tubo-ovaritis, because of the pain which it causes. If there be any doubt as to the diagnosis, and a decision be imperative, the patient should

be anæsthetized. I hardly know how to protest with sufficient energy against the systematic neglect of this valuable auxiliary to investigation, and against the substitution for it of an inquiry into the anatomical condition of the parts by one means of diagnosis only, namely, localized pain.<sup>36</sup> This neglect is an excellent method of multiplying exploratory laparatomies.

*Palpation of the appendages* may be done according to the excellent rules laid down by Schultze.<sup>37</sup> To examine the right side, the index and middle finger of the right hand are introduced into the vagina, and the left hand is placed on the abdomen; for an examination of the left ovary, exactly the reverse is done. The patient is upon her back, the knees elevated and the thighs rotated outward, to put the psoas muscles on the stretch. The inner border of these muscles is to be followed as far as the superior strait, after which the exploring fingers are directed more inward toward the horns of the uterus. A small ovoid body, about the size of an almond, is met with and grasped bimanually. An exploration thus conducted can scarcely fail, under anæsthesia, to reveal any existing lesion of the appendages. Nöggerath<sup>38</sup> has suggested that examination of the tubes be made by vesico-rectal touch, and he has by this means appreciated conditions which could not otherwise have been recognized; but as this method is open to some objections, it should be used only as a last resource. Although Hegar claims to have appreciated by touch alone micro-cystic degeneration of the ovary and catarrhal salpingitis, it is very certain that such tactile sensibility will never be possessed by any large number of clinical physicians. Nevertheless, in acute salpingitis, some lesions may be more easily recognized than would seem possible from their limited nature, because of the existence of peripheric œdema which doubles or triples the volume of the inflamed tubes. In chronic salpingitis the tube feels like a resistant cord which is immobilized by adhesions to the sides of the pelvis. When, in addition to these physical signs and to the proofs of a pre-existing endometritis, we find constant localized pain in the neighborhood of the appendages, of the character already described, and from time to time accompanied by acute attacks of peri-salpingitis which I shall describe later on, we may with certainty affirm the presence of salpingitis. We may suspect a purulent condition if the rational symptoms are extremely marked, and if there has been recent gonorrhœa, or gonorrhœa called into activity by septic post-abortion infection.

*Differential Diagnosis.*—The pain of salpingitis must not be

mistaken for that of ovarian neuralgia, ovaralgia, or painful ovary due to hysteria. This is situated on the left side, as a rule, but may be bilateral. Charcot has shown that it is often accompanied by anæsthesia of the same side and by hystero-epileptiform attacks. This pain is manifested during serious and slight hysterical attacks; pressure brings it back; and as it is frequently associated with dysmenorrhœa of nervous origin, one may be tempted to attribute this symptom to inflammation of the ovary. According to Charcot, the pain really is situated in the ovary. In a pregnant woman who was a hystero-epileptic and suffered from hyperæsthetic ovary, he was able to follow the ascension of the painful zone as the ovary was drawn higher and higher in the abdomen by the enlarged uterus. The characters of the pain are such that it cannot be mistaken for anything else. Graduated pressure causes the appearance of a more or less marked hysterical attack, beginning with constriction in the epigastrium, nausea, cardiac palpitation, accelerated pulse, and globus hystericus; then follow ringing in the ears, sharp pain in the temples and obscuration of sight, all more marked upon the same side as the affected ovary; finally there may be partial or complete loss of consciousness. On the other hand, firm pressure upon the ovarian region may abort or delay the attack; but it must be firm enough to overcome the contractions of the abdominal muscles, which may require the exertion of all one's strength for several minutes. With such a group of symptoms as we have here described, it would be difficult to mistake the purely neuralgic nature of the attack; the presence of other neuralgic pains, paralyses, contractures, and hystero-epileptic seizures will re-enforce the diagnosis. Moreover, hysterical stigmata may be found—hysterogenic zones (submammary, dorsal), anæsthetic regions, narrowing of the field of vision, etc. The way in which the patient tries to avoid the pain caused by pressure is in itself characteristic of hysteria; when the appendages are really inflamed, the patient groans and instinctively tries to push away the hands of the examining physician; in the case of hyperæsthetic ovary, the movements lack co-ordination, and are of an irregularly convulsive type.

Lumbo-abdominal neuralgia, which may exist alone, and which so often accompanies endometritis, is recognized by its location in the abdominal walls, and by the fact that it is awakened by superficial pressure, especially upon the points of emergence of the cutaneous nerve filaments. Pressure over the appendages may give pain, be-

cause at the same time the abdominal walls are pressed upon; we can readily ascertain where the pain is actually situated by trying both methods of exploration.

Inflammation of the uterus is recognized by special symptoms already described; it is seldom, indeed, that we do not find at least a trace of it where there is marked inflammation of the tubes. I have in fact already stated that the two affections are rarely separated. Even when the endometritis is the more serious trouble, it is often accompanied by slight ascending salpingitis, too trivial perhaps to cause any appreciable physical signs to be included in the diagnosis, or to modify the treatment in any way, and yet quite sufficient to cause sensitiveness of the appendages.

Is it possible to determine from physical examination alone, without the rational signs, the exact part played by the tube or the ovary in an oöphoro-salpingitis? In the majority of cases, this distinction cannot be made, nor is it usually necessary as regards the indications for operation.

Sclero-cystic degeneration of the ovary may exist without any marked tubal lesion; yet, as a rule, lesions of the two organs are rarely dissociated. The ovary is, as a general thing, so closely bound to the tube by adhesions that the tumor met with is tubo-ovarian. Still in a few cases we may, by means of bimanual palpation, distinguish the thickened cord-like Fallopian tube from the oblong ovarian tumor, which is by far the more movable of the two, and more detached from the edge of the uterus. It is not easy to find, and it may often be necessary to introduce both the middle and fourth fingers into the posterior and lateral culs-de-sac of the vagina; in some cases bimanual palpation with rectal touch will be better. Besides the changes in shape and mobility, an inflamed ovary is so sensitive that the lightest touch will cause the patient to cry out with pain and draw herself away. Finally, it is when ovaritis is pronounced, and especially when it is bilateral, that dysmenorrhœa is the most intense, and that one may perceive a sensible increase in the size of the tumor at the menstrual period, either because of congestion or because there is an extravasation of blood into the micro-cystic cavities.<sup>39</sup>

Cystic salpingitis and peri-salpingitis will be recognized by the great volume and the character and connections of the tumor which they cause. Yet it is well to know that we may meet successively at intervals of a few days, either the elongated and cord-like tumor of

acute or chronic salpingitis or the rounded and more or less diffused tumefaction produced by an acute peri-salpingitis of short duration.

*Course and Prognosis.*—Inflammation of the mucous membrane of the tubes is less amenable to treatment than that of the uterus. Let septic infection find a foothold in one of the many folds of the external third of the organ, and it will be inaccessible to direct therapeutic measures; if the patient recover, the cure will be spontaneous, the microbes having been destroyed. It is well known that such a result may occur in other localities; it is, therefore, reasonable to believe that it may occur here, especially if careful treatment be given to the uterine mucous membrane (anatomically and physiologically so closely connected with that of the tubes), placing a barrier about the tubal inflammation, and constantly re-enforcing the anatomical tissue elements in their struggle against the microbes. Is it possible for the cure to be complete with *restitutio ad integrum*? Most assuredly, and yet it is of rare occurrence. As a usual thing the Fallopian tube is more or less permanently impaired as a result of acute inflammation. There may be atrophy of the parts involved, as Boldt has shown; on the other hand, clinical experience demonstrates, by the persistence of the morbid symptoms when once the appendages have been subject to inflammation, how little amenable to treatment is this affection, and how serious are the after-results. The chief danger in either acute or chronic salpingitis comes from the perpetual liability to sudden attacks of peri-salpingitis (pelvic peritonitis).

The least over-exertion or change of regimen may cause an increase in severity of all the symptoms, and a decided change for the worse in the condition of the patient. Lawson Tait believes that this is caused by the entrance of a few drops of muco-pus into the peritoneum. Whether this theory be true or not, we find a peripheric puffiness due to infiltration or acute œdema of the subperitoneal cellular tissue. As a rule, rest and care bring about resolution, but relapses are frequent, may occur at intervals of months or years, and be characterized by the rapid appearance and no less rapid disappearance of circumscribed inflammatory nodules in the culs-de-sac. The feeling imparted to the hand by these nodules has caused certain authorities, who did not sufficiently examine into the anatomical conditions present, to consider them inflamed ganglia, and the names peri-uterine adenitis and lymph-adenitis have incorrectly been given to this affection.<sup>40</sup> There are no ganglia in this situation, consequently no adenitis; yet the œdema is doubtless found around lym-



phatic vessels and constitutes a peri-lymphangitis. It is found just above the vaginal cul-de-sac, upon the sides of the cervix, in the exact spot where Poirier has found and described a sort of network of lymphatic vessels which go from the cervix to the iliac ganglia.

Sterility is not an invariable consequence of salpingitis, which may resolve without obliteration of the ampulla; but when an old salpingitis has closed both tubes, fecundation is impossible. This, no doubt, accounts in great measure for the sterility of prostitutes.

*Treatment.*—Whatever may have been said to the contrary, a laparotomy or even an exploratory incision is not justified for the mere relief of persistent pain in the vicinity of the appendages. After an era of surgical excesses, especially in foreign countries, where, according to Emmet,<sup>41</sup> "removal of the uterine appendages has been lightly undertaken by both competent and incompetent persons," we have at last reached a point where the fruitfulness of patients is not so readily sacrificed, and where we attempt to cure rather than to extirpate.<sup>42</sup>

The treatment of catarrhal tubo-ovaritis is identical with that of endometritis, as that of ascending pyelo-nephritis is similar to that of the cystitis which causes it. Absolute rest, mild aperients, careful antiseptics of the vagina, prolonged and hot vaginal irrigations are the first things to be prescribed. When necessary, bleeding, if not contra-indicated, may be produced by scarifying the cervix or by leeches applied to the iliac fossa, and will greatly relieve the pain. Small blisters followed by the application of one-sixth of a grain of the chlorhydrate of morphine to the denuded surface, cauterization of the iliac region, prolonged tepid baths, injections of laudanum, valerian, chloral, may all be used for the relief of pain. As I said above, we may hope to cure salpingitis along with the endometritis providing that the lesions do not have time to become permanent. Curetting the uterus and then injecting tincture of iodine, as described at length in the chapter on Endometritis, has often done me good service in curing an incipient salpingitis.<sup>43</sup> Trélat<sup>44</sup> has obtained excellent results by following curetting with injections of creosote and glycerin. The cures reported by Walton, Gottschalk, and Doléris<sup>45</sup> are doubtless due more to the antiseptic treatment of endometritis than to any problematical mechanical action, and the very indirect dilatation of the ostium uterinum.

Should curetting be done when salpingitis is accompanied by acute peri-salpingitis characterized by the painful nodules in the vaginal cul-de-sac? I think not, and that it is better to wait until rest and

antiphlogistic treatment have caused a disappearance of these nodules, which occurs very rapidly when they are not encysted tumors of the Fallopian tubes. A little delay will often help in settling the question of diagnosis. To extol forced dilatation and curetting as a cure for perimetritic exudations, as Walton, of Brussels, and Pouillet, of Lyons, have done, is to formulate a dangerous precept, since it presupposes that there can be no error of diagnosis. Undoubtedly curetting for endometritis may in many cases relieve or cure a serous perisalpingitis as well as the salpingitis; but in other cases it may result fatally by causing the rupture of a cyst where a pyo-salpinx exists but has not been suspected. In view of this danger, and of the fact that an exact diagnosis is often impossible, would it not be better to delay curetting until the acute manifestations have subsided and we can assure ourselves that they did not mask a collection of pus?

It is under the head of indirect treatment that we must consider the question of the value of *electricity* in some cases of salpingitis.<sup>46</sup>

I think the extent of its applicability has been overestimated. Encysted matter in the tubes can only be reached by puncture, which would be as dangerous with the negative pole as with a trocar. In hydro- or hemato-salpinx suppuration may be induced; in pyo-salpinx this incomplete opening may entail, not only a fistula, but septic accidents. Galvano-puncture through the vagina, if it does not penetrate into collections of pus, is very apt to produce adhesions which cause pain and complicate further operative procedures. Apart from the cases just mentioned, I see no reason why the application of the intra-uterine galvano-cautery may not cure catarrhal salpingitis by its good effects upon the endometritis. But I consider curetting with intra-uterine injections preferable on account of its greater simplicity and the greater certainty of its good results. In very nervous patients, continuous faradic currents carried into the uterus by means of the bipolar excitor may give relief. But we must proceed with great caution, and bear in mind the possible presence of pus; electrization of the uterine cavity has been known to cause the rupture of a pyo-salpinx.<sup>47</sup>

*Massage* has in the past few years been greatly praised as a method of treatment for inflammation of the uterus and appendages,<sup>48</sup> and like all new measures has aroused more enthusiasm than it deserves.<sup>49</sup> This method is by no means free from disadvantages. I think it should be used exclusively in cases of chronic salpingitis where there is no suspicion of the existence of encysted collections of

pus, for the cysts might easily be ruptured accidentally into the peritoneal cavity instead of being emptied through the ostium uterinum as the masseur desires. In acute inflammatory processes, massage does more harm than good. By friction of tissues which are friable and filled with blood, it may cause rupture and dangerous hemorrhages.<sup>50</sup> Yet I would advise the use of this method of treatment in the case of residues of inflammations long passed, adhesions and cicatricial contractions, which all cause pain, for the relief of which many a laparotomy has been too hastily undertaken.

Antiphlogistic massage should follow, in gynæcology, the same laws which general surgery have created for it, as, for example, in the treatment of arthritis.

If all therapeutic measures fail, after a sufficient delay we are justified in having recourse to the radical operation of oöphoro-salpingotomy.

We must not hesitate to perform it without delay when the severity of the symptoms leads us to suspect a purulent salpingitis which might rapidly threaten life. And although we should be a little more conservative in the case of chronic non-purulent tubo-ovaritis, yet the operation is not to be proscribed. These lesions, while not endangering life, render it unbearable by the almost incessant pain they cause, and the deterioration of the general health. At least six months' careful and patient treatment by the methods which I have already indicated should precede an ovariectomy for non-purulent salpingitis.

Removal of the appendages by abdominal incision, except in very exceptional cases, is a safe operation. It really includes two distinct procedures: 1st, rupture of peripheric adhesions and replacing the uterus, which is usually retroverted or retroflexed; 2d, removal of the tube and ovary as close as possible to the uterus.

Their removal by vaginal incision, praised by Gaillard Thomas, and more recently by Byford in America, which Picqué<sup>51</sup> has tried to introduce into France again, while suitable for special cases, seems to me to offer no advantages, but to present great difficulties if the slightest complication occur. (For a description of the operation, see pp. 319, 560, Vol. I., and p. 46, Vol. II.) The ovary must always be removed with the tube, even if it seem to be unaffected. Can we, in certain cases, limit ourselves to the first part of the operation, breaking down of the adhesions, liberation and replacement of the uterus and appendages? Hadra<sup>52</sup> was the first to observe that the morbid

symptoms, especially sharp abdominal pains, for the relief of which healthy ovaries have often been removed, may be relieved by merely destroying the adhesions, often filamentous, which bind together the various abdominal viscera. He therefore suggests that whenever a laparotomy is performed under these conditions, we should carefully examine the abdominal organs for adhesions, slipping the hand carefully between the loops of intestine, under the omentum, and above it. If the appendages are in a healthy condition, he contents himself with this performance; if they are diseased, he removes them.

Polk<sup>53</sup> goes farther than this. Having removed only one tube after going through the procedure just described, although the oviduct which was left in place showed evident signs of inflammation, he proposed the plan of simply expressing the muco-pus contained in the diseased tube, washing the peritoneum, and closing the abdomen, after having, if necessary, performed a hysteropexy to prevent a return of the retroflexion.

Mundé<sup>54</sup> theoretically approves of this treatment, and in addition to expressing the contents of the tubes proposes that a catheter be introduced into them and that they be washed from the abdominal end with a hot bichloride solution 1:5,000. F. Howitz<sup>55</sup> has also in some cases substituted the breaking down of adhesions for an ovariectomy. He reports a remarkable case where all the symptoms of chronic salpingitis were cured without a salpingotomy, although the right tube seemed to be inflamed and swollen. He lays much stress upon the pathological influence exercised by adhesions extending from the epiploön to the pubis. Many other authorities are beginning to show the same conservative tendency. J. L. Championnière<sup>56</sup> recently expressed himself in favor of these views at the surgical society. Terrillon<sup>57</sup> has performed the exploratory method once; Martin<sup>58</sup> did not stop with breaking down the adhesions, but opened the obliterated extremity of the tube and reconstructed the ampulla.

It is impossible as yet to give a definite opinion as to the value of these procedures. There is perhaps a danger of going from one extreme to the other, and, after having been too ready to operate, we may be in too great haste to try procedures of great ingenuity but of doubtful value. Yet the good results following simple hysteropexy after breaking down adhesions, in cases where salpingitis and perisalpingitis undoubtedly existed, plainly show that many tubes and ovaries have been needlessly sacrificed. The replacing of the uterus into position, the liberation of the uterus, and the antiseptic

cleansing of the pelvis, which necessarily attends this operation, will certainly tend to diminish the number of oöphoro-salpingotomies. We may probably reserve extirpation of the appendages for three classes of cases:

1. Ovaritis and salpingitis where there is every reason to suspect the presence of pus, and to fear the consequences.

2d. Painful sclero-cystic ovaritis.

3d. Chronic parenchymatous salpingitis and cystic (serous or hæmic) salpingitis, where, in spite of the lesions being apparently slight, menorrhagia, dysmenorrhœa, or nervous reflex phenomena call for an operation. Removal of inflamed appendages, which contain a small quantity only of mucus or muco-pus without the formation of a pouch or pyo-salpinx is not a severe operation. Conservatism is enjoined, less because of the gravity of the operation than because of the sterility which follows it.

At the end of the next chapter, I give the most recent statistical results upon the subject, in which, however, the operators have not made a careful distinction of the cases of salpingitis.

#### BIBLIOGRAPHY AND NOTES.

1. Dalché: De l'Ovarite. Thèse de Paris, 1885. Prochownick: Archiv für Gyn., Bd. xxix., Heft 2, 1887.
2. Postello: Medicinæ in Academia Cadoueni Professor. Acta Eruditorum Lipsiæ, vol. iii., p. 140, 1692.
3. Bernutz: Conférences Cliniques sur les Mal. des Femmes, Paris, 1888.
4. Trélat, Terrillon, Quénu: Bull. de la Soc. de Chirurgie, December, 1887.
5. J. L. Championnière: Ibidem.
6. Winckel: Lehrbuch der Frauenkrankheiten, Leipzig, 1886, 566.
7. Arthur Lewers: On the Frequency of Pathol. Conditions of the Fallopian Tubes. Transact. of the Obst. Soc., London, vol. xxix., 1887, p. 198. Discussed by Galabin, L. Tait.
8. Requin: Eléments de Pathol. Méd., 1846, xi., page 201. Nöggerath: Ueber latente und chronische Gonorrhœe beim weiblichen Geschlecht. Deutsche med. Wochens., 1887, No. 39.
9. Schmitt: Zur Kenntnis der Tubengonorrhœe. Archiv f. Gynäk., Bd. xxxv., Heft 1.
10. Westermarck: Centr. für Gynäk., No. 10, 1886. Orthmann: Berliner klin. Woch., No. 14, 1887. He found gonococci only in the pus, and not in the wall of the tube.
11. Gerhelm (Ueber Mischinfektion bei Gonorrhœe in Verhandl. der Phys.-med. Gesell., 3, Würzburg, 1888, Bd. xxi.) contends that the gonorrhœal affections of the internal genital organs are always of mixed origin, the gonococcus, as it were, opening the door to the entrance of other microbes. In point of fact, the gonococcus is developed only upon columnar epithelium (Bumm's experiments) and injections into the cellular tissue are innocuous (Rinecker's experiments). Gerhelm asserts

that other germs associated with the gonococcus have often been mistaken for it, in cases complicated by gonorrhœa, in especial a microbe discovered by Bumm which closely resembles it, a yellowish white diplococcus, or even the diplococcus aureus et albus.

12. Winter: Die Mikro-Organismen im Genitalcanal der gesunden Frau. Zeit. f. Geb. und Gyn., Bd. xiv., Heft 2, 1888.

13. Gyll Wylie: The Medical Record, January 24th, 1885.

14. Brouardel: De la Tuberculose des Organes Génitaux de la Femme. Thèse de Paris, 1865. Cayla: Bull. Société Anatomique, 1881, p. 350.

15. Verchère: Thèse de Paris, 1884. Derville: Thèse de Paris, 1889.

16. Lawson Tait: Traité des Maladies des Ovaires, French ed., p. 78.

17. Freund: Volkm. Samml. klin. Vortr., No. 325, 1889.

18. Lawson Tait: British Med. Journal, April 16th, 1887.

19. Alban Doran: Trans. of the Obst. Soc., London, November 3d, 1886.

20. Monproft: Salpingites et Ovarites. Thèse de Paris, 1888.

21. Ad. Zehman: Ueber die Actinom. des Bauchfells und der Baueingew. beim Menschen. Med. Jahrbücher der Ges. der Aerzte in Wien, 1883, p. 477, case 4.

22. Orthmann: Beiträge zur norm. Hist. und zur Path. der Tuben. Virchow's Archiv, Bd. cviii., Heft 1, April 4th, 1887. Cornil and Terrillon: Anat. et Phys. Pathol. de la Salpingite et de l'Ovarite. Archives de Physiologie, No. 8, November 15th, 1887.

23. Freund: Volkmann's Sammlung klin. Vortr., No. 323.

24. Lawson Tait: On the Unsatisfactory Results of Unilateral Removal of the Uterine Appendages. Birmingham Med. Review, 1887, p. 145. British Med. Jour., 1887, p. 1, 211.

25. Kaltenbach: Ueber Stenose der Tube mit consecutiver Muskelhypertrophie der Wand. Centr. f. Gyn., 1885, No. 43, p. 677. Schauta: Ueber Diagnose der Frühstadien chronischer Salpingitis. Archiv f. Gynäk., Band xxxiii., Heft 1. Sawinoff (Moscow): Ein Fall von Salpingitis chronica productiva vegetans. Arch. f. Gyn., Bd. xxxiv., Heft 2.

26. H. J. Boldt: Amer. Jour. of Obstet., Feb., 1888, p. 122. See especially his Fig. 3 (atrophy of the tube after interstitial inflammation) that I have reproduced, and his Fig. 5 (transformation of muscle into fibrous connective tissue).

27. Slavjansky: Die Entzündungen der Eierstöcke. Arch. f. Gyn., Bd. xiii.

28. Hegar and Kaltenbach: Operative Gynäk., 3d edit. Prochownick (Arch. f. Gyn., Bd. xxix., Heft 2, 1886) attributes a pathological significance to this condition only when there is proliferation of the stroma resulting from inflammation.

29. Olshausen: Loc. cit. Ziegler: Lehrbuch der allg. und spec. pathol. Anat., 4th edit., 1886. Leopold: Archiv f. Gyn., Bd. xxi., Figs. 19, 23, 24. Nagel: Archiv f. Gyn., Bd. xxxi., Heft 3.

30. Paul Petit: Ovarite et Kystes de l'Ovaire. Nouvelles Arch. d'Obst. et de Gyn., 1887. Note sur l'Evolution Normale et Pathologique du Follicle de de Graaf. Bull. Soc. Anat., July 11th, 1889.

31. Mary A. Dixon Jones shows a specimen in illustration of this point: Amer. Jour. of Obstet., vol. xxi., p. 164, February, 1888.

32. Palmer Dudley: New York Medical Journal, Aug. 11th and 18th, 1888.

33. Mary A. Dixon Jones: Removal of the Uterine Appendages. Amer. Jour. of Obst., xxi., p. 158, February, 1888. See the illustration Fig. 1, drawn from a specimen prepared by Heitzmann. The author compares hypertrophy of the ovary due to dilatation of the lymphatics with macroglossia due to the same cause.

34. The streptococcus has been found in the pus of more than one abscess. J. Veit: Obst. and Gyn. Soc. of Berlin, Dec. 18th, 1889. Centr. f. Gyn., 1890, p. 66.

35. Dalché: De l'Ovarite. For a study of the symp-

toms, see Ferrand, article on Ovaritis in the Dict. Encyclop. des Sciences Médicales.

36. L. Championnière: Bull. Soc. de Chirurgie, Dec., 1888.

37. Schultze: Zur Kenntniss von der Lage der Eingeweide im weiblichen Becken. Archiv f. Gyn., Bd. iii., p. 183.

38. Nöggerath: Amer. Jour. of Obstetrics, viii., p. 123.

39. Eugene Boeckel: Gazette Médicale de Strasbourg, 1861, p. 79. F. Rollin: de l'Hémorrhagie de l'Ovaire. Annales de Gyn., Nov., 1889, vol. xxii., p. 354.

40. Guéneau de Mussy: Clinique Médicale, vol. i., p. 474. Martineau: Leçons Cliniques sur les Maladies de l'Utérus, p. 779. Courty: Annales de Gynécologie, 1881, page 241. Q. S. Carreau: Medical Record, July 2d, 1881. Émile Tillot: De l'Adénite Peri-utérine Chronique en Petits Noyaux et de son Traitement Thermal, 1885. A. Martin: Path. und Therap. der Frauenkr., 1887, p. 404.

41. Emmet: Centr. f. Gyn., 1887, No. 23.

42. Henry C. Coe: Is Disease of the Uterine Appendages as Frequent as it has been represented to be? Amer. Jour. of Obst., June, 1886. Sara Post, W. Polk: New York Medical Journal, Sept. 24th, 1887, and Amer. Jour. of Obstet., xx., page 631. P. F. Mundé: Amer. Jour. of Obst., 1888, vol. xxi., p. 150.

43. Alex. Rizkallah: Étude Critique du Traitement des Salpingites, et, en Particulier, Valeur du Curettage de l'Utérus dans la Salpingite Catarrhale. Thèse de Paris, 1889.

44. Trélat: Bull. Soc. de Chirurgie, December 26th, 1888. Hélène Finkelstein: De l'Influence du Curettage de l'Utérus sur les Complications des Endométrites. Thèse de Paris, 1889. Indirect treatment of the tubal complications of endometritis seems to have been first described by Walton: Acad. Royale de Belgique, July 30th and December 30th, 1887, and January 28th, 1888. Drainage de la Cavité Utérine en cas d'Abscès Pelvien. Gand, 1888. Pouillet de Lyon (Lyon Médicale, February, March, 1888) formulated analogous opinions, but it seems to me that he carries them too far.

45. Doléris: Evacuation Artificielle des Collections Enkystées de la Trompe par la Dilatation Permanente et le Drainage Utérin. Comptes Rendus Soc. de Biologie, December 21st, 1888. The diagnosis of encysted matter in the cases reported seems to me of very doubtful correctness; it is probable that the examiner was misled by the acute peripheric nodules of oedema which often accompany salpingitis and which feel like a tumor. Doléris himself seems later to have recognized this fact and with great fairness writes, "I am not sure but that in some of the cases where dilatation and curetting of the uterus caused a disappearance of the tumors in question, we had to do with the cysts of secondary pelvic peritonitis." Quelques Points du Diagnostic Différentiel de l'Oôphoro-salpingite. Nouv. Arch. d'Obst. et de Gyn., Aug., 1889.

46. Apostoli: Bull. de Thérap., Sept. 30th, 1888. Union Médicale, 1889, pp. 330, 338, 358.

47. Kehr: Meeting of German Naturalists and Physicians, Heidelberg, Sept., 1889. Centr. f. Gyn., 1889, p. 736.

48. Seiffart: Die Massage in der Gyn., 1888. Alf. Resch: Thure Brandt's heilgymnastische Behandlung weiblich. Unterleibskrankheiten, 1888. Semianikow: Obst. and Gyn. Soc. of St. Petersburg, Sept. 22d, 1888. Centr. f. Gyn., 1889, No. 5.

49. Weissenberg (Centr. f. Gyn., 1889, No. 22) suggests that in case the operators' fingers be not long enough nor flexible enough to practise massage conveniently, they use a piece of wood shaped like the end of a speculum and covered with rubber to replace the fingers, which are introduced into the vagina as a point d'appui to the external manipulations.

50. Koplik (American Journal of Obstetrics, February, 1889) calls attention to

the dangers of hemorrhage, effusion of pus, and rupture of follicular cysts, by massage; he reports a case where hæmatoma was caused by one treatment only. Dührssen (Obst. and Gyn. Soc. of Berlin, May 10th, 1889 in *Centr. f. Gyn.*, 1889, No. 24) quotes the case of a woman who had been operated upon by Gusserow for a suppurating ovarian tumor with peritonitis. The tube was found to be filled with blood, and this was attributed as much to the massage to which the patient had shortly before been subjected, as to the peritonitis. The patient died.

51. Bonneau: *Valeur et Indication de l'Incision Vaginale Appliquée à l'Ablation de certaines Petites Tumeurs de l'Ovaire et de la Trompe*. Thèse de Paris, 1889.

52. B. E. Hadra (Austin, Texas): *Journal of the American Medical Association*, June 20th, 1885. The author repeats the greater part of his argument in a more recent article, *Remarks on Intra-peritoneal Adhesions* (*Amer. Journal of Obstet.*, Sept., 1887, p. 957) to prove priority over Polk.

53. W. M. Polk: *Amer. Journal of Obstetrics*, vol. xx., p. 30, June, 1887.

54. Mundé: *Ibidem*, vol. xxi., p. 150, February, 1888.

55. F. Howitz, of Copenhagen. *Hospitals Tidende*, 1889, Bd. vii., Nos. 2, 7, 28, reviewed in *Centr. f. Gyn.*, 1889, No. 31.

56. J. L. Championnière: *Bull. Soc. de Chirurgie*, Dec. 5th, 1888.

57. Terrillon: *Annales de Gynécol.*, 1889, p. 348.

58. A. Martin: *Ueber partielle Ovarien- und Tubenextirpation*. Volkmann's *Sammlung klin. Vorträge*, 1889, No. 343. W. A. Freund (Volkmann's *Sammlung klin. Vorträge*, No. 323) proposes a similar method.



## CHAPTER III.

### CYSTIC OÖPHORO-SALPINGITIS.

(*Pyo-salpinx, Hydro-salpinx, Hemato-salpinx.*)

AMONG the cystic dilatations of the Fallopian tubes, that due to accumulations of pus should have the first place. Pyo-salpinx often becomes transformed into serous or bloody cysts. When (probably from spontaneous destruction of the germs) the phlegmonous process comes to an end, an abscess in the tube may, like a cold abscess, become changed to a collection of serous matter by a clarification of the pus, the solid constituents of which are deposited upon the walls while the serum increases in amount. This seems to be the origin of the majority of cases of hydro-salpinx. The rupture of newly formed blood-vessels in the walls of the cavity of a chronic pyo-salpinx often fills it with blood.

*Pathological Anatomy.*—Pyo-salpinx, or purulent cyst of the Fallopian tube, is a sequel of purulent salpingitis, especially that caused by gonorrhœa or by septicæmia—the latter usually occurring post abortum.

As I have already remarked, Lawson Tait<sup>1</sup> and Freund<sup>2</sup> attach much importance to an incomplete development of the oviduct, which predisposes it to obliteration and cystic degeneration. The tube whose external extremity is closed by an agglutination and a species of intussusception of the fimbriæ, is dilated for about two-thirds of its extent externally; more rarely the whole length is dilated. As a usual thing the portion nearest the uterus remains of normal size for about half an inch or an inch, but is at the same time much hardened. The ampulla often adheres to the ovary which is more or less fused in with the cyst; very rarely we may find the ampulla intact and free and projecting beyond the collection of pus, which is limited by the obliteration of the tube nearer to the uterus. Adventitious membranes adhere to the tube and ovary, which they usually bind down to the cul-de-sac of Douglas. The uterus itself is consequently frequently displaced. The left tube is, as a usual thing, the larger.

filtrated with embryonic cells. The blood-vessels are everywhere seen to be dilated.

In pyo-salpinx the uterine end of the tube may be still slightly permeable. It is said that the walls are thickened in this variety, when there is free evacuation. In all probability they seem so, because they are not excessively distended. It has also been asserted that the hypertrophy of the muscular fibres would then cause an evacuation of the cavity; but this is improbable; evacuation is probably caused by an overflow.

Pyo-salpinx may coexist with uterine tumors, fibroid or cancerous.

Cold abscess of the tube, or tubercular pyo-salpinx, is recognized with difficulty when there is no similar lesion of the ovary or uterus. We may, however, find characteristic tubercular granulations upon



FIG. 12.—PYO-SALPINX. Section very slightly magnified. (Wyder.)

the neighboring peritoneum; as to the caseous masses found in the tube, they might be caused simply by inspissation of pus, and we know now that these apparent tubercles, to which so much importance was attached of old, are of small importance. The microscope alone can decide whether they are really tubercular, by showing the characteristic cellular features of a tuberculous follicle, with its zone of nucleated cells surrounding the giant cells, and showing, above all, the Koch bacillus. Hegar and Orthmann have met with the latter, but, like Neisser's gonococcus in gonorrhœa, it may be absent (because it has disappeared) without invalidating a diagnosis of a specific lesion. The ovary often forms an integral portion of the sac with which it is fused. In other cases, we find small abscesses scattered about in its substance, caused, no doubt, by suppuration of dropsical follicles. It may also contain a large cavity filled with pus.

grafted upon the symptoms of a chronic parenchymatous salpingitis.

(There is no doubt that the mucosa of the tubes is the seat of an exudation of blood during menstruation. There is then a physiological hemorrhage into the tubal cavity [A. Puech] as into the uterine cavity. After an ovariectomy, when the stump of the tube is fixed to the abdominal walls, either by means of a clamp or by extra-peritoneal ligature, it is not unusual to see an oozing of blood from the cut surface at the menstrual period.<sup>9</sup> This physiological hemorrhage, if not constant, is certainly frequent, and is probably easily induced by anything which increases the active or passive congestion of the genital apparatus. If the hemorrhage occurs when the extremities of the tube are free, the blood will probably pass into the uterus without causing any disturbance—the physiological condition. If very abundant, it may give rise to clots in the tube, with consequent indefinite morbid phenomena, until they are reabsorbed: if still more excessive, retro-uterine hæmatocele may result.)

2d. The second variety of hæmato-salpinx, the only one which possesses a real anatomical individuality, is especially characterized by the presence of a sac like that of pyo-salpinx. For the formation of the sac I think we must presuppose a tubal pregnancy arrested in its development by the death of the foetus, which is reabsorbed,<sup>10</sup> or a previous pyo-salpinx which has obliterated the uterine opening and thickened the walls at the same time that they became dilated. Sometimes there is a direct transformation from the pyo- to the hæmato-salpinx; again, there seems to be an intermediate condition of hydro-salpinx; it is in these latter cases that the fluid is the clearest and the walls the thinnest.\*

Inversely, it may happen that a secondary suppuration of the hæmato-salpinx occurs; the infection is, in this case, probably carried by the lymphatics rather than through the uterine cavity, with which, indeed, all direct connection is cut off. The size of these sacs rarely exceeds that of a pear; yet Lawson Tait reports a case where one reached above the umbilicus and contained several litres. It seems to me that there must have been a coexisting encysted intra-peritoneal hæmatocele which was bound to the hæmato-salpinx.

Hæmato-salpinx is often associated with fibromata; it is not to be

---

[\* I am indebted to Dr. Joseph Price, of Philadelphia, for the beautiful drawings of hæmato- and pyo-salpinx from which Plates I. and II. have been reproduced. B. H. W.]

\_\_\_\_\_



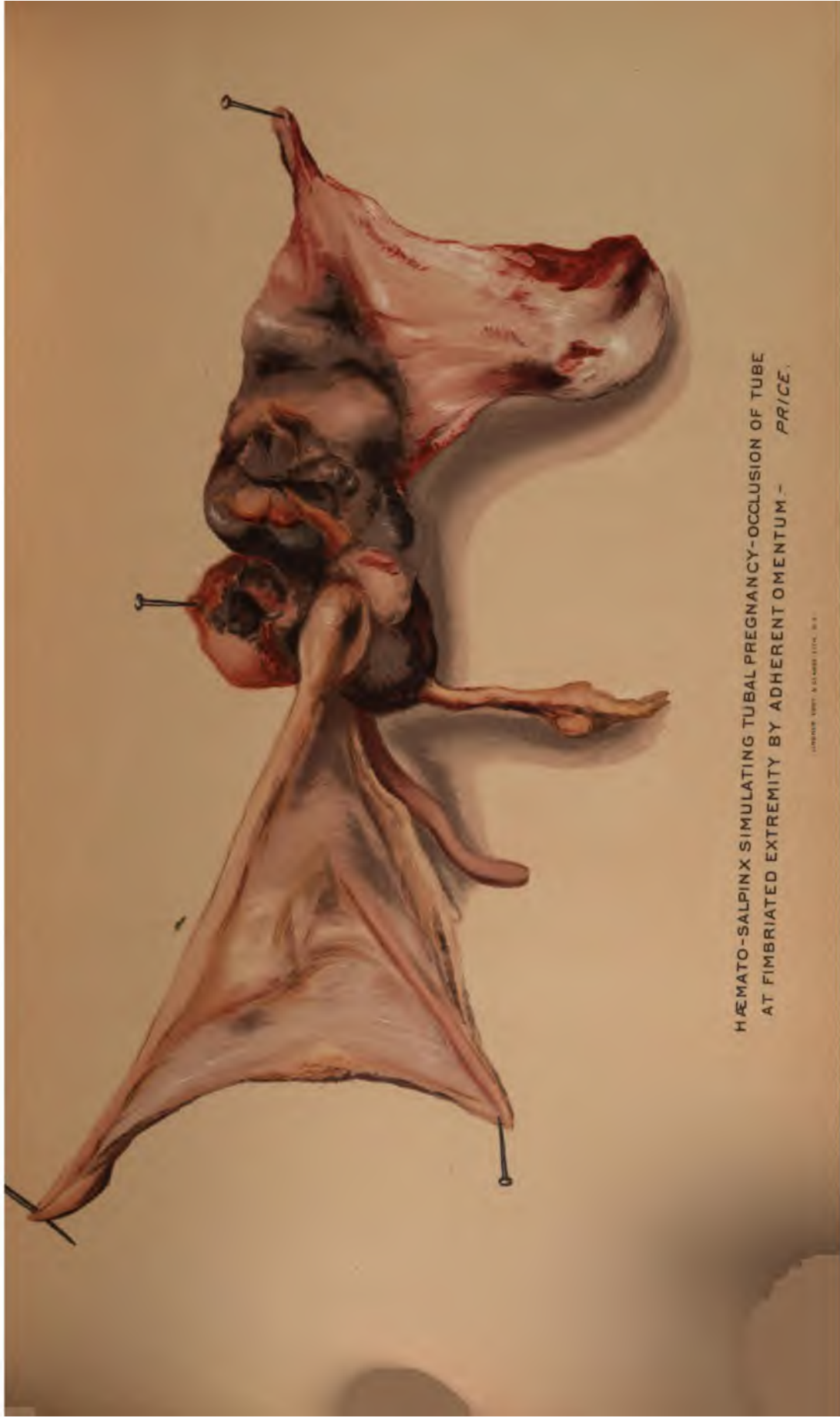

HÆMATO-SALPINX SIMULATING TUBAL PREGNANCY-OCCLUSION OF TUBE  
AT FIMBRIATED EXTREMITY BY ADHERENT OMENTUM - PRICE.

JOHN W. LIPPINCOTT & CO. PHILADELPHIA, U.S.A.





attributed to the pressure of these tumors upon the ostium uterinum, but rather to the hemorrhagic metro-salpingitis which accompanies the development of myomata.<sup>11</sup>

The sac of hæmato-salpinx is thin in some places and thick in others. Hypertrophy of the muscular fibres is met with, as in pyo-salpinx. The communication with the uterus may persist. As to the contents, there may be a syrupy, chocolate-colored blood (in cases

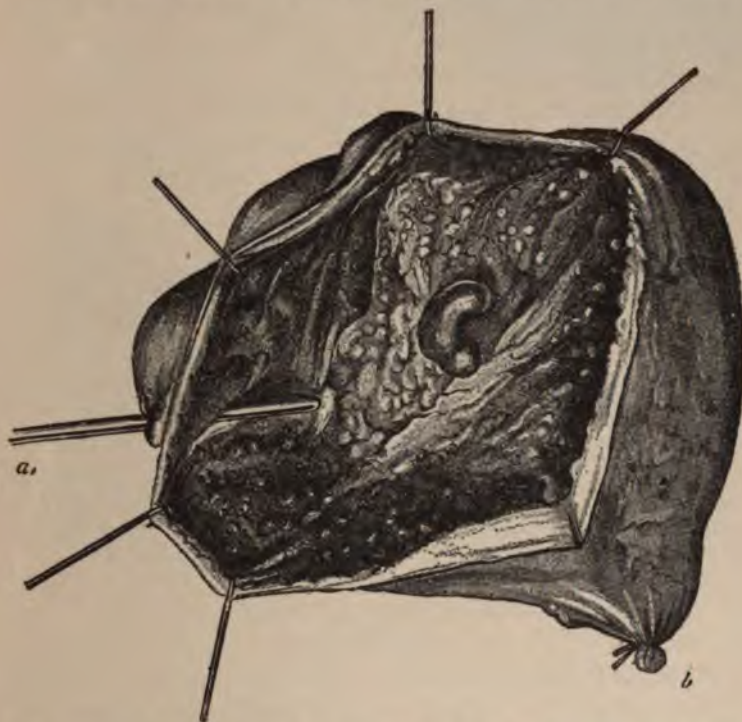

FIG. 13.—SUPPURATING HÆMATO-SALPINX. The pouch is opened, the mamillated inner surface is seen, and a small kidney-shaped body (clot or embryo?). A canula *a* is inserted in an opening which existed between the pouch and the rectum; *b*, ligature around the uterine extremity.

where the lesion is due to a retention of the menstrual flow from genital malformation) or, more often, a clearer liquid formed of a watery fluid and blood or of pus and blood. Clots may form in layers on the walls, or in little fibrous masses which are free<sup>12</sup> (Fig. 13). A microscopical examination of the sac shows an irritative process less severe than in pyo-salpinx. But there is an unusual abundance of the fusiform cells in the mucous membrane, which in some of the folds seem to rise perpendicularly from the deeper layer. The top of these folds has usually lost its epithelial coating; the intervals be-

tween them may contain a dense network of capillaries filled with blood, that can be traced almost to the surface of the mucous membrane. In places small parenchymatous hemorrhages hide the structure of the tissues (Fig. 14).

*Symptoms.*—It may seem singular, *à priori*, to attempt to give at the same time the clinical picture of collections of pus and of collections of serum and blood. If one had not verified the fact by actual observation, it would be difficult to believe that a patient might be carrying about in her abdomen two sacs filled with pus without exhibiting any serious phenomena or even seeming to suffer from their presence. Between the initial period of formation and the final period of inflammation of surrounding parts, and efforts at spontaneous evac-



FIG. 14.—HEMATO-SALPINX. Section slightly magnified. (Wyder.)

uation, pyo-salpinx passes through a torpid and latent phase, so to speak, during which the economy which is perfectly protected by the encysting of the septic fluid seems to acquire tolerance for its presence;<sup>13</sup> the rational symptoms then seem to be exactly similar to those of chronic salpingitis, and the physical signs are in nowise different from those of hydro- or hæmato-salpinx. We are thus justified in treating of the symptoms under one head, only adding a few special ones which characterize the acute stage of tubal abscess.

This clinical picture does not materially differ from the one which I drew for non-cystic salpingitis. There are the same pains and the same menstrual disorders (amenorrhœa, dysmenorrhœa, menorrhagia); the latter, however, may not occur, and menstruation be perfectly normal.<sup>14</sup> In hæmato-salpinx, Puech has sometimes noticed a constant dribbling of small quantities of blood instead of real menses; this is



while the cul-de-sac of the other side and Douglas' pouch are filled by an elastic or fluctuating globular mass which seems incorporated with the posterior surface of the uterus. This is one of the tubes, dilated to the shape of a retort, which has fallen into the cul-de-sac, uplifts the uterus, and presses down the rectum. It is usually purulent and non-movable; at first it is free, but gradually becomes so adherent to surrounding parts that it becomes transformed into a veritable pelvic abscess which cannot be enucleated.

*Diagnosis.*—Can we always distinguish pyo-salpinx from serous or hæmatic tubal cysts? I have already spoken of the extreme caution to be observed in this diagnosis, and of the tolerance acquired by the system for the presence of a sharply limited collection of pus.

Pyo-salpinx is to be suspected if the dilatation of the oviduct follow gonorrhœal or puerpero-gonorrhœal infection, and if the tumor be very closely adherent. If temporary or permanent purulent fistulæ are found, there is no room for doubt. There only remains the question of exact location to decide, and the possibility of a transformation into a pelvic abscess. In doubtful cases only abdominal section can give the answer.

Hydro-salpinx and pyo-salpinx are usually double, while hæmato-salpinx is unilateral.<sup>17</sup> It would be pertinent to inquire whether this be not due to the fact that it is caused by an arrested tubal pregnancy.

There may be a purulent mass upon one side and a fluid mass upon the other. If the tubal mass be of large size and there be no extensive adhesions, we probably have to do with a hydro-salpinx; pressure is less painful than in the case of a purulent cyst.

While the tumor is still movable, we may mistake it for a small ovarian cyst, and especially for an intra-ligamentous cyst. The latter, however, is more decidedly lateral, and is not usually separated from the uterus by the space corresponding to the pedicle of the tubal cyst.

The differential diagnosis from tubal pregnancy in the first four months is almost impossible to make with certainty. In the majority of cases where these foetal cysts have been extirpated, the operation had been undertaken for a supposed salpingitis. Hypertrophy of the uterus and expulsion of a decidual membrane are the only diagnostic symptoms. Menstruation may continue to be normal.

An inexperienced examiner is very apt to mistake large serous or bloody cysts for uterine fibromata, and it is indeed often very difficult at first to distinguish the one from the other. But the uterine







sound, carefully used, will show a great increase in the uterine cavity when there is a fibroid, and a normal cavity in the case of the tubal affection. Moreover, we may always perceive fluctuation in hydro- and hæmato-salpinx if they be of any size, or if the patient be anæsthetized: it is surprising how different the sensation imparted is from that felt before the anæsthetic was administered. Pyo-salpinx with adhesions projecting into the cul-de-sac of Douglas often give the sensation of a pasteboard vagina.

Is it permissible to make an exploratory puncture for the sake of clearing up a diagnosis? It seems to me a dangerous procedure, however far the tumor may be from the point of puncture; whether it be abdominal or vaginal. There is danger of wounding the intestines; especial danger of an effusion of septic fluid in the peritoneum, either primarily if in spite of aspiration the evacuation has not been thoroughly accomplished, or, secondarily, if the cyst is again filled and forces open the lips of the small wound. This exploration, which seems so trifling to the patient and her friends, is in reality much more serious than an incision under antiseptic conditions. Certainly the latter is not to be lightly undertaken; still, we should not forget that it constitutes one of the most valuable of surgical resources.<sup>1</sup>

The differential diagnosis between a large cyst of the tube, and fibro-cystic tumor of the uterus, is in some cases almost impossible; yet the increased size of the uterine cavity, as demonstrated by the use of the sound, will determine the question. In this case exploratory puncture would be especially dangerous.<sup>19</sup>

*Pelvic adenitis*, which is of rare occurrence and of obscure origin, may occasion errors of diagnosis. The rational symptoms to which it gives rise, and the tumor which it forms, resemble pyo-salpinx with adhesions. Tenier mentions an interesting case of this kind. L. Championnière and I have also seen similar ones.<sup>20</sup> Pregnancy complicated with a bilateral pyo-salpinx has been observed, and the peculiar condition caused was understood only after an exploratory laparotomy.<sup>21</sup>

Dolérís<sup>22</sup> mentions two interesting cases of adherent enterocele in Douglas' cul-de-sac, where the pain and the physical signs pointed to an inflammatory tumor of the appendages. The mass felt behind the uterus was formed of loops of intestines agglutinated together by false membranes. The tubes and ovaries were in an almost normal condition. These seem to be examples of pelvic peritonitis of intestinal origin, very seldom met with, and only possible to diagnose by laparotomy. Removal of the appendages gave no relief.

*Course, Duration, Termination, Prognosis.*—We may assert that these cysts of the tube constitute a definite disease, which is incurable except by extirpation. The patients become chronic invalids, in whom the least over-exertion brings on acute attacks of peri-salpingitis; so that the course of the disease is marked by constant relapses, just as in peri-uterine phlegmon and pelvic peritonitis. In fact, until recently tubal lesions were indiscriminately classified with the inflammatory processes of which they are the cause. The acute attacks in the case of non-purulent tumors are characterized by an exacerbation of the pain and the nervous symptoms and by a remittent type of fever. Tait attributes these repeated attacks to the exit of a few drops of irritating fluid through small openings in the tube.<sup>23</sup> However that may be, it is certain that there are constantly recurring attacks of peri-salpingitis, which may finally result in rupture. If this occur to a serous or a blood cyst, the result may be comparatively harmless<sup>24</sup> (as in the case of rupture of the ovary).

But if a pyo-salpinx opens and discharges into the peritoneal cavity, the most formidable results follow, of which the cause is often not recognized. The medico-legal adviser should be informed of the possibility of these sudden deaths which may carry off patients in apparently good health; in their unexpected severity these cases are comparable to the rupture of extra-uterine pregnancy. When the evacuation of pus is prevented by the obliteration of the uterine opening, and its formation still continues, the pus distends the cavity so enormously that it comes into contact with neighboring cavities, rectal or vaginal, and adheres to them; perforation follows, with evacuation of the pus. The opening tends to become permanent, and fistulæ are thus formed which usually communicate with the rectum, as the pyo-salpinx usually prolapses into the cul-de-sac of Douglas. More rarely the pus finds its way into the vagina or bladder. Shooting pains, tenesmus, and glairy diarrhoea (Nonat) precede the opening into the rectum; signs of cystitis announce the opening into the bladder. Recto-vesical communication may be established by a double perforation.

These fistulæ are usually intermittent. After a febrile stage and premonitory pains, the pus is suddenly evacuated. Instantaneous relief follows, the patient, who often seemed at the last gasp, comes to life again, and seems almost to be cured, until the advent of another sharp attack exhausts her again. These alternations of pain and relief may last for a long time without greatly impairing the general

health. In some cases the attacks assume a septicæmic character, the temperature rises to 106° F., violent chills, delirium, a pronounced alteration of the facies indicate the intensity of the infection. After a few of these attacks the patient is much enfeebled, and subject to an exhausting though slight hectic fever. Unconquerable anorexia is one of the most striking features of this morbid state; some patients cannot take the slightest nourishment; everything is rejected, and they finally die of inanition.

Another clinical type exists, in which the fistula, whether permanent or intermittent, causes scarcely any reaction, but brings about a gradual deterioration of the system.

The suppurating Fallopian tube may open laterally into the iliac fossa, giving rise to abscess in this region, or, in front, into the pre-vesical cellular tissue, causing a special form of suppuration in the cavity of Retzius. These lesions, which will be carefully considered in the following chapter, belong more to the category of pelvic abscesses than of circumscribed inflammations.

When a partial cure is spontaneously effected, the plastic residues which bind down and displace the uterus and its appendages are a constant source of pain, and continually menace a return of acute inflammation. Moreover, the tubes, even after the evacuation of their contents, are subject to an interstitial salpingitis, at first hypertrophic and finally atrophic, which causes persistence of the pain.

*Treatment.*—"Many diseases which are the despair of medical practice are easily cured by the help of surgery," wrote Louis<sup>25</sup> more than a century ago. These words were never more strikingly illustrated than in tubal affections. Only a few years ago women thus diseased were treated upon the expectant plan, and condemned to a perpetual state of invalidism or to a lingering and painful death. Now surgery affords an almost certain means of cure.

Can we in these cases employ the indirect treatment which I recommended in the case of non-cystic salpingitis? Many good authorities, Walton first, then Doléris, Gottschalk, etc.,<sup>26</sup> thought it well to expel the fluid in the tubal cavity by reopening the uterine orifice by curetting and dilating the uterus. If we remember the pathological anatomy of these lesions, the complete and permanent obliteration of the calibre of the tubes in the majority of cases, we shall see how illusory are the hopes of success in this direction. The relief and cure obtained after this treatment must certainly belong to serous peri-salpingitis, which has been mistaken for pyo-salpinx. It is



scarcely worth while even to mention the plan of evacuating the tubes by means of a catheter. There is danger in penetrating into a healthy tube,<sup>37</sup> and in the case of a diseased organ it would certainly be dangerous.

As soon as the diagnosis of a cyst of the tube is established, we must remove the diseased parts, choosing the best moment for the operation. If possible we should not operate during an acute attack. Yet if it be of so serious a character as to threaten general peritonitis, or if there be danger of rupture of the pyo-salpinx, the abdomen must be opened without delay, as it is the only way to save the patient.

The operation of oöphoro-salpingotomy under these conditions is far more difficult than when done for simple catarrhal salpingitis. The great number of adhesions and the danger of perforating a cavity full of fluid that may infect the peritoneal cavity, call for the utmost precautions. The incision is usually larger than is ordinarily the case for ovariectomies. We often find the omentum adhering to the pubis and covered with bullæ (acute œdema) which completely change its appearance. This is to be detached by the fingers covered with gauze compresses, and if it be much altered, resected, in small sections after a careful application of catgut ligatures. With the fingers we then find the fundus of the uterus, and follow its upper surface outward to the tubes and ovaries. As soon as we have found which tube is the more diseased, we try to pass our fingers around the tumor, detaching it, if it be adherent, and insinuating the finger between it and the adjacent organs. If the sac be very large, and its walls thin, we must avert all danger of rupturing it, by aspirating its contents with Potain's or Dieulafoy's apparatus, closing the small opening made by the needle with one or two forcipressure forceps. If the tumor be small, firm, and resistant, we would better carefully detach it without emptying it; this gives a better grasp to the fingers. When the tumor is freed, and is no longer fastened to the broad ligament except by the alae of the tube and ovary, we transfix this membranous pedicle by means of a blunt needle threaded with silk, and we tie it with a Lawson-Tait knot or, if the pedicle be too large for this, with two crossed threads, or a series of linked ligatures. If adhesions interfere with the first loosening of a cystic tube fixed to the cul-de-sac of Douglas, we may facilitate matters by cutting the tube between two ligatures at about half an inch from the uterus, which is a situation where the tube is usually but slightly affected and not at all dilated, and forms a real pedicle. We then detach the

adhesions from within outward instead of from without inward. I must call attention to the fact that there may be an adhesion of the tumor to the vermiform appendix. If the latter be mistaken for the pedicle, it might be a dangerous error.

The surface of the cut section of the tube should be cauterized with the thermo-cautery as an antiseptic precaution, for there is always a small hernia of diseased mucosa in the centre of the stump.

When much difficulty is experienced in isolating the adherent tube, there is a natural desire to enlarge the wound in order to be able to see as well as to feel. Lawson Tait, who has an unparalleled experience in operations, strongly condemns this procedure. He advises an absolute reliance upon the sense of touch, and decries a further complicating of the operation by the necessity of replacing the intestines and drawing together the often resistant lips of a lax abdominal wound. If, when we come to ligate the pedicle, we find that it is large, stretched, and inelastic, and is in danger of being torn by the traction necessary to bring it within reach of the instruments, or of being cut by the constricting threads, Lawson Tait recommends the following procedure to relax it somewhat: he slips his fingers along the broad ligament as far as its attachment to the pelvis, then by scratching with his nails he produces some small wounds of the serous fibres of the ligament. These scratches do not affect the blood-vessels, which escape because of their elasticity and mobility. The broad ligament is thus given more freedom of motion, and the pedicle can be more readily drawn to the wound, and tied without tearing or cutting it.<sup>23</sup>

The best method of arresting hemorrhages during these operations is by compression. I accomplish it exclusively by means of the gauze compresses. The operation is suspended for a moment, and with both hands we press firmly down upon the mass of compresses which fills in the wound. Hemorrhage caused by detaching a tumor fixed in the cul-de-sac of Douglas can readily be stopped by this means. That due to a tear of the edges of the uterus may persist; but a row of catgut stitches will control it. Irrigation with hot water, or the application of the thermo-cautery may be tried when necessary. Only in case of absolute necessity should we have recourse to hæmodynamic tamponade of the peritoneal cavity with iodoform gauze, or even to permanent forcipressure, which is the *ultima ratio*. In the latter case, capillary drainage should be employed by covering the forceps with pieces of iodoform gauze. Some surgeons have even had to re-

sort to hysterectomy to obtain hæmostasis in cases where the hemorrhage was caused by uterine adhesions.

If there has been an effusion of pus or of irritating fluid into the abdomen, the cavity should be washed out, and if the manœuvres have been very painful, and there is any reason to fear much oozing from extensive lacerations, drainage or antiseptic tamponade of the peritoneal cavity should be resorted to (pp. 22, 69, 74, Vol. I.). I make it a rule to observe this last precaution whenever there is a fistula; the latter usually closes soon after the operation, without infecting the peritoneum. If there should be delay in the closure, the tamponade will sufficiently protect the serous cavity.<sup>29</sup>

Shall we, as a matter of routine, remove both tubes, even when only one is diseased, because of predisposition to disease on the part of the other? This seems to be a needless sacrifice of the possible fruitfulness of the patient, and it would be better to let her run the chance of a second operation. Few surgeons are as radical upon this point as Tait. Surgery of the tubes, having passed through a period of absolute temerity, would seem to be entering upon one of conservatism. I have already noted (p. 23) the practice of some operators who content themselves with breaking down the adhesions, and treating the pelvic cavity antiseptically in cases where a laparotomy has shown only a small amount of disease of the appendages. Martin<sup>30</sup> has at times simply opened the ampulla by pushing apart the agglutinated fimbriæ. In some cases of hydro-salpinx he went farther, and resected a portion of the sac, and sutured the internal to the external wall in such a way as to make a permanent opening, an artificial ampulla which made fecundation possible. Skutsch<sup>31</sup> reports an operation of this nature, to which he proposes giving the name of salpingostomy. Instead of extirpating the tube, which is transformed into a serous cyst, he ascertains the nature of the contents by aspiratory puncture, opens the abdominal extremity, excises an oval piece about half an inch wide, and by means of silk sutures unites the mucous and serous membranes around the opening. The permeability of the tube is ascertained by passing a sound through it. Skutsch wonders whether in such cases it would not be better to suture the new ampulla to the ovary.

Assuredly, if such an operation offered a real chance of curing sterility, it might be worth while to resort to it, although it is longer, more difficult, and even more dangerous than salpingotomy. But it is doubtful whether this happy result could be obtained, for we must



Unfortunately but few of the published records are careful to make these distinctions; still we are able to assert, from what we know, that the operation is usually beneficial. In the case of pyo-salpinx it is serious, but becomes of great gravity only when the suppurative process has invaded the cellular tissue and peritoneum. The presence of a pus fistula, even where the abscess is sharply limited and can be enucleated, is sufficient in itself to greatly impair the prognosis. The general condition of the patient, too, calls for careful consideration; oftentimes exhaustion is so great that an operation performed *in extremis* has small chance of succeeding. Yet we have seen cases that might be called absolute resurrections, and no surgeon has a right to refuse to give a patient this last chance of life.

I will quote a few of the most recently reported cases.

Meinert<sup>33</sup> has had 13 cures out of 14 operations. [Mundé<sup>34</sup> in 81 consecutive operations had no death.] Out of 41 cases Imlach<sup>35</sup> had 3 deaths. Lawson Tait,<sup>36</sup> out of 63, 1 death. Orthmann reports 21 cases with 2 deaths.<sup>37</sup> Schlesinger<sup>38</sup> has gathered together the reports of 274 laparatomies for tubal inflammations, and estimates the fatal results at 8.76%. A. Martin<sup>39</sup> reports 72 cases with 12 deaths. Westermarck<sup>40</sup> removed the tubes 10 times with 1 death; he estimates that out of 498 cases performed by 8 operators there were 41 deaths (8%). Skene Keith<sup>41</sup> performed 23 operations in six months without one failure.

This series of operations includes lesions of various grades of severity. The most brilliant record of operations relating to pyo-salpinx alone belongs to Gusserow,<sup>42</sup> 29 cures out of 30 cases.

In France, removal of inflamed tubes has frequently been done of late years. Terrillon<sup>43</sup> reports 6 cures out of 6 salpingotomies for catarrhal salpingitis. In one of them the operation was unilateral.

In cases of cystic salpingitis, Terrillon had the following results: 2 hydro-salpinx, cured; 5 hæmato-salpinx, cured; 14 cases of removal for pyo-salpinx with 13 cures. (Five of the cases, when there were more or less adhesions, were treated by incision and suture to the abdominal walls; a cure followed, but, in two cases, only after the persistence of fistulæ for several months.)

In a recent discussion before the Surgical Society, many smaller series of cases were reported.<sup>44</sup> Routier, out of 13 cases of pyo-salpinx, had 3 deaths; 1 operation for hydro-salpinx, 1 death. In this last case the adhesions were so extensive as almost to prevent the comple-

YSAI 111 1111

tion of the operation. Terrier had 3 cures out of 4 operations for pyo-salpinx; and 1 hæmato-salpinx, with cure. Quénu had 4 successful results out of 4 salpingotomies for tubal inflammations, of which 3 were suppurative. J. L. Championnière<sup>45</sup> gives the following report: 65 removals of the appendages and 10 liberations of adhesions with 1 death only. It is to be regretted that in so important a series of operations the lesions should not have been more carefully classified, permitting of a more exact appreciation of the gravity of each, and the surgical value of the operative results obtained.

In conclusion, the mortality is low in the case of catarrhal salpingitis, but increases where we have to do with pyo-salpinx or even with hydro- or hemato-salpinx, in which the presence of adhesions greatly complicates matters. Even then, however, fatal results are relatively infrequent and quite out of proportion to the exceeding danger of the expectant plan of treatment.

## BIBLIOGRAPHY AND NOTES.

1. Lawson Tait : *Traité des Maladies des Ovaires*, French trans., Paris, 1886, p. 78.
2. Freund : *Sammlung klin. Vort.*, 1888, No. 323.
3. Dagron : *Bull. Soc. Anatom.*, 1888, p. 26 (with illustration), operation by L. Championnière. The tumor was shaped like a bagpipe, or the stomach, and contained approximately 1,200 grammes ( $3\frac{3}{4}$ ) of pus. It is also shown in the *Bull. de la Soc. de Chir.*, Jan. 18th, 1888.
4. J. W. Elliot : *Boston Med. and Surg. Jour.*, April 21st, 1887.
5. J. W. Elliot : A Case of Chronic Salpingitis ; Tubo-Ovarian Cyst Acutely Inflamed ; Hemorrhage into the Cyst. *Amer. Jour. of Obstet.*, vol. xxiv., p. 141, February, 1887 (with illustrations).
6. Nearly two centuries ago Abraham Cyprianus in a letter relating the history of a human fœtus of 21 months, Amsterdam, 1707, p. 22, shows a good illustration of hydro-salpinx. This lesion was found upon the cadaver of a woman in whom sterility followed a complicated labor. According to Greig Smith (*Abdominal Surgery*, p. 157, foot-note), an analogous illustration is found in Dekker's *Exercitationes Practicæ*, Leyden, 1695.
7. Froriep : *Beob. einer Sackwassersucht der Fallop. Tromp.* *Medic. Zeits. d. Ver. f. Heilk.*, 1834, No. 1.
8. Beraud was one of the first to make an anatomical study of hæmato-salpinx. Becquerel : *Traité Clinique des Maladies de l'Utérus*, 1850, vol. ii., 280.
9. Spencer Wells : *Diagnostic et Traitement des Tumeurs Abdominales*, French trans., 1886, p. 168. Poncet : *Thèse de Paris*, 1878, p. 28. Prewit : *Amer. Jour. of Medical Sciences*, April, 1876. Lawson Tait : *British Medical Journal*, 1878, p. 933. Migrew : *Amer. Jour. of Obstet.*, Sept., 1884, p. 912.
10. Martin (*Centr. f. Gyn.*, 1889, No. 40) exhibited in the 62d Meeting of German Naturalists and Physicians, Heidelberg, a specimen of hæmato-salpinx, in which, though all other traces of a fœtus were absent, he had been able to discover chori-

onic villi. These should always be carefully sought, before giving an opinion upon the nature of the tubal sac.

11. Von Campe : *Verhandl. der. Berl. Gesell. f. Geb. und Gyn.*, 1883. Wyder : *Archiv f. Gyn.*, vol. xii., p. 35.

12. Riskallah : *Paris Thesis*, 1889, Obs. 5.

13. Lawson Tait (*British Med. Journal*, June 4th, 1887) tells of an operation performed upon the wife of a professional brother. He removed a bilateral pyo-salpinx which was upon the very point of rupture, and which would probably have killed the patient within the week, although she had been conscious of no suffering, and her husband was with great difficulty persuaded to allow the operation.

14. L. Championnière : *Bull. de la Soc. de Chir.*, Jan. 18th and Feb. 8th, 1888.

15. Becquerel (*Traité Clinique des Maladies de l'Utérus*, 1859, vol. ii., p. 279) reports three such cases among the old women at the Salpêtrière.

16. Hausmann (quoted by Guemez, *Thèse de Paris*, 1887, p. 64) has published the report of such an occurrence in a young girl, for a hæmato-salpinx observed by Frankenhäuser. Routier reported a case of pyo-salpinx which seemed to be evacuated by pressure. *Bull. Soc. de Chirurg.*, Oct. 12th, 1887.

17. C. Hennig : *Die Krankheiten der Eileiter*, Stuttgart, 1876.

18. Lawson Tait, in a meeting at the Jefferson Medical College, September 15th, 1884, said : "Experience has taught me that it is a surgical crime to permit a patient to go to her grave without an operation if it hold out any hope of relief." L. Tait makes a small incision,  $1\frac{1}{2}$  to 2 inches and sufficiently large for the introduction of one or two fingers; the exploration is to be made entirely by touch and not by sight. Gaillard Thomas (*Medical News*, Philadelphia, Dec., 1886), in an article entitled, *Laparatomy as a Means of Diagnosis*, expresses the same idea as Lawson Tait. He would have one write upon the walls of every hospital where laparatomies are performed, this aphorism, "When any doubt exists as to the diagnosis of an abdominal neoplasm causing serious trouble, or to an obscure morbid condition of the abdominal cavity threatening life, give the patient the benefit of an exploratory incision." See also on this subject, Joseph Price: *Obstetric Soc. of Phila.*, April, 1887, in *American Journal of Obstetrics*, xx., p. 749.

19. Schröder : *Die Krankheiten der weibl. Geschlechtsorg.*, 1886, p. 243.

20. S. Pozzi : *Bull. de la Soc. de Chirurg.*, April 14th, 1886, p. 300. Terrier, L. Championnière : *Ibidem*, June 26th, 1889.

21. Sacré : *Soc. Obstet. et Gyn. de Bruxelles*, July 21st, 1889. *Centr. f. Gyn.*, 1889, No. 39. Porro's operation. Recovery.

22. Doléris : *Quelques Points de Diagnostic Differ. de l'Oôphoro-Salpingite*. *Nouv. Arch. d'Obst. et de Gyn.*, August, 1889.

23. Lawson Tait : *Traité des Maladies des Ovaires*, French trans. by Olivier, 1886, pp. 92, 150.

24. There has, however, been reported a case of death from rupture of hydro-salpinx, following dilatation of the cervix and artificial prolapse of the uterus. A. Mermann : *Centr. f. Gyn.*, 1881, p. 513.

25. Louis : *Mémoires de l'Académie Royale de Chirurgie*, 1784, vol. xiv., p. 138.

26. Walton : *Contribution à l'Étude de la Pelvi-péritonite, son Traitement par la Dilatation Forcée et le Curettage de l'Utérus*. *Mémoire Présenté à l'Académie Roy. de Méd. de Belgique*, le 30 Juillet, 1887, et *Publié dans les Mémoires Couronnés*, tome viii., 1888. *Du Drainage de la Cavité Utérine en cas d'Abscès Pelvien*. *Annales et Bull. de la Soc. de Méd. de Gand*, 1888, p. 102. Walton basis his therapeutical propositions upon a rather doubtful experiment made with a hollow rubber ball which he dilates by means of a Gariel pessary. The application which he makes of it to pathological conditions is indefensible. Doléris (*Comptes Rendus de la Soc. de Biologie*, December 21st, 1888) repeats the preceding ideas. In a more



detailed article (*Journal de Médecine de Paris*, 1889, Nos. 7 and 9) he reports some experiments made upon the cadaver and upon pathological specimens which are little calculated to carry conviction as to the merits of the procedure. Gottschalk: *Zur Behandlung der Pyosalpinx*. *Deutsche Medicinal-Zeitung*, 1889, No. 30.

27. A. Martin: *Arch. f. Gyn.*, 1884, p. 305.

28. Greig Smith: *Abdominal Surgery*, London, 1887, p. 170.

29. S. Pozzi, Lostalot-Bachoué, and Baudron: *Clinical Observations of a Series of Thirty Laparatomies*. *Annales de Gynécol.*, May, 1890.

30. A. Martin: *Ueber partielle Ovarien- und Tubenextirpation*. *Volkmann's klin. Vorträge*, No. 343, 1889.

31. Skutsch: *Beiträge z. operat. Therap. der Tubenerkrankungen*. 3d Congress of German Gyn., Freiburg, 1889. *Centr. f. Gyn.*, 1889, No. 32.

32. Steel: *Liverpool Med. Journal*, 1886. Coe: *American Journal of Obstet.*, 1886, p. 561.

33. Meinert: *Centr. f. Gyn.*, 1886, No. 45.

34. Mundé: *A Year's Work in Laparatomy*. *Amer. Journal of Obstet.*, xxi., p. 33, reports 14 cases with 1 death. He gives the details of 3 cases: 1 pyo-salpinx (drainage; cure); 1 hæmato-salpinx (washing; cure); 1 hæmatoma of both ovaries which burst during the operation (washing, drainage; cure). [In a personal communication to the Editor on Nov. 11th, 1891, Mundé reported 129 consecutive laparatomies for ovarian tumor, salpingo-oöphoritis, and pyo-salpinx, with 3 deaths; 1 in a case of intra-ligamentous abscess, and 2 of intra-ligamentous cysts. In this series there were 81 consecutive operations without a death.]

35. Inlach: *Liverpool Med. Surg. Jour.*, quoted in *Lancet*, Oct. 30th, 1886. Two patients upon whom he had performed unilateral removal of the tube, subsequently became pregnant and were safely delivered.

36. Lawson Tait: *British Med. Jour.*, April 16th, 1887. A recent report bringing his laparatomies up to 2,000 gives 263 removals of inflamed appendages with 9 deaths. *Bulletin Médical*, Nov. 7th, 1889.

37. Orthmann: *Virchow's Archiv*, Heft 1, 1887.

38. Schlesinger: *Dissert. Inaug.*, St. Petersburg. Reviewed in *Centr. f. Gyn.*, 1889, p. 350.

39. A. Martin: *Zeitschr. f. Geb. und Gyn.*, 1886, Bd. xxix., p. 329.

40. Westernmark: *Nordisk Med. Arkiv*, Stockholm, 1887, Bd. xix., No. 29.

41. Skene Keith: *Edinb. Med. Jour.*, 1887, p. 811, 883.

42. Gusserow: *Arch. f. Gyn.*, Bd. xxxii., Heft 2.

43. Terrillon: *Salpingo-ovarite Traitée par la Laparotomie*. *Annales de Gyn.*, May, June, August, 1889.

44. Routier, Terrier, Quénu. *Bull. de la Soc. de Chir.*, Nov. and Dec., 1888.

45. J. L. Championnière: *Ovarite, Salpingite, Adhérences, etc.* *Jour. de Méd. et de Chir. Prat.*, August, 1889.

## CHAPTER IV.

### PERIMETRO-SALPINGITIS.

(*Peri-uterine Inflammation, Perimetritis, Parametritis, Pelvic Peritonitis, Phlegmon of the Broad Ligaments, Adeno-lymphitis, Juxta-pubic Adeno-phlegmon, Pelvic Abscess, Pelvic Cellulitis.*)

THE confusion which has long existed in the classification and complete understanding of diffuse inflammations of the pelvis still prevails to a certain extent. Yet, thanks to the better knowledge of tubal inflammations acquired by a more enlightened study of clinical facts, aided by careful observations of conditions revealed by operations, we are beginning to obtain more exact information, which at the same time greatly simplifies the subject. This is our present status: though the starting-point of inflammatory processes is often in the uterus (Bernutz and Góupil), yet it is more frequently from a salpingitis that we get inflammations in the neighborhood of the uterus, the broad ligament, cul-de-sac of Douglas, and pelvic cellular tissue. It is, therefore, essential to include the tube in denominating the disease, and to unite all these lesions under the generic name of perimetro-salpingitis.

The invasion occurs with greatly varying clinical characteristics as to progress and intensity, according to the etiology. This naturally produces a series of distinct clinical types, although pathology includes them under one head.

*Historical Sketch.*—The more intense inflammations were the first to be observed, and the first described are the severe and rapidly suppurating forms following localized puerperal septicæmia. The works of Grisolle and Bourdon<sup>1</sup> mark this first stage;<sup>2</sup> phlegmon of the broad ligament was still confused with abscess of the iliac fossa of totally different origin.

Nonat, Valleix, and their pupils<sup>3</sup> advanced the clinical knowledge of peri-uterine inflammations by describing the more sharply limited collections of pus which are found posterior to and upon the sides of

the uterus; they considered them to be situated in the cellular tissue which they thought existed not only between the folds of the broad ligament, but around the supra-vaginal portion of the cervix, especially posteriorly, like a ring with its bezel directed toward the cul-de-sac of Douglas, to use a simile of Gallard.

Interminable discussions, more theoretical than practical in their nature, followed the promulgation of these views. At the same moment, almost, another interpretation of the same facts was given by Bernutz and Goupil,<sup>4</sup> in a remarkable description of the clinical phenomena which we now attribute to circumscribed or diffuse inflammation of the tubes, but which they thought due, without exception, to pelvic peritonitis. A few eclectic authorities, as Matthews Duncan and Simpson,<sup>5</sup> admit the two preceding views of the origin of the inflammation; Duncan invented the terms *perimetritis* and *parametritis* to distinguish inflammation of the peritoneum from that of the cellular tissue surrounding the uterus. A new interpretation of an analogous if not identical series of events came to add to the perplexity of nosologists.

The part played by the lymphatics in peri-uterine inflammations following labor had been dimly apprehended by many authorities. J. L. Championnière,<sup>6</sup> especially, attributed great importance to them, and thought that their influence extended outside the puerperal state, even to an empty uterus. Alphonse Guérin<sup>7</sup> believed that he had discovered a new clinical type, and a different localization of the inflammation around the uterus; he describes it under the name of *juxta-pubic adeno-phlegmon*. The origin would seem to be in a retro-pubic or obturator lymphatic ganglion and in the afferent vessels below the peritoneum and around the uterus. According to Guérin, whenever phlegmon of the broad ligament spreads into the cellular tissue of the abdominal walls, we have to do with a *juxta-pubic adeno-phlegmon*. Moreover, Guérin, Championnière, Guéneau de Mussy, Siredey, and Martineau considered that *adeno-lymphitis* satisfactorily explained the more circumscribed peri- and parametric inflammations.

From that moment the "lymphatic interpretation" carried all before it, and no active part was left to the cellular tissue or to the peritoneum. According to this theory, as in all the preceding ones, the inflammation started from the mucous membrane, and the initial endometritis claimed the full attention of the clinician.<sup>8</sup> At the very outset of these contradictory debates, which divided the gynæcological world, a theory was timidly put forward, but, because of insufficient

demonstration, did not receive the attention it deserved. Aran,<sup>9</sup> who was the first to clearly perceive the extreme importance of the part taken by the ovaries and tubes in uterine pathology, may be said to have anticipated his generation by attributing pelvic peritonitis to inflammation of the uterine appendages. He clearly showed that these are the foci around which gather pus and false membranes. Isolated<sup>10</sup> observations by other writers which demonstrate the truth of this proposition were published, but attracted no attention. At the present time, the tendency is to return to Aran's views, but in my opinion, there is not enough emphasis laid upon this theory as the only possible solution of all peri-uterine inflammations. The more recent writers<sup>11</sup> still give a separate description of parametritis and perimetritis, to which they sometimes add adeno-lymphitis, with the result that the bewildered reader can scarcely follow the subtleties of diagnosis. For my part, I frankly acknowledge that I believe in Aran's theory. The facts which I have personally observed have shown me that nearly all peri- and parametric inflammations are merely forms of salpingitis and perisalpingitis.<sup>12</sup> The lymphatics certainly have an important part to play, but even this is subordinated to the previous inflammation of the uterine mucous membrane and its extension into the oviduct. Now, the primary phenomenon is always the one whose name should be given to the disease.

I will describe in succession the various anatomical forms that may be assumed by inflammation about the uterus and its appendages, beginning with the mildest. These clinical types are: 1. Serous perimetro-salpingitis. 2. Pelvic abscess. 3. Phlegmon of the broad ligament. 4. Diffuse pelvic cellulitis.

*Pathological Anatomy.*—1. *Serous Perimetro-salpingitis.*—This lesion cannot be seen at autopsies, but may be observed during the course of certain operations. For my own part, I have twice found an œdematous infiltration of the folds of the broad ligament about a tube which was affected with purulent salpingitis. Before laparotomy, by bimanual palpation this infiltration gave the sensation of a rather large tumor, which might have been mistaken for a tumor of the tube itself. Lymphangitis surely has something to do with this acute œdema giving rise to inflammatory nodules. The proof of this fact is seen in the engorgement often produced in the inguinal glands communicating with the lymphatics of the surface of the uterus by a small vessel which accompanies the round ligament (Fig. 2).

These hard œdemas may doubtless invade the loose cellular tissue

surrounding the oviduct, under the influence of an acute attack of salpingitis. Neither is it impossible that an effusion of muco-pus or of blood may from time to time come from the inflamed mucous membrane and irritate the cul-de-sac of Douglas or the frequently prolapsed appendages (L. Tait). Whatever the source, there is no contesting the fact of an intermittent inflammatory œdema around the diseased tubes. Direct observation has demonstrated it, and the law of induction permits us to suppose it present, in those cases where voluminous masses appear and disappear in the course of a few days upon the sides of the uterus—a process witnessed by all clinicians. In

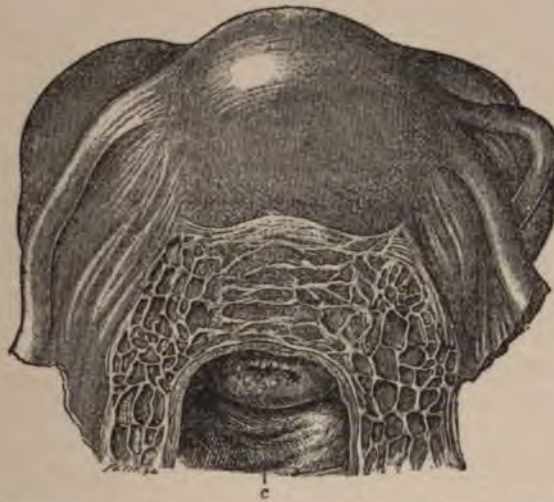

FIG. 15.—SEROUS PERIMETRO-SALPINGITIS (Inflammatory œdema). c, Cervix seen through opening in the vaginal wall.

the same way dental caries may cause a large swelling of the cheek which disappears without a trace at the end of forty-eight hours.<sup>13</sup>

To this inflammatory œdema of the subperitoneal connective tissue, which may anatomically be compared to the experimental œdema produced by Ranvier's process, is often added a secretion of serous fluid between the adventitious membranes around the appendages, and especially in the pouch of Douglas, forming serous collections of fluid. Capillary punctures performed as a therapeutic measure have demonstrated their existence and proved their frequency. They have, moreover, been found during some laparatomies. A. Doran<sup>14</sup> has published the report of a curious case where such a collection of fluid was, after opening the abdomen, mistaken for a sarcoma of the ovary,

which they did not dare remove: the rapid disappearance of the tumor left no doubt as to its nature.

This is the first degree of peri-uterine inflammation: in the great majority of cases, it corresponds to a well-defined clinical type, that of ephemeral acute attacks during the course of inflammation of the appendages. To it also may be ascribed the circumscribed and masked parametritis which has been supposed to cause the relaxation or retraction of the uterine ligaments (Schultze).

*Suppurative Perimetro-Salpingitis* is met with clinically under two very different types. One of them corresponds to the later stages of pelvic peritonitis, as salpingitis and pyo-salpinx correspond to the early stages: that is pelvic abscess. The other, phlegmon of the broad ligaments, is characterized by a special mode of extension of the suppurative process, determined by certain etiological circumstances.

*Pelvic Abscess.*—This expression must not be misinterpreted as has been the case even recently. Voluminous pyo-salpinx, forming large purulent cavities adhering by a large portion of their surface to the pelvis, have long been taken for encysted collections of pelvic peritonitis or for abscesses beneath the peritoneal folds, and have erroneously been called pelvic abscesses. Their real origin is difficult to demonstrate, as it demands a tearing apart of the tubal sac, which the earlier operators, in search of pus in the abdomen, would not have dared undertake, even had they supposed it feasible. Upon opening the abdomen, if you find a pouch as large or larger than both fists, circumscribed by adhesions upon every side, seeming to be joined posteriorly to the cul-de-sac of Douglas, which it fills, adherent laterally to the pelvis and superiorly to the epiploön or even to the intestine, it is very natural to suppose that an abscess has formed either in the subperitoneal tissue (parametritis), or in the peritoneum, shut in by adventitious membranes (pelvic peritonitis); yet in the majority of cases we have to do with a purulent tubal cyst, free in the beginning and afterward rendered immovable. This may be demonstrated by boldly tearing apart the walls of the cyst (first emptying it by aspiration). When this oftentimes laborious work is finished, we frequently find a cyst with an internal pedicle inserted upon the horn of the uterus, and we recognize it as a dilated tube.

The greater number of so-called pelvic abscesses treated by laparotomy and incision, without any attempt at total extirpation, by Tait, Hegar, Terrillon, etc., a few years ago, were nothing but adherent pyo-salpinx, which should really be entirely removed.<sup>15</sup> Their clinical

one attempts to remove an abscess sac which is adherent to the uterus, as the latter then tears easily.

Indurated masses due to the infiltration and proliferation of connective tissue are often found by the side of and extending beyond the abscess. These may continue after it has been evacuated, and form residues very hard to cure. Upon the omentum also may be seen the ligneous masses of chronic epiploitis. All these lesions rapidly disappear after evacuation of the purulent focus.

Phlegmon of the broad ligament is nearly always secondary to a recent labor, when the cellular tissue of this serous membrane has been stretched and relaxed, and the veins, which have become varicose, are the seat of thrombi or may even rupture and let the blood spread more or less extensively around. The result is an anatomical condition eminently favorable to the rapid development of suppuration.

What is the exact starting-point of the process? Does the infection come from the inflamed tubes situated at the upper border of the folds of the ligament? or is it caused by a peri-lymphangitis of the large vessels at its sides? Either process is possible, and the two may indeed coexist; the important fact to bear in mind is the pre-existing anatomical condition which permits the lesion to assume its special character from the start—that of phlegmon, with a tendency to become diffused, which is a different thing from a circumscribed abscess.

There are few exact anatomical documents upon this subject. In the report of an autopsy published by A. H. N. Lewers<sup>21</sup> we find some interesting details. The two folds of peritoneum were separated by an abundant exudation which came from the inferior border of the tube and extended to the base of the ligament below, and to the pelvic walls beyond. The tube was stretched below the convex surface of this swelling. The writer gives no details as to its anatomical condition, which he seems not to have examined; but he calls attention to a small abscess in the substance of the ovary, whose surface adheres to the surface of the broad ligament by recent exudations. The probabilities are that the tube was diseased, and in any case the broad ligament may have been infected by the suppurating ovary. A section of the broad ligament showed spongy areolar tissue the cavities of which were filled with a sero-sanguineous fluid. In an autopsy at which Carter<sup>22</sup> assisted, the section of the broad ligament conveyed the idea of an interstitial injection of plastic material which separated



the normal elements, and kept the veins distended and the lymphatics immobilized and gaping.

The inflammatory infiltration is easily carried beneath the peritoneum, along the psoas iliacus, as far as the anterior superior spine of the ilium, and from there extends into the subcutaneous adipose tissue, through weak points in the musculo-aponeurotic layers, the vascular orifices, and nerve channels. As soon as the purulent sac comes in contact with the abdominal walls, it adheres to them, and gives rise to the sensation of a plaque or resistant flattened mass.<sup>23</sup> Suppuration usually follows infiltration, but it may be absent; the process then stops, and the phlegmon resolves, leaving only indurated masses of cellular tissue. At times I have noticed a curious and little-known phenomenon, which persists for a long while after the peritoneal inflammatory phenomena have subsided: just as the whole process seems at an end, we discover signs of a suppuration at a greater or less distance from the original site of the abscess, toward the iliac fossa, in the sheath of the psoas or even in the perinephric cellular tissue. It would seem as though some septic residues had been left there and developed slowly after having lost all connection with their point of origin. It is also probable that the lymphatics have a share in the production of these tardy abscesses, which closely resemble those produced in situations where there has been a pre-existing lymphangitis.

In all the preceding affections, septic infection is more or less localized, and the lesions produced remain within clearly defined limits. This is not always the case, however; following certain cases of puerperal infection, the infiltration rapidly extends through the whole pelvic cellular tissue, spreading in the same way as malignant erysipelas; hence the name of erysipelas malignum puerperale given to it by Virchow.<sup>24</sup> The oedematous tissues are livid, the lymphatics full of micrococci, the veins contain blood-clots or pus; these cases usually terminate fatally. The predominant part played by the lymphatics is beyond dispute; this is a veritable septic lymphangitis, starting from the uterine wound and invading everything that surrounds the generative apparatus. It is for this clinical type that I suggest we reserve the name of diffuse pelvic cellulitis.<sup>25</sup>

*General Etiology.*—I shall not repeat what has already been said about the etiology of tubal inflammations, which applies perfectly to the affections under consideration, since, with the exception of diffuse pelvic cellulitis, which constitutes a class by itself, all, or near

peri-uterine inflammations are merely an extension from a tubo-ovarian centre. I will only mention the etiological factors peculiar to the various classes which I have named.

*Nodules of inflammatory œdema* are observed during the course of every variety of acute or chronic inflammation of the tubes.<sup>26</sup>

*Pelvic abscesses* follow pyo-salpinx, suppuration of an imprisoned ovarian cyst, or pelvic hæmatocele in the vicinity of an inflamed tube. Temporizing treatment or too prolonged or violent explorations favor their development. Is phlegmon of the broad ligament ever observed outside of the puerperal state, which, as I have tried to show, exercises so strong a predisposing influence? Bernutz admits that seventeen out of twenty cases are due to the puerperal state. Frarier,<sup>27</sup> in a work which has become widely known, held that this affection was never due to any other cause. I consider this opinion too exclusive, and that the infection of the uterus by septic operations may bring about the same condition; however that may be, this affection invariably indicates a greater degree of infection and a more rapid process of development than that which produces circumscribed pelvic abscesses.

Finally, diffuse pelvic cellulitis may result from the same conditions—labor or operation upon the genital tract under exceptionally septic conditions. It may be likened to the cellulitis which used to accompany serious operations upon the bladder or rectum.

*Symptoms and Diagnosis.* 1. *Serous Perimetro-salpingitis.*—In its milder forms the symptoms of an invasion of the parts surrounding the tubes and ovaries by inflammation are those which I pointed out in rather cursory fashion, in the chapter on salpingitis, under the name of acute attacks. Excellent descriptions have been given by several authors, but under various names. Peter,<sup>28</sup> Guéneau de Mussy,<sup>29</sup> mention them without specifying their exact location. Martineau<sup>30</sup> ascribes them to peri-uterine adenitis; Courty<sup>31</sup> also believes in a lymphatic origin. Mundé in America, and A. Martin likewise take this view. Cantin<sup>32</sup> devotes good work to the upholding of this view.

Besides the signs of coexisting salpingitis, the following are some of the symptoms met with: The patients complain of an increase of their usual *malaise*; a marked febrile state is, however, rare; gastric disturbance is slight. By vaginal touch we find increased sensitiveness in the culs-de-sac; touching one particular spot often will cause very sharp and localized pain. There may be general puffiness about the affected region, especially if previous similar or more severe at-

tacks have caused adhesions, which have, so to speak, ankylosed the uterus. In these cases, the signs perceptible to the touch may from an acute exacerbation of the trouble assume an apparently serious nature, of which the experienced clinician alone will understand the real significance; the mildness of the general symptoms will aid in preventing an exaggeratedly gloomy prognosis.

In the course of a few days the puffiness will be seen to disappear, leaving in its place indurated masses not attached to the uterus, which may be once more quite freely movable. There are usually several nodules in the posterior and lateral culs-de-sac, which, as Guéneau de Mussy was the first to point out, feel like rounded ganglia and are more or less sensitive to the touch.<sup>33</sup> These tumors so rapidly change in character that, unless the results of the daily examinations are carefully noted, one might almost fancy the whole thing to have been the work of the imagination (De Sinéty).

Occasionally we may note the long duration of hard, ligneous nodules, which in shape and consistence bear a marked resemblance to fibromata (Guéneau de Mussy). They may be distinguished from the latter by the lack of intimate connection to the uterus, and by the absence of dilatation of the uterine cavity. A prolapsed ovary is larger, and forms an isolated tumor which gives rise to peculiar nauseating pain and faintness. The tumor of small ovarian cysts or a cyst of the broad ligament is entirely different; it possesses elasticity or fluctuation, is absolutely lateral, single, and perceptible by bimanual palpation only, not by vaginal touch. Scybala can cause an error of diagnosis only to careless examiners and those who omit the rectal exploration. The use of the speculum is of no value. The course and progress of these œdematous nodules and collections of serous fluid of peri-salpingitis are uncertain and intermittent; they constitute one of the elements of the recurring inflammations of the appendages described in the chapter on salpingitis; they show a tendency to return, but none to suppurate.

2. *Pelvic Abscess*.—This name does not imply merely a collection of pus situated in the pelvis, otherwise pyo-salpinx would have to be included under this head. The surgical characteristic of pelvic abscess is this, that it is a collection of pus which is not free, not capable of being enucleated or tied off and removed, but a true pelveo-parietal collection adhering to the pelvis, which forms its walls. It has been described under the names of pelvic peritonitis and suppurating parametritis, even phlegmon of the broad ligament,

which is an entirely distinct clinical variety, has been called pelvic abscess.

Clinically, a pelvic abscess is usually the last phase in the development of pyo-salpinx, and there is no symptomatic boundary line between them. Yet occasionally acute phenomena may mark the transition from circumscribed suppuration of the tubes and ovaries (pyo-salpinx, ovarian abscess) to the diffused form. If the pus break into the peritoneal cavity, or if there be simply an acute peripheric inflammation, we may have the sudden appearance of sharp pain causing faintness, and accompanied with phenomena analogous to those of peritonitis—chills, vomiting, distention of the abdomen, drawn and anxious facial expression, and thready pulse. At the same time the fever (which may until then have been absent, or discovered only by the most careful thermometric examination) appears, and assumes a remittent form with evening exacerbations. There are functional disorders of neighboring organs—constipation, dysuria, rectal and vesical tenesmus. If the abscess project toward the rectum, there may be complete retention of fæces.

(A peculiar but quite frequent epiphenomenon of pelvic suppuration is the production of diaphragmatic pleurisy. Potain<sup>34</sup> noted the fact that simple inflammations or ovarian or peri-ovarian irritations might act by a sort of nervous reflex upon the pleura. A. Lasne<sup>35</sup> took up this subject, and considers the pleurisy to be due to a propagation of the inflammation from the pelvic peritoneum to the diaphragmatic peritoneum by means of the lymphatics, more especially those which accompany the tubo-ovarian vessels and go to the pillars of the diaphragm. This pleurisy is usually dry and not severe.)

Touch and bimanual palpation should be used with the greatest care. By these we ascertain that the uterus is immovably fixed in the pelvis by plastic matter, which is merely the œdema produced by intense inflammation, and which has infiltrated all the adjacent cellular tissue. After a few days, this œdema diminishes, and as it were unmasks the projecting abscess, which is separated from the cervix by a groove. This tumor is smooth, regular, and difficult to define at its upper limit: it imparts a sensation of heat to the finger, and arterial pulsation due to the dilatation of the vessels may often be felt. Fluctuation is rarely appreciable, because of the indurated cervix, which is often as hard as pasteboard; and because of the great thickness of the infiltrated tissues intervening between the examining finger and the purulent mass, which is often quite small, although

surrounded by an inflammatory exudate (*gangue*). An important characteristic is the immobility of the uterus and the tumor, which are firmly united together. By means of bimanual palpation we also note that the tumor is adherent to the pelvic walls. The uterus is displaced, with the cervix flattened against the pubis if, as is most frequently the case, the tumor is situated in the posterior cul-de-sac. The mass may also project at the sides, and more rarely it is situated between the uterus and bladder.

Rectal touch is of value in furnishing additional information as to the connections formed by the tumor; the speculum is useless.

The formation of protective adhesions which serve to limit the extension of the abscess may cause a prolonged remission of the symptoms. But when there is an attempt at evacuation, the lancinating pains and the fever become intensified. If the pus point toward the posterior cul-de-sac, the vagina becomes indurated; if toward the rectum, there is a sensation of weight on the perineum, and an exceedingly painful rectal tenesmus.

Severe crises often precede the opening of the abscess into the rectum, vagina, or (which is rare) the prevesical cellular tissue, and are followed by short periods of calm. The abscess, as a rule, is not completely emptied, and symptoms of chronic absorption appear; or else the abscess may be completely emptied, but quickly refilled, and continue to discharge its contents at irregular intervals with the same accompaniment of general symptoms. The patient falls into an enfeebled and hectic condition similar to that described in relation to fistulous pyo-salpinx. At this stage the two affections are not to be clinically distinguished; and the difference between them due to the fact that the abscess may in one case be enucleated, and in the other not, concerns operative medicine alone. Exceptionally the patient is cured after evacuation of the pus, but the abscess usually leaves fistulæ of interminable duration. There have been a few cases of sudden death due to the rupture of the abscess into the peritoneum; their rarity is due to the formation of false membranes which circumscribe the focus of suppuration.

Pelvic abscess may be tuberculous, as may be the pyo-salpinx which causes it; in such cases we shall usually find signs of the disease in the pulmonary tract.

The diagnosis of pelvic abscess and of pyo-salpinx is easily made when there is any mobility of the cystic and pediculated tubal mass, but if this cystic tumor is closely adherent, or b fistulæ,

the diagnosis becomes impossible; a study of the general symptoms and commemorative signs will lead us to suspect that the inflammation is becoming diffused, and laparotomy alone can completely decide the matter. Phlegmon of the broad ligament forms a tumor laterally placed on the uterus; it appears shortly after labor. Pelvic hæmatocele from the outset shows fluctuation; it gives rise to febrile symptoms only if it suppurate and become transformed into a pelvic abscess.

3. *Phlegmon of the Broad Ligament.*—Foreign writers usually describe this under the head of parametritis; it seems to me highly desirable to preserve the old name under which in France it was the subject of descriptions which have become classical, the more so that this name clearly indicates the principal if not the initial seat of the lesions.

It usually makes its appearance toward the end of the first week after a labor rendered septic by special conditions (epidemics, lack of sufficient antiseptic precautions, etc.). A severe chill may mark the onset. In some cases local pain is the initial symptom; it is situated in the lumbar region and extends into the thighs. Anorexia and sleeplessness, profuse sweating, slight erratic chills, fever of a remittent type, a profound alteration of the facies usher in the process of suppuration. When the pus is fairly collected in a mass, there may be a delusory period of relative calm. By vaginal touch, we find in the early stages only a general puffiness of the culs-de-sac, which renders the uterus immovable, and which usually projects upon one side of it. A later examination with bimanual palpation shows that there is a localized unilateral mass joined to the uterus and uniting it to the pelvic wall, and reaching to the superior strait, as if the broad ligament were solid. A crescentic prolongation of this mass usually surrounds the cervix, from which it is separated by a groove. There is a marked lateral version of the uterus toward the unaffected side.

It is not impossible that resolution may occur, and the disease terminate by a resorption of the plastic products and inodular retraction of the broad ligament. This, however, is very exceptional. Usually, after a short remission, the chills reappear, with profuse perspiration and diarrhœa, the general condition clearly indicating septic infection. Death may supervene at this stage, but, as a rule, the pus succeeds in finding a channel for evacuation, unless the surgeon have anticipated the efforts of nature. The purulent infiltration invades the whole of the broad ligament, and finally goes beyond its limits,



toward the vagina and the sides of the pelvis; the vaginal cul-de-sac becomes thickened and indurated, and gives to the examining finger the sensation of what has been called pasteboard vagina. Within the anterior superior spine of the ilium, or a little below it, just above Scarpa's triangle, from which it is separated by the crural arch, there appears an indurated plastron, which indicates the invasion of the subcutaneous cellular tissue. When this occurs, the tumor may have gone beyond the boundaries of the pelvis into the iliac fossæ. The plaque-like surface spreads, becomes softened at the centre, and reddens, while the greenish and viscid pus is often poured forth in enormous quantity from a small aperture. The opening may be into the vagina, or, more rarely, into the rectum, the cæcum, or even the bladder. Fatal peritonitis is due rather to an extension of the inflammation than to the opening into the serous cavity. The aperture may remain fistulous, smaller and smaller quantities of pus issuing therefrom, and may finally close after a protracted period. The patient may die of hectic, unless surgical interference open the abdomen, drain and disinfect the suppurating region.

The diagnosis offers difficulties only at the outset, when it is a matter of doubt whether the pus will remain circumscribed and form a pelvic abscess, and at the termination of the process, when, the supuration having extended beyond the pelvis, phlegmon of the broad ligament has been transformed into an abscess of the iliac fossa. A decisive opinion can be reached only by a study of the course of the disease, which is very characteristic and not in the least like that of perityphlitis, ossifluent abscess, or rapidly formed cancer of the ilium.

4. *Diffuse pelvic cellulitis* is merely the local manifestation of a general condition of septicæmia, which of itself so attracts the attention of the physician that I have no need to dwell upon it. I would simply call attention to the rapidity of its extension, which has been compared to that of erysipelas; to the tendency to mortification of the cellular tissue, which may give rise to emphysema; to the ulceration of blood-vessels, often causing formidable hemorrhages;<sup>36</sup> and to the frequency of a fatal issue.

*Prognosis.*—This varies according to the variety and the degree of the perimetro-salpingitic inflammation. A lack of careful observance of these distinctions will account for the differing opinions entertained by various authorities upon this matter of prognosis.

The prognosis in regard to serous peritonitis is that of

the tubal lesion which occasions it. Its course is apt to be one of recurring attacks, but it does not endanger life; it is a prolonged infirmity rather than a disease.

*Pelvic abscess* is more serious; it may cause death from acute peritonitis, from rapid septicæmia, or from slow consumption. The course is uncertain and marked by exacerbations, as Gosselin pointed out.<sup>37</sup> But this surgeon, together with his contemporaries, evidently included, under the name of peri-uterine phlegmon, catarrhal salpingitis, with inflammatory œdema and pyo-salpinx. Though the patient may escape acute accidents, and the disease, from resorption or spontaneous evacuation of the focus of inflammation, may be said to be cured, yet the future health of the patient will be constantly impaired because of the chronic lesions of the tube and also because of abnormal adhesions, retractions of ligaments, and displacements of the uterus and ovaries. Sânger has noticed that the ureters can be much more easily felt in patients who have had peri-uterine inflammations, as if their walls were thickened by the inflammatory processes in their vicinity. Some cases have even been reported of accidents due to pyelo-nephritis caused by retraction of cicatricial tissue resulting from pelvic abscess.<sup>38</sup> Freund<sup>39</sup> describes under the name of chronic atrophic parametritis a disease which might frequently be due to a pelvic abscess cured by spontaneous absorption with resultant sclerosis of the inflamed tissues. By this retraction the vessels are compressed, and as a result there is atrophy of the whole genital canal, with a premature menopause. Phlegmon of the broad ligaments is very serious. Death may take place during the inflammatory stage at the outset, or supervene upon prolonged suppuration, or occur suddenly from an embolus caused by thrombosis of the pelvic veins. Diffuse pelvic cellulitis is nearly always fatal.

*Treatment.*—Perimetro-salpingitis should be treated in the same way as the salpingitis which has given rise to it. The essential features are rest, revulsives, and prolonged injections of hot water. The cases which have been so rapidly cured by electricity surely<sup>40</sup> belong to this category. Acute attacks have often been known to disappear rapidly after energetic intra-uterine treatment, curetting, and injections, and this result has been adduced in proof of the lymphatic origin of perimetritic affections.<sup>41</sup>

These acute attacks are not the least of the indications which have led surgeons to remove the appendages,<sup>42</sup> thus curing the salpingitis and the peri-salpingitis at the same time.

The tumors formed by acute inflammatory oedema show no tendency to suppuration; and as these are the tumors which occur most frequently, they have brought about a habit of expectant treatment which has been too widely applied.

I entirely disapprove of punctures for the evacuation of collections of serous fluid; they may cause suppuration and do not hasten resolution.

In pelvic abscess and abscess of the broad ligament the principal indication is to moderate the intensity of the inflammation by prolonged hot douches, by local bleeding, etc. Then, as soon as the pus is formed, we must go in search of it, for, according to Brickell,<sup>43</sup> "no surgeon should tolerate the presence of pus in any part of the body." Systematic abstention, recommended by Becquerel, Aran, West, De Sinéty, Siredey, and Danlos,<sup>44</sup> etc., is rapidly losing ground.

In what locality shall the collection of pus be opened, and how shall it be done? I will successively consider the different cases which may cause a variation in the surgical procedures.

*A. Abscess Pointing toward the Vagina.*—Is puncture with a trocar all-sufficient? Simpson has recommended it, and recently Tenneson<sup>45</sup> has taken it up, penetrating into the posterior cul-de-sac, even in the absence of fluctuation. He uses capillary puncture with aspiration for the evacuation of the serum or the pus of perimetritis. This procedure is not to be recommended; there is danger of wounding the intestines should the abscess sac be far from the vaginal wall; it is inadequate if the sac be adherent; its only use in the latter case is to confirm the diagnosis and to serve as a preliminary measure to immediate and more efficacious treatment.

Professor Laroyenne,<sup>46</sup> of Lyons, also practises puncture through the vagina into the masses of inflammatory products of chronic peritoneal disease, with latent effusions of serous or bloody pus. His especial trocar, which is of quite large calibre (sound No. 20), has a groove upon the side, making it answer the purpose of a grooved director and permitting the introduction of a lithotome after the puncture, to make a lateral incision of from one and one-half to two and one-half inches (Fig. 16). A glass tube with a bulb at one end is introduced, and through it we can apply antiseptic irrigations under slight pressure. Laroyenne has obtained good results from this method. I believe that the technique of the operation can be simplified by following the puncture, which has revealed the presence of the sensitive layers of the vaginal

cul-de-sac, arresting hemorrhage by hæmostatic sutures such as Martin introduced in the early days of vaginal hysterectomy. Tamponade would also control hemorrhage for the time being. When the

abscess is opened, a cross-shaped rubber drainage tube may be inserted, and iodoform gauze packed around it. This is in substance Mundé's<sup>47</sup> method. He supplements it by a careful cleansing of the abscess cavity with a blunt curette, which seems to me to be of use in a few exceptional cases only. A dermoid cyst containing hair and other débris was the nucleus of one of the abscesses opened by Mundé. Curet-

ting is not free from danger. Laroyenne<sup>48</sup> has demonstrated that the superior wall of a pelvic abscess is usually very friable and may be lacerated by mere forcible injections.

To avoid wounding the ureters and the uterine and vaginal arteries,<sup>49</sup> we should observe the following rules in the choice of a locality for the incision:

Tumor posteriorly placed: transverse or vertical incision directed in accordance with the axis of the tumor.

Tumor laterally situated: an oblique incision, directed posteriorly and outward; in front it must not go beyond the prolongation of the transverse diameter of the cervix.

Tumor in front: small transverse incision, combined with a longer antero-posterior incision.

It is my opinion that incision through the vagina should be reserved for a small number of particularly favorable cases, and that as a general mode of procedure it is far inferior to laparotomy. Direct exploration alone, after opening the abdomen, will show whether the sac can be removed; this

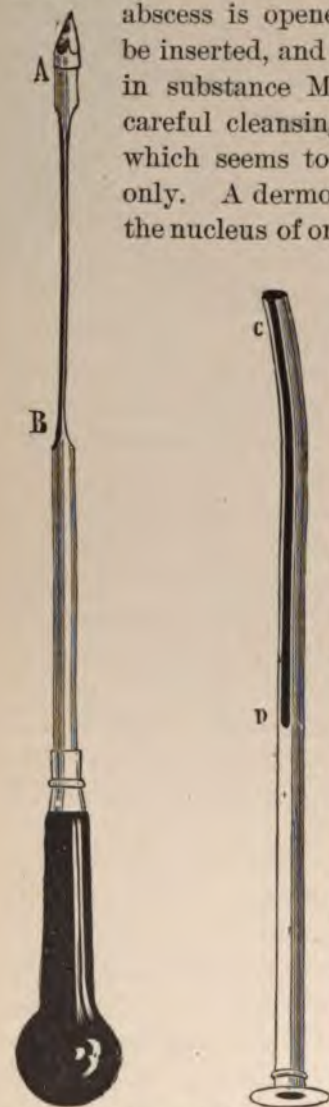

FIG. 16.—LAROYENNE'S TROCAR AND CANULA.

is curative treatment, whereas simple incision does nothing to prevent constant recurrence of the trouble. Moreover, in making an opening through the vagina, we can never be sure of not wounding loops of intestine agglutinated in Douglas' cul-de-sac.

*B. Abscess Pointing toward the Rectum.*—Does the fact of its pointing in this direction oblige us to make an incision in a region so unfavorable to the future antiseptic condition of the abscess cavity? I think not, and in this opinion am opposed to Byford,<sup>30</sup> who unqualifiedly praises this procedure.

The pus can be much better evacuated by means of an incision in the para-sacral region or by perineotomy.

*C. Abscess Situated at an Equal Distance from the Vagina and the Abdominal Walls.*—Various ways of reaching it have been suggested—

1. The perineal method (Hegar, Sanger, O. Zuckerkandl).
2. The pelvic or sacral method (E. Zuckerkandl, Wiedow, Sanger).
3. Making an incision above Poupart's ligament and loosening the peritoneum to the abscess (Hegar<sup>31</sup>) by means of an operation similar to the one used for tying the iliac artery, and which I propose to call subperitoneal laparotomy.
4. Laparotomy properly so called, or transperitoneal laparotomy, recommended especially by L. Tait.<sup>32</sup> This really means two processes, according to whether we suture the abscess walls to the abdomen or resect them, reducing the cavity to the smallest possible dimensions and draining through the vagina (Martin).
5. Incision at two different times.

I will rapidly consider these various methods.

1. *Through the Perineum.*—Hegar<sup>33</sup> long ago proposed to evacuate pelvic abscesses through the ischio-rectal fossa, by carrying an incision from the tuberosity of the ischium to the tip of the coccyx.

*Vertical perineotomy* recommended by Sanger<sup>34</sup> is simply an enlargement of Hegar's perineal method; the incision is made to one side of the median line, begins at the level of the posterior third of the labia majora, and ends an inch from the anus, between that orifice and the tuberosity of the ischium; by this means we may penetrate above the levator ani (Fig. 17).

Otto Zuckerkandl's transverse perineotomy, dividing the recto-vaginal partition, has been especially recommended for the removal of uterine cancer (Vol. I., page 378), and Sanger has pointed out that it may also be useful for the evacuation of pus in the cul-de-sac of Douglas. The incision is carried from one ischium to the other and at each end may be slightly prolonged from before backward, and from within out ~~within out~~ of a trapezium without a base. The cul-de-sac and the pus evacuated with less



chance of infection than if done through a rectal opening. But the wound, being funnel-shaped, will not allow of the manipulations necessary for the removal of a pyo-salpinx (Fig. 18).

2. *Pelvic or Sacral Method.*<sup>55</sup>—Quite recently several plans for reaching the abscess have been proposed.

E. Zuckerkandl's and Wölfler's para-sacral incision, carried deeply

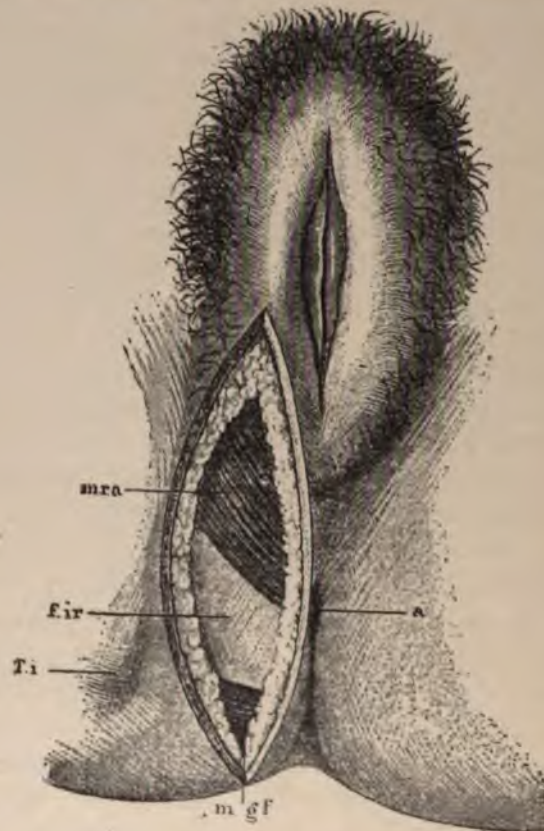

FIG. 17.—VERTICAL PERINEOTOMY (HEGAR, SAENGER). *a*, Anus; *Ti*, tuber ischii; *mgf*, gluteus maximus; *mra*, levator ani; *Fir*, ischio-rectal fossa.

along the side of the sacrum, penetrates into the superior pelvi-rectal space, above the levator ani. Temporary or permanent resection of the coccyx and sacrum is a method adopted by Kraske, and modified by Hegar (Vol. I., page 380). This operation is of use only when we need a large field, as in the removal of a tumor; it is not needed for the purpose of evacuation.

These various processes all show ingenuity, and may be of real service in special cases, but they are inferior to laparotomy, in that

the latter alone permits of an incision large enough and so situated as to enable us to ascertain where there is a removable pyo-salpinx or a pelvic abscess, which only an incision can relieve. By adopting the former means, there is always the risk of simply cutting into sacs which might be more rapidly and completely cured by removal.



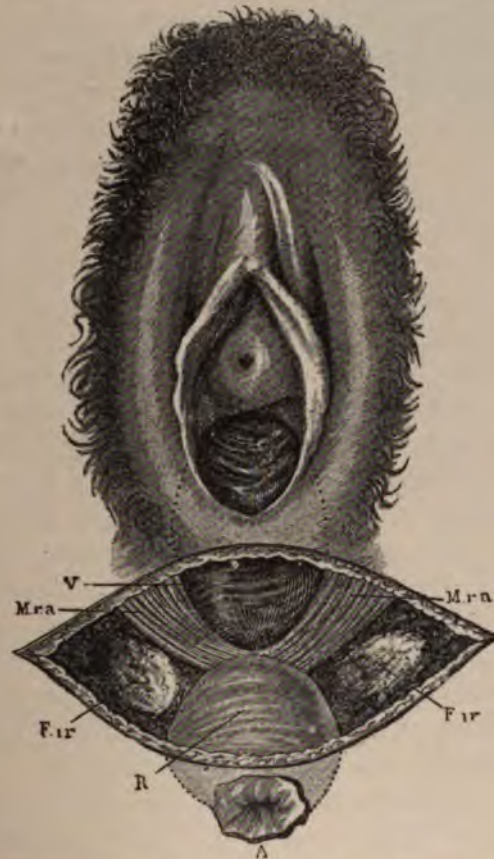

FIG. 18.—TRANSVERSE PERINEOTOMY (O. ZUCKERKANDL). *A*, Anus; *R*, rectum; *V*, vagina; *Mra*, levator ani muscle; *Fir*, ischio-rectal fossa.

3. *Subperitoneal laparotomy*<sup>56</sup> possesses the decided advantage of avoiding the dangers consequent upon an effusion of pus into the serous cavity; it is, for this reason, more advantageous than laparotomy properly so called, or transperitoneal laparotomy. But it has this drawback, that if the sac is enucleable, even though adherent, it cannot be removed. I am less in favor of this operation if a pyo-salpinx has become more



definite; yet as it may in some cases be very useful, I will give a rapid description of it.

We must, in the first place, by touch and bimanual palpation, ascertain the exact situation of the abscess. Then about half an inch above the crural arch we make an incision of four to five inches in length, cutting through the successive layers of tissues until we reach the subperitoneal cellular tissue. The serous membrane, as in ligation of the external iliac, is separated by the fingers toward the horizontal ramus of the pubis. The peritoneum is now pressed up from within, either by a large retractor or the fingers of an assistant, while the operator carries his index finger into the wound and endeavors to find the resistant abscess. He may little by little reach the base of the broad ligament, in the deepest portion of the pelvic cavity. When the purulent mass is recognized by the fluctuating sensation which it imparts, it is opened, and the cavity carefully cleansed, and then drained, either through the abdominal wall, or by a cruciform tube which can readily be introduced through the posterior cul-de-sac by the aid of Wölfler's forceps (Fig. 52, Vol. I.). For the success of the latter manœuvre, we must ascertain, both by vaginal touch and an examination of the bottom of the wound, that only a short distance separates the two cavities. I have used this method several times with resulting cures.<sup>57</sup> The separation of the peritoneum may at times not suffice to give us free access to the abscess, either because its situation has been erroneously diagnosed, or because previous inflammation has caused adhesions of the serous membranes and it is so friable that there is danger of laceration. In such cases we may at once apply the first part of Hegar's ingenious process of incisions at two different times, which I shall describe later on.

4. *Incision by laparotomy* properly so called, or transperitoneal section, was first practised by Lawson Tait, whose example was then followed by many other surgeons.<sup>58</sup> The abdominal opening is rather small (from three and one-half to five inches); the fingers are introduced for the purpose of finding the abscess, which is evacuated by aspiratory puncture; the abscess sac is then drawn up to the edge of the abdominal wound and opened, and its walls stitched to the lips of the wound; it is then thoroughly cleansed, and filled with antiseptic gauze, or else two large drainage tubes are inserted. There have been many brilliant results from this operation, and some failures. Several difficulties may be met with; the sac may be so closely adherent to the pelvis, or so small, that we cannot draw it up to the

edges of the abdominal wound;<sup>59</sup> or else if we succeed in fixing it in position it subsequently tears apart and there is an effusion of septic matter into the peritoneum. Emmet states that he has seen Lawson Tait himself abandon the operation because he could not separate the sac from the loops of intestine which adhered to and covered it.

When the walls of the abscess are well defined (which is rare), but its enucleation is impossible, we should proceed in the following manner: The sac is to be evacuated by puncture, opened with the greatest care so as not to injure the peritoneum, and cleansed; its base and the posterior vaginal cul-de-sac are to be explored, in order to ascertain whether drainage be possible in that direction. If it be found practicable, a large trocar or Wölfler's forceps should be pushed through the vaginal cul-de-sac, introducing a rubber cross drainage tube the arms of which are to be inserted in the bottom of the abscess cavity. We now resect as much as possible of the purulent pouch, and close it on the abdominal side by a continuous suture with a few additional supporting catgut stitches. A careful "toilet" of the peritoneum follows, and the abdominal wound is sewed up (Martin).

If the abscess walls are not clearly enough defined to allow of the preceding measures, we shall have to be satisfied with a thorough cleansing of the cavity, subsequently filling it with iodoform gauze according to the method of antiseptic tamponade of the peritoneum<sup>60</sup> described on page 75, Vol. I.

5. Finally, Hegar<sup>61</sup> has proposed an opening at two different times, as Volkmann did in the case of hydatid cyst of the liver. At the first *séance* we perform a laparotomy, and tampon with iodoform gauze, so as to make a channel from the abscess cavity to the abdominal incision. At the second *séance*, four or five days later, when the adhesions are strong enough, we incise the abscess sac. These proceedings may be performed through the posterior vaginal cul-de-sac.

*C. Abscess Close to the Abdominal Wall.*—In this case we find the pus by making an incision just above Poupart's ligament, and if necessary we loosen the peritoneum for a limited distance. A slight wound of this membrane is not dangerous if the abscess sac be large and superficially placed, for the intra-abdominal pressure will push the sac between the lips of the incision and keep it there in such a manner that the pus cannot find its way into the peritoneal cavity. We must not confuse subperitoneal laparotomy with the incision of a collection of pus in the iliac fossa, accompanied by the separation of a very small portion of the serous membrane, but without any deep

penetration into the pelvic cavity. Some writers have committed this error.<sup>62</sup>

In the case of a larger collection of pus, as in phlegmon of the broad ligament, the incision should be from three to four inches long, and should be kept open by the insertion of two large drainage tubes joined together like gun barrels, which are to be gently pushed to the bottom of the sac. We may use in their stead a strip of iodoform gauze. If irrigation be used, the solutions should be weak (carbolic, 10 parts to 1,000; bichloride, 1 in 5,000), and the last injection used should be merely of filtered and boiled water, so as to avoid all danger of absorption of a poisonous fluid. If in spite of these precautions we observe symptoms of sepsis, then we may fill the diverticula of the sac with iodoform gauze. Finally, if the abscess extend inferiorly almost to the posterior vaginal cul-de-sac, and is recognized by vaginal touch, we may drain in this direction. But we must take great care not to wound the bladder, by guiding the point of Wölfler's forceps or Chassaignac's larger trocar along the finger to the posterior vaginal cul-de-sac, from above downward, while a finger of the other hand is inserted in the vagina. Mundé<sup>63</sup> has twice had occasion to deplore this accident, which, however, had no serious results.

The residues of old peri-salpingitic inflammations, false membranes, adhesions, etc., give rise to complex and painful phenomena, by the pressure which they exert upon the ovaries and tubes, by the displacements of the uterus which they cause, the agglutination of loops of intestine, the adhesion of the omentum to the pubis, compression of the ureters, etc. It is particularly in these cases that massage is of benefit, as it assists in the absorption of the plastic products. When the pain is a prominent symptom and neuralgic in character, the faradic current may give relief.<sup>64</sup>

As I mentioned above in reference to the treatment of salpingitis, it has been suggested that laparotomy should be performed solely for the purpose of setting the compressed or displaced organs at liberty, by destroying the adhesions, without removing the uterine appendages. The good results obtained by this procedure, while they do not prove the absolute efficiency of these incomplete operations, which far too often have served as an excuse for errors of diagnosis, at least show how large a share should be attributed to this pathological element in an interpretation of the morbid symptoms.<sup>65</sup> Another remote result of inflammations around the uterine appendages is the modification in the resisting power of the ligaments, the broad, round,

and utero-sacral. Our knowledge upon this subject is exceedingly limited, and the deductions drawn from the supposed lesions are mainly theoretic. Yet it is certain that uterine displacements are often due to ligamental relaxation or contraction, the result of previous inflammatory conditions. I would especially call attention to the contraction of the broad ligament so frequently observed in cases of extensive laceration of the cervix on the same side, producing a certain amount of lateral displacement of the uterus from chronic parametritis. It may perhaps be merely a chronic perilymphitis, sclerosis of the connective tissue of the broad ligament around the numerous lymphatic vessels at the base of the ligament, which go from the cervix to the iliac ganglia (Fig. 2). Here again, massage may be of use. I will speak in this connection of a lesion described by Freund<sup>66</sup> under the name of chronic atrophic parametritis, although it would seem to be straining a point to include it under the head of parametritis. In some young women the sexual organs are found to be as shrivelled as if the menopause had long since been reached; the broad ligaments are contracted and indurated. It would seem as though the uterine atrophy had extended to the neighboring parts. Freund recommends hot douches and massage as treatment.

I append a few technical details of *massage of the internal genital organs*, which I have borrowed from a monograph of Vulliet.<sup>67</sup> External massage of the abdominal walls is a mere preparatory measure to render the parts supple. Mixed massage or abdominal-vaginal massage is the kind most used. However rigid may be the abdominal and vaginal walls, there is always one place when the two hands may meet; it is in the suprapubic region, just behind the symphysis. The heel of the external hand rests upon the mons Veneris, the fingers toward the umbilicus. The index and middle finger of the other hand enter the vagina together if it be large enough, otherwise one after the other; their dorsal surface is now turned to the perineum, with the palmar surface against the vesico-vaginal wall. The anterior commissure is thus out of reach and not affected by the manœuvres. The movements (friction, pressure, kneading) are to be slow and well sustained. The abdominal hand pushes upon the tissues from above downward, the vaginal hand from below upward. The mistake most frequently made is that of pushing too hard from above and too little from below. Each hand has its share of the work. Just above the symphysis pubis, the hands meet, each contributing its share of the work. Just above the symphysis pubis, the hands meet, each contributing its share of the work.

Medicine (Bulléin de l'Académie, May 11th, 1887, p. 533) Alph. Guérin denies the existence of phlegmon of the broad ligament, which he considers to be an unrecognized juxta-pubic adeno-phlegmon. He bases his statement upon anatomical facts. According to his theory, the broad ligament is formed of two aponeuroses placed endwise, and a third lying flat at their base; this arrangement forming a closed cavity from which the pus cannot escape into the neighboring cellular tissue. As pus has been observed in this situation, however, the eminent academician considers the previously held ideas of its localization to be incorrect. He thinks that adeno-phlegmon is the result of lymphangitis of the network of lymphatics around the cervix going to the ganglion placed near the subpubic opening. This would constitute a veritable bubo, and the intimate connections between the cellular tissue surrounding it, and that lining the abdominal walls, perfectly account for the inflammatory plastron. Unfortunately this seductive theory is not above criticism as to the anatomical considerations upon which it is based. The novel conception of the broad ligament as a closed cavity which the peritoneum covers "as it would envelop the stomach or intestines," stands in need of demonstration; the dried specimens prepared by Jarjavay which have been presented as proof, cannot be accepted as sufficiently demonstrative, for in the preparation of such specimens the natural arrangement is often unconsciously displaced. As to the subpubic ganglion (mentioned by Cruveilhier) it does not receive the lymphatics from the cervix. Sappey (Bull. Acad. de Méd., May 18th, 1887) asserts, on the contrary, that the uterine lymphatic vessels take the following course: from the muscular tissue they go to the ganglia at the angle of bifurcation of the common iliac; those from the superior border to the lumbar ganglia. According to Sappey, the lymphatics of the mucous membrane sometimes go to a little ganglion which is not constant, but which, when present, is situated near the insertion of the cervix into the vagina. This great anatomist did not hesitate to state that a dried specimen in the museum at Clamart to which A. Guérin referred in support of his theory, was artificially constructed and valueless. If suppuration of the broad ligament exist, is it due to lymphangitis? Guéneau de Mussy was the first to advance this theory; L. Championnière supported it, and even claimed that the broad ligament contains lymphatic ganglia, which is incorrect. This same authority describes surrounding utero-ovarian vessels which neither Auger nor Poirier have been able to find. (Auger: *De la Lymphadénite Péri-utérine*. Thèse de Paris, 1876. Fioupe: *Lymphatiques Utérins*, etc. Thèse de Paris, 1876.) It is, however, indisputable that large lymphatic vessels run along their sides and may serve as a path for the inflammatory process. Poirier has recently given a good description of them in the thesis of Cantin: *Des Lymphangites Péri-utérines Non-puerperales*. Thèse de Paris, 1889. Poirier: *Progrès Medical*, 1889, Nos. 47 to 51, 1890, Nos. 2 and 4.

8. A propos of these discussions, we should mention the names of Gosselin, Doherty, Churchill, Lever, Bennett, Kiwisch, Scanzoni, and more recently Ols-hausen, Spiegelberg, W. A. Freund, Monprofit, Routier, Poirier, etc. I am, however, giving a mere outline of the evolution of the various theories, and not a complete history.

9. Aran: *Leçons Cliniques*, p. 667.

10. Darolles: *Annales de Gynéc.*, vol. iv., p. 427. Bouveret: *Ibidem*, vol. vi., p. 419.

11. A. Martin: *Traité Clinique des Maladies des Femmes*, French trans., Paris, 1889.

12. Consult on this subject, J. W. Taylor: *Clinical Lecture on Pyo-salpinx with Remarks on the Old Faith and the New Regarding Parametritis*. *Lancet*, 1889, vol. ii., p. 581.

13. De Sinéty : *Traité Pratique de Gyn.*, 2d edit., Paris, 1884, p. 817. Des Inflammations qui se Developpent au Voisinage de l'Utérus Considérées surtout dans leur Forme Bénigne. *Progrès Médicale*, 1882.

14. Alban Dôran : Anterior Serous Perimetritis Simulating Ovarian Sarcoma when Explored by Abdominal Section. Recovery with Disappearance of the Cyst. *Trans. of the Obst. Soc.*, London, January 5th, 1889.

15. This is particularly the case with a series of observations published by Terrillon : Ouverture des Abscès Intra-péritonéaux et Profonds du Bassin par la Laparotomie. *Bull. de la Soc. de Chir.*, June 1st, 1887, p. 367.

16. There are many examples of the difficulty attending the right understanding of pathological preparations. Alph. Guérin (*Leçons Cliniques sur les Mal. des Org. Génit. Internes de la Femme*, Paris, 1878, p. 358) states that he had occasion to assist at the autopsy of a woman who died in the service of Nonat, of a disease called by this physician peri-uterine phlegmon, but which he demonstrated to be pelvic peritonitis. This proves to his mind that "pelvic peritonitis is the disease which Nonat considers to be an inflammation of the peri-uterine cellular tissue." But A. Guérin says nothing in this connection about the condition of the ovaries and tubes. Goudot and Moulonget (*Bull. de la Soc. Anatomique*, April 27th, 1887) have shown a specimen which well illustrates the subject under discussion. The patient who was not in the puerperal state suffered from pyo-salpinx which gave rise to all the classical symptoms of pelvic peritonitis as described by Bernutz. At the autopsy, the pelvis was found to be filled by a voluminous mass which reached to the umbilicus, and was covered by the intestines which were intimately adherent to it. The uterus was pushed to the left side by a fluctuating tumor as large as the two fists, which had thick walls and was filled with pus; it was formed of two inter-communicating sacs, was glued to the uterus, and seemed to be developed at the expense of the tube and right ovary, of which no trace could be found.

17. L. Tait : Pathological Importance of the Broad Ligaments. *Edinburgh Medical Journal*, August, 1889.

18. Bernutz (*Archives de Tocologie*, vol. i., 1874) quotes two cases of peri-uterine suppuration which opened in the umbilical region. The patients died. Alph. Guérin (*Leçons Cliniques*, etc., Paris, 1878, p. 283) reports a case where an umbilical fistula persisted for a long time, and was cured after a second pregnancy; in this latter case, it would seem as if a phlegmon of the broad ligament had come a few days after labor.

19. Trélat (*Bull. de la Soc. de Chir.*, December 26th, 1888) has accurately described them under the title of "Complicated Cases More or Less Closely Related to Salpingitis and Long-standing Pelvic Peritonitis." He proposes to call them pelvic cellulitis, a name which I reserve for another variety. Wiedow (3d Congress of German Gynäkologists, Freiburg, 1889; *Centr. f. Gynäk.*, 1889, No. 30) also makes a special classification of fistulous abscesses. Cases have been reported where pyo-salpinx and pelvic abscess opened into the bladder. I think the case quoted by Auguste Reverdin (*Bull. de la Soc. de Chir.*, 1888, p. 1,016) is not conclusive, and that the vesical lesion may have been produced by the trocar and not by spontaneous perforation. Mundé's remarks (*Amer. Journal of Obstet.*, February, 1886) show how easily the bladder may be wounded. As to the opening of pelvic abscesses into the sciatic notch, and in J. L. Petit's triangle in the lumbar region, I think that this occurs chiefly in the case of abscess in the iliac fossa from perityphlitis, or in perinephritic abscesses, rather than from suppuration of the genital tract. These various abscesses have frequently been confused.

20. Klob: *Wien. med. Wochenschr.*, 1862, Nos. 48 and 49. *Path. Anat. der weibl. Sexual-Organen*, 1868.



21. Arthur H. Lewers: Note on the Post-mortem Appearances of the Broad Ligament. Trans. of the Obst. Soc., London, vol. xxx., p. 7, 1888.

22. Carter: *Ibidem* (21), p. 9.

23. Terrillon (*Archives de Tokologie*, 1889, p. 170) has shown by convincing studies that the abdominal plastron is produced whenever the inflamed appendages come in contact with the abdominal wall; the contact does not need to be immediate, but may be made by the intervention of peripheric inflammatory masses uniting the layers of the epiploön. This fact had been noticed by Polk: *Amer. Jour. of Obst.*, 1887, vol. xx., p. 631.

24. Virchow: *Arch. f. pathol. Anat.*, Bd. xxiii.

25. Alex. J. C. Skene (*Pelvic Cellulitis*, Brooklyn Med. Journal, January, 1889, vol. iii., p. 1) includes, as do many authors, under the name of pelvic cellulitis, what I call pelvic abscess and diffuse pelvic cellulitis.

26. Up to the present time the salpingitis which is the usual starting-point of the disorders has for the most part been unrecognized. We need go no further, to seek a proof of this assertion, than to Sinéty's excellent clinical picture (*loc. cit.*, p. 815), where under the name of circum-uterine inflammation properly so-called, he ably describes the symptoms of catarrhal salpingitis, including colics of tubal origin, which he ascribes to "the constipation so often accompanying this condition, and to the presence of gas in the intestines."

27. Frarier: *Étude sur le Phlegmon du Ligament Large*. Thèse de Paris, 1866.

28. Peter: Notes upon a translation of Bennet's *Traité Pratique de l'Inflammation de l'Utérus*, p. 259.

29. N. Guéneau de Mussy: *Clinique Médicale*, vol. i., 474.

30. Martineau: *Leçons Cliniques sur les Mal. de l'Utérus*, Paris, 1880, p. 779.

31. Courty: *Annales de Gynécologie*, 1881.

32. Cantin: *Des Lymphangites Péri-utérines non-Puerpérales*. Thèse de Paris, 1889.

33. Martineau (*Leçons Cliniques sur les Malad. de l'Utérus*, pp. 779-780) under the influence of the theories which governed his nosology, claimed to be able to follow the course of the diseased lymphatic vessels, which felt like hardened and resistant cords. The character of the adeno-lymphitis depended upon the nature of the uterine affection; in serofulous endometritis the ganglia were numerous, large, and not painful; in gouty endometritis, small, multiple, etc.

34. Potain: *Assoc. Français pour l'Avancement des Sciences*, Rouen, 1883.

35. Lasne: *Pleuresie Diaphragmatique et Pelvi-péritonite*, Thesis, 1887.

36. M. Duncan (*Trans. of the Obstet. Society*, London, May 4th, 1887) reports three cases of the ulceration of large vessels, and even of the iliac arteries from pelvic cellulitis.

37. Gosselin: *Cliniques de la Charité*, vol. iii., p. 56. See chapter relating to hemorrhagic endometritis coinciding with peri-uterine phlegmon, where the diagnosis should without the slightest doubt have been pyo-salpinx with perimetro-salpingitis.

38. Leroy-Broun: *Pyelitis and Acute Suppurative Nephritis caused by Compression of the Ureter from a Cicatricial Mass, the Result of a Pelvic Abscess*. Medical Record, New York, 1889, vol. i., p. 285.

39. Freund: *Monatschrift f. Geburts.*, Bd. xxxiv.

40. Apostoli: *Congrès de Copenhague*, August, 1884. *Bulletin Générale de Thérapeutique*, Sept. 30th, 1887. *British Med. Jour.*, Nov. 19th, 1887. Bröse and Nagel (*Obst. and Gyn. Soc. of Berlin*, March 8th, 1889, in *Centr. f. Gyn.*, 1889, No. 16) have also often obtained excellent results by the use of vaginal irrigations. I acknowledge a preference for the simple and qualitative vaginal irrigations.

41. Cantin: *Thèse de Paris*  
VOL. II.—6



the same generic title, giving it the specific and restricted name of subperitoneal laparatomy.

63. Mundé : American Journal of Obstetrics, xix., p. 113, 1886. Observations, Nos. vi. and ix.

64. Bröse (Centr. f. Gyn., 1889, p. 537) recommends the use of coils of very fine and very long wire. Out of 25 cases of painful oöphoritis and peri-oöphoritis he obtained by this method 21 cures and two cases of marked improvement.

65. Polk: Are the Tubes and the Ovaries to be Sacrificed in all Cases of Salpingitis? American Gyn. Society. September 13th, 1887, in Amer. Jour. of Obst., October, 1887, p. 1,045.

66. Freund : Monatschr. f. Geb., Bd. xxxiv., p. 380. Verhandlung der Rostock Naturforscherversammlung, 1871, p. 63.

67. Vulliet : Le Massage en Gynécologie, Paris, 1890, pp. 10-12.

## CHAPTER V.

### PATHOLOGICAL ANATOMY OF OVARIAN CYSTS.

FROM a histogenetic point of view, tumors of the ovaries have been divided into neoplasms of connective-tissue origin and epithelial neoplasms. The first group, desmoid tumors, include fibromata, sarcomata, and myxomata, all, especially the last two, of very rare occurrence. The second group, epithelial tumors, include cystomata, carcinomata or alveolar epitheliomata, and adenomata or mucoid epitheliomata. From a clinical point of view, the best division is that which separates solid from cystic tumors. The latter, being by far the more frequent, claim our first attention.

*Pathological Anatomy of Ovarian Cysts.*—Any portion of the tubo-ovarian apparatus may be the starting-point of cystic growths; the cortical portion and medullary portion or parenchyma; the inferior border or hilum, the region between the tube and ovary in which are found the remains of the Wolffian bodies (Rosenmüller's organ or parovarium, Morgagni's hydatid, obliterated remains of the canal of Gärtner). Essentially distinct from a histogenetic and anatomical point of view, these various neoplasms may at times be artificially placed in the same clinical category; for instance, the mere fact of a cyst being within the folds of the broad ligament is sufficient to form a well-defined surgical class. This cyst may have been developed in that situation (unilocular cyst with limpid contents), or it may have originated in the hilum of the ovary (papillary cyst) or the parenchyma of the ovary (glandular cyst) and have insinuated itself between the ligamental folds.

From an anatomical point of view, it is important to distinguish these cystic growths according to the size which they may attain. Some of moderate dimensions may be well tolerated, or else give rise to troubles which, though painful, do not threaten existence. Others, on the contrary, increase in size with the greatest rapidity from the moment that their development (their origin often goes back to embryonic life) has been started.

I will classify ovarian cysts in the following order:

*Large Cysts:* I. Proligerous or glandular proliferous. II. Proligerous or papillary proliferous. III. Dermoid, simple or mixed. IV. Parovarian, including several varieties—hyaline, papillary, dermoid.

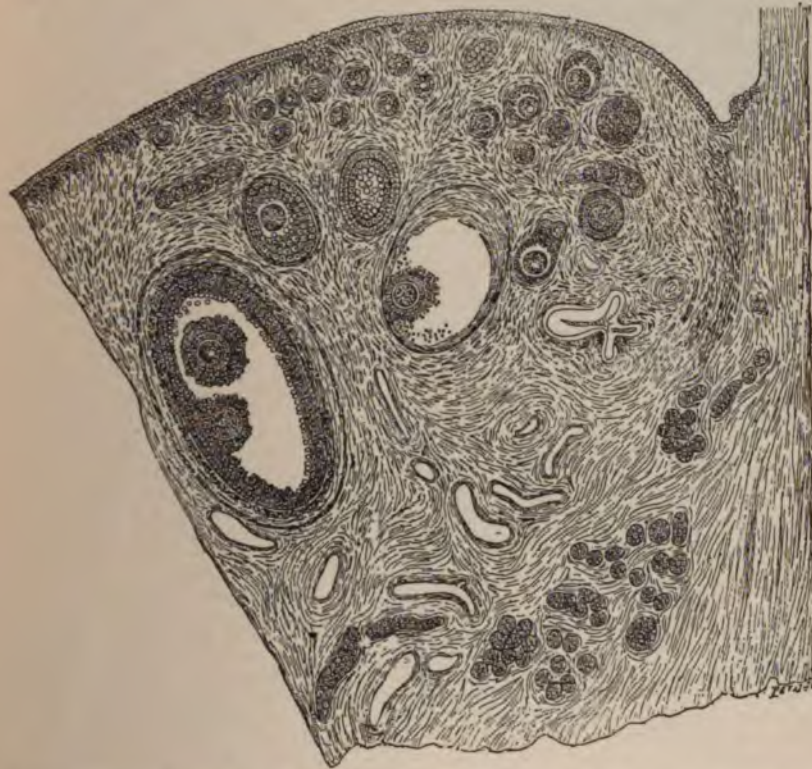

FIG. 19.—VERTICAL SECTION OF THE OVARY OF A BITCH. Over the whole extent of the free surface of the ovary is seen a layer of columnar endothelial cells (germinating epithelium, *Keimepithal* of the Germans). At one point there is a glove-finger depression which pushes a tube of this epithelium into the substance of the ovary. Just beneath is a layer of dense connective tissue in which are the young follicles and vesicles. To the left, near the centre, are two more mature follicles, with completely developed ova. To the right is seen the stellate cicatrix of an old follicle. Here also we see the stroma of the hilum, rich in vessels, and the tubes of the parovarium in longitudinal and transverse section. The largest follicle, on the left, contains two ova, and well shows the general follicular structure; membrana fibrosa, membrana granulosa, and discus proligerus with the ovum; in the ovum we can distinguish the zona pellucida, vitellus, the germinative vesicle and nucleolus (Waldeyer).

*Small Cysts:* I. Small residual cysts (coming from Morgagni's hydatid, or the horizontal canal of the parovarium). II. Follicular. III. Cysts of the corpus luteum.

Finally, ovarian cysts may form anatomical connections with the tube, and constitute a separate variety, tubo-ovarian cysts.



*Large Cysts.*—I. and II. *Proligerous or Proliferous Cysts.*—These tumors vary greatly in appearance, yet they have a sufficient number of common characteristics to admit of a description under one head, to which may be added a few special details.

Both ovaries may be affected, but the lesions are not usually of equal development; for instance, on one side there may be an enormous tumor, while on the other there is simply a beginning of the process with scarcely any increase in size. Before closing the abdomen, the surgeon should always examine the side which is supposed to be sound.

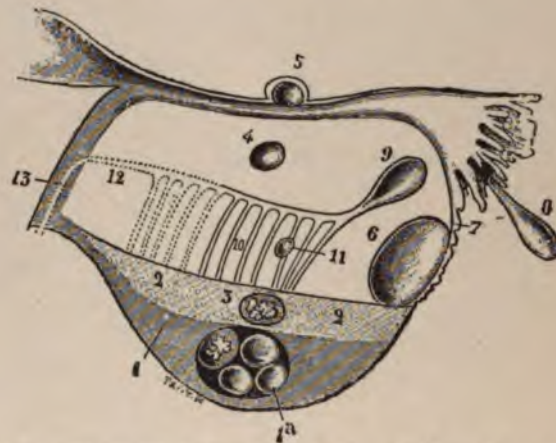

FIG. 20.—SCHEMA OF TUBO-OVARIAN APPARATUS, TO SHOW THE VARIOUS POINTS OF ORIGIN OF CYSTIC GROWTHS (DORAN). 1a, Multilocular glandular cyst developed in 1, ovarian parenchyma; 3, papillary cyst developed in 2, tissue of the hilum of the ovary; 4, unilocular cyst of the broad ligament free from the parovarium 10; 5, unilocular cyst of the broad ligament situated just above the tube but not united to it; 6, similar cyst near 7, tubo-ovarian ligament; 8, hydatid of Morgagni, which is never the starting-point of a large cyst; 9, cyst developed at the expense of the horizontal canal of the parovarium; 11, cyst developed at the expense of the vertical tube. According to Doran, these are the papillary cysts of the broad ligament; 12, 13, course of the obliterated canal of Gärtner; papillary cysts may be developed at any portion of this canal (Coblenz), and these may be the origin of papillary cysts connected with the uterus, 13.

The tumor may be so voluminous as to entirely fill the abdomen, pushing out the costal cartilages in such a way that after the tumor is taken out the patient looks like a gutted fish. The shape is spherical or ovoid, but with nodules corresponding to weak spots in the walls which have yielded to internal pressure. At the thickest portion of the walls, the color is pearly white or bluish, and marbled by the veins; in the thinner portions the color is purplish, greenish, or blackish according to the nature of the contents. The external surface, smooth and oily, is sometimes covered with small papillary growths resembling frogs' spawn or the vegetations of certain mucous patches. The tumor is usually pediculated.

The internal structure varies according to the number of pockets and their contents. Cruveilhier divided cysts into unilocular, multilocular, areolar, and compound. This classification need not be retained; but for the purposes of description it is well to keep the words areolar, unilocular, and multilocular.

We know that the first-named variety is due to the destruction of intervening walls whose remains are found in the shape of spurs or trabeculæ. One pocket is usually larger than the others, though there may be several pockets of equal size; by the side of cavities



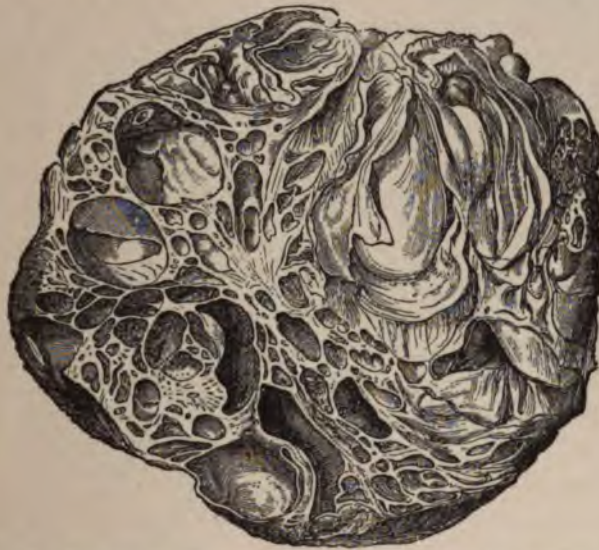

FIG. 21.—PROLIGEROUS GLANDULAR OVARIAN CYST OF AREOLAR APPEARANCE.

containing several quarts, we find small cysts the size of an orange or a nut.

Sometimes a large part of the tumor may be formed by the agglomeration of very small cavities separated by a more or less dense tissue (occasionally gelatinous) giving the section a honeycombed appearance (Fig. 21). In cysts which are considered to be unilocular, and which surgically deserve the name, the pathologist will nearly always find a certain number of secondary cavities in the thickness of the walls.

The cystic pouch can often be separated into three distinct layers, especially near the pedicle. The external layer is fibrous, the middle layer is formed of a capillary network, which may be as large as the



dilates, new glandular tubes develop and in turn pass through a cystic phase and give rise to a new glandular growth. The multiplication of glands may become excessively great.

Proligerous or proliferous papillary cysts show the indications of an abundant proliferation of connective tissue; this projects into the cyst cavity in the shape of small buds pushing aside the epithelium and dividing into ramified papilliform masses. These branching excrescences may so distend the cyst as to burst it open, and appear on the outside, either through a small crack or a large tear. Then the cyst may turn its convexity inside out, showing the vegetations upon

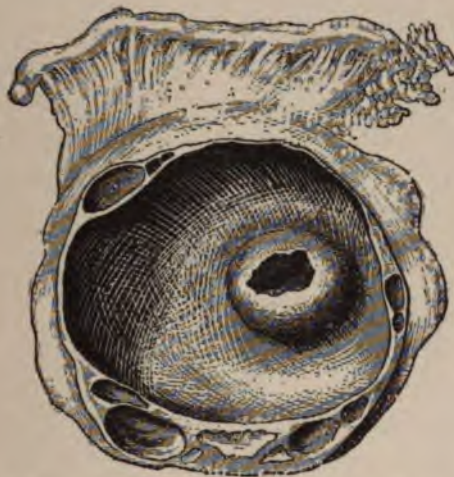

FIG. 22.—SMALL GLANDULAR MULTILOCULAR PROLIFEROUS CYST (DORAN). The section of the wall shows accessory cavities; in the interior of the cyst is one of these pouches broken open.

is surface, and the whole tumor changes its aspect. At the same time, the secretions fall into the peritoneum and cause ascites and the metastatic production of disseminated papillary masses. Tumors originating in this manner have often been described as superficial papillomata\* of the ovary, whereas they are due to a previously existing cyst whose dehiscence caused their appearance. Yet vegetations may apparently arise spontaneously upon the surface of the ovary. Prochaska, Gusserow and Eberth, Birch-Hirschfeld, Marchand, and Coblenz<sup>5</sup> quote cases in illustration. Such cases as these,

\*The word *papilloma* having already received a different histological signification is unsuitable to use in this connection, and will only be employed as a descriptive term without histological classification. Terrier wisely called attention

Papillary cysts are often found within the folds of the broad ligament, for they arise from the remains of the Wolffian bodies, or from the hilum of the ovary into which these vestiges penetrate (Doran); originating thus from the border of the ovary, the tumor in developing naturally insinuates itself into the ligamental folds. In this position they grow more slowly, and also give rise to symptoms of compression, as do all intra-ligamental growths, bound down against

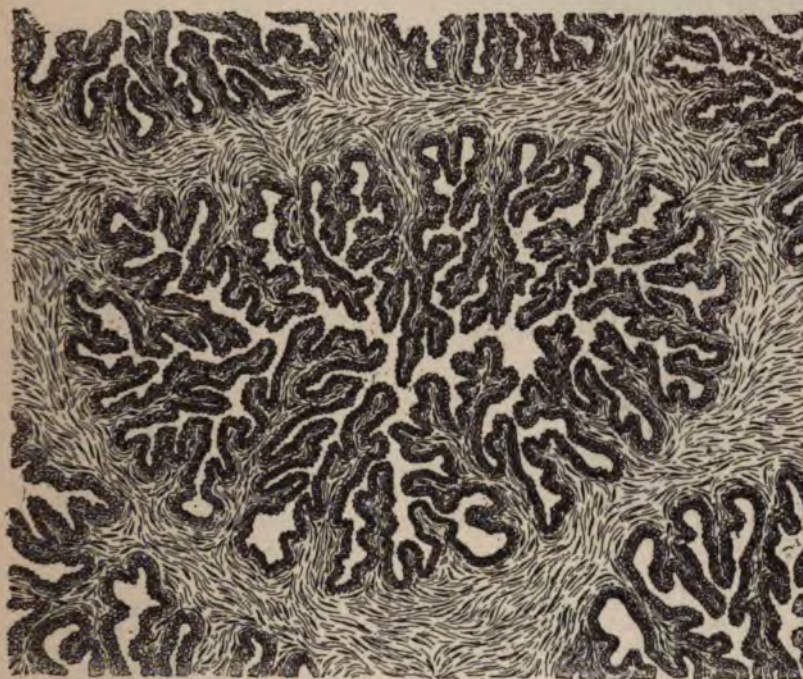

FIG. 24.—PAPILLARY OVARIAN CYST (WYDER). (Section from a tumor filled with cauliflower vegetations which in several places penetrate into the walls.) The cystic cavities are separated by dense connective tissue. A few vascular and branching fibrous bundles rise from the cyst walls and project into the cavity, giving it a cauliflower or papillary appearance. They are covered by a single layer of medium-sized columnar cells. (In some cavities of the cyst there were no papillæ; the walls were smooth or had a few small and non-branched projections.) A viscid milky fluid filled some of the loculi; in some the fluid was clear.

the pelvic walls. The papillary vegetations may penetrate the capsule not only in the direction of the peritoneal cavity, but below, causing adhesions between the cyst and the pelvis, bladder, rectum, or uterus. The fundus uteri has been invaded by such growths.<sup>7</sup>

It is not a very rare occurrence to find calcareous grains, like grains of sand, in the papillary growths (*corpora arenacea*). They are somewhat analogous to the lime sometimes deposited in a placenta.



Calcareous concretions are found in other vascular tumors, as those of the arachnoid membrane, cavernous angiomas, etc., which are called psammoma.

The mode of origin of proligerous cysts of the ovary (glandular and papillary) has given rise to numberless controversies, not yet at an end. The old idea of hydatids was replaced in 1807 by Meckel's theory of hydrops of the Graafian follicle. Huguier and Bauchet<sup>8</sup> accepted the follicular theory for simple unilocular or multilocular cysts only. After the investigations of Cruveilhier, Virchow, and Rokitansky,<sup>9</sup> a new growth with areolar or colloid degeneration of

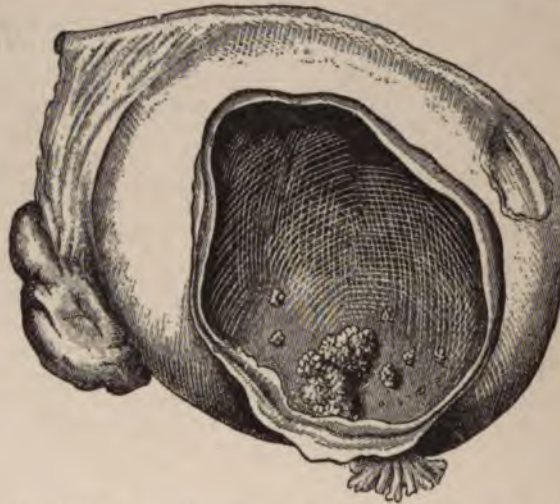

FIG. 25.—PAPILLARY CYST STARTING FROM THE HILUM OF THE OVARY (DORAN). On the left lower extreme of the picture is the ovary, which is almost intact. The cyst is developed within the broad ligament, which is opened so that we may see above a portion of the Fallopian tube. An opening has been made in the cyst wall to show the papillary vegetations within.

the ovary was generally admitted in cases of the more complex forms. The stroma and its colloid degeneration at that time received all the attention, and the epithelial element was entirely lost sight of; it was the same with the researches of Rindfleisch and Mayweg.<sup>10</sup>

The restoration of the epithelial element in the origin of proligerous cysts was accomplished chiefly by Klebs and Waldeyer.<sup>11</sup> I will give a *résumé* of Waldeyer's theory, which is accepted by many authorities. It is well known that in the embryo the ovary contains many epithelial tubes derived from the germinal epithelium covering the surface of the ovary. These tubes of Pflüger are destined later to divide and diminish in order to produce the Graafian follicles which are a product of secondary evolution.

(I have borrowed from De Sinéty the following items of information regarding germinating epithelium, primordial ovules and Pflüger's tubes.

In the early stages of embryonic life, about the fourth day of incubation in a chick, a slight thickening of the epithelium is seen in the anterior portion of the Wolffian body. A small spot of connective tissue is simultaneously developed just below this epithelial thickening. Among the cylindrical cells which constitute the larger part of the epithelial mass, called by Waldeyer the germinal epithelium, may be seen a few larger, rounder, nucleated cells; these are called primitive ova. In order to study the first stage of this development in the human being, Waldeyer advises the choice of a fœtus about



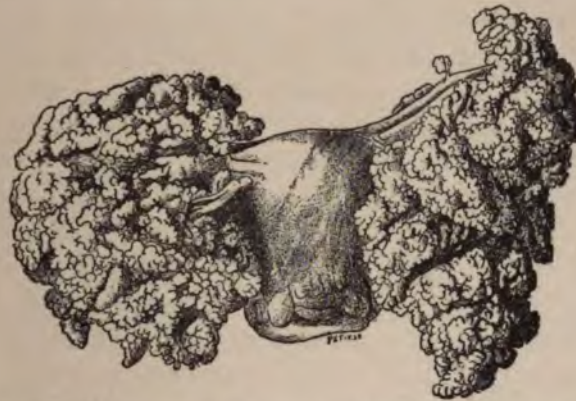

FIG. 26.—PAPILLARY OVARIAN TUMOR, COVERING THE WHOLE OF BOTH BROAD LIGAMENTS.

four and a half inches in length. In a fœtus of three or four months, the ovary is almost entirely composed of what will later be developed into the cortical substance. The medullary substance, formed of blood-vessels and embryonal connective tissue, looks in transverse section like a pedicle separated from the cortical substance, with which it communicates to a very limited extent only. At five months the ovary shows important modifications. The bundles of connective tissue are thicker and more abundant and clearly define the utricles or tubes of Pflüger or Valentine, called by some anatomists *cordons glandulaires*. We can at this stage study the formation of the primitive follicles by the constriction of the epithelial follicles. Some isolated primitive follicles may be seen, in which we can clearly distinguish the ovum with its vesicle and germinal spot, surrounded by a layer of epithelial cells, and a limiting layer of



connective tissue. At term we still find germinating epithelium composed of two kinds of cells on the surface of the ovary; but the round cells have become much fewer in number. The anastomosing ovarian tubes are for the most part separated from the external epithelium by a thin layer of connective tissue. Still, a few may be seen in which there is direct communication between their contents and the germinating epithelium; this anatomical peculiarity has even been known to persist in the adult.)

Pflüger's tubes are still to be found in a new-born infant, and may persist abnormally or be formed by heterochronia in the adult. Their persistence to quite an advanced age has been proved beyond a doubt, and Slavjansky<sup>12</sup> has found them slightly cystic in the ovary of a woman thirty years of age. These tubes may exceptionally be transformed into cysts, before the age of puberty, and in the newly born some have been found of the size of a pea, increasing in size only after puberty.<sup>13</sup> We may then state that not only are all ovarian cysts congenital, but many of them are congenitally formed and either remain stationary or develop at some later period.

When a cyst is formed at the expense of the glandular tubes of Pflüger, the most central cells soften and liquefy, and the walls of the distended tubes acquire vegetations and give rise by budding to new tubes. The most complex cyst is in the beginning nothing but a small pouch of connective tissue lined with epithelium, which is merely primitive glandular epithelium, partly liquefied to form the cyst contents. The fusion of several of these primitive cysts may end in the formation of enormous cavities; all unilocular cysts are multilocular in the beginning (Waldeyer). I have already shown how the vegetation of the walls gives rise to papillary projections whose name is given to an important variety of ovarian cyst.

Malassez and De Sinéty<sup>14</sup> do not admit the important rôle attributed by Waldeyer to the tubes of Pflüger.

In their opinion, the germinating epithelium on the surface of the ovaries is the source of the neoplastic growth, and the process begins by epithelial invagination; but this new epithelial growth, which physiologically should form the tubes of Pflüger and finally the Graafian follicles, in a pathological condition becomes diverted into a less specialized and less elevated channel, and is developed only into the ordinary lining epithelium, giving rise to more or less spherical tubes or cavities which have but a remote resemblance to the tubes of Pflüger and the follicles. Struck with the resemblance be-



tween the epithelium of these tumors and the lining of normal mucous membranes, Malassez proposed to call them mucoid epitheliomata.<sup>15</sup> This name, though histologically correct, causes some confusion clinically, where the name epithelioma, by long usage, conveys a meaning of malignity; the same may be said of the term cysto-epithelioma adopted by some writers.<sup>16</sup> The name of proligerous cysts seems to me preferable.

Is the histogenesis of papillary cysts different from that of glandular cysts? In 1877, Olshausen suggested the hypothesis that they came from the parovarium, after Waldeyer had shown that it penetrated into the hilum of the ovary. The reasons given were the presence of columnar epithelium, and the frequency of inclusion of these cysts within the broad ligament. Fischel carried the subject further, and asserted that these tumors sprang from the cells of the membrana granulosa, which, according to his opinion, originated in the Wolffian bodies.<sup>17</sup> In spite of the support given by Doran to this view, by the exhibition of specimens in which the ovary was seen to be by the side of a papillary cyst springing from the hilum (Fig. 25), we could not at the present day unreservedly accept this opinion. In fact, Marchand and Flaischlen<sup>19</sup> have shown that these cysts may develop upon the surface of the ovary, and that in this case they contain ciliated epithelium continuous with the germinating epithelium. According to Marchand, it is easy to understand that the ciliated epithelium of the papillary cysts may be pathologically derived from the germinating epithelium, since this filiation occurs normally with the epithelium of the Fallopian tubes; as to the papillary structure, that also is found in the mucous lining of the tubes, and there is nothing surprising in the fact of such an arrangement being produced in a morbid state of tissues similar to one another.

Upon the whole, we may conclude that the germinating epithelium is the point of origin of papillary as well as of glandular cysts. It must be acknowledged that this idea of a common origin is not entirely satisfactory. How shall we account for the marked differences between these two species of neoplasm, and for the very special characteristics of the papillary growths? How explain the fact that they are so often bilateral, so frequently subserous, and so much oftener malignant? There can be little doubt that further researches are needed upon the subject.

In a study of the fluid contents of cysts, I will consider all the proligerous cysts together, although they differ markedly according

to whether the cavity is glandular or papillary; still, we must not forget that both kinds of cavity may be seen upon the same tumor.<sup>20</sup>

In general, we may say that the fluid of large cavities is more tenuous than that of small ones. Except in the majority of parovarian cysts, where it is as clear as a mountain stream, and non-albuminous unless there be inflammation or a discharge of blood, the liquid of ovarian cysts has a more or less oily consistency; it is somewhat viscid (filant), sometimes syrupy. The color varies from the yellow of barley-sugar, or an apple-green, to a coffee- or chocolate-brown; these darker colors are due to the presence and decomposition of blood.

Cholesterin crystals are sometimes met with, and in small cysts we may see rice-shaped bodies. In papillary cysts, owing to the absence of goblet cells, the liquid is never as viscid as in the glandular cysts.

At one time great hopes were entertained in regard to the chemical composition of the cystic fluid, but they have been somewhat disappointed; it was hoped that in cases of doubtful diagnosis the fluid could be distinguished from that of ascites. Waldeyer considered paralbumin<sup>21</sup> to be characteristic of ovarian cyst. It seems to be nearly constant in the glandular cysts; papillary cysts may contain merely a trace. Out of twenty-three cysts examined for the purpose of establishing this fact, Oerum<sup>22</sup> found paralbumin in eighteen cases; in five cases it was absent. I would add that this substance has been found in the sputum of bronchitis, in a cyst of the neck, in the urine of patients with suppurating diseases of the bones, and even in some cases of ascites. For the technical details of the researches in regard to paralbumin, consult the writings upon this subject of Huppert and Hammerstein.<sup>23</sup>

Another valuable datum furnished by chemical analysis, and one which seems more positive, is drawn from the amount of solids in the various fluids. According to Méhu, if there are two ounces and two drachms to the quart, it is certainly an ovarian cyst. According to Quénu, this estimation is too low, and should be raised to three ounces two drachms, and it would then be a valuable indication.<sup>24</sup>

III. *Dermoid Cysts*.—These are usually small, but they may become voluminous by uniting with proligerous cysts, or even in consequence of an acute inflammatory attack which suddenly increases their fluid contents. Though they may be long unrecognized, and perhaps revealed only by chance at the autopsy, as soon as they begin

to enlarge they approach, from a clinical point of view, the ordinary or proligerous cysts that I have just described. Poupinel<sup>25</sup> has gathered data in regard to forty-four cases where both ovaries were transformed into dermoid cysts.

They are much less frequent than proligerous cysts. Olshausen collected statistics of 2,275 cases coming from a series of ovariectomies performed by Spencer Wells, Keith, Schröder, Krassowski, A. Martin, Billroth, C. v. Braun, Esmarch, Dohrn, and himself. Out of this number there were only 80 dermoid cysts (3.5 per cent).

Their internal surface is covered with a membrane which looks like the skin and which has a similar structure: we may see on it a



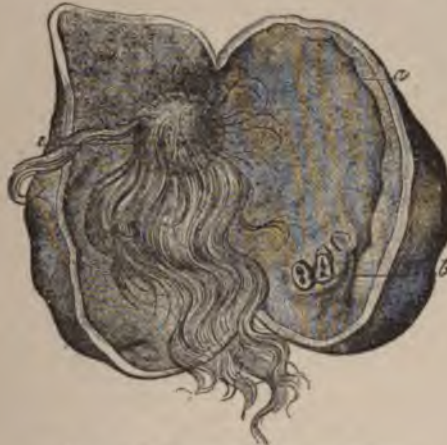

FIG. 27.—DERMOID CYST OF THE OVARY.

corneous layer formed of several layers of flat and then spherical cells, like those of the rete Malpighii.

A panniculus adiposus separates the dermic layer from the fibrous capsule of the cyst. Upon the surface of the derma are papillæ which may look like nipples<sup>26</sup> and some hairs which are inserted into hair follicles occasionally provided with a sebaceous gland; the latter were first demonstrated by Friedländer. Sudoriparous glands are also found. The hairs, whether free or implanted, are long, tawny, agglutinated together by sebaceous matter, and sometimes rolled into little balls. Sebum resembling the vernix caseosa partly fills the cavity, and often forms small, isolated masses; it is sometimes oily in consistency, and contains many epithelial cells, cholesterin crystals, and fatty acids. Teeth and bones have been found in these cysts; the bones are inserted in the wall, and more or less covered by the dermic layer; they



Besides these solid substances, dermoid cysts contain a milky fluid in which are often found cholesterol crystals.

Mixed tumors, formed by a combination of dermoid with other forms of ovarian cysts, have long been known.<sup>33</sup> The subject has recently been studied by Poupinel, who states that in one and the same tumor we may find in closest union dermoid cysts and cysts with pavement epithelium, cubical, ciliated, goblet, polymorphous cells, etc. More than this, in the same cystic cavity we may find the epidermis with its appendages (hairs, sebaceous and sudoriparous glands) and a lining of uniform or polymorphous epithelium. Finally, the interior lining of the cavity may be entirely formed of skin—which may, however, be incomplete. In some instances, the cutaneous lining is found in a few places only of the dermoid cavity, and may be in the form of large papillæ into which are implanted the hairs. The rest of the cyst wall is smooth and fibrous, or else looks more mucous than cutaneous.

The foregoing description, which agrees with all other accounts of dermoid cysts, leads one to regret the rarity of thorough histological examinations. Were they more frequent, it is probable that many cases of so-called dermoid cysts would be classed with mixed tumors. The fibrous stroma is usually formed of young connective tissue, of adult or of myxomatous tissue. Yet, besides teeth, which are produced from the ectoderm and are met with only when there is a cutaneous lining, we find cartilaginous and bony tissue in the fibrous walls of mixed tumors. It may also be seen in tumors which possess no dermoid characteristics. Poupinel<sup>34</sup> reports an example of a mucoid cyst of the ovary, followed by the appearance of cysts of the same nature all over the body; cartilaginous nodules were found in its walls.

Mixed tumors, as well as dermoid cysts, often ossify; but a study of their structure emphasizes the interesting fact that the fragments of bone are not necessarily situated near the dermoid cysts, but may indeed be quite independent of them. Finally, we may find striped and unstriped muscle fibres and nerve tissue in the stroma of mixed tumors.

Both ovaries may be simultaneously affected. In that case, as in the case of unilateral ovarian tumors, combinations of every variety of cyst may occur. Each ovary may contain an epithelial mucoid tumor, with polymorphous epithelium or epithelium of one kind alone. For instance, both cysts may be lined with ciliated epithelium



(Brodowski, etc.). Oftentimes both ovaries are transformed into mixed tumors (Flesch, Neumann, and Poupinel).

There may be a dermoid cyst upon one side and a mucoid cyst upon the other (Lebert, Young, Herchl, Mugge, etc.), or a mucoid cyst on one side and a mixed tumor on the other (Poupinel). The question of the origin of dermoid cysts is one of the most obscure points in general pathology.<sup>35</sup> The theory which ascribed them to extra-uterine pregnancy scarcely deserves mention, since they are often met with in children. The theory of diplogenesis by foetal inclusion is also inadmissible, and is at once disproved by the great number of teeth present. The term plastic heterotopia, used by Lebert, is no explanation, but merely a name.

There are a few more tenable theories; that of parthenogenesis, which considers their formation due to a proliferation of germinating epithelial cells, is not satisfactory, because it fails to account for the presence of similar growths in other parts of the body where there is no epithelium. The theory of impaction, although not beyond criticism, is on the whole the most satisfactory. According to this view, during intra-uterine existence certain portions of the blastoderm become impacted by pressure within the tissues, and develop there later, giving rise to an irregular formation of the normal tissues. Verneuil was the first to formulate this ingenious theory in regard to cysts of the branchial clefts of the neck and of the head.<sup>36</sup> The demonstrations of His in regard to the axis cord, from which he claims that the genital organs are developed, assist us in understanding the complexity of the elements found in dermoid cysts of the ovary. The organs which are formed by all the layers of the blastoderm are the only ones which take part in the formation of the axis cord. It is impossible by dissection to identify the different germinative layers; we can easily imagine, therefore, that portions of tissue corresponding to the corneous layer, the medullary tube (ciliated epithelium), or the middle layer (muscles, bone) may become misplaced in the ovary as in the testicle. The theory of impaction receives strong corroboration from these researches.<sup>37</sup> Lannelongue<sup>38</sup> adopts it unreservedly. He calls attention, moreover, to the fact that the development of these tissues, foreign to the parts in which they are situated, brings about certain modifications in the structure of the latter, which add to the complexity of the abnormal growth. Perhaps this may explain the union of proliferating ovarian cysts to dermoid cysts, and the various transitional stages in these neoplasms. Still, Lannelongue is not

entirely reject the idea of diplogenesis in cases where foetal remains are found in cysts, which he terms foetal cysts. He considers them to be a combination of cysts and double monsters; the cause giving rise to the production of the monster being intimately associated with that which determines the formation of a cyst. One or the other may predominate, according to the case; the higher we go in the series, the more does the element of the monstrosity predominate, and the more does the cystic element tend to diminish and disappear. Thus, in the genesis of these tumors, there are two factors to be considered—the production of cystic cavities, and the existence of a centre of supplementary development. To admit the existence of this independent centre is to satisfactorily account for the complex character of these neoplasms, but it must be confessed that the admission creates problems quite as difficult of solution as those which it destroys.

IV. *Parovarian Cysts*.—From a practical standpoint, it is impossible to separate cysts of the ovarian region which are independent of the ovary from those properly called ovarian cysts. Therefore, although the cysts of which I am about to speak are not in reality cysts of the ovary, since anatomically separate from it, yet they are best described in connection with the latter, being surgically and clinically so closely connected to them.

These cysts are formed into a clearly defined group, by an *ensemble* of like characteristics. They are usually called parovarian cysts, or cysts of Rosenmüller's<sup>39</sup> organ, because their origin in the broad ligament, where they are situated, corresponds to the seat of these embryonic remains, and because it seemed natural to give a special name to a specialized structure. But it has not been demonstrated that these unilocular cysts of the broad ligament, with their thin walls and transparent contents, always originate from the parovarium. A. Doran<sup>40</sup> has studied and made drawings of some specimens which antagonize this theory. He inclines to the belief that they are simple cysts with lacunæ or the subserous hygromata of Verneuil. Mangin<sup>41</sup> also believes that they may be developed in the connective tissue, independently of the parovarium. De Sinéty<sup>42</sup> considers it very doubtful if they originate from the organ of Rosenmüller. He believes them to be similar to mucoid epitheliomata, and thinks that the difference in the fluid contents is due to the simple structure of the epithelial cells, for a clear fluid is also seen in proligerous ovarian cysts not lined with goblet cells. De Sinéty even wonders whether supernumerary ovaries may not have something to do with the production

of these cysts. But, if their origin be the same as that of ovarian cysts, how shall we explain their constant, special structure? Moreover, how can we believe in so frequent an existence of supernumerary ovaries? There are certainly some nebulae upon this point which need to be cleared away. Yet it is convenient to use the time-honored expression parovarian cyst to designate cysts of the ovarian region, independent of this organ which is found to be in normal condition close to the cyst, or separated by a fold of the ligament; only the name should be understood to mean a cyst in the vicinity of the ovary, rather than a cyst of the parovarium.<sup>43</sup>



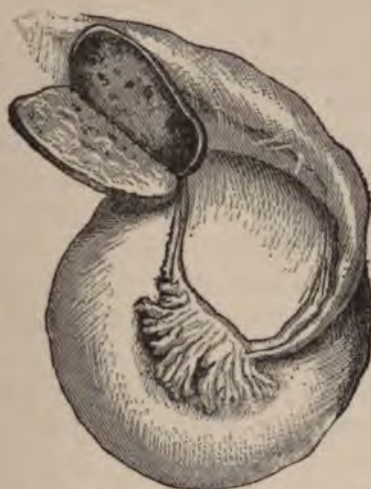

FIG. 31.—UNILOCULAR PAROVARIAN CYST OF THE BROAD LIGAMENT. To the left and above is the incised ovary, which is seen to be free. The elongated Fallopian tube is spread over the surface of the cyst (Doran).

These neoplasms are not rare: Olshausen has found them 32 times among 248 ovariectomies, which is 11.3%.

It is important to divide them into two classes; the first, and more frequently met with, I shall call parovarian hyaline cysts, the second, parovarian papillary cysts.

*Parovarian Hyaline Cysts.*—These are usually unilocular, but there are some exceptions. L. Tait<sup>44</sup> reports a case upon which he operated and which he carefully examined, where there were six sacs joined together, and he also states that Spencer Wells removed a bilocular cyst. Moreover, even when there seems to be but one cavity, a careful search will often reveal secondary cavities in the cyst wall, of the size of hempseed or peas.

The sac is very thin. Its external surface, wherever it is

contact with the pelvic walls or neighboring organs, is covered by the folds of the broad ligament, which do not, however, adhere to it. In many cases, a sort of prolongation of the broad ligament seems to form a large pedicle. When the cyst is sessile, it is but loosely joined to neighboring parts, unless there have been previous inflammation.

Its color is white of a slightly greenish tint, and the fine blood-vessels of the investing peritoneal membrane clearly show through. The tube adheres to the surface of the cyst, the first effect of its development having been to open out the tubal folds; the ovary is thrown to the external side, sometimes flattened, but always distinctly visible. The internal surface is smooth and lined with ciliated epithelium, which may be accompanied by ordinary columnar epithelium. The fluid is limpid and of a crystal clearness, its density scarcely greater than that of water (1,002 to 1,008). It is not precipitated by heat, for it contains no albumin if there have been no suppurative process nor effusion of blood.<sup>45</sup> It contains a large proportion of sodium chloride.

*Parovarian Papillary Cysts.*—Besides the more common parovarian hyaline cyst of the broad ligament, with its smooth walls and transparent fluid contents, there is another variety characterized by the presence of papillary growths. Is this variety of separate origin, or is it, according to L. Tait, simply a stage of further development of the other? This question we cannot answer. However that may be,<sup>46</sup> it is important for us to know that this variety exists. For a long time there existed a certain amount of confusion in the science of gynæcology owing to our incomplete knowledge of this subject. On the one hand, some writers erroneously used parovarian cysts and cysts of the broad ligament as synonymous terms; on the other hand, many believed that parovarian cysts always had thin walls, and transparent, non-ropy fluid contents, poor in albumin. Now this variety, though the more frequent, is not the only one. There are parovarian cysts with viscid contents, for which result it is only necessary that they should have papillary growths; the contents may even be made albuminous or of various colors by recent or past extravasations of blood. Yet these characteristics should not lead to a confusion of these cysts with mucoid ovarian cysts<sup>47</sup> exceptionally enclosed within the folds of the broad ligament. They possess one special characteristic, in that they are always unilocular (except for the almost microscopic cavities in their walls), while ovarian cysts are almost invariably multilocular. Cases which have caused confusion have been only apparently similar.

---

Exceptionally the cysts, especially if they develop in the direction of the abdomen, become to a certain extent mobile, and, by dragging upon the broad ligament, form a kind of laminated pedicle.<sup>48</sup> These cysts, which are ordinarily benign, may sometimes become malignant in the extreme. L. Tait quotes the case of a young girl from whom he removed a parovarian cyst of apparently simple nature, and without any interior vegetations; six weeks later the patient showed symptoms of ganglionic infection, and three months later died from metastatic cancers in various organs.

*Parovarian Dermoid Cysts.*—A certain number of well-authenticated free dermoid cysts of the ovary have been reported.<sup>49</sup>

*Imperfectly Developed Cysts*—I. *Small Residual Cysts, Wolffian and Müllerian.*<sup>50</sup> (Bland Sutton publishes some interesting facts of comparative anatomy relative to lesions of the uterus and ovaries in the lower animals. These lesions are more frequent among domesticated animals than among wild ones.

Cysts originating in the vestiges of the Wolffian bodies are quite frequent among the batrachia. Out of 250 frogs and toads, Sutton found 10 cases. In birds and batrachia, we know that only the left canal of Müller persists and forms the oviduct. The right one disappears and inosculates, in the shape of a little cæcum, with the cloaca. This small rudimentary canal is often the starting-point of cystic growths. The following is a curious fact: whenever a female poultry-yard fowl has feathers and gait resembling those of the male, the ovary will usually be found affected. In old mares, cysts of the tubes and ovaries are so frequent that two-thirds of them are thus affected; they have been found in cats, goats, etc.)

In uterine fibromata and ovarian tumors at the start, we often find either in the broad ligament or on the tubes small transparent vesicles, which are of no surgical interest, but whose anatomical significance is worthy of consideration. They are of three kinds:

a. *Cyst of Morgagni's hydatid* (Fig. 20, 8). Suspended from the fimbriated end of the tube, varying from the size of a pea to that of a cherry, transparent, covered with a single layer of endothelium. We know that this hydatid is the remains of the extremity of the canal of Müller.

b. *Supra-tubal cyst* (Fig. 20, 5) is no larger than the preceding, and has the same appearance and structure. It is probably a microcyst of the broad ligament which has slipped under the serous membrane and worked its way up to this unusual position.

c. *Micro-cysts of the Broad Ligament.* Some of these are suspended from Rosenmüller's organ (Fig. 20, 9, 11), some are free and of undetermined origin. According to Doran, only those which originate from the vertical tubes of the parovarium contain ciliated epithelium and develop into papillary growths; the other cysts which start outside of the parovarium (Fig. 20, 6, 4), and even those which start from the horizontal tube and which may become detached from the broad ligament by means of a slender pedicle (Fig. 20, 9), are covered by a layer of simple endothelium only.

We cannot assert that the micro-cysts of this third species have as sharply limited a development as those of the first. It is even probable that, although some of them may always be of insignificant size, others, under the influence of special, unknown irritative conditions, may be the starting-point of large cysts of the broad ligament, with purely fluid or papillary contents.

II. *Follicular Cysts.*—Hydrops of the Graafian follicle was long considered the only or the chief cause of large ovarian cysts. A few English writers still cling to this theory, which should be entirely abandoned. There are cysts which originate in this manner, but they are always of small size, and, if they cause morbid symptoms, these are due rather to chronic inflammation of the appendages than to the cysts themselves. We might almost say that the operations which they necessitate are castrations rather than ovariectomies. Rokitansky,<sup>51</sup> by his observations, established beyond a doubt the reality of the existence of cystic dilatation of the follicle; many writers give his name to the anatomical lesion which he so ably described.

This follicular cyst or follicular hydrops forms a small, unilocular sac, from the size of a hempseed to that of a walnut.<sup>52</sup> This is Cruveilhier's miniature cyst. But the agglomeration of several of these sacs may, exceptionally, cause the ovary to become as large as one's fist or a foetal head (Rokitansky, L. Tait). The walls are smooth and covered with one layer of epithelium; the fluid is not thick; sometimes we can find an ovule, even in quite large cavities.<sup>53</sup>

In the newly born, we sometimes find extremely developed follicles near the centre of the ovary; they seem to have some connection with the increased development of the part at the time of birth.<sup>54</sup> But it would be absurd to call these large follicles cysts.

*Large multiple follicular cysts,* which transform the whole ovary into a *cloisonné* and multilocular mass,<sup>55</sup> constitute a well-defined anatomical type, which corresponds to an equally specialized clinical



variety. It seems to me that we have every reason to distinguish this lesion, which has so unusual a form, from other small-sized cysts, by giving it the name of cystic disease of the ovaries.<sup>56</sup>

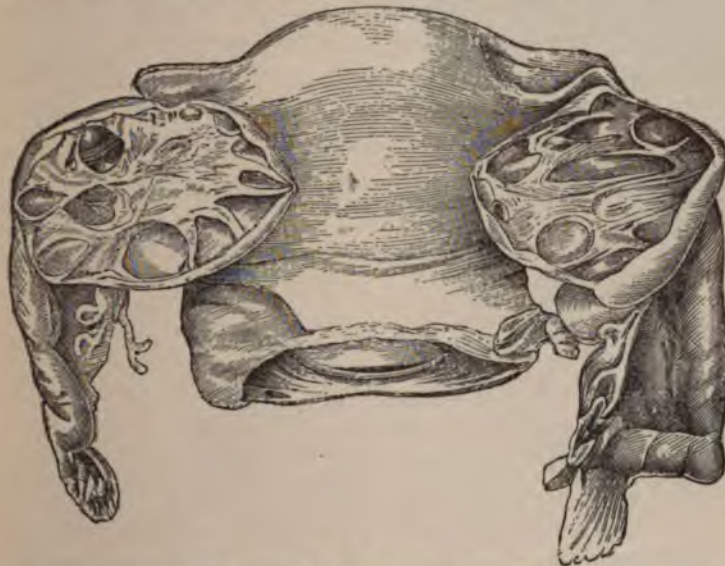

FIG. 32.—CYSTIC DISEASE OF THE OVARIES. Multiple serous follicular cysts. The tumors are seen opened (Barnes).

These multiple cysts, whose size is rarely greater than one's head, and usually about the size of one's fist, are not merely the first stage

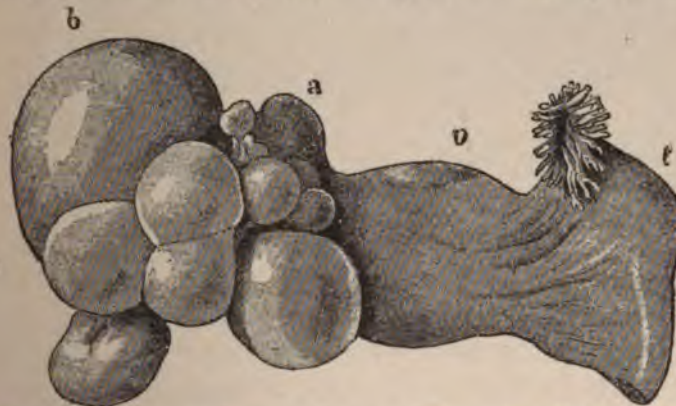

FIG. 33.—CYSTIC DISEASE OF THE OVARIES. (Serous and Myxomatous Multiple Follicular Cysts.)  
t, Tube; o, ovary; a, b, follicular myxomatous cysts.

of growth of a large tumor, as used to be believed; they always remain medium sized, which fact separates them surgically from proligerous glandular cysts, which are also different histologically.

The micro-cystic degeneration which is accompanied by ovarian sclerosis, although possessing a common histogenetic origin in the follicle, forms a type which is anatomically and clinically perfectly distinct from the preceding. The cavities are so small that they do not alter the shape of the ovary nor form any tumor. In this affection, which really belongs under the head of ovaritis, in connection with which I have already described it, we see the whole ovary clothed with cysts about the size of hempseed. Some writers have erroneously considered it to be a phenomenon of physiological development.

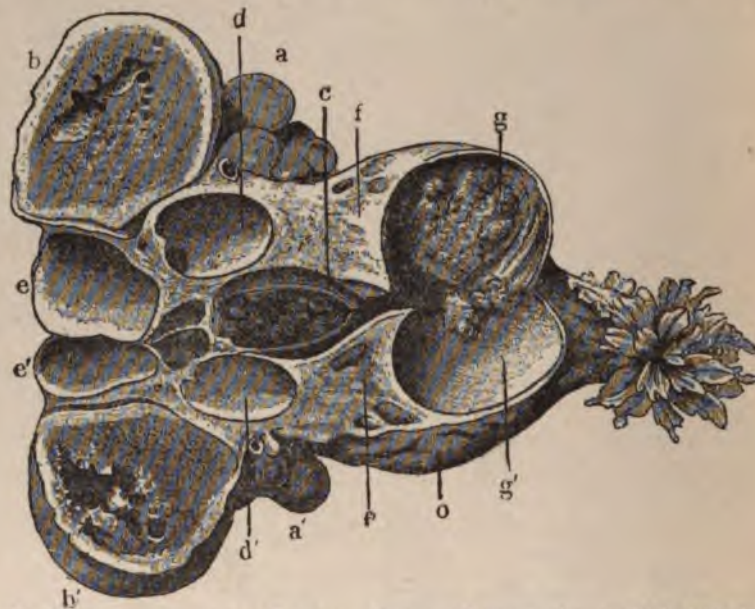

FIG. 34.—CYSTIC DISEASE OF THE OVARIES. (Serous and myxomatous multiple follicular cysts.) (Section of tumor shown in preceding cut natural size.) *a, a'*, Small myxomatous cysts; *b, b'*, large myxomatous cysts; *e, e'*, follicular cysts with fluid contents; *c, g, g'*, follicular cysts with caseous contents; *e, f, f'*, ovarian tissue containing small follicular cysts.

In reality, it is a pathological process which is met with only when there is some neighboring source of irritation, as uterine fibroma or inflammation of the tube. The sclerous degeneration of the ovary is only secondary,<sup>57</sup> but it is a constant result of follicular degeneration. It is very marked from the standpoint of macroscopic pathological anatomy, and from the clinical standpoint of cystic disease caused by large multiple follicular cysts.

The contents of the cavities, in cystic disease of the ovaries, is serous or bloody. Yet I once removed a polycystic ovarian tumor in which a certain number of cavities, varying in size from that of the



head of a pin to a walnut, were filled with a serous fluid, while others contained cheesy or lardaceous matter, in which a microscopic examination (made by Toupet in Professor Cornil's laboratory) showed the presence of myxomatous tissue. The lesion was unilateral; the other ovary was sclero-cystic. I think this was a form of secondary degeneration of follicular cysts which has never before been described (Figs. 33, 34, 35).



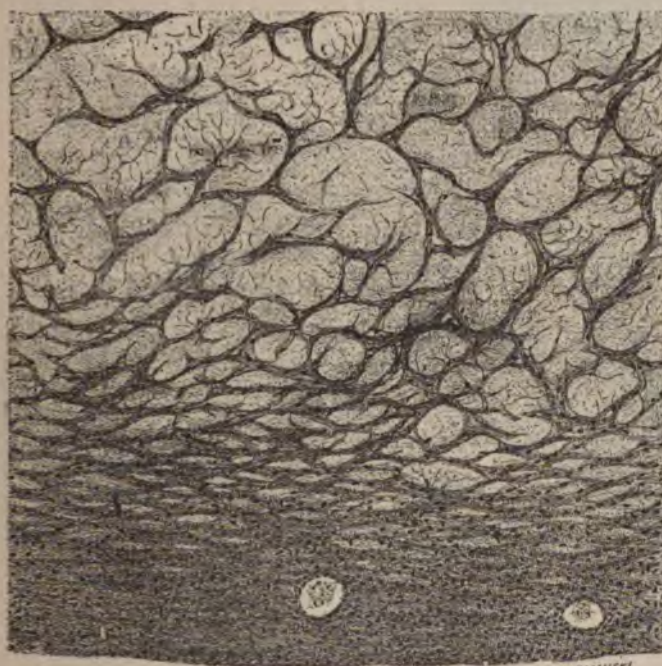

FIG. 35.—FOLLICULAR CYST OF THE OVARY, WITH MYXOMATOUS DEGENERATION. (Magnified 50 diameters.) A, A, Loose myxomatous tissue toward the interior of the cyst; B, B, dense myxomatous tissue toward the external surface.

III. *Cysts of the Corpus Luteum*.—It is to Rokitansky<sup>58</sup> again that we owe the first description of this cyst. He believed that the corpus luteum of pregnancy alone could be transformed into a cyst; this opinion was too positive: Gottschalk<sup>59</sup> found them in a nullipara. As a usual thing, they are no larger than a walnut, but some cases have been reported where their size was much greater. Of the two described by Gottschalk, one was as large as an orange and the other as a small apple. Schröder<sup>60</sup> has seen them the size of a pigeon's egg. Nagel has seen them as large as an apple, and even as an adult's head.

A microscopic examination of the walls will show the bud-like papillæ characteristic of the corpus luteum. This will prevent confusion of cysts of the corpus luteum with follicular cysts whose walls are thickened and colored by deposits of blood, or even with suppurative ovaritis with inspissated pus, when these cysts are apt to become inflamed under the influence of an accompanying salpingitis.<sup>61</sup>

To understand the genesis of cysts at the expense of what is usually considered to be a cicatricial process, we must remember that the idea of a retraction of the tissues in the formation of the corpus luteum is erroneous, and must be replaced by the idea of proliferation



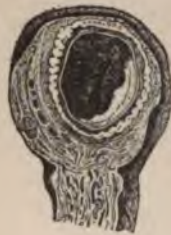

FIG. 36.—CYST OF THE CORPUS LUTEUM. (Natural size.) (Nagel.)



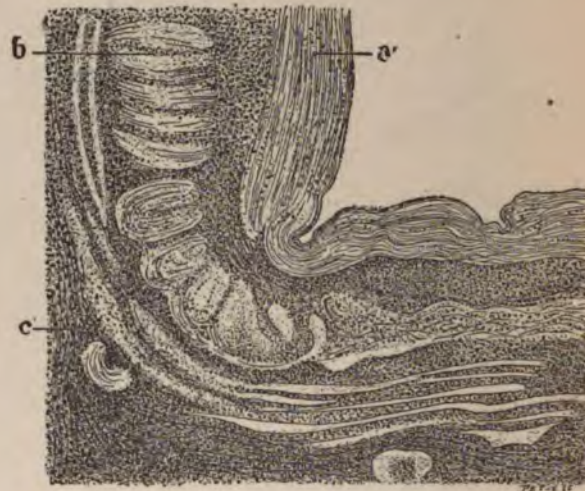

FIG. 37.—CYST OF THE CORPUS LUTEUM. (Magnified 50 diameters.) (Nagel.)  
a, Connective tissue of the internal surface, epithelium removed; b, yellow layer of the *corpus luteum*; c, normal tissue of the ovary, near the hilum.

and neoformation of ovarian tissue (Call and Exner).<sup>62</sup> The new theory proposed by Toupet<sup>63</sup> would even include the formation of the corpora lutea under the general law of tissue development, attributing their formation to a process identical with that observed upon mucous membranes when they are developing or when they are inflamed.

IV. *Tubo-ovarian Cysts*.—I will give here a few details regarding a variety of cyst which deserves classification because of a morphological peculiarity due to its acquired connection with the tubes. In these cases the cystic ovary is grafted on to the dilated tube with which it communicates, so that the cystic cavity, which is bent like a retort, has both a tubal and an ovarian portion. Richard<sup>64</sup> was the first to give a good description of this anatomical variety of cyst.



Usually small ovarian tumors (cysts of the Graafian follicles) are the ones which are thus adherent to the ovary, and their volume is not very great. But Hildebrandt and Olshausen have seen tubo-ovarian cysts formed by proliferous cysts, and of great size, and two other cases reported by the latter seem to be connected with cysts of the broad ligament.<sup>65</sup> This variety, then, may be superadded, as it were, to every kind of cyst.

The Fallopian tube usually remains permeable, and consequently the fluid overflows into the uterus if there is much pressure. Profluent ovarian hydrops is thus formed, which may be compared to that described under hydro-salpinx by the name of profluent tubal hydrops. This communication answers as a safety valve preventing the overdistention and growth of the cyst. In one case, Hennig ascertained that the tumors, which were bilateral, collapsed after each evacuation. As to the genesis of these compound cysts, the question



FIG. 38.—PEDICLE OF AN OVARIAN CYST. The pedicle is short: The folds of the tube have not been entirely obliterated. (The cyst has been evacuated.)

is whether the adhesion of the tube to the ovary precedes or follows the formation of the cyst; whether in the beginning the adhesion of the appendages is not caused by their inflammation or whether there is previous and simultaneous existence of hydro-salpinx and ovarian cyst, which become united and fused together by absorption of the wall of separation. This seems to me to be the probable method, so that this lesion might as well be described in the chapter on pathological affections of the tube, as on those of the ovary.<sup>66</sup>

Out of three hundred ovariectomies, Olshausen found three cases of tubo-ovarian cyst, one of which was bilateral.

*The Pedicle.*—Whatever the origin of ovarian cysts, one important morphological distinction presides over their surgical history. This is the presence, the disposition of, or the absence of a pedicle. It is sometimes very thin, almost membranous, and the tube is separated from it by the free peritoneal fold of the ovary (Fig. 38). This mesovarium aileron is often unfolded, and the tube, which is dragged upon by the

tumor, adheres to it and is somewhat lengthened in consequence. The pedicle then contains two parallel cords—the tube and the ovarian ligament. The narrowest part of the pedicle is at the infundibulopelvic ligament or the fold of peritoneum going from the pelvic wall to the ovary, through which the vessels go to that organ. The length and thickness of the pedicle vary greatly, and often depend upon the distance which separates the tumor from the edge of the uterus, and upon the thickness of the broad ligament whose muscular fibres are often hypertrophied, connective tissue œdematous, and veins dilated. It is in the vicinity of the pedicle that the cystic walls are the most thickened and that we find the remains of the ovary.

Certain cysts originating within the broad ligament (dermoid and parovarian) may exceptionally possess pedicles, which are formed

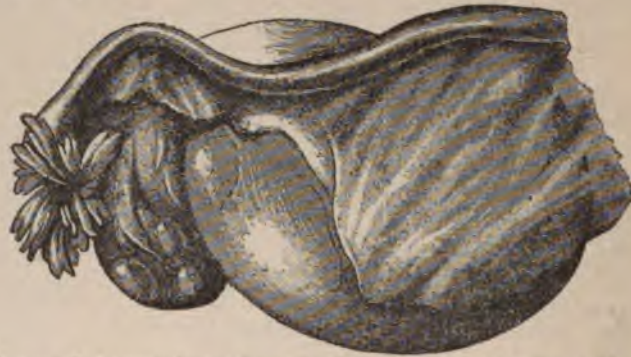

FIG. 39.—MULTIPLE FOLLICULAR CYSTS (CYSTIC DISEASE OF THE OVARY) WITHIN THE BROAD LIGAMENT.

simply by distention and displacement of the peritoneum; they are large, laminated, and membranous.

When there is no pedicle, the cyst is either wholly or in part within the broad ligament. This is the usual situation of parovarian cysts, hyaline or papillary, of some dermoid cysts, and of some proliferous, glandular, or papillary ovarian cysts, to account for which circumstance Freund believes in a congenital malformation consisting in impaction of the ovary. Small follicular cysts and cysts of the corpus luteum may exceptionally be within the broad ligament, where I have myself observed them (Fig. 39). The classification of cysts within the broad ligament is necessarily an artificial distinction; it is of interest from a surgical point of view, but is of no value as a nosological classification. It is a mistake for surgeons to use this term as a synonym for parovarian cysts, or even for the most frequently occurring parovarian cyst, the one with thin walls and



hyaline fluid contents. In point of fact, all of the following varieties of cyst may be situated within the folds of the broad ligament:

1. *Large Cysts*.—A. Parovarian hyaline and papillary cysts (always in this situation, at least in the beginning).

B. Proligerous ovarian cysts, papillary and glandular (rarely).

C. Dermoid cysts, ovarian (often) or parovarian (seldom).

2. *Medium-sized Cysts*.—A. Follicular cysts (rarely).

B. Cysts of the corpus luteum (seldom).

C. Residuary cysts of Rosenmüller's organ (always).

The enclosed cyst may be on the external side of the ligament near the pelvis, or on the internal side and adhere to the uterus, or it may fill up the whole of the ligament, throwing it upward and outward from the opposite side. A segment of the tumor may project beyond the broad ligament toward the abdominal cavity, forming a free additional cyst to the enclosed cyst, from which it is separated by a groove.

According to Terrillon,<sup>67</sup> secondary impaction of proliferous cysts differs from the primary impaction of parovarian cysts. In the first case, the enclosed portion of the cyst forms such intimate adhesions to neighboring tissues that we might add a second vascular pedicle to the primary utero-ovarian vascular pedicle; it comes from the horn of the uterus and is due to dilatation of the normal anastomosis between the superior branch of the uterine artery and the termination of the utero-ovarian vessel;<sup>68</sup> the result is a purplish appearance and a thickening of the broad ligament which do not exist with parovarian cysts. It seems to me that such a distinction is fallacious, and based upon observations of hyaline parovarian cysts alone. The remarkable tendency of some parovarian cysts to invade neighboring parts and to adhere to the uterus is well known.

It is important to distinguish another variety of sessile cysts—those which do not remain within the broad ligament, but go beyond it and travel beneath the peritoneum in the cellular interstices, quite a distance from their point of origin. These might appropriately be called retro-peritoneal cysts.

Any kind of cyst may travel in this fashion; it has especially been noticed in hyaline or papillary parovarian cysts, but also in dermoid cysts and glandular ovarian cysts. On the left side, the tumor may stretch the iliac meso-colon and come in contact with the ilium. I enucleated a hyaline parovarian cyst which had followed this course. On the right side, the cyst may go as far as the cæcum, or even pass beyond it within the mesentery, to the kidney,<sup>69</sup> liver,<sup>70</sup>

and diaphragm.<sup>71</sup> Posteriorly, the cul-de-sac of Douglas may be lifted up, and the cysts lodge between the rectum and uterus.<sup>72</sup>

Anteriorly, the vesico-uterine cul-de-sac is sometimes displaced upward; the bladder, pulled upon by it and the urachus, is enormously elongated, and liable to be wounded by the knife of the operator. Laterally, the cystic masses glide under the peritoneum, be-

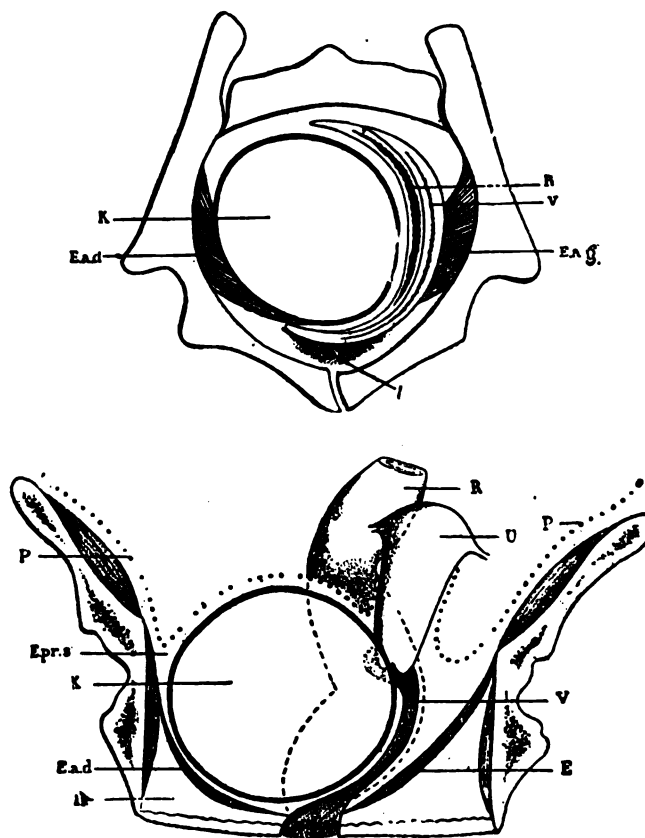

FIG. 4).—RETRO-PERITONEAL DERMOID CYSTS (SÆNGER). The tumor, which is the size of a foetal head, occupies the superior pelvi-rectal space behind and to the right of the rectum. K, Cyst; U, uterus; R, rectum; V, vagina; P, peritoneum; Ead, right levator ani; Eag, left levator ani; Ir, ischio-rectal fossa; Ur, urethra.

tween it and the pelvic aponeurosis or even into the iliac fossa, press upon the ureter, and are often the cause of renal disease. The papillary and glandular cysts of an areolar or gelatinous variety are the ones which give rise to the most extended and most serious cases of retro-peritoneal migration; contrary to the hyaline parovarian cyst, they form adhesions to neighboring parts and are difficult and often

impossible to enucleate. Dermoid cysts have been found in the retro-peritoneal pelvic cellular tissue.<sup>73</sup>

The mistake has often been made of supposing that they originated from the walls of the bladder, rectum, or uterus to which they were adherent. They have sometimes formed an obstacle to delivery.

*Adhesions.*—During the first stages of cystic development, the columnar epithelium which covers them is an efficient protection against the formation of adhesions (Waldeyer). After it desquamates, however, adhesions may result from friction and external irritation. Loose in the beginning, these adhesions become closer and closer as time goes on. The anterior surface of a cyst is sometimes so closely glued to the peritoneum that operators have detached the latter from the abdominal walls under the supposition that they were detaching the cyst. The mesenteric attachments may be so extensive and so rich in blood-vessels as to furnish the chief elements of nutrition to the cyst. In a case of this kind, I found it more convenient to begin the ovariectomy by cutting the pedicle, which was relatively slender, and then to successively tie the various adhesions by turning the cyst from below upward. The intestines also may be so closely adherent that it is impossible to dissect out the cyst, and one is obliged to split (*entamer*) the cyst to remove it. Adhesions to the pelvic walls are serious because of the danger of lacerating the ureter or a large blood-vessel and it is sometimes impossible to destroy them if they are very extensive. In the latter case we usually have to do with direct adhesions of retro-peritoneal cysts, without any intervening serous membrane.

*Ascites.*—The presence of a small amount of fluid in the peritoneal cavity is not unusual, but a large accumulation is rare. Terrier<sup>74</sup> seems to have had an exceptional experience in finding 10 cases of abundant and 25 cases of slight ascites out of 100 cases of ovariectomy. Out of 68 cases of ovariectomy, Terrillon<sup>75</sup> only once found this complication.

In the majority of instances where there is ascites, we have to do with papillary cysts with vegetative growths outside of the cavity, sometimes even with metastatic growths upon the neighboring peritoneum. In the case of glandular cysts, there may be partial fatty degeneration of the wall, or even, according to Quénu,<sup>76</sup> rupture of small superficial cysts whose contents irritate the peritoneum. This author, in my opinion, attributes too much weight to the phenomena of osmosis caused by the colloid matter secreted by the vegetations or poured out by small cysts; this exp<sup>t</sup> needed to ac-

count for the ascites produced by the irritation of a pathological fluid. Ascites constitutes a real protection to the peritoneum when the serous membrane has been unable to isolate the irritating body by the production of adhesions. Some have considered the vascular richness of the tumors<sup>77</sup> to be the cause of the ascites; but this factor seems to me to be of small importance, since telangiectatic fibromata may exist without causing ascites. The characters of the ascitic fluid accompanying ovarian cysts often aid in its recognition. It is richer in solids than the ascitic fluid of cirrhosis (according to Méhu<sup>78</sup> two to two and one-quarter ounces instead of six drachms) and often contains characteristic cellular elements (Quénu). It may be yellowish (*citrin*) or tinged with blood, the latter characteristic seemingly corresponding to a greater degree of malignity of the tumor.

*Intra-cystic Apoplexy.*—Small hemorrhages frequently occur within the cyst, giving a dark and even chocolate colored appearance to the fluid. Hemorrhages so serious as to threaten life have even been observed; the cyst is then found to be distended with clots, and it may be impossible to find the point of rupture of the vessels.<sup>79</sup> Elongation and torsion of the pedicle predispose to hemorrhage.

*Inflammation.*—A cystic cavity may suppurate after it has been punctured for purposes of evacuation or exploration, the introduction of pathogenic germs being the cause of the process. To this cause also must be attributed so-called spontaneous inflammations, for the adhesions to the inflamed tubes seem really to permit the introduction of germs.<sup>80</sup>

Suppurative inflammation may follow mortification from torsion of the pedicle. Finally, after parturition, and under the influence of attenuated puerperal septicæmia, suppuration of dermoid cysts has been noticed.

*Torsion of the Pedicle.*—This accident, though infrequent, is not rare. The cyst may be seen free in the abdomen, quite detached from its former place of insertion, or else held by only a few filaments.<sup>81</sup> When this is the case, we usually have to do with polycystic areolar tumors, or dermoid cysts with thickened walls, having the consistence of solid masses. I have seen an excellent example of this nature. Baumgarten and Hofmeier have seen dermoid cysts that had become quite free from all attachments. If the tumor have not formed any adhesions before its separation, it becomes a foreign body, causing reactionary troubles in the peritoneum and ascites, which might be called acute.

In the contrary event, it may continue to live through its adventitious roots, which in their turn, however, may become the seat of the same troubles.<sup>82</sup> If torsion takes place slowly, in a chronic manner so to speak, it has been known to exercise a beneficial effect, and cause an arrest of development of the neoplasm, without causing any reaction. Fatty degeneration, with partial absorption, is produced; calcification has occurred. But as a usual thing, this progressive torsion is accompanied by acute attacks of peritonitis, and increase in the size of the cyst from hemorrhages. One of the rare results of torsion is gangrenous inflammation of the tumor; to produce it, the torsion must have occurred suddenly and caused mortification of the neoplasm and the intestinal adhesions which serve as a means of ingress to germs.

Intestinal occlusion is one of the possible consequences of torsion.

*General Peritoneal Infection—Metastasis.*—The metatypical proliferation of the epithelium of glandular cysts, upon which Malassez justly lays so much stress, colloid and carcinomatous new growths, are very similar in character to the atypical malignant neoplasms; it is therefore not surprising that from some influence yet unknown ovarian cysts should take on the characteristics of malignant tumors, spreading into the peritoneum or even farther, and recurring after removal. These various processes have been included under the somewhat vague, but at this date fully established, name of metastasis.<sup>83</sup> We can divide them into the two following classes:

A. Metastasis from spontaneous infection.

B. Metastasis from infection due to operations.

A. *Metastasis by Spontaneous Infection.*—The cauliflower growths of papillary cysts may remain for a long time within the cyst cavity; but at some given moment, whether from distention and rupture, or simply from erosion and perforation of a limited portion of their wall, these vegetations emerge upon the external surface of the cyst. From that time a new phase in the life of the cyst begins; on one hand, the protective epithelial covering having been broken through, the peritoneum is irritated and ascites produced; on the other hand, the neoplasm which has burst through its boundaries tends to spread, inoculating neighboring parts, in a fashion which has been compared to the contamination by contiguity (*de proche en proche*) by the auto-inoculation of mucous patches.

These vegetations are found in great number not only upon the



7. Lee: Intraligamentous Ovarian Cystoma with Papillomatous Growths Extending through the Cyst into Fundus Uteri. N. Y. Med. Record, xvii., p. 267.

8. Bauchet: Anatomie Pathol. des Kystes de l'Ovaire. Mém. de l'Acad. de Méd., 1858.

9. Cruveilhier: Anat. Pathol. du Corps Humain, Paris, 1830-1842. Virchow: Das Eierstock-Colloid. Verh. der Ges. f. Geb. in Berlin, 1848, Band iii., page 203. Rokitansky: Ueber die Cyste. Denkschr. der k. Akad. d. W. zu Wien, 1849, i.

10. Mayweg: Die Entwicklungsgeschichte der Cystengesch. des Eierstocks. Thèse de Bonn, 1868.

11. Klebs: Virchow's Archiv, Bd. xli., p. 4, and Handbuch d. pathol. Anatom., Berlin, 1873, page 789. Waldeyer: Die Eierstockskystome. Archiv für Gynäk., Bd. i., p. 252.

12. Slavjansky: Bull. de la Soc. Anat. de Paris, Dec., 1873, and Ann. de Gynéc., Feb., 1874, p. 126. Koster: Jahresbericht, 1873, i.

13. Schröder: Malad. des Org. Gén. de la Femme, French trans., 1886, p. 394.

14. De Sinéty and Malassez: Bull. de la Soc. Anatom., 1876, p. 540. Archives de Physiol., 1878, pp. 39 and 343; 1879, p. 624; 1880, p. 867; 1881, p. 224. There is less difference than might at first be supposed between the theory of these writers, and that of Waldeyer, as proved by this sentence of de Sinéty (Traité Pratique de Gyn., 2d edit., 1884, p. 713): "The formation of these cystic epitheliomata closely resembles what we know in regard to the mode of development of a normal ovary, at the expense of the invaginating epithelium upon its surface. We may even ask whether the penetration of the surface epithelium into the ovarian stroma is, from beginning to end, a recent process, or whether it be not the result of some embryonal error in the organ, a latent malformation whose consequences are shown at a later period. It is in accordance with this line of thought that so much stress has been laid upon the persistence of Pflüger's tubes observed in a few cases." Is this not a recognition of the probability of the theory?

15. Malassez: Bulletin de la Soc. Anatomique, 1874.

16. Paul Segond: Encyclopédie Internat. de Chirurgie, French ed., Paris, 1888.

17. Fischel: Arch. f. Gyn., xv., p. 198. The origin of the cells of the membrana granulosa is still a matter of debate. Waldeyer believes in a common origin of these cells and the ova from the germinal epithelium. But, according to His and Kölliker, the cells of the granulosa spring from the hilum, at the expense of the canaliculi of the Wolffian bodies. Consult on this subject, Kölliker: Entwicklungsgeschichte, Leipsic, 1879. His: Untersuch. über das Ei, etc. Zeits. f. Anat. und Entw., Bd. i., 1877.

18. Alban Doran: Clin. and Path. Observ. on Tumors of the Ovary, London, 1884, pp. 61 and 62, figs. 15 and 16.

19. F. Marchand: Beiträge zur Kenntniss der Ovarialtumoren, Halle, 1879. N. Fleischlen: Zur Lehre von der Entwicklung der papillären Kystome oder multilokul. Flimmerepithelkystome des Ovarium. Zeitschr. f. Geb. und Gyn., 1881, vi., p. 231.

20. Olshausen: Loc. cit. (3), p. 85.

21. Paralbumin is precipitated by nitric acid and redissolved by the addition of acetic acid. MacMunn (The Spectroscope in Medicine, London, 1880) has made some spectroscopic researches in this connection which have been so far without result.

22. Oerum: Kemiske Studier over Ovariecystevedsker, Copenhagen, 1884.

23. Huppert: Ueber den Nachweis des Paralbumins. Prag. med. Wochensh., 1876, No. 17. Hammerstein: Zeitschr. f. physiol. Chemie, vi., Heft 3, and Upsala Läkarefor. Forhandl., xi., 1881. See also Alfred Gonner: Ein Beitrag zur chemischen Diagnose der Ovarial-Flüssigkeiten. Zeitsch. f. Geb. und Gyn., 1884, Bd. x., p. 103. He concludes from conscientiously critical study, that it is as yet impossi-

ble to recognize the fluid of ovarian cysts chemically. Hammerstein's reaction is a valuable indication but not pathognomonic.

24. Quénu: Bull. de la Soc. de Chir., July 25th, 1888, p. 645.

25. Poupinel: Thèse de Paris, 1886.

26. Velitz, of Budapest (Archiv f. path. Anat. und Phys. und klin. Med., Bd. ciii., Heft 3) reports a curious case of dermoid cyst with a mamma. Woman of 40 years who had borne 12 children. Ovariectomy was performed for a dermoid cyst containing oily matter mixed with white hairs; upon the internal wall was found a sort of mamma as large as a child's fist; a little milk resembling colostrum was squeezed out from the nipple. The areola was pink and surrounded by a circle of hairs.

27. Lannelongue: Traité des Kystes Congénitaux, Paris, 1886.

28. P. Ruge: Obstet. and Gyn. Soc. of Berlin, January 10th, 1890. Centr. für Gyn., 1890, p. 99.

29. In the museum of clinical gynecology at Halle, there is a piece of a dermoid cyst taken from a goose, and containing several feathers.

30. Baumgarten: Virchow's Arch. f. path. Anat., Bd. cvii., 1887, p. 515. The finding of retinal epithelium had already been reported by Marchand: Bresl. ärztl. Zeitschr., 1881, No. 21.

31. Olshausen: Loc. cit. (3).

32. Mahot and Legros: Bull. de la Soc. Anatomique, 1867.

33. Lébert: Traité Prat. d'Anat. Path. Gén. et Spec., Paris, 1857, vol. i., 258. Fleischlen: Zeitschr. f. Geb. und Gyn., Bd. vi., p. 127 (note by Schröder) and Bd. vii., p. 448. Eichwald: Würzb. med. Zeitschr., 1864, p. 422. E. Martin: Berliner klin. Wochenschr., March 4th, 1872, No. 10. Kreis: Correspond. f. schweiz. Aerzte, 1872, No. 100. Holscher: Dissert. Inaug., Göttingen, 1878. Fleisch: Verhandl. der phys. med. Gesellsch. in Würzburg, 1872, Bd. iii., p. 111. Spencer Wells: Ovarian and Uterine Tumors, 1882, pp. 41 and 104. Lannelongue and Achard: Loc. cit. (27), pp. 57, 80, 128. G. Poupinel: Des Tumeurs Mixtes de l'Ovaire. Arch. d. Physiologie, vol. xi., p. 394.

34. Poupinel: Thèse de Paris, 1886, note elxiii.

35. The frequency with which purely dermoid cysts are met in certain parts of the head and neck is well known; on the other hand the complex tumors called teratomata are often met with at other points (sacral region, anterior mediastinum, palatine arch).

36. A. Fränkel: Ueber Dermoidcysten der Ovarien, und gleichzeitige Dermoides im Peritoneum. Wiener med. Wochenschr., 1883, No. 28 et seq.

37. Olshausen: Loco citato (3), p. 404.

38. Lannelongue and Achard: Loco citato 27, p. 128.

39. Follin: Thèse de Paris, 1850. Verneuil: Recherches sur les Kystes de l'Organe de Wolff. Mémoires de la Soc. de Chir., vol. iv.

40. Alban Doran: Loco citato (18), p. 49, fig. 10.

41. Mangin: Aperçu de l'État des Kystes para-ovariques à propos d'un Kyste Séreux du Ligament Large. Nouv. Arch. d'Obst. et de Gyn., June 25th, 1888.

42. De Sinéty: Traité Prat. de Gynéc., 2d edit., 1884, p. 866.

43. When speaking later on of small-sized cysts which are of little interest surgically, I will point out some cystic formations which beyond doubt spring directly from the Wolffian bodies.

44. Lawson Tait: Edinburgh Med. Journal, July, August, 1889.

45. Spiegelberg is said by De Sinéty to have found paralbumin (loc. cit., p. 810); but in that case was it not a papillary cyst of the broad ligament? It would be well to indicate this species of cyst, anatomically and clinically so well defined, by some more special name than that of parovarian cyst.

46. Alban Doran: Loco citato (18), pp. 51-55. According to Doran, these papil-

ovary, tube, and uterus, but upon the intestines, mesentery, parietal peritoneum, and even the walls of the aorta.<sup>84</sup> We may well ask ourselves whether in such cases all operative measures would not be necessarily inefficient, and what would be the course of the secondary growths when the primary tumors were removed. Still, numerous observations show that even under these circumstances a cure may follow; it seems as if the scattered vegetations underwent atrophy or a process of retrogression. In a case reported by Thornton,<sup>85</sup> of bilateral papillary cyst, which burst open and caused a dissemination of vegetative growths upon the peritoneum, a complete cure was established at the end of four years; in another, the patient became pregnant after an operation when the whole of the pelvic peritoneum was covered with papillomata; in a third case, where Thornton was obliged to leave a tumor as large as a walnut in the cul-de-sac of Douglas, at the end of three years this mass was found to have undergone no increase in size. Fleischlen and L. Tait report similar cases.

Metastatic infection of the peritoneum has been very rarely observed in glandular ovarian cysts.<sup>86</sup> It seems to follow spontaneous rupture of the cyst, and we then find in the peritoneal cavity small sacs, with or without accompanying gelatinous masses, grafted upon the epiploön or the intestines, or retro-peritoneal. I recently saw a case of this kind. The tumor was bilateral, polycystic, and there were metastatic growths in Douglas' cul-de-sac, besides a free cyst of the size of an orange which adhered to the intestines and doubtless came from the rupture of one of the ovarian tumors; there was slight ascites; the patient succumbed rapidly. Runge,<sup>87</sup> in a similar case, obtained a complete cure six months later. Cystic growths were scattered upon the epiploön, bladder, and posterior abdominal wall.

Metastasis has been noticed with dermoid cysts. Kolaczek reports an observation of Martin's, in which, during the course of an operation for dermoid cyst with thick, smooth walls, considerable ascites was met with, and several yellowish nodules of the size of peas were scattered upon the peritoneum; several of them contained hair of a light color. Fraenkel, in a case of Billroth's, also saw dermoid growths in the abdomen, associated with a cyst of this nature. There are cases in which the infection is not limited to the peritoneum, but invades the pleura, through the lymphatic vessels, after having infected the inferior surface of the diaphragm. In a case reported by Marchand,<sup>88</sup> the pleural tumors contained a gelatinous substance, and

alveoli lined with columnar epithelium of which some was ciliated. In another case, reported by Terrier,<sup>89</sup> the tumor of the diaphragmatic pleura possessed carcinomatous properties. In fact, these metastatic products of ovarian cysts may take on a malignant histological structure. Thus, a dermoid cyst may become the starting-point of an epithelioma which may invade the uterus, epiploön, duodenum, liver, spleen, and lungs.<sup>90</sup> Degeneration of dermoid cysts into malignant neoplasms, epithelioma, sarcoma, carcinoma,<sup>91</sup> has often been observed.

*B. Metastasis by Infection Following Operation.*—Many cases have been reported where a little while after ovariectomy gelatinous masses have appeared upon the peritoneum (myxoma peritonei), apparently developed from the dissemination of similar substances contained within the cyst. These masses are in the form of vitreous nodules, from the size of a hemp-seed to that of a walnut, disseminated or gathered into a mass which may be as large as a uterus at term. They have the yellow color of barley sugar or are grayish in tint, and delicate partitions of connective tissue, in which blood-vessels may or may not be present, may traverse them as in the vitreous body. Werth has demonstrated that these are not real myxomata, and proposes to call them pseudo-myxomata of the peritoneum.

Is the peritoneum inevitably destined to infection when there is an effusion of the contents of dermoid cysts? Two curious facts observed by Engström<sup>92</sup> show that there may be a perfect recovery, even after the abdominal cavity has been invaded by septic matter. We know, moreover, that, while contamination of the peritoneum by the colloid contents of proligerous cysts is of prognostic import for the success of an operation, yet it does not make that success impossible.<sup>93</sup>

#### BIBLIOGRAPHY AND NOTES.

1. Lawson Tait (The Pathological Importance of the Broad Ligament, Edinburgh Medical Journal, July, 1889) saw upon an enormous intra-ligamental cyst so dense a covering of unstriped muscular tissue that it looked like a gravid uterus.
2. De Sinéty and Malassez: Sur la Structure, l'Origine et le Développement des Kystes de l'Ovaire. Archives de Physiologie, 1878, p. 39 and p. 343; 1879, p. 624; 1880, p. 867; 1881, p. 224.
3. Olshausen: Die Krankheiten der Ovarien, Stuttgart, 1886, p. 64.
4. Quénu: Anatomie Pathol. des Kystes non-dermoïdes de l'Ovaire. Thèse de Paris, 1881.
5. Coblenz: Die papillären Adenokystomformen. Zeitschr. f. Geb. und Gyn., 1882, Bd. vii., p. 14. Das Ovarial-Papillom in path. anatom. und histogenet. Beziehung. Virchow's Archiv, 1880, p. 268.
6. W. Netzel: Hygiea, Bd. xlix., No. 3, 1887; reviewed in Centr. f. Gyn., No. 23, 1887.

83. Consult on this subject, W. L. Atlee: General and Diff. Diagnosis, etc., p. 372. Beinlich: Charité-Annalen, Bd. i., 1874. Mennig: Dissert. Inaug., Kiel, 1880. Werth: Pseudo-myxoma Peritonei. Arch. f. Gyn., Bd. xxiv., Heft 1. Thornton: Medical Times, February 19th, 1881. Netzel: Centr. f. Gyn., No. 6, 1883, and No. 6, 1884. G. Mayer: Charité Annalen, vii., 417, 1882. John William: Obst. Trans., London, xxiv., p. 93, 1882. A. Frankel: Wiener med. Wochensch., xxxiii., Nos. 28 to 30, 1883. Kolaczek: Virchow's Archiv, Bd. lxxv., p. 399. Moore: Transact. of Pathol. Society, London, vol. xviii., p. 190. Olshausen: Zeitschr. f. Geb. und Gyn., Bd. xi., 1885. Marchand: Beiträge z. Kenntniss der Ovarialtumoren, p. 9. Baumgarten: Virchow's Archiv, xcvii., p. 1. Schlegtendal: Centr. f. Gyn., 1885, No. 38. Poupinel: De la Généralisation des Kystes et Tumeurs Épithéliales de l'Ovaire. Thèse de Paris, 1886, and Archives de Physiologie, vol. 9, p. 429. Freund: Ueber Häufigkeit und Behandlung der bösartigen Eierstocksgeschwülste. 61. Versammlung deutsch. Naturforscher in Köln, 1888. Teichmann: Ueber maligne Ovarialtumoren. Dissert. Inaug., Jena, 1888. A. Hadjès: Contribution à l'Étude de la Généralisation des Epithéliomes Mucoides Kystiques de l'Ovaire. Thèse de Paris, 1889.
84. Friedrich: Ueber metastatische proliferirende Papillome der Aortenwand bei primären prolif. Kystomen des Ovarium, Kiel, 1888.
85. Thornton: Loc. cit. (83). Fleischlen: Berlin. klin. Woch., 1882, p. 92. Lawson Tait (Phila. Med. Times, 1884, vol. xv., p. 1) quoted by Gundelach: De l'Ascite Symptomatique des Tumeurs Ovariennes. Thèse de Paris, 1887.
86. Observations by Baumgarten and Schlegtendal: Loc. cit. (83).
87. Runge: Fall von glandulären Ovarialeystomen mit gelatinosem Inhalt und peritonealen Metastasen. Centr. f. Gyn., 1888, No. 15.
88. Marchand: Beiträge zur Kenntniss der Ovarialtumoren, p. 9.
89. Poupinel: De la Généralisation des Kystes et Tumeurs Épithéliales de l'Ovaire. Thèse de Paris, 1886, p. 154.
90. Babinski: Bull. de la Soc. Anat. de Paris, May, 1883.
91. Olshausen: Loc. cit. (3), p. 401. Krukenberg: Archiv f. Gyn., Bd. xxx., 1887. Pottion: Dissert. Inaug., Jena, 1887.
92. Engström: Ist das Eindringen von Dermoidcysteninhalte in die Bauchhöhle unbedingt schädlich? Centr. f. Gyn., 1885, No. 5.
93. H. Schmid: Ovarialeystenriss, Ovariectomie, Heilung. Centr. f. Gyn., 1887, p. 772. E. Neuber: Pseudomyxoma Peritonei. Dissert. Inaug., Erlangen, 1888. This study is based upon an observation of Frommel's: gelatinous cyst with accumulated masses similar to those within the peritoneum; ovariectomy; recovery. Eight similar cases are reported, with three cures.



## CHAPTER VI.

### ETIOLOGY, SYMPTOMS, COURSE, AND DIAGNOSIS OF OVARIAN CYSTS.

*Etiology.*—Cysts of the ovary are most frequently observed during the period of sexual activity. Yet it is undoubtedly true that not only do the germs of many of these tumors date from foetal life, but that the actual formation of the neoplasm has often begun at that time, to remain latent until it receives some impulse which causes it to develop. This certainly occurs in the case of dermoid cysts, and many observations tend to show that it also occurs with proliferous cysts (mucoid cysts of Malassez, cysto-epitheliomata, glandular and papillary cysts). Doran, Winckel, and De Sinéty have seen in the foetus or in an infant at term small cystic cavities whose significance and development are as yet unknown. Dermoid cysts may attain such a growth, even in a child, as to necessitate removal. Roehmer<sup>1</sup> successfully performed an ovariectomy for this cause in a child twenty months old, Bell<sup>2</sup> in a girl of thirteen years, Polotebnoff in a child of nine years; on the other hand, some ovarian cysts have developed only at the age of sixty-five or seventy-five.<sup>3</sup> I will return to this subject when speaking of the indications for ovariectomy.

Some curious cases of ovarian cyst have been noted as occurring in the same family; among sisters, for example (Simpson, Rose, Lever, Olshausen).

The affection is often bilateral. Out of one thousand ovariectomies performed by Spencer Wells, it occurred bilaterally eighty-two times (8.2%). The proportion is greater for papillary cysts, Olshausen estimating it at 77%; while for glandular cysts considered by themselves, it would be only 4%.

Scanzoni's view that chlorosis is an etiological factor is purely hypothetical.

*Symptoms.*—The onset is characterized by vague disturbances which do not differ from those described under the head of uterine symptoms. They are at first simply reflex troubles due to the congestion and stretching of the appendages. Later come pressure symp-

toms of the rectum, bladder, or nerves if the cyst be impacted beneath the peritoneum and unable to move freely in the abdominal cavity. These phenomena are often absent. Following this latent or metritic (pseudo-metritic) period, suddenly appears the period of tumefaction, when the abdomen becomes more or less distended. The general health now begins to be affected, and a period of decline precedes the accidents which will surely cause death unless surgical science interfere.

We distinguish two stages in the development of cystic tumors, each one characterized by well-defined physical signs: First stage: The tumor, which is small, is hidden in the pelvis, and recognized only by bimanual palpation. Second stage: The tumor has become ventral, and may be easily felt through the abdominal walls.

1. *Pelvic Stage*.—Usually, as soon as the tumor has attained twice or thrice the size of a normal ovary, its weight causes it to fall within Douglas' cul-de-sac; still, in some cases where retroversion of the uterus opposes a barrier, it may remain at the side or in front of the uterus. Bimanual palpation will determine its presence, and its situation and connections will show its ovarian nature; it is usually hard, because of the small size and great tension of the capsule, rarely elastic or irregular. Hegar's manœuvre (pulling down the uterus with a tenaculum, and using rectal touch or bimanual palpation) is often of assistance in finding the pedicle. When the tumor has a well-defined pedicle, it is very mobile and can be perceived through the vagina only when pressed upon from above downward. When included in the broad ligament, it seems to be one with the uterus, but careful examination will reveal a slight groove between them; we must not forget that the uterus is pushed to the side or behind, or even to the front. In the case of papillary cysts, the tumor is often bilateral, and we may exceptionally feel upon its surface, through the vaginal cul-de-sac, vegetations which resemble cocks' combs; there is usually some ascites.

In speaking of the pathology, I have already mentioned the existence of a well-defined type of cystic lesions of the ovary, for which I suggested the name of cystic disease. It is characterized by the number of sacs, their small volume, which usually limits the growth of the tumor to the size of a fist or a foetal head, and by the frequency of their occurrence bilaterally. Owing to their small size, these tumors remain indefinitely in the pelvis; by touch and bimanual palpation we feel them either upon the sides of the uterus or in the cul-de-sac

of Douglas, where they may be fixed by adhesions. One of the most constant symptoms which they cause is menorrhagia. L. Tait<sup>4</sup> incidentally but clearly pointed out this special clinical variety, which he considers to be a result of follicular cysts. He noted the frequency with which it accompanies uterine fibroids, but he also mentions (and I have observed several cases in point) that it occurs independently of other lesions. In the latter event, an exact diagnosis is rarely made, as we are more apt to think there is some tubal affection (hydro-salpinx) or hæmato-salpinx, which is more common and which, it must be confessed, is difficult to differentiate from it.

2. *Abdominal Stage.*—The external characters of the tumor vary greatly when it may be felt at a certain height above the pelvis. If the patient be very fat, or if she be a nullipara with firmly contracted abdominal walls, anæsthesia may be useful to cause relaxation and permit of a careful examination of the relations of the cyst. It is equally useful in the first or pelvic stage of the tumor. By abdominal palpation we feel a spherical tumor well-defined superiorly and laterally, less marked inferiorly; an irregular shape, or protuberances upon the surface, usually indicate a polycystic tumor; the larger the tumor, the more elastic and less resistant does it feel; fluctuation, previously non-appreciable, is often felt after the administration of an anæsthetic. Percussion over the tumor gives dulness; it must be very lightly done, otherwise we will get a sonorous note transmitted from the intestines. This neighboring sonorous body often makes it difficult to outline the cyst with any great exactness by the use of the plessimeter.

By touch and bimanual palpation we usually find the uterus anteverted, just in front of the pubis, and pushed slightly to the opposite side from that of the cyst; the cervix is drawn upward and not easily accessible; it often seems to disappear owing to the stretching of the vaginal culs-de-sac. The sound will show decided elongation of the uterine cavity. Later, as the cyst increases in size, it will push the uterus backward (Peaslee). Finally, there are some cases where the uterus is pushed downward; I had a case of this kind, in which the patient was cured after I had performed ovariectomy with fixation of the pedicle into the abdominal wound. In large cysts of the broad ligament, the uterus may be completely pushed to one side.

If the cyst attains enormous dimensions, the abdominal walls become thin and striated, the linea alba is widened, the umbilicus protrudes. Dilated veins are seen upon the walls, especially in the

region of the iliac fossæ, while in the ascites of cirrhosis they are most prominent in the supra-umbilical region. When the tumor extends beyond the umbilicus, fluctuation is easily felt over the greater part of its area, and is most distinctly felt in thin-walled parovarian cysts. In determining the amount of its repercussion, we get an idea of the size of the sacs, and if there are several centres of fluctuation we may affirm that the tumor is polycystic. Toward the sides we often find solid masses, which feel like a placenta; these are areolar and colloid microcystic conglomerations. Percussion elicits flatness over an irregularly spherical area; convex above, separated by a zone of resonance from the hepatic dullness, unless indeed the great size of the tumor has united the two dull areas. Intestinal tympanitic resonance surrounds the tumor. The resonance of the stomach may be diminished, but may always be found in the epigastrium and on the left side of the thorax. A change of position does not affect the dullness. In extreme cases, the costal cartilages and the xiphoid appendage are bent, the liver becomes horizontal and is pushed into the concavity of the diaphragm, the heart is pushed upward, and the abdomen projects into the thorax. It is no longer cylindrical, but projects anteriorly, and slopes by a gentle curve from the chest, which seems to be merely an appendage to it. Pressure upon the aorta and the crural arteries may cause vascular souffles which are of no importance.

There is one sound which is perceived more by the hand than by the ear, which is like the crepitation of crushed snow. According to Olshausen, it is due to the displacing of colloid matter either in one of the cavities or upon the surface of the cyst if it is ruptured. I think that simple friction of the peritoneum gives the same sensation, and I do not attach much importance to it.

Menstrual disorders are more rare than we should imagine *à priori*. Since large cysts are usually unilateral, the remaining normal ovary maintains a regular condition of the function.

Sterility is an inevitable result only when both ovaries are affected, and we know that ovarian cysts often complicate pregnancy. Gallard<sup>5</sup> studied sixty-nine cases of cysts in order to determine what influence was exerted upon menstruation. Once out of every five cases there was diminution of the flow or delay in its appearance; once out of eight, irregularity, pain, or increase of the flow. We have already mentioned the fact that menorrhagia often occurs in the case of cysts impacted in the immediate neighborhood of the uterus. After the

menopause, cases have been noticed of congestive uterine phenomena causing the reappearance of a more or less irregular flow of blood<sup>6</sup> which leads the patient to believe in a return of the menses. Under the influence of ovarian as well as uterine tumors, there is often a reflex swelling of the breasts with pigmentation of the areola as in pregnancy. A milky secretion has been noticed, even in quite young girls. We must be careful to make a distinction between the pressure phenomena in the early stages, which appear only when the tumor is imprisoned in the pelvis (cysts within the broad ligament, and retro-peritoneal cysts), and the pressure symptoms caused at a more advanced stage by the weight and size of the cyst rather than by its relations.

Pressure upon the bladder often produces incontinence of urine in the early stages of cysts within the broad ligament; and sharp pain from pressure upon the nerves may arise under the same circumstances. Pressure symptoms, as a usual thing, are not marked until the tumor is so large as to distend the abdomen. Then there may be vesical troubles, frequent desire to urinate, from diminished size of the bladder. Constipation is the rule, from pressure upon the rectum and interference with the physiological efforts of defecation. Interference with the normal dilatation of the stomach and with peristalsis of the intestines causes anorexia and vomiting, and contributes to the advent of marasmus. When the tumor reaches very high in the abdomen, the movements of the diaphragm and even of the ribs may be seriously embarrassed, causing painful dyspnoea and cyanosis. Another cause of dyspnoea which is frequently not recognized is the compression of the ureters, causing chronic uræmia. We can scarcely exaggerate the importance of this complication, nor the necessity for careful examination of the urine.<sup>7</sup>

The cardiac affections noted in these cases may, perhaps, be due to the renal disease. I dwelt at length upon this subject in the chapter upon Fibroids, and need not repeat the details in this connection. Varicosities, hemorrhoids, œdema of the extremities, purpura, pendulous belly, need no more than a passing mention.

As soon as the cyst attains a certain size, the columnar epithelium which surrounds and protects it desquamates in places, and then adhesions are produced from friction. They are formed especially upon the anterior wall, which is the one most in contact with a resistant surface, but they may grow in connection with every organ contained within the abdomen. This result of partial peritonitis takes

place quietly and without any febrile symptoms, unless indeed it be caused by torsion or rupture of the cyst, in which case all the signs of a more or less severe inflammation may be manifested.

The general health is rapidly impaired. Two chief factors are concerned in this gradual decline of strength: compression of the various portions of the digestive apparatus, which, joined to the reflex dyspepsia observed in the course of all utero-ovarian diseases, prevents repair of the constant tissue waste; and compression of the ureters, which, though it may not for a long while cause albuminuria, does cause serious uropoietic disturbances, and adds to the malnutrition of the system, long before it is clinically recognized. Pressure upon other organs, causing pain and sleeplessness, act in the same way by adding to the general enfeeblement. The patients become greatly emaciated, but I cannot see that the facies of ovarian disease, so strongly insisted upon by some writers as almost pathognomonic, are specially marked.

*Accidents.—Inflammation, Suppuration.*—Temporary elevation of temperature and sensitiveness over the abdomen, in women suffering from ovarian cyst, indicate acute inflammation, either around or within the cyst. Suppuration of the cyst itself will cause regularly recurring and intense fever, with chills and sweating, accompanied by intense pain. A slight effort of memory will probably recall the cause of these accidents (contusion, puncture, torsion of the pedicle).

*Torsion of the Pedicle.*—This accident was first pointed out by Rokitsansky.<sup>8</sup> Many studies have since been made of this especial point. Thornton<sup>9</sup> has recently collected the reports, adding the results of his large personal experience. Out of 600 ovariectomies he found torsion of the pedicle 57 times. This accident is less frequent than in Rokitsansky's time. It was then about 13%, and is now about 9.5%.<sup>10</sup> This is accounted for by the fact that at the present day cysts are operated upon at a much earlier stage. In the etiology we must mention pregnancy; out of six cases of cyst complicated by pregnancy, upon which Thornton operated, torsion was present five times, and in nine cases the acute symptoms were first manifested after labor or abortion. In four instances there was arrest of menstruation from cold; four followed puncture of the cyst; in eight cases there was no discoverable lesion. Torsion of the pedicle has been produced by exploration of a very movable tumor (Olshausen, Mundé) and by the change of position due to evacuation of the cyst. Any-



thing adding to the mobility of the tumor—as ascites, length and slenderness of the pedicle—is a predisposing cause.<sup>11</sup> Dermoid cysts are especially liable to it, however movable they may be, because of their weight.

Lawson Tait has seen torsion more often upon the right side, Olshausen on the left. Veit, Röhrig, and Thornton have seen it on both sides.

If this torsion is slowly acquired, there may be gradual decrease in the size of the tumor, which is rather a favorable occurrence than an accident. But if it occurs suddenly, sharp pain and signs of peritoneal reaction are at once manifested, and soon followed by peritonitis of varying intensity. It may be rapidly fatal or assume a dropsical character. Meteorism and acute ascites are also developed. Sometimes these accidents disappear in the course of a few days. Olshausen believes that there may be temporary torsions of the pedicle; he has seen two examples of it, which he thinks conclusive. Finally, the febrile symptoms may continue because of an absorption of the products of slow mortification of the tumor (septic intoxication rather than infection), and the patient dies of marasmus and cachexia.<sup>12</sup> Rupture of the cyst often occurs at the same time as torsion of the pedicle; the latter is often complicated by extensive internal hemorrhages, the arterial supply continuing, while the veins are obliterated by the torsion. These hemorrhages add acute anæmia to the grave condition of the patient already existing. Symptoms of a localized peritonitis around the cyst soon declare themselves, so that the formation of extensive adhesions is one of the most frequent results of torsion.

*Rupture of the Cyst.*—The rupture of small cysts due to follicular dropsy seems to be of frequent occurrence and little importance; it may arise by spontaneous dehiscence.<sup>13</sup>

As to the large cysts, their rupture is due either to traumatism, a blow upon the abdomen, a fall, the strain caused by vomiting,<sup>14</sup> or to wearing away of the wall, or fatty degeneration caused by thrombosis. This accident occurs most frequently in the case of gelatinous cysts, and is often preceded by torsion of the pedicle. Erosion of the sac by papillary growths may be another cause of the rupture.

The perforation occurs into the peritoneal cavity or into some neighboring organ. The former is the more frequent. The fluid may be reabsorbed without causing much reaction, if it be but slightly irritating, as in serous cysts.<sup>15</sup> Out of 127 cases the reports of which were collected by Nepveu,<sup>16</sup> there were 43 recoveries after

the lapse of some time, 21 cases of temporary disappearance, and 63 deaths. Death may be so rapid that it seems due to septic intoxication from absorption of the fluid; or it may be preceded by the symptoms of acute peritonitis.<sup>17</sup>

Rapid disappearance of the tumor, change of form of the abdomen, with the signs of a free collection of fluid in the abdominal cavity, which has to be pushed aside by the hand in order to reach the remains of the cyst, are the pathognomonic symptoms of the accident, often ushered in besides by swooning or sharp pain. If the patient survive, there may be signs later of peritoneal irritation with ascites. In rare cases, the rupture may be latent and accompanied by no symptoms sufficiently marked to attract attention.<sup>18</sup>

This fluid may, moreover, be imprisoned by false membranes, and form a new intra-peritoneal cyst.

Abundant diuresis and diaphoresis have been noticed in cases of intra-peritoneal rupture of ovarian cysts. Anasarca also has been seen. Küstner<sup>19</sup> calls attention to a curious symptom, peptonuria. Rupture into the intestines usually occurs at the rectum or colon; if there have been suppuration of the cyst, relief is experienced at first, but a cure is rare; on the contrary, the intestinal contents are liable to infect the cystic cavity and bring about septic fever.

In a very few cases, the stomach or small intestines have been the seat of evacuation. Severe vomiting was the first sign in a case of perforation of the stomach reported by Portal. Where the intestines are perforated, diarrhoea is the initial symptom. A rupture externally by fraying the abdominal walls below or at the umbilicus has been observed, and is rather favorable than otherwise. Rupture into the vagina or bladder<sup>20</sup> is rare, and is characterized by an evacuation of the fluid through these organs.

Evacuation of these cysts through the tubes after the formation of tubo-ovarian cysts, as mentioned above, might be included under the head of rupture of cysts. The evacuation is usually intermittent.

Internal strangulation may occur during the development of ovarian cysts, from excessive pressure upon the intestines, by their twisting about the pedicle, which is often twisted itself, or finally from peritoneal adhesions becoming attached to the tumor; in the last case diminution in the volume of the cyst by puncture may have a fatal effect.

The occurrence of pleural complications has been so positively asserted that it deserves mention. According to Terrier,<sup>21</sup> these compli-

cations may precede or follow surgical interference, and are by no means exceptional. Demons<sup>22</sup> found them nine times out of fifty cases, and he contradicts the generally held opinion that pleural effusions indicate malignity of the neoplasm. He considers that the impeded lymphatic circulation of the abdomen reacts upon the pleura beyond and through the diaphragm.

*Prognosis.*—"When ovarian tumors," writes Spencer Wells,<sup>23</sup> "attain such a size that the general health is affected, the length of life granted to the patient will probably not exceed two years, and these two years usually consist of a series of troubles, even of torture and despair. The cases in which expectant treatment and successive punctures have been able to prolong life for several years are great exceptions to the foregoing rule." Yet we should recognize the fact that in some rare cases the course of the disease may be very slow. T. P. Frank speaks of a patient of eighty-eight years who had had a cyst since the age of thirteen. It was in all probability a dermoid cyst. Olshausen observed a cyst, probably of the same nature, in a woman of forty-eight, which had been there for nineteen years. Hyaline parovarian cysts or unilocular cysts of the broad ligament may rupture into the peritoneum several times in succession, with quite a long respite after each rupture. On the other hand, proliferous cysts may, after remaining quiescent for a long time, suddenly take a rapid course. Hyaline parovarian cysts of the broad ligament develop very quickly.<sup>24</sup> After their first appearance, the growth of papillary cysts may be arrested for a considerable period; but the appearance of ascites, showing that there has been a perforation of the sac by vegetations, indicates that a fatal issue is imminent.

An absolute or relative spontaneous cure is not an impossibility. Intra-peritoneal rupture often brings about the cure of parovarian cysts. Gradual torsion of the pedicle may exceptionally cause atrophy of proliferous cysts by diminution of their walls and calcification.

Death is the ordinary result of cystic development unless there be surgical interference. Marasmus, peritonitis, embolus, are the three chief causes of death. Suppuration from repeated puncture or ill-timed treatment used to be frequent. What influence has ascites upon the prognosis? It is without doubt an unfavorable occurrence, since it is met with in papillary cysts when the vegetations have perforated the sac, and in glandular cysts when rupture occurs or when there is torsion of the pedicle. Still, the reports of numerous cases show that this complication is not necessarily fatal, and L. Champion-

nière,<sup>25</sup> who has never seen a case of recovery from ovarian tumor accompanied by ascites, has evidently happened to see a series of unfortunate cases.

Another question which is still shrouded in darkness is that of the benignity or malignity of papillary cysts. Many cases where they have been removed have resulted in a cure. Eleven years ago I operated upon double papilloma<sup>26</sup> of the ovaries, accompanied by ascites, in a young girl, who is now completely restored to health. I mentioned other similar cases when speaking of metastasis. On the other hand, the fact of the frequent occurrence of metastasis or even of generalization of papillary cysts, which assume a malignant type, should make our prognosis very guarded. There is probably some element present which the microscope is unable to reveal. It would seem as if the histological instability of these neoplasms, the ready transformation of their columnar epithelium into metatypical or atypical epithelium, places these cysts in a state of constantly imminent malignity.

Cohn,<sup>27</sup> out of fifty cases of papillary cyst, which were carefully followed after ovariectomy, found twenty which seemed to him to be anatomically malignant, and in fact a microscopic examination will never permit of our asserting that such growths are clinically benign. It is better always to expect the worst, and to be on the lookout for general peritoneal infection. Poupinel<sup>28</sup> also advises this caution.

Glandular cysts may undergo cancerous degeneration. Hofmeier<sup>29</sup> and Cohn<sup>30</sup> have pointed out that a racemose appearance of the cystic masses often indicate malignity. Certain clinical symptoms leave no doubt in such cases; these are: Sudden development of a tumor which has already existed for some time; rapid emaciation and cachexia; multiple adhesions, especially in the pelvis; œdema of the lower limbs and abdominal walls out of proportion to the size of the tumor and the amount of ascites present; pleuritic complications, etc. The prognosis of operation for malignant tumors showing these symptoms is very unfavorable. Still, as cases of permanent cure have been known to follow where it seemed impossible, we should operate wherever there seems to be any chance of success. Leopold,<sup>31</sup> in view of this possible degeneration, makes it a rule to remove any ovarian tumor as soon as it appears, especially if it be bilateral.

*Diagnosis.*—A. *Pelvic Tumors.*—In the earliest stages of ovarian cysts, it is difficult to distinguish them from other tumors situated by the sides of the uterus. A sessile cyst of the broad ligament might

be simulated by an inflammatory nodule of peri-metro-salpingitis. A remembrance of previous symptoms, the course of the disease, with the existence of inflammation of the tubes and ovaries, will prevent error. These tumors are, moreover, less sharply limited, more sensitive to pressure, and subject to more rapid changes of size. A small pelvic hæmatocele shows fluctuation at first, but does not give the sensation of an encapsulated tumor, especially laterally, where it always spreads out more. Later it becomes hard, while the manner of its appearance, with the intense peritoneal reaction which marks the onset, are very diagnostic. The extra-peritoneal variety may be difficult to distinguish from a beginning cyst of the broad ligament, except by the course of the swelling, which shows a tendency to absorption. Tumors of the tubes, especially hydro-salpinx, may cause perplexity. A bilateral lesion would seem to indicate their presence; oftentimes laparotomy alone, which is indicated in either case, can decide the question. Extra-uterine pregnancy<sup>23</sup> in the beginning has few distinctive symptoms, although it usually causes amenorrhœa and congestion of the genital mucous membrane; later it is characterized by special signs, which will be described in another chapter.

Retroflexion of the gravid uterus at the third and fourth months is to be suspected only when there are signs of beginning pregnancy, and when the tumor is situated in the posterior cul-de-sac and causes acute pressure symptoms (retention of urine, constipation); finally, if it be of solid consistency and continuous with the cervix, which is far forward, attempts at reduction will settle all doubts upon the subject. The exact position of the uterus should always be determined before deciding that there is a tumor independent of this organ. I consider stercoraceous tumors worthy of mere mention only.

B. *Abdominal Tumor*.—Pregnancy<sup>23</sup> deserves the first mention, for a mistake in regard to it would be the most fatal of any. An error is most likely to be committed when there is hydramnios, for then we can neither palpate the fœtus nor hear the foetal heart sounds.<sup>24</sup> In order to avoid the opposite error—of mistaking a cyst for a gravid uterus—we should never be satisfied with probabilities, but seek for absolutely certain signs; we must remember that amenorrhœa, swelling of the breasts, and even a delusory subjective sensation of foetal movements (produced by borborygmus) may all exist in a case of ovarian tumor.

The diagnosis will be settled<sup>25</sup> only by a perception of the movements and hearing of the foetal heart sounds by the surgeon. positive



identification of foetal parts, sensation of contraction of the gravid uterus (Braxton Hicks), ballottement, and, toward the end of pregnancy, pelvic engagement of foetal parts. The use of the sound is both dangerous and useless. We must not forget that pregnancy and a cyst may coexist, in which case the surgeon's task becomes complicated; the fluctuating mass and the exact situation of the position of the foetus should be carefully studied by the aid of auscultation and palpation. The error of thinking that there is a cyst where

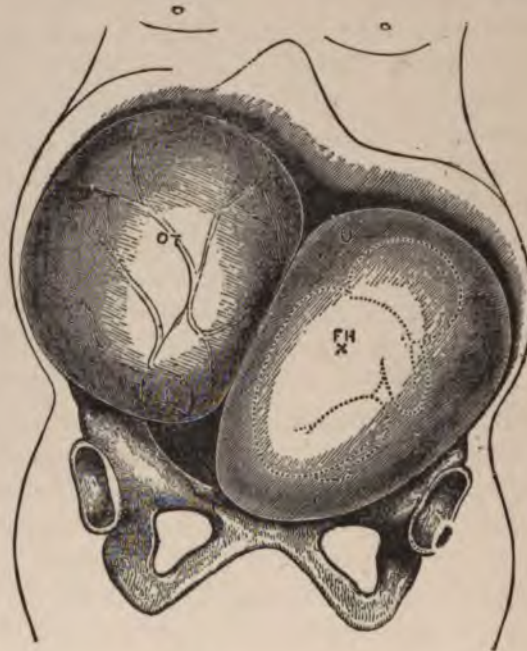

FIG. 41.—OVARIAN CYST COMPLICATED BY PREGNANCY. *OT*, Cyst pushed out of the pelvis by the uterus *V*, which is pushed against the pelvic walls; *FH*, auscultatory centre for the foetal heart sounds.

pregnancy exists is far more serious than the opposite blunder;<sup>36</sup> and when in doubt we should always await developments. It is unnecessary to say that exploratory puncture is more dangerous than an exploratory incision.<sup>37</sup>

Ascites may simulate a large cyst, which fills the abdomen and is indistinctly outlined. I will recall the signs of effusion of fluid within the peritoneal cavity; the abdomen is more spread out, less acuminated, than in cysts; flatness is found in the dependent portions, and limited superiorly by a concave line (Fig. 42 and Fig. 43). In a position of lateral decubitus, it gravitates to the side and to the iliac



fossæ, while the tympanic note appears upon the opposite side, where it did not previously exist; this displacement of the fluid is very characteristic if we can but find it, as is the fluctuating sensation transmitted from one side of the abdomen to the other. Some cases present greater difficulties of diagnosis, where, for instance the ascites is of rapid development, the abdomen distended, the skin smooth, shining, and striated, non-depressible, giving a sensation of undulation and the returning shock rather than of clear fluctuation. Dulness may not be systematically present in the dependent portions; the contents are irregularly situated and not easily displaced by a

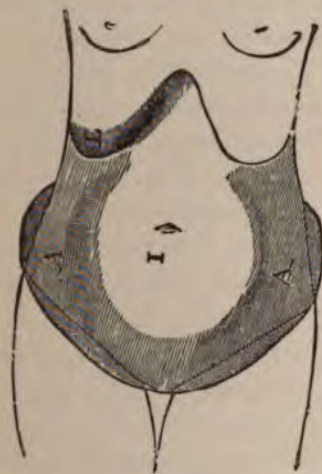

FIG. 42. OUTLINE OF AREA OF DULNESS IN ASCITES. *I*, Intestinal resonance; *L*, hepatic dulness; *A.A.*, dulness of the flanks.

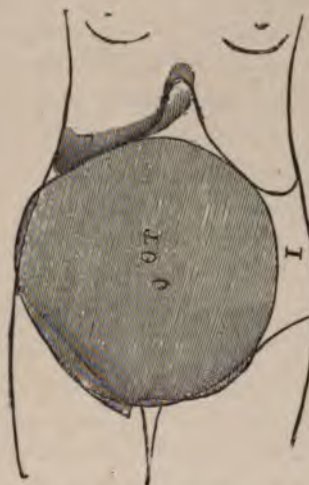

FIG. 43. DULNESS IN A CASE OF OVARIAN CYST. *I*, Intestinal resonance; *L*, hepatic dulness; *OT*, dulness over the cyst.

change of position (Duplay).<sup>88</sup> But the rapid increase in size of the abdomen, œdema of the lower limbs, decline of the general health and the absence of a previously existent tumor are all symptoms that will help the surgeon in making a correct diagnosis. Another sign to be looked for is the mobility of the uterus, which is present in ascites and absent in large cysts. Finally we must examine into the conditions of the viscera (liver, heart), disease of which usually gives rise to ascites.

Difficulties of diagnosis are the greatest in tubercular or cancerous peritonitis; for dropsy of the peritoneum may then be encysted by adhesions. In the first case, signs of intestinal and pulmonary tuberculosis, irregularities in the shape of the abdomen due to meteorism interfered with by adhesions, the *cri intestinal* (Guéneau de Mussy)

cannot by palpation tell these the difference: in the case of cancer we have the presence of irregular masses dependent from the condition of adhesion to surrounding parts and rigid character.

Puncture may be of real service in these cases to allow of an examination of the fluid and to facilitate palpation of the abdomen which sometimes were feared after the act. Yet at the present day we scarcely make it for we have learned its drawbacks. If we decide to perform it, the general precautions are to be taken: the rectum and bladder are to be purified by flame; instruments of small calibre are to be used for aspiration, the wound carefully closed, and the abdomen immediately bandaged. Puncture with vital evacuation of the fluid is less grave with a large tumor than with a small one, for the retraction of the serous prevents effusion of the fluid into the peritoneal cavity. A cyst punctured with Potain's apparatus should be emptied very slowly. We may replace the vacuum by the use of a simple siphon made by attaching to the cannula a long rubber tube. The size of the trocar should not be greater than that of the instrument used for hydrocele. The site chosen for the puncture is in the middle of a line going from the linea alba to the anterior superior spine of the ilium, or else the linea alba itself; the bladder is to be evacuated beforehand: we must carefully cleanse the abdominal walls with soap and bichloride, and be sure that the spot to be punctured is absolutely dull on percussion.

An examination of the fluid usually suffices to establish the diagnosis; viscosity and a brown, green, or black color are the characteristics of cystic fluid; a clear fluid non-coagulable by heat comes probably from a parovarian hyaline cyst of the broad ligament or from a hydatid cyst. In some cases examination of the fluid does not settle the question,—where, for instance, it is tenacious, yellowish, amber-colored, or tinged with blood: both ascites and some kinds of cyst show these characters. I spoke above of the hopes raised by the discovery of the presence of paralbumin, and of how they had been disappointed.

(Yet the finding of paralbumin points to the probable existence of a cyst. If the liquid spontaneously coagulates, the chances are in favor of ascites although this sign is not absolutely pathognomonic, any more than the foregoing. Klob, Martin, Westphalen, Scanzoni, Olshausen, have seen spontaneous coagulation in the fluid from an ovarian cyst. A proportion of solids greater than  $\frac{3}{4}$  iij. 3 ij. to the quart favors the diagnosis of cyst [Méhu, Quénu]. Microscopical examination, to which Spiegelberg and Waldeyer attach great impor-

tance, demonstrates in the ascitic liquid the presence of amoeboid cells, pavement epithelium, and blood-corpuscles, but never columnar epithelium, which is often found in glandular cysts; as to papillary cysts, the anatomical elements contained within their fluid contents are usually entirely destroyed.)

Palpation of the abdomen after puncture, which must be cautiously performed, gives valuable information; by it we may recognize the ovarian tumor, and also determine other changes of the viscera which were hidden by the effusion of fluid. We must not forget that ascites may complicate a cyst which has ruptured or a papillary cyst with external vegetations; there will be symptoms of both lesions; we may have a peculiar sensation of ballottement, due to the floating of the cyst in the ascitic fluid, like a piece of ice in water.

Puncture of a cyst done with even the greatest precautions is by no means a harmless operation. Partial evacuation may be followed by an effusion of the fluid into the abdomen, and fatal peritonitis;<sup>39</sup> the neglect of antiseptic precautions or some unknown influence may bring about suppuration of the cyst. This has been noticed particularly in connection with dermoid cysts; I have seen one case, which was followed by cure. Grave hemorrhages have been known to occur from wounding the large blood-vessels of the abdominal walls or of the tumor. Weakening of the cystic walls may result from the puncture and permit the exit therefrom of papillary vegetations, with consequent infection of the peritoneum.<sup>40</sup>

Uterine fibroids have often been simulated by oligocystic tumors with gelatinous contents, which give them the same elastic consistence; this error is especially liable to occur if absence of a pedicle cause these tumors to move by movements imparted to the uterus, as though they formed a part of it. Anæsthesia will often permit the observation of fluctuation, which should be carefully felt for by bimanual palpation, and the connections between the tumor and the uterus accurately identified. Great increase in size of the uterine cavity, shown by the sound, points toward a fibroid; still, an elongation of an inch to an inch and a half may be produced by the ascension of and traction exerted by the ovarian tumor. Fibro-cystic tumors of the uterus are especially apt to cause an error of diagnosis. The first cases of hysterectomy, we remember, were done under the supposition that an ovariectomy was to be performed.<sup>41</sup>

Hæmatometra is recognized by its situation and special etiology.

Vesical distention has been the source of numberless errors, which

may be avoided if the surgeon himself will employ the catheter before examining. In one case, I saw a distended bladder which reached to the epigastrium; I had been called in to puncture this false cyst in a patient suffering from general paralysis. Spencer Wells, Atlee, and Emmet have all reported remarkable cases of this kind.<sup>42</sup>

Renal tumors, hydronephrosis, hydatidiform cysts, etc., have given rise to mistakes. We should ascertain whether the tumor is fixed in the hypochondrium, and free inferiorly, permitting one to pass the hand beneath it quite far above the pubis; also whether the intestines, especially the colon, are interposed between the tumor and the abdominal wall. When the tumor fills the abdomen, these signs will be absent: even then, however, the situation of the colon is of importance (Nélaton). It has been suggested that, in order to make this sign very marked, the tumor should first be partially emptied by puncture, and then effervescent enemata be administered in order to distend the large intestines with gas (Simon). Pawlik<sup>43</sup> attaches great value to the persistence in the kidney of its characteristic shape, which can be felt after puncture. The development of a tumor dating from infancy points toward hydronephrosis and cancer of the kidney. Pus and blood are to be looked for in the urine. The exploration of the kidney region by the introduction of the whole hand into the rectum has sometimes furnished valuable information (Fraenkel), but may cause injury to the patient unless the surgeon's hand be exceptionally small and flexible. Examination of the fluid obtained by puncture sometimes settles all doubts, but may only increase them if the liquid be not very characteristic. Urea may be absent in hydronephrosis and present in ovarian cyst; the same may be said of uric acid: still, a large proportion of these products would decidedly point toward renal disease. Finally, sounding the ureters by means of Pawlik's or Simon's method should not be neglected as a last resort.

I will simply mention tumors of the liver and spleen (cyst, hypertrophy), as they are very rare; the diagnosis, when difficult, can be made only by a careful consideration of the relations, sometimes by exploratory incision. Tumors of the mesentery<sup>44</sup> and of the omentum (cysts, lipomata) and echinococcus of the abdominal cavity<sup>45</sup> are usually recognized by puncture or exploratory incision; the latter is to be preferred.

Tumors of the abdominal wall sometimes cause errors, which could be avoided by the use of anæsthetics.<sup>46</sup>

Pseudo-cysts, phantom tumors, tympanites associated with partial contraction of the abdominal muscles and superabundance of fat in any particular spot, sometimes cause the most extraordinary and unheard-of errors, especially in hysterical patients. Oftentimes the abdomen has been opened in such cases, more often still one has been upon the point of doing so.<sup>47</sup> In a case of Krukenberg's,<sup>48</sup> lordosis caused the error. An exceptional case is that of Reeves Jackson,<sup>49</sup> in which puncture and then laparotomy were performed under the supposition that there was a cyst, when it was a case of enormous dilatation of the stomach; they went so far as to incise the viscus. The patient died.

The best way to avoid error in doubtful cases is first to anæsthetize the patient and then carefully to palpate and percuss.

*Exploratory Incision.*—In the event of failure of all other methods of diagnosis, shall we open the abdomen to ascertain the nature of the tumor and operate, if possible, at the same time? Upon this point Lawson Tait<sup>50</sup> has a positive system; he always prefers incision to exploratory puncture; out of ninety-four such cases he had but two deaths. He makes a very small incision, large enough for the introduction of two or three fingers only and this undoubtedly accounts for the exceptionally good results obtained. Terrillon,<sup>51</sup> in a more extended abstract of cases from many sources, found twenty-one deaths in a hundred, which seems to me too high a rate, in consideration of the great progress made in technique of late. We must remember that under the name of exploratory incision, used for the sake of euphemism, have been included many unfinished operations which were undertaken with great deliberation.

Now, it is not so long since mere incision of the abdomen was considered a very grave step; once done, operators were not content to close the wound without an attempt at extirpations, even under conditions before which we should hesitate at the present day; the statistics, while correct, may lead us to take too dark a view. For my part, I am a decided advocate of exploratory incision, when it seems to be the only method of establishing the diagnosis.

*Diagnosis of the Variety of Cyst.*—The previous considerations may aid in deciding this point; I will simply give a *résumé* of the principal points.

A large and nodular tumor, with irregularities in the consistence of the nodules, is a glandular cyst. The presence of ascites (if there be no symptoms of rupture), irregular and papillary masses in the



cul-de-sac of Douglas, and the presence of a tumor upon both sides point to a papillary cyst. Easily appreciated and superficial fluctuation throughout the whole extent of the tumor, slow course of the disease, an almost perfect general condition, even when the tumor is large, intimate connection between the tumor and the uterus, whether the cyst appear to be within the broad ligament or attached to a short pedicle, are characteristic of hyaline parovarian cyst. The possibility of feeling the ovary and tube upon the same side as the tumor has been considered pathognomonic. For the recognition of dermoid cysts<sup>52</sup> we have the possibility of making an impression upon a tumor filled with fatty matter, or even of hearing the friction of the contained hairs.<sup>53</sup>

*Diagnosis of Adhesions.*—For the recognition of parietal adhesions, Spencer Wells notes whether a change of position on the part of the patient, or respiratory movements, causes motion of the neoplasm. In moving the abdominal walls in front of the tumor, we notice whether the umbilicus glides easily over it, and we may hear a grating sound, or a sound like the creaking of new leather, which indicates some action of adhesive peritonitis. Any tumor which has long been of large size is usually adherent to the anterior abdominal wall or to the epiploön unless there be some ascites present. Adhesions to the viscera can be suspected only when there are external signs of acute peritonitis after puncture, torsion of the pedicle, or rupture of the cyst.

#### BIBLIOGRAPHY AND NOTES.

1. Roehmer: Deutsche med. Wochenschrift, 1883, No. 42. It was a case of teratoma (dermoid cyst) situated in the middle of the space which intervenes between the umbilicus and the ensiform cartilage.
2. Bell: Lancet, 1887, 1,008. Polotebnoff: Ejened klin. Gaz., St. Petersburg, 1887, p. 209.
3. Fancourt Barnes: Provincial Med. Jour., April, 1888, p. 158. Davis: British Gyn. Jour., 1887, p. 413. Pinnoek: Australian Med. Gaz., Sydney, 1887, p. 158.
4. L. Tait (Diseases of the Ovaries, 4th edit., 1883, p. 113) says that when the cysts are so small that there is, so to speak, no real tumor, it is incorrect to apply the term ovariectomy to their removal; that of oöphorotomy is as incorrect, and it is difficult to know by what name the operation is to be qualified.
5. Gallard: Leçons Cliniques sur les Maladies des Ovaires, Paris, 1886.
6. Terrier: Revue de Chirurgie, 1884, p. 1.
7. Alban Doran: Mordid Conditions of the Kidney Associated with Ovarian Tumors, in Tumors of the Ovary, etc., 1884, chap. xi., p. 152. Terrier: Ovariectomy, Mort par Péritonite, Lésions des Reins et Albuminurie Légère. Union Méd., 1887, p. 224.

8. Rokitansky: *Trans. of the Med. Soc. of Vienna*, 1865.
9. J. Knowsley Thornton: *Rotation of Ovarian Tumors, its Etiology, Pathology, Diagnosis, and Treatment*. *American Journal of the Medical Sciences*, October, 1888.
10. Terrillon (*De la Torsion du Pédicule des Kystes de l'Ovaire*; *Revue de Chirurgie*, 1887, p. 245) puts the figures at 6 per cent.
11. I have seen a case where all the accidents and lesions occasioned by gradual torsion of the pedicle were caused by its elongation alone, the condition having followed pregnancy during which the cyst contracted adhesions to the upper portion of the abdomen. S. Pozzi: *Remarques Cliniques et Opératoires sur Trente Laparotomies*, in *Annales de Gynécologie*, April, 1890.
12. Olshausen: *Die Krankheiten der Ovarien*, 1886, p. 109. Terrillon: *Revue de Chirurgie*, Nov., 1886, p. 950. Parotitis has been noticed as one of the results of infection due to torsion of the pedicle.
13. Yet if these cysts have been the seat of hemorrhage, their rupture may cause an overflow of blood into the peritoneal cavity, which may have serious results. This may be the origin of some cases of pelvic hæmatocele. E. Boeckel: *Des Kystes Ménorrhagiques de l'Ovaire*. *Gazette Médicale de Strasbourg*, 1861, p. 79. E. Rollin: *Des Hémorrhagies de l'Ovaire*. *Thèse de Paris*, 1889, p. 23.
14. Säger (Gyn. Soc. of Leipsic, in *Centr. f. Gyn.*, 1887, No. 9) saw a case where an ovarian cyst ruptured spontaneously from retching, just before abdominal incision, while the patient was undergoing anæsthesia upon the operating table. Had the diagnosis not been carefully made, the disappearance of the tumor might have given rise to a suspicion of a clinical error. My brother, Adrien Pozzi, witnessed a similar fact in 1883, in the service of Trélat, where he was interne.
15. Lannelongue, of Bordeaux (*Leçons de Clinique Chirurgicale*, 1888, pp. 563-577) quotes a case of the kind.
16. Nepveu: *Annales de Gyn.*, July, 1875. Consult upon this subject, Aronson (*Dissert. Inaug.*, Zurich, 1882) who collected the statistics of 253 cases. Heitzmann: *Ueber Ruptur der Ovarialcysten*. *Allg. Wiener Med. Zeitung*, 1889, Nos. 5 and 6.
17. The patient's life may sometimes be saved by rapid intervention. R. Morrison: *Multilocular Ovarian Cyst Ruptured into the Peritoneum; Operation; Recovery*. *Edin. Med. Journal*, 1888, xxxiv., p. 43.
18. Emmet (*New York Med. Journal*, 1884, p. 650) reported a remarkable case of this nature to the Obstetrical Society of New York. Rokitansky (*Allg. Wien. Med. Zeitung*, 1886, No. 28) reports a case which illustrates the extreme tolerance shown by the peritoneum in some ruptures. The patient, who had already been punctured twenty-one times for an ovarian cyst, fell and noted the disappearance of her tumor. Ascites followed without any fever; twenty-four more punctures were made, then laparotomy was performed, and a shrivelled mass of the size of one's fist, all that remained of the cyst, was removed.
19. Küstner: *Peptonurie bei geborstener Ovarialcyste*. *Centr. f. Gyn.*, 1884, No. 47.
20. P. Courrent: *Kyste de l'Ovaire Droit; Ouverture Accidentelle dans la Vessie*. *Gaz. hebd. des Soc. Méd. de Montpellier*, 1888, x., p. 160.
21. Terrier: *Revue de Chirurgie*, 1886, p. 169.
22. Demons: *Bull. de la Soc. de Chir.*, December 21st, 1888.
23. Spencer Wells: *Ovarian and Uterine Tumors*, 1882, p. 315.
24. L. Tait (*Edinburgh Med. Journal*, Aug., 1889, p. 10) mentions the removal of a large parovarian cyst which had developed in six weeks.
25. L. Championnière: *Bull. Soc. de Chir.*, 1885, p. 727.
26. S. Pozzi: *Quatre Ovariectomies, etc.* *Gaz. Méd. de Paris*, Nov., 1879.

27. Cohn: Die bösartigen Geschwülste der Eierstöcke. *Zeitschr. für Geb. und Gyn.*, Bd. xii., Heft 1, 1886.
28. Poupinel: De la Généralisation des Kystes et Tumeurs Epithéliales de l'Ovaire. Thèse de Paris, 1886. A. Hadjes: Contribution à l'Etude de la Généralisation des Epithéliomas Mucoïdes Kystiques de l'Ovaire. Thèse de Paris, 1889.
29. Hofmeier: *Obst. and Gyn. Soc. of Berlin*, Jan. 28th, 1887. *Centr. f. Gyn.*, 1887, p. 179.
30. Cohn: *Loc. cit.* (27).
31. Leopold: Ueber die Häufigkeit der malignen Tumoren und ihre operative Behandlung. *Deutsche med. Wochenschr.*, 1887, No. 4.
32. Vulliet (*Archiv f. Gynäk.*, Bd. xxii., p. 427, 1884) reports a curious case of extra-uterine pregnancy which was apparently developed within a pre-existing tubo-ovarian cyst; the ovarian tissue spread out upon the cyst wall must still have been able to produce follicles of which one became fertilized.
33. Metzlar (reviewed in *Centr. für Gynäk.*, 1889, No. 40) quotes a case of imaginary tumor due to lordosis, for which they came very near to performing laparotomy.
34. Iverson (*Howitz Gyn. og Obst. Medelelser*, Bd. vii., Heft 1-2, p. 63) reports an instructive case: the patient was 39 years of age and had had ten children; there was manifest fluctuation and great mobility of the tumor. A diagnosis was made of cyst, but laparotomy showed a four months' pregnancy with elongation of the supra-vaginal portion of the cervix and hydramnios; death resulted from peritonitis.
35. Pinard: Article sur Grossesse du Dictionnaire Encycl. des Sciences Médicales.
36. This error was committed with fatal results for both mother and child, in the hospital at Jassy. The case was much talked of at the time (Grossesse de sept Mois prise pour un Kyste; *France Médicale*, March 27th, 1886).
37. Tavignot (*Mémoire sur l'Hydrop. des Ovaires*; *Journal d'Expérience*, 1840, p. 55) reports a case of death in a woman upon whom puncturé was thus performed through a mistaken diagnosis. There are undoubtedly many unpublished cases. Olshausen performed a laparotomy, recognized his mistake, and closed the abdominal wound, then conducted the labor, induced by puncturing the membranes; cure.
38. Gundelach: Thèse de Paris, 1887, p. 44.
39. Mary Putnam Jacobi *American Journal of Obstetrics*, 1883, p. 1,160) reports two deaths from the effusion of the contents of two dermoid cysts into the peritoneal cavity after aspiratory puncture.
40. Westphalen: Beiträge zur Lehre von der Probepunction. *Arch. f. Gyn.*, Bd. viii., p. 72, 1875.
41. W. L. Atlee: *General and Differential Diagnosis of Ovarian Tumors*, Philadelphia, 1873.
42. T. A. Emmet (*New York Med. Journal*, vol. xxxix, p. 133, 1884) reports a case where there was an error of diagnosis, and the surgeon had lost a catheter in the enormously distended bladder.
43. Pawlik: Ueber die Differentialdiagnose zwischen Nieren- und Eierstocksgeschwülsten und ein neues diagnostisches Merkmal. *Centr. f. Gyn.*, No. 35, 1887.
44. Coppens: *Bullet. Médicale*, January 11th, 1888.
45. Witzel (*Beiträge zur Chirurgie der Bauchorgane*; *Deutsche Zeits. f. Chir.*, Band xxi., page 139) calls attention to the fact that confusion of these tumors with ovarian cysts is unavoidable before laparotomy.
46. Weir: *Medical Record*, December 2d, 1887.
47. Atlee: *Loc. cit.* (41). Spencer Wells: *Loc. cit.* (23). Olshausen: *Loc. cit.* (12).

48. Krukenberg: Archiv f. Gyn., xxiii., p. 139, 1884.
49. Reeves Jackson: Centr. f. Gyn., 1880, No. 15.
50. Lawson Tait: British Medical Journal, 1885.
51. Terrillon: Bull. de la Soc. de Chir., 1885, p. 168.
52. Leopold: Obstet. and Gyn. Soc. of Dresden, November 5th, 1885. Centr. f. Gyn., 1886, p. 30.
53. Kocher: Ein pathogn. Zeichen z. Diagnose der Dermoide. Centr. f. Chir., 1887, p. 44.

## CHAPTER VII.

### TREATMENT OF OVARIAN CYSTS.

I SHALL not dwell upon the medical treatment, which I consider responsible for the death of many patients, in having often prevented operations at the proper moment. Diuretics and diaphoretics, mercurial and iodized preparations, ergot of rye, etc., owe the success claimed for them to ignorance of the pauses often met with in these diseases. The only rational internal treatment consists in the administration of tonics, stomachics, and simple laxatives to support the digestive system. Electrolysis, of the use of which there has been an actual abuse in gynæcology, is both useless and dangerous in these cases. Every ovarian cyst should, if possible, be removed.

*Puncture through the abdominal wall* was also too frequently used as a palliative before ovariectomy came into general use. Some patients have had cysts evacuated an incredible number of times. Where there are symptoms of extreme pressure, or where the tumors absolutely cannot be operated upon, puncture is sometimes urgently called for. The trocar is then to be inserted by preference in the linea alba, or at some spot where there is dulness on percussion. Unnecessary puncture of a cyst which can be removed is bad practice. Peritonitis may result, or, at the very least, the formation of adhesions. Some authorities wish to make an exception in favor of cysts of the broad ligament, the unilocular cysts with thin walls and transparent contents, hyaline parovarian cysts.<sup>1</sup> But against the few cases of recovery, well authenticated but not followed a sufficient length of time to judge of their permanent value, we must place the many cases of relapse. Moreover, puncture is really dangerous from the point of view of metastatic generalization of papillary cysts of the broad ligament, which it is almost impossible to differentiate beforehand from purely serous cysts. If, on the other hand, we consider the great benignity of ovariectomy in these cases, we cannot hesitate in giving it the preference over a method which can boast of a few successes, but has to acknowledge many untoward results.

Puncture has usually been practised through the abdominal walls;

it has also been done through the vagina where the tumor was small and more easily accessible in that way. It is a hazardous practice because of the danger of consecutive infection and grave suppuration, especially in the case of a dermoid cyst. Tavignot does not hesitate to recommend puncture through the rectum; I consider this a detestable operation.

*Injection of iodine*, enthusiastically recommended by Boinet,<sup>2</sup> has few advocates at present; a few surgeons still employ it in the case of unilocular thin-walled cysts. Even for these it is more dangerous than ovariectomy, and was of use only in the days when the latter operation was regarded as hazardous.

*Drainage* after puncture or incision<sup>3</sup> was at the same date applied to cysts which could have been removed with ease; it was attended by a few good results, and by many deaths from hectic (hecticité) and septic infections. Drainage should no longer be used except for the remains of cyst sacs which it has not been possible to remove (as I shall describe later) or when a suppurating cyst non-amenable to operation has spontaneously opened externally.

OVARIOTOMY—*Historical Outline*.—Ephraim MacDowell (of Kentucky), a pupil of John Bell (of Edinburgh), was the first to do an ovariectomy for ovarian cyst, in 1809. The pedicle was left in the abdomen; a cure followed. Another American, Nathan Smith (of New Haven, Conn.), was the second ovariectomist. Allan Smith was the third. His first successes date from 1827.

These were isolated cases of bold operation which found no imitators. J. L. Atlee, in 1843, performed the first double ovariectomy; and in the following year, Washington L. Atlee, who must not be confounded with him, began his remarkable series of operations, which in 1871 reached the number of 246. Ovariectomy was thoroughly established in America after the year 1865 (Peaslee<sup>4</sup>). In England, Lizars (of Edinburgh), inspired by the success of MacDowell's cases, made an abdominal opening in 1824 from an error of diagnosis, and the next year for ovarian cysts, of which he cured one out of three cases. Granville (of London) had two failures, which discouraged him, and until the year 1842 the operation fell into discredit. Walsh and Clay rehabilitated it by a remarkable series of successes. Then came those of Bird and Baker-Brown, and finally of Spencer Wells<sup>5</sup> (1858).

In Germany, Chrysman, in 1820, made an unfortunate attempt. A few isolated operators, among whom we may mention Stilling, hazarded the operation, but it was not definitely adopted.<sup>6</sup>



In France, Woyerskowsky (1844) was probably the first to perform ovariectomy. In 1856 the operation was condemned by the Academy, with only Cazeaux to protest. In 1862, Nélaton went to see Spencer Wells, and upon his return performed ovariectomy without success. But Kœberlé, in 1864, reported 9 cures out of 12 cases; and then Péan demonstrated in a striking manner that the operation could be successfully performed in Paris. The adoption of ovariectomy in France is due to these two men.<sup>7</sup>

At this juncture the introduction of antiseptics opened a new phase of existence for the operation, which passed from the hands of a few eminent specialists into those of all surgeons.

To recapitulate, ovariectomy has passed through three successive stages: 1st. A phase of groping, which came to an end first in America with W. L. Atlee, in England with Baker-Brown and Spencer Wells, in France with Kœberlé and Péan. 2d. A short period of excessive specialization, to which is attached the names of the initiators of the movement, already given. 3d. A phase of popular adoption, under the powerful impulse given by the introduction of antiseptics.

*General Indications.*—It is no longer necessary to dwell at great length upon this part of our subject, since many questions which were a subject of debate, even recently, have been settled.<sup>8</sup> Some surgeons, basing their views upon the possibility of curing hyaline parovarian cysts after simple puncture, as shown by Terrillon's<sup>9</sup> somewhat optimistic report of one cure in three cases, advise puncture, with an operation in the case of relapse. This procedure would assuredly be wise could we always be certain of never confounding a hyaline and papillary cyst. But inasmuch as such a distinction is often impossible before puncture, and as puncture is very dangerous in the second event, I cannot but feel that it is better to perform ovariectomy at once, the operation being in simple cases perfectly free from danger.

We can then no longer say that laparotomy should be reserved for cases where the cyst is so large as to seriously inconvenience the patient or to threaten life. As soon as an ovarian cyst is large enough to be recognized, it should be removed: in the first place because the operation itself is less serious, since a small incision only need be made, and there are no adhesions to break down; in the second place because the patient is spared the dangers of inflammation, rupture of the cyst, or torsion of the pedicle; finally and above all, because any

ovarian cyst is, if one may so express it, a neoplasm of unstable equilibrium between benignity and malignity. Out of 658 cysts removed by Schröder, Cohn<sup>10</sup> found 100 degenerated into malignant tumors, or 16%; Leopold<sup>11</sup> counted 26 out of 116 (22.4%); J. B. Schultze,<sup>12</sup> out of a small series of 33 cases, found 9 malignant cases (27%). This proportion may be somewhat high, owing to the fact that only grave and difficult cases were brought to these great operators.

Yet, beyond doubt, they may be taken as an indication of the frequency of malignant degeneration of cysts. Poupinel<sup>13</sup> reaches the same conclusions. Now, to remove a cyst which has already undergone degeneration, is to perform a much more serious operation (Cohn), and to grant a mere respite to the patient instead of a cure.

This neoplastic transformation is to be suspected when a tumor which has long been quiescent suddenly and rapidly develops within a few months. Yet, even though the diagnosis of this change be absolute, the operation had better be performed. Cohn found that out of 86 patients operated upon under these conditions, 19.5% were still cured at the end of a year, and in 5 cases the cure was maintained for from three to four and a half years. Before such results there should be no hesitation. Freund,<sup>14</sup> in a recently published work, has reached the same conclusions. One of the most remarkable cases of peritoneal metastasis of glandular cyst, followed by a cure by laparotomy, has been reported by Runge.<sup>15</sup> The patient was forty years old; the tumor had developed in five months; the whole of the peritoneal cavity contained scattered masses of gelatinous matter, which also filled the cyst. This tumor was evidently malignant, yet six months after the operation the patient was still in good condition. We cannot, however, ignore the fact that the surgeon may meet with cruel disappointments, and a relapse with a rapid course carry off the patient in a few days. Hofmeier<sup>16</sup> quotes two cases which he observed, where the patients died, one seventeen and the other twenty-five days after ovariectomy. In the first case no trace of generalization in the peritoneal cavity could be found at the time of operation, but at the autopsy the whole of the peritoneum was covered with a carcinomatous layer as thick as the finger, the whole epiploön was changed to a thick, hard mass, so that it seemed actually incredible that it could have been in normal condition a few days previously. In the second case, peritoneal metastasis had already begun at the time of operation.

As I said before, it is impossible to separate from papillary ovarian cysts those solid tumors erroneously called papillomata, which

are usually nothing but papillary cysts which have ruptured into the peritoneal cavity. In this last stage of their development, papillary cysts reduced to their solid portions, surrounded by ascites resulting from the irritation of the peritoneum caused by their falling epithelium, and scattering on every side débris that becomes grafted here and there upon the serous membrane, really take possession of the peritoneum and convert it into a cystic cavity. Even at this stage, laparotomy may bring about a permanent cure of these cysts, which were considered not so very long ago by ovariologists as veritable *noli me tangere*; unexpected success in certain cases may be compared to that given by laparotomy in some cases of tubercular peritonitis. Knowsley Thornton<sup>17</sup> quotes a case of cure of this kind which had lasted nine years; Leopold,<sup>18</sup> one of two years' standing; Cohn,<sup>19</sup> a case of Schröder's of two and a half years'; French,<sup>20</sup> also, has had some permanent cures. Lomer<sup>21</sup> reports a remarkable case; small papillomatous excrescences were scattered upon the epiploön, from which they could be detached, and upon the intestines and the parietal peritoneum, from which they could not be detached; the cure was still perfect five years after the operation. I operated<sup>22</sup> upon an exactly similar case eleven years ago, with Terrier's assistance, and the patient is still in perfect health. These lesions, therefore, should not be considered beyond the aid of surgical science, although their prognosis is always uncertain, and influenced by factors as yet unknown.

The age of the patient should not form a contra-indication. Quite young children have been successfully operated upon: Bell<sup>23</sup> extirpated a unilocular cyst, containing eight pints of fluid, from a young girl of thirteen years; Heinrichius<sup>24</sup> performed ovariectomy and cured a child of twelve years; Balling<sup>25</sup> operated upon a girl of thirteen; Cameron<sup>26</sup> published the report of a similar case; Polotebnoff<sup>27</sup> performed ovariectomy on a child of nine years; W. Mackenzie<sup>28</sup> extirpated a cyst from a child of eight and a half years; R. C. Lucas<sup>29</sup> operated upon a child of seven years.

On the other hand, some very aged women have been cured by the operation; we must, however, in these cases be on our guard against the evil effects of prolonged decubitus (hypostatic pulmonary congestion, eschars on the sacrum) and have the patients leave their beds and take a sitting posture soon after the operation, as F. Barnes advises. Johnson<sup>30</sup> cured a woman of sixty-four years by operation; Davis<sup>31</sup> records a successful operation at sixty-five years, Pinnock<sup>32</sup> at sixty-seven, Josephson<sup>33</sup> at seventy-six, Terrier<sup>34</sup> at seventy-seven, Owen<sup>35</sup>

at eighty, Hoffmann<sup>36</sup> at eighty-two, and Homans<sup>37</sup> at eighty-two years and four months.

*Technique of Ovariectomy. Cysts with Pedicles.*—For preliminary precautionary measures, see page 17 *et seq.*, Vol. I.

It seems to me that the frequent use of laxatives both before and after the operation is sufficient to assure antisepsis of the digestive tract, so strongly insisted upon by Terrier; it is only in exceptional cases, especially where there has been evacuation of purulent matter through the rectum, that I administer naphthol  $\beta$  and salicylate of bismuth to thoroughly disinfect the intestines.

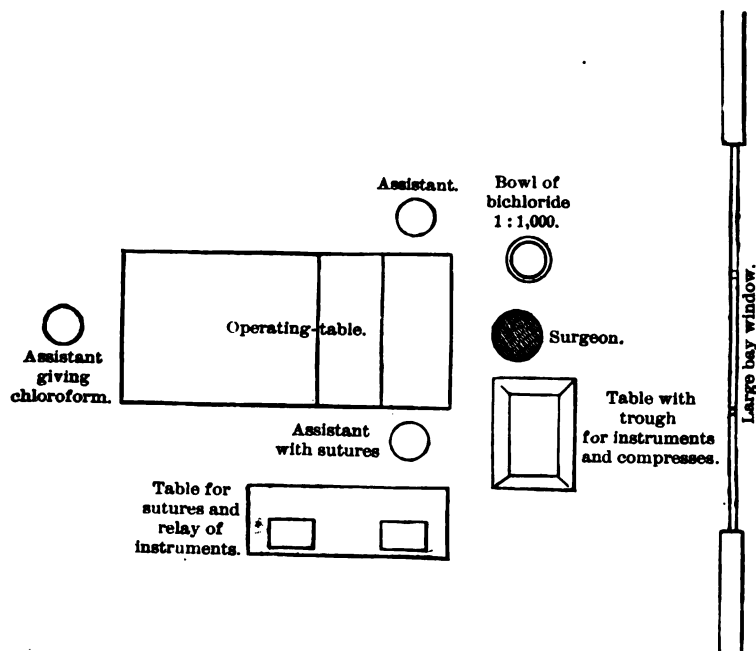

FIG. 44.—ARRANGEMENT OF ASSISTANTS AND FURNITURE FOR LAPARATOMY.

Many surgeons will not undertake ovariectomy unless they are surrounded by a complete armamentarium of instruments—forceps of every shape and size, bistouries, scissors, retractors, needle-holders, etc. It seems to me advisable to reduce the number of instruments used to those which are absolutely necessary, in order as far as possible to avoid infection. It will be quite sufficient to have: Good bistouries; dissecting forceps; a female and a male catheter; a grooved director; scissors, one pair curved laterally; a few ordinary hæmostatic forceps; long forceps, straight and curved, for adhesions; two of Néla-

ton's cyst forceps; one Museux forceps; one trocar; one pair of needle-holder forceps; needles, and one blunt mounted needle; silk, catgut, and gauze compresses. All of these instruments should be absolutely reserved for laparatomies, and, as I have already said, have been kept for an hour in an oven at 248° F. They are to be placed within reach of the operator's hand in a flat dish filled with a 2% carbolyzed solution. It will be well to keep upon a neighboring table a relay of instruments—forceps, bistouries, etc.—for emergencies (Fig. 44).

Surgeons who use sponges advise that they be counted before and after the operation, because of the danger of small sponges being lost in the abdominal cavity; this may happen even when they are held by forceps, as the latter sometimes relax. For my part, I have entirely given up the use of sponges, and I do not fear any such accident with the gauze compresses I use, whose end always protrudes through the abdominal wound. It is well, however, to place a pair of forceps on them, one with gilded handles if possible. It may be well to count the number of forceps, remembering the case of Spencer Wells, who, owing to this precaution, reopened the abdomen and found the missing instrument. But the opposite error might be committed if a pair of forceps had slipped under a basin or had been carried off attached to the tumor or to a sponge.<sup>38</sup> I think it will be quite sufficient to keep a careful watch over the instruments.

The number of assistants should be limited to as few as possible: one for the chloroform, one to thread and pass the needles or the ligatures (which should be already cut and kept in a carbolyzed or weak bichloride solution); a third skilled assistant will suffice to help the surgeon; he should be on the left of the patient, while the one in charge of the sutures is on her right and consequently on the surgeon's left, and near enough to hand the sutures readily to him. If there is not a skilled assistant obtainable, there must be two assistants, one to the right and one to the left. No one but the assistants are to touch an instrument or any article used in the operation. If an instrument falls to the ground, it must be left there.

The operation of ovariectomy may be divided into four stages:

*First Stage—Opening of the Abdomen.*—It is best to begin with a small opening, which can be subsequently enlarged if necessary. While the assistant places his index finger on the umbilicus as a guide, making slight traction on the skin, the surgeon with a strong convex bistoury makes an incision three and a half inches long in the linea alba, reaching inferiorly almost to the symphysis.

The skin and cellular tissue are rapidly cut through, and we then attempt to penetrate in the space between the recti muscles, which is first to be sought at the upper part of the wound. If their sheath should be opened it is of no great importance. Next we come to the fascia transversalis and the subperitoneal fat, which is not to be mistaken for the great omentum. The fatty masses, which are often numerous, are to be incised, and even excised if necessary, and we then reach the serous membrane. Before opening it, we must assure complete hæmostasis by placing two or three forceps upon bleeding points. The peritoneum is grasped with the dissecting forceps at the upper part of the wound, and a small buttonhole cut in the uplifted portion; a grooved director is introduced from above downward in the median line, and the peritoneum is freely incised, either with a bistoury or the scissors. We must now lift up the peritoneum with the sound, and, if necessary, examine it by transmitted light, to be perfectly sure that we are not wounding an abnormally developed bladder.

(Wounding of the bladder is an accident which has happened, even to experienced operators, in cases where a subperitoneal tumor has by traction elongated the bladder, which, when emptied, is unrecognizable and might easily be taken for a thickened false membrane. I myself had to render assistance in a case of the kind where the wound was eight inches long and included both the extra- and intra-peritoneal surfaces of the urinary reservoir.<sup>39</sup> In this case I sutured the whole bladder, with the exception of a small anterior buttonhole, in which I placed a siphon; after the recovery of the patient this orifice was easily obliterated. Newly published works by Reverdin and Sängér advise the trial of a complete suture. In a case where he had taken away a portion of the bladder, Sängér<sup>40</sup> sutured it with silk, and fixed it to the lower part of the wound, drawing the peritoneum down in front of it; next came pre-vesical drainage and suture of the abdominal walls above the vesical stump; a cure resulted. Leopold,<sup>41</sup> having removed the top of the bladder in the course of a hysterectomy, made complete sero-serous sutures, and cured his patient. I believe that it would be a good plan to make two layers of sutures, either with separate stitches as in Czerny's process for intestinal suture, or by continuous suture. By this method I had a very successful result.<sup>42</sup> Silk is to be preferred in ovariectomy where the pedicle is dropped, because there is no danger of its secondary infection, as there is in hysterectomy with an external pedicle destined to slough.)



In some rare cases the peritoneum may be so adherent to the anterior wall of the cyst that it is impossible to tell them apart. We must in that case prolong the incision above until we reach a point where the serous membrane is free, and then proceed to detach it from above downward. This is much better than cutting directly into the cyst and detaching it by traction upon its internal surface.

*Second Stage—Rupture of Adhesions; Evacuation.*—*A. Adhesions to the Abdominal Wall.*—The right hand is introduced flatly into the wound upon the surface of the cyst, and by working about with its ulnar edge loosens the adhesions to the right and to the left as far as it can. We can perfectly recognize any adhesions which are too strong to be broken down by simple pressure, and we do not expend any unnecessary force upon them, as we can break them later after evacuation of the cyst.

*B. Adhesions to the Omentum.*—These are loosened in the same way, using both hands if necessary. Catgut ligatures are to be immediately placed upon bleeding points. If certain adhesions are too resistant, they may be grasped by two pairs of forceps in juxtaposition, and an incision made between the forceps, after which they are ligated with catgut. This method should be substituted for Hegar's process of elastic ligature *en masse*.

*C. Adhesions to the Intestines.*—Loose adhesions may be detached as described above; those which are moderately firm yield to tension and pressure combined, brought to bear alternately upon the cystic and the intestinal wall, and always done with the fingers well covered by gauze compresses. Should the intestine bleed at any special point, a few separate catgut stitches may be taken with a fine needle. Should the hemorrhage come from an extended surface, we must endeavor to overcome it by somewhat prolonged pressure; and if that be not sufficient, we must apply a strong carbolic solution. Hegar recommends radiated heat from a thermo-cautery held at some distance. Finally, if separation of the intestine seem to threaten danger, we would better abandon our attempts to detach it, and proceed in the manner described in the chapter on Hysterectomy (p. 281, Vol. I.), leaving a thin layer of the cystic wall adherent to the intestine, which is freed by minute dissection. But we shall have to cauterize this layer in order to destroy any epithelial elements originating from the cyst wall. Moreover, before beginning to detach intestinal adhesions of any extent, we must always ascertain their number and importance, and, if there are too many of them, abandon the attempt,

and limit our operation to an exploratory incision or treat the cyst by sewing its edges to the wound and stuffing it with gauze (marsupialization, see below), according to circumstances.

*D. Pelvic Adhesions.*—In the case of small tumors, we must look for adhesions before puncturing; in the case of large tumors, we shall first be obliged to diminish their volume in order to glide the hand into the pelvic cavity; at the same time, we must draw them forward with Nélaton's forceps. An error to be avoided is the mistaking of an intra-ligamentous tumor for a cyst bound down by large adhesions; a cyst of this kind could only be detached by opening its peritoneal covering, as I shall describe later.

Pelvic adhesions may be broken with the hand; and if we are obliged to use the scissors, we must always cut between two forceps or two ligatures. The pelvic portion of the pouch may be so adherent that it cannot be removed; in that case we must content ourselves with a partial or incomplete operation, whose technique I will point out later.

It is essential that small cysts should not be evacuated before all adhesions which can be loosened by the hand are broken down; the pressure is much more efficacious against a tense cyst than against a flaccid one, but incision of unyielding adhesions should be reserved until puncture of the cyst and its collapse permit us to see what we are doing.

The cyst may be evacuated with the bistoury, as is the custom in England; but although this method is expeditious, it exposes the wound to the danger of infection so soon as the flow of the liquid becomes slackened; the trocar seems to me preferable.

It may be necessary to puncture several cavities—which can sometimes be done without removing the trocar, by pushing it in more deeply or changing its direction. For very large cysts, it is well to have the trocar connected with a large receiver, in which a vacuum has been previously created.

If the tumor is microcystic and areolar, and non-reducible by puncturé, we must not hesitate to enlarge the abdominal opening with the scissors as far as the umbilicus, cutting through all the layers with one stroke; whatever may have been said to the contrary, there is really no special object gained by cutting around the umbilicus if the incision has to go beyond it.

*Third Stage—Extraction of the Cyst and Ligation of the Pedicle.*  
—The trocar is removed with a quick motion, while the assistant

presses down the edges of the wound. Nélaton's forceps are placed over the puncture to obliterate it and facilitate traction. A second pair of similar forceps or of Museux's forceps are placed on a suitable spot, and the delivery of the cyst is begun by gentle traction alternating with a sidewise motion. As the cyst becomes freed, an assistant presses upon the abdominal walls and approximates the lips of the wound, so that when the cyst is entirely freed the edges are closed over the pedicle, thus preventing escape of the intestines. If, during the extraction, firm adhesions have to be broken down, the assistant must lift up the intestines with a warm gauze compress, and if necessary the edges of the wound can be held apart by retractors, and the adhesions, which are rarely vascular, cut with the scissors between two ligatures.

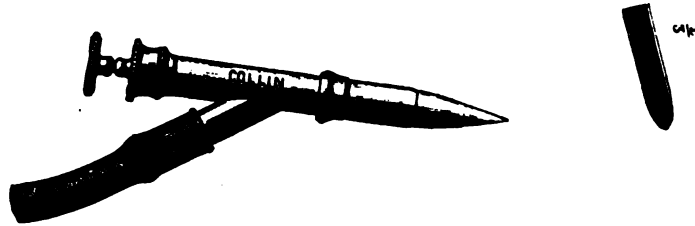

FIG. 45.—TROCAR WITH ROUNDED POINT AND LATERAL DISCHARGE TUBE.

The pedicle is now to be tied, separated from the tumor, and left in the abdomen. This intra-peritoneal method was the one adopted by the earlier operators, and was abandoned later for the extra-peritoneal treatment of the pedicle, which remained in use until 1880, when the intra-peritoneal method again came into general use. In 1841, Stilling<sup>43</sup> was the one to reintroduce the intra-peritoneal method in Germany; in England, Duffin gave it a place of honor in 1850, but its general adoption was due to Spencer Wells.<sup>44</sup> Previous to this, the pedicle was simply fastened into the abdominal wound, being held by needles or points of suture.

A clamp was invented by Hutchinson, to grasp the pedicle, keep it in place, and secure hæmostasis, and was enthusiastically adopted. Spencer Wells, Atlee, Wilde, Kœberlé, Hegar, and Kaltenbach also invented several varieties of the same instrument. Clay and Baker-Brown introduced a cautery-clamp which combined compression and cauterization. In Paris, surgeons simply used crucial transfixion by long and strong needles, with constriction by means of Cintrat's ligature-tightener.

The chief objections to extra-peritoneal treatment of the pedicle are: its sloughing, which is usually quite extensive and may cause infection of the wound; and weakening of the abdominal cicatrix, creating a predisposition to hernia. Still, this method may be used where, besides the ovarian cyst, we have to overcome either a prolapsus or pronounced retroflexion of the uterus, in which case it additionally performs a gastro-hysteropexy.

It is quite exceptional to find a pedicle so slender as to merely require the passing around and tying of a silken ligature. It is always best to transfix it and tie it with Tait's or Bantock's knot, either one of which can be tightly drawn. If necessary, a chain ligature can be applied (pp. 54 to 59, Vol. I.). When the pedicle is short, it is well to have all the sutures in place before detaching the tumor, and to have the incision at least half an inch above the threads; or successive portions may be tied and cut. We shall thus avoid the retraction of the pedicle, which is apt to occur when it is prematurely cut across, and when it is deeply situated in the pelvis. If it is very thick and fleshy, and not easily distinguishable from the rest of the tumor, it will be advisable to squeeze it tightly with strong adhesion forceps (Fig. 49, Vol. I.) or, better yet, with Billroth's clamp (Fig. 48, Vol. I.); at the end of a few minutes we shall have a groove which will hold the ligature, and hæmostasis will be already partly accomplished by the crushing of the tissues.

After detaching the tumor, all the threads are cut a quarter of an inch above the knot. In the first place, however, we look upon the cut surface for the lumina of large vessels, and tie them separately with fine silk or catgut. If the pedicle be exceptionally fleshy and soft, or if the surface of the section contain tissue open to suspicion, or if there be any signs of tubal inflammation, we must employ the thermo-cantery. Neighboring parts are to be carefully protected with moist gauze compresses. Some authorities,<sup>45</sup> with a view to avoiding future adhesions to the intestines and the production of internal strangulation, advise suturing the two edges of the peritoneal wound above the pedicle; this seems to be an unnecessary complication of the operation, as adventitious membranes very soon encapsulate the pedicle.

The surgeon now carefully examines the ovary of the opposite side, and if it be ever so slightly affected, and the patient drawing near to the end of sexual activity, he removes it. If she is still young and the lesion slight, he might follow the bold example of Schröder,<sup>46</sup>

who in a similar case merely removed a small dermoid cyst from the ovary and sewed up the wound. The woman shortly afterward became pregnant, and was safely delivered. Schröder has performed this resection of the ovary four times in young women. A. Martin<sup>47</sup> has since followed his example. The uterus likewise should be carefully examined, and any fibroids enucleated if the patient is young and the situation of the tumors favorable; if the patient be approaching the menopause or if myomotomy for any reason be difficult of execution, the removal of the second ovary is preferable.

*Fourth Stage—Toilet of the Peritoneum and Closure of the Abdomen.*—When the operation has been a simple one, without any effusion of irritating fluid, it is unnecessary to sponge off the small amount of blood which there may be in the pelvis, and which will be rapidly absorbed,<sup>48</sup> as the friction of the compresses unavoidably rubs off some of the endothelium from the surface of the peritoneum, and detaches some of the small clots which plug the vascular orifices; fresh hemorrhage may result from their use. But when the cystic fluid or pus has contaminated the operation field, the surgeon's behavior must be radically different. In the first case, the use of gauze compresses will be sufficient; the finger is covered by one and pushed into every dependent portion of the pelvis; to reach the cul-de-sac of Douglas, the gauze is wrapped around the forceps. When there has been effusion of pus or of very septic cystic fluid, irrigation of the peritoneum is indicated (p. 22, Vol. I.). I have previously stated the conditions which call for drainage or tamponade (pp. 69 to 77, Vol. I.).

There remains merely the closure of the abdomen; having fully described the process (pp. 50 to 53, Vol. I.), I shall not repeat. My method of mixed suture<sup>49</sup> (a continuous suture in two layers for the peritoneum and aponeuroses, and the interrupted suture for the skin) avoids all danger of hernia, or eventration, so frequent after the suture *en masse* in general use.<sup>50</sup>

If there be oozing from an extended surface of the internal abdominal wall because of the tearing away of large adhesions, causing us to fear capillary hemorrhage after closure of the wound, we can insert a series of quilled sutures (using little rolls of iodoform gauze instead of quills) through the abdominal wall, over the area of these excoriations of the serous membrane, and in this way approximate the bleeding surfaces, lifting them up into a ridge and keeping them pressed against each other. The accessory sutures are to be left in place for two or three days.<sup>51</sup>

The operation which I have just described is the one most generally used for the removal of cysts with a pedicle. I will now mention two important operative conditions sometimes met with, one relating to the absence of a pedicle, the other to the impossibility of forming one.

**ENUCLEATION OF CYSTS CONTAINED WITHIN THE BROAD LIGAMENT, OR OF RETRO-PERITONEAL CYSTS.**—I will at once eliminate from this category metastatic subperitoneal masses found in the cul-de-sac of Douglas or in the iliac fossæ, as well as pediculated tumors of one or both ovaries. To attempt the removal of these microcystic and colloid formations, which may be said to be infiltrated beneath the serous membrane rather than to be included in it, is to meet with almost certain failure; it is rarely possible to remove them completely, and the enormous amount of tearing away that has to be done, combined with the portions of the neoplasms which have to be left in place, is quite sufficient to cause septic infection. In such cases we have to content ourselves with a removal of the pediculated ovarian tumor, leaving the secondary growths where they are, or we may even have to close the wound again, without removing anything, if we find that there are too many adhesions to allow of a successful result.

*Parovarian Hyaline Cysts.*—These thin-walled cysts with limpid contents, originating within the folds of the broad ligament, may travel under the peritoneum as far as the meso-colon and the mesentery. They are easily separated from the serous membrane, which does not adhere to them unless there have been previous inflammation. When they are fully identified, a little fold is to be taken in the peritoneum covering them, a small opening made in it, and the finger introduced through this opening to loosen the membrane over a small surface. The trocar is then inserted into this freed space, and the fluid taken out. When the trocar has been removed, and the opening closed by means of forceps, the peritoneum is disengaged from a larger extent of surface, and by a series of tractions, aided by movements of the fingers which break down any cellular adhesions, the whole cystic sac is removed. Hæmostatic forceps are at once placed upon any bleeding points. The cavity left by the enucleation will close of itself.<sup>52</sup>

The operation is much more difficult when there are adhesions resulting from the inflammation which often follows intra-cystic hemorrhages: this occurrence is recognized by the color of the fluid and brownish deposits on the cyst wall. I twice found myself in a pre-



dicament of this kind, and only managed to extricate myself by recourse to the following procedure; extensive incision of the sac; fixation of the edges of the wound with a series of forceps, held by an assistant; introduction of the left hand into the interior of the cyst to determine its relations and assist in its enucleation. It is of the utmost importance that all this be done methodically, and not by a series of scattered efforts, and that the ovary, if normal, be spared.

*Large Papillary and Glandular Cysts of the Broad Ligament.*

—Whatever may be the anatomical differences between these cysts, I have chosen to describe them together, because of the similarity of the operative procedures necessary. I have already said that papillary cysts of the broad ligament,<sup>53</sup> although doubtless originating from the parovarium (either from its intra-ligamental portion or from the part which penetrates into the hilum of the ovary), are not the ones usually called parovarian cysts by clinicians. They apply the term to the hyaline parovarian cyst alone, which is indeed the more frequent of the two. The sac of the papillary parovarian cysts is thick and often contains unstriped muscle fibres which seem to unite it to the uterus; the fluid contents are turbid or milky, and they contain cauliflower growths. In the thickness and vascularity of their walls they resemble the glandular or papillary ovarian cysts. The latter, either because of their origin from the hilum (papillary cysts), or because of a semi-heterotopic development, or from congenital predisposition (glandular cysts), may, instead of becoming pediculated, push in between the folds of the broad ligament. The intimate relations with the peritoneum, uterus, pelvic floor and walls, constitute additional points of resemblance. The cardinal difference, from the point of view of these anatomical relations, consists in the freedom of the ovary in the case of parovarian cysts, and its fusion with the tumor in the case of ovarian cysts. Important as this distinction may be anatomically, it is of little value from an operative standpoint.

The separation of all cysts situated within the broad ligament is very difficult on account of the adhesion of the peritoneal membrane, which often can only be removed in shreds; the presence of deeply situated blood-vessels is a further complication; and there is always danger of pulling out or wounding the ureter, with which the cyst has close relations.

(There is a difference between the immediate treatment demanded when the ureter has been wounded and that called for at a later stage, when the patient has made a good recovery, but has a persistent

uretero-abdominal or uretero-vaginal fistula. The second case comes under the head of urinary fistulæ, and I will simply remind you of the fact that Simon was the first to perform nephrectomy for a case of this kind.

The immediate treatment consists in suturing the wound and in catheterization, first through the bladder [Pawlik and Simon's method, pp. 120-128, Vol. I.] and then through the abdominal wound. I think that it would be prudent to have an antiseptic tamponade of the peritoneum above the wounded organ, for union may not occur, and the urine must be given a chance to escape. Our hopes will then rest upon the formation of protective adhesions. Schopf,<sup>54</sup> in a case of ovariectomy for intra-ligamental cyst where the ureter was wounded, first placed forceps temporarily upon the two ends, and then united these ends by eight stitches of silk, which did not include the mucous membrane. There was a temporary cure of four weeks' duration, and then various supervening accidents caused the death of the patient. At the autopsy, amyloid degeneration of the kidneys and plastic peritonitis were found. In another case, the same operator preferred to unite the wound over an English rubber catheter, which was passed in through the urethra in such a way as not to take up the whole canal and obstruct the flow of urine from the other kidney. Gusserow<sup>55</sup> tied the ureter under the following conditions: During the course of an enucleation of a malignant intra-ligamental cyst, a small flap of the tumor which could not be removed was ligated to the lower part of the wound; the ureter must have been caught in the ligature, for on the ninth day a large abscess formed, and septic peritonitis supervened, the patient dying on the fifteenth day. Under such circumstances, Gusserow advises opening the purulent mass through the posterior cul-de-sac of the vagina, in order to form a uretero-vaginal fistula. I should prefer antiseptic tamponade of the peritoneum.)

The cyst having been emptied, the first thing; the most prominent part of its wall is then grasped with Nélaton's forceps and drawn out through the abdominal wound; with a bistoury a large ellipse is traced around as much of the sac as has been drawn through the opening. The incision goes through the peritoneal covering only if possible, which is then detached by the help of forceps, spatula, and the finger, so as to dissect out a circular flap which is deeper at the sides than in the middle, as it follows the shape of the cyst. This process of detaching had better be begun at the more vascular por-

tion, and the large vessels supplying the secondary branches can be tied at once. An assistant should hold a sound in the uterus as a guide to its position, for it is often so displaced or hidden by the tumor that we can only find it with great difficulty. To detach the uterine adhesions, the organ should be lifted out of the abdomen and laid upon gauze compresses. In some cases we may have to perform hysterectomy to simplify matters and terminate an operation of long duration.

Permanent hæmostasis is to be obtained either by ligatures or by a continuous catgut suture, applied superficially to the whole of the bleeding surface, to avoid wounding deep vessels. Temporary pressure with gauze compresses and application of the thermo-cautery may be needed for persistent capillary hemorrhages.

If these methods fail, I would suggest tamponade of the peritoneum by means of iodoform gauze, and forcipressure, bringing the handles of the forceps together at the lower end of the wound.

When the operation is finished, the size of the intra-abdominal wound is to be diminished as much as possible by approximating the flaps of peritoneum, at the same time paring off any ragged edges. If the cavity is too deep to be filled up by a continuous catgut suture of the broad ligament, then we must contrive a way to isolate it from the rest of the abdominal cavity. According to circumstances, we may either suture the edges of the sac to the abdominal wound and tampon it with iodoform gauze, or introduce a T-tube through the bottom of the sac into the posterior vaginal cul-de-sac, and then sew up the side of the sac toward the peritoneum with catgut (Martin). This tube may be most readily introduced through the vagina from below upward, according to the rules already given.

*Incomplete Operations.—Marsupialization of the Cyst.*—When the tenacity of adhesions to the pelvic walls or to the folds of the broad ligament prevent either the formation of a pedicle or enucleation of the tumor, there is still one resource left to the surgeon. This consists in fastening the edges of the pouch to the lips of the abdominal wall, filling up the cavity with tampons, or draining it as one would an abscess cavity, leaving to nature the care of obliterating or eliminating it. Before fixing it to the abdominal wall, we must close the upper part of the wound, leaving only the length necessary to the accomplishment of our purpose. The edges of the open sac are held outside of the wound by an assistant; if necessary, we can take folds in them by the aid of forceps and the insertion of a stitch.

---

Then the circumference of the sac is fastened by means of a series of sutures with heavy silk, which traverses the whole thickness of the sac and of the abdominal walls an inch from the edge. The stitches are to be closely set together. A second row of superficial sutures fastens the skin alone to the sac. The interior of the cyst is carefully cleansed by removing all vegetations and secreting membrane and washing it with a sublimate solution; then a large drainage tube with only two holes at its inferior end is inserted, and iodoform gauze is loosely packed around it.

This method, recommended in outline by Clay, Spencer Wells, and Péan,<sup>56</sup> and adopted by other operators, is of course only a *pis aller*. It may give good results in the case of unilocular thin-walled cysts like the parovarian hyaline cysts, when they are surrounded by inflammatory adhesions; but we rarely have occasion to apply it in such cases. We usually have to use it for proliferous cysts, and then, especially if there are vegetations on the walls, the results are not brilliant. There is always a tendency to a return of the tumor, the abdominal fistula persists an indefinite length of time, and endless suppuration exposes the patient to the dangers of septicæmia and exhaustion.<sup>57</sup> Malignant degeneration has been known to occur in the wound. A careful cleansing of the interior of the sac with the fingers or the blunt curette, to remove all glandular elements, will do much to diminish the chances of these bad results. Rheinstädter,<sup>58</sup> who strongly recommends this method, obtained seven permanent cures by its use, four of which had lasted for over two years. In the most fortunate cases, the sloughs are entirely eliminated.

This process, because of its forming a pouch in front of the pubis something like the pouch of an opossum, has been given the name of marsupialization by some American writers.

In cases uncomplicated by large adhesions, an ovariectomy should always be very rapidly performed; the average length of the operation, including the suture of the abdominal walls, need not take longer than twenty minutes, as I know by personal experience. Every operation involving the peritoneum which lasts longer than an hour is rendered grave by that fact. There are some precautions to be observed which will tend to obviate danger: The assistant should keep the abdominal wound open to the least extent possible, and not expose the intestines or omentum, which should always be covered with warm, moist compresses; the operator should do as much of the operation as possible outside of the abdominal cavity, and must con-

stantly dip his hands in the 1 : 5,000, bichloride solution which is beside him. Evisceration or temporary extraction of the intestines, which are placed upon the abdomen, and wrapped in warm compresses, certainly gives the operator a clear field to work in, but the procedure is a serious one, as it causes desquamation of endo-epithelium and coagulation of the blood in the intestinal network of vessels, and may cause subsequent intestinal paralysis. It may be replaced by having the assistant forcibly push and maintain the intestines high in the abdomen, his hand being covered with a gauze compress, or the patient may be placed in the Trendelenburg position.

*Dressing* the wound is a very simple matter; in fact, when the edges of the wound are approximated, if the operation has been aseptic, we may say that there is theoretically no need of dressing, and that immobilization and compression are all-sufficient. I have had cases of perfect union when only cotton-batting was used. Still, it is best to guard against possible infection by the use of antiseptics for all that is not contained within the peritoneal cavity. I usually wash the abdomen with a bichloride solution, dust the line of suture lightly with iodoform, apply a compress of iodoform gauze torn into strips and loosely tossed over the wound, over that a layer of absorbent cotton, and then an elastic pad made of peat wrapped in gauze, and finally a flannel bandage going all around the body. There should not be too much wadding nor too heavy a pressure.

*After-treatment. Accidents.*—The catheter should be passed every three hours for two days at least, and longer if necessary. The bed upon which the patient is placed must have been previously warmed; her thighs should be slightly elevated by a cushion placed under the knees. If she be much weakened, and if syncope occur, she should be wrapped in hot cloths and given subcutaneous injections of ether.

Internal hemorrhage shortly after the operation sometimes occurs, and is manifested by sudden anguish, fainting, chills, cold sweats, and a feeble pulse; the face becomes pale, the extremities cold; if a drainage tube have been inserted, the blood will flow through it. In one case of this kind Hofmeier, suspecting this accident in a patient upon whom Schröder had operated, took out two of the stitches eight hours after ovariectomy, and found that the abdomen was full of clots, and that the ligature had slipped off the pedicle; he was able to save the patient. We should never hesitate to follow his example.

The food of the patient on the first day after the operation must

consist of a few pieces of ice, a little cold grog or some champagne *frappé* only, nor should these be given in large amount, for the best preventive of vomiting is an empty stomach. Vomiting due to chloroform has no prognostic importance. On the second day a little milk and Vichy water may be given. Some physicians administer opium to quiet the pain and give sleep; it is bad practice, and its chief effect is to paralyze the intestines.

On the third day, if the vomiting still continue, or if it reappear, and the matter vomited be of a greenish color, if the abdomen be painful and swollen, and the pulse frequent even though the temperature remain low, there is almost a certainty of septic peritonitis. It is well to remember that the pulse has a greater diagnostic value than the temperature. In fact, in surgical inflammations of the peritoneum the temperature is often subnormal. Before death the vomiting (at least at first) becomes almost incessant; the patient dies without great suffering, but with a little sub-delirium. Olshausen<sup>59</sup> long ago pointed out the septic nature of these symptoms. Peritonitis is rather a result than a cause of septicæmia. At the autopsy, besides meteorism, we find only a little turbid serum in the pelvis. Olshausen<sup>60</sup> attaches great importance to paralysis of the intestines, and the absorption of the toxic substances which they contain. Verchère,<sup>61</sup> as well as Sängner,<sup>62</sup> further developed this theory. We must be careful not to mistake this group of symptoms for intestinal obstruction, which it often simulates. It is probably true toxæmia caused by leucomaines and ptomaines originating either from the fluids in the abdomen or from



FIG. 46.—GALANTE'S REFRIGERATING COIL.



the gas and imprisoned matter in the paralyzed intestine. As to the starting-point of septic peritonitis, it has been said to be caused by the cessation of peristalsis due to exposure to the air, either from direct action of the air upon the muscular fibre or indirectly upon the nerves.

However that may be, one of the chief symptoms of the onset of peritonitis is intestinal paralysis, which is recognized not only by meteorism, but by the absence of evacuation of gases. This intestinal paralysis, in this case the result, may at times be the cause of peritonitis; it is of the utmost importance to treat it at the start. On the second day I usually administer an enema of six teaspoonfuls of Bordeaux wine and three teaspoonfuls of glycerin, in order to provoke slight peristalsis; if this does not cause any evacuation of gas, I repeat it on the following day, adding one or two teaspoonfuls of honey of mercurialis,<sup>88</sup> and I introduce into the anus a No. 20 rubber catheter, which should penetrate five inches, in order to allow of the issue of gases in spite of the tonicity of the sphincter. I think this preferable to the administration, by the mouth, of purgatives, which are often rejected by the stomach.<sup>89</sup>

[Calomel, given in doses of  $\frac{1}{6}$  to  $\frac{1}{4}$  gr. every half-hour for ten to eighteen doses is usually perfectly well borne by the stomach and is effective. If necessary it may be followed by tablespoonful doses of magnesia citrate in saturated solution, given at the same intervals. A somewhat more active enema than that recommended by the author is composed of two ounces of glycerite of ox gall, a drachm of spirits of turpentine, and a pint of strong peppermint water.]

After the fourth day, if everything be favorable, the patient may take a little solid nourishment.

On the eighth day the silk sutures are removed (the buried sutures remaining); union is usually complete by that time except in the vicinity of any folds which may overlap. The dressing is now changed for the first time, and another one put on after washing the abdomen with bichloride solution. On the fifteenth day the patient may sit in an arm-chair and a week later may walk a few steps.

After removal of the sutures, an attack of coughing or vomiting has been known to cause secondary disunion of the wound, with the production of intestinal hernia; there have been numerous cases in which this accident was without serious results if the viscera were cleaned and replaced, even after a lapse of several hours; I myself witnessed an example of this in one of my patients, in whom the

hernia occurred at the point of insertion of a drainage tube; a perfect cure followed.

An accident of rare occurrence is the production of emphysema of the abdominal walls, caused by retching; it is not especially grave in itself, but may lead to suppuration.<sup>64</sup>

*Superficial abscesses* may form at the point of suture when antiseptics has been imperfect or when the wound has been secondarily infected by a deeply placed drainage tube whose lower end was in contact with pus. As soon as there is induration and localized pain, we must hasten to reopen a small portion of the wound with a canulated sound, wash it with a strong antiseptic solution, and introduce two small drainage tubes.

*Deep abscesses* near the pedicle or sutures buried in the abdomen<sup>65</sup> are more difficult to recognize. If there be great elevation of temperature, and if by bimanual palpation we feel puffiness of a localized area, we should not hesitate to reopen the abdomen, evacuate the pus, clean the cavity, and establish drainage.

*Parotiditis*<sup>66</sup> has been mentioned as one of the accidents liable to occur during convalescence; it is rare, and also grave, since it indicates a certain amount of septicæmia; the prognosis is serious.

*Subacute peritonitis* may be present from the first, or it may not appear until the tenth or fifteenth day, originating doubtless in the septic mortification of the pedicle, or any other ligatures *en masse* that may have been left in the abdomen; I saw one case which evidently started from some ligatures of the omentum which had been made with poor catgut. Its onset is more insidious than that of the peritonitis which occurs at an earlier stage, and it assumes the form rather of peritoneal septicæmia. Elevation of temperature is rare; meteorism is observed, also vomiting of bilious and then of stercoraceous matter.<sup>67</sup>

Any treatment of the peritonitis is almost powerless to arrest it. As soon as it is apprehended, cold applications may be made to the abdomen, either by means of a bladder filled with ice, or, better yet, by means of Galante's ice coil (Fig. 46), through which constantly passes a stream of iced water. Small pieces of ice may be given by the mouth to relieve the nausea. I consider gaseous drinks, like Rivière's potion, more injurious than beneficial. As to morphine injections, I order them only when the case seems desperate. In these cases reopening of the abdomen has given only bad results. Schröder, Hofmeier, Hegar and Kaltenbach are unanimous in its

condemnation. I tried it once without success, but my one experience did not seem to me conclusive.

Among the more rare accidents, I will mention intestinal occlusion,<sup>68</sup> which has been attributed to adhesions near the buried ligatures or cut surfaces; it may even be favored by the destruction of the peritoneal endothelium caused by the use of sponges or compresses which have been soaked in too strong an antiseptic solution; hence the advice to wash them in boiling water before using them, and in general to be aseptic rather than antiseptic in the peritoneal cavity. Out of one thousand ovariectomies, Spencer Wells observed eleven deaths from intestinal occlusion. As treatment for this accident Bode and Leopold<sup>69</sup> recommend forced injections of hot chamomile infusion with oil and soap; several quarts should be injected, after which the patient is laid on her side. This method, in which Leopold has great faith, may be tried, but there must be no delay in reopening the wound and searching for the obstacle, which is usually an adhesion to the pedicle or to the abdominal wound.<sup>70</sup> In view of the latter possibility, we should proceed with great caution.

Other exceptional causes of death are tetanus,<sup>71</sup> phlebitis, and embolus.

Acute or chronic uræmia has been observed, due to the congestion of already diseased kidneys, by prolonged anæsthesia and traumatism.

*Shock* is a vague term applied to an accident of varied pathogenesis, which may be from unrecognized embolus and fatal uræmia, or paralysis of a heart already impaired by general marasmus.<sup>72</sup>

*Gravity of the Operation.*—The prognosis of ovariectomy, like that of all major operations, depends largely upon whether the case be a simple or a complicated one. Unfortunately there is no existing classification of cases made with the object of bringing out this point, neither would it be easy to make one. Yet, from the more recently published statistics, we may safely come to the conclusion that the extirpation of a cyst without extensive adhesions is at the present day a safe operation. The statistics are also very deficient in the causes of death, nevertheless it may be confidently stated that the greater number are due to septic peritonitis. The malignant tumors with large adhesions are the ones which raise the death-rate. A few operators will not undertake any but favorable cases. The following tables are borrowed from Olshausen:<sup>73</sup>

Spencer Wells, . . . . .	1,000 cases	768 cures
Keith, . . . . .	381 "	340 "
Kœberlé, . . . . .	306 "	231 "
Thornton, . . . . .	423 "	385 "
Tait, . . . . .	405 "	372 "
Olshausen, . . . . .	293 "	266 "
Schröder, . . . . .	658 "	575 "

It would be interesting to analyze these reports in order to ascertain the diminution of the death rate following a greater perfection of technique on the part of the surgeon. Hofmeier<sup>74</sup> did this in the case of his instructor, Schröder, with the following result:

From 1 to 100, . . . . .	17 deaths
" 100 " 200, . . . . .	18 "
" 200 " 300, . . . . .	7 "
" 300 " 400, . . . . .	16 "
" 400 " 500, . . . . .	7 "
" 500 " 600, . . . . .	7 "
" 600 " 658, . . . . .	11 "
658	83 deaths = 12.5%

Hofmeier remarks that of these deaths a very few were due to infection, and that the majority are due to grave accidents following the removal of malign tumors. Thus may be explained the high rate of eleven deaths out of the last fifty-eight cases. In the fifth and sixth hundred, there were two series of twenty and forty consecutive cures. Lawson Tait,<sup>75</sup> who in his first series of 1,000 operations had only 9.2% of deaths, and in a second similar series 5.3%, gives the following figures for his latest ovariectomies: Parovarian cysts, 1 death in 24; unilateral ovarian cysts, 6 deaths in 158; bilateral ovarian cysts, 2 in 78; cysts within the broad ligament, 12 cases without a death.

C. Braun,<sup>76</sup> in his second series of 100 ovariectomies representing operations performed between the years 1884 to 1887, had 13 deaths, or 93.5% of cures. But in this series he does not include 7 deaths which occurred after exploratory incision. G. Granville Bantock,<sup>77</sup> in his fourth hundred series of ovariectomies performed with simple aseptic precautions, had only 4 deaths as against 19 deaths in the first hundred by the Listerian method. Dohrn,<sup>78</sup> out of 100 ovariectomies performed between May, 1883, and April, 1889, had only 4 deaths.

Terrier<sup>79</sup> reports 175 ovariectomies from July, 1874, to February, 1888, with 34 deaths, or 19.3%.

Terrillon,<sup>80</sup> out of 138 ovariectomies, from September, 1887, to June, 1888, had 17 deaths, or 12.3%.

*Results of the Operation.*—In the case of benign tumors the patient usually makes a good recovery; although there is always a liability to a protrusion of the bowels through relaxation of the suture, unless it has been done with the special care I have described. Even then it is well to have the patient wear an abdominal belt to give slight compression; but it need not be of any special design as is needed when the cicatrix is of doubtful strength owing to there having been but one row of sutures.

A cyst of the other ovary or broad ligament may form later and necessitate reopening of the abdomen.<sup>81</sup> The surgeon when called to do a second operation should remember that there is a tendency on the part of the intestines to adhere to the first cicatrix; it is therefore more prudent to begin the new incision a trifle above the upper end of the previous one, and to insert a finger into the opening thus made and use it as a guide in finishing the incision from above downward. Thanks to this precaution, I have been able to avoid wounding intestines which were adherent over a large area, in a case upon which I performed a second laparotomy one year after the first. It was a case of parovarian hyaline cyst which developed upon the right side after the removal of a similar cyst upon the left. On the other hand, I knew of a second laparotomy performed by a surgeon of large experience, in which the small intestine was cut through when the cicatrix was incised; the patient died. I have already spoken of the question of a return of malignant tumors, and of generalization. You will remember that they are usually confined to the peritoneum, rarely invading the abdominal viscera and walls, still more rarely the lungs and mediastinal glands.<sup>82</sup>

Segond has even noted secondary degeneration of the axillary glands. Secondary tumors may be of an epithelial, sarcomatous, or mixed type (Poupinel). They develop rapidly and cause death in the same way as cancers. Is Terrillon<sup>83</sup> correct in holding that a small-sized pedicle implies a benign tumor? I believe this to be purely theoretical. The occurrence of carcinomatous infection mentioned by Nicaise<sup>84</sup> as following puncture of a malignant ovarian cyst seems to me to be simply an error of interpretation; he probably saw the formation of a nodule near the cicatrix and attributed it to the engraft-

ing of cells brought there by the trocar. A simpler interpretation is that of a metastatic neoplasm developed at the *locus minoris resistentiæ*.

*Menstruation and Pregnancy after Operation.*—Patients from whom only one ovary has been removed continue to menstruate and may become pregnant. If both ovaries are completely removed,<sup>85</sup> premature menopause will follow, but it may be delayed for several months. The fact that pregnancy has been known to follow the intentional resection of a portion only of one ovary after removal of the other (Schröder), as well as the persistence of menstruation after cases of so-called double ovariectomy which were evidently incomplete, prove that only a very small portion of ovarian tissue is needed to maintain the reflex influence causing menstruation. It is difficult to be certain that no trace of the ovary is left behind when removing an ovarian tumor with a short pedicle, especially if it be a papillary tumor. I discussed this question more in detail in the chapter upon Amenorrhœa.

*Insanity Following Operation.*—Acute mania and melancholia are more apt to follow ovariectomy than any other operation upon the female genital organs. This occurs particularly where there is hereditary predisposition to insanity, but in exceptional cases there may be no known cause. We should always try to ascertain whether alcoholism or the absorption of iodoform could account for the cerebral derangement, which, it is true, is often merely temporary (as I once witnessed in a remarkable case), but yet which may persist.<sup>86</sup>

Similar occurrences have been noticed after abdominal hysterectomy,<sup>87</sup> and even after operations on the vulva, perineum, cervix, and mammary gland.<sup>88</sup> In this last case, it would seem that there must be a neuropathic tendency which some determining cause would surely sooner or later develop into insanity. The surgeon, however, must bear in mind the possibility of this complication, though it be rare, and even count it as a factor in the prognosis, if he is dealing with a patient with hereditary predisposition to insanity or simply with a neurotic taint.

*Cysts Complicated by Pregnancy. Ovariectomy during Pregnancy.*—Under these circumstances, pregnancy and labor have sometimes been successfully terminated without surgical interference, but only in exceptional cases. As a rule, small pelvic cysts, if they do not interfere with pregnancy, are a formidable complication of labor; large abdominal cysts are almost sure to cause abortion, and run a



great chance of torsion of the pedicle, rupture, or suppuration causing peritonitis. A comparison of the dangers of expectant treatment and the relative innocuousness of timely ovariectomy will cause no hesitancy in a choice.<sup>89</sup> Yet the advisability of operation has been contested by some authorities; some prefer induced abortion,<sup>90</sup> premature labor, or even puncture of the tumor.<sup>91</sup> In the first two cases the obstacle interposed to the retraction of the uterus may be a cause of hemorrhage or puerperal accidents; in the last case there is danger of wounding the uterus, and abortion usually follows under unfortunate conditions.

The question assumes a different character according to whether we are called to the patient before or during labor. Before labor I do not think that there should be any hesitation in performing ovariectomy. The old statistics given by Remy<sup>92</sup> show that out of 67 ovariectomies performed during pregnancy there were thirteen cases of interrupted gestation and death of the patient, 22 cases of abortion followed by cure, 32 cases of labor at term with cure; in other terms, 19.4% of death of the mother, and 50% of death of the child. But the results at the present day are far more encouraging. Out of thirty-six cases operated upon by L. Tait, Spencer Wells, and Schröder, there was but one death. In the great majority of cases the life of the foetus is protected and pregnancy continues. Olshausen mentions seven cases<sup>93</sup> where the gravid uterus was taken for a cyst and punctured. The majority of the operators at once performed Cæsarean section, and five of the patients recovered. Before the fifth month of pregnancy, the operation is far less serious than it is later. According to Schröder,<sup>94</sup> the reason for this is that the pedicle becomes shortened by the opening out of the broad ligaments. However that may be, out of twenty-one cases operated upon after that time there was only one death.<sup>95</sup>

Puncture is only to be resorted to when it is absolutely impossible to operate on the cyst.

*During labor*, forceps, version, craniotomy, and even Cæsarean section<sup>96</sup> have all been tried. First of all, we must make the attempt to push the tumor above the promontory by introducing the fingers into the rectum, the patient being in the genu-pectoral position. If we do not succeed in this, the cyst must be punctured through the posterior vaginal cul-de-sac (Lomer). If its contents are too thick to be evacuated by this means, it has been advised to make a large incision in the same place, to remove the irreducible cyst (usually der-

moid). Forceps are likely to tear the parts; version can rarely be performed. The choice remains between craniotomy if the fœtus is dead, and Cæsarean section if it is alive.

For my part, I should not hesitate to perform laparotomy in order to ascertain whether removal of the cyst were possible; by ovariectomy we could then remove the obstacle, and labor could go on successfully. Even if this were not possible, I do not think that Cæsarean section or Porro's operation offers greater danger to the mother than the blind and excessive violence often exerted through the natural paths,<sup>97</sup> and they possess the additional advantage of saving the life of the child.

## BIBLIOGRAPHY AND NOTES.

1. Panas: Bull. de l'Acad. de Méd., March 18th, 1876.
2. Boinet: Bull. de Thérapeutique, Aug., 1852. Bull. de l'Acad. de Méd., 1852. Iodotherapie, 2d edit., 1865. Discussion à l'Acad. de Médecine. Bull., vol. xxii., 1836.
3. The first incision of ovarian cyst was made by Houston: Phil. Trans., vol. xxxiii., 1724. Le Dran in 1737 did the same bold operation and reduced it to a system. Mém. de l'Acad. de Chirurgie, vol. iii., p. 431.
4. E. MacDowell: London Medical Gazette, vol. xxv. Eclectic Repertory and Analytical Review, Philadelphia, Oct., 1818. Nathan Smith: New York Medical Record, June, 1882. Alban Smith: North American Med. and Surg. Jour., Jan., 1826. Atlee: Amer. Jour. of Med. Sciences, vol. xxix.
5. Lizars: Observations on the Extraction of Diseased Ovaria, Edinburgh, 1825. Ch. Clay: Med. Times, vol. vii., 1842. Results of all the Operations for Extirpation of Diseased Ovaria by Large Incision, London, 1848. Sp. Wells: History and Progress of Ovariectomy in Great Britain. Med.-Chir. Trans., vol. xvi. p. 33, 1863.
6. Paul Gresner: Die Ovariectomie in Deutschland, historisch und kritisch dargestellt, Leipsic, 1870.
7. Olshausen: Die Krankheiten der Ovarien. Kœberlé: Gazette Hebdom., July 13th, 1866. Péan: L'Ovariectomie peut-elle être Pratiquée à Paris avec des Chances Favorables de Succès? Union Médicale, 1868, Nos. 125-145, and Bull. Acad. de Méd., vol. xxxiii.
8. Duplay: Des Indications et des Contre-indications de l'Ovariectomie. Ann. de Gyn., vol. xi., p. 208, 1879. In order to appreciate how rapid has been the progress on this subject, it is interesting to compare the conclusions reached in Duplay's article with those of Chazan reported to the Gyn. Soc. of Dresden. Centr. f. Gyn., 1887, p. 454.
9. Terrillon: Annales de Gynéc., 1885, p. 426.
10. Cohn: Zeits. f. Geb. und Gyn., Bd. xii., Heft 1, 1886.
11. Leopold: Deutsche med. Wochenschr., 1887, No. 4.
12. J. B. Schultze: Corresp. des allg. ärztl. Verein von Thüringen, 1887, No. 3.
13. Poupinel: De la Généralisation des Kystes et Tumeurs Epithéliales de l'Ovaire. Thèse de Paris, 1886.
14. H. W. Freund: Ueber die Behandlung bösartiger Eierstocksgeschwülste. Zeitschr. f. Geb. und Gyn., 1889, Bd. xvii., Heft 1.
15. Runge: Fall von glandulären Ovarialcystomen mit gelatinösem Inhalt und peritonealen Metastasen. Centr. f. Gyn., 1887, No. 15.
16. Hofmeier: Grundriss der gynäk. Operationen, 1888, p. 285.

17. Knowsley Thornton: *Obst. Trans.*, quoted in Schmitt's *Jahrbücher*, Band ccxv., p. 257.
18. Leopold: *Deutsche med. Wochenschr.*, 1887, No. 4.
19. Cohn: *Zeitschr. f. Geb. und Gyn.*, Bd. xii.
20. W. Freund: *Loc. cit.* (14).
21. Lomer: Doppelseitiges Papillom des Ovarium mit Ascites und ausgedehnter Infection des Peritoneum; dauernde Heilung durch Laparotomie. *Centr. f. Gyn.*, 1889, No. 52.
22. S. Pozzi: Quatre Ovariectomies, etc. *Gaz. Méd. de Paris*, Nov., 1879.
23. Bell: *Lancet*, 1887, p. 418.
24. Heinrichius: *Finska Läkars Sällsk. Handl.* *Helsingfors*, xxx., 8, p. 492.
25. Balling: *Hygeia*, xlix., 12, 788.
26. Cameron: *Glasgow Med. Journal*, 1888, vol. xxxi., p. 1.
27. Poltebnoff: *Ejened klin. Gaz.*, St. Petersburg, 1887, p. 209.
28. Wm. G. Mackenzie: *Dublin Journal of Med. Science*, Oct., 1888.
29. R. C. Lucas: *Med. Press and Circular*, London, 1888, xiv., p. 459.
30. Johnson: *Virginia Med. Monthly*, Richmond, 1888, xv., p. 644. The tumor weighed 68 pounds.
31. Davis: *British Med. Journal*, 1887, ii., p. 1,050.
32. Pinnock: *Australian Med. Gazette*, Sydney, 1887, vii., 158.
33. Josephson: *Centr. f. Gyn.*, 1889, No. 47.
34. Terrier: *Progrès Médical*, 1888, No. 24. This was a case, not of cyst, but of uterine fibroids.
35. E. M. Owen: *British Gyn. Journal*, London, 1888, iv., 38.
36. Hoffman: *N. Y. Medical Record*, May 5th, 1888. The tumor was a multilocular cyst with papillary vegetations; weight of the liquid thirteen pounds; weight of solid part, one and three-quarter pounds. Excessive pain formed the indication for operation.
37. J. Homans: *Boston Med. and Surg. Jour.*, 1888, cxviii., p. 544.
38. Coe (*American Journal of Obstetrics*, Feb., 1889) twice opened an abdomen to look for a sponge which had fallen into a pail.
39. S. Pozzi: *Ann. des Mal. des Org. Génit.-Urin.*, May 1st, 1888.
40. Sänger: *Congress of Halle. Centr. f. Gyn.*, 1888, No. 26.
41. Leopold: *Ibidem*.
42. S. Pozzi: *Bull. de la Soc. de Chir.*, December, 1889.
43. Stilling: *Holsher's Annalen*, neue F., I. Jahrgang, 1841.
44. Spencer Wells: *History and Progress of Ovariectomy in Great Britain. Med.-Chir. Trans.*, vol. xli., p. 48.
45. B. S. Schultze: Bericht über die (von 1884-85 und 86) ausgeführten Laparotomien. *Correspondenzblatt des allg. ärztl. Verein von Thüringen*, 1887, No. 3.
46. Schröder: *Gesell. f. Geb. und Gyn. zu Berlin*, July, 1884, in *Zeitsch. f. Geb. und Gyn.*, Bd. xi., p. 360.
47. A. Martin: *Samml. klin. Vorträge*, No. 343, 1889.
48. Gluge and Thiernes in 1845 demonstrated that injections of blood could be made into the abdominal cavity with impunity. Recently experiments of intraperitoneal transfusion have caused their repetition in a human being. Edler: *Die traumatisch. Verletz. der parench. Unterleibsorgane. Archiv für klin. Chir.*, 1886, p. 198. Stephanesco (*Considerat. sur le Peritoine. Thèse de Strasburg*, 1871) made injections of chemically pure air and of some colloid substances without any bad result.
49. I have used it since 1886. *Bull. de la Soc. de Chirurgie*, Oct. 19th, 1887.
50. Wertheimer: *Essai sur les Hernies Consécutives à la Laparotomie. Thèse de Paris*, No. 163, 1887. W. Gill Wylie: *Ventral Hernia Caused by Laparotomy.*

Amer. Journal of Obstetrics, January, 1887. E. Fasola: Hernie Abdominale Consécutive à la Laparotomie. *Annali di Obstet. e Gynecol.*, No. 1, 1888.

51. Von Hacker: *Wiener med. Wochenschr.*, No. 48, 1885.

52. The first clear idea of the decortication of these cysts was given by Miner, of Buffalo. *Internat. Med. Congress*, 1876, p. 801. For a description of the technique, see L. Tait: *Edinburgh Med. Journal*, July, 1889.

53. William Goodell (*Amer. Journal of Obstetrics*, Jan., 1888), in an interesting study of these cysts, proposes to call them intra-ligamentary cysts, reserving the name of parovarian cysts or cysts of the broad ligament for those with clear fluid contents. It seems to me that the only way to avoid confusion is to indicate the nature of the contents by saying parovarian hyaline cysts, and papillary intra-ligamentary cysts, or papillary cysts of the broad ligament.

54. Schopf: *Allg. Wiener Med. Zeit.*, No. 31, 1886.

55. Gusserow: *Charité Annalen*, xii. Jahrgang.

56. Péan: *Union Médicale*, December, 1869. *Gazette des Hôpitaux*, Nov. 25th, 1871. Urdy: *De quelques Cas Difficiles d'Ovariectomie et d'Hystérotomie*. Thèse de Paris, 1874.

57. Terrier: *Résultats Fournis par l'Ablation Incomplete des Kystes de l'Ovaire*. *Revue Chir.*, 1881, vol. i., p. 625.

58. Rheinstädter: *Sieben Ovariectomien mit Einnäherung der Tumorbasis in die Bauchwunde; Heilung ohne Recidiv*. *Zeits. f. Geb. und Gyn.*, 1884, Bd. x., p. 257.

59. Olshausen: *Die Krankheiten der Ovarien*, chap. xliii.

60. Olshausen: *Centr. f. Gyn.*, 1888, No. 1, p. 10.

61. Verchère: *Compte Rendu du 3e Congrès fr. de Chir.*, March, 1888.

62. Sänger: *Gyn. Soc. of Leipsic*, Feb. 20th, 1888. *Centr. f. Gyn.*, No. 26, June 30th, 1888.

63. This method of rapidly producing peristalsis after laparotomy is in general use. Hegar and Kaltenbach: *Die operat. Gyn.* Hofmeier: *Grundriss der gynäk. Operat.* Lubarsch: *Dissert. Inaug.*, Strasburg, 1884. Wylie: *Medical Record*, March 19th, 1887. P. Mundé: *Amer. Jour. of Obst.*, 1888, vol. xxi., p. 186. The greater number of French surgeons also practise it.

64. Winter (*Obst. and Gyn. Soc. of Berlin*, May 10th, 1889; *Centr. f. Gynäk.*, 1889, No. 24) observed two cases of the kind, of which one occurred under the eye of the operator; in one case there was resolution, in the other an abscess followed.

65. J. Boeckel (*Gazette Médicale de Strasburg*, 1881, p. 75) reports two very convincing cases of accidents due to non-absorption (and probably to the insufficient disinfection) of the catgut: one of the cases was peritonitis, the other a deep abscess; both recovered.

66. Matwef: *Annales de Gynéc.*, 1885, p. 405. Bumm: *Ueber Parotitis nach Ovariectomie*. *Münchener Wochenschr.*, 1887, No. 10. He was able to find only seventeen published cases.

67. Levrat: *Septicémie Péritoneale après l'Ovariectomie*. Thèse de Paris, 1880.

68. Nieberding: *Gyn. Congress at Halle*. *Centr. f. Gyn.*, 1888, No. 26. Hirsch: *Ueber Darmocclusion nach Ovariectomie*. *Arch. f. Gyn.*, 1888, Bd. xxxii., Heft 2. Salin: *Centr. f. Gyn.*, 1889, p. 822. Tuttle: *Amer. Jour. of Obst.*, 1869, p. 952. A. Obolinski: *Berliner klin. Woch.*, 1889, No. 12.

69. Bode and Leopold: *Gyn. Soc. of Dresden*, Jan. 3d, 1889. *Centr. f. Gyn.*, 1889, No. 30.

70. Wolff Hirsch: *Ueber Darmocclusion nach Ovariectomie*. *Arch. f. Gynäk.*, Bd. xxxii., Heft 2.

71. Thiriart: *Relation de Quatre Cas de Tetanos Observés à la Suite de l'Ovariectomie*. *Comptes Rendus du Congrès Français de Chirurgie*, 2d session, 1886, p.

97. Johnson (Journal of the American Medical Association, July 13th, 1889, 63) collected fifteen cases. Richelot: Bull. de la Soc. de Chir., 1888, p. 696.
72. Hofmeier: Zur Lehre vom Shock. Zeits. f. Geb. und Gyn., vol. xi., p. 366.
73. Olshausen: Loc. cit. (59).
74. Hofmeier: Loc. cit. (72), p. 311.
75. L. Tait: Seconde Série de Mille Cas Consécutifs de Laparotomie. Bulletin Médical, 1888, No. 89.
76. C. Braun von Fernwald: Ueber ein zweites Hundert Ovariectomien. Wien. klin. Wochenschr., 1888, i., 4-7. Wiener med. Blätter, xi., 19, p. 587.
77. G. Granville Bantock: British Gyn. Journal, 1889, vol. v., p. 343.
78. Dohrn: Hundert Ovariectomien aus der Königsberger Frauenklinik. Centr. f. Gyn., No. 9, 1890.
79. Terrier: Revue de Chirurgie, vol. ii., p. 34; vol. iv., p. 1; vol. v., p. 12, vol. vi., p. 985; vol. vii., p. 677; vol. viii., p. 965; vol. ix., p. 304. These results may be thus divided into series of twenty-five ovariectomies each: 1st series from 1874 to 1880, three deaths; 2d series, 1880 to 1882, nine deaths; 3d series, 1882 to 1884, two deaths; 4th series, 1884 to 1885, five deaths; 5th series, 1885, six deaths; 6th series, 1885 to 1886, four deaths; 7th series, 1886 to 1888, five deaths.
80. Terrillon: Bull. de la Soc. de Chir., 1884, p. 659; 1886, p. 904; 1887, p. 776; 1888, p. 776. The series are of thirty-five cases each, excepting the first which is of thirty-three cases: 1st series, 1880 to 1884, four deaths (out of thirty-three cases); 2d series, 1884 to 1886, six deaths (out of thirty-five cases); 3d series, 1886 to 1887, three deaths; 4th series, 1887 to 1888, four deaths.
81. A. Martin: Ueber die an derselben Person wiederholte Laparotomie. Zeits. f. Geb. und Gyn., Bd. xv., p. 239. He reports four cases observed by himself.
82. Poupinel: Epithélioma Kystique Multiloculaire Végétant de l'Ovaire Gauche; Ovariectomie, Guérison, Epithélioma du Sein Gauche Récidivant deux fois après l'Ablation Totale: Généralisation du Cancer au Péritoine et probablement aussi à la Plèvre; Mort. Annales de Gynécologie, Jan., 1890, p. 35.
83. Terrillon: Bull. de la Soc. de Chirurgie, 1885, 269.
84. Nicaise: Revue de Chirurgie, 1888.
85. Ormières: Thèse de Paris, 1880. Terrier: Revue de Chirurgie, 1885, p. 953. Auvaré: Gaz. Hebdom., p. 274. Olshausen: Loc. cit., chap. xlv.
86. Montfort: Archives de Tocologie, August 15th, 1886. On the other hand, ovariectomy performed upon an insane patient has been known to result in a cure of the mental trouble. Terrillon: Annales de Gynécologie, 1887, ii., p. 204.
87. Kaarsberg: Nord. med. Arkiv, Bd. xix., Heft 4, reviewed in Centr. f. Gyn., 1888, p. 692. Lossen and Fürstner: Berlin. klin. Woch., 1880, No. 34. Th. Keith: British Med. Journal, December 10th, 1887.
88. Barwell: Congrès Médic. International de Londres, 1885. Gnauck (Gyn. Soc. of Berlin, May 27th, 1887; Centr. f. Gyn., 1887, No. 26) reports a case of hypochondriasis following a second operation of perineorrhaphy. E. Ill: Pittsburg Medical Journal, Jan. 16th, 1888. Grace Peckham: Med. Record, Feb. 18th, 1888. Werta: Ueber Entstehung von Psychosen im Gefolge von Operationen am weibl. Genitalapparate. Verhandlungen der deutschen Gesellschaft f. Gynäk., 2d Congress, Halle, 1888, p. 60 et seq. Important discussion. Gaillard Thomas (New York Medical Journal, May 25th, 1889, p. 580) quotes six cases of mania following operation, of which two were fatal; four of the women had an hereditary taint; two cases followed ovariectomy; one perineorrhaphy; one Emmet's operation; two amputation of the breast. Some cases published, like those of Kreutzmann, of San Francisco (New York Med. Monatschrift, Bd. i., No. 2, Feb., 1889, p. 87) seem doubtful; they probably were cases of uræmic poisoning following ovariectomy.
89. Reuter: Ovariectomie bei Gravidität. Inaug. Dissert., Jena, 1888.

90. Barnes: *Traité Clinique des Maladies des Femmes*, French transl., 1876, p. 341.

91. Stolz, according to Dumairon: *Thèse de Strasbourg*, 1868. Treille: *Les Tumeurs de l'Ovaire dans leurs Rapports avec l'Obstétrique*. *Thèse de Paris*, 1873. Boinet and Ferrand: *Article Ovaire du Dictionnaire Encyclopédique*, 2d series, vol. xix., p. 220. Polaillon: *Bull. de la Soc. de Chir.*, Aug., 1885.

92. S. Remy: *De la Grossesse Compiquée de Kyste Ovarique*. *Thèse d'Agrég.*, Paris, 1886.

93. Olshausen: *Loc. cit.* (59), chap. xviii.

94. Schröder: *Mal. des Org. de la Femme*, French transl., 1886, p. 484.

95. Terrillon and Valat (*De la Conduite à Tenir en Présence d'une Grossesse Compiquée de Kyste Ovarique*; *Archives de Tocologie*, April, 1888, p. 207) report three cases followed by cure; in one of them an abortion followed the operation which was performed in the second month of pregnancy. Many works have recently been published on this subject.

96. S. Remy: *Loc. cit.* (92).

97. Nolting: *Schwangerschaft und Geburt complicirt durch Ovarialtumor*. *Dissert. Inaug.*, Berlin, 1884. He reports the case of a multipara who had an ovarian cyst as large one's fist. At the time of labor, the application of the forceps not succeeding, the cyst was punctured. The child was stillborn: four days later the mother succumbed to puerperal accidents. J. Williams: *Note on the Involution of the Puerperal Uterus in the Absence of the Ovaries*. *American Journal of Obstetrics*, 1884, p. 778. He performed a successful ovariectomy during labor.

98. [*Mercurialis annua* L., one of the Euphorbiaceæ, is officinal in the French Codex. It is mucilaginous and emollient. The "honey" is made by infusing 125 parts of the mercurialis herb with 1,000 parts of water for twelve hours, expressing, decanting, filtering, and then adding clarified honey (about 1,000 parts) to produce a sp. gr. of 1.27.]



## CHAPTER VIII.

### SOLID TUMORS OF THE OVARY.

As a rule, we include, under the head of solid tumors of the ovary, fibroma, sarcoma, and epithelioma or carcinoma. A few writers add papilloma, enchondroma, and tubercle. I shall not follow their example. In fact I have already described the first with the papillary cysts, of which it is in reality only an appendage. Enchondroma has no real clinical existence; it is an exceedingly rare anatomical lesion (Kiwisch). As to tubercles, they are very rarely situated in the ovary, and the symptoms to which they give rise are tubercular peritonitis or pyo-salpingitis, in which the microscope reveals giant cells and bacilli; their symptomatology is easily confounded with that of other suppurative processes of the appendages, of which I have already spoken in the chapter on Cystic Oöphoro-salpingitis.

**FIBROMA.**—*Pathological Anatomy.*—Fibroids of the ovary are rare. These do not form circumscribed new growths, like fibroids of the uterus, but seem rather to be a kind of fibroid degeneration of the organ which is so uniformly hypertrophied that its shape and relations are not altered. Leopold<sup>1</sup> pointed out the fact that the tube remains free instead of becoming a part of the ovarian tumor, as is the case with cysts. Yet if the tumor opens out the broad ligament and becomes enclosed within it, this distinction disappears. We may then have great difficulty in distinguishing a fibroma originating in the ovary from one originating in the uterus which acquires the same relations.<sup>2</sup> Simple fibromata are usually small. It is the fibro-sarcomata<sup>3</sup> and fibro myxomata<sup>4</sup> which attain such enormous proportions. Still, Alban Doran<sup>5</sup> removed a fibroid of the ovarian ligament which weighed no less than seventeen pounds. Simple fibroids are hard in consistency, and have a mammillated surface; they usually have a pedicle and are free from adhesions because of the ascites which they cause. An interesting variety of fibroid, from an anatomical standpoint merely, is the fibroid of the corpus luteum described by Rokitansky:<sup>6</sup> it is always very small; still, Klob<sup>7</sup> has seen one as large as a child's head. On the section we see the denticulated folds of the corpus luteum, whose

structure can be recognized by the microscope. Ovarian fibromata are usually hollowed out into little geodes containing fluid; it is difficult to decide whether these cavities come from the Graafian follicles from limited points of molecular disintegration, or from the dilatations of lymphatics.<sup>8</sup> Calcification and even ossification of ovarian fibroids has been met with.<sup>9</sup> The structure of these tumors is chiefly fibrous in the true sense of the word; there are many connective-tissue fibres and few or no unstriated muscle fibres; if these are present to any extent, it is probable that the origin of the tumor has been misconceived, and that it is derived from the uterus. Exceptionally the vessels may be of unusual size, as in the cavernous fibromata of Spiegelberg; but in these very vascular tumors there is usually an admixture of sarcomatous tissue.

Fibroids of the ovary are met with relative frequency in young women. Leopold mentions thirteen cases at from five to thirty years of age, and only four at thirty to forty years. They are also seen in aged women. Terrier<sup>10</sup> removed one by laparotomy from a woman of seventy-six years.

*Symptoms.*—Ascites is what usually attracts notice at first; it is caused by the exceeding mobility of the tumor, thus resembling ascites caused by certain pediculated fibroids of the uterus. When this symptom is absent, the tumor may escape notice, or be discovered by chance, if bimanual exploration be performed or if laparotomy be done for any other reason.

Their course is slow. Peritonitis from torsion of the pedicle has been noticed (Van Buren), as well as some cases of inflammation (Rokitansky, Kiwisch, Safford Lee).

*Diagnosis.*—It is almost impossible to distinguish fibroma of the ovary from a pediculated fibroid of the uterus; the ascites might also cause us to think there was a malignant tumor. Exploratory incision alone can decide the question. This is the more legitimate since the tumor must be removed in any case. The prognosis is favorable in the case of a pure fibroma, which is a benign tumor. It should, however, be removed by laparotomy as soon as it gives rise to pain, and even as soon as it is recognized, for we can never be certain that it is not a sarcoma.

*SARCOMA.—Pathological Anatomy.*—This neoplasm is of rare occurrence: according to valuable calculations based upon Schröder's ovariectomies, Cohn<sup>11</sup> estimates the frequency as about 1% in relation to cysts. It is usually bilateral. The spindle-celled or fibroplastic

variety is more frequent than the round-celled or embryoplastic; the first has a lardaceous consistency, the second is much softer. Cystic cavities and foci of fatty degeneration are numerous in the substance of the tissue. They contain many blood-vessels. Although usually medium-sized, they may attain an enormous volume. According to Sinéty, proliferous cysts (the mucoid epithelioma of Malassez) in which the solid element predominates have often been confounded



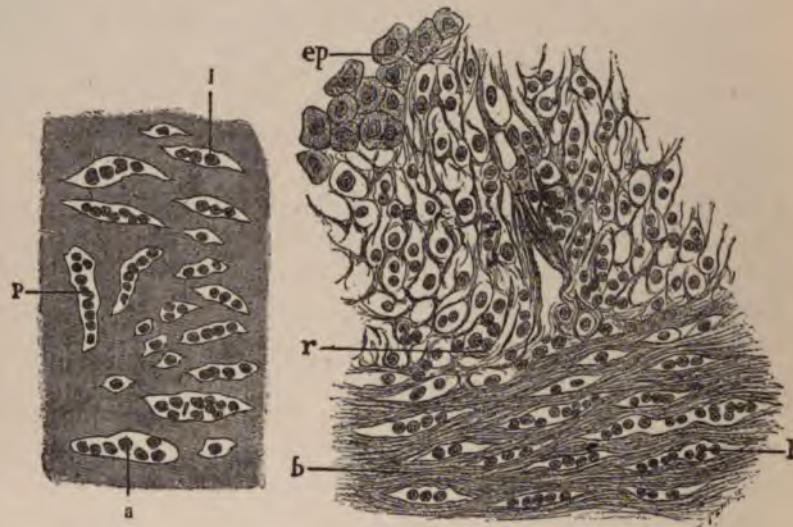

FIGS. 47 AND 48.—ENDOTHELIOMA OF THE OVARY (POMORSKI).

FIG. 47.—Commencing proliferation of endothelium in the lymphatic spaces. *l*, Lymphatic space with endothelial cells in the midst of an interstitial substance of the nature of connective tissue; *a*, alveolar dilatation of lymphatic space; *p*, proliferation of cells which arrange themselves like a row of beads. (Hartnack, *oc.* 3, *ob.* 7.)

FIG. 48.—Reticular modification of connective tissue under the influence of the endothelial proliferation. Same enlargement.) *l*, Lymphatic space elongated and becoming transformed into an alveolus; *b*, bundles of interstitial connective tissue; *r*, transformation of fibrous connective tissue in a reticulum; *ep*, transformation of epithelial cells into epithelioid cells; connection of the large cells with the ground substance.

with the sarcomata. Possibly the description of a mixed variety, analogous to adenoma and carcinoma (Olshausen) may be due to this confusion.<sup>12</sup>

While on this subject, I will speak of some researches to which the novelty of the results obtained lends interest. There has lately been described a variety of ovarian neoplasm, histologically intermediate between epithelioma and sarcoma, found in certain degenerated dermoid cysts, in papillary cysts, and in those solid tumors riddled with small cavities, which have hitherto been classed with the



sarcomata. Eckhardt<sup>13</sup> and Pomorski<sup>14</sup> called them endotheliomata to indicate their origin from the endothelium of the lymphatic spaces or capillaries, or even of the capillary blood-vessels (Eckhardt). They were able to follow step by step on the one hand the transformation of the connective-tissue elements into epithelioid cells, on the other the abundant proliferation of the endothelium of the lymphatic spaces of the connective tissue. This neoplasm is therefore a mixed variety, and shares the structure of tumors of connective-tissue origin



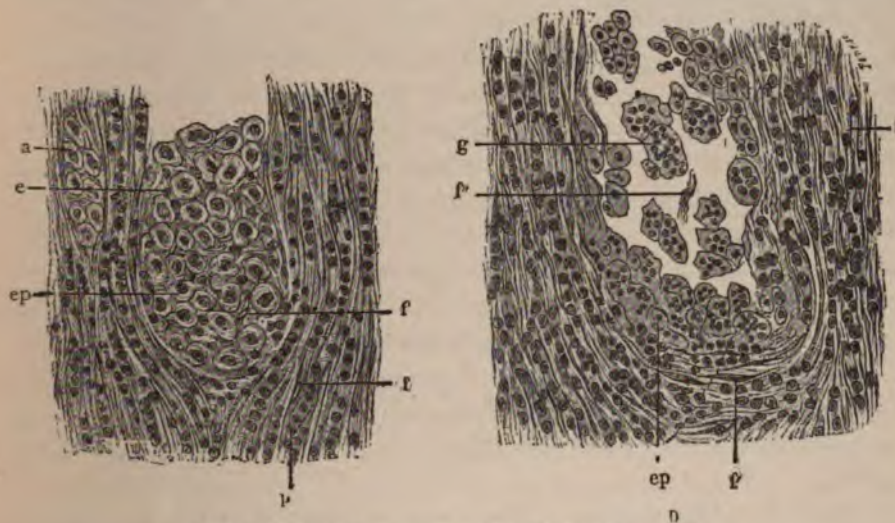

FIGS. 49 AND 50.—ENDOTHELIOMA OF THE OVARY (POMORSKI).

FIG. 49.—Parallel layers of connective tissue, beginning of the formation of alveoli. (Same enlargement.) *p*, Bead-like row of cells; *f*, *f'*, fusiform cells, the remains of fibrous connective tissue; *ep*, direct transformation of the tumefied cells into epithelioid cells; *e*, cell resulting from the proliferation, situated between the epithelioid cells, and not yet completely transformed; *a*, beginning stratification of connective tissue, under the influence of the cellular proliferation within a large alveolus which is in process of formation.

FIG. 50.—Alveolus. (Same enlargement.) *ep*, Direct transformation of proliferated cells into epithelioid cells; *g*, giant cell; *f*, fusiform cells forming a partition in the interior of the alveolus; *f'*, fusiform cells in the wall of the alveolus.

or sarcoma, and tumors of epithelial origin or carcinoma<sup>15</sup> (Figs. 47, 48, 49, and 50). Leopold<sup>16</sup> was the first to point out this variety of ovarian tumor. Two other observations, analogous from a histological standpoint, although differing widely from the standpoint of the macroscopic pathological anatomy, had been published by Marchand.<sup>17</sup> We may even apply to this type of tumor the observations made long ago by Olshausen-Ackermann<sup>18</sup> and Flaischlen.<sup>19</sup> From the facts known, we can see that we have here to do with a curious variety of sarcoma, either primary (papillary tumor of the ovary or microcystic sarcoma)



or secondary (degeneration of the walls of a dermoid cyst). The interest attaching to these theories is great, but purely histological. From a clinical point of view, it would seem that these tumors are of great malignity. The symptoms are those of a rapidly developing malign tumor.

Their surface is smooth, and the general form of the ovary is retained; the lesion is sometimes bilateral.<sup>20</sup> Pregnancy sometimes stimulates it to rapid development. Munchmeyer,<sup>21</sup> in a case where pregnancy caused an enormous development of the tumor, was obliged to perform craniotomy. Ascites is always present, and cachexia rapidly appears. This rapid course is what clinically distinguishes sarcoma from fibroma. It is more often seen in the young than fibroma, as in epithelioma age furnishes no data for diagnosis. The only treatment is extirpation. A relapse is more to be feared than in fibroma, but is less fatal than in epithelioma. C. Braun<sup>22</sup> reports a well-authenticated case of ovarian sarcoma in which a cure had been maintained without relapse for eleven years.

**EPITHELIOMA OR CARCINOMA.**—If we exclude the secondary cancerous degeneration of cysts, primary cancer of the ovary is rare. Yet it has been noted at all ages, even in infancy.

*Pathological Anatomy.*—Two principal anatomical forms are described; one diffuse and medullary, the other superficial and papillary.

There is great confusion upon this last point, and many cases of ruptured papillary cysts have been given the name of cancer or of cancerous papilloma. We must, with Cohn,<sup>23</sup> be careful to discriminate between the vegetations distinctive of the two morbid growths, which, although they may look alike to the naked eye, are seen under the microscope to possess a structure characteristic of either carcinoma or papilloma. The diagnosis is complicated by the fact that the transition from one of these forms to the other may be clinically and anatomically indistinguishable. Epithelioma or medullary carcinoma should also, at least theoretically, be clearly distinguished from the proliferous glandular cysts with colloid and gelatiniform contents and with small cavities, which may have the same general appearance to the naked eye. Even under the microscope, an exact distinction is often difficult, because of carcinomatous degeneration of the cyst walls. In fact, we have to confess, with De Sinéty,<sup>24</sup> that "at this date it seems impossible for us to trace a clear line of demarcation between cysts and cancer of the ovary." But although this is absolutely true

as regards a large number of cases doubtful from an anatomical point of view, yet from a clinical standpoint we can usually make a distinction, though even here we may fall into many errors. Winter<sup>25</sup> has seen the Fallopian tube perforated and invaded by a cancer originating in the ovary, which distended it in such a manner as to simulate a hydro-salpinx.

The symptoms are in no wise characteristic at the onset. But before long the development of ascites, the fluid of which is often tinged with blood, the general wasting, and the extraordinarily rapid progress of the tumor emphasize its malignant character. We may see œdema of the lower limbs, thrombosis, and finally a metastatic generalization. The diagnosis is doubtful only in the first stages, when we may think that there is a fibroma or a sarcoma. The course of the disease soon settles all doubts.

As to treatment, there are two methods advocated. Some, among whom is found Schröder, in view of the small chance of recovery held out by operation, and the greater risks undergone than in the case of benign tumors, recommend abstention from operative procedures, and the administration of palliatives. Others, believing that the patient may be relieved for a while, or even temporarily cured, operate, even though complete extirpation be not possible. Spencer Wells, Gaillard Thomas, Ruge, Cohn, A. Martin, and Duvelinx<sup>26</sup> hold the latter opinion, in which I share. I believe with the last-named writer that when in doubt we are justified in making an exploratory incision, and that this is not as harmful as Olshausen believes. In the only two cases in which I performed it, the patients, on the contrary, had a decided diminution of the ascites for several months.

#### BIBLIOGRAPHY AND NOTES.

1. Leopold: Die soliden Eierstocksgeschwülste. Arch. f. Gyn., 1874, vol. vi.
2. Spencer Wells (Des Tumeurs de l'Ovaire et de l'Utérus, French trans., Paris, 1883) even claims that the majority of so-called ovarian fibroids are merely uterine fibroids which have migrated.
3. Spiegelberg (Monatschr. für Geb., Band xxviii., p. 415) describes a fibroid weighing thirty kilogr. It was probably a fibro-sarcoma (Schröder). Monod (Bull. Soc. de Chirurg., Nov. 13th, 1889) removed from a woman of 50 years a fibro-sarcoma as large as a melon, accompanied by an enormous amount of ascites.
4. Martin (Traité Clin. des Mal. des Femmes, French trans., p. 590) in June, 1886, removed from one woman two ovaries which had undergone fibro-myxomatous degeneration, and which both together weighed about five pounds.
5. Alban Doran: British Med. Journal, June 8th, 1888.



6. Rokitsansky: Lehrbuch der pathol. Anat., 3d edit., vol. iii., p. 423.
7. Klob: Path. Anat. der weibl. Sexualorg., 4th edit., vol. ii., p. 127.
8. Patenko: Ueber die Entwicklung der Corpora fibrosa in den Eierstöcken. Centr. f. Gyn., 1880.
9. Waldeyer: Archiv f. Gyn., 1871, Bd. ii.
10. Terrier: Progrès Méd., 1888, p. 24.
11. Cohn: Zeit. f. Geb. u. Gyn., Bd. xii., p. 7.
12. Seeger (Ueber solide Tumoren der Ovarien. Dissert. Inaug., Munich, 1888) describes three cases of carcinoma sarcomatosum.
13. Eckardt: Ueber endotheliale Eierstocktumoren. Zeitschr. für Geb. und Gyn., Bd. xvi., Heft 2, p. 344, 1889. The case was one of a dermoid cyst which had apparently undergone sarcomatous degeneration.
14. Pomorski: Endothelioma Ovarii. Zeitschr. f. Geb. und Gyn., Band xviii., Heft 1, p. 92, 1890.
15. The first description of tumors of this nature was given by Kolaczek: Ueber Angiosarcoma, in Zeitschr. f. Chir., Bd. ix. and xiii. He collected sixty observations published under the most widely differing names, but all possessing the common characteristic of being derived from the capillary walls, and therefore of being endothelial or perithelial productions. He called them angiosarcoma. Kolaczek's observations were almost exclusively limited to tumors of the head, which started from the forehead, cheeks and jaw; none of them relate to the ovary. Golgi (Sulla Struttura e sullo Sviluppo degli Psammomi, Pavia, 1869, reviewed in Virchow's Archiv, Bd. li., p. 311) was the first to call these tumors endothelioma. From a purely histological point of view, it is interesting to study in connection with these tumors the researches of Michel: Beitrag zur Kenntniss der sogen. Stauungspapille und der pathologischen Veränderungen in dem Raume zwischen äusserer und innerer Opticus-Scheide. Arch. f. Heilkunde, xiv., 1.
16. Leopold: Die soliden Eierstocksgeschwülste. Arch. f. Gyn., Bd. vi. He gives it the name of Lymphangioma Cystomatosum. The tumor was found at the autopsy of a little girl of eight years, and was as large as a head. Upon section, it was seen to possess a reticulated stroma studded with a great number of small cystic cavities.
17. Marchand: Beitrag zur Kenntniss der Ovarialtumoren. Abhandlung der Naturforscher-Gesellschaft, Halle, 1879, Bd. xiv., Heft 3. The first case was one of bilateral papillary tumor in a woman of 48 years; the second case, one of nodules scattered through an ovary which was half the size of an apple, met with in an inguinal hernia.
18. Olshausen: Krankheiten der Ovarien, 2d edit., p. 340. Tumor the size of a head, found during the autopsy of a young girl of 17 years. It was composed of a reticulated stroma of capillaries filled, not with blood-corpuscles, but with round cells. The meshes of the network were filled with an albuminous mass studded with nodules. Eckardt (loc. cit. [13]) considers this an example of intravascular endothelioma of the ovary, and compares it with the case studied by himself.
19. Flaischlen: Zur malignen Degeneration von Ovarialkystomen. Zeitsch. f. Geb. und Gyn., Bd. vii., p. 449. Multilocular dermoid cyst with apparently sarcomatous degeneration of the walls of the sac, in which a microscopical examination shows that the connective tissue originates in the lymphatic spaces.
20. Weinlechner presented before the Obst. and Gyn. Soc. of Vienna, March 26th, 1889, the two ovaries of a young girl of 21 years, which weighed 20 to 23 ounces and were transformed into round-celled sarcoma. Centr. f. Gyn., 1889, No. 36.
21. Munchmeyer: Gyn. Soc. of Dresden, July 4th, 1889. Centr. f. Gyn., 1890, p. 186.

22. C. Braun: Obst. and Gyn. Soc. of Vienna, March 26th, 1889. *Centr. f. Gyn.*, 1889, No. 36.
23. Cohn: *Loc. cit.* (11), p. 23.
24. De Sinéty: *Traité prat. de Gynéc.* p. 758.
25. Winter: Obst. and Gyn. Soc. of Berlin, June 24th, 1887, p. 497.
26. See the discussion upon this point at the Obst. and Gyn. Soc. of Berlin, November 27th, 1885, p. 9. See also above the bibliographical references in regard to the indications and contra-indications of ovariectomy.

## CHAPTER IX

### TUMORS OF THE FALLOPIAN TUBES, BROAD AND ROUND LIGAMENTS.

TUMORS OF THE FALLOPIAN TUBES.<sup>1</sup>—FIBROIDS are rare and of small size; they develop toward the exterior, and do not as a rule diminish the calibre of the oviduct. Epithelioma or carcinoma and sarcoma, as a rule, are derived from cancer of the ovary or of the uterus. We may at times see advanced cancer of the ovary with a perfectly healthy tube. This remarkable fact is no doubt due to the direction of the lymph stream (Olshausen). Out of seventy-three cases of cancerous uteri, Kiwisch noted cancer of the tubes eighteen times, and Dittrich out of ninety-four cases of various kinds of cancer, found malignant degeneration of the oviduct four times only. This affection is therefore infrequent. Orthmann<sup>2</sup> collected the reports of thirteen cases, in which the uterus was nine times the starting-point of the disease and the ovary four times. In a unique case in A. Martin's clinic, the carcinoma (epithelioma) of the tube was primary; it was a cancer of papillary vegetative form in a woman of fifty-one years. I have been able to find very few additional records of authentic primary tubal cancer; another<sup>3</sup> was reported by Sanger,<sup>3</sup> but was a sarcoma; a third, operated upon by Landau and presented by Gottschalk,<sup>4</sup> was also sarcoma. A fourth carcinoma or epithelioma is reported by Kaltenbach,<sup>5</sup> and a fifth by A. Doran.<sup>6</sup> The ovary and the tube in the last case were carcinomatous, but the affection of the latter was evidently primary. The patient was forty-eight years old, and for three years had had a watery and sometimes a bloody discharge from the vagina; pelvic inflammation followed curetting, which was of no benefit, and the tumor of the appendages, which had not been present before, began to develop at that time.

From the reports published it would seem that cancer of the tube appears more particularly at the menopause, and is of slow growth. It very early gives rise to a bloody discharge through the vagina, but the uterus preserves its integrity.

A. Doran<sup>7</sup> describes a papilloma of the tubes which he considers

benignant, and which he compares to condyloma of the vulva and vagina. He thinks that these growths are not neoplasms, but simply hyperplasiæ due to chronic inflammation of the organ. He reports two interesting cases, which, however, do not suffice to prove that these lesions form any definite clinical type. It is very probable that in this case, as in the case of ovarian papilloma, an anatomical form of identical appearance may from some unknown cause develop into either a benignant or malignant tumor. Bland Sutton, who also considers papilloma of the tube to be a special and benign anatomical form of tumor, attaches great importance to gonorrhœa as a predisposing cause. If this theory be true, it would be difficult to account for the rarity of the affection. We must be careful not to confound papilloma with foliaceous hypertrophy of the folds of tubal mucous membrane in some cases of salpingitis.

TUMORS OF THE BROAD LIGAMENTS.—The cysts have been studied with ovarian cysts, to which they belong clinically. Fibroid bodies independent of the uterus have been observed in the broad ligament. It is impossible to determine whether they are primarily developed at the expense of the prolongations of connective tissue and muscular tissue belonging to these folds or whether they are due to a migration of fibroid bodies from the uterus. Klob, Kiwisch, and Virchow<sup>8</sup> hold to the latter opinion; while Sängner,<sup>9</sup> Bilfinger,<sup>10</sup> and Freund have demonstrated the autogenous origin in cases upon which they operated.

Tédenat<sup>11</sup> observed an enormous fibro-cystic tumor accompanied by other purely fibroid tumors of the broad ligament. We must not mistake for small fibroids the accessory ovaries whose possible existence has been pointed out by Waldeyer and Beigel;<sup>12</sup> they are rarely as large as a cherry, and never larger.

*Lipoma* has rarely been observed in the broad ligament. I saw one case which had been mistaken for an ovarian cyst because of the misleading sense of fluctuation. The patient suddenly died of embolus three days after an exploratory puncture. Terrillon<sup>13</sup> operated upon a case in which an enormous tumor weighing sixty pounds sprang from the mesentery. The enucleation of these subserous tumors leaves a large cavity which must be treated in the manner described for intraligamental fibrous bodies of the uterus.

*Epithelioma and Sarcoma.*—In this situation these neoplasms result from an extension of neighboring tumors situated either in the peritoneum, the ovary, or the uterus. Bandl has seen some cases where they came from the pelvic ganglia.

*Parovarian Varicocele. Phleboliths.*—Varicose dilatation of the utero-ovarian veins, which was pointed out by Richet<sup>14</sup> and his pupil Devalz,<sup>15</sup> was found no less than ten times out of three hundred autopsies performed by Winckel. Their size must certainly be greater in the living subject than in the cadaver. Winckel<sup>16</sup> has found thrombi, and Klob and Bandl phleboliths.

*Echinococci.*—Freund<sup>17</sup> devotes an important monograph to the study of these parasites in the female pelvis; they travel about in all the cellular interstices communicating with the superior pelvi-rectal space, which seems to be their point of entrance, and may thus reach the broad ligament, pass into the iliac fossa, and pass out of the pelvis either below or above the crural arch. They cause chronic inflammation with induration of the connective tissue round about them. There may be no local symptoms outside of the pressure phenomena, and the general health is not affected. The tumors are round and elastic, situated as a usual thing near the rectum in the posterior part of the pelvis, slightly movable, not painful. With bimanual palpation we recognize the fact that they are not continuous with the uterus or ovaries. There is danger that an exploratory puncture might be followed by inflammation.

The diagnosis can only be made by exclusion and by the aid of medical geography, which teaches us the relative frequency of echinococci in certain countries, Iceland, Mecklenburg, etc. The treatment varies according to the seat of the tumor. If it be quite large and protrude into the abdomen, laparotomy will permit us either to completely enucleate the sac or to suture it to the abdominal wound, tampon and drain it. In the case of small pelvic tumors interference will be necessary only when there are accidents due to compression; then we make an incision through the posterior vaginal cul-de-sac to the tumor, or else we reach it by perineotomy or para-sacral incision, according to circumstances. If we have had to cut the peritoneum, we must, as soon as we reach the sac and before opening it, use a tamponade of iodoform gauze for twenty-four or forty-eight hours, in order to assure hæmostasis and the formation of protective adhesions; at a second *séance* we can open the sac under antiseptic precautions.

**TUMORS OF THE ROUND LIGAMENTS.**—*Cysts or Hydrocele.*—An accumulation of encysted serum may sometimes be seen in the interior of the inguinal canal, or at its external orifice. It was quite natural to attribute this lesion to a persistence of the canal of Nuck, which

surrounds the round ligament during intra-uterine existence. This origin, although admitted by many authorities,<sup>18</sup> is denied by Professor Duplay.<sup>19</sup> Still, Schröder<sup>20</sup> asserts that in a case observed by himself the fluid could be pushed into the abdomen, which certainly seems to prove the existence of a communication between the cyst and the peritoneal cavity, and an origin analogous to that of congenital hydrocele in the male. Whether this be the true origin or not, another may be claimed for it; the cyst might be seated in the substance of the round ligament. We know, in fact, that the gubernaculum of Hunter, which becomes the round ligament in the female, is, according to E. H. Weber,<sup>21</sup> at first hollow; there might be a persistence of a foetal condition favoring the production of a pathological growth.<sup>22</sup>

I will return to the subject of the symptoms, diagnosis, and treatment, under the head of Inflammation and Cysts of Bartholin's Gland.

*Fibroma.*—This may occur as pure fibroma, as fibro-myoma,<sup>23</sup> myxo-fibroma,<sup>24</sup> or fibro-myxo-sarcoma.<sup>25</sup> Calcareous degeneration has been noticed (Duncan). Leopold found a lymphangiectatic myoma in the round ligament.

The most frequent situation is upon the right side (eight cases out of eleven, Säger), and it usually comes after parturition. The tumor may be seated at the internal orifice, it may be intra-peritoneal (three such cases are quoted by Winckel, Duncan, and Kleinwächter), or external in the labium majus or toward the fold of the groin. Free from the skin, often pediculated but sometimes sessile, the mass, which is of varying size, is smooth or slightly lobulated, and usually of a fibrous consistency; it is not painful on pressure, but causes pain by the pressure which it exerts when it attains a certain volume. Cough and straining efforts have no effect upon fibromata. It is only at the beginning, when they are very small and externally situated, that they may be partly reduced through the inguinal canal. They have been known to increase in size under the influence of pregnancy and even at each menstrual period. The course is slow in the case of pure fibromata, but in the case of mixed tumors may assume all the rapidity of malignant growths. In regard to the diagnosis, we must, with Duplay, distinguish the cases in which there is a pedicle from those where there is none. If there is a pedicle which pushes in beneath the crural arch, it cannot be a neoplasm of the round ligament. If it pass above, the tumor may belong to the ligament or be a fatty hernia, an epiplocele, or an ovarian hernia. A differential



diagnosis may be reached by the following signs: Fatty hernia is often reduced by pressure, is painful to the touch, feels soft, and has poorly defined limits. Irreducible epiplocele, which often acquires a fibroid consistency like that of fibroma, would be impossible to distinguish, were it not for the pressure of an epiploic cord stretched behind the abdominal wall. Ovarian hernia is ovoid, having the shape of the organ, and is exquisitely sensitive to pressure; its increase in size at the menstrual period is even more marked than in certain fibroids; the uterus is laterally displaced.

If the tumor is non-pediculated and in the groin, we might think it a ganglionic mass. But in that case it would be multilobular and never especially connected with the inguinal ring. If the neoplasm is in the labium majus, we should be apt to think of a cyst of Bartholin's gland; we must ascertain its starting-point, by its history and by direct examination; if the tumor first appeared above the labium, and then entered it, and if its insertion in the external abdominal ring can be clearly felt, we need not hesitate to pronounce it a tumor of the round ligament.

The prognosis is indicated by the course of the disease.

The treatment is extirpation; it is usually easy to enucleate fibromata when they are situated at the external ring. The ones which are periperitoneal, behind the internal abdominal ring, and of large size, may necessitate a serious operation for their removal.

#### BIBLIOGRAPHY AND NOTES.

1. Cystic tumors have been described under the head of ovarian cysts (tubo-ovarian cysts) and of cystic oöphoro-salpingitis (pyo-salpinx, hydro-salpinx, hemato-salpinx).
2. Orthmann: Gyn. Soc. of Berlin, April 27th, 1888. *Centr. für Gynäk.*, 1888, No. 21.
3. Sänger: *Centr. f. Gyn.*, 1888, p. 601.
4. Gottschalk: Society of German Naturalists and Physicians, Berlin, 1886 (quoted by A. Doran).
5. Kaltenbach: *Centr. f. Gyn.*, 1889, p. 74.
6. A. Doran: *Transact. of the Path. Soc.*, London, 1889 (reviewed in *Arch. de Tocologie*, May, 1890, p. 326).
7. A. Doran: *Transact. of the Pathol. Society*, London, 1890 and 1888.
8. Virchow: *Traité des Tumeurs*, vol. iii.
9. Sänger: Ueber primäre desmoide Geschwülste der Lig. lata. *Arch. f. Gyn.*, Bd. xvi., Heft 2, and Bd. xx., p. 279.
10. Bilfinger: Ein Beitrag zur Kenntniss der primären desmoiden Geschwülste in den breiten Mutterbändern. *Dissert. Inaug.*, Würzburg, 1887. He reports a case of a fibroma the size of a goose egg, found at the autopsy of a woman of 56

years, the primary origin of which cannot be doubted. The writer adds a table of the thirteen cases of this lesion known up to the present time.

11. Professor Tédénat, of Montpellier, has kindly sent me the following observation hitherto unpublished. "Fibro-myoma of the broad ligament weighing seven kilograms after evacuation of a cysto-myoma containing eight quarts of fluid; uterus normal. Patient 48 years old, the mother of two children. The abdomen began to increase in size seven years before; menstruation regular, scanty; constipation obstinate; lumbar pains. For two years past the enormous size of the tumor has interfered with respiration. At the examination a large fluctuating tumor was found, connected to a small and mobile uterus in the usual manner of ovarian cysts. In the cul-de-sac of Douglas small mobile masses could be felt. Laparotomy. Difficult removal of the tumors of the uterus and appendages; the fibro-myomata adhering to the pelvic walls; abundant hemorrhage; death at the end of twenty hours. The cysto-myoma in the broad ligament of the right side spreads to the right and in front of the uterus; it contains eight quarts of fluid; its wall, which is from one-half to two and a half inches in thickness, is of a pinkish tinge on the external surface, red, reticulated, and lobulated on the internal surface. From its postero-external surface is suspended a flask-shaped growth of a pale pink color, as large as two fists, and having a pedicle one and a half inches long and one and a half inches thick. Behind these two larger masses are about ten tumors of various sizes (hen's egg, fist, large pear, kidney) included within the broad ligaments, and bound together by loose connective tissue which leaves them very mobile. They are not continuous with the uterus, which is small and normal. These tumors are typical fibro-myomata, originating in the broad ligament, and of looser texture than the ordinary uterine myomata."

12. Waldeyer: Eierstock und Ei. Beigel: Ueber accessorische Ovarien. Wiener med. Wochenschr., 1887, No. 12.

13. Terrillon: Bull. de l'Acad. de Méd., October 6th, 1885, and Leçons de Clin. Chir., 1888, p. 460. The patient succumbed to suppuration.

14. Richet: Traité d'Anatomie Médico-Chirurgicale, 1854, p. 753.

15. Devalz: Thèse de Paris, 1858.

16. Winckel: Lehrbuch der Frauenkr., 1886.

17. W. A. Freund: Gynäkol. Klin. Die Echinococccen-Krankheit im weiblichen Becken, 1885, p. 299. See also Davaine: Traité des Entozoaires. Charcot: Mém. de la Soc. de Biol., 1852, vol. iv. Villard: Annales de Gyn., vol. ix., p. 118.

18. Zuckerkandl (Langenbeck's Archiv, Bd. xxi., p. 215) claims to have found the canal of Nuck four times out of nineteen autopsies upon little girls of one to twelve years of age; three times it was bilateral.

19. Duplay: Des Collections Séreuses et Hydatique de l'Aine, Paris, 1885, and Traité de Path. Externe, vol. vii., p. 721, 1887.

20. Schröder: Mal. des Org. Gén. de la Femme, Fr. Ed., p. 455.

21. E. H. Weber, quoted by Bandl and by Schröder: Loc. cit.

22. Consult upon the genesis of these cysts, Staffel: Ueber Cysten der Canales Nuckii. Centr. f. Gyn., 1888, p. 273.

23. Winckel: Loc. cit. (16), p. 700.

24. Duplay: Contrib. à l'Étude des Tumeurs du Ligament Rond. Archiv Génér. de Méd., March, 1882.

25. Sänger: Archiv f. Gynäk., xxi., p. 279.



## CHAPTER X.

### GENITAL AND PERITONEAL TUBERCULOSIS.

THE invasion of the genital apparatus by the tubercle bacillus is rather rare. Certain localities, as the vagina and the cervix, seem to possess slight susceptibility to it, probably because of the protection afforded by the resistant stratified epithelium. The Fallopian tubes are usually the starting-point of the tuberculous lesions; and from them the disease is easily transmitted to the ovaries, or more rarely to the uterus itself. I shall give a description of tuberculosis of the genital organs according to their anatomical order.

*Historical Outline.*—The works of Louis, Senn, Raynaud, and Cruveilhier mark the first stage in the study of this subject. With the added researches of Aran, Bernutz, and especially Brouardel,<sup>1</sup> the pathological anatomy, although still placing too much emphasis upon macroscopical appearances, began to be more accurate and the clinical knowledge more exact. Since that time, the discovery of tuberculous glands and then of Koch's bacillus, have given a certain criterion for research, while the increasing boldness of surgeons affords better opportunity for the study of fresh specimens. The names of Hegar, Wiedow, Cornil, and Terrillon<sup>2</sup> are conspicuous among the more recent works upon the pathological anatomy and treatment of the disease.

In regard to the pathogenesis, we may mention Cohnheim,<sup>3</sup> who was the first to suggest the idea of a possible transmission of the disease through sexual intercourse; Verneuil,<sup>4</sup> who vigorously upheld this theory, and showed the utility of confronting the inoculated person with the inoculator—a method which materially aided the progress of the etiology of syphilitic diseases; Verchère,<sup>5</sup> a pupil of Verneuil, Fernet, and Derville,<sup>6</sup> who reported cases of very probable genital infection; and Réclus,<sup>7</sup> who discussed them.

*Etiology. Pathogenesis.*—Can there be primary genital tuberculosis? Undoubtedly there can. Geil<sup>8</sup> and Tomlinson,<sup>9</sup> systematizing the previously announced theories of Namias,<sup>10</sup> Cristoforis,<sup>11</sup> and Rokitansky,<sup>12</sup> long ago quoted numerous examples of isolated tuberculosis of the appendages. It is true that observations made before

the discovery of the tuberculous glands and the special bacillus were not of decided importance. But later investigations have quite established the fact.<sup>13</sup>

Primary tuberculosis of the genital organs is not infrequent in the male.<sup>14</sup> One of the peculiarities of this species of local tuberculosis in both sexes is the possibility of its remaining latent and unrecognized for an indefinite period, because of its sequestration by false membranes and by the inspissation of pus. This is especially observed where the lesion is in the tubes, and it may even be impossible to find the bacilli, which have doubtless been destroyed during the long continuance, although the tubercular nature of the focus of the disease is shown by the sudden appearance of an acute miliary eruption, either in the lungs or the meninges. The history of old foci of tuberculous affection in the bones or articulations furnish many analogous examples.

How is the tubercle bacillus introduced into the female genital organs? The external communications of these organs would seem to admit, *à priori*, of their frequent infection either through the atmosphere, the introduction of infectious bodies or of tuberculous semen. This theory was inadmissible before the researches of Villemin and Koch had overturned all preconceived notions of the origin of tuberculosis. Even now this theory of direct infection is not received without dispute by all authorities. It has had over-ardent advocates, who were ready to accept it in some doubtful cases without sufficient proof, and also some opponents who systematically disparaged it. It seems probable that this method of infection may occur, but it assuredly is rare.

The frequency of primary tuberculosis as compared with secondary has been a subject of research. Mosler<sup>15</sup> found eight primary cases out of forty-six observations. Frerichs<sup>16</sup> gives a proportion of fifteen out of ninety-six, and Schram<sup>17</sup> only one in thirty-four.

We can easily trace the infective agents in primary tuberculosis when the patients have been much in the company of any one suffering from tuberculosis; clothes, a sound, the finger of a physician or midwife, may carry the germs. Cohabitation with a person who has either genital or pulmonary tuberculosis is a well-authenticated cause in many instances.<sup>18</sup> We may make a distinction, from this standpoint, between the cases where the individual giving the infection has tubercles on the genital organs and those where other organs only have tubercles. In the first case we may readily admit that the

semen may contain bacilli. Cornil and Babès have in fact found bacilli in the urine of persons affected with tubercular cystitis; Rosenstein made the same observation in a patient who had only a caseous epididymitis. We may, then, in the absence of a positive examination of the semen, suppose that it has become infected in crossing the urethra. We still have to account for the cases where there seemed to be direct infection from a man whose lungs only were affected. The virulence of the semen rests then only upon hypotheses; and the experiments of Landouzy and Martin<sup>19</sup> show, in truth, that we may meet with a few bacilli in the testicles and prostate gland of phthisical patients whose genital organs are apparently healthy. But it is almost certain that these bacilli are imprisoned within the capillary blood-vessels, and we have no authority for believing that they can escape through the membranes into the secretions. Grawitz, to be sure, proved the passage of the corpuscles and the mould germs (which are larger than the bacilli) through the epithelium of the glomeruli of the normal kidney; still, reasoning by analogy has never any but a theoretical value. Does the infection in these cases come through the semen, the saliva, or the blood of a scratch? A positive answer cannot be given. The puerperal state has a large share in primary infection; this fact is admitted by all writers. The genital tract is then open to the entrance of all morbid germs, and obstetrical manœuvres themselves may assist in their introduction. We must, moreover, remember that infection of any kind, septicæmic or blennorrhagic, predisposes to the bacillary infection. We know how the puerperal state predisposes to the first two infections; they in their turn pave the way for the third. General pathology describes these occurrences under the name of mixed or combined infection (Mischinfection of the Germans).

*Secondary genital tuberculosis*, that which is developed in the course of tubercular degeneration of other organs, especially the lungs, is much more frequent than primary tuberculosis. Before deciding that the infection is primary, we must be quite sure that there is not the least tubercular nodule at the apex of the lungs, and we know how difficult this is to determine. This constitutes the weak point of many so-called conclusive demonstrations which have been published; another weak point is the too great readiness to assert the tuberculous nature of small indurations of the epididymis or the prostate gland in persons supposed to be the source of the contamination; in many cases I think this is simply begging the question.

Tuberculosis of the genital organs, occurring in the course of phthisis, although one with it from an etiological point of view, is divided into two varieties from the standpoint of pathogenesis. In the great majority of cases, no doubt, the genital tuberculosis is secondary and metastatic, according to Conheim's expression, and the microbe has travelled in the blood or the lymph. At other times infection is produced by another process, which resembles that of the primary infection of non-tuberculous individuals; we might almost call it primary-secondary infection. The patient then contaminates the genital organs through the intermediary of the external medium, which she has herself infected.

When a patient in advanced phthisis develops ulcerations on the vagina, they are probably caused by linen soiled with her diarrhoeal discharges or sputum.<sup>20</sup> Finally, the inoculation of tuberculosis may be accomplished by continuity, by contact or propagation through the lymphatics, where there is an intestinal tuberculosis which has infected the pelvic ganglia. Bacilli in the peritoneal cavity may infect the fimbriated end of the Fallopian tube. Pinner<sup>21</sup> has shown that dust introduced into the peritoneal cavity is rapidly taken into the tube and conducted into the uterus; it must be the same with germs, and, in fact, Jans,<sup>22</sup> in a case of pulmonary and intestinal phthisis, found numerous bacilli in the sections of perfectly healthy tubes; there is no doubt that they came from the peritoneal cavity, to which they may have travelled from the intestines. The tube may also be infected by the adhesion of a loop of tuberculous intestine, just as a tuberculous recto-vaginal fistula may follow perforation of the wall in cases of ulceration of the large intestine.

The predilection shown by tubercular lesions for the tubes may be accounted for in several ways; their mucous lining, which has many folds and is not subjected to the menstrual sloughing like that of the uterus, forms an admirable resting-place for the morbid germs which reach it. The intense vitality of the uterine mucous membrane, and its partial desquamation at the monthly period, no doubt form its principal defence against the bacilli; as to the vagina, it is protected by its thick layer of stratified epithelium, and perhaps also by the struggle for existence between the bacilli and the numerous other germs to which it always affords a lodging.

As Verneuil well observes, there is no comparison possible between the conditions of proliferation of the bacillus, which is anaerobic and develops best when deeply situated, and other microbes which, like



the gonococcus, attack the first part of the genital canal with which they come in contact.

**TUBERCULOSIS OF THE VULVA, VAGINA, AND CERVIX.**—*Pathological Anatomy.*—Tuberculous ulceration of the vulva is a quite exceptional lesion. M. Zweigbaum,<sup>23</sup> who describes a case, finds only two in the annals of science. His patient, thirty-two years of age, was phthisical, and succumbed to pulmonary and intestinal tuberculosis; the writer, however, believes that the genital lesion was primary. There were also ulcerations upon the vagina and cervix.

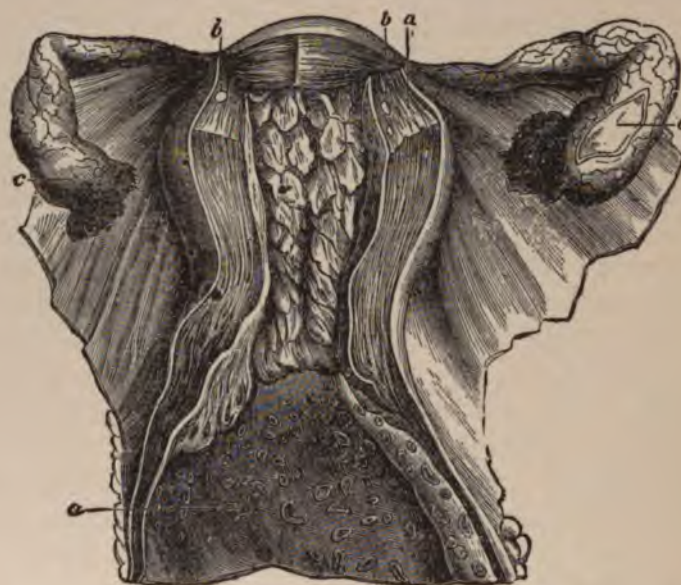

FIG. 51. TUBERCULOSIS OF THE UTERUS, VAGINA, AND TUBES (BARNES). a, b, Tuberculous masses of the mucous membrane and uterine tissue; c, tubes transformed into a pyo-salpinx; d, ulcerations of the vagina.

Bacilli in abundance were found in a small flap excised during life from the seat of the vulvar ulceration.

Tubercular lesions of the vagina or vaginal portion of the cervix are rare. Daurios<sup>24</sup> collected the records of twenty-four cases, but it must be acknowledged that some of them are not above criticism; external appearances or presumptions drawn from various circumstances are not enough to characterize the affection. A certain number of incontestable facts do, however, exist.

We need merely mention miliary tubercles, which may be met with in acute tuberculosis. We must also take special note of the

primary or secondary tuberculization of certain fistulæ between the vagina and the hollow organs in its neighborhood.

I found only one case of the isolated primary ulceration of the vagina observed by Max Bierfreund.<sup>25</sup> As a usual thing, this lesion coexists with primary affections of the tubes or uterus.<sup>26</sup> In a remarkable case of Virchow's<sup>27</sup> there was tuberculosis of the urinary tract, and the vagina was infected through the urine. The rectum may also be the starting-point of infection.

Tuberculous ulcers of the vagina have perpendicular walls, which are unequal and irregular, have a depressed yellowish-gray base, covered by a characteristic caseous coating. Around the ulceration are frequently seen small, yellow, opaque grain-like bodies, absolutely similar to those surrounding tubercular ulceration of the tongue so

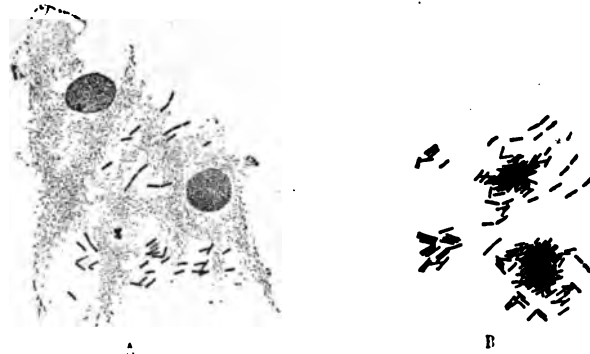

FIG. 52.—TUBERCLE BACILLI. A, Sputum of phthisis; there are two granular leucocytes and bacilli; B, pure culture of Koch's bacilli.

well described by Trélat. The Koch bacilli found upon the surface of these ulcerations or in the vaginal secretions leave no doubt as to the nature of the lesion when they can be demonstrated, which is not always the case.

These tuberculous ulcerations are temporarily cured by simple methods, as applications of the tincture of iodine or lactic acid, but they soon return, for with a superficial affection of the cervix we may find tuberculous follicles invading the muscular layers.

*Tuberculous fistulæ of the vagina*, according to Daurios,<sup>28</sup> may be vesico-, urethro-, or recto-vaginal. They have nothing to distinguish them from ordinary fistulæ of the same region. The presence alone of tubercular follicles or of the bacilli around their orifice will allow of a diagnosis of their special character.

The observations of tubercles limited to the cervix are few in num-

ber, yet one case is reported by A. Laboulbène.<sup>29</sup> Another was described at length by Cornil;<sup>30</sup> it deserves to be quoted as a remarkable type of this rare lesion. I will borrow the eminent professor's description.

The case was one in which Péan had performed complete hysterectomy.

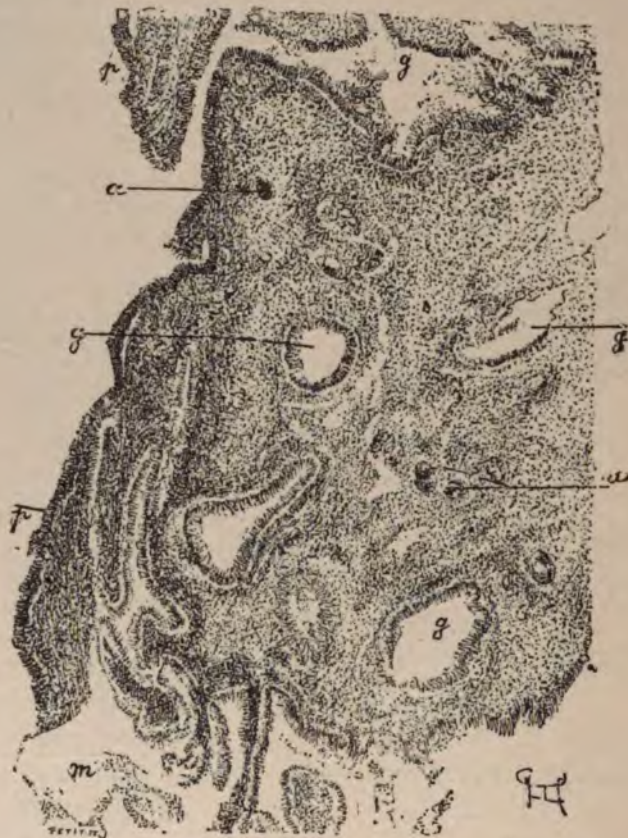

FIG. 53.—TUBERCULOSIS OF THE CERVIX UTERI. Section of the surface of the mucous membrane of the cavity of the cervix. (Mag. 30 diam.) *m*, Mucus upon the mucous membrane and in the depressions between the folds of the *arbor vitæ*; *p*, folds of the *arbor vitæ* and villi covered with columnar epithelium; *g, g, g*, glands and depressions between the folds of the *arbor vitæ*; *a, a, a*, giant cells situated in the connective tissue of the mucous membrane, surrounded by microscopic tubercular follicles (Cornil).

tomy. The clinical diagnosis of the lesion was uncertain. The appearance of the hypertrophied cervix, which was indurated, covered with irregular vegetations, bathed in a thick, yellow, grumous fluid, suggested cancer, and on this hypothesis Péan removed the uterus. "The opening of the cervical cavity showed that the folds of the *arbor vitæ* were very pronounced, vegetating, agglutinated together



by sticky mucus, studded with opaque clots. A histological examination showed that it was a case of tuberculosis of the cervix of the uterus limited to that part of the organ. This specimen is very in-



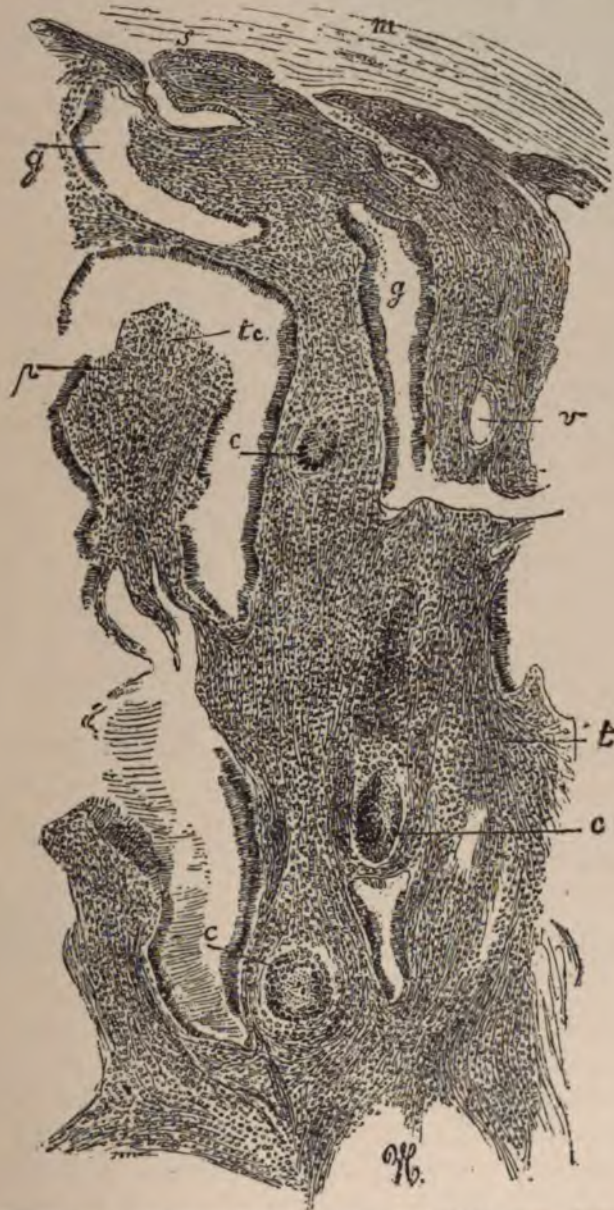

FIG. 54.—TUBERCULOSIS OF THE CERVIX UTERI. Same section as in the preceding figure, enlarged. (Mag. 100 diam.) *m*, Mucus; *s*, surface of villi and papillae; *g*, mucus glands covered with columnar epithelium; *v*, vessel; *c, c, c*, giant cells in the inflamed connective tissue; *p*, a papilla partly covered by its epithelial layer, whose connective tissue *tc* is inflamed and shows numerous small cells (Cornell).

teresting because of its rarity, and the limitation of the tubercular process. The preparations obtained by sections perpendicular to the surface of the mucous membrane, made after hardening in alcohol, show, under a low power (Fig. 53), that the folds of the arbor vitæ have secondary villosities, and are separated by deep depressions, into which open the utricular or compound glands of the cervix. The surface of the mucous membrane, as well as the depressions and glandular cavities, are lined and filled with mucus. The glandular



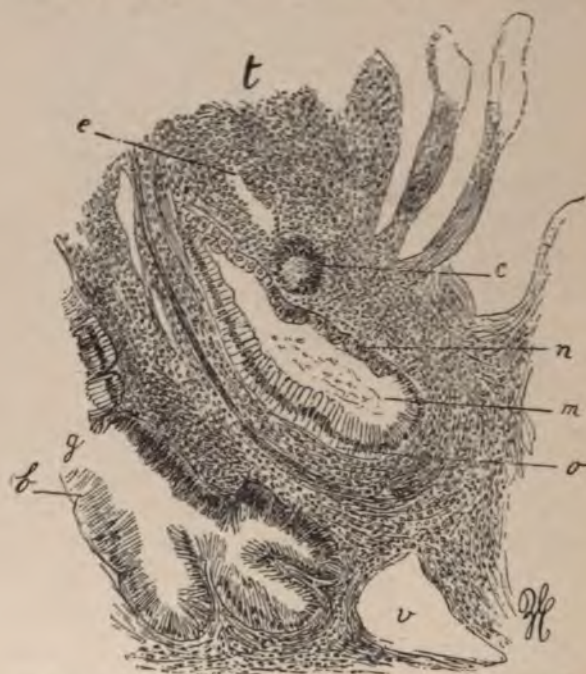

FIG. 55.—TUBERCULOSIS OF THE CERVIX UTERI. Same section as in the preceding figures, still further enlarged. (Mag. 150 diam.) *p*, Papillæ and superficial vegetations; *t*, connective tissue containing many round cells; *e*, fissure in tuberculous tissue, in which may be seen epithelioid cells belonging to a tubercular follicle; *c*, giant cells; *n*, epithelial covering of a gland near a tubercular follicle, showing large epithelial cells; *o*, epithelial layer formed of elongated cells; *m*, mucus contained in the gland; *b*, greatly elongated epithelial cells of a gland; *v*, vessel (Cornil).

cavities are enlarged and the connective tissue is filled with small cells. In this connective tissue on the surface of the mucosa, at the top of the folds of the arbor vitæ, in the superficial layers as well as deeper in between the glands, we distinguish giant cells large enough to be seen under this low power. The surface of the mucous membrane, the base of its folds and of its villi, as well as the cavity of the glands, are covered with elongated columnar cells. Under a higher power (Figs. 54 and 55) we see between the glands and in the con-

nective tissue of the mucous membrane an infiltration of small cells, and characteristic giant cells, which seem of themselves to form the whole tubercular lesion. It is true that the connective tissue surrounding them is richer in round cells than when in a normal condition; still, it contains many of these physiologically, and endometritis of the cervix will give rise to as many as tuberculosis. Moreover, as a usual thing, around the giant cells there is no agglomeration of epithelioid cells, nor any accumulation of cells undergoing granular or necrotic degeneration, from which it follows that the tuberculous follicles observed in this case, at an early stage of development, were not visible to the naked eye."

Tuberculous growths developed on the surface of the mucous membrane which covers the outer surface of the external os, that is to say, its vaginal portion, which is covered with pavement epithelium, show, in this case, the same appearance as tubercles of the pharyngeal mucous membrane; in fact, tuberculous follicles are situated on the surface of the mucous chorion. We can see giant cells in the midst of a collection of small cells; these granulations are, at their start and for a long time, covered by the normal layers of stratified pavement epithelium. Below the mucous membrane, we find a small number of tuberculous follicles, situated in the midst of crossed muscular bundles. These muscular bundles are at a given point, separated by embryonal connective tissue, which forms an island in the midst of which are one or several giant cells surrounded by epithelioid cells. These tuberculous granulations are larger than those situated upon the surface of the mucous membrane, where they are arranged in a manner quite similar to those seen in the muscular coat of the intestines, or in the lingual muscle; that is to say, they are developed in the interfascicular connective tissue, and by their growth push away the muscular fibres at their periphery. Even when we have to do with a tuberculous eruption which is slight, superficial, and of recent date, and which has caused no ulceration nor loss of substance, we must expect to find the deeper layers of the mucous membrane and even the muscular layer invaded by a few tuberculous granulations. These, which are not numerous, follow the course of the vessels in the intermuscular connective-tissue spaces.

When even in recently developed tuberculosis a histological examination shows this deep extension of the tubercular process, we may make up our minds that the physician must do more than to treat it superficially by applications or even by curetting, and that



sometimes total removal of the organ is the only method of destroying the affected portions of the uterus.

Cornil has vainly tried to discover the tubercle bacilli in this characteristic lesion; he has found them neither in the giant cells, the follicles, nor in the mucus filling the glands and covering the surface of the mucous membrane. But the inoculation of guinea pigs with virus from this lesion gives rise to bacillary tuberculosis.

Winter,<sup>31</sup> on the other hand, found bacilli in the giant cells, upon scrapings of mucous membrane from the body of the uterus and from the cervix. The case was that of a young tuberculous woman, whom Schröder had, five and a half years previously, performed laparotomy, followed by the introduction of iodoform into the abdominal cavity. The tubercular peritonitis, with such success that the ascites did not return, and the patient made a perfect recovery. After a long respite, however, tuberculosis was manifested in the lungs and the genital apparatus; the tubes were affected as well as the uterus.

Tubercular lesions cause a marked cervical endometritis. The inflammatory troubles affect the surface epithelium, the glands, and the corium.

By comparing the preceding description with that of the findings in cases of tubal tuberculosis, which I shall describe later, borrowed from Cornil,<sup>32</sup> we shall see that there is the closest analogy between the sections of the cavity of the cervix and those of the tubal mucosa. We find the same disposition of giant cells at the top of the folds of the epithelium, or in the connective tissue of these folds, the same inflammatory phenomena, the same mucous secretion, and the same modification of epithelial cells.

It is very possible that the inoculation of tuberculosis may occur by simple contact without erosion or solution of continuity of the mucous membrane. At least that is what happens in the guinea pig, as shown by Cornil and Dobroklonsky's<sup>33</sup> experiments; but we must be, of course, to be cautious in applying such examples to the human species. The diagnosis of tuberculous ulceration of the vulva, vagina, and cervix can be definitely made only in cases where there is a concomitant and advanced pulmonary disease. The discovery of tubercle bacilli and, above all, of bacilli upon a fragment obtained by biopsy or excision is alone pathognomonic; still, a negative result does not justify us in asserting the absence of tuberculosis. In the primary genital lesions, we run a great risk of confounding them with some disease of more frequent occurrence. In a case of

some grave accident, as rupture of the uterus by interference with labor, etc., resulting from the degeneration of the uterine tissue, and the impediment to the physiological functions of this organ caused by the interstitial tubercles; 3d, an ulcerous form, the most frequent and most important. In this last variety, the lesions at first resemble those of endometritis, plus giant cells containing bacilli. Later, the tuberculous follicles become confluent and the whole mucous membrane is infiltrated with a tissue formed of small cells; it then undergoes complete caseous degeneration and is yellow and opaque for about one-thirty-second to one-sixteenth of an inch; the muscular tissue beneath is often hypertrophied. With the naked eye we are unable to distinguish, either upon the surface of the mucous membrane or in a section of it, any tuberculous granulation at all resembling the classical description of miliary tuberculosis of serous membranes. The cavity of the uterus is often filled with a thick, curdy magma. It may be transformed into a pus sac by the obliteration of the os.<sup>34</sup>

As a usual thing, the lesion is sharply limited to the lower portion of the cervix, the upper portion remaining intact; this limitation may be marked by an ulceration which looks as though it had been made with a punch. Here is Cornil's<sup>35</sup> description of the changes shown by a microscopical examination of a beautiful specimen of uterine tuberculosis:

"Sections perpendicular to the surface of the mucous membrane of the body of the uterus, after hardening in alcohol, showed no vestige of normal structure; neither epithelium, nor glands, nor blood-vessels were recognizable. The whole cheesy surface, under the microscope, was seen to consist of a homogeneous layer formed of small necrosed cells, which were vitreous, and no longer susceptible of staining; their nuclei were stained a faint rose color by picro-carmin. The cells were separated by their fibrillæ, which were crossed and interlaced in every direction.

"Beneath this necrotic mass was a zone containing small living cells and occasional giant cells. Next came the muscular layer, in which were seen a few tubercular follicles. A complete section of the uterine walls, including the peritoneum, showed, therefore, an inner layer of cheesy infiltration replacing the mucous membrane, a few tubercular follicles situated in the muscular wall, and granulations in the peritoneum. In ten sections of this degenerated uterine mucous membrane I have been unable to find any tubercle bacilli."

The caseous infiltration, accompanied by superficial mortification

whose detached products form the clots of cheesy pus which fill the body of the uterus, is the most characteristic feature of chronic tuberculosis. Cornil compares this lesion to one of the same nature found in the renal pelvis and calyces, and the ureters. "This resemblance is obvious. In the body of the uterus, as in the urinary tract, we have an opaque yellow thickening with induration of a completely necrotic mucous membrane whose surface disintegrates into molecular fragments which become mixed with the pus and give the clotted aspect to which we have referred. Under the microscope, there is the same appearance; the more or less thickened layer of cheesy matter is homogenous, and uniformly infiltrated with small cells, without any distinct tuberculous foci. We are scarcely able to distinguish here and there a giant cell in the deeper and still living layers. In chronic tuberculosis, with caseous infiltration of the ureters and renal pelvis, it is equally difficult to find one or two bacilli. From what we have said in regard to the pathological anatomy of tubercular infection of the tubes and uterus, it follows that we do not find, in either a recent or a chronic state, tuberculous granulations which are perceptible to the naked eye, or even with the microscope, which resemble the classical description of tubercles. As a matter of fact, granulation of serous membranes has been taken as the type, and this type is but rarely met with in affections of the genital mucous membranes."

We should not be surprised at the infrequency with which bacilli are found in uterine tuberculosis. They are certainly present, but, as in the majority of cases of local tuberculosis (tubercles of the testicle, lupus, etc.), they are few in number, probably because the lesions are of long standing. E. Doyen, of Rheims, lately found some at the autopsy of a young woman who had died of puerperal fever, who also had tubercles of the uterine mucous membrane and muscular layer.

The symptoms at the onset are those of ordinary endometritis, with a more pronounced increase of size of the organ; this affection, which is perhaps more frequent than is usually supposed,<sup>36</sup> may often be unperceived. The cheesy nature of the secretions and the coexistence of other lesions in the tubes and in the lungs, should make us search for the granulations and bacilli which are alone characteristic of the disease. Yet the histological diagnosis presents many difficulties; we must not expect to find in the uterine mucous membrane tuberculous follicles similar to those met with in the serous membranes (Cornil). Moreover, the elemental granulation of Virchow,

some grave accident, as rupture of the labor, etc., resulting from the degeneration the impediment to the physiological function the interstitial tubercles; 3d, an ulceration most important. In this last variety, the of endometritis, plus giant cells containing culous follicles become confluent and infiltrated with a tissue formed of simple caseous degeneration and is thirty-second to one-sixteenth of an inch thick. The surface of the detached fi neath is often hypertrophied. With blood vessels whose distinguish, either upon the surface and dilate section of it, any tuberculous granular considerably elong cal description of miliary tubercles. In ord cavity of the uterus is often filled with an exploratory ci may be transformed into a pus in the body of the

As a usual thing, the lesion demands mu of the cervix, the upper portion. The s be marked by an ulceration with various modificatio with a punch. Here is Cornu's description of which see th by a microscopical examination. The process may be ap tuberculosis:

"Sections perpendicular to which there is 0.75% o of the body of the uterus. Twenty-four hours in Erlic tige of normal structure: sections in an alkaline vessels were recognizable. Mounted in balsam. I croscope, was seen to consist of result. according to Cor necrosed cells, which in a tube of glycerin; staining; their nuclei were in the cavity of a guinea p The cells were separated by the animal may be of interlaced in every direction.

"Beneath this necrosis of the lungs permit of cells and occasional should be performed, inst which were seen a which is usually inefficient. the uterine walls, suspicious signs, we shor inner layer of chorion by laparotomy; we can do a few tubercular follicles is intact, and a total hyster tions in the peritoneum. The mucous membrane of the

THE OVARIES AND TUBES.—Path

The caseous material is usually implicated alone; a few s



the increased size of the organ, by the semi-transparent or yellow granulations upon its surface or in its muscular walls, and by its contents. Upon opening the tube longitudinally, we can see that it is dilated, that the thickened walls have tuberculous spots usually visible to the naked eye, and that it contains fluid which is more or less

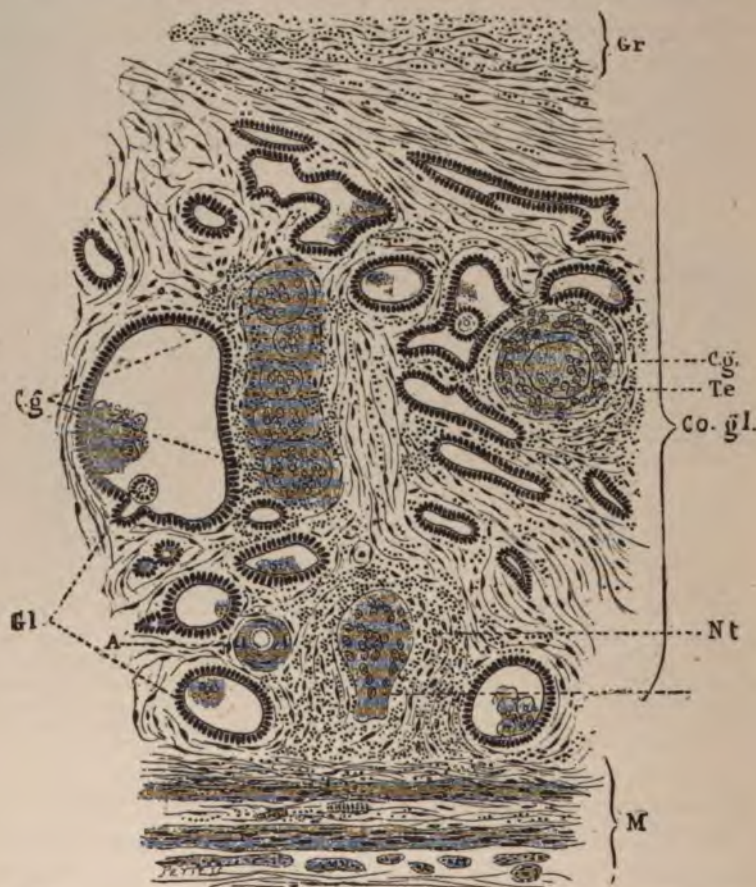

FIG. 58.—TUBERCULOSIS OF THE FALLOPIAN TUBES. Section of wall in pyo-salpinx. (Mag. 150 diam.) *Co. gl.*, glandular layer: remains of the mucous coat, in which are seen dilated glands; *Cg.*, giant cell in the centre of a tubercle formed by a collection of epithelioid cells; *Nt*, tubercular nodules with giant cells; *A*, transverse section of an arteriole; *Gl*, section of glandular tubes; *Gr*, internal layer of granulations; *M*, external muscular layer (Munster and P. Orthmann <sup>45</sup>).

thick, puriform, grumous, and caseous, and whose characteristics are the same as those of tuberculosis of the body of the uterus (Fig. 58). Transverse sections obtained after hardening in alcohol show a thickening of the wall and hypertrophied and branching vegetations. On the internal surface and in the substance of these vegetations and

villi, we often find numerous giant cells, with several ovoid nuclei, which may take on the form of bent, sinuous, or branched rods, and sometimes groups of crystals (Fig. 59). The free surface of the villi and the folds is almost entirely covered by columnar ciliated epithelium. Here and there these cells have undergone mucoid or granular transformation or they may be desquamated and free in the mucus, associated with a few pus-corpuscles. Staining with rubine to find the bacilli is not always successful. Besides the giant cells and small tuberculous follicles developed in the vegetations, we may find in the muscular walls of the tube some follicles, of a greater or less size, containing giant cells. When the lesion is of long standing, sections of the purulent sac formed by the tube will show a smooth and continuous layer of embryonal tissue on the internal surface. Below it is fibrous tissue dotted with perfectly distinct tuberculous follicles,



FIG. 59.—GIANT CELLS IN GENITAL TUBERCULOSIS. (Mag. 350.) Giant cells with many nuclei, from villary tubercles of the mucous membrane of the tube; we can see groups of crystals of various forms (Mudster and P. Orthmann).

many of which contain giant cells with several nuclei. The walls of the tube are infiltrated with small cells, and have also a few tuberculous follicles. In the layer of fibrous tissue intermediate between the wall and the embryonal layer, we see lines of epithelial cells which come from the epithelium of the mucous lining of the tube; they are in the form of tubular glands. At their periphery we see an irregular paling of columnar epithelium. At the centre are small, pale, rounded or ovoid cells, stained yellow by picro-carmin and whose nuclei are no longer visible. It is a mass of cells which have become necrotic, undergone mucoid degeneration, and become agglutinated together (Cornil). This lesion, we know, has been called coagulation necrosis.

Koch's bacilli have often been looked for in vain in cases of salpingitis which were certainly tuberculous; but they have sometimes been found, although in small quantity, by Orthmann,<sup>46</sup> Werth, etc. The symptoms are the same as those of non-tubercular salpingitis,



and a probable diagnosis is usually reached by the exclusion of other causes, a study of the family history, and of any signs of the disease manifested in the lungs. The nodular character of the tubal tumor and the frequency of acute attacks of pelvic peritonitis have been considered distinctive of the disease, but they are really valueless, as they are met with in all cases of pyo-salpinx. The treatment must be varied according to whether the lungs are or are not involved.

If the lungs are sound, the attempt should be made to remove the tubes and ovaries by laparotomy. If the patient is phthisical, we shall have to limit ourselves to palliative measures, among which may be mentioned opening of the focus of disease through the vagina or the abdomen, followed by careful disinfection with a tamponade of iodoform gauze.

If pulmonary lesions exist, but are not especially severe, the surgeon must be guided in his procedures by the same considerations which would guide him in the treatment of local tuberculosis in any other situation.

Hegar advises interference in primary tuberculosis as soon as a diagnosis is reached, especially when it is probable that the process will not remain sharply limited. In secondary tuberculosis surgical interference will be indicated only if the pulmonary lesion remain stationary, while the genital lesion tends to increase. Tubercular peritonitis is not a contra-indication: on the contrary, laparotomy has been known to have a good effect upon it.<sup>47</sup> In 1886, Hegar had one death out of six operations. The remote effects seem to have been satisfactory. One patient, who had been operated upon three years previously, was in good condition, although she had had a relapse; another suffered from a severe attack of pleurisy four months after the operation, but was completely restored to health, and remained in good condition for a year. In the case of the other patients, sufficient time had not elapsed to allow of a definite report of the results. Terrillon has also had several encouraging results.

[TUBERCULAR PERITONITIS.<sup>48</sup>—Anatomically the classifications which have been made of tubercular peritonitis are not altogether satisfactory. It is customary, and correct, to exclude the cases of scattered miliary tubercles in the diffuse infective disease, and also those cases in which the peritoneal surface of tubercular ulcers is alone involved. Practically, the great differences which we see post mortem in this condition result from the situation of, the rate of growth of, and the degree of inflammation accompanying the tubercles, and whether



there is much or little exudation—serous, purulent, or hemorrhagic. The anatomical basis in all cases is essentially the same, and the variations which we meet, though distinct and marked, are scarcely sufficient to warrant the elaborate subdivisions of this disease made by certain writers. In reviewing a number of post-mortems in this disease we find that they fall naturally into the following categories: 1. *Acute miliary tuberculosis*, characterized by a sudden onset, a rapid development, and a serous or sero-sanguineous exudation. 2. *Chronic caseous and ulcerating tuberculosis*, characterized by larger tuberculous growths, which tend to caseate and ulcerate, leading often to perforations between the intestinal coils, and a purulent or sero-purulent exudate, often sacculated. 3. *Chronic fibro-tuberculosis*, in which the process may from the outset be subacute, or may represent the final result of the miliary form. There is little or no exudation and the tubercles are hard and pigmented. There exists the closest analogy between tubercle as we see it on the peritoneum and as it occurs in the lung—the fresh miliary eruption, the caseous, ulcerating masses, and the chronic, fibroid, pigmented nodules may be studied with equal facility in either structure. A few practical points in the morbid anatomy may be mentioned. In many cases the process is entirely local. Thus in five of seventeen cases the condition was confined to the peritoneum. In from 30 to 40 per cent of the cases in woman the Fallopian tubes are found affected. The process is commonly confined to the distal ends, and may be primary—which is usual—or is secondary to the peritoneal involvement. A point, worthy of attention on account of its importance as an aid in diagnosis, is the frequent involvement of the pleura. It is often only a dry pleurisy, occurring most frequently without pulmonary affection, and due to direct extension through the diaphragm. The pericardium is also liable in these cases to be the seat of an adhesive tubercular inflammation. Tubercular peritonitis occurs at all periods of life. It is common in children, in whom it is often associated with intestinal and mesenteric disease. It is most common between the ages of twenty and forty. In old age it is rare, but it may occur even in advanced life. The disease is certainly more prevalent among females. It is stated that the disease is more common in the negro than in the white race.

*Clinically* it is extremely difficult to make a satisfactory classification of the cases of tubercular peritonitis, and we will here only refer to certain special features in the mode of onset and to peculiar



symptoms not, as a rule, very fully discussed. The process may be completely *latent*, and the eruption take place so slowly and so painlessly that the patient may not have presented a single symptom of abdominal disease. The condition has thus been met with in the operation for hernia, and more frequently still in association with ovarian tumor. The onset of the symptoms may be *sudden*, so that the diagnosis of enteritis or hernia may be made. This suddenness of onset is very deceptive and usually leads to the diagnosis of a simple acute peritonitis. The disease may set in with pronounced *gastric symptoms* and stimulate ulcer or cancer. A more common mistake is confounding tubercular peritonitis with *typhoid fever*, which it may simulate very closely. *Ascites* is a frequent symptom, but it does not, as a rule, become very marked; thus Biat,<sup>49</sup> in an analysis of eighty-one observations, found only thirteen instances with extensive ascites. In the acute miliary tuberculosis with rapid exudation the effusion may be bloody, but this is not so common as in cancer, though the opposite statement is usually made. It has frequently been mistaken for the effusion in connection with cirrhosis, of which, indeed, it may sometimes be a complication. It is somewhat remarkable with what frequency acute tuberculosis of the serous membranes occurs in this disease. Moroux<sup>50</sup> and Wagner<sup>51</sup> have called attention to the involvement of the peritoneum, which is not so often affected as the pleura. Acute tubercular pleurisy may occur as a final complication in cirrhosis. Cases with extreme *tyimpanites* are also common. This condition, the result of impairment of the tone of the muscular coats, is a very constant feature in all forms of the disease. Many writers refer to the fact that the temperature in tubercular peritonitis may be normal, but it is not generally known that the temperature may be subnormal for weeks or months at a time. In the cases of fibrous tubercle without much inflammatory process or effusion, there is, as a rule, very slight fever and subnormal temperatures are common. Increase in skin pigment, particularly on the face, is an occasional symptom in tuberculosis of the peritoneum.

To the occurrence of tumor-like formations in tubercular peritonitis we are indebted for much of the increase in our knowledge on this subject, as the errors in diagnosis have shown the frequency with which these tumors occur and also how amenable the condition is to surgical treatment. The question has not been fully considered by any recent writer, yet its importance may be gathered from the fact that in 96 cases in which laparotomy was performed, in 37 the diag-



nosis was tumor, ovarian or otherwise. We may recognize anatomically, and possibly clinically, four groups of cases in which with tubercular peritonitis tumors occur and may be felt on examination: First, omental tumor; second, sacculated exudation; third, retracted and thickened intestinal coils; fourth, mesenteric glands.

(a) *Omental Tumors*.—On the thin and delicate layers of the epiploön tubercles will be found if present at all on the peritoneum, but they do not often form large masses which can be felt through the abdominal wall. The omental tumor in connection with this form of peritonitis results from a slow tubercular process which gradually puckers and rolls the membrane, until it forms an elongated, firm mass attached to the transverse colon lying athwart the upper part of the abdomen. This condition, perfectly well recognized by clinicians, is in many cases peculiar and distinctive. These cases often occur without much exudation, and result from a slow, latent process which may run its course without exciting serious symptoms. To diagnose this condition from cancer is often difficult. A pronounced tubercular history, subnormal temperatures—which are not so common in cancer, and which are specially likely to occur in these more chronic cases of tuberculosis—and the existence of disease in the pleuræ or lungs, are suggestive indications. Fagge<sup>52</sup> calls attention to the existence of a resonant percussion note above the mass, which sometimes feels as if attached to, and indeed has been mistaken for, the edge of the liver, roughened and nodular.

(b) *Sacculated Exudations*.—These are the most common, as they are undoubtedly the most puzzling, of the abdominal tumors produced by tuberculous disease; so puzzling, indeed, that, as a long list of cases shows in which the operation for ovariectomy has been performed, the very elect among gynæcologists may be deceived. In these cases a sero-fibrinous or purulent exudation is confined and limited by adhesions formed between the intestinal coils, the parietal peritoneum, the mesentery, and the abdominal or the pelvic organs. What is felt as tumor may be entirely fluid, or it may have an irregular nodular character from the presence between the coils of large caseous masses. These sacculated tumors, due to tuberculosis, may, as in other forms of peritonitis, be met with in the upper, middle, or lower abdominal regions. In the upper zone, which includes the stomach, liver, and spleen, encysted collections of fluid are extremely common. Thus we have the localized peritonitis associated with gall-bladder disease, and with various affections of the stomach and of



the liver and spleen. The effusion in these cases may be limited entirely to the upper region of the peritoneum. In tubercular disease by far the most common sacculated exudation occurs here with perihepatitis over the surface of an enlarged liver, and may lead to the suspicion of a gall-bladder tumor projecting below the edge of the ribs. These encysted peritoneal tumors are less common in the upper abdominal region. In the middle zone, which includes the peritoneal cavity from the level of the transverse meso-colon to the false pelvis, and which embraces the omentum and intestine, these encysted tumors are much more common, and, as the record of operations shows, are very frequently mistaken for ovarian tumor. They fall into two divisions, those in which the entire anterior portion of the peritoneal cavity is occupied by a large collection of fluid, and those in which a more limited sacculated exudation is found on one or the other side of the abdomen or in the middle line. Lastly, there are the sacculated exudations within the pelvis proper, in which case the disease almost always starts from the Fallopian tubes. The tubercular process may be exclusively upon the parietal peritoneum, and the coils of intestines glued to the lateral walls may shut off completely the pelvic from the general cavity.

(c) *Retracted and Thickened Intestinal Coils.*—The matting together and thickening of several coils of the intestines may form a mass of great distinctness and even lead to the diagnosis of a solid tumor. This is most frequently met with in the cæcal region. They are not necessarily fixed tumors, but may be freely movable. The coils may not form a uniform tumor, but there may be a separation into three or four irregular masses, divided by fissures and covered with thick lymph. It is possible for the coil to form a resonant tumor.

(d) *Mesenteric Glands.*—Less common, perhaps, in tubercular peritonitis than any one of the previous conditions is the presence of tumors caused by enlarged glands. So far as can be ascertained, in none of the cases of laparotomy did they lead to an error in diagnosis. Cases are, however, on record in which extensive tuberculosis of these glands formed palpable tumors associated with ascites. A question of special interest relates to the association of mesenteric gland disease with tubercular peritonitis. Gairdner has urged that in a large proportion of the cases of so-called *tabes mesenterica*, in which there is enlargement and hardness of the abdomen—the condition which the French speak of as *carreau*—there is involve-



ment of the peritoneum. Jacobi<sup>58</sup> has recently expressed the same opinion.

The *diagnosis* of these peritoneal tubercular tumors offers difficulties which vary greatly in the different varieties. The omental tumor is probably a less frequent source of error than any other, but as an identically similar condition may exist in cancer, it is not always possible, unless there is marked tubercular disease elsewhere, to determine the precise nature; and, as we have seen, even an acknowledged expert like Gairdner may be led astray. The lumpy, nodular character of the mesenteric tumors gives to them also a certain degree of distinctness. The mistake is sometimes made of confounding the large caseous nodules situated between the intestinal coils with the mesenteric glands. The possibility of their recognition depends very much on the degree of distention of the bowels, as extreme tympanites may completely cloak a very large tumor of this character. The tumors formed by contracted and thickened intestinal coils usually lead to error in diagnosis. The recognition of the saccular exudation, more particularly its differentiation from cystic ovarian disease, offers really serious difficulties, the extent of which may best be appreciated by the fact that of 96 cases of laparotomy in tubercular peritonitis, in not less than 30 ovarian disease was supposed to be present. Such being the case, it may be worth while to discuss briefly certain diagnostic details. There is no single criterion which enables us to say in a given case that the condition is one of encysted peritonitis, nor, indeed, is there any special group of symptoms which can be regarded as distinctive. The points most suggestive, in individual cases, of tubercular trouble are:

*First:* The history of the patient and of the disease. Tubercular antecedents are common. Evidence may exist of old tubercular lesions. Gradual failure in health and strength may perhaps be taken into consideration, but it must not be forgotten that in many of the cases the patients have been robust and well nourished. The mode of onset is in the majority of instances gradual, but this is such a variable factor that it is not of very much value; perhaps the most which can be said on this point is that there can usually be elicited a history of obscure abdominal pains, irregular febrile attacks, and altogether a greater degree of gastro-intestinal disturbance than generally accompanies the slow evolution of ovarian cysts. If the case has been under observation for some time, the fever record should be of great assistance, as high or very low temperatures more com-

monly occur in this condition, though it is true that in inflamed and suppurating ovarian cysts there may be fever of a hectic type.

*Second:* The local physical signs. If possible, these are more deceptive than the history and symptoms. The question is not so much between the characters of a sacculated exudation and ascites, but it is the extremely nice one of discriminating between two varieties of sacculated effusion, ovarian and peritoneal. In typical cases the physical signs have conformed in every particular to those of cystic ovarian disease. There are a few indications which may at times be useful; thus when the sacculated tumor is limited and small, the outlines may not be so definite and clear as in ovarian disease. This is a point referred to by several writers. The position and form may be variable, owing to alterations in the calibre of the surrounding intestinal coils of which in part the walls are composed. At the periphery of the tumor irregular, nodular bodies—cheesy masses—may sometimes be felt, which in several instances have led to the diagnosis of malignant disease. Depression of the vaginal wall is not a safe indication one way or the other, as the condition may be present in ovarian tumor as well as in encysted peritonitis.

*Third:* In every case the condition of the tubes and of the lungs and pleura should be most thoroughly examined. The association of a tubal tumor with an ill-defined, anomalous mass in the abdominal cavity should arouse suspicion at once. So also the evidence of involvement of the pleura or of the apex of one lung.

*Curability.*—Until within the past few years, the general opinion in the profession has been that this disease is incurable; and in looking over the text-books of medicine, with but few exceptions the prognosis is given as “always fatal.” Evidence, however, has been rapidly accumulating to show that in a considerable number of cases recovery in this disease is possible, either spontaneously or after operative interference.

(a) *Spontaneous Cure.*—There is no inherent improbability why tubercles on the peritoneum should not undergo involution as they do elsewhere. Anatomically the peritoneal growth bears in its evolution a close analogy to the pulmonary, and this is still further borne out by the retrograde changes through which it passes. Just as the aggregations of miliary nodules in the lung may undergo the changes which we speak of as healing, becoming hard and fibroid, so in the peritoneum the tubercle tends in many cases to become sclerotic, and passes into a condition in which it is practically harmless. This



beneficial result is more likely to be seen in cases belonging to the group in which, from the outset, the process is subacute and not associated with much exudation; but there are cases on record in which recovery has followed even after extensive effusion. The anatomical changes are, in brief, these: Fibroid and pigmentary induration of the tubercles, absorption of the exudate, transformation of the fibrinous material into connective tissue, with the union to a greater or lesser extent of the intestinal coils and of the peritoneal surfaces with each other. The cases which are most likely to terminate favorably are those in which the infection is limited to the peritoneum, the inflammation of moderate grade, and the effusion slight in amount and sero-fibrinous. An adhesive inflammation, as it is termed, may accompany the process from the outset, and a gradual sclerosis may overtake the tubercles and render them harmless. Caseation and ulceration, with a sero-purulent exudation, preclude the possibility of spontaneous cure. Extension to the pleura and lungs, and the coexistence of intestinal or tubal disease, are conditions equally unfavorable to permanent recovery.

(b) *Cure by Operation.*—The beneficial effects which, in a number of cases, followed the opening of the peritoneum when a sacculated exudation was mistaken for ovarian tumor, encouraged surgeons to perform laparotomy in ordinary cases of tubercular peritonitis accompanied with much effusion. The questions remain for consideration, What cases are most suitable for operation, and how can we explain the beneficial influence? Undoubtedly cases with fresh eruption and considerable effusion, whether free or sacculated, offer the best chance of recovery, as the disease is more likely to be primary in the peritoneum, the general condition is usually better, and the subsequent chances of general infection are much slighter. When the Fallopian tubes are extensively diseased, and when the process has extended through the diaphragm to the pleura, the condition is of course less favorable. The existence of marked omental tumor, in the form of a transverse ridge, need not necessarily be an objection to operation, as spontaneous resolution of such masses may take place. In cases, then, with somewhat sudden onset, rapid development of ascites with fever of moderate grade, we may be most sanguine of success. In the class of cases with extensive caseous masses in the peritoneum and a purulent exudation, the outlook is necessarily less hopeful; but even in such instances, particularly when the exudation is sacculated, laparotomy may be advised as a palliative measure. In the



chronic adhesive form, no benefit can be expected to follow the operation, which can only be intended to remove an omental mass or to open a sacculated effusion. In the majority of the cases of this group nature is effecting a cure in which she scarcely needs outside assistance; and the danger lies not so much in the peritoneal disease as in the risk of pulmonary infection. It is difficult to explain the beneficial results of the operation. It is interesting to note that not alone in tubercular peritonitis, but in other forms with effusion, the simple opening and drainage of the cavity has seemed to exercise a very beneficial effect on the subsequent course of the disease. Mr. Lawson Tait<sup>54</sup> comments at some length on this remarkable tendency of abdominal neoplasms to undergo retrograde changes after an exploratory incision. His statements on this point are most interesting and deserve the careful consideration of physicians as well as surgeons. He says that he has seen tumors disappear after laparotomy in cases of disease of the liver, spleen, and head of the pancreas. He does not specifically mention cancer of the peritoneum. His remarks deserve quoting, as they bear directly upon this subject: "The cases are far too numerous, and the results indicate sequence far too clearly, for us to dismiss the phenomena as a mere coincidence; nor can we accept the explanation of subsequent medical treatment as having brought about this much-desired ending. I am satisfied that the mere opening of the peritoneal cavity has a direct influence in setting up the process of absorption of the tumor, and my conviction in this direction has increased my confidence in the principle of exploration. That some emphatic physiological change is at once set up by opening the peritoneal cavity is clearly indicated by the uniform onset of a most distressing thirst, which lasts for days, and is not seen so markedly after any other operation known to me. Let the incision in the abdominal wall be made down to the peritoneum, but let the serous cavity remain unopened, and this thirst is not marked. But let the peritoneum be opened but a finger's breadth and the result is marked. That a therapeutic change is effected in the peritoneum itself by the mere opening of the cavity is now universally recognized in the treatment of what we call tubercular peritonitis by abdominal section. I have now had a large experience on this point, and can say positively that we can cure permanently and speedily cases that have gone even as far as suppuration, by opening and cleansing. But in the bad cases in all probability the cleansing is never complete, no matter how much time and care are spent on it. And in the non-

purulent cases I very often do no cleansing at all, but merely empty out the serum and put in a drainage pipe. Yet the great majority of these cases are cured by these simple means." Evidently, in whatever way brought about, the opening and drainage of the peritoneum favors in a remarkable way the regression of the tubercles; and it does more than this, for with an improvement in the local symptoms the fever reduces and the general condition of the patient rapidly improves. It must not be forgotten that in certain cases the bacilli are very difficult to find in peritoneal tuberculosis, though they may be most abundant even when the tubercles are very hard and fibroid. The important practical point is the relief and cure of these cases by laparotomy, and the surgeons may well leave to the pathologist the minor question of determining the nature of the chronic peritonitis. Among the conclusions which follow from the foregoing considerations are:

1st. That tubercular peritonitis is often a latent affection, localized in the peritoneum, which may even run its course without inducing special symptoms.

2d. That, as in other local tubercular processes, there is in this a natural tendency to healing, which takes place more frequently than has hitherto been supposed.

3d. That statistical evidence shows laparotomy to be in many cases a palliative and in a certain number a curative, measure.]

#### BIBLIOGRAPHY AND NOTES.

1. Louis: *Recherches sur la Phthisie*, Paris, 1835. Senn: *Arch. de Méd.*, 1831, vol. xxvii., p. 282. Raynaud: *Arch. Gén. de Méd.*, 1831, vol. xxvi., p. 86. Cruveilhier: *Anat. Path. Gén.*, vol. iv., pp. 674 and 718. Aran: *Leçons Clin. sur les Mal. de l'Utérus*, 1858, pp. 710 to 716. Bernutz: *Clinique Médic. des Mal. des Femmes*, vol. ii., p. 340, Paris, 1861-62. Brouardel: *De la Tuberc. des Org. Génitaux de la Femme*. Thèse de Paris, 1865.

2. Hegar: *Die Entsteh., Diagn. und chir. Beh. der Genitaltub. des Weibes*, 1886. Wiedow: *Die operative Behandlung der Genitaltuberculose*. *Centr. f. Gyn.*, 1885, No. 36. Cornil: *Journal des Connaissances Médicales*, June, July, 1888. Terrillon: *Salpingo-ovarites Tuberculeuses*. *Congrès Français de Chirurgie*, 4th session, 1889.

3. Conhheim: *De la Tuberculose au Point de Vue de l'Infection*. Transl. by De Musgrave Claye, Paris, 1882.

4. Verneuil: *Lettre à M. le Prof. Fournier*. *Gaz. Hebd. de Méd. et de Chir.*, April 6th, 1883.

5. Verchère: *Les Portes d'Entrée de la Tuberculose*. Thèse de Paris, 1885.

6. Fernet: *De l'Infection Tuberculeuse par la Voie Génitale*. *Bull. Soc. Méd. des Hôpit.*, 1884. Fernet and Derville: *Tuberculose des Organes Génitaux et sa Contagiosité Comm. à la Société Clinique*. *France Médicale*, 1886.

7. L. H. Derville: *De l'Infection Tuberculeuse par la Voie Génitale chez la Femme*. Thèse de Paris, 1887.



8. Geil: Ueber die Tuberk. der weibl. Genitalien. Dissert. Inaug., Erlangen, 1851.
9. Tomlinson: Obstet. Transact., 1864, vol. v., p. 174.
10. Namias: Sulla Tuberculosis dell' Utero e degli Organi ad essi Attenenti. Memor dell' Instit. Stesso, vols. vii., ix., Venice, 1858-61.
11. Cristoforis: Annali Universali di Medicina, 1858.
12. Rokitsky: Lehrbuch der pathol. Anat., Bd. iii., p. 444, 1844. Lenbert (Primäre Tuberculose der Tuben bei einer 67jährigen Frau, in Beiträge der Berlin. Ges. f. Geb., I., p. 32) reports a case of primary tuberculosis of the uterus, with obliteration of the uterine orifice; considering the age of the patient, this obliteration may have occurred before the tuberculosis. Derville (loc. cit. [7]) reports several cases of primary genital tuberculosis, but in some of them the diagnosis seems to be a little doubtful.
13. Predöhl (Obstet. Soc. of Hamburg, January 31st, 1888. Centr. f. Gynäk., 1888, No. 20) presented a convincing observation of a woman of 61 years, who for a year and a half had suffered from diarrhœa, and pain upon the left side of the abdomen, and who suddenly died of meningitis. At the autopsy a double caseous salpingitis, and great thickness of the uterine mucous membrane was found. Although the search for bacilli gave a negative result, there is no room for doubt that it was a case of long-standing tuberculosis; there were no tubercles in the peritoneal cavity, but upon the meninges and the liver. The pre-existence of the tubal lesion seemed evident. Dufey (Bull. Soc. Anat., March 15th, 1889) showed advanced lesions of the tubes in a patient who had died of rapid tubercular meningitis: it seemed probable that he was right in considering that the lesion of the tubes was tubercular and preceded the other.
14. Reclus: Du Tubercule du Testicule et de l'Orchite Tub., Paris, 1876. Portes d'Entrée et Voies de Propagation des Bacilles de la Tuberculose. Arch. Gén. de Méd., 1885, p. 584.
15. Mosler: Die Tub. der weibl. Genit. Dissert. Inaug., Breslau, 1883.
16. E. Th. Frerichs: Beitr. z. Lehre von der Tuberculose, Marburg.
17. Schramm: Zur Kenntniss der Eileitertuberculose. Arch. f. Gyn., Bd. xix., p. 416.
18. Observations of Fernet, Verneuil, etc., quoted by Reclus: Arch. Gén. de Méd., 1885, p. 584.
19. Landowski and Martin (Faits Cliniques et Expérimentaux pour Servir à l'Histoire de l'Herédité de la Tuberculose, in Revue de Médecine, 1883) do not carry absolute conviction. The researches of Cart Jani: Ueber das Vorkommen von Tuberk. Bacillen im gesunden Genitalapparat bei Lungenschwindsucht, etc. Virchow's Arch. f. path. Anat., 1886.
20. Weigert: Virchow's Archiv, Bd. xlvii., p. 264. Klob: Loc. cit., p. 432.
21. Pinner: Archiv f. Anat. und Physiol., 1880.
22. Jans: Virchow's Archiv, Bd. ciii., p. 522, 1886.
24. M. Zweigbaum: Ein Fall von tuberk. Ulceration der Vulva, Vagina und der Portio Vaginalis Uteri. Berlin. klin. Wochenschr., 1888, No. 22.
25. Daurios: Contribution à l'Étude de la Tuberculose de l'Aff. Gén. chez la Femme. Thèse de Paris, No. 120, 1889.
25. Max Bierfreund: Ein Fall von Tuberculose der Vagina ohne gleichzeitige Tuberculose der übrigen Beckenorgane. Zeitschr. f. Geb. und Gyn., Bd. xv., Heft 2, p. 425, 1883.
26. Späth: Ueber die Tuberculose der weiblichen Genitalien. Dissert. Inaug., Strasburg, 1885.
27. Virchow's Archiv, 1853, Bd. v.
28. Daurios (loc. cit. [25]), observation by Péan.

28. Laboulbène: *Eléments d'Anat. Pathologique*, p. 860, fig. 249.
30. Cornil: *Leçons sur l'Anat. Path. des Métrites, etc.*, 1889, p. 78.
31. Winter: *Gyn. Soc. of Berlin*, June 24th, 1887. *Centr. f. Gyn.*, 1887, p. 498.
32. Cornil and Terrillon: *Anatomie et Physiologie Pathologique de la Salpingite et de l'Ovarite*. *Archives de Physiologie*, Nov. 16th, 1887, p. 550.
33. Cornil: *Journal des Connaissances Médicales*, Aug. 30th, 1888.
34. Cornil: *Ibidem*, July 26th, 1886.
35. Cornil: *Ibidem*, July 19th, 1888.
36. Jouin: *Répertoire Univ. d'Obstét. et de Gyn.*, July, 1889, p. 319.
37. Paul Petit: *Nécessité d'un Diagnostic Précis en Gynécologie*, in *Nouvelles Archives d'Obst. et de Gyn.*, January 25th, 1890, p. 4.
38. Daurios (loc. cit. [25]) quotes a successful result obtained by Péan (vaginal hysterectomy).
39. Klob: *Path. Anat. der weibl. Sexualorg.*, p. 372.
40. Spencer Wells: *Des Tumeurs de l'Ovaire et de l'Uterus*, Paris, 1883, p. 64.
41. Terrillon: *Archives de Tocologie*, August, 1880.
42. P. Ménétrier (*Bull. de la Soc. Anat.*, July, 1889) gives an excellent example.
43. Werth: *Ueber Genitaltuberculose*. 3d Congress of German Gynecologists, Freiburg, 1889; *Centr. f. Gyn.*, 1889, No. 29.
44. Fernet: *De la Tuberculose Péritonéo-pleurale Subaiguë*. *Bull. de la Soc. Médic. des Hôpit.*, 1884.
45. Munster and P. Orthmann: *Ein Fall von Pyosalpinx auf tuberculoser Grundlage*. *Archiv f. Gynäk.*, 1887, Bd. xxix., p. 97.
46. Orthmann: *Gyn. Soc. of Berlin*, July 18th, 1888. *Centr. f. Gynäk.*, 1888, p. 754.
48. [These notes on tubercular peritonitis are a *résumé* of a most excellent paper by Wm. Osler in the Johns Hopkins Hospital Reports for 1890.]
49. Biat: *Paris Thesis*, 1884.
50. Moraux: *Paris Thesis*, 1883.
51. Wagner: *Deutsch. Arch. f. klin. Med.*, Bd. xxxiv.
52. Fagge: *Practice of Medicine*.
53. Jacobi: *N. Y. Med. Jour.*, ii., 1889.
54. Tait: *Edinburgh Med. Jour.*, 1889.

## CHAPTER XI.

### INTRA- AND EXTRA-PERITONEAL PELVIC HÆMATOCELE.

*Definition, Classification.*—A mere effusion of blood, intra-pelvic hemorrhage should not be confounded with hæmatocele. The term, which has both an anatomical and a clinical significance, should be reserved for encysted collections of blood. As I shall show later, such a condition occurs only under special pathogenic circumstances which impart a durable character to the lesion, and give it a distinct morbid entity.<sup>1</sup> The effused blood may have one of two situations: 1st. It may be within the peritoneum and in that case usually accumulates behind the uterus; this is intra-peritoneal hæmatocele; its clinical history was the first to be distinctly outlined. 2d. The blood may spread below the serous membrane, within the broad ligaments, and into the peri-vaginal cellular tissue; it here forms a veritable thrombus, and the earlier writers<sup>2</sup> described it by that name. The name of extra-peritoneal hæmatocele<sup>3</sup> is less appropriate than that of hæmatoma,<sup>4</sup> but it has been fixed by custom.

INTRA-PERITONEAL PELVIC HÆMATOCELE.—*Synonyms:* Retro-uterine (Nélaton), peri-uterine (Gallard), pelvic (MacClintock), perihysterical (Trousseau), uterine (Bernutz), circum-uterine (De Sinéty) hæmatocele; these are some of the various names which have been given to the affection. I have adopted the name of pelvic hæmatocele, which is the most comprehensive; but it must be acknowledged that the name chosen by Nélaton<sup>5</sup> (retro-uterine hæmatocele) applies best to the clinical variety most frequently met with.

*Historical Outline.*—To Nélaton is justly ascribed the honor of having been the first to inscribe this disease in the nosological tables by his masterly description of it. It will not in the least detract from his merits to mention the ideas held by Ruysch upon the effusion of blood within the peritoneum; by Bourdon<sup>6</sup> upon the physical signs of these tumors, ideas which were vaguely hinted at by his teacher Récamier;<sup>7</sup> by Velpeau,<sup>8</sup> who seems to have diagnosed them without pronouncing upon their exact situation. Special mention should be made of the works of Bernutz,<sup>9</sup> in which he ably delineated



many of the features used later by Nélaton in his more extended work. In addition, we must cite the important works of Huguier, Puech, A. Voisin, Trousseau, Langier, Gallard, Besnier, Poucet, Mac-Clintock, Barnes, Schröder, Olshausen, Bandl, etc., to the greater number of which I shall have occasion to refer again.<sup>10</sup> We see by this list that, although good work has been done by foreign scientists, the chief researches in regard to this affection have been carried on by Frenchmen.

*Etiology. Pathogenesis.*—The effusion of blood into the pelvic cavity is probably quite frequent: there is no doubt that at the menstrual period the tubes are the seat of an exudation of blood as well as the uterus. Many menstrual disorders caused by fatigue, strain, or cold are really due to the effusion of a small amount of blood into the peritoneal cavity, where it is rapidly absorbed. We know by numberless physiological experiments, as well as by observation of what occurs during many laparatomies, how easily the blood disappears when the peritoneum is in a healthy condition. But let it be impaired or destroyed, and this absorptive power disappears at once; hence the necessity for drainage in many cases of laparotomy. Here also is the probable explanation of hæmatocele. In fact, if an extensive effusion of blood fails to be absorbed, as occurs or instance after the rupture of an extra-uterine tubal pregnancy, the clots which are formed act as foreign bodies; the peritoneum is impaired, and by the formation of its protective false membranes tends to isolate the cause of irritation.<sup>11</sup> The imprisoned blood undergoes a slow process of molecular disintegration, and sometimes, under the influence of septic infection derived no doubt from the tube, may even decompose and become mixed with pus.

If the blood from an intra-peritoneal tubal hemorrhage spread slowly, and be of small amount, it will be absorbed unless some previously existing condition oppose, and this condition is usually an inflammation of the pelvic peritoneum surrounding the diseased tubes which are the source of the hemorrhage. A great number of autopsies and examinations during laparotomy have demonstrated this origin. F. Imlach<sup>12</sup> reports that in fifteen cases of laparotomy for hæmatocele he found both tubes distended by thick black blood, exactly like that effused into the abdomen. Now, tubal pregnancy is not to be thought of when the lesion is bilateral, nor can we admit a reflux of blood from the abdomen into the tubes. E. Sinclair Stevenson<sup>13</sup> also believes, from evidence furnished by specimens of extirpated tubes,



that the narrowed calibre of the inflamed tubes may cause hemorrhage into the peritoneal cavity at the menstrual period. Tubal inflammation prepares in advance for encysting the effused blood, by the formation of false membranes around the fimbriated extremity of the tube; the vestiges of these membranes are found in the partitions of the cyst. Slight attacks of pelvic peritonitis, with relapses, are almost always observed at the outset of the disease.

The usual origin of extensive effusions of blood is undoubtedly the early rupture of an extra-uterine tubal pregnancy. For a more detailed description of this accident, consult the chapter devoted to the subject. Here I will simply remark that this rupture is often accomplished by several successive efforts, rather than at one time. As to the progressively developed and concealed hæmatocele, it is usually an intra-peritoneal tubal hemorrhage and presupposes the existence of salpingitis.

This question of pathogenesis has been and still is the subject of dispute. I will briefly review the various theories which have been successively advanced. Each one seems to exclude the others, and yet it is probable that they all are founded upon well-authenticated cases; one factor only is constant, and that is the impairment of the absorptive power of the pelvic peritoneum, which is either a primary or secondary affection, and caused by pre-existing perisalpingitis or by the abundance of the effusion which injures the peritoneum by prolonged contact and a sort of permanent imbibition.

*Varicose Rupture.*—The rupture of varicosities of the utero-ovarian venous plexus, pointed out by Ollivier (of Angers) in 1834, was given especial prominence by Professor Richet. Winckel has shown that the phleboliths contained in the varicose veins may ulcerate through their walls toward the peritoneal cavity as well as toward the interior of the broad ligament.<sup>14</sup>

*Disorders of Ovulation.*—This theory attributes the production of hæmatocele to some ill-defined irregularity of ovulation; if the tube is not in exact contact with the ovary at the moment of ovulation, the blood will be effused into the peritoneal cavity.<sup>15</sup> Gallard<sup>16</sup> believes that in every case of hæmatocele there is extra-uterine ovulation, whether the ovule have been impregnated or not.

*Reflux through the Tubes.*—The majority of the older writers deny that the tubes themselves have any part in the catamenial flow; but they admit the possibility of a reflux of the menstrual blood from the uterus, under some disturbing influence. Trousseau<sup>17</sup> attaches



much importance to displacements of the uterus. Bernutz, who admits that hæmatocele may be symptomatic of the menstrual flow, supports his view upon the authority of Ruysch and Haller. Alph. Guérin<sup>18</sup> suggests that the troubles produced by membranous dysmenorrhœa are of a nature to cause an effusion of blood into the peritoneal cavity. He says: "The uterine mucous membrane swells to such an extent during menstruation that it entirely fills the uterine cavity. When the menstrual crisis is to terminate in the exfoliation and throwing off of this membrane, its turgescence does not prevent hemorrhage, but merely impedes its flow into the vagina; the mucous membrane becomes detached from the subjacent tissues and for a while hermetically seals the opening into the cervix, while the tubal orifices are open." The uterine contractions then would tend to expel the blood through the ostium abdominale into the peritoneal cavity. Guérin quotes in support of this theory a case of membranous dysmenorrhœa complicated by hæmatocele, and claims to have seen many other examples. These facts are perfectly natural, and easily understood if we remember that membranous dysmenorrhœa is usually due to acute endometritis, which may coexist with a hemorrhagic salpingitis.

*Ovarian Apoplexy.*—Microcystic degeneration resulting from chronic ovaritis, follicular cysts, and cysts of the corpus luteum are sometimes the seat of hemorrhages, and their rupture may cause an effusion of blood into the peritoneal cavity.<sup>19</sup>

*Pachy-Peritonitis.*—We know that meningeal hemorrhages are due to the rupture of the dilated and friable vessels of the false membranes in anterior pachy-meningitis. Dolbeau<sup>20</sup> was the first to demonstrate this interesting fact of general pathology, and then Virchow,<sup>21</sup> who is usually considered to be the originator. Might not a similar process explain the formation of hæmatocele? The idea is natural in view of the formation of false membranes due to pelvic peritonitis. Ferber,<sup>22</sup> Besnier<sup>23</sup> and Bernutz<sup>24</sup> developed this theory, which has certainly been over-abused.

*Rupture of Extra-uterine Pregnancy.*—Huguier gives to occurrences of this nature the name of pseudo-hæmatocele. If the rupture is accompanied by extensive hemorrhage and causes sudden death, it could not legitimately be given the name of hæmatocele. But why refuse it to the cases where the effusion is circumscribed and encysted? It is even probable that these cases are more frequent than is usually supposed,<sup>25</sup> and that there are intra-peritoneal abortions, so to speak,

which are often overlooked like the ordinary abortions when they occur in the first weeks of conception.

Among predisposing causes must be mentioned any general disease which causes hemorrhages. But it would be absurd to give the name of hæmatocele to the effusions of blood into the pelvis in cases of scorbutus, icterus, phosphorus poisoning, etc.

I should not omit to point out the influence of menstruation as a determining cause. Hæmatocele usually makes its appearance at the menstrual period, as we can readily understand if we consider the congested state of the pelvic organs at that time. Anything adding to the existing erethism, as fatigue, shock, coitus, etc., acts in the same way.

Without denying to each of the causes given some part in the etiology of intra-peritoneal pelvic hæmatocele, we may assert that the great majority of cases start from some tubal lesion; hemorrhagic salpingitis with peri-salpingitis in the case of progressive hæmatocele of moderate amount; foetal cyst for the sudden and abundant hæmatocele called cataclysmic (Barnes).

*Pathological Anatomy.*—The tumor is usually situated in the cul-de-sac of Douglas, which is the most dependent portion of the pelvis; hence the name retro-uterine hæmatocele, chosen by Nélaton. Previously existent plastic inflammation may obliterate the cul-de-sac, and the blood will then accumulate between the bladder and the uterus under the influence of gravity, and an ante-uterine hæmatocele will thus be formed. G. Braun<sup>26</sup> and Schröder<sup>27</sup> give some examples of this kind; other more numerous examples refer to ante-uterine extra-peritoneal hæmatocele.

At the outset, the blood is liquid, and forms a sort of lake which is easily displaced, for it is rare to have pre-existing false membranes constituting a sac. The cyst, however, is rapidly formed, and is then entirely separate from the mass of intestines. It may therefore be difficult to distinguish the arch formed by the new membranes from an uplifted peritoneum, and to differentiate between an intra- and extra-peritoneal hæmatocele. In the latter form, however, the tumor is more laterally situated, as it is chiefly the broad ligament which has been unfolded and displaced. The sac adheres anteriorly to the posterior wall of the uterus, which is pushed toward the symphysis; it is of a blackish color. The ovaries and tubes become less and less recognizable and more easily confounded with the walls of the tumor. Sometimes the tubes are filled with blood, and torn;<sup>28</sup> in the case of

foetal cyst, only one is affected. The agglutinated intestines may adhere to the cyst wall. When it is opened, we find a mass of coagulated or syrupy, semi-liquid blood, according to the length of time that the lesion has existed. It is black in color, like the interior of a raisin; in the most external part we may find layers of whitish fibrin. The cyst walls are thick in some places, and thin in others where a rupture seems imminent. The rectum is compressed and displaced (Fig. 60).

We must not confound with hæmatocele the hemorrhages occurring within ovarian cysts; their walls possess a characteristic struc-

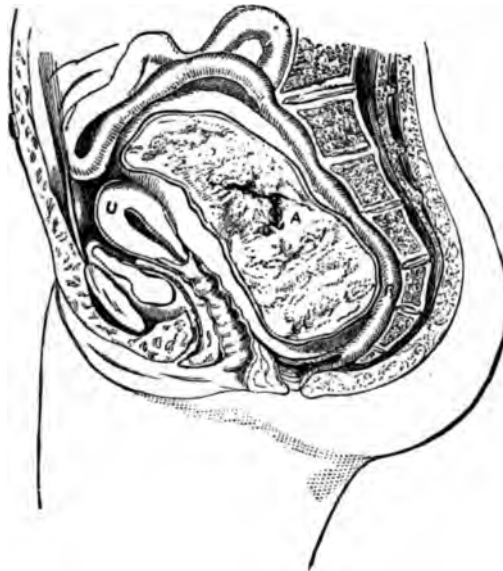

FIG. 60.—RETRO-UTERINE HÆMATOCELE. U, Uterus; R, rectum; A, intra-peritoneal hæmatocele encysted by false membrane.

ture. It is also incorrect to give the name to the temporary accumulation of clots in a pelvic abscess which has been punctured.<sup>29</sup> The size of the tumor varies; it may reach that of the uterus at term. If it persist a long while, compression of the ureters may lead to renal lesions as in the case of other abdominal tumors. Suppuration frequently occurs. At autopsies signs have often been found of attempted spontaneous cure—absorption of the fluid and retraction of the sac, which was filled with newly formed connective tissue, stained by the pigment of the blood.<sup>30</sup>

Even in cases where there is reason to suspect the rupture of a tubal pregnancy as the cause of the lesion, we do not usually find any

trace of a foetus; it usually disintegrates and is absorbed. This rupture occurs very suddenly toward the second or third month; it is only when the autopsy is held soon after the beginning of the accident, and when the foetus was alive only a short time previous to its occurrence, that it may be identified among the clots. Often the patient dies so suddenly that no cyst is formed and there is merely an internal hemorrhage. Still, there may have been a previously formed hæmatocele, a second one proving fatal; in that case the phenomena develop with sufficient rapidity to allow of identification of foetal remains at the autopsy.<sup>31</sup> Though the foetus leave no trace, it is not so with the chorionic villi which may be found by a careful examination and which frequently reveal the cause of the lesion. L. Tait has thus proved that pelvic hæmatocele is the ordinary termination of extra-uterine pregnancy.<sup>32</sup>

*Symptoms.*—The appearance of hæmatocele is usually preceded by morbid symptoms connected with the uterine appendages: pain, disorders of menstruation, gastric reflexes. They indicate salpingitis or extra-uterine pregnancy. It is seldom that the effusion of blood is not ushered in by acute accidents, but their intensity varies. They may be what Barnes calls cataclysmic: melancholia, syncope, cold, sudden death. If the patient survive this internal hemorrhage, the symptoms of an abdominal tumor appear, while the general symptoms gradually disappear.

In less severe cases, the onset is marked only by local pain and a sensation of weakness, joined to an increase in size of the abdomen.

Finally the intra-peritoneal oozing of blood may occur in an insidious, almost imperceptible manner.

Upon the days following the first appearance of the morbid phenomena, attacks of plastic peritonitis circumscribe the effused mass, and occasion nausea, abdominal distention, pain, and fever.

The objective signs revealed by touch and bimanual palpation are those of a fluctuating tumor in the cul-de-sac of Douglas, which pushes the uterus upward so that the cervix is reached with difficulty. If we do manage to reach it, we find it flattened against the pubis. The tumor soon loses its fluctuation, and acquires a consistency like that of snow; but this consistency may vary greatly, and in some places be hard and in others soft. Bimanual exploration will enable us to outline the body of the uterus, which seems to be encased in the tumor that fills and more than fills the pelvis (Fig. 61). Rectal touch is greatly interfered with by the compression of the intes-

tine. This compression may give rise to symptoms of internal strangulation; that of the bladder to retention of urine; that of the sacral plexus to acute neuralgias of the lower limbs. The general condition varies; even when there is no suppuration, we frequently observe irregular attacks of fever, due to the peritoneal reaction caused by the formation of false membranes.

The course of the disease is essentially chronic, but successive acute attacks occur, as if additional amounts of blood were from time to time effused. They may be manifested a few days after the onset or later at the menstrual periods, no doubt under the influence of the

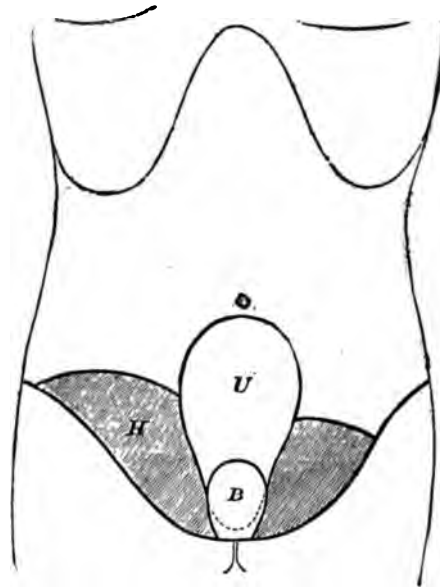

FIG. 61.—RETRO-UTERINE HÆMATOCELE. U, Uterus; B, bladder; H, hæmatocele.

catamenial congestion. When the intra-peritoneal hemorrhage is caused by the rupture of a foetal cyst, a relapse is especially to be feared, and may cause sudden death, even when it seems as though all danger had passed. Outside of these exceptionally severe cases, the disease tends to a cure by progressive absorption or spontaneous evacuation; the latter, however, which can only occur after suppuration of the sac, may cause grave accidents.

In the most favorable cases the patient is unable to walk for many months, and is exposed to repeated slight attacks of peritonitis during which the tumor is subjected to changes of size and finally diminishes by degrees. After its disappearance, there may remain an



indurated nodule, or simply a displacement and immobility of the uterus.

Suppurative inflammation is ushered in by an aggravation of the general symptoms, erratic chills and sweats. At the same time the tumor increases in size and softness. Perforation into the abdominal cavity is rare. The peritonitis which sometimes occurs in cases of suppuration of the sac is usually due to direct propagation of the inflammation through the walls.

Perforation into the rectum is more frequent. It is preceded by signs of rectitis, and ushered in by sudden diarrhœa with black and fetid stools, causing a sensation of relief and a disappearance of the tumor. The evacuation may be complete and recovery follow; but, on the other hand, death may occur from exhaustion or from infection caused by the entrance of fecal matter. Perforation into the vagina is rare; into the bladder<sup>33</sup> it is altogether exceptional.

*Diagnosis.*—The clinical picture given by hæmatocele is often so characteristic that there is no possibility of mistake. The sudden appearance of a retro-uterine tumor, coinciding with the phenomena of internal hemorrhage, is pathognomonic. The rupture of a pyosalpinx or of a pelvic abscess causes only sharp pain and symptoms of peritoneal reaction, usually more intense than in hæmatocele, and there is no tumor. Neither will there be danger of mistaking it for a retroflexed gravid uterus. One of the best means of avoiding error is to endeavor to outline the boundaries of the uterus, which in hæmatocele is enclosed in the centre of the swollen mass. This examination will be facilitated by anæsthesia. Ovarian cysts<sup>34</sup> and uterine fibroids imprisoned within the pelvis have nothing in common with hæmatocele except the objective symptoms; their manner of appearance and their course are entirely different. The same may be said of extra-uterine pregnancy, which, moreover, is rarely situated directly behind the uterus. The hypertrophy of the organ and persistent amenorrhœa favor the supposition of ectopic pregnancy; as I have said, this is often only the starting-point of later hemorrhages.

At an advanced stage, inflammatory nodules of perimetro-salpingitis can only be diagnosed by the history of the case.

The diagnosis of the origin of the hemorrhage cannot be definitely made. In the hæmatocele that is ushered in suddenly, "dramatically" (according to Bernutz), we are usually safe in considering the cause to be rupture of a foetal cyst. The hæmatocele which begins insidiously and progresses slowly is usually due to a gradual effusion

of blood caused by hemorrhagic salpingitis. Where large varicosities exist, there might be a rupture of a vein of the broad ligament.

*Prognosis.*—The affection is serious; in rare cases, sudden death occurs; there is always the danger of severe accidents before recovery is established. Moreover, a cure is rarely complete; the plastic remains around the uterus are a frequent source of discomfort, and almost invariably cause sterility.

*Treatment.*—Active interference is justified only by the appearance of accidents which may endanger the life of the patient. In the beginning, if the symptoms are not severe, we may apply ice to the abdomen to combat both the hemorrhage and the peritonitis. Absolute rest is indicated; the bladder is to be regularly emptied by the use of the catheter and the intestines by enemata. We must be careful not to administer too much opium for the pain, on account of its constipating effect. Antisepsis of the vagina is to be carefully looked out for, in order to avoid all danger of infection through the genital tract.

The history of surgical interference in this affection can be divided into three periods: from Récamier's time to Nélaton's it was thought necessary to always puncture or incise these collections of effused blood whose spontaneous absorption seemed impossible; later the number of unsuccessful results caused this method to be abandoned, and it was discovered that large hæmatoceles were apt to become spontaneously cured; the expectant treatment was then systematically adopted. At the present day we leave the disease to itself so long as it follows a regular and progressive course toward absorption. But, thanks to antisepsis, we need no longer hesitate to interfere as soon as the patient's life seems to be threatened by compression or inflammatory phenomena. Rapid evacuation of the cyst is then obligatory.

*Incision* is preferable to puncture; the latter does not permit of the evacuation of solid matter nor of a thorough cleansing, and may form a septic fistula. The site of incision is to be determined by the protrusion of the tumor.

If it project frankly into the posterior cul-de-sac, it should be opened through the vagina. The cervix is drawn forward, the index of the left hand placed in the rectum, while by the use of retractors the operating field is enlarged as much as possible, and an incision is made following the axis of the tumor, with care not to go too far to the sides on account of the ureters. The finger in the rectum serves as



a guide in avoiding the intestine. As soon as the interior of the cyst is reached, the incision is enlarged with the scissors, if necessary, and the evacuation of the syrupy fluid and the clots aided by weak antiseptic injections. In one case I was obliged to use a soup ladle to take out a mass of clots. We should proceed with the greatest care, and not attempt to cleanse out the cavity too suddenly, for fear of injuring the adhesions bounding it. After cleaning, we fill the cavity with a loose tamponade of strips of iodoform gauze (prepared in a weak solution), which are to be left in place for forty-eight hours; this protects against further hemorrhage, and completes the process of disinfection.<sup>35</sup> When this gauze is removed, the antiseptic irrigations are renewed, and a T-tube is inserted, which is packed about with gauze, but only in the vagina, from fear of absorption. The free end of the tube is to be wrapped in antiseptic dressings; injections may be made through the tube once or twice a day if necessary. If the cavity be very large, each antiseptic injection should be followed by one of boiled water, otherwise we may have toxic symptoms.

Antisepsis has completely altered the prognosis of this operation. Nélaton, who at first advocated its use, gave it up<sup>36</sup> on account of the frequent cases of septicæmia following it. Gusserow gives his personal experience, consisting of eight cases, with six cures lasting from six to twenty-one days; he advocates interference in very serious cases only. Routier<sup>37</sup> reports three cases successfully treated by vaginal incision, which he now prefers to laparotomy. Vaginal incision necessitates perfect antisepsis, and is often dangerous when the tumor is some distance away from the posterior cul-de-sac, which may be obliterated, and projects into the abdomen. If the cavity is very large, a vaginal incision, which must always be limited in extent, may be insufficient for complete evacuation and perfect antisepsis. Under these conditions, I once successfully performed subperitoneal laparotomy.<sup>38</sup> This operation (see page 73, Treatment of Pelvic Abscess) consists essentially in a long incision parallel to the crural arch, the detaching of the peritoneum as far as the cyst, and penetration into the latter through the surface which adheres to the pelvis, without entering the large serous cavity. After having carefully emptied the blood-cyst, its cavity is to be explored by the introduction of the fingers into its most dependent portion, and by combining vaginal touch with this procedure, we determine the most favorable point for the insertion of a drainage tube through the posterior cul-de-sac. Whether the cyst be small or large, this drainage with a T-tube is to be com-



bined with drainage by abdominal incision with two tubes fastened together like gun-barrels, or a series of tubes in juxtaposition like the representations of Pan's flute, or with strips of iodoform gauze. For two or three days at least it will be well to loosely tampon the cavity with the gauze prepared in a weak solution of iodoform; this has the triple advantage of opposing secondary hemorrhage *a vacuo*, of completing the antiseptic treatment, and of supplementing the passive action of drainage tubes by more active capillary drainage.<sup>39</sup>

If, during an attempted subperitoneal laparotomy, we are unable to detach the peritoneum as far as the point where the pocket adheres to it, we can always resort to the following process: We freely incise the peritoneum at the bottom of the wound, and place tampons upon the pocket which is intact, so as to provoke the formation of a passage closed in by adhesions between it and the incision. After twenty-four hours the tampons are removed and the cyst opened.

*Laparotomy* properly so called, or transperitoneal incision, has given good results.<sup>40</sup> If possible, we must fix the pocket to the abdominal wall by veritable marsupialization, empty it, tampon, and drain. This theoretical manœuvre is rarely practicable, as there is so seldom a well-defined and resistant pocket; the walls are usually formed merely by the agglutination of neighboring organs. We may be obliged to limit ourselves to an antiseptic irrigation of the cavity, and then simply abandon it in the abdomen. Capillary drainage and a tamponade with iodoform gauze would be advisable in such a case.

It seems to me that transperitoneal laparotomy should rarely be performed, on account of the danger of septic peritonitis.<sup>41</sup>

One case in particular, and fortunately a rare one, necessitates prompt surgical interference; this is when the starting-point of the troubles is the abortion of a tubal pregnancy. In such cases the hemorrhage comes in successive attacks; shall we wait for the catastrophe or anticipate it by an immediate laparotomy? Martin<sup>42</sup> reports a case where he regretted having abstained from operating; the patient died of a fresh hemorrhage four days after the consultation. In such cases bold interference seems to me not only legitimate, but absolutely called for at once by the special clinical symptoms.

EXTRA-PERITONEAL HÆMATOCELE.—The effusion of blood into the connective tissue of the pelvis has been called extra-peritoneal hæmatoma, thrombus of the broad ligaments, and pseudo-hæmatocele. Some writers have denied its existence outside of the puerperal state,



in which thrombus of the vagina and vulva may also be produced, but at the present day its existence is acknowledged.<sup>45</sup>

*Etiology.*—It may be produced by the influence of pregnancy, which, as we know, causes a dilatation of the entire pelvic venous system, especially of the utero-ovarian plexus. But utero-ovarian varicocele may exist and cause a subserous rupture, even outside of pregnancy, from rupture or ulceration of veins containing phleboliths. It is usually observed as a result of overwork or sexual excesses, during the menstrual period, in multiparæ whose veins are more dilated than those of women who have never had children.

According to Byrne,<sup>44</sup> thrombus of the broad ligament is more frequent than is usually admitted, and may often cause pelvic abscess or phlegmon. Skene Keith<sup>45</sup> calls attention to the fact that an ephemeral extra-peritoneal hematocoele often follows salpingotomy, because of a congestive hemorrhagic outbreak at the period corresponding to the next menstrual epoch. Beigel<sup>46</sup> believes that extra-peritoneal hæmatocoele constitutes a considerable portion of cases usually classified under the more ordinary form.

*Pathological Anatomy.*—The blood may form a circumscribed tumor between the folds of the broad ligament, which, not being a closed cavity, but communicating with the pelvic cellular tissue, permit of an escape of the blood if it be abundant; the effusion then is directed toward the vagina and rectum. The tumor is usually of medium size, varying from the size of a fist to that of a man's head. It is frankly lateral, and, should two tumors exist, one is always much larger than the other. The two may, however, unite. Sometimes the tumor is in front of the uterus.<sup>47</sup> A. Martin,<sup>48</sup> who has had the opportunity of studying the pathological anatomy in several operations, has always found a pocket with an irregular surface, studded with diverticula which penetrate the cellular tissue, and crossed by bridles of connective tissue and broken blood-vessels. The contents are formed of blood and more or less degenerated clots; there is sometimes an admixture of pus; it may communicate with an intra-peritoneal effusion by a tear in the broad ligament.

*Symptoms.*—This accident usually occurs to women who are apparently in a healthy condition. Sharp pain in the abdomen with a tendency to syncope mark the onset. There may, however, be successive attacks. The symptoms of profound anæmia and troubles due to compression of the bladder and rectum are manifested, together with swelling and tenderness of the abdomen. By touch and biman-



nual palpation we feel that the tumor is in the broad ligament and not in the cul-de-sac of Douglas; it is soft and pasty; the uterus is upon its internal surface, and more or less pushed aside, but it can be distinctly outlined on every side. As to the other symptoms and the course of the disease, they are the same as those given for intra-peritoneal hæmatocele.

One special symptom, ecchymotic spots of the vagina, belongs to extra-peritoneal hæmatocele. In some rare cases ecchymosis of the abdominal wall has been observed.<sup>49</sup> The differential diagnosis between it and extra-peritoneal hæmatocele cannot always be made. It must be based upon the etiology, the frankly lateral situation of the tumor, and its relations.

*Treatment.*—Expectant treatment is the rule. If the gravity of the symptoms calls for interference, we cannot do a vaginal operation because of the danger of wounding a large vessel or the ureters. Sub-peritoneal laparotomy seems to me to be the best operation. Martin recommends transperitoneal laparotomy, with cleansing of the cavity, and suture of the wound over a T-tube which emerges through the vagina. He has had nine successful results out of ten operations.

#### BIBLIOGRAPHY AND NOTES.

1. The effusion of blood which may take place from the badly ligated pedicle of an ovarian cyst (Spencer Wells) should not be qualified by the name of hæmatocele. This intra-peritoneal hemorrhage may give rise to certain disturbances, but it is absorbed without forming a tumor.
2. Deneux: *Thrombus des Ligaments Larges*, Paris, 1835.
3. Huguier: *Bull. de la Soc. de Chirurgie*, June, 1851.
4. Kuhn: *Die Blutergüsse in die breiten Mutterbänder*, Zurich, 1874. A. Martin: *Zeitschr. f. Geb. und Gyn.*, Bd. viii., p. 476.
5. Nélaton: *Gaz. des Hôp.*, 1851, Nos. 16, 143, 145; 1852, Nos. 12, 16; 1853, No. 100. Vigouès (pupil of Nélaton): *Des Tumeurs Sanguines*, etc. *Thèse de Paris*, 1850.
6. Bourdon: *Tumeurs Fluctuantes du Petit Bassin*. *Revue Médicale*, July, August, September, 1844.
7. Récamier: *Journal la Lancette*, 1831, p. 93.
8. Velpeau: *Annales de la Chirur. Franç. et Étrang.*, vol. vii., p. 430, 1845.
9. Bernutz: *Rétention Menstruelle*. *Archives Gén. de Méd.*, June, Aug., Dec., 1848, and Feb., 1849. In a note in his *Clinique Médicale* Bernutz protests against the unjust way in which his name has too often been forgotten. Alph. Guérin (*Leçons Cliniques sur les Malad. des Org. Gén. Internes de la Femme*, 1878, p. 440) vigorously supports Bernutz' protest.
10. The most important works to which I do not refer later are: Poncet: *De l'Hémat. Peri-utérine*. *Thèse d'Agrég.*, Paris, 1877. MacClintock: *Diseases of Women*, 1863. R. Barnes: *Traité Clinique des Malad. des Femmes*, French trans., 1876. Schröder: *Berlin. klin. Woch.*, 1868, No. 54 et seq. Olshausen: *Arch. für*

Gyn., Bd. i., p. 24. Bandl: Die Krankheit der Tuben, etc. Deutsche Chirurg., Lief., 59, 1886.

11. Puech: Annales de Gynéc., 1875, vol. iii., p. 268 and vol. iv., p. 39, 120.
12. Inlach: British Med. Journal, 1886, p. 340.
13. E. Sinclair Stevenson: Edin. Med. Journal, March, 1888.
14. Winckel: Lehrbuch der Frauenkrankheiten, 1886, p. 710.
15. Lenoir: Bull. de la Soc. de Chir., June, 1851. Nélaton: Leçons Cliniques de l'Hôpit. des Cliniques. Gaz. des Hôp., 11-13, December, 1851, and February, 1852. S. Langier: Comptes Rendus de l'Acad. des Sciences, February, 1855.
16. Gallard: Bull. de la Soc. Anat., April, 1858, p. 157 and Gaz. Hebdom., June 22d and 27th, 1858.
17. Trousseau: Clinique de l'Hôtel Dieu, vol. iii.
18. A. Guérin: Leçons Cliniques sur les Maladies des Organes Génitaux de la Femme, 15th lesson, p. 439.
19. E. Boeckel: Gaz. Méd. de Strasbourg, 1861, p. 79. Rollin: Annales de Gyn., 1889, vol. xxxii., p. 354.
20. Dolbeau: Gaz. des Hôp., 1860, No. 35.
21. Virchow: Die krankh. Geschwülste, 1863, Bd. i., p. 150.
22. Ferber: Schmidt's Jahrb., 1864, Band cxxiii., p. 223; Bd. cxxv., p. 321 and 1870, Bd. cxlv., p. 39.
23. Besnier: De la Pachy-pelvi-péritonite Hémorrhagique. Annales de Gyn., vol. vii., p. 401, and vol. viii., p. 110 and p. 297, 1877.
24. Bernutz: De l'Hématoc. Sympt. de Pachy-pelvi-périton. Hémorrh. Arch. de Tocologie, p. 129 and p. 205, 1880.
25. Veit: Deutsche Zeitschr. f. pract. Med., 1877, No. 34.
26. G. Braun: Wiener med. Wochenschr., 1872, Nos. 22 and 23.
27. Schröder: Mal. des Org. Gén. de la Femme, French trans., p. 492.
28. Alph. Guérin: Loc. cit. (18), p. 459.
29. Playfair: Lancet, 1865 (quoted by Barnes, p. 315).
30. R. Barnes (Loc. cit. [10], p. 500, fig. 100) gives a fine illustration of a specimen in the museum of Guy's Hospital.
31. Matthews Duncan (Edinburgh Medical Journal, 1884), report of case, quoted by Barnes: Loc. cit., p. 519.
32. L. Tait: Edinb. Med. Journal, July, 1889, p. 103.
33. Ott: Gaz. des Hôpitaux, 1861, p. 53.
34. Robert Asch (Cent. für Gyn., 1887, p. 427) reports a mistake of this nature. The cyst was punctured through the vagina, under the supposition that it was a hæmatocele, and was afterward successfully operated upon.
35. P. F. Mundé: New York Med. Press, Dec., 1885, p. 10.
36. Trélat: Bull. de la Soc. de Chir., 1886, p. 312.
37. Routier: Annales de Gyn., January, 1890.
38. S. Pozzi: De la Laparotomie Sous-péritonéale, etc. Bulletin de la Soc. de Chir., April 14th, 1886. Jeannel (Revue Méd. de Toulouse, March 1st, 1887) followed my example with good success in a case of suppurating hæmatocele.
39. This method of draining is far preferable to the use of the glass or rubber canula with a perforated bulb at one end, and a stopcock at the other, recommended by Zweifel and of which he gives a drawing. Zur Behandlung der Blutergüsse hinter der Gebärmutter. Arch. f. Gyn., 1883, p. 185.
40. Prengrueber: Semaine Médicale, Jan. 6th, 1886. The patient exhibited serious phenomena of intestinal obstruction caused by the pressure of a tumor, "abscess, cyst, or hæmatocele," whose nature was undetermined: laparotomy was at first exploratory, nor would any other operation have been justifiable, in the absence of a positive diagnosis. Routier (Abeille Médicale, 1884, No. 44) performed

laparotomy in three cases of hæmatocele, of which two were suppurative. The wound was sutured to the abdominal walls, and drained; a cure followed. In two of the cases the bladder was wounded, and a fistula was formed.

41. L. Tait (*The Pathol. and Treat. of Dis. of the Ovaries*, 1888), alone, proposes immediate opening of the abdomen always. Gusserow (*loco citato*) formally denounces laparotomy. Schröder (*Die Krankheit der weibl. Geschlechtsorgane*, p. 472) and A. Martin (*Path. und Therap. der Frauenkr.*, p. 357) are also exceedingly conservative upon this point. Even in America there are protestations against this extreme audacity. Lee, Morrill, and MacLean energetically expressed themselves against it before the Obstetrical Society of New York in a recent discussion (Oct. 2d, 1888). Routier (*Annales de Gyn.*, Jan., 1890) who was formerly in favor of laparotomy, now advocates vaginal incision.

42. A. Martin : *Traité Clin. des Mal. des Femmes*, French trans., 1886, p. 531.

43. Baumgärtner: *Deutsche med. Woch.*, 1882, No. 36. A. Martin : *Zeitschr. f. Geb. und Gyn.*, 1882, Bd. viii., p. 476. Balleray: *Med. News*, Phila., 1883, xlii., p. 358. Grünfeld: *Gazette Hebdom. des Soc. Méd. de Montpellier*, 1883, v., pp. 421-505.

44. Byrne: *New York Obstet. Soc.*, Oct. 2d, 1888. *Annales de Gynéc.*, Jan., 1889, p. 45.

45. Skene Keith: *Edinb. Med. Journal*, 1887, p. 811.

46. Beigel: *Arch. f. Gyn.*, 1887, Bd. xi.

47. Braun : *Wiener med. Woch.*, 1872, p. 22. Fanny Berlin : *Amer. Journ. of Obst.*, 1889, p. 498.

48. A. Martin : *Zeits. f. Geb. und Gyn.*, 1882, Bd. viii., pp. 476-523 ; and *Traité Clin. des Mal. des Femmes*, French trans., 1889, p. 497.

49. A. Wessinger (*Medical Age*, 1886, No. 21) reports a case of abdominal ecchymosis and says that another similar case was observed by J. Bartlett and reported to the Gynecological Society of Chicago.

## CHAPTER XII.

### EXTRA-UTERINE PREGNANCY.

IN extra-uterine or ectopic pregnancy (Barnes) the impregnated ovum is developed outside of the normal uterine cavity.

*Pathology—Etiology.*—Extra-uterine pregnancy is determined by any condition preventing the application of the ampulla of the tube to the surface of the ovary at the time and place of rupture of the Graafian follicle. We know that spermatozoa may penetrate to the peritoneal cavity, and that they may there retain their functional life; also that the ovule may travel a considerable distance without losing its vitality.<sup>1</sup> The most frequent conditions leading to extra-uterine pregnancy are adhesions of the ovaries and tubes, a result of peri-salpingitis; loss of the ciliated epithelium; or an obstacle to the migration of the ovum in the shape of an intra-tubal polypus.<sup>2</sup> Emotional conditions at the time of conception have also been suggested as a cause.

The condition is somewhat rare. Out of sixty thousand women examined in the course of seven years in the clinics of Carl Braun and Späth, of Vienna, there were but five cases of extra-uterine pregnancy.<sup>3</sup> This proportion would seem to be too low: Fasola<sup>4</sup> observed an equal number of cases out of only 1,565 pregnancies in multiparæ who had remained for some time sterile.

[Greater skill in diagnosis and early resort to laparotomy in doubtful cases have proved this condition to be much more frequent than was supposed a few years ago. Tuttle,<sup>131</sup> of New York, has reported nineteen cases operated upon within a short time and has seen five cases during the last four months at the Roosevelt Hospital.]

*Classification.*—Numberless divisions and subdivisions of this subject have been made, but are of little value. The greater number of foetal cysts are situated in the tubes and are tubal pregnancies. If the ovum is developed entirely within the tube, we have a simple tubal pregnancy; if the uterine walls are also involved, it is a tubo-uterine or interstitial pregnancy; and if the foetus is partly within the abdominal cavity, a tubo-abdominal pregnancy; to these varieties



may be added the tubo-ovarian. If the tube should rupture and the development of the fœtus continue within the abdominal cavity, we have a secondary abdominal pregnancy. Some authorities maintain that abdominal pregnancy may be primary. If the rupture occur in the attached portion of the tube, the fœtus may develop within the folds of the broad ligament—a condition to which has been applied the name of subperitoneal.<sup>5</sup> Finally, there exist several well-established cases of ovarian pregnancy in which the ovum has developed upon the surface of the ovary, but their number is smaller than has been supposed. Certain anatomical characteristics make the diagnosis between this variety and abdominal pregnancy difficult.



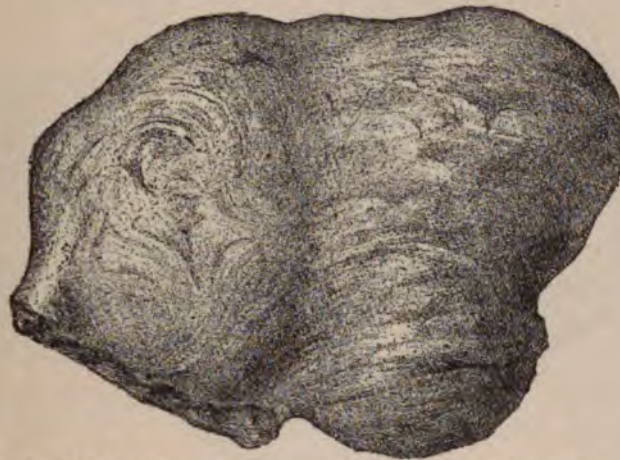

FIG. 62.—TUBAL PREGNANCY OF TWO AND A HALF MONTHS, SAC CLOSED (BOUILLY).

Pregnancy in a rudimentary horn of the uterus differs so essentially from normal pregnancy, and so resembles fœtal cysts, that its description should be included with that of extra-uterine pregnancies. For this reason the term ectopic is preferable to that of extra-uterine pregnancy.

*Pathological Anatomy—Tubal Pregnancy properly so called.*—Hennig<sup>6</sup> found the ovum occupying the central portion of the tube in 77 out of 122 cases. In 10 it was situated in the proximal portion, in 17 near the centre, 8 times in the outer third, and 5 in the external fourth. We know of at least 12 well-authenticated cases of tubal pregnancy carried to term.<sup>7</sup>

As soon as the ovum has become fairly attached, the mucous membrane of the tube undergoes a transformation similar to that of the uterine mucous membrane in the formation of the decidua. Roki-



tansky has well described the downy appearance of the mucosa, the villi of which interlace with those of the chorion. Until the placenta is formed, their mutual adhesion is but slight; the proximal orifice of the tube may remain open and the change in the mucosa extend to the lining of the uterine cavity.

During the first three months the small tumor which is seen upon opening the abdomen can in no wise be distinguished from an ordinary hæmato-salpinx, as its cavity is generally filled with effused blood. It is usually egg-shaped, but sometimes resembles a bag-pipe (Fig. 62), and contains a transparent liquid in which the embryo floats, or



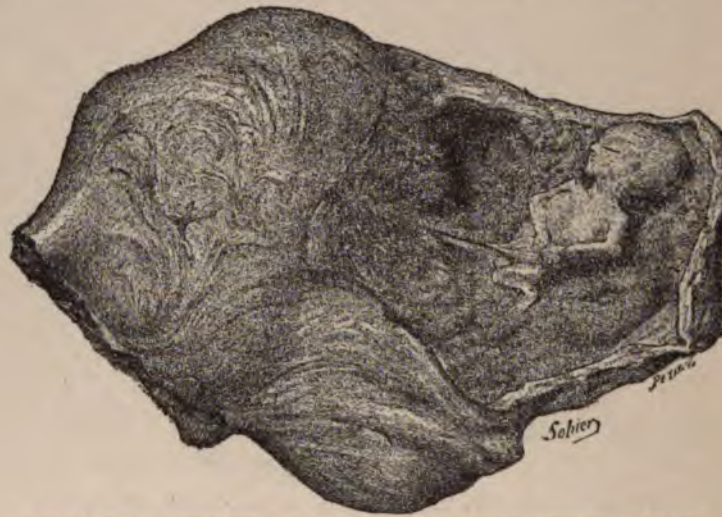

FIG. 63.—TUBAL PREGNANCY OF TWO AND A HALF MONTHS, SAC OPENED (BOUILLY).

clots of more or less recent formation, which are sometimes stratified like those found within an aneurismal sac. In the latter case there may be some difficulty in finding the little foetus, and oftentimes the nature of the foetal cyst can be proved only by the identification of the chorionic villi on the walls of the tube. The cyst is usually pediculated, but is sometimes broadly adherent to the surface of the broad ligament, often penetrating into its substance and causing an expansion of its folds. More rarely the cyst walls are so thin and transparent that the embryo can be seen.<sup>8</sup> Hennig has noticed that the muscular layer of the tube hypertrophies until the end of the second month; later, under the influence of progressive distention, it becomes thinned and the fibres separate.

Early rupture is the rule in tubal pregnancy. Out of 45 cases

studied by Hecker,<sup>9</sup> the rupture occurred 26 times during the first two months, 11 times in the third month, 7 times in the fourth, and once in the fifth. Hoffmann<sup>10</sup> in 8 medico-legal autopsies, found the rupture 7 times in the second month, and once in the third. The size of the ruptured cyst is usually that of a hen's egg. Kaltenbach<sup>11</sup> believes that adhesions preventing the expansion of the tube are an immediate cause of rupture. The tearing apart of excessively vascular adhesions may in itself be the cause of severe hemorrhage; Kaltenbach has reported a case in which it was fatal. Freund<sup>12</sup> has had a case, thus far unique, in which the rupture was due to myxomatous degeneration.

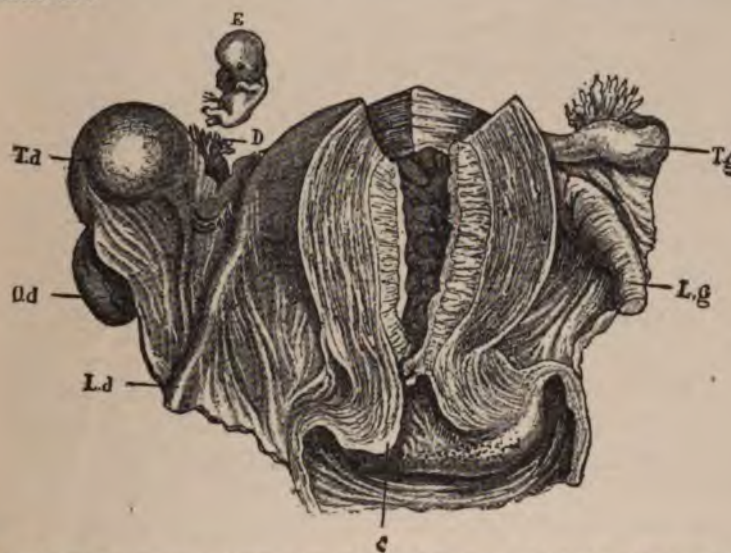

FIG. 64.—TUBAL PREGNANCY IN WHICH RUPTURE HAS OCCURRED. *Td*, Right tube, in which may be seen the tear *D* beneath the embryo *E*; *Od*, *Ld*, right ovary and round ligament; *Tg*, *Lg*, left ovary and round ligament; *C*, cervix. (Fœtus of about two months; the mother died in a few hours from internal hemorrhage. Specimen belonging to Professor Hoffmann, and placed in the Medico-Legal Museum of Vienna.)

Rupture of the tube usually occurs into the peritoneal cavity, causing the variety of hæmatocele which Barnes has named cataclysmic. Should the rupture occur within the folds of the broad ligament, the resulting hæmatocele is extra-peritoneal, and the ligamental folds tend to limit the extent of the hemorrhage.

The course of development of tubal pregnancy varies. In exceptional cases, the embryo perishes at an early date, and is so completely disintegrated that no trace of it can be found. The sac no longer increases in size, but may be transformed into a hæmato-salpinx by the internal hemorrhage which has caused or accompanied

the death of the embryo. The clinical characters and the prognosis of the lesion, of course, vary greatly. The surgeon who later performs an operation for its extraction often finds the greatest difficulty in establishing its true nature, even by a microscopical examination of the walls in which there are usually a few chorionic villi to be found. Even complete absorption of the contents of the tube may occur after a longer or shorter interval. This is the result aimed at by physicians who endeavor to bring about the death of the foetus by injections of morphine or by electricity. If the foetus die at a later date, it acts as a foreign body, and may become encysted and transformed into a lithopædion, as we shall see later, or may provoke the symptoms which accomplish its elimination.

Finally, the foetus may live to term. This occurs, as a rule, when the tube distends or bursts open laterally, the expanded surfaces of the broad ligament protecting the included foetal cyst from rupture into the abdominal cavity (subperitoneal variety).

In such cases we have at term the curious symptoms described as false labor, when, if art do not step in to assist nature, the child dies. If the woman survive, we have a train of phenomena common to all the varieties of ectopic gestation reaching term, to which I shall later recur.

*Tubo-Uterine or Interstitial Pregnancies.*—Here the ovum is developed in the very short portion of the tube which is included within the uterine walls. A part of its surface is free, and separated from the peritoneal cavity by false membranes only. These cases are of rare occurrence; the statistics in regard to them have been collected by J. Baart de la Faille.<sup>13</sup> When the foetal cyst ruptures, there may be a hemorrhage escaping by the natural passages. The placenta and foetus may follow, or may be discharged into the peritoneal cavity. The duration of pregnancy is usually longer than in the tubal form; it may go on to term,<sup>14</sup> but may also be terminated by fatal hemorrhages before the fourth month. Schultze<sup>15</sup> considers that interstitial pregnancy is very frequent and often unrecognized, and that numerous abortions in supposed normal pregnancies could have had no other origin.

*Tubo-Abdominal Pregnancy.*—The ovum here develops at the distal extremity of the tube; it is but partially enveloped by it, the external portion of the sac being covered by false membranes. It is adherent to neighboring parts—the broad ligaments, ovaries, mesentery, intestines, bladder, and even, if the cyst attain a sufficient size,



the spleen, kidneys, and liver. The placenta is usually situated in the pelvis. The ovary may be flattened and incorporated with the walls of the cyst, in which case the pregnancy is termed tubo-ovarian. The possible extension of the cyst toward the abdominal cavity by successive additions of false membranes explains the occasional postponement of rupture to term.

Many cases of so-called tubo-ovarian or even ovarian pregnancy cannot be explained upon general principles, but require special demonstration. Vulliet,<sup>16</sup> not without some reason, has maintained that in some cases the pregnancy is developed within a pre-existing

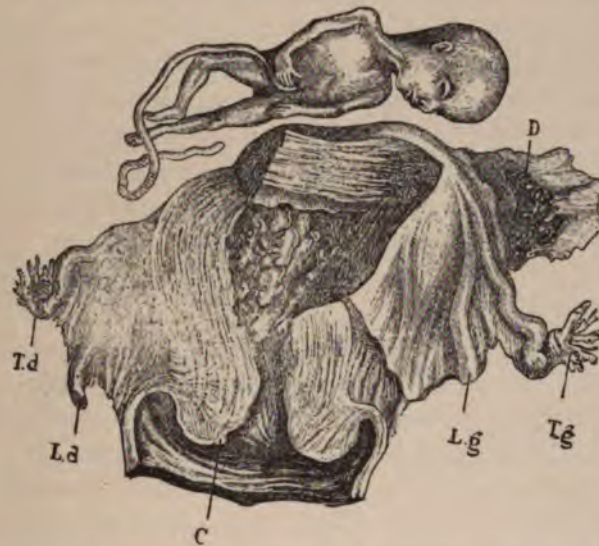

FIG. 65.—INTERSTITIAL PREGNANCY; RUPTURE. *D*, Tear; *C*, cervix; *Td*, *Ld*, right ovary and round ligament; *Tg*, *Lg*, left ovary and ligament. (Fœtus of nearly four months. The woman had an attack of vomiting in the evening, and died the following day from internal hemorrhage. Specimen belonging to Professor Hoffmann, and placed in the Medico-Legal Museum of Vienna.)

tubo-ovarian cyst. He calls to mind the fact that Burnier<sup>17</sup> demonstrated the presence of Graafian follicles in the wall of a tubo-ovarian cyst removed by Schröder, and argues that therefore impregnation is possible in the neighborhood of these cysts.

Upon Burnier's demonstration and upon a case observed by himself, he bases his assertion that pregnancy may develop within these cysts, distending them in the same way as contained fluid would do. The possible growth of the fœtus to term appears to him to be thus explained. Paltauf<sup>18</sup> has since published a confirmative case.

*Ovarian Pregnancy.*—The existence of this variety has been con-

tested; many of the cases claimed for it have been proved to be cases of tubo-abdominal pregnancy with intimate but secondary adhesions to the ovary. It is, however, not impossible that impregnation should occur in a ruptured Graafian follicle in such a way as to cause the insertion of the placenta upon the ovarian tissue; but these cases are of rare occurrence. In the very full collection of the Museum of Vienna, Bandl<sup>19</sup> found only one specimen of ovarian pregnancy, and almost questions the possibility of its existence. Puech,<sup>20</sup> it is true, quotes a number of cases; but, as I have already said, ovarian tissue in the walls of the cyst does not establish a sufficiently accurate anatomical diagnosis,<sup>21</sup> as intimate secondary adhesion of the ovary may account for its presence.

According to Hueppe,<sup>22</sup> we must admit the following processes in order to explain ovarian pregnancy: Impregnation upon the surface of the ovary, after which either the follicle closes and the fœtus is developed within the ovary after the manner of a cyst, or the follicle remains open, and the fœtus escapes, the placenta remaining behind in the ovary.

Besides these two varieties of ovarian pregnancy, Hueppe admits a third or external ovarian pregnancy. In this class, the formation of the placenta is similar to that in cases of abdominal pregnancy, with which it is apt to be confounded.

Patenko<sup>23</sup> has observed a case in which extra-uterine pregnancy was developed at the expense of the right ovary, which presented the following characteristics: 1. A diminution in the dimensions of the right ovary (length of right ovary, 16 mm.; of left ovary, 35 mm.; breadth of the right ovary, 19 mm.; of the left ovary, 18 mm.) 2. Transformation of a part of the ovary into a cyst. 3. Ovarian structure of the wall of the cavity, demonstrated by a microscopical examination, and finally the discovery of the remains of the fœtus and a trace of a placenta in the cavity itself.

Heinicken<sup>24</sup> regards as ovarian pregnancies only those in which the placenta develops in the interior of the ovary, the foetal sac developing in the peritoneal cavity. Zmigrodsky<sup>25</sup> admits two varieties—that in which the ovary is the primary and only seat of the ovular development, and that in which, with external development of the pregnancy, intimate union occurs between the placenta and the ovarian tissue. Generally speaking, he says, the site of the placental attachment plays the chief rôle in the classification of extra-uterine pregnancy. A distinction should be observed between simple adhe-



sion of the foetal sac to the ovary and organic connection of the placenta with the ovarian tissue.

Werth<sup>26</sup> says that a study of ovarian pregnancy has given him but one positive indication, but that this indication is of the most pronounced diagnostic value, and is as follows: When the foetal sac springs unmistakably from the appendages, while the condition of the Fallopian tube excludes the possibility of its participation in its formation, the conclusion is inevitable that we have an ovarian pregnancy. Mouratoff<sup>27</sup> has reported a case in which ovarian pregnancy was satisfactorily demonstrated.

*Abdominal Pregnancy.*—When the ovule falls into the peritoneal cavity and is there impregnated, it may attain complete development in that situation. As a usual thing, it becomes surrounded by a pseudo-membranous sac, which may become greatly thickened by the addition of successive layers, and may firmly adhere to neighboring organs. In some rare cases, the foetus is enveloped in a thin, transparent membrane. A condition of extreme vascularization is found in the viscera in contact with the ovum. There is nothing corresponding to a decidua, as there is in tubal pregnancy.

The placenta has no regular form and may attain enormous proportions. It is reported that in the course of a laparotomy performed for ectopic gestation, Gaillard Thomas<sup>28</sup> was asked by one of his assistants whether the placenta which he was extracting were not the liver, so greatly did it resemble that organ.

Where compression does not strangulate the ovum, its development is, as a rule, not interrupted by rupture or hemorrhages, but goes on to term. The placental circulation may sometimes be continued after the death of the foetus, and cause fatal hemorrhage.<sup>29</sup> Ordinarily, however, this circulation ceases gradually, and is completely abolished about two months after the death of the embryo. It has been claimed<sup>30</sup> that abdominal pregnancy is always secondary and consecutive to rupture of a tubal pregnancy. It is probable that this is its most frequent origin, but several well-authenticated cases establish the existence of primary abdominal pregnancy.<sup>31</sup>

*Pregnancy in a Rudimentary Horn of the Uterus.*—Cases of this class, as Kussmaul<sup>32</sup> has well shown, have often been mistakenly diagnosed, and erroneously attributed to tubal pregnancy. The first well-described case is that of Dionis. Sanger<sup>33</sup> has collected all the statistics bearing upon the subject up to the year 1884; the cases are 29 in number, to which Bandl<sup>34</sup> added the thirtieth. Of these 23 ter-

are those of internal hemorrhage, sometimes of a rapidly fatal character.

The attack may recur, in which case death is usually produced after two or three seizures, or even more remotely by successive hemorrhages.<sup>38</sup> The signs of internal hemorrhage and of hæmatocele consequent to rupture, having already been clinically described, need not here be dwelt upon (see chapter on Intra-Peritoneal Pelvic Hæmatocele).

When pregnancy goes on to term, as is often the case in the intra-ligamentous and abdominal variety, we frequently find symptoms of compression of the bladder and rectum, and phenomena due to successive inflammatory attacks. The patient is usually kept in bed by fever and constant pains. Freund has directed attention to the intestinal colic and diarrhœa as a feature of extra-uterine pregnancy. These symptoms indicate irritation of the intestine by the adhesions between it and the foetal cyst. Intestinal occlusion may be present, due to compression of the rectum.<sup>39</sup> The pains take on an expulsive character at a period more or less remote from the time at which labor would normally occur. The cyst may rupture into the abdominal cavity, and the patient succumb to acute or chronic peritonitis, which sometimes takes on the character of septicæmia.<sup>40</sup> If this crisis be safely passed, a stage of tolerance of the foreign body may be entered; yet this period is not altogether to be trusted, since grave inflammatory symptoms may occur, even after all danger seems averted. A lithopædion dating back sixteen years has been known to cause intestinal obstruction and peritonitis;<sup>41</sup> these bodies have also been eliminated by the rectum, after the lapse of periods varying from one to forty-three years.<sup>42</sup>

In other cases, the rupture, instead of occurring into the abdominal cavity, occurs within the folds of the broad ligament. The hemorrhage is less in amount, limited in extent, and the resulting symptoms are less severe. Further, if the life of the foetus is not compromised, this extra-peritoneal development of the ovum is more favorable to success in the event of operation. Finally, in extremely rare cases, rupture occurs into the uterus itself; the conditions of this result are a tubo-uterine or an interstitial pregnancy.<sup>43</sup> Spontaneous expulsion of the foetus may occur by suppuration of the cyst and evacuation of its contents. The foetus reduced to its skeleton or to a shapeless mass of débris is, as a rule, expelled through an abscess in the abdominal walls,<sup>44</sup> or by a perforation of the rectum.<sup>45</sup> More rarely,

perforation is into the vagina<sup>46</sup> or the bladder,<sup>47</sup> and without operative interference may give rise to endless suppuration.

*Diagnosis.*—For purposes of diagnosis extra-uterine pregnancy is divided into two stages, each one of which is marked by typical signs.

1. *Embryonal Period, extending from the Commencement of Pregnancy until Quickening.*—This stage is the one which is the more frequently met with, and also the one which presents the greatest diagnostic difficulties, which, however, have but slight importance from the standpoint of treatment, as we shall see later. This period corresponds to the first four or five months of foetal life, but in the event of the death of the foetus it may be prolonged much beyond this time without appreciable modification of its conditions, unless some accident supervene, such as rupture or inflammation of the cyst.

The rational signs present no striking characteristics; they consist of symptoms more or less marked, referred to the genital organs. Menorrhagia may be present, necessitating the tampon;<sup>48</sup> in other cases menstruation may be undisturbed;<sup>49</sup> in still others, all of the signs of normal pregnancy may be present—suppression of the menses, changes in the breasts, and sympathetic disturbances of the digestive and nervous systems. On examination, however, the size of the uterus will be found not to correspond with the stage of pregnancy thus indicated.<sup>50</sup>

Colicky pains followed by expulsion of a decidual membrane will often point to disturbance in the life of the ovum, and indicate death of the embryo. Yet this occurrence, especially if accompanied by metrorrhagia, may at times falsely lead to a diagnosis of abortion, as pregnancy may persist. If such be the case, we unquestionably have to do with ectopic gestation.

Pain due to intestinal adhesions characterizes tubo-abdominal and abdominal pregnancy. When the ovum is incarcerated in Douglas' pouch symptoms of compression of the rectum or bladder are often manifested. The ovum then is often mistaken for a fibroid tumor of the posterior wall of the uterus.

Bimanual palpation may reveal the ovum at the side of the uterus, sometimes continuous with it, but sometimes separated by a sulcus or a pedicle. It constitutes a tumor which in no wise differs from the usual tubal cyst—the hydro-, hæmato- or pyo-salpinx.<sup>51</sup> If we succeed in mapping out the body of the uterus, we shall find it somewhat increased in size and displaced laterally; the cervix will not be perceptibly changed. When the tumor occupies the cul-de-sac of

Douglas (which is of rare occurrence), it is there encysted, and ballotement after the fourth month may decide the differential diagnosis. Retroversion of a gravid uterus is apt to be suggested in such a case, and mistakes are probable. Either a diagnosis of retroversion is made where extra-uterine pregnancy exists or a diagnosis of extra-uterine pregnancy is made when really a retroversion is present. The sound is sometimes used to establish the diagnosis in these cases. In a case of Bailey's, however, with retroversion it penetrated but eight centimetres. Another sign may be incidentally of value: in the case of the foetal cyst, examination never excites contractions, while these may be sometimes obtained in the bimanual examination of the gravid retroverted uterus.<sup>52</sup>

Rectal touch completes our evidence in regard to the size and relations of the tumor. Such examinations should be conducted with the greatest gentleness, on account of the danger of inducing rupture and serious hemorrhage.<sup>53</sup> The passage of the uterine sound should be totally prohibited for the reason that it provokes contraction of the uterus and tubes.<sup>54</sup>

Diagnosis between extra-uterine pregnancy and pregnancy in a rudimentary horn of the bifid uterus is impossible upon the living subject; it is made with difficulty even in the cadaver, in spite of the modifications produced by the development of the foetal cyst.<sup>55</sup>

The diagnosis of rupture is easy when the signs of internal hemorrhage become apparent. As to the death of the foetus, that may be suspected when, after expulsion of a decidual membrane, the sympathetic symptoms of pregnancy gradually disappear. We may get an increase in the sensibility and size of the tumor, corresponding to the hemorrhage into the ovum which occasions the death of the embryo, and, following this, a diminution and induration of the foetal cyst.

2. *The Fatal Period properly so-called, Commencing with the Fifth Month.*—The sympathetic phenomena of gestation persist, and are accompanied by abdominal pains, often of so severe a character as to confine the patient to bed. These pains, together with the loss of blood, and the irregular contour of the tumor, with its lateral location, prevent extra-uterine pregnancy of this class from being confused with normal pregnancy. The cervix is also much less softened than in normal pregnancy, while combined manipulation which will allow of the mapping out of the uterus, at least in its inferior segment, will show that it is not perceptibly dilated, and that it is displaced to the side opposite the tumor.

Diagnosis of the variety of the pregnancy is impossible. It was formerly supposed that all extra-uterine pregnancy which passed the fifth month was abdominal, but we know now that tubo-abdominal, tubo-ligamentary, subperitoneal, ovarian, and tubo-ovarian pregnancies may all go on to term. In the intra-ligamentary variety, the tumor is usually surrounded by a thick membrane, while in abdominal pregnancy the foetal parts are easily felt beneath the abdominal walls. The location of the placenta is indicated by palpation (*frémissement*) and auscultation (*bruit de souffle*).

The existence of false labor is determined by expulsive pains. These have been demonstrated in the course of a laparotomy;<sup>56</sup> they are due to the contractions of the uterus at regular intervals as in normal labor. False labor usually occurs precisely at term, sometimes prematurely at the seventh month, and more rarely beyond term. It should not be confused with the painful crises associated with the phenomena of rupture.

The death of the foetus is made evident by loss of the heart sounds, by increase in the volume and softening of the tumor due to venous thrombosis with subsequent transudation of fluid, and by the appearance of milk. If the foetus is tolerated, there now begins a work of mummification transforming the ovum into a solid adherent tumor, which in the absence of history might be easily confused with a fibroid of the uterus, an old pelvic hæmatocele, a tumor of the ovary, a dermoid cyst, or a cancer of the peritoneum, etc. The evidences of pregnancy not followed by labor should be examined with the greatest care. In the case of doubt, or if serious symptoms develop, we may perform laparotomy, which may be merely exploratory, and will sometimes permit us to determine exactly the nature of the cyst and its relations; also whether it can be removed directly or whether it can be better attacked from another direction.<sup>57</sup>

The fistulæ consecutive to a suppurating foetal cyst may be diagnosed by the débris of the skeleton which pass through them or which may be reached through these channels after dilatation.

Finally we sometimes have to make a diagnosis of the complications of this condition. I will refer you to the treatises on obstetrics<sup>58</sup> for those exceptional cases in which extra-uterine pregnancy, recent or remote, has complicated uterine pregnancy; for the cases of old extra-uterine pregnancy complicating that of recent date; and finally, for the cases of extra-uterine pregnancy complicated by hyamnios.

*Prognosis.*—During the first half of extra-uterine pregnancy, rup-



ture constitutes the greatest danger; according to statistics, the patient usually succumbs. On the other hand, the operation for the removal of the foetal cyst is of slight gravity at this period. It may be said that the prognosis is serious only in those cases in which the tumor is not recognized and extirpated. The condition of things in the second period is totally different. The condition in itself is grave, the question of treatment is also serious, for this becomes more hazardous as we approach term, when hemorrhage is most to be feared. It is impossible to determine from statistics the fatality of this condition when not interfered with. Spontaneous recovery has been most often effected through the elimination of the cyst by suppuration, and this process is less or more serious according as it is or is not methodically and antiseptically treated. The results are known in 499 out of 500 cases collected by Parry. In 336 the patient succumbed, in 163 she recovered; giving a general mortality of 67.2%.

According to Himmelfarb,<sup>59</sup> pregnancy in a rudimentary horn of the uterus is very serious in its results if left to itself. It is probable, however, that many of these cases are undiagnosed when the abortion occurs in the early months before the foetus has attained a size which makes expulsion through the strait separating the sac from the uterus impossible.

*Treatment.*—One chief fact is to be borne in mind regarding the treatment of extra-uterine pregnancy; namely, that every stage of the development is attended with formidable danger: Hemorrhage threatens in the first period, peritonitis and septicæmia in the second, while internal suppuration and compression may occur, even after the ovum has been transformed into an apparently inert mass. In view of these accidents, there is reason in Werth's suggestion that ectopic pregnancy is always to be regarded as a malignant growth and treated as such. The rare cases of tolerance or of spontaneous recovery do not authorize expectant treatment.

From the standpoint of the indications, the question of therapeutics is, as has already been stated, very simple. It is reduced to the mere question of operative opportunity and of the technique to be adopted in the extirpation of the foetus. I cannot, however, pass over in silence certain modes of treatment, some of which are interesting for their historic value, while others are still warmly advocated. These all refer to the first period of ectopic gestation, and are directed to the accomplishment of the death of the embryo, and the promotion of its absorption or its toleration by the tissues.

Among the methods of treatment which are now obsolete I may mention the starvation cure of Ritgen,<sup>60</sup> the administration of strychnine up to its toxic effect by Barnes,<sup>61</sup> the hypodermic injections of ergotin by Janvrin,<sup>62</sup> mercurial inunctions, the administration of iodide of potassium, repeated bleedings,<sup>63</sup> and puncture of the cyst.<sup>64</sup>

Two methods of producing the early death of the foetus are still employed, and their merits still discussed. These are the injection of morphine and the use of electricity.

The injection of morphine<sup>65</sup> by means of a hypodermic syringe is recommended before the fifth month. Two injections of the hydrochlorate of morphine of half a grain each at eight or fifteen days' interval<sup>66</sup> are sufficient. We cannot ignore the fact that this method, so seductive in its simplicity and apparent harmlessness, may give rise to grave accidents, as hemorrhage, septicæmia, and perforation of an intestinal loop.<sup>67</sup> Moreover in any case where it might be efficacious, as in the beginning of the pregnancy, laparotomy in the hands of an experienced surgeon is attended with less risk.

Electricity<sup>68</sup> has been employed by the following methods: electropuncture, galvanization, and faradization. The latter only is in use at the present time. The negative pole is applied to the rectal or vaginal mucous membrane in the neighborhood of the ovum. The positive pole is applied by means of a large electrode to the abdominal wall an inch or more above Poupart's ligament. The current is passed for five or ten minutes, the strength being progressively increased according to the sensitiveness of the patient, and the treatment is repeated if necessary.

This method has been very popular in America;<sup>69</sup> it has also its ardent advocates in Russia.<sup>70</sup> It is very difficult, however, to arrive at any true idea of its value, as exactitude of diagnosis is impossible, and as most of the reports in regard to its results have been made by practitioners whose authority is not established.<sup>71</sup>

The treatment is far from being without danger, for, besides encouraging temporizing in the presence of a condition which menaces life, it is itself capable of exciting tubal contractions and causing rupture. Brothers has reported two cases of death. Janvrin<sup>72</sup> quotes a third.

[It is doubtful if the use of electricity *without puncture* has directly caused the rupture of the foetal sac or the death of a patient. I fully indorse the views of Byford, who in the *American Journal of Obstetrics*, November, 1891, states: If we have a case of extra-uterine

societies show that such operations are becoming more and more numerous. They are not dangerous: Lawson Tait has had a series of 43 successful cases; Veit reports 12 recoveries out of 15 cases.<sup>77</sup>

Elytrotomy has been performed during the first four months of extra-uterine pregnancy,<sup>78</sup> but it is inferior to laparatomy in that it does not afford room for the control of hemorrhage.

2. *Pregnancy before the Fifth Month, complicated by Rupture and Grave Internal Hemorrhage.*—The question of treatment in these cases is no longer subject to the uncertainty which surrounded it a few years ago. When hemorrhage from an external wound or from an internal rupture threatens the life of a patient, we must at once seek its source. Temporizing, waiting for spontaneous hæmostasis, is in the great majority of cases to abandon the woman to her death. The responsibility of operating in such a case is a much less serious alternative, for, if the patient do not succumb from shock, she will die from a second or a third attack of hemorrhage or from the complications of the resulting enormous hæmatocele. The cases in which spontaneous recovery has justified such an excess of caution on the part of the physician are rare.

Keller<sup>79</sup> in 1872 formulated the preceding rule. Its demonstration, however, belongs to Lawson Tait,<sup>80</sup> who has had recovery in 40 out of 42 cases. It is true that in only twelve of these cases could the foetus be found, but in the remaining cases the placenta rendered the diagnosis of extra-uterine pregnancy certain. His example has been followed in America and Germany. Schwarz<sup>81</sup> recommends in this connection that we remove the whole of the blood, not placing any dependence upon the absorptive powers of the peritoneum, but rather in the case of profuse hemorrhage, fearing the depressive influence upon the nervous system of the accumulated clots. Hæmostatic tamponing of the peritoneal cavity with iodofomed gauze should be used if necessary.

3. *Pregnancy beyond the Fifth Month, the Child being Alive.*—These cases of course assume a large degree of importance, but great difference of opinion exists in regard to them on the part of different authorities. Some have in mind an operation which will save both the mother and child; while others are occupied exclusively with the mother and the more or less pronounced danger which attends interference with the placental circulation when it is in an active condition. The foetus is a negative quantity in the problem, for, they argue, as it is probably deformed, rarely viable, its preservation should

not weigh in the balance when it endangers the mother's life,<sup>82</sup> and the latter is the only factor to be considered.

The partisans of primary operation, on the other hand, say<sup>83</sup> that, in the case of operation after the death of the foetus, if the woman is less exposed to the danger of hemorrhage, she is more exposed to that of septicaemia, the likelihood of which increases rapidly during the two months necessary for the cessation of the placental circulation, this being the time assigned by the advocates of the expectant treatment.

On the whole, the vitality of the ectopic foetus has been greatly underrated. Many cases are known in which it has been perfectly developed. If, then, through the progress of operative technique, the chances for the mother are the same whether the operation is performed before or after the death of the foetus, the first period is certainly the one to be preferred.

We must acknowledge, however, that the results have not thus far been as a whole encouraging. Maygrier,<sup>84</sup> out of 17 cases collected up to 1886, found a mortality of 15 cases, or 88%. In 10 cases the woman died of hemorrhage, either at the time of the operation, from the detachment of an adherent placenta, or later, following the spontaneous detachment of placental fragments. Of the infants, 9 lived only a few hours and the fate of 8 was unknown. Werth<sup>85</sup> has collected 8 cases, published from 1880 to 1886, with 7 deaths for the mother, and 3 only for the child; 2, however, succumbed soon after birth; 2 others were well at the age of three months.<sup>86</sup>

Harris<sup>87</sup> has still more recently collected 30 cases of primary laparotomy, performed, that is to say, before the death of the foetus. He found up to 1880, 20 cases with 1 success only for the mother and 10 for the child, life persisting for a variable period. From 1880 to 1886 he found 10 cases with 4 successes for the mother and 6 for the child.

At the present time, however, the aspect of the question is changed. Operations are now, as a rule, successful, as witness the following statistics, gathered by me since those of Werth in 1886. Lazarewicz,<sup>88</sup> Breisky,<sup>89</sup> John Williams,<sup>90</sup> Eastman,<sup>91</sup> Olshausen,<sup>92</sup> Braun von Fernwald,<sup>93</sup> Treub,<sup>94</sup> Lawson Tait,<sup>95</sup> have all operated a little before term, or at term, and have saved both mother and child. The last-named, out of three operations, saved all the children and two of the women. Champneys<sup>96</sup> saved the child only. Joseph Price<sup>97</sup> lost both, but he operated in the presence of peritonitis due to rupture of the sac.

Hildebrandt<sup>98</sup> operated upon two moribund cases, but succeeded in saving one child.

G. Beisone<sup>99</sup> lost the mother, but saved the child. Excluding the cases of Price and Hildebrandt, which were desperate, we have, as a result of 13 operations, 9 living women, and 11 children who lived for at least a few days.

This success seems to be due principally to the improved technique of the operation, and in particular to the complete ablation of the sac and of the placenta. We can see here, as in all laparatomies, how we may with experience surmount operative difficulties. We see also the evident exaggeration of those persons who consider the ectopic foetus necessarily doomed on account of deformities or congenital feebleness. Even when this feebleness exists, we know that we have resources in "gavage" and the "couveuse" by which we may at the present time save the child who in other days would have been lost. We may now perform laparotomy with the expectation of saving two lives. It is preferable not to wait for the phenomena of false labor, because the foetus then succumbs very rapidly. According to the recommendations of Fraenkel we may decide upon the time for intervention by the volume of the foetus as determined by external examination and palpation; the operation is usually preferably done during the first two weeks of the ninth month.

In regard to the choice of methods, laparotomy is as a rule indicated, for it permits us to cope with the operative difficulties which present themselves. We would not, however, entirely proscribe ely-trotomy. If on vaginal examination we do not find the placenta, and if the foetus be deeply engaged in the pelvis, elytrotomy may be preferable even as affording drainage for the placental wound which will be probably located upon the anterior wall of the abdomen. This situation may be assured if on auscultation the placental bruit is found synchronous with the maternal pulse.<sup>100</sup>

At the inception of false labor the woman should be kept absolutely quiet and the pains should be controlled by injections of morphine or enemata of laudanum. Operation at this period will be ill-timed, at least unless the phenomena of grave internal hemorrhage make it necessary.

*Pregnancy beyond the Fifth Month, the Child recently Dead.*—The question of laparotomy immediately after the death of the foetus is, by the majority of foreign authors, and unanimously by those of our own country, answered in the negative.<sup>101</sup> Parry advo-



cates indefinitely expectant treatment, and trusts to the transformation of the foetus into a lithopædion and to its spontaneous elimination. This doctrine was also held by Tarnier and Budin. Litzman, Werth, Maygrier, and Pinard<sup>101</sup> give a less absolute rule, but, influenced by the older statistics and fear of hemorrhage, advise waiting until the obliteration of the placental circulation. The time required for this obliteration is uncertain; for while it has been approximately given as two months, alarming hemorrhage has been known to follow detachment of the placenta at the end of three months,<sup>102</sup> so that the delay has not only permitted the death of the child, but has also exposed the mother to new dangers. Many of the deaths following secondary operation, that is to say, an operation which has of deliberate purpose been delayed, may be attributed to the expectant treatment, since intercurrent septicæmia or peritonitis often fatally complicate the surgical intervention which a few months previously could have been undertaken under the most favorable conditions. In consideration of the results obtained in recent cases of primary operation (laparotomy) we shall be authorized, I think, in reforming the dictum which has been set down by our predecessors and adopted as a rule. Here, as in all of the problems of abdominal therapeutics, the theoretical objections of the timid surgeon fall before the results of a bolder practice characterized by good technique.<sup>103</sup>

The advent of fever and the prodromata of septicæmia, instead of contra-indicating operation, but render it more urgent. In even such cases the patient has been saved.

5. *Pregnancy beyond the Fifth Month, the Child having been Dead for a Considerable Time.*—If the death of the foetus has been remote and toleration seem to have been established, and there is a prospect of its transformation into a lithopædion, is it wise to interfere and to subject to the dangers of laparotomy a woman who is otherwise in good health? I believe that even in such cases operation is indicated, in view of the future. It is an established fact that the tolerance accorded to the ectopic foetus is always precarious, and that decomposition of the ovum with infection and consecutive peritonitis may supervene at any time before the foetus is entirely transformed. Even after the change has been completed, infection may occur, and be followed by expulsive efforts due to suppuration, causing grave complications and great danger.

6. *The Old Suppurating Fœtal Cyst, with or without a Fistula.*—It is apparent that here we have simply to assist the work of nature.

If an abscess exist we should open it, whether it point toward the abdominal wall,<sup>108</sup> the rectum, or the vagina, and explore for the foetal bones. We are sometimes aided by the existence of a fistula, allowing the use of a probe, which can be carried into the little skeleton and serve as a guide for the incision. These operations compare favorably with those for the extraction of the foetus by laparotomy. They are without danger if care is used to secure antisepsis in the matter of the sac, which is generally very foul.

I have had occasion to remove by the rectum the whole of the skeleton of a foetus in a case where spontaneous efforts at elimination both by rectum and vagina had failed. Sloughing of the septum from the pressure of the sac had resulted in a recto-vaginal fistula. The patient was seen in the service of Gallard. She recovered rapidly, thanks to regular antiseptic injections of the cavity of the abscess, which was very foetid. Out of 23 cases collected by Parry, of suppurating foetal cysts of long standing, only 3 ended fatally.

*7. Pregnancy in a Rudimentary Uterine Horn.*—If abandoned to themselves, cases of this kind give a mortality of twenty-three out of fifty during the first six months (Bandl). The indication here is to interfere by laparotomy. The operation is much more simple than in the preceding class of cases, and has been successful in five out of six cases, performed either at term or long after. The horn of the uterus is removed, just as is the case with the entire uterus in Porro's operation. A patient of Sanger was twice normally delivered after such<sup>108</sup> a procedure.

*Technique of Extraction by Laparotomy.*—I do not here intend to describe every detail of the operation, since the rules already indicated in the chapters on Hysterectomy and Ovariectomy are applicable here as well. I merely wish to draw attention to a few special points relative to the difficulties to be expected.

*Hemorrhage* is the complication most to be feared where the pregnancy is advanced and the child is alive or but recently dead. To guard against this danger in choosing a place for opening the sac, we must avoid the situation of the placenta. If on examination of the relations we find total removal of the sac difficult, we must give it up and suture it to the abdominal wound. Traction on the cord or placenta should be avoided. The best medium for controlling hemorrhage is the tampon of iodoform gauze. Whatever the cause of application, the loose tampon of iodoformed gauze may be left in position without fear of decomposition for three or four days. Where used

ing the patient to the danger of hernia. Litzmann<sup>118</sup> first proposed to entirely remove the sac with its contents, the foetus and placenta, so as to favor rapid recovery as after the removal of hæmato- or pyosalpinx. This procedure, called the radical operation, did not, however, at first give as good results as that by retention of the sac. Maygrier, in 1886, knew of only 7 cases of extirpation of the sac. Werth, out of 11 cases collected in 1886, notes 7 recoveries and 4 deaths, or a mortality of 36%; while out of 40 cases with retention of the sac, there were 14 deaths and 26 recoveries, or a mortality of 35%. Later the operation has given a series of remarkable successes with a living child. In several of these cases adhesions implicating the intestines did not preclude recovery. Werth,<sup>114</sup> who has collected a more recent series, embracing cases of laparotomy for pregnancy at term published since 1887, has out of 9 operations only 1 without extirpation of the sac. This series has only 2 deaths. I have myself a larger list, including statistics for the last two years, completing by continuity the series of Maygrier and of Werth in his first great work. Many cases have undoubtedly escaped me; yet I have found 18 cases of extirpation of the sac (1887 to 1889), with 16 recoveries, 1 death, and 1 result unknown. Of operations for the extraction of the living child I have already cited the 4 cases of Lazarewicz, Breisky, Eastman, Olshausen, and Traub. The others, in which the operation was done after the death of the child, and before or at term, are as follows: Hofmeier,<sup>115</sup> 1 case, with a fatal result; Kusnetzky,<sup>116</sup> 2 cases, recovery; Sutugin, 2 cases, with recovery; Muratow, 1 case, with recovery; Sajaïsky, 2 cases, with recovery; Kadjan, 1 case, with recovery; Slavjansky, 1 case, with recovery; Quénu,<sup>117</sup> 1 case, with recovery; Wiedow,<sup>118</sup> 1 case, with recovery; and Olshausen,<sup>119</sup> 1 case, the result not indicated.

*Technique.*—Definite rules for the technique of this procedure cannot be given. In its main features it resembles operation for the extirpation of an adherent ovarian cyst or for a parovian cyst included within the broad ligament. The principal operative stages are, however, as follows:

1. Abdominal incision with provisional sutures uniting the sac to the lips of the abdominal wound.
2. Opening of the sac at its thinnest portion, avoiding vessels if possible or seizing them as they are divided.
3. Extraction of the foetus by the feet, ligature and section of the cord.

4. Removal of the provisional sutures, extraction of the sac by rupture of the adhesions, and enucleation of the subserous portion; forceps should be rapidly applied to bleeding points, the fingers being used to aid in compression if needed.

5. Final hæmostasis of the base of the sac by ligature or the tampon of iodoformed gauze. Even where the tampon is not employed, it will be wise not to entirely close the abdominal wound, but to maintain drainage from the lower portion either by a rubber drainage tube or several strips of antiseptic gauze. If the sac is strongly adherent to the intestine, we must resect it up to the adherent parts, and continue the tampon of iodoformed gauze of the base of the sac until complete exfoliation of the retained portions of the cyst.

*Technique of Extraction by Elytrotomy.*—The vaginal incision was advocated by Baudelocque.<sup>120</sup> Maygrier,<sup>121</sup> in 1886, collected 4 cases of elytrotomy in the second part of pregnancy, the foetus being alive. These presented 2 recoveries, 1 doubtful, and 2 deaths, or a mortality of 50%. The same operation with a dead foetus has given 7 recoveries and 5 deaths, or a mortality of 38.5%. This operation, in my opinion, should be reserved only for cases in which the foetus is dead. We cannot, in the absence of reliable reports,<sup>122</sup> assert that it is dangerous to the living child, but *à priori* this would seem to be the case from the danger of hemorrhage. In laparotomy, hemorrhage can more readily be controlled. It is altogether different where the foetus is dead. Here elytrotomy is to be preferred where the cyst is impacted in the pelvis, the placenta not being accessible by the vagina, and the bladder and uterus displaced laterally. The first condition only constitutes the real indication, for the presence of the placenta in the vaginal cul-de-sac causes no real danger after the expiration of about two months when the foetal circulation has ceased.

The following is the technique observed by Pinard:<sup>123</sup> The woman is anæsthetized and placed in the obstetrical position. After exploration of the vaginal cul-de-sac, puncture is made with a bistoury at a point distinguished by absence of arterial pulsation. The finger is introduced through this incision, which is enlarged by tearing and dilatation accomplished by the fingers introduced as a cone. The hand having entered the opening, the foetus is grasped by the feet, which are brought to the vulva. By slow and continuous traction, the breech and the trunk are made to engage; the two arms and the head are then delivered.<sup>124</sup> The cord is secured and the placenta is removed if it can be easily detached. If, however, there appear to be adhe-

sions, it is left in place. The interior of the cyst should be irrigated with a solution of corrosive sublimate (1:5,000) or a saturated aqueous solution of naphthol  $\beta$ . I am inclined to think that the introduction of iodoformed gauze is preferable to the frequent injections recommended by Pinard. The gauze may be renewed every three or four days, or even be allowed to remain undisturbed much longer. Should phenomena of septic infection<sup>125</sup> supervene, we could resort to the continuous irrigation, which has given such good results in puerperal septicæmia.<sup>126</sup>

Spontaneous elimination of the suppurating sac through the bladder is very rare. Winckel,<sup>127</sup> in a recent work, has collected only 12 published cases. Laparotomy, the vaginal incision (P. Müller<sup>127</sup>), ely-trotomy, the sub-pubic (Werth<sup>128</sup>) incision, have all been tried. These operations can be, as a rule, avoided. It is sufficient to dilate the urethra (Winckel<sup>129</sup>), or, if necessary to incise it (Littlewood<sup>130</sup>) so as to reach the orifice of the sac with the index finger, to enlarge this, to extract the bones of the foetus with the forceps, and to cleanse the sac by injections. If it is not possible to treat the condition in this way, or if serious accidents require active intervention, we may resort to vaginal incision followed by immediate suture after the evacuation and disinfection of the sac. The operation through the dilated urethra may be completed in two or three *séances*, with the aid of cocaine. Borated vesical injections should be continued until all traces of cystitis have disappeared.

In cases where a large cyst is firmly impacted in Douglas' cul-de-sac, instead of ely-trotomy we may prefer perineotomy either transverse or vertical, or a para-sacral incision, or we may gain access to the pelvic cavity by means of a preliminary resection of the coccyx and a part of the sacrum. It belongs to the future to determine the suitable application of these new operations.

#### BIBLIOGRAPHY AND NOTES.

1. Leopold : Die Ueberwanderung der Eier. Arch. f. Gyn., Bd. xvi., 1880.
2. Wyder (Centr. f. Gyn., No. 22, 1887) found in one case a small polypus of the tube and demonstrated the absence of ciliated epithelium.
3. Bandl : Die Krankheiten der Tuben, etc. Deutsche Chirurgie, Lief. 59, 1886.
4. Fasola : Annali di Obstet., Florence, 1888, x., p. 145. The cases had been observed at the Florence clinic from 1883 to 1885.
5. Dezeimeris (Journ. des Conn. Médico-chirurg., January, 1837) proposed this name for one of the thirteen different forms which he distinguished.
6. Hennig : Die Krankheiten der Eileiter und die Tubenschwangerschaft, 1876.
7. Tuttle : New York Obstetrical Society. Amer. Journ. of Obst., Sept., 1889.
8. Slavjansky : Centr. f. Gyn., 1889, p. 834.



- No. 25.  
 Berlin, Dec. 14th, 1888. Centr.  
 and Physicians, Heidelberg, 1889.  
 Jahrbuch, Bd. cxxxviii., p. 190.  
 p. 73. Leopold: Arch. f. Gyn.,  
 Kongresses der deuts. Gesellschaft f.  
 p. 487.  
 p. 456.  
 and Gyn. Society of Vienna, April 17th,  
 Annal. de Gyn., 1878, vol. x.  
 p. 355. Patenko: Arch. f. Gyn.,  
 Der Ovarialschwangerschaft vom patho-  
 1881. Werth: Beiträge zur Anatomie  
 Extrauterinschwangerschaft. Stuttgart, 1887.  
 arial und abdominal Schwangerschaft.  
 der Corp. fib. in den Eierstöcken.  
 Schwangerschaft mit Berücksicht. eines  
 Halle, 1881.  
 extra-utérine, St. Petersburg, 1880,  
 Behandl. der Extrauterinschwang.,  
 Ovarienne. Annales de Gyn., Feb., 1890.  
 of Gynecology, edited by Mann, vol. ii., p.  
 Gynecology, p. 555.  
 der Weibes, Stuttgart, 1878.  
 No. 2, abstract in Centr. f. Gyn., 1887, No.  
 the size of a fist, situated between intestinal  
 tubes. The tubes were intact, and hence the  
 a ruptured tubal pregnancy. Zmigrodzky  
 schwang. in Centr. f. Gynäk., 1888, p. 141) col-  
 pregnancy published between 1878 and 1888, and found  
 abdominal pregnancy with intact tubes and  
 far from these organs. The list comprises  
 ovarian pregnancy, and 120 of abdominal preg-  
 Mangel der Verkümmerung und Verdopplung der  
 schwang. im rudimentären Nebenhorn bei Uterus  
 Gyn. in Leipsic. Centr. f. Gyn., 1883, p. 324 and  
 Lief. 59, p. 53, 1886.  
 Journal, May, 1886, vol. xi., p. 971.

36. On the subject of lithopædion consult the following papers: Küchenmeister *Centr. f. Gyn.*, 1880, No. 21, and *Arch. f. Gyn.*, 1881, Bd. xvii., p. 153) who embodies the ancient and classical facts of the *fœtus lapideus* by Rousset, 1590. Sappey: *Comptes Rendus de l'Acad. des Sciences*, August 22d, 1887. Virchow: *Gesammte Abhandl.*, 1856, p. 790. Gaches Sarraute: *Étude Microscopique du Lithopédion. Thèse de Paris*, 1884. Fales: *Lithopædion; History of a Case with Notes on Eleven Others.* *Annals of Gyn.*, Boston, October, 1887.

37. Parry: *Extra-uterine Pregnancy*, London, 1876, p. 155. Chaye: *Signes et Diagnostic de la Grossesse Extra-utérine. Thèse de Paris*, 1882. This paper contains two important observations by Brouardel.

38. Maygrier: *Terminaisons et Traitement de la Grossesse Extra-utérine. Thèse d'Agrégation, Paris*, 1886, p. 15. The author reports an important observation by Pinard as an instance of this mode of termination.

39. Chevalier: *Arch. de Tocol.*, 1882, p. 73.

40. Jacquemier (*Manuel des Accouchements*, 1846, vol. i., p. 383) maintains that there is a cachexia to which certain women succumb long after the death of the *fœtus*, while the autopsy reveals no inflammatory lesions; in such cases there is evidently some putrid intoxication by the altered fluids in the *fœtal sac*. Zweifel (*Obst. and Gyn. Soc. of Leipsic*, Feb. 18th, 1889; *Centr. f. Gyn.*, 1889, No. 31) has demonstrated the presence of enormous numbers of germs in all the fluids of a *fœtus* which, though dead for some time, was delivered at term (ectopic abdominal pregnancy). The patient, who was evidently septicæmic at the time the laparotomy was performed, recovered.

41. Oettinger: *Bull. Soc. Anat.*, 1883, p. 286.

42. Atkinson (*Med. Record*, 1881, vol. xix., p. 49) reports an instance where the elimination occurred after eight years; Laupus (*Inaug. Dissert.*, Göttingen, 1876), after twenty-seven years; Benicke (*Berl. klin. Woch.*, 1875, p. 434), after twenty-eight years; Metcalfe (*Med. Times and Gaz.*, 1872, vol. i., p. 655), after forty-three years; the woman was sixty-eight years old when she commenced to expel pieces of bone per rectum.

43. Machka (*Wien. med. Woch.*, 1885, No. 82) reports the following curious observation. At a judicial autopsy performed in a case of sudden death (which in Austria necessitates medico-legal intervention) an interstitial pregnancy was found, together with rupture of the uterus. The body of the *fœtus* had escaped through this laceration and thence into the uterus from which it was extracted, while the head had remained in the *fœtal sac*.

44. Parry (*loc. cit.* [37]) observed this elimination 40 times among 248 cases of ectopic pregnancy which had gone beyond term, 10 of these cases being fatal; but nearly all occurred before the introduction of antiseptics. Deschamps (*Sur les Divers Modes de Terminaison des Grossesses Extra-utérines, Thèse de Paris*, 1880, p. 19) reports 5 cases, all followed by recovery. This should be the rule nowadays.

45. Total expulsion was observed by Pigeolet (*Bull. de l'Acad. Méd. de Belgique*, 1879, vol. xv., No. 1), Burkhardt (*Berl. med. Woch.*, 1881, p. 698), and others. But the most frequent mode of elimination is piecemeal and may last months or even years. Späth (*Wurtemb. med. Corresp.-Blatt*, 1883, Bd. viii.) cites a case in which it continued for more than twenty years; it may entail septicæmia unless counteracted by the efforts of the physician. Parry notes its occurrence 65 times among 248 pregnancies which had gone beyond term. The gravity of this termination has been much exaggerated by Parry (34 per cent) and Deschamps (43 per cent). Maygrier, among 18 cases published between 1876 and 1886, found only one death.

46. Priestley (*Obstet. Trans.*, 1880, vol. xxi., p. 24) observed its occurrence at the end of twelve years. Purefoy (*Dublin Journ. of Med. Science*, April, 1877)

records a case in which the suppuration lasted for more than a year before it terminated in recovery. Parry notes this termination in only five per cent. The prognosis is doubtful, in view of the few known instances. The simultaneous opening of the sac into the vagina and intestine gives rise to a complex fistula—intestino-cysto-vaginal; L. H. Petit (*Annales de Gyn.*, Dec., 1882, Jan. to July, 1883) describes these conditions in his paper on ileo-vaginal anus.

47. Schultze: *Jen. Zeitschr.*, 1864, Bd. i., p. 381. Hayem and Giraudeau: *Arch. de Tocol.*, 1882, p. 481. Monnier: *Progrès Médical*, 1884, p. 1,010. Winckel: *Samml. klin. Vort.*, N. F., 1890, No. 3.

48. Leopold: *Arch. f. Gyn.*, 1876, Bd. x., p. 248, and 1884, Bd. xix., p. 210.

49. Olshausen: Third Congress of Germ. Gyn. Centr. f. Gyn., 1889, No. 30.

50. A curious instance of the difficulties of the diagnosis is reported by H. C. Coe (New York Obst. Soc., Oct., 1889; *Amer. Journ. of Obst.*, Jan., 1890, p. 94). A woman who presented the signs of pregnancy complained of such pains as to lead to the belief that the pregnancy was ectopic. Laparotomy, which was followed by abortion, showed that the pregnancy, advanced to third month, was perfectly normal, and subsequent verbal examination eventually proved that the more or less hysterical patient had greatly exaggerated her sensations. One fact is worthy of note, namely, that the patient had previously submitted to electrical treatment which was so energetic as to cause a large eschar on the abdomen without killing the fœtus. The patient recovered.

51. This diagnostic mistake has probably been made in the majority of cases of tubal fœtal cyst extirpated before the fourth month. It is often more or less plainly evident in the recorded cases. See, for example, Tuttle: *loc. cit.* (7); Hanks: New York Obst. Soc., *Amer. Journ. of Obstet.*, Jan., 1890, p. 92; Bouilly: *Bull. Soc. de Chir.*, Dec. 4th, 1889.

52. Tarnier and Budin: *Traité de l'Art des Accouchements*, 1886, vol. ii., pp. 232, 239, 240, and 540.

53. Maas (*Beiträge zur Tubenschwangerschaft*, Inaug. Dissert., Berlin, 1887) cites a case in which death occurred in the course of an exploration.

54. E. Fränkel: *Breslauer ärztl. Zeitschr.*, 1882, No. 7.

55. Mundé (Pregnancy in the Rudimentary Horn, etc., *Amer. Journ. of Obst.*, Jan., 1890, p. 25) reports a case in which he performed laparotomy for a supposed tubal pregnancy, and again closed the abdomen when he had with great difficulty discovered his mistake; subsequent abortion; recovery. Similar errors of diagnosis have been committed, and recognized after laparotomy, by McDonald (*Obst. Transac.*, Edinburgh, 1884-85, p. 76) who thought he had to deal with a fibroid; Scifossowski, J. E. Janvrin, H. O. Marcy, Vander Veer (Concealed Pregnancy, in *Amer. Journ. Obst.*, November, 1889, vol. xxii., p. 1,145).

56. Meadows: *Obstet. Trans.*, 1873, vol. xiii., p. 271 and vol. xiv., p. 309. Scott has performed the operation during the false labor.

57. Brühl (*Archiv f. Gyn.*, 1887, Band xxx., Heft 1), in a case of this kind, performed laparotomy three years after the death of the fœtus, on account of symptoms of suppuration of the sac. He thereby demonstrated the impossibility of extracting it through the abdominal incision, and the feasibility of opening and evacuating it through the vagina—an operation which resulted in recovery, although the bladder was wounded.

58. Tarnier and Budin: *Traité de l'Art des Accouchements*, 1886, vol. ii., p. 554.

59. Himmelfarb, of Odessa (*Journal russe d'Obstétrique et de Gyn.*, 1884, No. 4, abst. in *Münch. med. Woch.*, 1888, No. 35) has collated 36 cases. 24 of which died by rupture of the sac, 3 terminated in the formation of lithopædia, and in 7 laparotomy was done after the death of the fœtus (only one of which was full term), with 6 successes and one death.

60. Ritgen, cited by Keller: *Des Grossesses Extra-utérines*, etc. Thèse de Paris, 1872.

61. R. Barnes: *Diseases of Women*, 1874, p. 373.

62. Janvrin: *Amer. Journ. of Obst.*, Nov., 1874, p. 432.

63. Keller: *Loc. cit.* (60), p. 54.

64. Simpson: *Edinburgh Med. Journ.*, 1864, vol. i., p. 865. Braxton Hicks: *Obst. Trans.*, 1866, vol. vii., p. 95. Freund: *Arch. f. Gyn.*, 1883, Bd. xxii., p. 113.

65. Joulin (Thèse d'Agrég., 1863, and *Traité Complet d'Accouch.*, 1866, p. 967) first proposed to kill the fœtus by injecting atropine or strychnine into the sac through a capillary puncture. Friedrich (Virchow's *Arch.*, 1864, Bd. xxix., p. 312) was the first to execute this proposed procedure. Kœberlé (cited by Keller, *loc. cit.* [60], p. 57) likewise employed this measure with success. Tarnier, in endeavoring thus to kill a six-months' fœtus, set up a peritonitis to which the patient succumbed (Fourrier: *Bull. Gén. de Thérap.*, 1874). Maygrier (*loc. cit.* [38]) collated six similar cases in 1886.

66. Gossmann (Münchener med. Woch., 1888, No. 50) reports a successful case, two injections having been given at an interval of two weeks. Winckel (Congress of German Gyn., Freiburg, 1889; *Centr. f. Gyn.*, 1889, No. 29) cured a patient by two injections given at an interval of one week; another patient, by a single injection. He knew of nine cases in which this measure was said to have succeeded. Veit (*ibid.*, No. 30) sanctions the procedure.

67. L. Meyer: *Hospitals Tidende*, Copenhagen, 1888, No. 30, and *Zur operat. Behandlung der Extrauterinschwang.* in *Zeitschr. f. Geb. und Gyn.*, Bd. xv., Heft 1, 1888. A case of death after the injection of morphine is reported by Duncan: *St. Barthol. Hosp. Rep.*, 1883, vol. xix., pp. 27-44.

68. Bachetti, of Pisa (*Gaz. med. Ital. feder. Toscana*, 1853, vol. iii., p. 137), at the instigation of Burci, was the first to employ electricity by electro-puncture. The patient recovered, but the diagnosis is doubtful.

69. Garrigues (*Trans. Amer. Gyn. Soc.*, Philadelphia, 1888, v., p. 184) reports eight cases of cure which seem incontestable to him. A very large number have since then been published in American journals. A. Brothers (*The Treatment of Extra-uterine Pregnancy by Electricity*, in *Amer. Journ. of Obstet.*, 1888, vol. xxi., p. 474) has collated 43 cases, mostly American, in which ectopic gestation was more or less positively diagnosed and the same treatment employed; among these, 2 deaths and 4 grave accidents occurred.

70. Before the Obstetrical and Gynecological Society of Moscow several cases of cure have been reported: one by Kalabine, one by Warneck, two by Netzwetky (abstr. in *Annales de Gyn.*, January, 1890).

71. G. M. Tuttle (Four Cases of Extra-uterine Pregnancy, in *Amer. Journ. of Obstet.*, January, 1890, vol. xxiii., p. 13) makes this remark with reference to the unreliability of the statistics presented in America in favor of electricity.

72. Janvrin: *Amer. Gyn. Soc.*, Sept., 1888 (abstr. in *Annales de Gynéc.*, Jan., 1889, p. 59). The patient died after three days' electrization.

73. Veit (*Zeitschr. f. Geb. und Gyn.*, 1885, Bd. xi., p. 384) was, it seems, the first operator who successfully practised early laparotomy (third month) for an extra-uterine pregnancy and extirpated the tubal fœtal sac. Since then, cases of this nature have become exceedingly numerous.

74. L. Tait: *Lancet*, Sept., 1888, p. 409.

75. Doléris: *Répert. Univ. d'Obst. et de Gyn.*, 1889, p. 409. Czempin: *Obstet. and Gyn. Soc. of Berlin*, Oct. 25th, 1889. *Centr. f. Gyn.*, 1889, p. 820.

76. Czempin: *Ibid.*, June 28th, 1889. *Centr. f. Gyn.*, 1889, No. 31. It was an intra-ligamentous pregnancy of four months, with general adhesions to the cæcum and the small intestine.

77. Veit: Verhandlungen der dritten deutschen Gesell. f. Gyn. in Freiburg, 1889. Arch. f. Gyn., Bd. xxxv., p. 512.

78. G. Thomas (Amer. Journ. of Obst., 1875): Pregnancy in the third month, serious hemorrhage due to injury of the placenta, septicæmic accidents, recovery. O'Hara (Amer. Journal of Obstet., 1878, p. 525): Pregnancy in the fourth month, hemorrhage, death of peritonitis on the third day.

79. Keller: Loc. cit. (60).

80. L. Tait: Brit. Med. Journ., 1884, i., p. 1,250; ii., p. 317; 1885, i., p. 778, and Lectures on Ectopic Pregnancy, Birmingham, 1888.

81. Schwarz (Verhandl. des zweiten Kongresses d. deutsch. Gesellsch. f. Gyn., 1889, p. 70) operated on a pulseless woman and found three quarts of blood in the peritoneal cavity; recovery. The accident occurred at the end of the second month. The first operation of this kind performed in Germany was by Frommel.

82. Litzmann: Arch. f. Gyn., 1890, Bd. xvi., p. 323. Werth: Beitr. zur Anat. und zur oper. Behandl. der Extrauterinschwang. Fraipont: Soc. Obst. et Gyn. de Bruxelles, October 20th, 1889 (abstract in Centr. f. Gynäk., 1889, No. 51). Harris: Amer. Journ. of Obstet., November, 1887, and Amer. Journ. of the Med. Sciences, August, 1888. Meyer: Zeitschr. f. Geb. und Gyn., Bd. xv., Heft 1.

83. Fränkel: Breslauer ärztl. Zeitschr., 1882, No. 7.

84. Maygrier: Terminaisons et Traitement de la Grossesse Extra-utérine. Thèse d'Agrég., Paris, 1886.

85. Werth: Loc. cit. (26), p. 142.

86. Normann: Norsk Magaz. f. Lægevidensk., 1880, Band x. Netzel: Hygiea, April, 1881.

87. Harris: Extra-uterine Pregnancy Treated by Cystectomy, etc. American Journ. Med. Sciences, August, September, 1888.

88. Lazarewicz, of Kharkoff: Wratsch, St. Petersburg, 1886, vii., 76-115 (abstr. in Répertoire Univ. d'Obstet. et de Gyn., July, 1886, p. 277). Total extirpation of the sac. The woman recovered, the child lived twenty-one days.

89. Breisky: Wien. med. Presse, 1887, No. 48. Operation in the eighth month of a tubal intra-ligamentous pregnancy. Complete extraction of the sac and placenta, rapid recovery of the mother. The child which was perfectly viable died three weeks later of phlebitis of the umbilical vein.

90. John Williams: Obst. Trans., London, 1887, p. 482. The sac was not extirpated but drained.

91. Eastman, of Indiana: Amer. Journ. of Obst., September, 1888, xxi., p. 929. An intra-ligamentous pregnancy of eight months, without rupture of the tube. Total extirpation of the sac, irrigation, drainage, recovery. The child was well formed and vigorous.

92. Olshausen: Gesellsch. f. Geb. und Gynäk. zu Berlin, November 9th, 1888. Centr. f. Gyn., 1888, No. 49, p. 811. Operation ten days before full term. Tubal pregnancy transformed into an abdominal pregnancy by rupture of the sac without hemorrhage six days previously. The child was free in the peritoneal cavity. Extirpation of the placenta and the remnants of the sac. Easy operation.

93. Braun von Fernwald: Obstet. and Gyn. Soc. of Vienna, March 26th, 1889. Centr. f. Gyn., 1889, No. 36. Abdominal pregnancy. The placenta was fixed in Douglas' pouch which was invested with a thick membrane, the only vestige of the sac, which also covered the posterior portion of the uterus and broad ligaments. Large vessels had to be tied; these extended from the ileac mesocolon to the placenta which was then detached. The hemorrhage necessitated elastic ligature of the uterus, hysterectomy, and tamponing of the peritoneum with iodoform gauze. Slow recovery of the mother. The child died twelve hours after operation of capillary bronchitis ascribed to inspiration of liquor amnii.



94. Treub: *Zeitschrift f. Geb. und Gynäk.*, 1888, xv., Heft 2. Ovarian or tubo-ovarian pregnancy operated three weeks before term. Partial resection of the sac which was intimately adherent to the abdominal wall, extraction of the placenta, tamponing of the peritoneum with iodoform gauze. Uninterrupted recovery. Child living and thriving.

95. Lawson Tait: *Amer. Journ. of Obstet.*, March, 1888.

96. Champneys: *Brit. Med. Journ.*, December 8d, 1887.

97. Joseph Price: Communication to Harris: *Amer. Journal Medical Sciences*, September, 1888, p. 264.

98. Hildebrandt: *Berliner klin. Woch.*, July 20th, 1885, p. 465.

99. G. Beisone: *Gazetta Medica di Torino*, 1881, xxxii., p. 553.

100. Trachet: *Arch. de Tocol.*, November, 1888.

101. Among the foremost partisans of the primary operation I may mention particularly Keller, Kiwisch, Schröder, Fränkel, and Hofmeier.

102. Pinard: *Dictionnaire Encycl. des Sciences Médic.*, art. Grossesse.

103. Kirkley: *Amer. Journ. of Obst.*, February, 1885, p. 160. Death four hours after operation.

104. The following are the statistics on which the partisans of complete non-intervention or secondary operations base their arguments; all of them antedate the brilliant successes obtained in the last three years by the primary operation, and I only give the titles of the papers. Parry found that among 188 published cases which were left to nature 99 women had succumbed, or a mortality of 52.6 per cent; but, according to Hutchinson (*Med. Times and Gazette*, 1860, pp. 56-77, 105, 132; *Lancet*, 1883, ii., p. 71), of 73 cases of retention of the dead fœtus which were not interfered with, only 18 women died, thus reducing the mortality to 24.7 per cent. It is mainly these figures which induce Tarnier and Budin to incline toward the expectant plan.

Maygrier collated 70 secondary operations (after the death of the fœtus, second half of pregnancy); he found 25 deaths, or a mortality of 35.7 per cent. His statistics include some very ancient cases which would hardly count nowadays.

Werth (129), in a paper published a few months later than the preceding, gives a smaller list confined to operations performed between 1880 and 1886 and carefully verified. In 53 collected cases (40 without extirpation of the sac, 11 with extirpation, 2 with fruitless attempts at extirpation) he found a mortality of 37.7 per cent.

105. Gastrotomies performed in similar cases cannot be compared with trans-peritoneal laparatomies done for the purpose of evacuating or extirpating a fœtal sac lying free in the abdomen. These are the only cases in which the ancient surgeons could have been successful. The earliest case is that of Primrose, in 1594; then comes that of F. Plater (1597) and, a century later, that of Calvo (1714). As to laparotomy, properly so-called, Levret declared it to be too dangerous on account of the hemorrhage; Baudelocque, being more intrepid, advocated it and even pointed out the necessity of leaving the placenta untouched, the elimination of which should be left to nature. But it was McKnight (*Mem. of the Med. Soc. of London*, 1795, vol. iv., p. 342) who first performed it for a dead fœtus, and Heim (*Rust. Mag. f. die ges. Heilkunde*, 1813, Bd. iii.) for a living fœtus.

106. The following are the cases in which a rudimentary horn of a gravid uterus has been removed: Kœberlé (1866), Salin (1880), Werth and Litzmann (1881), Sängner (1882), Wiener (1885). One death in the case of Werth and Litzmann. In but one of these cases, that of Sängner, was the diagnosis made, in the others an extra-uterine pregnancy was believed to exist. Sängner: *Centr. f. Gyn.*, 1883, p. 324. Wiener: *Arch. f. Gyn.*, xxvi., p. 234.

MacDonald (Obst. Trans., Edinburgh, 1884-85, p. 76) has since then performed a Porro hysterectomy for a pregnancy developed in a rudimentary horn; the macerated fœtus weighed five pounds; the diagnosis was fibroid tumor. The patient recovered.

107. Certain conditions may necessitate special treatment. Hofmeier (Grundriss der gyn. Oper., 1888, p. 343), in a case of inflammation of the sac which was full of pus and gas, together with intense peritonitis, was induced to remove the whole of the uterus which formed a part of the septic focus. Two other cases of hysterectomy necessitated by strong adhesions have been published; the pedicle was left externally; death (Waitz, cited by Werner, loc. cit., p. 159). Turner: New York Med. Journ., Aug., 1886, abstr. in Centr. f. Gyn., 1886, No. 49.

108. Pinard: Annales de Gyn., April, 1889.

109. Werth (129) claims that the mixture of tannin and salicylic acid (Freund) prolongs the elimination of the placenta. For this reason he prefers benzoate of sodium.

110. Negri (Annales de Obstetr., March, 1885) reports a case in which he again completely closed the abdomen after cleaning the sac without extracting the placenta which could not be found. The patient made an uninterrupted recovery. Braithwaite (Obstetr. Trans., xxviii., p. 33, 1886) left the placenta in place because it adhered largely to the fundus uteri and neighboring structures; drainage; recovery without expulsion of the after-birth. These facts are curious and show the tolerance and absorptive power of these parts, but they should not form the basis for modifying our operative technique.

111. Martin: Berl. klin. Woch., December 19th, 1881, p. 217. To ensure hæmostasis during the extraction of the placenta, he also recommends to perforate its base in several directions with strong needles and to tie each segment separately before removal; this procedure is applicable only where the placenta is not inserted on the viscera.

112. It has been observed to persist for three years. Rousseau: Union méd. du Nord-Est, September, 1877.

113. Litzmann: Arch. f. Gyn., 1882, xix., Heft 1, p. 96.

114. Werth: Verhandl. der Versamml. der deutsch. Gesell. f. Gyn. in Freiburg, 1889. Arch. f. Gyn., xxv., p. 513.

115. Hofmeier, cited by Falk: Tubo-Ovarial Schwangerschaft, Inaug. Dissert., Berlin, 1887.

116. Kusnetzky, Sutugin, Muratow, Sajaisky, Kadjan, Slavjansky, cited by the latter: Obst. and Gyn. Soc. of St. Petersburg, February 23d, 1889, abstr. in Centr. f. Gyn., 1889, p. 834. The cases of Kusnetzky and Sutugin are also mentioned in connection with Lazarewicz's case by Massalitinoff: Répert. univ. d' Obst. et de Gyn., 1886, pp. 277-78.

117. Quénu: Bull. de la Soc. de Chir., April 10th, 1889.

118. Wiedow: Verhandl. des dritten Kongresses der deutschen Ges. f. Gyn., Freiburg, 1889. Centr. f. Gyn., 1889, No. 29, p. 502.

119. Olshausen: Verhandl. des dritten Kongr., etc. Arch. f. Gyn., xxv., Heft 8, p. 515.

120. Baudelocque: L'Art des Accouchements, vol. ii., p. 483.

121. The first elytrotomy operation was performed in America by John King (Medical Repository, New York, 1813, p. 338, indication given by Parry, loc. cit., p. 258) for a living child at term which was saved together with the mother. This case is doubtful. Caignon (Lancette Française, 1889, p. 155) publishes the case of a fœtus developed in the pavilion of the left tube; "peculiar" operation (elytrotomy). The six-and-a-half-months-old fœtus was extracted alive. Two years previously, Norman (Med.-Chir. Trans., London, 1827, vol. xiii., p. 348) published a case of elytrotomy for a dead fœtus.

122. The only incontestable case of elytrotomy with extraction of a viable child is that of Mathieson (Obst. Trans., 1885, vol. xxvi., p. 132), communicated by MacCallum.

123. Pinard : Documents pour servir à l'Histoire de la Grossesse Extra-utérine. *Annales de Gyn.*, April, 1889, vol. xxxi., p. 246.

124. One may be exceptionally forced to use the forceps to extract a very firmly engaged head. Olshausen : *Verhandl. der deutsch. Gesell. f. Gyn. in Freiburg*, 1889. *Arch. f. Gyn.*, Bd. xxxv., Heft 3, p. 516.

125. Dorff (Soc. Belge de Gyn. et d'Obst., October 20th, 1889, abstr. in *Annales de Gyn.*, January, 1890, p. 60) saw one of Kaltenbach's patients succumb on the ninth day, in consequence of the difficulties of vaginal antisepsis. Barzony (*Cent. f. Gyn.*, 1889, No. 22) likewise had a fatal case. Pinard (*loc. cit.*) has reported one good success.

126. Pinard and Varnier : *Annales de Gyn.*, December, 1885, and January, 1889.

127. F. Winkel : Ueber den Durchbruch extrauteriner Fruchtsäcke in die Blase. *Sammlung klin. Vortr.*, Neue Folge, 1890, No. 3.

128. P. Müller: *Arch. f. Gyn.*, 1887, Bd. xxx., pp. 78-81.

129. Werth: *Beiträge zur Anat. der Extrauterinschw.*, 1877, p. 126, case v.

130. Littlewood : *Lancet*, April 3d, 1866, p. 637.

131. *Amer. Journ. of Obstet.*, Nov., 1891.

## CHAPTER XIII.

### DISEASES OF THE VAGINA.

#### VAGINITIS.

**Physiology.**—The mucous membrane of the vagina is in immediate contact with the air, is covered by a surface markedly analogous to the external integument, and its stratified pavement epithelium. It is distinguished from the skin by the absence of the impermeable cuticle. The constant exfoliation of the cells of the epithelium and the incessant renewal of its exposed surface afford a protection against the action of external irritants, and it is difficult to understand exactly how the mucosa resists the action of the morbid germs which multiply in the vaginal canal. The various theories in regard to the comparative receptivity of the vagina to infection are evidently applicable to this case. The vagina is the normal habitat of indifferent microbes. Several of these are pathogenic in character, but rendered inoffensive through at least one of the following causes:—These morbid germs gain entrance in a number of ways, through the simple entrance of air, coitus, injections, etc. In the vagina, however, for these germs to multiply or to exhibit their pathogenicity, they require a medium favorable for their culture. Irritation, as conceived by the older authors, a sufficient cause. Burning, cauterization, and the action of caustics will cause but a superficial ulcer without surrounding inflammation, if injections are employed which prevent the accumulation of secretions, or if some lesion, or the presence of a foreign body otherwise necessary, will develop an intense vaginitis if with the irritation we have the conditions which favor the development of microbes. These considerations indicate the pathogenesis of vaginitis and explain the predisposing influences of mercurial administration, as these favor the stagnation and decomposition of secretions.

Corrected miction is of supreme importance in the etiology of vaginitis, on account of the persistent character of the inflammatio

The rôle of the gonococcus was long undisputed, the facts proving its preponderating agency appearing to be easily demonstrated. Most numerous in the acute stage, rarer in the chronic forms, they multiply or diminish in number according as the disease is active or latent. They are found in gonorrhœal discharges from the urethra, the glands of Bartholini, the rectum, in gonorrhœal salpingitis, and in purulent ophthalmia. They have even been discovered in the blood and in the articular synovial fluid of patients suffering from gonorrhœal rheumatism.

Succeeding to this period of certainty has come a time of doubt and criticism. The specific value of the gonococcus has been denied on account of its extreme resemblance to the non-pathogenic diplococci. These microbes or pseudo-gonococci, so to speak, are found in intestinal, pulmonary, and buccal ulcerations, according to Eklund; according to Amicis, in simple experimental urethritis; and according to Steinberg, in urine, which he considers their normal habitat (*Micrococcus ureæ*). Is, then, the gonococcus but an indifferent saprophyte capable of taking on pathogenic characters under peculiar conditions; or is it a distinct species, having definite pathogenic properties and susceptible of attenuation and of preserving in a latent state the noxious properties to which it reverts in a favorable medium? This is the hypothesis which appears most probable; but, on the other hand, direct experiment by means of cultures and inoculations have not given a decisive result. Sometimes they produce gonorrhœa, but more often not.<sup>8</sup> Besides the presence of the microbe itself, there are other necessary factors which can be inferred but have not yet been demonstrated.

The pathogenic microbes of suppuration and putrefaction also cause vaginitis if favorable circumstances are present; that is to say, if they gain access to the genital canal in sufficient numbers, and if they find there in retained secretions a suitable medium for growth. These germs may be introduced from without. A gaping vulva enfeebled by rupture of the perineum favors their development. An opposite condition, the presence of a hymen at the introitus may have an analogous effect by a different mechanism, namely, the retention of secretions and of the menstrual discharge in the retro-hymeneal cul-de-sac. This is the predisposing cause of non-specific vaginitis in little girls and virgins; to it may be added masturbation, which causes direct inoculation. The various kinds of vulvar inflammation due to the erythemata and the exanthemata may also serve as the determin-



ing cause. Oxyurides, transported from the rectum, are often intermediary agents. Infection may be also by means of fistulæ communicating with the bladder or rectum. This is, however, exceptional. A frequent and often unrecognized medium is some pathological secretion from the uterus. The vaginal leucorrhœa which complicates metritis has no other known origin, as it disappears as a rule after curetting or efficacious medicinal applications. Local irritation and hyperæmia are not sufficient to produce vaginitis. They but permit the more rapid development of the original germ or of one introduced from without. This is the explanation of the influence of masturbation with or without the introduction of a foreign body, of the prolonged retention of a pessary with absence of care in regard to cleanliness, and of stasis due to disease of the heart or liver or to the presence of abdominal tumors or pregnancy. Bumm has made the curious statement that the latter condition will provoke an excessive development of gonococci even in cases where the date of infection has been very remote. The congestion of the genital organs at the period of the menopause, perhaps, determines the vaginitis of this period. To these agencies may be added: exposure to cold, excessive coitus, genital excitation, the use of the sewing-machine, horseback-riding, etc.

From a clinical point of view we distinguish a certain number of types:

1. The gonorrhœal vaginitis of adults, which is the most common form, and which is found also in little girls and virgins, in which case its nature is often unrecognized.<sup>9</sup>

2. The gonorrhœal vaginitis of little girls and virgins, which may be the result of gonorrhœal infection of unknown origin. In regard to this affection it may be said that ordinarily the vagina has been previously made receptive by an exanthem, such as measles or scarlet fever, which has enfeebled the whole system and caused a desquamation of the epithelium.<sup>10</sup> But there exists also a non-specific vaginitis due to the development of a simple saprophyte in feeble children or to a neglect of the laws of hygiene. I have indicated the rôle of the oxyurides, also that of narrowness of the hymeneal orifice, the predisposing influence of which can be compared to that of congenital phimosis in the production of balanitis in the male.

3. The vaginitis of pregnant women. This is sometimes due to an old gonorrhœa, but may be also be of non-specific origin, and still may cause marked symptoms, vegetations, discharges, etc. It is with-

inflammatory proliferating tissue, but this has yet to be demonstrated. Chiari holds that the gas is developed within the enlarged lymphatic capillaries, which are filled with swollen epithelial cells. The vesicles may rupture and form small temporary ulcerations, or they may desquamate in the form of scales.

*Symptoms.*—Where the vaginitis is the result of gonorrhœal infection or direct violence, local pain marks its invasion. Leucorrhœa is present, at first serous, then of a greenish-white color, puriform or frankly purulent in character. The discharge may be considerable in quantity, and give rise to a most annoying vulvar pruritus with subsequent enfeeblement of the general health. After the acute stage, the discharge becomes less, until finally the affection can be detected only by careful examination of the culs-de-sac, which form a kind of natural retreat where the remains of the old inflammation may for a long time linger. This fact has given rise to the designation, gonorrhœa of the culs-de-sac (Alph. Guérin, Martineau). The glands in the neighborhood of the meatus also remain for a long time infected. Gonorrhœal infection of the vulva and its glands is not alone enough to determine engorgement of the inguinal glands.<sup>16</sup>

In examination, Cusco's speculum is to be preferred. Digital examination reveals the condition of the mucous membrane—whether rugous or glandular; in the acute stage it is hot and painful.

Urethritis always complicates gonorrhœal vaginitis. To discover this condition, examine the woman shortly after the passage of urine. Follow the urethra with the finger from behind forward, so as to bring to the meatus the drop of pus which it contains.

The general health is often affected by an intense leucorrhœa; it produces in particular distressing gastric derangements and a febrile condition which may be either acute or subacute, due to salpingitis, with serous peri-salpingitis, the affection described by Nöggerath as recurrent parametritis.

Senile vaginitis often provokes no other symptom than a leucorrhœa, serous or tinged with blood (Schröder). Chronic vaginitis of this variety tends to destroy the tonicity of the vaginal wall and favor prolapse.

The symptoms of the emphysematous vaginitis of pregnancy may also be limited to the production of a discharge.

Vegetations, either benign or papillomatous, may be found on the vaginal mucous membrane which is irritated by prolonged contact with a muco-purulent secretion; they are frequent in gonorrhœal

vaginitis and are observed also in the non-specific vaginitis of pregnancy.

The discharge of pieces of the mucous membrane after astringent injections or simply under the influence of a very active inflammation has been called exfoliative vaginitis. This is a very rare phenomenon, and one which is not to be confused with the expulsion of an intra-uterine or dysmenorrhœal membrane, the microscope here showing large pavement epithelial cells.

*Diagnosis.*—The great difficulty in diagnosis is the differentiation of gonorrhœal from non-specific vaginitis. The absence of the gonococcus is not sufficient, and counter-evidence for it may be lost or become unrecognizable in old gonorrhœal affections, as I have already indicated. An accompanying urethritis is proof of the gonorrhœal character of the disease. It is in the urethra, then, that we should look for the characteristic microbes. The course of the disease and the history of the patient will furnish important evidence. If, further, the woman can be confronted with the supposed author of the infection, as is often possible, the existence of even a very old or latent gonorrhœa in the man will amount to a demonstration. Gonorrhœal ophthalmia in one or several of her children will have the same diagnostic value. Pregnancy being excluded, the presence of vegetations is strong presumptive evidence. Coexisting inflammation of the glands of Bartholini is also a pretty certain index of gonorrhœal infection.

In little girls, especially in the case of a medico-legal examination, we should be careful not to pronounce too hastily upon the infectious nature of the affection, as the extension of a vulvitis due to a lack of cleanliness may involve the vagina, especially in a child of a lymphatic temperament; here too coincident urethritis has great diagnostic value.

The vaginitis of a pregnant woman may present conditions for analogous mistakes. It should not be forgotten that it is sufficient to account for vegetations. We should not confuse an inflammatory secretion with the fetid leucorrhœa of cancer or the discharge which succeeds retention of the membranes after abortion.

*Prognosis.*—Gonorrhœal vaginitis is a serious affection, on account of its possible extension to the cervix and subsequently to the uterus and tubes.<sup>17</sup> It is besides not very amenable to treatment, and tends to return under the influence of depressing agencies such as excessive coitus, chilling during menstruation, excessive fatigue, and the puer-

greatly resembles an old gonorrhoea.

Gonorrhoea is in the female

in the male; this is easy to understand

with that of a chronic gonorrhoea

or, again, the pro-

suppurate, with that of an

a serious affection. More

ascending lesions are bilateral

by chronic salpingitis

in the gonorrhoea of the female

infection of the female

periperal state, regain all its

infection, produce a

give rise to the gravest com-

energetic treatment will

in regard to the incur-

if the patient is energetic

in the girls is, as in the adult, d-

in the tubes, and the peritoneum

in virgins, where it could

infected material, and not by

upon a case of this kind. A

Welander concerns a little

in a young girl. These c-

pelvic peritonitis followi-

result of gonorrhoeal infec-

are less serious and yie-

endeavor to discover what

inflammation; whether a pes-

in a large number of cases va-

metritis upon which it

of the cervical muc-

of treatment for certain

gonorrhoeal cervical infecti-

and vulvovaginitis are best

in boric acid or

nitrate of silver in solution

Foreign authors have described, under the title of croupous or diphtheritic vaginitis, the production of a false membrane due to superficial sloughing of the mucous membrane. This has, however, nothing in common with what we in France designate by the word diphtheria; it is, on the contrary, but a gangrene of the vagina, less correctly called gangrenous vaginitis, and is encountered in cases of intense septic infection of the vagina, in cases of cancer of the uterus and sloughing fibromata, or where pessaries have been indefinitely retained in the vagina without care in regard to cleanliness. It has been observed also in an intense gonorrhœa, in the puerperal state, in the course of acute infectious illnesses such as measles, small-pox, typhus fever. It is not a distinct morbid condition, but a septic accident engrafted upon an inflammatory vaginal lesion. It furnishes no special indications for treatment except the prevention of the adhesions and contractions which follow exfoliation of the slough. For this purpose antiseptic tampons should be kept in the vagina, so as to separate the surfaces.

Dissecting phlegmonous vaginitis<sup>20</sup> or suppurative inflammation of the cellular tissue of the vagina is a specially located rare variety of pelvic abscess; it has been observed in the course of grave febrile conditions. Its treatment consists in giving exit to the pus as soon as it can be localized.

#### BIBLIOGRAPHY AND NOTES.

1. It is the same with the action of the pneumococcus in pneumonia, whose decisive part has been demonstrated by Fränkel, Friedlander, and Talamon. However, Netter has discovered that this parasite is almost normally present in the saliva, nasal mucus, etc., in persons who have never been ill of pneumonia. When some traumatism or chill places such a subject in a morbid receptive state, the pneumococcus migrates and forms colonies in the lungs within a few hours. F. Foveau : *De la Vaginite et de son Traitement*. Thèse de Paris, 1888, p. 21.

2. Neisser : *Ueber eine Gonorrh. eigen. Mikrooccusform*. *Cent. f. med. Wissensch.*, 1879, No. 28. As Neisser's precursors who suspected but failed to demonstrate the existence of parasites in blennorrhagic pus, we may cite : Donné (1844), Jousseume (1862), Hallier (1872), Salisbury (1873), Bouchard (1878). On this subject compare Du Castel : *Blennorrhagie aigue*, in *l'Union Médicale*, August 21st, 1888, p. 241.

3. Stekhoven : *Der Neisser'sche Gonococcus*. *Deutsche med. Wochenschr.*, 1888, No. 33. He claims to have demonstrated the presence of micro-organisms in the interior of leucocytes, in many conditions which had nothing in common with blennorrhagia.

4. Bumm (*Archiv f. Gyn.*, 1884, xxiii., p. 327 and *Der Mikroorganismus der gonorrhöischen Schleimhauterkrankungen*, Wiesbaden, 1885) gives the following procedure for their discovery ; it is very expeditious and requires no more than



three minutes. The secretion is spread in a thin layer on a slide, dried over a flame, placed for one-half to one minute in a concentrated aqueous solution of fuchsin, drained, again dried over a flame, and at once examined under a homogeneous immersion objective.

5. Eraud (*Lion Médical*, July 22d, 1888, and *Province Médic.*, November 9th, 1888) has made some investigations which confirm this assertion. He examined the urethral, vaginal, and uterine secretions of two hundred blennorrhagic women. The gonococcus was very rarely found in the vagina, but abundantly in the cervix.

6. Steinschneider: *Berliner klin. Wochenschr.*, 1887, No. 17. The following is the result of his examination of 57 public prostitutes: 1. In all cases of blennorrhagia the urethra is the organ which is most frequently affected (47 per cent); next stands the cervical mucosa, then the uterine mucosa and Bartholin's glands. 2. In all cases of recent vaginal gonorrhœa urethritis coexists, and in this latter gonococci are always found, no matter how scanty the urethral secretion. 3. Long after the gonococci have disappeared from the urethra they are still discoverable in the cervix or the corpus uteri, even though they do not manifest their presence by any morbid symptom. 4. The mucosa of the vulva and vagina is unfavorable to the colonization of the gonococci. Their existence in the vaginal secretions is due to a migration from neighboring parts. This immunity is probably dependent upon the thick investment of pavement epithelium, the acid secretion, and the presence of numerous living germs normally domiciled in the vagina, which overcome the gonococcus.

7. Fabry: *Deutsche med. Wochenschr.*, 1888, No. 43.

8. Neisser, Leistikow, Krause, Löffler, Bouchard, Kreise, Burner, and Crivelli never succeeded in producing blennorrhagia by the inoculation of pure liquid cultures. Crivelli: *Nature et Traitement de la Blennorrhagie*. Thèse de Paris, 1886. On the other hand, Boskai, Filkenstein, C. Paul, and Bockhardt effected urethritis by such inoculation, and the last-named author even excited cystitis and multiple abscesses of the kidneys, in a moribund general paralytic. Du Castel, loc. cit. (2). H. Poney (*Recherches sur les Microbes du Pus Blennorrhagique*; Thèse de Paris, 1888) obtained only one positive result out of six inoculations.

9. Ollivier (*Note sur la Contagion de la Vulvo-Vaginite des Petites Filles*; *Bull. de l'Acad. de Méd.*, 1888, No. 13) observed an epidemic in the Hôpital de l'Enfant Jésus, which ceased under antiseptic precautions directed against the contagion. It is very probable that he had to deal with blennorrhagic infection. V. Dusch (*Ueber die infectiöse Kolpitis kleiner Mädchen*; *Deutsche med. Wochenschr.*, 1888, No. 41) observed numerous cases in the Heidelberg Hospital; in half of these cases he was able to demonstrate, by careful inquiry, that the contagion could be traced to the parents, the brothers, or the sisters; the "house epidemics" have no other cause. F. Späth (*Münchener med. Wochenschrift*, May 28th, 1889) found Neisser's gonococcus in 14 out of 21 cases of vaginitis in little girls. In none of the other 7 cases was urethritis present. He was able to satisfy himself that the contagion had been effected through the linen, clothing, etc., in families or hospitals. Pott, of Halle (*Gynæcol. Congress at Halle, in Centr. f. Gyn.*, 1888, No. 26) observed in the last twelve years 86 cases of vulvo-vaginitis among 8,487 little girls he had examined, namely: under 5 years, 56 cases; from 5 to 10 years, 23 cases; from 10 to 15 years, 7 cases. This affection was blennorrhagic, for an examination made by Cseri and Israel demonstrated the gonococcus. He does not believe in the frequency of the inoculation by rape, but rather in the contamination by means of the bed-sheets, when parents and older brothers sleep with the children; this inoculation is effected as easily in little boys as in little girls. Prochownik (*ibid.*) found the gonococcus 17 times in 21 cases of blennorrhagia of little girls.

10. Dusch (loc. cit. [9]) expressly notes that among little girls those most ex-

posed to infection have been affected with scarlatina. F. Späth (loc. cit. [9]) makes a similar remark, which proves, therefore, that the affection is blennorrhagic, by the presence of the gonococcus in the concomitant urethritis.

11. C. Ruge: *Zeitschr. f. Geb. und Gyn.*, 1879, Bd. iii., p. 132.

12. Eppinger: *Zeitschr. f. Heilkunde*, Bd. iii., p. 177.

13. Hildebrandt: *Monatschr. f. Geb.*, Bd. xxii., p. 128.

14. P. Reclus: *Cancroïde développé sur des Plaques de Leucoplasie Vaginale. Gazette Hebdomadaire de Méd.*, July 1st, 1887. Gabriel Bex: *Leucoplasie et Cancroïde de la Muqueuse Vulvo-Vaginale. Thèse de Paris*, 1887. Of the six cases reported in this thesis, the first and second are simple cancrioids of the vulva; the third, fourth, and fifth are instances of cancrioids coexisting with patches of vaginitis; the sixth is a typical case of senile vaginitis in a diabetic. All the women were beyond the menopause.

15. About vaginitis during pregnancy in general, and this form in particular, consult Winckel: *Arch. f. Gyn.*, Bd. ii., p. 406. Schröder: *Deutsches Arch. f. klin. Med.*, 1874, p. 518. Schmolling: *Dissert. Inaug.*, Berlin, 1875. Naecke: *Arch. f. Gyn.*, Bd. ix., p. 461. Chenevière: *Ibid.*, Bd. xi., p. 351. Zweifel: *Ibid.*, Bd. xii., p. 39. C. Ruge: *Zeitschr. f. Geb. und Gyn.*, Bd. ii., p. 29. Eppinger: *Zeitschr. f. Heilk.* Hueckel: *Virchow's Archiv*, Bd. xciii., Heft 2. Chiari: *Prager Zeitschr. f. Heilk.*, Bd. vi., p. 81.

16. Sänger: *De la Blennorrhagie chez la Femme*, translated by Labusquière, in *Annales de Gyn.*, Feb., 1890, p. 139.

17. Fournier: Article *Blennorrhagie* in *Dictionnaire de Méd. et de Chirurg. de Jaccoud*.

18. F. Nöggerath: *Ueber latente und chronische Gonorrhoe beim weiblichen Geschlecht. Deutsche med. Wochens.*, 1887, No. 49. Schwarz: *Die gonorrhoeische Infection beim Weibe. Sammlung klin. Vorträge*, 1886, No. 279.

19. Fritsch: *Centr. f. Gyn.*, 1887, No. 30.

20. Marconnet: *Virchow's Archiv*, Bd. xxxiv., p. 1. Minkiewitsch: *Ibid.*, Bd. xli., p. 347. Bizzozero: *Gaz. delle Clin.*, Turin, 1875. Tchernitschew: *Centr. f. Gyn.*, 1881, p. 114.

## CHAPTER XIV.

### TUMORS OF THE VAGINA.—CYSTS, FIBROUS TUMORS, POLYPI, PRIMARY CANCER.

CYSTS.—*Definition.*—Two very different affections are often described under the same name: 1st, a chronic stationary disease presenting vesicles of about the size of a millet-seed, generally distributed over the vaginal mucous membrane, interesting from an anatomical point of view, but without surgical importance; 2d, a well-defined cyst of the vaginal wall, a condition which occasions serious difficulty and which calls for active interference. These cysts are well defined, usually unilocular and of a size varying between that of a small nut and an egg, tending to increase in volume if not surgically treated. The two affections, essentially distinct in pathological anatomy, course, symptoms, and therapeutic indications, have sometimes been confounded. In reality the first is but the variety of chronic vaginitis called cystic colpo-hyperplasia by Winckel.<sup>1</sup> I have already described it under the name of emphysematous vaginitis<sup>2</sup> in the paragraph devoted to the vaginitis of pregnancy. The contents of the vesicles or lacunæ are either fluid or gaseous, containing trimethylamin. In the study of cysts of the vagina proper, I omit this cystic pachy-vaginitis, as the origin is obscure, the symptomatology presents nothing of interest, and therapeutically it may be considered with chronic vaginitis.

*Pathogenesis.*—The most diverse theories have been advanced to account for cysts of the vagina. Huguier,<sup>3</sup> in a *mémoire* which was for a long time considered a classic, assigned to them a glandular origin, classifying them as superficial and deep, according to their situation in the two species of glands which he thought existed in the vaginal wall. Now, these glands do not exist, but they may be simulated by crypts or lacunæ which, by obliteration of their orifices, may play the same pathological rôle. Virchow,<sup>4</sup> Guérin,<sup>5</sup> and Preuschen<sup>6</sup> accepted the theory of glandular and pseudo-glandular cysts; Poupinel<sup>7</sup> admits its probability in a certain number of cases. Other

authorities, among whom are Eustache,<sup>7</sup> Tillaux,<sup>8</sup> and his pupil Thallinger,<sup>10</sup> are disposed to consider them as hygromata or accidental serous sacs. According to Courty, they are of frequent occurrence in prostitutes.

This hypothesis is analogous to that of W. Dorn<sup>11</sup> for certain cysts observed in women who have borne children, as he believes these represent a traumatic serous effusion, similar in character to the traumatic serous cysts in other regions described by Morel-Lavalle.

The theory which best accords with the established facts is that advanced by Veit.<sup>12</sup> This finds the origin of vaginal cysts in the remains of the Wolffian canal in species of animals where it is very prominent, called the canal of Gärtner. Certain cysts of the vagina have been attributed to the non-union of the ducts of Müller and to the existence of a lateral vaginal cavity closed at the base and due to an aborted bifidity. Such cavities are, however, allied to hæmato-colpos or pyo-colpos and erroneously, I believe, described as cysts. I shall return to them in connection with the question of diagnosis.

Can we have a large cyst as a result of lymphatic ectasia, as is perhaps the case in the gaseous lacunæ of pachyvaginitis? This theory, advanced by Klebs,<sup>13</sup> has been accepted for certain cases by a number of authors.

On reviewing the theories which have been advanced for so complex a clinical group as the cysts of the vagina, we shall see that none of them corresponds to any well-defined anatomical type. One only can be logically accepted. This is that of Wolffian origin, shown in the most pronounced cases by several cysts disposed in a row, or having an upward prolongation in the direction of the broad ligament. All the others are hypothetical in character and based only on remote analogies. I believe that all vaginal cysts larger than a walnut are of embryonal origin. It has been remarked that they occur singly or are few in number, and then disposed in a vertical series, as though resulting from the moniliform dilatation of a straight tube.

Where we have a large number of small cysts covering the whole or a limited part of the vaginal mucous membrane, whether irregularly distributed or disposed in groups, I consider them of pseudo-glandular formation by the obliteration of the openings of crypts or lacunæ, in the bottom of which epithelium accumulates, to give place later to a fluid exudation. It is easy to differentiate the two anatomical types.

Without absolutely denying other methods of origin, I believe

them to be excessively rare. I must not omit to mention that Porak<sup>14</sup> reports a case of hydatid cyst of the vagina.

*Etiology.*—Vaginal cysts are found at every age, and in virgins as well as in women who have borne children. We think the agency of excessive coitus as suggested by Courty to be very doubtful. Labor may have a certain determining influence, not in consequence of traumatism of the vagina, but by the over-nutritive activity of the whole generative tract caused by pregnancy, which has its proportional influence upon the abnormally persisting embryonal remains as well as upon the epithelium covering the folds and crypts of the vaginal mucous membrane.

*Pathological Anatomy.*—Cysts of the vagina are most frequently single. Several cysts were present in only 28 of the 122 cases collected



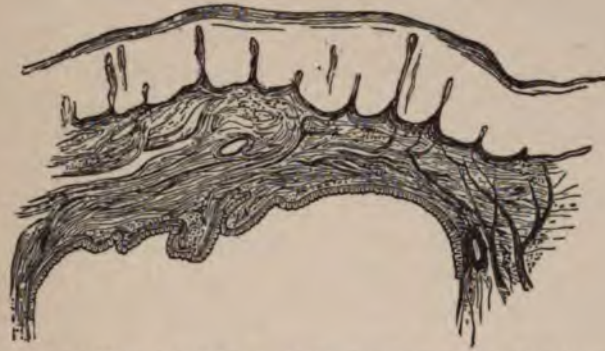

FIG. 70.—SECTION OF THE WALL OF A CYST OF THE VAGINA (SCHROEDER). The external surface shows the pavement epithelium of the vagina; the internal, the cylindrical epithelium of the cyst.

by Poupinel,<sup>15</sup> or 22%. The number very rarely exceeds three or four. Poupinel has reported one case in which fifteen were agglomerated into a single tumor, but he reasonably ascribes this to a pseudo-glandular formation. The cysts which develop from the Wolffian body are single, as a rule, rarely multiple, and then disposed one after the other in a row (Johnston).<sup>16</sup> Their size varies between that of a pea and a turkey's egg. Veit has seen one the size of the foetal head. The most frequent location is the upper portion of the anterior or posterior vaginal wall. In one case, that of Bastelberger,<sup>17</sup> the hymen formed part of the wall of the cyst. Sometimes the cavity has a prolongation superiorly. In the case of Watts,<sup>18</sup> so frequently quoted, the sound when introduced into the cyst through an incision passed in the direction of the broad ligament. Boursier<sup>19</sup> has seen a case in which a solid pedicle was plainly to be demonstrated, deeply located



2

3

4

5

6

7

8

9

10

11

12

13

14

15

16

17

18

19

20

21

22

23

24

25

26

27

28

29

30

31

32

33

34

35

36

37

38

39

40

41

42

43

44

Partial excision is preferable where the cyst is located in the upper third of the vagina, toward the posterior wall. The tumor is to be seized with a tenaculum, opened by the scissors, and a portion of the wall with the mucous membrane covering it excised. Schröder recommends suturing the lips of the opening to the vaginal mucous membrane in order to make the opening permanent. This precaution seems to me unnecessary. It is quite sufficient to tampon the interior of the cyst with iodoform gauze; the part of the wall which has not been removed subsequently exfoliates spontaneously.

**FIBROUS TUMORS AND POLYPI.**—*Pathological Anatomy.*—Fibrous tumors of the vagina may originate in the uterus, and by their gradual descent open out the recto-vaginal septum. Some tumors, however, have their origin in the vagina itself.

The structure<sup>34</sup> of these tumors is similar to that of uterine fibroids; they are composed of a mixture of connective tissue and unstriated muscular fibres. Paget<sup>35</sup> has described the only example on record of a tumor composed exclusively of fibrous tissue.

The most common location for fibrous tumors of the vagina is the superior portion of the anterior wall. They are often very adherent to the urethra<sup>36</sup> and descend to the vulva.<sup>37</sup> They are usually of small volume; one has, however, been reported which weighed over two pounds.<sup>38</sup> They may be pediculated and have a polypoid form, or may exhibit softening or œdema, as is the case with the fibrous tumors of the uterus, or may slough superficially and present ulcerations.

*Etiology.*—These tumors are most frequently found in middle age, although instances have been known in young children (Trätze, Wilson, A. Martin).<sup>39</sup>

*Symptoms.*—These depend altogether upon the size of the tumor. If very small, it is unnoticed or simply occasions leucorrhœa. If larger, hemorrhages<sup>40</sup> may be present, and the symptoms of compression, especially of the bladder. One case has been reported in which a fibrous tumor of the vagina was the cause of dystocia.

*Diagnosis.*—This is complicated by changes in the tumor, such as œdema and ulceration, which may cause it to resemble a cancer. A study of its relations enables one to differentiate a polypus of the vagina from a polypus of the uterus, a prolapsus, or an inversion.

*Treatment.*—This consists in the enucleation of sessile tumors, and section of the pedicle in a polypus. The procedure has been described in the chapter on the Treatment of Fibroid Tumors of the Uterus.

prolapsed ovaries, cystic or non-cystic, inflammatory conditions of the tubes, and the collections of peri-salpingitis. Careful examination, under anæsthesia if necessary, will eliminate doubt in regard to these conditions.

A collection in an accessory vaginal cavity is sometimes regarded as a vaginal cyst. The cavity is due to bifidity of the organ, the result of incomplete fusion of Müller's ducts. When this bifidity, as is usually the case, extends to the vulva, there are two vaginæ, one of which is more or less atrophied, but in exceptional cases the second vagina terminates in a cul-de-sac, into which opens a second os uteri, due to coexisting bifidity of the uterus. The condition may be unsuspected until puberty, when the cavity, becoming filled with menstrual blood, gives rise to a lateral hæmato-colpos or, if the cavity suppurates, a lateral pyocolpos. As the bifidity of the cervix is rarely evident, there will be often no indication of the particular character of the vaginal collection, which is therefore mistaken for a cyst until it has been opened, when the discovery of a second os uteri clears the diagnosis. I observed a case of this kind in which the pseudo-cyst had suppurated and given rise to a fistula.<sup>31</sup>

Hydatid pelvic cysts<sup>32</sup> may project either through the vesico-vaginal septum or the recto-vaginal septum, and simulate vaginal cysts.

*Treatment.*—We can here apply any of the different operations which have been described for other submucous cysts, as, for example, in ranula. Simple puncture or incision alone is insufficient. Puncture followed by a caustic injection may provoke an extensive inflammation, which may be propagated to the bladder or the peritoneum; there may also be unlooked-for extensions or prolongations of the cystic cavity. The surgeon has to choose between complete and partial extirpation. The first may be preferable if the tumor can be easily reached, as, for instance, if it be located near the vulva. Yet, even so, its dissection is difficult on account of close adhesions with the deeper tissues, and of the neighborhood of the urethra and bladder. It may even become impossible if the cyst ruptures during the operation. To avoid these difficulties, in one case I advantageously resorted to the process for the removal of certain cystic tumors<sup>33</sup> which I described some time ago. After opening the tumor, I filled the cavity with white spermaceti wax, subsequently solidifying it by an application of ice. I then very easily dissected out the tumor. The wound is immediately united by a continuous catgut suture in layers.

Partial excision is preferable where the cyst is located in the upper third of the vagina, toward the posterior wall. The tumor is to be seized with a tenaculum, opened by the scissors, and a portion of the wall with the mucous membrane covering it excised. Schröder recommends suturing the lips of the opening to the vaginal mucous membrane in order to make the opening permanent. This precaution seems to me unnecessary. It is quite sufficient to tampon the interior of the cyst with iodoform gauze: the part of the wall which has not been removed subsequently exfoliates spontaneously.

**FIBROUS TUMORS AND POLYPI.**—*Pathological Anatomy.*—Fibrous tumors of the vagina may originate in the uterus, and by their gradual descent open out the recto-vaginal septum. Some tumors, however, have their origin in the vagina itself.

The structure<sup>44</sup> of these tumors is similar to that of uterine fibroids; they are composed of a mixture of connective tissue and unstripped muscular fibres. Paget<sup>45</sup> has described the only example on record of a tumor composed exclusively of fibrous tissue.

The most common location for fibrous tumors of the vagina is the superior portion of the anterior wall. They are often very adherent to the urethra<sup>46</sup> and descend to the vulva<sup>47</sup>. They are usually of small volume; one has, however, been reported which weighed over two pounds.<sup>48</sup> They may be pediculated and have a polypoid form, or may exhibit softening or edema, as is the case with the fibrous tumors of the uterus, or may slough superficially and present ulcerations.

*Etiology.*—These tumors are most frequently found in middle age, although instances have been known in young children. Traze, Wilson, A. Martin.<sup>49</sup>

*Symptoms.*—These depend altogether upon the size of the tumor. If very small, it is unnoticed or simply occasions discomfort. If larger, hemorrhages<sup>40</sup> may be present, and the symptoms of compression, especially of the bladder. One case has been reported in which a fibrous tumor of the vagina was the cause of sterility.

*Diagnosis.*—This is complicated by the fact that the tumor may exhibit edema and ulceration, which may make it difficult to distinguish from a study of its relations enables one to differentiate it from a polypus of the uterus.

*Treatment.*—This consists in the excision of the tumor, or in section of the pedicle in a polypus. The treatment of the tumor is in the chapter on the Treatment of Fibrous Tumors.

Heft 1. Lebedeff: Ueber die Gascysten der Scheide (ibid.). The latter has observed them outside of the pregnant state. Regarding the history and pathological anatomy of this affection consult Jacobs, of Brussels: *Archives de Physiologie Normale et Path.*, 1888, vol. ii., p. 261.

3. Huguier: *Mém. Soc. Chir.*, 1847, vol. i., p. 241.
4. Virchow: *Die krankhaften Geschwülste*, 1863, Bd. i., p. 247.
5. A. Guérin: *Maladies des Organes Génitaux Externes de la Femme*, 1864, p. 429.
6. Preuschen: *Centr. f. Med.*, 1871, p. 778.
7. Poupinel: *Bull. de la Soc. Anat.*, 1888, p. 224.
8. Eustache: *Archives de Tocologie*, 1878, vol. v., p. 191.
9. Tillaux: *Gaz. des Hôp.*, 1885, p. 505.
10. Thalinger: *Des Kystes du Vagin, en Partic. des Kystes de la Paroi Antérieure*. Thèse de Paris, 1885.
11. W. Dorn: *Zur Ätiologie der Vaginalkysten*. *Centr. f. Gyn.*, 1889, No. 38.
12. Veit: *Krankheiten der weibl. Geschlechtsorgane*, 1887, p. 544, in Virchow's *Handbuch der spec. Path. und Ther.*, Bd. vi. Ueber einen Fall von der grossen Scheidencyste. *Zeitschr. f. Geb. und Gyn.*, 1882, Bd. viii., 471. C. Rieder: Ueber die Gärtner'schen Kanäle beim menschlichen Weibe. *Virchow's Archiv f. path. Anat.*, Bd. xcvi., Heft 1, p. 100. W. Fischel: Ueber das Vorkommen von Resten des Wolff'schen Ganges in der Vaginalportion. *Arch. f. Gyn.*, Bd. xxiv., p. 119.
13. Klebs: *Cystenbildung*, in *Handbuch der pathol. Anat.*, 1876, Bd. i., p. 964. Fischel: *Kasuistischer Beitrag zur Lehre von den Scheidencysten*. *Arch. f. Gyn.*, 1888, Bd. xxxiii., p. 219. Kümmel: Ueber cystische Bildungen in der Vagina und im Vestibulum Vaginæ. *Arch. f. path. Anat.*, 1888, p. 407.
14. Porak: *Arch. de Tocologie*, 1884, p. 163.
15. Poupinel: *Des Kystes du Vagin*. *Revue de Chirurgie*, July, August, 1889.
16. Johnston: *A Contribution to the Study of Cysts of the Vagina*. *American Journ. of Obstetrics*, 1887, vol. xx., p. 1,144.
17. Bastelberger: *Arch. f. Gyn.*, 1884, p. 427.
18. Watts: *Cyst of Anterior Vaginal Wall Developed from Gärtner's Canal*. *Amer. Journal of Obstetrics*, 1881, vol. xiv., p. 848.
19. Boursier, of Bordeaux: *Leçons de Clinique Chirurgicale*, p. 237.
20. Reboul: *Annales de Gynécologie*, 1889, p. 126.
21. Veit: *Loc. cit.* (12). The communicating orifice admitted the little finger; contents were dermoid, without hair or teeth, and a wall invested with pavement epithelium.
22. P. Baumgarten: Ueber Vaginalcysten. *Archiv f. pathol. Anat.*, 1887, Bd. cviii., p. 528.
23. M. Graefe: *Zehn Fälle von Vaginalcysten*. *Zeitschrift f. Geb. und Gyn.*, Bd. xxiv., p. 119.
24. Ladreit de la Charrière: *Arch. Gén. de Méd.*, 1858, vol. i., p. 528.
25. Kaltenbach: *Zusammengesetzte Cyste der Scheide*. *Archiv f. Gyn.*, 1873, Bd. v., p. 138.
26. L. Kleinwächter: Ein Beitrag zu den Vaginalcysten. *Zeitschr. f. Geb. und Gyn.*, Bd. xv., Heft 1. A paper based on the study of nine unedited cases.
27. Chéron: *Volumineux Calcul Développé dans un Kyste du Vagin ouvert dans l'Urèthre, chez une Femme de 67 ans*. *Gaz. des Hôp.*, April 30th, 1887.
28. Spontaneous rupture of a cyst has been observed during pregnancy. Magnin: *Kyste du Vagin; Rupture spontanée au 7e mois d'une grossesse; pas d'accident*. *Journ. de Méd. et de Chir. prat.*, 1883, p. 184.
29. J. Koks: Ueber die Gärtner'schen Gänge beim Weibe. *Arch. f. Gyn.*, 1882, Bd. xxi., p. 487. Kleinwächter: Ein Beitrag zur Anat. und Path. des Vestibulum



Vaginae. *Prag. med. Wochens.*, 1883, No. 9. This opinion has been combated by Dohrn: *Ibid.*, Bd. xxi., p. 328. Compare the synopsis of these discussions in Winckel: *Lehrbuch der Frauenk.*, 1886, p. 104.

30. Skene: *The Anatomy and Pathology of Two Important Glands of the Female Urethra.* *Amer. Journ. of Med. Sciences*, 1880.

31. This inflammation, however, was not due to the accumulated menses which did not seem to be furnished by the atrophied portion of the uterus corresponding to the small vagina ending in a blind pouch. The suppuration originated in a blennorrhagia of the main vagina, which was doubtlessly propagated into the accessory vagina by means of the cervix uteri whose closure would appear to have been incomplete.

32. Schatz: *Beiträge mecklemb. Aerzte zur Lehre von der Echinococcenkrankheit*, Stuttgart.

33. S. Pozzi: *Procédé pour Favoriser la Dissection et l'Ablation de Certains Kystes à Contenu Liquide ou Demi-liquide.* *Bull. de la Soc. de Chir.*, 1878, p. 715.

34. Mucous polypi are described (Beigel, Klob) as the result of partial hyperplasia of the vaginal mucosa (Breisky: *Die Krankheiten der Vagina*, 1886, p. 162). Some of these structures, which are, moreover, very rare, seem to inclose considerably dilated lymphatics, which would justify their comparison with molluscum pendulum of the vulva and their designation as elephantiasis mollis, under which heading Meinert has described a specimen presented to the Gynecological Society of Dresden, April 12th, 1888.

35. Paget: *Lectures on Surg. Pathol.*, vol. ii., p. 115.

36. Tillaux: *Fibro-myome de l'Urèthre.* *Annales de Gynéc.*, September, 1889. Manifestly, this was a case of fibroid of the vagina which adhered to the urethra. Griffith (Obst. Soc. of London, July 6th, 1889; *Centr. f. Gyn.*, 1889, No. 50), in an identical case, observed a fibroma adherent to the urethra.

37. E. Fränkel: *Orangengrosses breitbasiges Fibromyom der Vagina und Vulva; Enucleation; Heilung.* *Bresl. ärztl. Zeitschr.*, 1887, ix., p. 59.

38. R. Hastenpflug (Ueber Vaginal-Myome, *Inaug. Dissert.*, Jena, 1888) reports a case from Schultze's clinic, in which a fibroid of the vagina attained extraordinary dimensions. Springing from the anterior vaginal wall to the left of the external os, the tumor completely filled the canal and extended in one direction as far as the vulva, in the other within a hand's breath of the umbilicus, by elevating the uterus; it was partly gangrenous.

Other instances of large fibromas will be found in the following papers: Lewers: *Fibroid Tumor of the Vagina.* *Trans. Obstet. Soc. of London*, vol. xxix., p. 299. Tchunichin: *Journ. russe d'Obst. et de Gyn.*, vol. i., Nos. 7 and 8, abstract in *Centr. f. Gyn.*, 1888, No. 7.

39. Trätzl: *Monatschr. f. Geb.*, 1863, Bd. xxii., p. 227. Wilson: *Med. Times and Gaz.*, April, 1876, p. 360. A. Martin: *Zeitschr. f. Geb. und Gyn.*, 1878, Bd. iii., p. 406.

40. A. Donald: *Fibroid Tumor of the Vagina Associated with Uterine Hemorrhage.* *Medical Chronicle*, Manchester, 1888, p. 303.

41. Küstner: *Arch. f. Gyn.*, Bd. ix., p. 279.

42. Cases cited by Winckel: *Lehrbuch der Frauenkr.*, 1886, p. 174.

43. Reclus: *Cancroïde et Leucoplasie des Muqueuses Buccale et Vaginale.* *Gaz. Hebd. de Méd.*, 1887, p. 420.

44. Numerous cases are now known of primary sarcoma of the vagina in children of from two to five years. They are reported by Sänger, Ahlfeld, Soltmann, Hauser, Babes, Graenischer, Schuchardt, Steinthal. On this subject see Graenischer: *Dissert. Inaug.*, Munich, 1880. Schuchardt: *Gyn. Congress at Halle.* *Centr. f. Gyn.*, 1888, p. 422. Steinthal: *Ueber das primäre Scheidensarkom.* *Arch.*

f. path. Anat., 1888, Bd. cxi., p. 449. Schuchardt: Ueber die papillaren Scheiden-carcinome kleiner Kinder. Verhandl. der deutsch. Gesell. f. Gyn., Leipsic, 1888, p. 237.

45. Kaschewarowa-Rudnewa: Virchow's Archiv, 1873, Band liv., p. 65. Case from Seyfert's clinic in Prague relative to a young girl aged 15: relapsing polypus of the anterior wall; rapid death from cachexia and tuberculosis. The tumor was a myxomatous rhabdo-myoma.

46. Parona: Annal. Univ. di Med. et Chir., Milan, 1887, p. 241. It was a case of melano-sarcoma of the vesico-vaginal septum, extirpated with a portion of the bladder. Temporary recovery.

47. Prieur: De la Syphilis Vaginale Secondaire. Thèse de Paris, 1881.

48. W. Zahn (Virchow's Archiv, 1884, Bd. xcv., p. 388) describes under this name an ulcer with sharp perpendicular borders and red base which he found in the posterior vaginal cul-de-sac of a woman 66 years old. There was no induration; infiltration of the connective tissue with small cells and fatty degeneration of the muscular fibres; numerous micrococci. Atheromatous narrowing of the vaginal arteries, obliteration of one branch passing to the ulcerated region. Zahn compares this ulcer from ischemia to certain gastric ulcers. An analogous case is reported by Browicz (Centr. f. Gyn., p. 414) under the name of "rodent ulcer of Clark." This also occurred in an old woman (59 years) with arterial sclerosis. These ulcers, therefore, seem to be the result of true infarctions and have been observed only under conditions where these occur—a fact which may be of service in making the diagnosis.

49. Brückner: Der primäre Scheidenkrebs und seine Behandlung. Zeitschr. f. Geb. und Gyn., 1881, Bd. vi., p. 110.

50. Mundé: Two Cases of Primary Epithelioma of the Vulva and Vagina. Amer. Journ. Obstet., 1889, xxii., p. 476.

51. Rüter, of Hamburg: Centr. f. Gyn., 1887, No. 88.

52. V. Eiselsberg: Obst. and Gyn. Soc. of Vienna, March 12th, 1889. Centr. f. Gyn., 1889, No. 35, p. 619.

## CHAPTER XV.

### CICATRICAL FISTULÆ OF THE VAGINA.

THE vagina may communicate with the neighboring cavities by permanent cicatricial orifices or canals lined with new tissue covered with epithelium. These abnormal means of communication or fistulæ are of two classes: those which give passage to urine, and those which give passage to fecal matters.

URINARY FISTULÆ.—*Etiology.*—We exclude from the class of cicatricial fistulæ or fistulæ proper, the fistulous communications produced by cancer in an advanced stage of its development.

In the large majority of cases fistulæ date back to a difficult labor which has produced sloughing of a more or less extensive portion of the genital canal. If the foetal head remains too long at the inferior strait, the vesico-vaginal septum is caught against the pubes, its vitality is compromised, and sloughing follows. This is the case where there is narrowness of the pelvis and exaggerated size of the foetal head, or shoulder presentation; and it is the duration rather than the intensity of the pressure which determines the injury.

Other causes of fistula are of less frequent occurrence. The vesico-vaginal septum may be wounded by the forceps, the cephalotribe, or other instrument. Sometimes the surgeon produces the perforation intentionally as in vaginal incision for stone, or accidentally during hysterectomy.

Vesical calculi<sup>1</sup> give rise to fistulæ by ulceration in the neighborhood of the calculus where it is encysted, or by provoking abscess at a point of obstruction. Foreign bodies in the bladder act as the exciting cause only by serving as the nucleus for a calculus.<sup>2</sup>

*Ulcerations of the bladder*<sup>3</sup> secondary to chronic catarrh have very exceptionally advanced to perforation of the septum.

*Tuberculous ulcerations* of the vagina are a pathological rarity, and, if they produce a perforation, this abnormal orifice does not cicatrize; hence they have no more place in the classification of fistulæ than have the perforations of cancerous origin.

*Pathological Anatomy.*—The location varies with the relations of the bladder and urethra to the superior border of the pubes at the time of labor, as the fistula is produced by pressure against this bony prominence. The walls of the uterus itself are never the seat of perforation from this cause, as the internal os always maintains a position above the pubic bone. This is not true, however, of the anterior wall of the cervix, and this is sometimes, although rarely, perforated. There then results a fistula between the cervix and bladder called the vesico-uterine, or, to be more exact, the vesico-cervical fistula. Ordinarily the external os has retracted above the head of the fœtus at the time when the decisive pressure is exerted, so that it is the vesico-vaginal septum which receives it and which subsequently perforates, occasioning the vesico-vaginal fistula. Finally, the bladder may be retained above the pubes, the urethra being extended, so that it is subjected to pressure producing the urethro-vaginal fistula. Verneuil<sup>4</sup> has given the name urethro-cervico-vaginal to those fistulæ in which the neck of the bladder and the urethra are simultaneously involved.

The vesical orifice of the ureter is situated about three centimetres below the vaginal portion of the cervix, and these canals have, as has been said, a short intra-parietal course. It will be seen that, as a consequence, compression exerted at a point between the superior and the inferior portions of the bladder may result in either uretero-uterine (or, more exactly speaking, a uretero-cervical<sup>5</sup>) fistula or a uretero-vaginal fistula, according to whether the abnormal opening be situated in the neighborhood of the cervix or lower down in the vagina.

Of all fistulæ, the vesico-vaginal is the most frequent. It is situated as a rule very high up in the cul-de-sac. The opening is sometimes so small as to make it difficult of discovery; at other times it forms a wide orifice, generally oval in form, and in direction transverse or oblique. Its edges are in some cases flexible, in others hard and sclerotic, and are formed by the union of the two mucous membranes; that of the vaginal mucous border is usually curled inward forming, according to the expression of Verneuil, a species of entropion. The orifice is, as a rule, single, but there may be several openings separated by hardened or cicatricial bands. Finally, there are cases in which the vesico-vaginal septum has been completely destroyed, so that there exists what Deroubaix<sup>6</sup> has called a urogenital cloaca.

The vagina often bears the incessant contact with the urine very well, but it may be the cause of a chronic vaginitis of the most distressing character. The canal often presents cicatricial bands resulting from sloughs coincident with the fistula. These may by retraction form a diverticulum with stagnation of urine and the formation of calculous concretions. One of the most unhappy complications of the fistula, from the point of view of its treatment, is the presence of cicatricial tissue uniting the walls of the vagina firmly with the pelvic bones. The urethra is sometimes included in this cicatricial tissue; it may be deviated from its course, retracted, or even obliterated. Where the perforation is large, the bladder is widely open and the mucous membrane, irritated by exposure to the air and the vaginal secretions, becomes inflamed; further, as its rôle of urinary reservoir is lost, contraction develops.

In the case of fistulæ situated in the vaginal trigone of Pawlik (Fig. 87, Vol. I.), we can penetrate with a probe or an appropriate sound into the ureter<sup>7</sup> which opens either upon its free margin or a little beyond it into the bladder; it is probable that there exists in such cases a certain degree of ureteritis which, according to Sängner, would be recognizable to the touch. Freund,<sup>8</sup> in an autopsy upon a uretero-uterine fistula, found the ureter dilated, as in a case of hydro-nephrosis, and with marked contraction below the fistula.

Simple uretero-vaginal fistulæ without simultaneous communication with the bladder are very rare. Most frequently the perforation of the ureter is secondary to a vesico-vaginal fistula. In the same way the uretero-uterine fistulæ are but a variety of the vesico-uterine or vesico-cervical, in which as a result of cicatricial contraction the wounded ureter comes into contact with the cervix which has been more or less injured and communicates with the bladder.

In the course of time the part of the fistula which had relation with the bladder may become obliterated by progressive concentric contraction, while the portion into which the ureter opens persists because of the continual dropping of the urine from this canal.

All ureteral fistulæ are of an inveterate character, or, if one may so express it, are always half cured. Hence the difficulty in finding the small orifice in the fossæ and cicatricial tissue.

If the fistula is urethro-vaginal, it is located near the vulva, between three and five centimetres of the meatus. A fistula of this kind may precede a vesical fistula and the urethra be obliterated between the two openings. These fistulæ may be very small or of large size.



As a rule, metritis is present where a urinary fistula keeps the cervix in a state of constant irritation. The alteration of the vaginal portion by sclerosis and ulceration may be considerable. In one case it actually resembled a nodular cancer.

*Symptoms.*—After a difficult or instrumental delivery we often have involuntary evacuation of urine; it is possible that this is due to a laceration of the vesico-vaginal wall, but is quite as probably dependent upon a traumatic paralysis of the neck of the bladder which antedates the slough sometimes by several days.

The date assigned by the patient for the appearance of the trouble is then of little importance; nor is it necessary to conclude with Deroubaix that in the majority of cases the fistula makes its appearance immediately after delivery. The incontinence of urine and the appearance of the fistula are not necessarily contemporaneous, as the patient is apt to think. Not until the third or the fourth day is the slough soft enough to permit the escape of urine. At first this will be in an inappreciable quantity, increasing with the amount of tissue detached; this process has sometimes been deferred as long as a month. The amount of the urine lost will vary with the dimensions of the orifice; while the alterations in quality, such as the addition of muco-pus or phosphates, are dependent upon a concomitant cystitis. The decubitus of the patient will influence the amount of urine thus discharged. Verneuil<sup>9</sup> has seen a case in which urine was lost only when the patient lay upon the side. We can easily see that, in the case of a fistula of the base of the bladder, retention would be possible, in the upright position, of fluid, which would at once escape were the perforation nearer the neck. The position of the edges of the wound, as well as that of neighboring cicatricial ridges, will also have an influence.

In the case of urethro-vaginal fistula, urine is discharged into the vagina only at the time of micturition. In the uretero-vaginal or uretero-uterine fistulæ the urine secreted by one kidney accumulates normally in the bladder, while that secreted by the other filters away drop by drop, or by a small stream, into the vagina. This perpetual involuntary discharge constitutes a veritable martyrdom for the patient, causing a constant wet condition and a penetrating odor which nothing will control, while the vulva and nates are the seat of a most distressing irritation.

The general health may be preserved; it may, however, be profoundly affected by extension of the inflammation along the genito-



urinary tract, giving rise to metro-salpingitis or pyelo-cystitis. Amenorrhœa<sup>10</sup> has often been noted. Sometimes, however, conception and normal delivery occur.

*Diagnosis.*—If immediately after labor we have an involuntary escape of urine, we need not at once conclude that we have a urinary fistula, for, as I have already said, such an escape of urine may be due to a paralysis of the neck of the bladder or even of the body of the bladder, with consecutive over-distention. A careful examination, and if still in doubt an injection of milk into the empty bladder, will decide the point. If there is the least perforation, the liquid will appear in the vagina.

A digital examination is sufficient for the determination of large fistulæ, especially if combined with catheterization with a metallic sound. Examination by the speculum is, however, essential for the precise location of certain perforations of very small calibre.

To examine for fistula, first place the woman in the lateral or Sims' position, then in the genu-pectoral, depressing the fourchette and exposing the lateral walls with appropriate specula. The latter position is most favorable for bringing into view the anterior wall if at the same time we fix the cervix and draw it slightly down with the fixation forceps. The examination is under any circumstances difficult if the vagina is contracted, and can often be accomplished only by the aid of previous dilatation, either rapid or slow, according to one of the various processes of which I shall speak in connection with the treatment of these conditions.

When the vagina has been made sufficiently accessible, examination may be still further impeded by cicatricial bands and irregularities. We must smooth out the folds, and go with a fine probe into every suspected fossa. At the same time a metallic sound may be made to elevate the anterior wall of the bladder, and the woman should be told to make straining efforts.

In a doubtful case we should not omit to inject milk into the bladder. If the interior of the vagina be now examined, the milk may be found issuing from the opening; yet if this opening be very small, the point of emergence may be invisible. I would advise you in such a case to thoroughly dry the anterior wall of the vagina, and apply to it a piece of absorbent paper while the bladder is being filled. A spot of moisture on the paper will show the location of the orifice, which can easily be found with the probe.

If we have a cervico- or a utero-vaginal fistula, the introduction of

a sound into the bladder and of a probe into the cervix will be sufficient for demonstration if the fistula is of some size. If it is very small, we may inject the bladder with milk until the liquid rises to the level of the fistula, and appears at the external os. The diagnosis can be confirmed by dilatation of the cervix, and exploration practised simultaneously with catheterization of the bladder.<sup>11</sup>

In the case of uretero-uterine fistula, the urine is discharged by the cervix, as in the preceding case, and the diagnosis is at first impossible. We may have to resort to very minute tests in order to make the distinction. Injections of milk will not now traverse the cervix, unless the fistula be of the uretero-vesico-uterine variety, while dilatation by the laminaria tent may be followed, as in Freund's case,<sup>12</sup> by pain, vomiting, and fever, the results of obliteration of the canal through which one of the kidneys discharged.

An ingenious measure has been employed by Berdard. He made the patient urinate; then placed the patient upon a vessel and collected all of the urine passed by the vagina for two hours, subsequently evacuating the bladder by the catheter. He then compared the two quantities, and, finding them equal, decided that each came from a separate kidney. I believe that in a similar case examination for thickening of one of the ureters according to Säger's method would confirm the diagnosis and reveal ureteritis at the location of the lesion. Catheterization according to the methods of Simon and Pawlik may be practised if we can gain access to the cervix, but we must remember that the ureter often contracts below the perforation, so that it is penetrated with difficulty.

We may conjecture that we have a uretero-vaginal fistula, where the orifice is one or two centimetres from the cervix, upon the vaginal wall, in the neighborhood of one of the lateral boundaries of Pawlik's triangle.

When the fistula is simply of the uretero-vaginal variety, the orifice is very small, and the margins abrupt or hidden by a granulation. When, as is more frequent, the fistula is of the uretero-vesico-vaginal variety, the orifice may be very large. We should seek for the ureter upon one of its lips, being guided by the recognized relations of this canal. Sometimes we may see the urine coming from it in little jets. We should search with the ureteral sound (Fig. 88, Vol. I.) in the neighborhood of the posterior border, if the opening is not otherwise discovered. The penetration of the sound for a considerable distance in the direction toward the kidney, and the discharge of limpid

urine at a time when the bladder contains an injection of milk will remove all doubts. I have in a case of this kind introduced Pawlik's sound to a depth of eight inches.

Urethral exploration by catheterization should always be conducted with great care. I have used for the purpose a small elastic sound which easily follows the deviations of the canal. It is necessary to guard against possible error pointed out by Hegar and Kaltenbach. The urethra was obstructed in its posterior portion between a urethro-vaginal and a vesico-vaginal fistula. The sound passed into the vagina through the urethral orifice and entered the bladder by the vagina. It is only necessary to recognize this source of error in order to avoid it.

The cervix in these cases is sometimes affected with chronic inflammation, hard, nodular, increased in size, covered with ulcers that have a perpendicular margin and a shining appearance similar to that of certain varicose ulcers of the legs, and giving the impression of a malignant growth. We need not hastily conclude that we have to do with a cancer of the cervix; the lesions will disappear or at least be greatly ameliorated after obliteration of the fistula.

*Prognosis.*—Spontaneous recovery from urinary fistulæ<sup>18</sup> occurs only very early during the stage of concentric cicatrization which succeeds the discharge of the slough. At this stage one is sometimes surprised at the rapidity with which even large perforations diminish in size or disappear. In the course of time, however, this process of cicatricial reformation terminates. The perforation has now definite margins formed by the epithelium of the two mucous membranes united on their free borders; and there is no further spontaneous tendency to cure. Fistulæ are an infirmity rather than a disease, their gravity consisting in inflammatory complications involving the bladder and uterus, with frequent extensions to the kidneys, the Fallopian tubes, and the peritoneum. Ureteral fistulæ opening into the cervix are especially liable to these complications.

The curability of the different varieties of fistulæ varies with their location, extent, duration, and the condition of the vaginal mucous membrane.

Fistulæ of the base of the bladder are treated with greater facility than vesico-vaginal fistulæ or even those of the urethro-vaginal variety, which *à priori* should be easily curable. Vesico-cervical fistulæ are most rebellious to treatment. All of the ureteral fistulæ, whether opening into the vagina or the cervix, are extremely difficult to treat,

tain results, when Jobert\* proposed an operation which marked an epoch in the history of the cure of fistulae. This was the operation of cystoplasty *par glissement*, or vaginal autoplasty by flaps. He had a series of successes, which were very extraordinary for the times. Jobert wrongly attributed these to the facility afforded for bringing the margins together and the absence of tension. In reality they were to be ascribed to details of technique which he considered accessory only, but which from their influence were of capital importance in the result. They consisted in the obtaining of a good view of the operating field by means of flat retractors, freshening of a large surface of the borders of the fistula, and the insertion of many sutures. Those surgeons who, like Jobert, failed to appreciate the importance of these details, were not successful in their operations, and only his author had good results with cystoplasty *par glissement*.

In Europe the first enthusiasm excited by Jobert's publications was followed by complete discouragement until toward the end of the year 1856, when a young American surgeon, Bozeman,<sup>2</sup> exhibited in Paris a slight modification of the operation of his teacher, Marion Sims,<sup>3</sup> of New York. This American procedure, which had previously been touched upon in some of its points by other physicians, and by Hayward,<sup>4</sup> of Boston, in particular, consisted of the following improvements upon other methods. The semi-prone lateral position; the use of large specula of trough-like form which serve as depressors and at the same time as reflectors; retification of a very much larger area than had been previously thought necessary, for the accomplishment of which he recommended a complete armamentarium of instruments; sutures with many stitches of silver wire at the same time strong and aseptic; and a special permanent metallic catheter.

The extraordinary success obtained by Bozeman in the hospitals of Paris excited the enthusiasm of French surgeons. Folin and Verneil in particular popularized the American method by their operations and writings.<sup>5</sup> Three years later, November, 1861, Marion Sims<sup>6</sup> himself came to Paris and operated in the service of Velpeau.

At the same time Baker, Brown,<sup>7</sup> and Simpson<sup>8</sup> obtained in London and Edinburgh similar success, and Simpson of Boston added certain manual details. He employed silk sutures, demonstrating that silver wire was not essential to the result; he furnished some rules for retification; and finally, in case favorable by the results obtained, he applied the method of anal sphincterotomy to unsuccess-



ation of the vagina—an operation of which, in truth, Vidal de Cassis<sup>35</sup> had conceived the first idea.

The therapeutics of urinary fistula in the female were henceforth established, and the more recent works on the subject have merely elaborated the descriptions.

If we review the history of the operations which have been applied to the cure of vesico-vaginal fistulæ, we shall easily distinguish several periods: 1. The old period or that of experimental operations, which extends from Von Roonhuysen's attempt at suture to the first essays of Jobert; surgical knowledge then passed successively in evolution through the stages of the suture after revivification to cauterization, then to the use of instruments to promote union after revivification by caustics, and finally to autoplasty. 2d. A period of transition marked by Jobert's operation of cystoplasty *par glissement*, and by the indirect process of infibulation by Vidal de Cassis, followed by Berard. 3d. A period of the renaissance of the suture—the old operation of Von Roonhuysen, to which has been attached the names of Hayward, Sims, and Bozeman in America; of Simpson and Baker Brown in England; of Simon and of Hegar in Germany; of Neugebauer, in Warsaw; Follin and Verneuil in France, etc.

*Operative Indications.*—When is the best time to operate? Hegar and Kaltenbach have fixed upon the sixth to the eighth week after delivery. At this period the lochial discharge has disappeared, the slough has been eliminated, and the margins of the fistula are sufficiently vascular and firm. Earlier than this, we risk an unfortunate result by exposing our wound to a vaginal discharge, also from operation upon tissues too friable and over-gorged with blood; later, to the difficulties associated with retracted and sclerotic tissues. Age does not constitute a contra-indication. Simon has operated with success upon a child of eight years in whom the fistula was provoked by a large vesical calculus; Hegar has operated upon a woman of sixty, who had suffered from her fistula for thirty-five years.

A bad general condition is evidently unfavorable for the success of a plastic operation. Hegar, however, did not hesitate to operate upon a hemiplegic patient. In spite of the successes of Watson and Baker Brown,<sup>36</sup> it seems to me imprudent to operate during pregnancy. The time immediately following menstruation is to be preferred.

Operation in all vesico-vaginal and urethro-vaginal fistulæ will relieve incontinence of urine by one of two methods: 1st, direct ob-

literation of the fistula; 2d, obliteration of the genital canal below the situation of the fistula, so as to incorporate it with the urinary reservoir. The last procedure is of course only a last resort.

*Direct Obliteration of the Fistula.*—I shall not dwell upon cauterization, which for a long time was the surgeon's only resource and was practised by means of the most various agents. It is now reserved for small recent fistulæ, and particularly for those presenting an oblique canal. We use preferably the galvano-cautery, first inserting the non-heated platinum the whole length of the canal. Nitrate of silver is applicable where the opening is very narrow; it is a good auxiliary, too, to actual cauterization after the separation of the slough.

Intermediary between cauterization and operation by suture we place the process of revivification by caustics, followed by suture, sometimes designated as immediate secondary reunion. The following description is furnished by its principal exponent, Amabile, of Naples.<sup>37</sup>

The woman being placed in the dorsal position, the buttocks are elevated, and the fistula is brought into view by means of a modified Sims' speculum fixed to the operating-table. The margin of the fistula is scarified for a distance of about two-fifths of an inch. The object of the scarification is simply to allow the caustic to act more energetically. Amabile uses sulphuric acid for this purpose. He repeats the cauterization at the end of three days, and follows with nitrate of silver to facilitate separation of the slough. At the end of about twelve days he has a granulating wound which he brings into apposition with an instrument called the "*griffes en rateau*" or rake-catch of Amabile. He leaves this in place for from five to seven days.

It will be seen that we have here a veritable return to the archaic procedure of Lallemand, Laugier, and others. Experience does not justify it as a general method; at the same time it may be practised under special circumstances. For instance, it may be applicable where treatment is attempted during the first days which follow the separation of the slough; we should then probably have direct union of the granulating surfaces; in such cases sutures seem to me preferable to the *serres-fines* or to the *greffes*.

Primary union of the previously vivified fistula is the operation which has been substituted for the preceding methods.

*Preparatory Treatment.*—To Bozeman belongs the credit for having suggested dilatation in cases where narrowness of the canal and

cicatricial bands are present. He produces the distention gradually by a series of ovoid hard-rubber balls used during several days. He aids their action by incision of the cicatricial tissues. With patience, the most surprising results may be obtained. Simon and his pupils



FIG. 71.—NEUGEBAUER'S SPECULUM FOR THE OPERATION OF VESICO-VAGINAL FISTULA.

prefer rapid dilatation. He first incises the fibrous bands and masses with the bistoury, and then dilates by introducing one after another specula of gradually increasing size. Local cocaine anæsthesia may be used. It is also desirable to overcome erythema, excoriations, and cystitis before proceeding to the plastic operation. This is effected by means of lotions, injections, and baths.

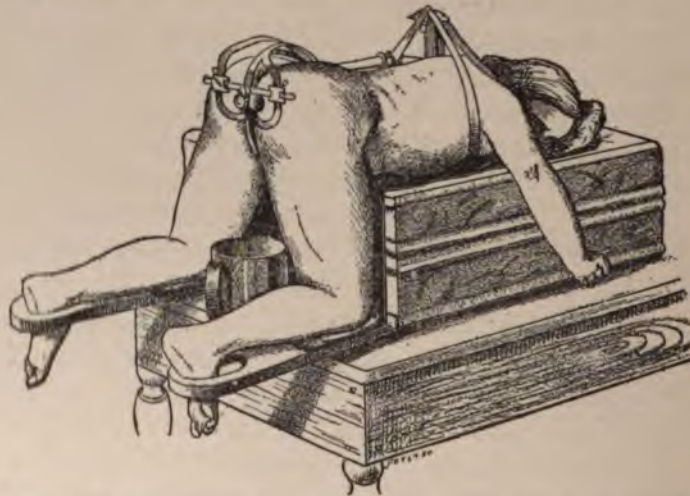

FIG. 72.—NEUGEBAUER'S SPECULUM IN PLACE. PATIENT IN POSITION UPON THE OPERATING-TABLE.

Where we have contraction or obliteration of the urethra we should first treat these conditions. For the first we may resort to divulsion or the long-continued use of the sound. In case of obliteration of the urethra we may do an operation analogous to that of external urethrotomy in the male; the cicatricial tissue is first to be excised, after which the vaginal mucous membrane, liberated by means



of incisions and dissections, may be sutured about a permanent catheter so as to form a new canal.

*Operative Technique.*—1st. *Examination for Fistula.*—The position to be given to the patient will vary with the height of the orifice. The dorso-sacral position is available where the fistula is very low or where there is at the same time prolapse of the vaginal wall. As a rule, however, Sims' position or that of semi-pronation will be required. Where the fistula is located high up, the genu-pectoral

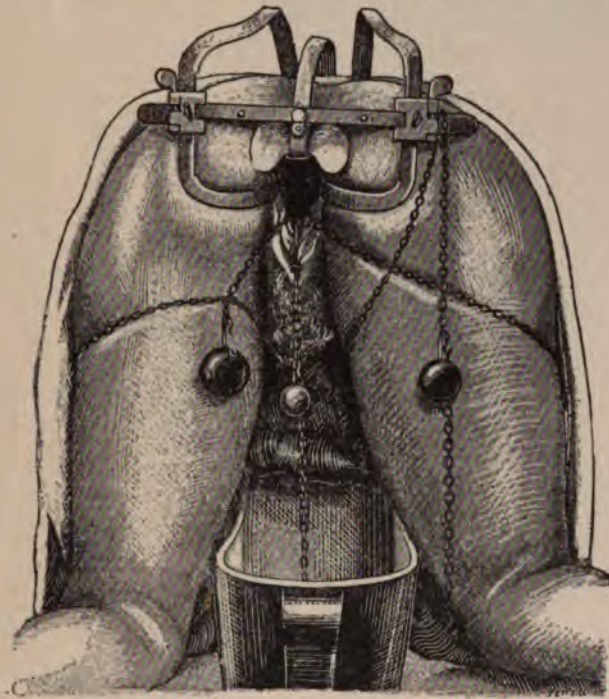

FIG. 73.—NEUGEBAUER'S SPECULUM AND HOOKS FOR RETRACTION IN PLACE.

position will be necessary. This possesses the drawback of being uncomfortable and of rendering the administration of the anæsthetic difficult, notwithstanding the use of special operating-tables. The patient is fastened to the table by Bozeman,<sup>38</sup> and simply placed in position by Neugebauer,<sup>39</sup> who has a self-retaining speculum held in place by a belt, also hooks and chains to which are suspended weights so as to stretch the parts included in the operative field.

General anæsthesia by chloroform has always been used for this operation. It is probable, however, that cocaine applied by compresses or by submucous injection might be used with success, and

general anæsthesia be dispensed with. Two assistants are required; one to expose the vaginal wall and control bleeding, and the other to handle the sutures. The operation may be performed under continuous irrigation with lukewarm sterilized water; and we may, if necessary, use in the place of sponges moistened absorbent cotton carried by the forceps.

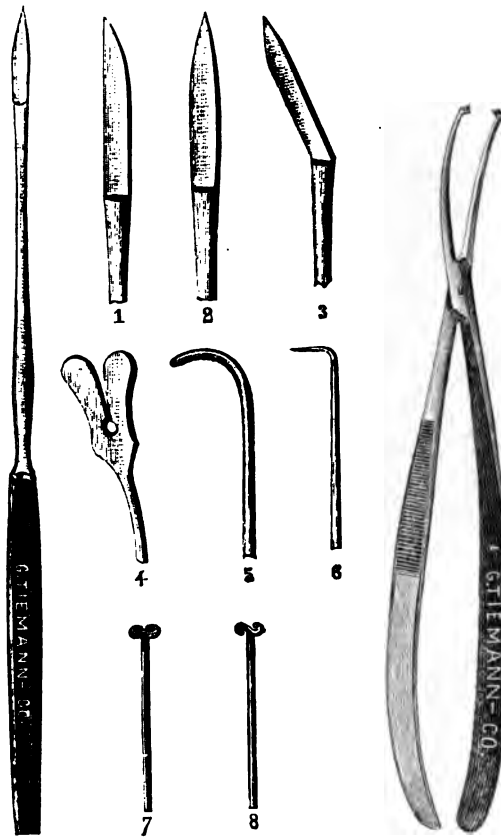

FIG. 74.—INSTRUMENTS USED FOR VIVIFICATION AND SUTURE IN VESICO-VAGINAL FISTULA. 1, 2, 3, Straight, convex, and bent bistouries; 4, spatula; 5, 6, blunt and pointed hooks; 7, 8, Coghill's wire twister, and Denouvillier's S-shaped wire twister; 9, Collin's spring forceps.

The fourchette should be depressed by a short and broad-bladed Simon's speculum; a retractor can be used to elevate the anterior vaginal wall if necessary; a metallic sound introduced into the bladder may be used to bring the base toward the operator; finally, the cervix is fixed and brought down by Museux forceps.

*Second Stage.—Vivifying the Lips of the Fistula.*—For this purpose a bistoury having a straight or angular blade is to be preferred.



The scissors, so ingeniously varied in curve by Sims, do the work more rapidly, it is true, but sometimes bruise the tissues. Denudation may be accomplished in two ways. In ordinary cases, where the mucous membrane in the neighborhood of the orifice is in a healthy condition, we make an infundibuliform denudation, following the

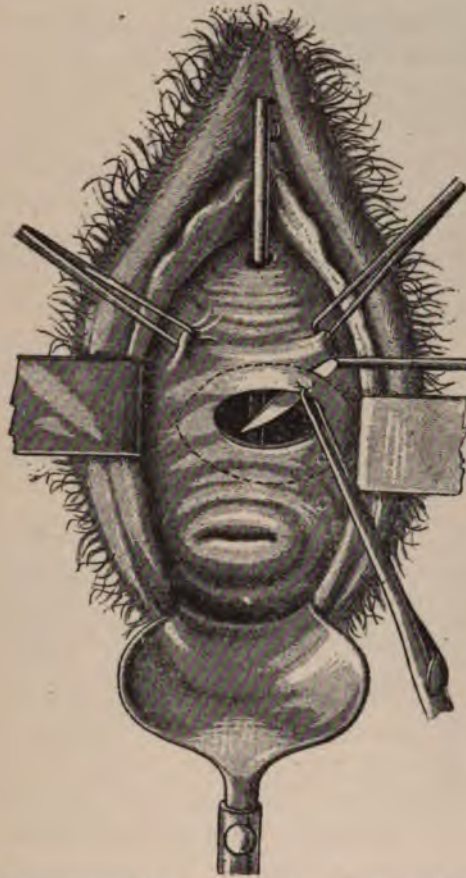

FIG. 75.—VIVIFICATION IN VESICO-VAGINAL FISTULA. (The tenaculum which holds down the cervix has been omitted.)

practice of Simon (Fig. 76, *m, n*). Simon takes no special precautions for the protection of the vesical mucous membrane, and the bistoury removes all of the cicatricial tissue. In the case of extensive cicatrices it is better to prepare for denudation according to the American method (Fig. 76, *x, y*). The bistoury, directed obliquely, should be inserted at about one-fifth of an inch from the edge of the orifice, in such a way that its point perforates the tissues at the line

tubular needles, either Simpson's or Sims'; Startin's chasse-fil needle or Reverdin's needle. While convenient, all of these instruments make too large a wound. I myself use exclusively the fine flat Hagedorn needle, carried by my own needle-holder. Sutures of fine, strong silk or of silver wire are preferable to catgut, which is too rapidly dissolved, while the silkworm gut is too stiff.

First pass the deep sutures. Excluding carefully the vesical mucous membrane, pass your needle under the whole of the denuded surface, bringing it out about a tenth of an inch from the margin of the wound. The ends of the sutures should be immediately secured with forceps. To obtain exact closure, insert superficial sutures between the deep or supporting sutures. Use a very fine thread and bring it out as close to the margin of the wound as possible, tying

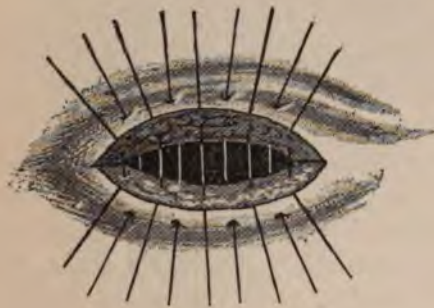

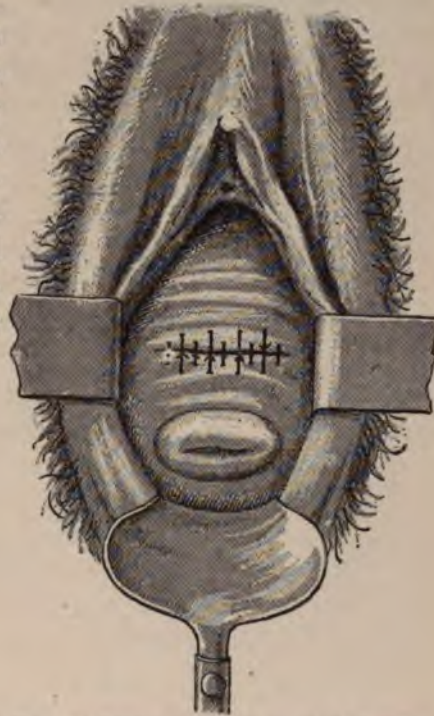

FIG. 77.—SUTURE OF VESICO-VAGINAL FISTULA;  
DEEP AND SUPERFICIAL SUTURES IN PLACE.

FIG. 78.—SUTURE OF VESICO-VAGINAL FISTULA;  
SUTURES TIED.

it at once (Fig. 77). Then tie the deep sutures. If silver wire is used, it can be gently brought together and then twisted with a wire twister (Fig. 74). In passing the sutures we may use mouse-toothed forceps, blunt and sharp hooks, and a little forked instrument; a catheter is to be kept in the bladder. We prefer a transverse direction where it is possible to choose the line of the sutures. If the perforation is extensive, it may be best to give it the direction of the letter Y, or that of a double Y united by the stems (Fig. 80).

*Various Modifications of the Operative Technique.*—I have just



which is the basis for Lawson Tait's operation for perineorrhaphy and which was primarily applied to operation for vesico-vaginal fistula.<sup>41</sup> I shall speak later of the service which it has rendered me in the treatment of uretero-vaginal fistula.

When there is a very large perforation with a considerable loss of tissue, it may be necessary to have recourse to flaps derived from the vicinity, or autoplasty. This operation, often confounded with



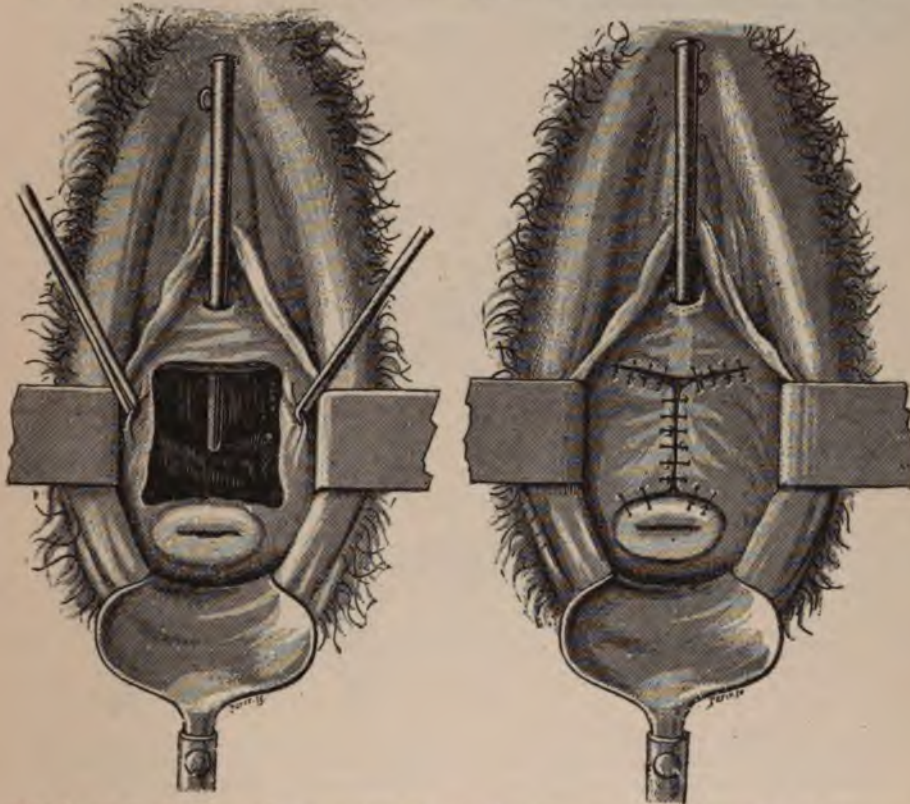

FIGS. 80 AND 81.—EXTENSIVE QUADRANGULAR VESICO-VAGINAL FISTULA, BEFORE AND AFTER FRESHENING AND SUTURE.

that of flap-splitting, was used by Jobert, Gerdy, and others. It found a warm partisan at a relatively recent period in Duboué,<sup>42</sup> who proposed to incorporate it with the American method. This surgeon forms two small flaps at the expense of the vaginal mucous membrane by division of the septum, securing them with wire twisted about ivory buttons.

Recently this operation of autoplasty by division has been revived in Germany by Von Herff, Sängcr, Fritsch, and Walcher.<sup>43</sup> The last-

named, who has described the technique at length, unites the vesical orifice with catgut, using silk for the vaginal wound.

We should add to the autoplasmic operations that of obliteration of a large fistula by a plug formed from the vesical mucous membrane, as practised by Lannelongue.<sup>44</sup> In a case where the whole vesico-vaginal septum was destroyed, and where the posterior wall of the bladder had engaged in the fistula, he utilized the obturator thus offered; and after having denuded the vesical mucosa for a sufficient distance he fixed it to the previously denuded anterior lip.



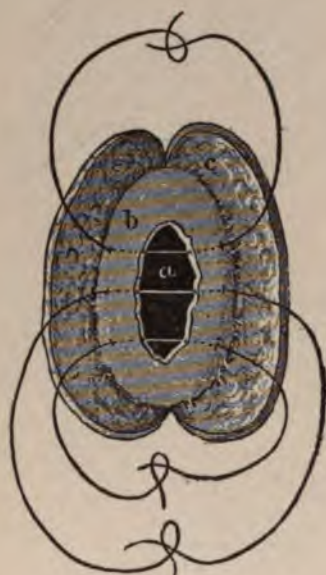

FIG. 82.—FLAP-SPLITTING OPERATION IN VESICO-VAGINAL FISTULA (WALCHER). *a*, Fistula; *b*, vesical wall; *c*, vaginal wall.



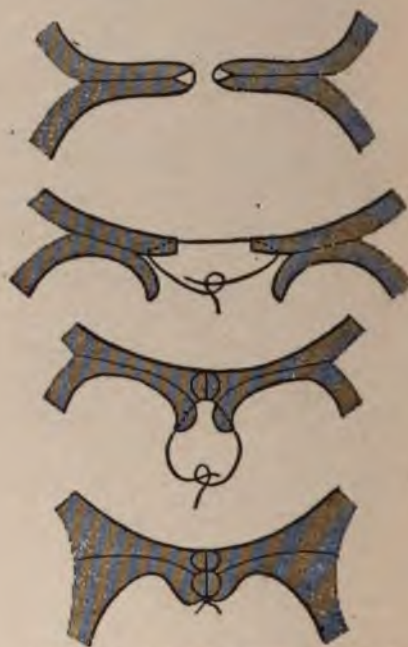

FIG. 83.—FLAP-SPLITTING OPERATION FOR VESICO-VAGINAL FISTULA. SCHEMA OF THE SUCCESSIVE STEPS OF THE OPERATION (WALCHER).

Autoplasty, however, renders its most signal service in urethro-vesical fistulæ with a great loss of tissue. Marked successes of this kind have been reported by Houzel,<sup>45</sup> by Polaillon,<sup>46</sup> and by Fritsch.<sup>47</sup>

*Third Stage.—Suture.*—Sims, in twisting his suture, used a catch forceps having a right-angled extremity. This seized the two ends of the wire at the same time that they were made to engage in the groove of a long-handled shield (Fig. 84). The shield was pushed by the left hand along the wire in contact with the mucous membrane; torsion was then effected by rotating the forceps upon its axis.

Before removing the shield, he turned the wire in the direction of the vaginal outlet so that its ends should not wound the posterior wall. Sims placed in the bladder a self-retaining permanent sigmoid catheter of his own invention. Bozeman brings the margins of the wound together by a special instrument called a suture-adjuster. It consists of a long steel shank carrying a little flat disk pierced by a hole in its centre (Fig. 85). Through this hole he passes the two ends of a suture; with these in the left hand he slides the disk down to the wound in such a way as to secure its perfect coaptation and to

FIG. 84.—OPERATION FOR VESICO-VAGINAL FISTULA. Sims' twister and shield.

give to the wire a circular position, when it has only to be secured. Before the operation he prepares two or three small strips of lead, a millimetre in thickness and of a size adapted to the extent and form of the closed wound and hollowed out in the centre so as not to press upon its lips. He then pierces the leaden plate, punching in it holes to the number of his sutures, passing through each hole the two extremities of each separate suture, and then, bringing the plate into close contact with the vaginal wall, adjusts it with a special hook. He encloses the wires with the lead somewhat after the manner in which rubber tubing is used. Sims' catheter is left in the bladder. The



with a sublimate solution (1:2,000), and powder the line of suture with iodoform. Then place in the vagina a strip of iodoformed gauze to prevent wounding of the posterior wall by the silver wire or the silk-worm gut which are to be preferred to silk, as the latter absorbs the vaginal and uterine secretions. We do not require any more elaborate dressing than this, which need not be renewed until after the removal of the sutures. Except in case of special indications these should be removed on about the eighth day, with precautions against reopening the wound. I think the permanent catheter invented by Sims useful for the first forty-eight hours. I attach to it a rubber tube, having its free extremity in a boracic-acid solution, the urine being thus evacuated by siphonage without the introduction of air.

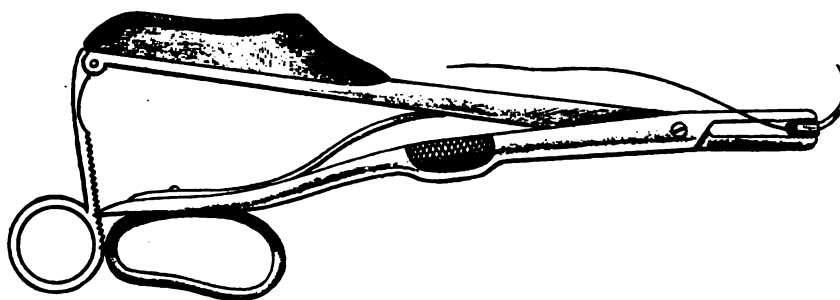

FIG. 87.—NEUGEBAUER'S NEEDLE-HOLDER.

Prolonged retention of the catheter is attended by danger of cystitis. It is better after the first two or three days to practise repeated catheterization every three hours day and night. If at the time of operation there be a vesical catarrh, or if this develop subsequently, it will be well to follow each catheterization with an injection of borated water, being careful not to produce too much distention of the organ, which is often much reduced in size. Catheterization should be continued for two days after the removal of the sutures, permitting urination upon the tenth or twelfth day.

Vaginal injections of sublimate solution may be used at this time night and morning. If a small aperture remain, touch the edges with the nitrate-of-silver stick, and spontaneous cicatrization will as a rule follow. If the opening is large, secondary union may be attempted by suturing together the granulating surfaces, having recourse again to the permanent catheter or to repeated catheterization. We should not resort to a second operation for at least a month after the first.

It is very important to keep the bowels free, but a restricted diet is not to be recommended.

If menstruation occurs shortly after the operation, as frequently happens, we simply renew daily the dressing of iodoform gauze placed in the vagina.

*Indirect Obliteration of the Fistula.*—This operation is applied in conditions where suture of a vesico-vaginal fistula offers no chance of cure. These conditions are found where there is an extensive slough of the urethro-vaginal septum, and where the vagina is largely filled up with cicatricial tissue, with marked alteration of the surrounding tissues. Adhesion between the fistula and the pelvis, complete loss of the anterior lip of the cervix—conditions which make wounding of the peritoneum during denudation probable—may also contra-indicate all experimental efforts at direct operation. These conditions determine total obliteration of the genital canal. In order, however, to obliterate the vagina without risking the production of hæmato-metra or retention of the menstrual blood, the opening between the bladder and the vagina must be of large size; it may even have to be increased in size. Obliteration of the vagina, which is the operation to be chosen, and which I shall describe, has received the name of colpocleisis; that of obliteration of the vulvar orifice as practised by Vidal de Cassis, and to which we are exceptionally obliged to resort, the name of episiorrhaphy, a better name than that of episiostenosis. It is easy to apply to these the principles which I shall indicate for occlusion of the vagina.

The honor of reviving the indirect operation belongs to Simon,<sup>48</sup> who has also established the technique.

*First Stage.—Denudation.*—We should try to locate the obliteration as high as possible, as this guards against incontinence better than where the denudation is carried to the neighborhood of the urethra. It will be necessary to bear in mind, however, that to secure union the denudation must be made in vascular tissue, and to establish this condition it may have to be carried completely to the vulva. Vidal de Cassis made a practice of denuding the labia majora, but the objection to that is that it is difficult to obtain complete anterior union. In operating, remove a ring of mucous membrane about seven-tenths of an inch broad, carrying the dissection from above downward, putting the parts on the stretch with the aid of the forceps. The dissection of the posterior wall will be facilitated by having an assistant place a finger in the rectum, while that of the anterior wall

tional case where the obliteration is very high in the vagina. The menstrual blood may excite vesical catarrh and the contact of the cervix with the urine produce a metritis. Sometimes we have a pyelonephritis, and very frequently vesical calculi.<sup>50</sup>

When the neck of the bladder is injured so as to cause incontinence of urine, obliteration of the vagina alone is not sufficient to prevent constant dribbling. For the relief of such cases, it has been proposed to transpose the office of a urinary reservoir from the bladder to the rectum. In addition to colpocleisis a recto-vaginal fistula is established. Baker Brown<sup>51</sup> first performed this operation on a patient presenting a vesico-vaginal and recto-vaginal fistula with almost complete obliteration of the vagina and destruction of the



FIG. 90.—JUXTA-CERVICAL FISTULA; VIVIFICATION.

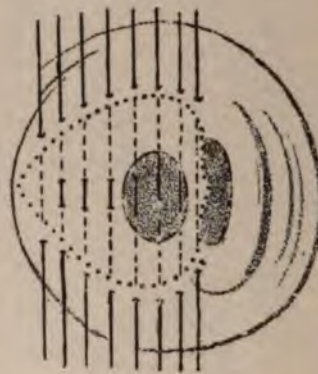

FIG. 91.—JUXTA-CERVICAL FISTULA; SUTURE.

neck of the bladder and urethra. Maisonneuve<sup>52</sup> in 1851 purposely produced a recto-vaginal fistula after obliteration of the vulva. In this case he hoped that the sphincter ani would retain the urine, which would of course have to pass per anum, but the fistula closed spontaneously, and an attempt to establish a perineal fistula was followed by death.

Rose<sup>53</sup> adopted this operation under the title of rectal obliteration of the vulva. He begins by establishing a permeable artificial recto-vaginal fistula a short distance above the anus, incising the recto-vaginal septum and carefully uniting the two mucous membranes. Cazin<sup>54</sup> and Schröder<sup>55</sup> have resorted to this operative procedure, which is not altogether free from danger. Serious complications have followed from the presence of intestinal gas and fecal matters in the vagina; further, we have in the recto-vaginal fistula itself a tendency



toward spontaneous obliteration. Nevertheless, Fritsch<sup>56</sup> knew of two patients operated upon by this method who passed their urine through the anus without the least inconvenience. One of these women, operated upon four years ago, was laundress in his clinic, and in no way suffered from the existence of her cloaca.

**CERVICAL FISTULÆ.**—Urinary fistulæ implicating the neck of the uterus are of two distinct varieties. In the first the fistula is simply tangential to the vaginal portion, which is more or less implicated in the destructive process. According to Jobert these should be included with vesico-vaginal fistulæ under the name vesico-utero-vaginal fistulæ and subdivided into two varieties, superficial and deep, according as the destruction of the anterior lip of the cervix is partial or complete. This nomenclature is, however, essentially defective. It is better, I think, to include these with fistulæ of the cervix under the name of juxta-cervical fistulæ, reserving the name intra-cervical fistulæ for perforations which are rather erroneously called vesico-uterine fistulæ. Juxta-cervical fistulæ are not to be confounded with fistulæ simply located in the neighborhood of the cervix which remains intact. One is in such a case sometimes obliged to incise the anterior lip in order to accomplish the denudation or even to remove a V-shaped segment (Fig. 79).

**I. Juxta-cervical Fistulæ (Syn. vesico-utero-vaginal).**—In the superficial variety, obliteration may be secured by a good denudation, but this offers here special difficulties, for posteriorly it must be to the sclerosed anterior lip of the cervix, which forms the inner boundary of the fistula. Anteriorly, the denudation must be carried to the upper part of the vesico-vaginal septum or even to the urethro-vaginal septum. The density of the tissues constitutes a very serious obstacle; it is better, especially, in the neighborhood of the cervix, to make a very large denudation, and without hesitating to remove cicatricial tissue which will interfere with union. It is better to vivify a very large surface than to have the result doubtful (Figs. 90, 91, and 92).

In the case of deep juxta-cervical fistulæ, we may not have room for denudation or to bring together the lips of the wound; denudation of the partially destroyed anterior lip presents special dangers from its proximity to the peritoneal vesico-uterine cul-de-sac, which may be fixed by cicatricial contraction. Hegar's<sup>57</sup> case in which he obtained direct union must be considered a happy exception and an example which it would be difficult to follow.

Deep juxta-cervical fistulæ which do not lend themselves to direct suture must be otherwise operated upon. The posterior lip of the cervix may be sutured to the anterior or vaginal lip of the fistula in such a way that the uterus opens into the bladder (Fig. 93). This operation might be called vesical hysterocleisis, to distinguish it from hysterostomatocleisis where the lips of the cervix are sutured together. In this operation the denudation should not be carried from the cervix to the vaginal wall, on account of the danger of wounding the peritoneum. The cervix may be turned completely into the blad-

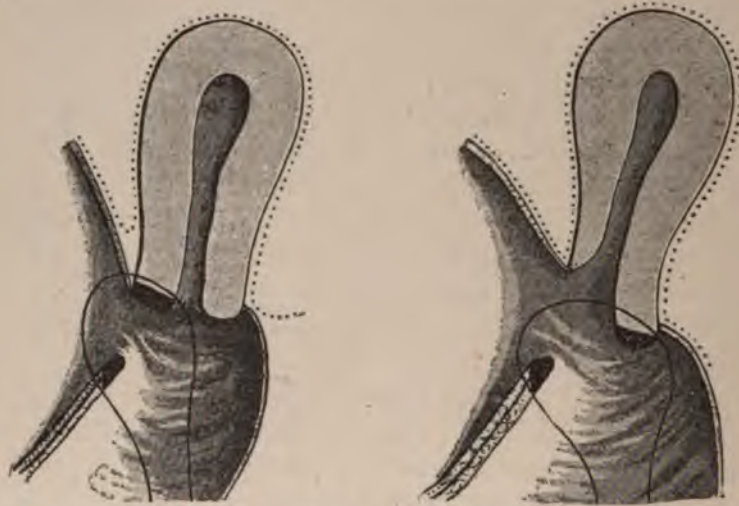

FIG. 92.—SUPERFICIAL JUXTA-CERVICAL FISTULA; VIVIFICATION. (Schematic.)      FIG. 93.—DEEP JUXTA-CERVICAL FISTULA. (Schematic.)

der, when the prominent posterior cul-de-sac may simulate a posterior lip. Denudation here would certainly penetrate the peritoneal cavity.

II. *Intra-cervical Fistulæ*.—According to A. Martin,<sup>58</sup> this variety is more frequent than is supposed, but it has a tendency to spontaneous recovery when not very large and when the ureter is not involved. As a first step, the orifice must be exposed by dilatation of the cervix with the laminaria tent. If the opening is small and the fistulous tract of considerable length, we may try cauterization with the red point of a thermo-cautery (or, better yet, a galvano-cautery) repeated several times at intervals of eight days. Many other caustics have been tried, among others the nitrate of silver. Neugebauer<sup>59</sup> has obtained by cauterization 15 recoveries in 133 cases, but he has also had one death from this method of treatment. If the



cauterizations fail, we shall have to have recourse to one of the two following operations for closing the fistula:

1. Denudation and suture.
2. Cystoplasty by dissection of the anterior portion of the cervix and suture according to Follet's method.

*Denudation and suture* were first successfully practised by Jobert of Lamballe (1849) in a case which was for a long time unique. Simon has done but one such operation. Several successful cases have been reported by Emmet,<sup>60</sup> Kaltenbach, Lossen, Martin, Müller,<sup>61</sup> Schröder,<sup>62</sup>

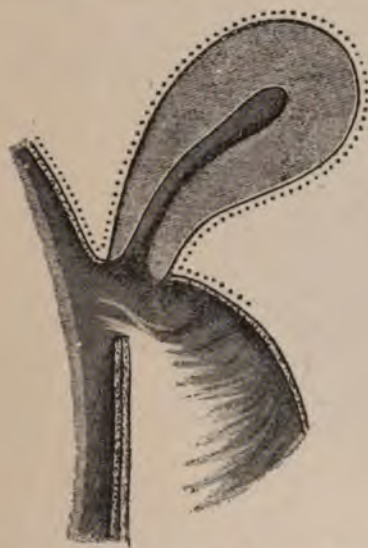

FIG. 94.—DEEP JUXTA-CERVICAL FISTULA. The posterior lip of the cervix and the posterior cul-de-sac are, as a result of retroversion of the uterus, situated upon a prolongation of the vesico-vaginal wall.



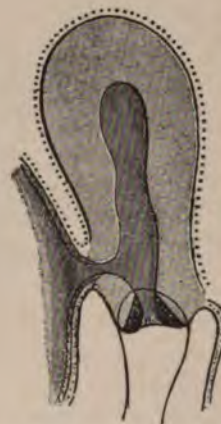

FIG. 95.—INTRA-CERVICAL FISTULA; HYSTEROSTOMATOCLEISIS. (Diagrammatic.)

Neugebauer,<sup>63</sup> Zweifel,<sup>64</sup> and Säger.<sup>65</sup> The last has resorted to an ingenious procedure, a veritable trachelo-syringorrhaphy analogous to Emmet's operation. The fistula opened laterally. He commenced by splitting the two lips of the cervix; then he sutured the side on which the fistula was located as in Emmet's operation; then, in order to establish an adequate cervical opening on the mucous lining of the cervix to the external mucosa, he sutured the other side.

When the fistula is very high and in the median line, access is difficult. Follet,<sup>66</sup> Wölfler,<sup>67</sup> and Champneys<sup>68</sup> have practised cystoplasty successfully with direct suture of the vesical perforation exposed by a preliminary operation. Follet first dilates the urethra so

When permanent cicatrization has been secured, the vesico-vaginal fistula, which is now some distance from the extensive denudation and transverse ureteral opening, is closed by sutures.

*Landau's*<sup>70</sup> *Operation*.—Landau also creates a vesico-vaginal fistula where one does not already exist, by an oval excision. He then passes a small elastic catheter into the ureter, securing it by passing its opposite extremity into the bladder through the urethra. Placing the patient in the genu-pectoral position, he then denudes the vaginal mucous membrane around the fistula. In closing the wound he passes his sutures in a direction parallel with the catheter, which is left in place for several days. Bandl<sup>71</sup> also has adopted a modified form of this operation in two cases. He obtained recovery after sev-

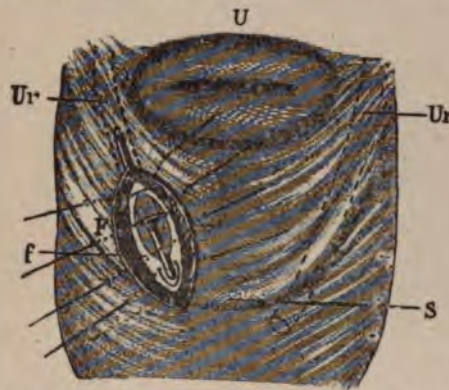

FIG. 97.—LANDAU'S OPERATION FOR URETERO-VAGINAL FISTULA. U, cervix; Ur, course of the ureter; S, fold of vagina corresponding to the inter-ureteric ligament; Ff, Vesico-vaginal fenestra through which may be seen the sound passing into the ureter.

eral attempts, but not without having, in one case, to replace his sutures, which penetrated the ureter.

*Schede's Operation*.—Schede<sup>72</sup> has performed the buttonhole operation, removing about four-fifths of an inch of the vesical mucous membrane, in the direction of the affected ureter. The ureteral fistula was found under a fold of mucous membrane at the bottom of a cicatricial depression in the neighborhood of an old fissure of the cervix. He sutured the vesical and the vaginal mucous membranes about the line of the excision, so as to prevent its reclosure; a catheter was then introduced through the artificial opening into the ureter, its opposite extremity being carried into the bladder and out through the urethra. After this, an annular denudation is done about the fistula, leaving intact in its immediate neighborhood a zone of mucous membrane of about three or four millimetres diameter. As a result,



after suturing, the edges of the fistula, covered with intact mucous membrane, were turned into the bladder, forming a gutter-like depression, at the extremity of which the ureter opened. Recovery followed after a series of complications.

There is another procedure analogous to denudation which has been resorted to twice by Professor Trélat<sup>73</sup> without catheterization of the ureter. It seems to me also that the preliminary formation of a vesical fenestra and the introduction of the ureteral sound is not as essential in this case as in Landau's operation.

*Operation by Splitting.*<sup>74</sup>—In a case of uretero-vaginal fistula where the patient had been operated upon already eleven times by the ordinary procedure, I was able to establish the diagnosis by

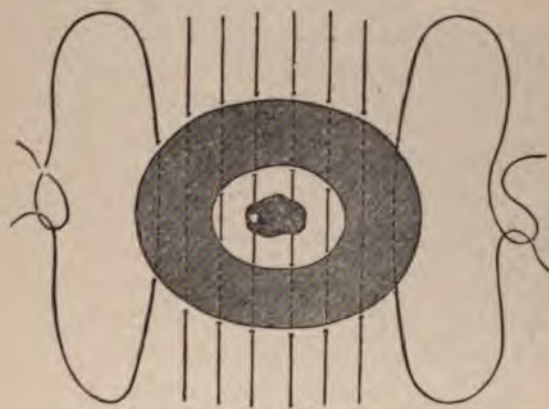

FIG. 98.—SCHEIDE'S OPERATION FOR URETERO-VAGINAL FISTULA. (Schematically drawn.)



FIG. 99.—OPERATION BY SPLITTING FOR URETERO-VAGINAL FISTULA.

introducing Pawlik's ureteral sound to the depth of twenty-one centimetres. The vesico-uretero-vaginal orifice was small, so that it would barely admit the hysterometer. I performed the operation of division recommended by Gerdy and applied by Blasius, Duboué, Collis, von Herff, Walcher, and others to the ordinary vesico-vaginal fistulæ. I believe that it served here a special purpose by allowing the replacement of the ureteral orifice in the bladder without danger of inclusion in the sutures. I proceeded in the following manner: Placing the patient in the genu-pectoral position, I made a transverse incision in the neighborhood of the fistula, carrying it about three-tenths of an inch beyond the fistula upon each side. I then made a vertical incision at each extremity, so as to give to the whole the form of the letter H (lying sidewise  $\text{H}$ ), and dissected up the margins of the transverse

incision for a distance of three-tenths of an inch, so as to obtain two small flaps from the septum. When the flaps were raised, the small orifice of the fistula was seen at the centre of the bleeding surface. On applying the one flap to the other above this opening, they came together without the least effort. They were carefully united by three deep silver-wire sutures and three superficial sutures. After suturing, the location of the fistula was marked by a small depression. The sutures were removed on the eighth day. Recovery was complete. This method has the advantage of extreme simplicity. In cases where the fistula is very large and the duplication very important we can bring the flaps together by the aid of pierced shot compressed over the wire.

Hergott, of Nancy,<sup>75</sup> without completely adopting this operation, has followed its main feature in dissecting out the ureter for the extent of three-tenths of an inch and turning it into the bladder. The ureter opened on one of the lips of the fistula, and was of a size which admitted a small bougie. In the case of a large uretero-vaginal fistula where you can obtain the exact position of the ureter, it is as well to limit the operation to this division of a single lip of the orifice. It frequently happens, however, as in my case, that at the time of the operation the orifice cannot be detected, so that it will be necessary to carry the division over the whole circumference of the fistula.<sup>76</sup>

2. *Method of Indirect Obliteration.*—This operation has been applied to uretero-vaginal fistulæ when direct denudation has failed. It is the only method which can be applied to uretero-cervical or uretero-uterine fistulæ. It consists in either the obliteration of the genital canal below the fistula or the extirpation of the kidney to which the perforated ureter belongs. The first plan would possess the fewest objectionable features were it possible to perform hysterostomatocleisis or obliteration of the vaginal portion of the cervix; but this occlusion, to be free from danger, would have to be lateral and not terminal. Now, we know that, on the contrary, the portion of the canal between the fistula and the bladder will tend to contract and to become obliterated.<sup>77</sup> Theoretically, we might attempt the production of an artificial vesico-cervical fistula, which would permit the evacuation of the urine accumulated in the uterus, or we might establish an artificial ureter in the place of the segment obliterated. Both of these attempts have been made by Zweifel without success. We must therefore renounce hysterocleisis, and substituted obliteration of the vagina, or colpocleisis, after the establishment of an artificial opening be-

tween this canal and the bladder. This is the plan which has been followed, too, by Hahn.<sup>79</sup> He carefully united the mucous membranes of the superior lip of the artificial opening and sutured the inferior lip to the posterior vaginal wall in order to assure permanency of the vesico-vaginal outlet. The patient's husband subsequently desired the reopening of the vagina, and the artificial vesico-vaginal fistula persisted, while the ureteral opening had spontaneously closed. Kehrer<sup>79</sup> has recently published an interesting observation: he very justly remarks that a mere incision is not sufficient to assure permanency of the opening between the vagina and bladder, but that it is necessary to excise a portion of the septum, a disk about four-fifths of an inch in diameter, and then carefully unite the mucosa of the bladder and vagina.

Obliteration of the vagina is consented to by women with reluctance and it frequently happens that after the operation they demand a reversion to the condition of their former infirmity. It is apparent that nephrectomy may be preferred in spite of the dangers of removing one kidney where the patient may already have a certain degree of unrecognized bilateral ascending nephritis. This operation was first proposed by Simon. It was done by Zweifel<sup>80</sup> in 1878, and then by Credé;<sup>81</sup> so that in 1889 at least eleven cases had been operated upon, including that of Treub.<sup>82</sup> Before determining upon the operation, it is very important to assure yourself of the condition of the other kidney. The urine should be taken from this kidney directly by catheterization of its canal, and examined chemically and microscopically.

*Gravity of the Operation; Operative Accidents; Results.*—I shall consider here only the direct operation for the ordinary urethro- and vesico-vaginal fistula. These operations can be considered absolutely benign, although it adds a little to the gravity if the fistula is near the cervix, and consequently near the uterine arteries, ureter, and peritoneum.

Verneuil<sup>83</sup> has published the proportion of cases in his practice in which operation has been followed by death. The number was 5 out of 80. We must call attention to the fact that the most of these cases antedated the period of antiseptics;<sup>84</sup> the percentage is at the present day much smaller. Hegar and Kaltenbach have lost but a single case in a series of 80.

Wounding of the posterior wall by the brutally forcible use of the speculum deserves mention only because it has once been observed by



Courty;<sup>85</sup> it is easy to see that peritonitis might follow such a procedure.

*Fatal primary hemorrhage* can result only in the most unfavorable circumstances, in the case of hæmophilia for instance. Horteloup<sup>86</sup> has reported a case from the wounding of an extraordinarily developed uterine artery. This is, however, exceptional, although in any case hemorrhage may be serious during the operation, either in the case of denudation of the lateral vaginal wall, where the veins are largely developed, or if the operation is done at a time when the slough has not yet separated, or finally if the vesical mucous membrane is invaded. Direct compression followed by suture are the best measures for its arrest. It constitutes, however, one of the conditions unfavorable for primary union.

*Secondary hemorrhage* takes place from the third to the fifth day. I consider it always due to some operative defect. The remedy is the tampon. If the hemorrhage is into the bladder, it might pass unperceived at first, and the cavity become distended with clots before it can be controlled. Fragments will be discharged by the urethra with distressing tenesmus, and the decomposition of the residue will be fatal to the success of the suture. We should aid their expulsion by frequent vesical irrigation, and, if the distention of the bladder is considerable, should not hesitate to dilate the urethra and to break up the clots with a blunt curette. Lastly, if the hemorrhage continue, it will be necessary to remove the sutures and search for the bleeding vessel *per vaginam*.

*Wounding or inclusion of the ureter* is evidenced by lumbar pains, vomiting, and fever. In this case we should hasten to remove the suspected suture, as the complication may be very grave. The suture may cut through the ureter, however, causing a sudden explosion of uræmic symptoms.

*The infectious complications*—phlebitis, pyæmia, lymphangitis, and diphtheria—formerly rare, are now quite the exception. Peritonitis may result from wounding of the peritoneum during denudation or by the sutures in the absence of antiseptic precautions, or where a concomitant pyelitis or cystitis produces subsequent infection of the wound.

*Calculi or calcareous incrustations* have formed in the bladder in the neighborhood of silver-wire or silk sutures which have cut through the tissues and fallen into the bladder. It should not be forgotten that, in the majority of patients suffering from fistula, the urine is

altered by sympathetic inflammation of the bladder, which may have extended to the pelvis or even to the substance of the kidney itself. These conditions favor the formation of calculi. As these are, however, always phosphatic and very friable, they are easily broken up and removed by the lithotrite.

The results of surgical interference are altogether remarkably satisfactory. It can be said that no case is absolutely incurable by either the direct or indirect method. It is true that this last procedure substitutes a deformity for an infirmity, or necessitates the sacrifice of one of the kidneys. Many failures are due to an imperfect diagnosis. I operated upon one woman upon whom eleven unsuccessful attempts had been made to obliterate a small fistula in the anterior vaginal wall. I satisfied myself that these failures were due to the fact that the ureter had opened into the fistula, and I then performed the flap-splitting operation by which the ureteral orifice was turned into the bladder; recovery was immediate.

*Incontinence of urine* often persists for a long time after complete union of the fistula, so that the patient continues to lose urine involuntarily, and does not believe in her recovery. A number of anatomical conditions will explain this result. Loss of tonicity in the vesical sphincter and of the muscular coat of the urethra from disuse may be mentioned, as this factor plays an important rôle in the normal retention of urine in the female.

Several lines of medical treatment have been followed to remedy this condition—injections of strychnine, the hot douche, electricity, etc. Schatz has recourse to a special pessary. All pessaries, and in particular that of Dumontpallier, may diminish the incontinence by light pressure upon the urethra. Undeniable success has been obtained by means of a small plastic operation for the purpose of bridging the urethra and partly effacing its calibre. The urine then accumulates until present in sufficient quantity to overcome the obstacle. Schröder<sup>87</sup> practised two lateral denudations with the object of elongating and displacing the canal of the urethra. Pawlik<sup>88</sup> removed two lateral cuneiform fragments in order to produce lateral traction upon the urethra, and bend it so as to diminish the patency of the canal. His method is as follows: Seizing the urethra with a tenaculum, he displaces it as far as possible to either side, marking the points which correspond to this displacement (Fig. 100). Having outlined his denudation he proceeds to make two parallel incisions between the points. The orifice is then drawn with a hook toward the clitoris,

and the point marked to which it can be displaced. The incision is then carried forward, taking care to give it a slightly concave shape interiorly, so that after the suture the external urethral orifice shall not be too constricted. Having completed the outline, denudation is done and tissue removed at the side of the urethra so as to give a somewhat deep wound; the sutures are then placed drawing the urethra toward the clitoris, the sutures being directed obliquely as they approach the urethral orifice, and at the posterior portion being

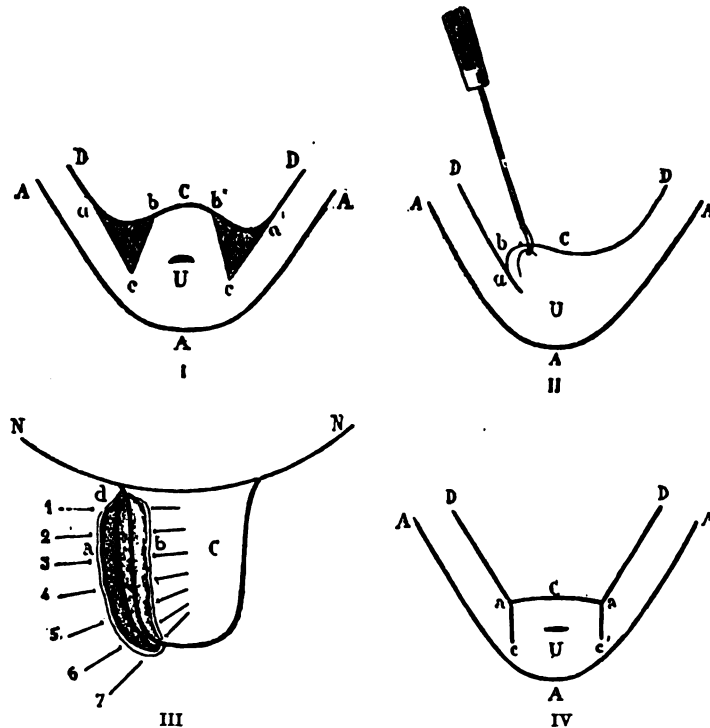

FIG. 100.—PAWLİK'S OPERATION FOR DIMINISHING THE CALIBRE OF THE URETHRA. I., Urethral region as seen when the patient is in the genu-pectoral position; II., extent of the denudation to be made, estimated by traction with a hook; III., denudation; IV., result obtained. A, Pubic arch; C, projection of urethral canal; D, posterior depression of the pubis; U, meatus urinarius; a, b, c, a', b', c', outlines of the juxta-urethral denudation.

inserted antero-posteriorly. Pawlik operates in the genu-pectoral position, and uses carbolyzed silk, powdering the line of his sutures with iodoform. He does the second operation upon the other side after cicatrization of the first, and recommends frequent emptying of the bladder. He has obtained several good results by this method.

FECAL FISTULÆ.—I include under this common title both recto- and entero-vaginal fistulæ.

*Recto-vaginal Fistula: Etiology.*—Delivery is the most frequent cause. Compression is not, however, the determining cause, as in the case of urinary fistula. Recto-vaginal fistulæ are a more immediate result of traumatism; they ordinarily depend upon an extensive rupture of the perineum cicatrized inferiorly in the location of greatest depth, but leaving a perforation above where the thinness of the septum permits the two mucous membranes to come into contact and to unite in such a manner as to insure its permanency.

Among the rarer causes are: Wounds of the vagina by the forceps or cephalotribe, gangrene of the septum due to prolonged retention of the head, and direct traumatism by a foreign body violently introduced or retained for a sufficient length of time to produce ulceration. Finally, ulceration due to various other causes, such as abscess affecting either the vagina or rectum so as to produce an abnormal communication between them. These perforations are sometimes above the sphincter.<sup>89</sup> Dermoid cysts and the cysts of extra-uterine pregnancy if situated in Douglas' cul-de-sac and invaded by suppuration may produce an opening between the vagina and rectum by evacuating into both simultaneously. These fistulous tracts are not, however, counted in the class of fistulæ proper, previous to the cicatrization of their margins.

*Pathological Anatomy.*—I shall here consider only those fistulæ which can be called cicatricial, excluding such abnormal recent communications as are due to fresh wounds, or such as are of cancerous origin, where the fistula is but a phenomenon consecutive to a pathological process; also purulent fistulæ in the stage of evolution.

Verneuil classifies fistula from the standpoint of location, as: Recto-vulvar, the orifice being on the vulva or fourchette; inferior recto-vaginal, the orifice being in the lower part of this canal; and finally, superior recto-vaginal, in which the fistula opens in the vicinity of the cervix in the posterior cul-de-sac. These are rare and usually consecutive to the evacuation of an old collection in Douglas' cul-de-sac.

The dimensions are variable. Recto-vulvar fistula commonly consist of but a small opening; the fistulæ of the inferior part of the vagina also are often very narrow, the septum being at times thinned at a certain point so that they are apparently merely punched through, and are frankly ostial or labiform or in other cases canaliculated, having an oblique direction in the substance of the wall, their vaginal orifice being at times concealed by a kind of valve formed by the posterior vaginal border which is more or less irregular and

serrated. Fistulæ opening in the posterior cul-de-sac may have very large dimensions, being often consecutive to a large slough caused by the pressure of a tumor which subsequently opened into the two canals. I have observed one in a case of fœtal cyst which would admit the thumb. When the fistula consists of a canal, it is the vaginal mucous membrane which is reflected and lines it.

The margins of the fistula are ordinarily hard, and sharply defined. Cicatricial bands may also divide the vagina connecting these with vesico-vaginal fistula due to the same difficult labor.

*Symptoms and Diagnosis.*—The passage of gas and fecal matters is the pathognomonic sign for the clinician, and the most distressing symptom for the patient. The discharge of these matters is not, however, absolutely constant, and may fail altogether if the direction of the fistula be oblique and the stools solid. With diarrhœa, however, it is always present. An intense vaginitis develops where the phenomenon is constant. With the finger one is able to demonstrate a recto-vaginal fistula if it have any size; while the speculum, aided by the sound and the rectal touch, is always sufficient for its discovery. Sims' position is the most convenient for this examination. If necessary, an enema of milk may be made to filter through the orifice, where it is situated behind a fold or hidden in a cicatrix.

*Prognosis.*—We have here a condition which is not very amenable to treatment, even when it is of apparently slight importance; for the difficulties in the way of recovery do not depend upon the extent of the lesion. The most difficult cases are those complicated with multiple cicatrices in the vagina.

Cases of spontaneous recovery have been reported. In such cases there has been an error in diagnosis, the pretended fistula being merely a granulating wound. A perforation with cicatrized margins does not recover by the efforts of nature, or, better expressed perhaps, it is itself an example of imperfect but complete spontaneous recovery.

*Treatment.*—Cauterization may be tried in the case of very small fistulæ, especially if the canal is of considerable length, and obliquely situated in the substance of the recto-vaginal wall. Nitrate of silver or the thermo-cautery may accomplish obliteration of openings left by previous sutures. The great mobility of the septum favors concentric retraction of the margin of the fistula. Verneuil<sup>90</sup> proposes immediate secondary union, as in the Italian procedure (Amabile) for vesico-vaginal fistula.

For perforations of considerable size, recourse must be had to denu-



dation and suture. The obstacles to the success of the operation are here much greater than in the case of the urinary fistula. The principal danger is that of infection of the wound with gas and the contents of the rectum. It is only by a very large and very exactly apposed surface that success can be obtained.

Operation may be attempted from three directions—the vagina, the rectum, and the perineum.

1. *Operation by the Vagina.*—This is the usual procedure, especially in fistulæ not complicated by cicatrices which deprive the vagina of distensibility. As a rule, it is easiest to attack the fistula from this direction, the vulva being more distensible than the anus, behind which the coccyx is an obstacle. The mucous membrane of the vagina is also firmer, it stands the denudation better, and bleeds less; the suture is also less exposed to infection.

Purgatives and baths should be given as preparatory treatment preliminary to the operation; the patient placed upon a low diet, and thorough antisepsis of the vagina and rectum attended to. To these should be added intestinal antisepsis by the administration of naphthol and the salicylate of bismuth.

The patient is placed in the dorso-sacral position, the vagina is exposed by a flattened speculum superiorly and lateral retractors. The margins of the fistula are seized and fixed by the forceps. The recto-vaginal septum may be elevated by the finger of an assistant or by a rectal tampon of iodoform gauze. It is better that the surgeon should not insert his fingers into the rectum at all, on account of the danger of infection.

Denudation should be carried to a considerable depth, and the lining of the canal should be dissected out up to the rectal orifice. On passing the sutures, these should exclude the rectal mucous membrane underlying the whole extent of the wound, which has the form of a funnel. Afterward, superficial sutures should be inserted, taking up only the vaginal mucous membrane and alternating with the preceding. It is better to use silver-wire sutures than silk, as these are more easily kept aseptic. Finally, the extremities of the sutures should be massed and wound about a rubber tube. The line of suture is placed in the direction which presents the least tension. In the case of a large perforation, this is generally transverse. In special cases it is necessary to resort to liberating incisions or even to autoplasty with flaps obtained by splitting the septum. Finally, if the perforation is very large and in the immediate vicinity of the cervix, we may have to follow the

example of Simon—denude the anterior cervical lip and unite it with the inferior lip of the fistula. The menstrual blood will now be discharged into the rectum.

2. *Operation by Rectum*.—Fistulæ located in the upper part of the vagina sometimes resist all efforts toward obliteration by this passage (Simon). In some cases, too, the recto-vaginal fistula coexists with a vesico-vaginal, and the incision of the cicatricial masses necessary to expose the rectal perforation may result in incontinence of urine by allowing relaxation of the vaginal walls. It will be better in these cases to attack the fistula from the rectum.

The woman is placed in the genu-pectoral or in the Sims position. As a preliminary measure, forced dilatation of the sphincter ani must be practised. Having overcome its resistance, the rectal cavity is exposed with a short speculum and retractors, and the borders of the fistula are seized and immobilized by the forceps and tenacula. Continuous irrigation is of service in removing the blood during denudation. The operation is aided by the finger in the vagina. The suturing is to be done in a special manner. We follow Simon's example, inserting the needle in the immediate vicinity of the rectal wound, directing it in such a way that it will emerge into the vagina one-fifth of an inch beyond the margins of the perforation. Sometimes it will be easier to place the suture per vaginam by an inverse order of procedure. Care must be taken to avoid the inclusion of the rectal mucous membrane in the wound, where it has a tendency to insinuate itself. We should employ silver wire and rubber tubing, as in the case of the vaginal suture. The extremities of the wires are placed in the rectum and covered by a strip of iodoform gauze, which projects through the anus.

*Operation by the Perineum*.—The fact of the existence of this operative procedure is an index of the great difficulty encountered in obliteration of the recto-vaginal fistula by what might be called the more direct means of access. Saucerotte<sup>91</sup> first did this operation, in 1798; the procedure did not, however, become general. Isolated cases of section of the perineum, with or without immediate perineorrhaphy have been performed by Ricord,<sup>92</sup> Dumarquay,<sup>93</sup> Baker Brown,<sup>94</sup> Richet<sup>95</sup> practised the operation first in France, and Simon<sup>96</sup> in Germany. More recently the method has had many advocates.<sup>97</sup>

It is necessary to distinguish two varieties of cases—those in which the perineum is intact, and those in which it is ruptured or imperfectly cicatrized.

Where the perineum is intact, its firmness and resistance may make it difficult to reach the fistula from the vagina; it will be hidden, so to speak, by the projection of the perineum, denudation and suture of the abnormal opening cannot be accomplished properly, and the operation will fail. It certainly seems a very radical procedure to deliberately cut through any extent of healthy tissue; nevertheless it is often the only thing to be done to secure reunion. The fistulous tract should be dissected out carefully, all the cicatricial tissue removed, and the parts immediately sutured by one of the operations to be later described (see chapter on Rupture of the Perineum).

Some surgeons have proposed to limit this operation to vertical section of the perineum, and to confide the work of cicatrization to nature, or to perform a later supplementary operation. It is evident that this method is very inferior to complete repair at a single séance.

In the case of ruptured perineum, operation for recto-vaginal fistula is to be combined with denudation and suture for the rupture. Lawson Tait's method by flap-splitting merits to be first tried on account of its simplicity. We should here, as in the preceding case, excise the fistulous tract.

The dressing consists in the application of iodoform and antiseptic compresses renewed daily. It will be necessary to catheterize the patient during the first few days, in order to prevent the discharge of urine over the vulva and sutures.

*After-treatment.*—Is it necessary to constipate the patient? Several authorities maintain that it is, and give opium for from ten to twelve days after the operation, trusting that by this time the cicatrix will be strong enough to resist solid stools. Other surgeons, dreading the effect of this ordeal, prefer to administer laxatives. In this case, however, the liquid matters are apt to enter the line of the sutures and infect the wound. Hegar recommends the following, which seems to be a judicious plan. He thoroughly purges the patient before the operation, then puts her upon a rigid milk and broth diet during the first three days; on the evening of the fourth day he gives a small dose of calomel, and the following morning a glass of purgative mineral water; after the second stool he arrests further evacuations by a little opium. He repeats the treatment every forty-eight hours.

Metallic sutures are left in place for fifteen days if they do not cut through. They are always to be removed from the side where they are twisted and fixed. Where silk sutures are used, they become

infected at the end of eight days, and cannot be retained much longer without provoking inflammation.

**ENTERO-VAGINAL FISTULÆ.**<sup>98</sup>—We here include all communications between the vagina and the intestine, the rectum excepted. According to their size and the quantity of the matters to which they give passage, such a fistula may be called an abnormal vaginal anus or a stercoro-vaginal fistula. One of the first of the cases published was by MacKeever.<sup>99</sup> Others followed by Roux,<sup>100</sup> Casamayor,<sup>101</sup> Ashwell,<sup>102</sup> Breitzmann, Simon, Demarquay,<sup>103</sup> and others. L. H. Petit<sup>104</sup> has collected all the cases scattered through literature, and published them in an exhaustive monograph upon the subject.

*Etiology.*—In the great majority of cases the lesion originates in rupture of the posterior cul-de-sac during labor. An intestinal loop passes through the perforation, becomes adherent, and sloughs more or less completely either by the rapid process of strangulation or more slowly by ulceration. Direct traumatism may produce it, but this cause is excessively rare. The same is true of wounds made by the surgeon during operations, such as vaginal hysterectomy. Suppuration of a dermoid cyst or of the cyst of extra-uterine pregnancy opening into the vagina or intestine are exceptional causes. As to the perforations due to cancer, these do not belong to the list of permanent lesions, to which this study is limited.

*Pathological Anatomy.*—The posterior cul-de-sac is the almost exclusive location of this abnormal opening. Breitzmann<sup>105</sup> and Dahlmann<sup>106</sup> have, however, seen a fistulous opening in the anterior cul-de-sac. The lower part of the ileum is the portion of the intestine most often implicated; fistulæ of the sigmoid flexure are also observed. The aperture is apt to be very large where the entire intestinal loop sloughs, or it may be double, separated by a spur; this is, however, rare. At other times it consists merely of a small hole. Cicatricial bands are sometimes found in its vicinity, producing contraction of the vaginal canal. The cervix will be altered by metritis provoked by the constant infection of the vagina, which will be itself in an inflamed condition.

The lower segment of the intestine tends to atrophy and to become obliterated; in the case reported by Casamayor it had been transformed into a solid band. Sometimes we find coincident vesico-vaginal fistula.

If the fistula is completed by the intermediation of a cystic cavity, it may be called an ileo-cysto-vaginal fistula (Petit).

*Symptoms.*—Where the aperture is very large, the greater part, if

not the whole of the fecal matters may be passed into the vagina. In a word, there then exists a vaginal anus. The discharges appear about two hours after eating, and have the appearance of partially digested food mixed with bile, and the consistence of *purée*. The character of the stools and the time of their discharge are valuable indications of the site of the intestinal perforation. The vaginal opening can be detected by the touch or is easily discovered by exposure with the speculum and retractors, placing the patient successively in various positions.

Where the perforation is very small, sometimes several examinations may be necessary for its discovery.

Menstruation is often suppressed. This has been attributed to impairment of the general health. The patient often suffers from inanition due to imperfect absorption of food. MacKeever cites a case, however, in which the woman became pregnant.

A very small fistula may recover spontaneously under the influences of good hygiene and minute attention to cleanliness. If the perforation is large, the lesion is usually permanent and the patients die of exhaustion. Petit, however, cites two exceptional cases where, after the sloughing of a loop of the small intestine, recovery followed.

*Diagnosis.*—This depends first upon the existence of fecal matters in the vagina; when assured of the existence of an abnormal communication, it remains to determine its precise location. In searching for the aperture, the probe is carried into the folds of the mucous membrane. If not found, the cervix may be dilated and the examination extended.

The site of the intestinal perforation will be determined by the character of the matters discharged. Where the small intestine is implicated, these will be liquid, and of a greenish or yellowish hue; they will also present undigested food, such as the leguminous foods, which are not attacked by the digestive juices. The stools appear in from two to three hours after eating where the perforation is in the terminal part of the ileum. Where the discharge occurs earlier, the site of the perforation is supposed to be higher up. Where the discharge is later, of a more nearly solid consistency, and having a fecal aspect, the perforation may be in the sigmoid flexure.

We should examine with care into the condition of the orifice, guarding against the error of regarding the neighboring uterine cervix as a second fistulous tract. Where there are two openings separated by a spur, the upper one is the one which gives passage to the



discharges; the direction and the permeability of the two openings should be ascertained by careful probing with a flexible scund. If the vagina is too narrow to admit of this examination, injections of milk may be used or progressive dilatation in one or two séances with section of the cicatricial bands. Rectal touch assists the probe in determining the intestinal aperture, as it assures us at least of its location beyond the reach of the finger.

*Treatment.*—Where we have a very small fistula with only a slight discharge of fecal matters, and evidently implicating the intestine laterally, we may try cauterization with the thermo-cautery, as in the case of recto-vaginal fistulæ. After several ineffectual efforts, we can then resort to denudation and suture.

When the perforation is terminal and the whole of the matters are passed into the vagina, we have quite a different state of things. The operative plan here indicated is that which has been followed with success by O. Weber and C. von Heine.<sup>107</sup> It consists in the re-establishment of the digestive tube by section of the spur so as to transform the vaginal anus into a stercoral-vaginal fistula; then the obliteration of this by denudation and suture.

For section of the spur, these authorities used Dupuytren's enterotome. Verneuil recommends simple long catch forceps; in order to render the compression less forcible and the sloughing less rapid he advises covering the jaws of the forceps with rubber tubing and then increasing the compression gradually from day to day by means of the ratchet catch on the handles.

In case we cannot obtain a result by this method, we are, I believe, justified in performing laparotomy in order to detach the two adherent portions of intestine from the vaginal cul-de-sac, suture the latter, then vivify and unite the two segments of intestine. This operation is the only rational procedure for an entero-uterine fistula. If the inferior segment is obliterated or much contracted, the superior segment may be united to the most accessible portion of the large intestine; the advances of abdominal surgery at the present day having made practical this procedure, which when inaugurated by Roux<sup>108</sup> was considered a rather venturesome operation.

The procedure conceived by Jobert is fraught with quite as much danger; it consists in detaching the superior segment, and inserting it through an opening in the recto-vaginal septum, thus bringing it into the rectum.

Colpocleisis or obliteration of the vagina below the fistula, after

having created a large communicating opening between the vagina and rectum, was suggested to Simon by his analogous operation for the cure of vesico-vaginal fistula. This can only be serviceable after previous obliteration of the uterus by hysterostomatocleisis.

Casamayor's<sup>109</sup> operation is preferable. It consists in the production of a passage for the transmission of matters into the rectum, below the vaginal fistula. To obtain this result he introduces one of the blades of a long curved forceps into the intestine through the fistula, the other blade he introduces into the rectum, he then brings the two together and after assuring himself that nothing is included between them but the walls to be divided, they are closed. A slough is the result, and after its separation the fecal matter passes directly into the rectum. In one case, however, the discharge by the vagina continued and the patient succumbed a month later.

Verneuil<sup>110</sup> has proposed a modification of Casamayor's operation, which is as follows: 1st, by the help of a curved trocar, he perforates the recto-vaginal wall about one-fifth of an inch below the fistula, and passes a rubber tube through the opening made; 2d, in the same way he perforates the ileo-rectal wall about one inch above the first puncture, passing through it a second rubber tube; 3d, he unites the two rectal ends; this forms a loop whose two ends pass out through the vagina, one by means of an artificial anus, the other below it, leaving between them the portion of wall which is to be divided. The rubber tubes are now tightened, and cut through the tissue.

Verneuil has not yet had occasion to put his ingenious method into practice. We therefore do not know whether the establishment of a rectal opening is sufficient to induce obliteration of the vaginal perforation.

#### BIBLIOGRAPHY AND NOTES.

1. Facts of this nature are cited in the classical works of Desault, Richerand, Boyer, Rokitansky, and others.
2. Morand and Jobert (de Lamballe) have reported instances of it.
3. L. Tait has observed four such cases (cited by Schröder: *Mal. des Org. Gén. de la Femme*, French transl., 1886, p. 519). Schröder (ibidem) has noted a case of perforation produced under his immediate observation.
4. Verneuil: *Mémoires de Chir.*, vol. i., p. 933.
5. Hegar and Kaltenbach (*Traité de Gyn. opér.*, French ed., p. 498) state that but nine such cases have been published. Bérard was the first author who put a case on record.
6. Deroubaix: *Traité des Fistules Uro-génitales de la Femme*.

7. Max: *Annales de la Soc. Anatomopath. de Bruxelles*, vol. iii., p. 18, 1860.
8. Pozzi: *Bull. de la Soc. de Chir.*, February 23d, 1887.
9. Freund: *De Fistula Uretero-uterina Conspectu Historico*, Vratisl., 1860, and *Klin. Beiträge z. Gyn. v. Betschl u. Freund*, Breslau, 1862.
10. Verneuil: *Loc. cit.* (4), p. 779.
11. Kroner: *Arch. f. Gyn.*, Bd. xix., p. 149.
12. Nélaton: *Pathologie Chirurgicale*, vol. v., p. 485.
13. Freund: *Klinisch. Beiträge zur Gynäk.*, 1882, p. 84.
14. Nélaton: *Pathologie Chirurgicale*, vol. v., p. 507.
15. Sev. Pinæus: *Opusc. Physiol. et Anat.*, Paris, 1597.
16. V. Roonhuysen: *Heelkonstige Aanmerkingen betr. de Gebrekken der Vrowen*, Amsterdam, 1663. This treatise was translated into English in 1676: *Philosophical Trans.*, vol. xi., p. 621. In the eighteenth century Fatio, of Basle, and Voelter again attempted the suture and failed.
17. J. H. Petit: *Traité des Maladies Chirurgicales*, Paris, 1790, vol. iii., p. 87.
18. Choppart: *Traité des Mal. des Voies Urin.*, Paris, 1821.
19. This history was treated by Rochard's master-hand: *Histoire de la Chir. Franç. au XIXe Siècle*, Paris, 1875, pp. 387-394, 839-843. See also: Jobert (de Lamballe): *Mémoires sur les Fistules Vésico-Vaginales et sur leur Traitement par une Nouvelle Méthode Opératoire*. *Gazette Médicale de Paris*, 1836, p. 193. Velpeau, *Nouveaux Éléments de Médecine Opératoire*, 2d edition, 1839, vol. iv., p. 433.
20. Lallemand (de Montpellier): *Réflexions sur le Traitement des Fistules Vésico-vaginales*. *Archiv Gén. de Méd.*, April, 1825, 1st series, vol. vii., p. 481. The lifting sound has also been described and illustrated by Sédillot and Legouest: *Traité de Médecine Opérat.*, 1870, vol. ii., p. 552, fig. 561. Deville (Thèse de Montpellier, 1833, No. 107) published two cases of cure by Lallemand's method. Serre (*Mém. sur l'Empire de la Sonde érigée dans le Traitement des Fistules Vésico-vaginales*. Travail lu à la Soc. de Méd. de Montpellier le 15 juin 1840; *Gaz. méd. de Paris*, 1840) asserts, on the other hand, that in fifteen cases collected in twelve years in the Hôpital Saint-Eloi, in Lallemand's service, he counted five deaths and not one cure. However, shortly after, Bréchet (*Gaz. Méd.*, 1840, p. 651) read a report before the Academy of Sciences on a treatise by Lallemand, in which he admitted the fact of seven cures having been obtained in fifteen operations!
21. Velpeau: *Nouveaux Éléments de Médecine Opératoire*, vol. iv., p. 440.
22. Laugier: *Nouvel Instrument pour la Réunion des Fistules Vésico-vaginales*. *Journal Hebdomadaire*, 1829, vol. v., p. 420. This instrument is described and illustrated by Sédillot and Legouest: *Loc. cit.*, vol. ii., p. 552, fig. 562.
23. Jobert (de Lamballe): *Mémoire lu à l'Académie des Sciences*, February 4th, 1836 (*Gazette Médicale*, 1836, vol. iv., p. 225) and report by Blandin: *Bull. Acad. de Médecine*, March 27th, 1838, vol. ii., p. 581; *Traité de Chirurgie Plastique*, Paris, 1849, vol. ii., p. 409; *Traité des Fistules Vésico-utérines, Vésico-utéro-vaginales*, etc., Paris, 1852.
24. Velpeau: *Loc. cit.* (20), vol. i., p. 702.
25. Leroy d'Étiolles: *Moyens Nouveaux de Traitement des Fistules Vésico-vaginales*. *Comptes Rendus de l'Acad. des Sciences*, August, 1842.
26. Gerdy: *Revue Scientifique et Industrielle*, 1841, vol. v., p. 454.
27. Jobert (de Lamballe): *Bull. de l'Acad. de Méd.*, Meeting of March 16th, 1847, vol. xii., p. 492. *Traité de Chirurgie Plastique*, Paris, 1849, vol. ii., p. 242. Malgaigne: *Manuel de Méd. Opér.*, 7th ed., p. 769. Monteros: *Essai sur le Traitement des Fistules Génito-urinaires chez la Femme*. Thèse de Paris, 1864.
28. Robert (*Gaz. des Hôp.*, 1859, pp. 1 and 5) describes the method devised by Bozeman, in the operations performed in the Paris hospitals. Bozeman: *Remarks on Vesico-Vaginal Fistula*, etc., 1856. *Annales de Gyn.*, vol. vi., p. 106.

28. M. Sims: On the Treatment of Vesico-vaginal Fistula. Amer. Journ. Med. Sci., January, 1852. Silver Sutures in Surgery, New York, 1856.

29. Hayward, of Boston: American Notes, 1839, xxiv., p. 283. Boston Med. and Surg. Journ., 1831.

The metallic suture with lead wire had already been used by Mettaner, of Virginia (Follin). But, as a matter of fact, the freshening of a large surface by Hayward, and the metallic suture by Mettaner, had passed altogether unnoticed when Sims united them with other particulars into what constituted his method. No one should seek to lessen the merit of this genuine originator.

Regarding the question of priority of these procedures consult: A. Verneuil: Des Perfectionnements Apportés à l'Opération de la Fistule Vésico-vaginale par la Chirurgie Américaine. Gaz. Hebdom., 1859, p. 121. Hergott: Études Historiques sur l'Opération de la Fistule Vésico-vaginale et Examen de quelques Perfectionnements Récents dont elle a été l'Object, 1864. Follin: Examen de quelques nouveaux Procédés Opératoires pour la Guérison des Fistules Vesico-vaginales. Arch. Gén. de Méd., 1860, 5th series, vol. xv., p. 450.

30. Verneuil: Note sur deux Fistules Vésico-vaginales Opérées et Guéries par le Procédé Américain. Bull. de l'Acad. de Méd., 1860, vol. xxxvi., p. 173. Nouvelles Observations de Fistules Vésico-vaginales, suivi de Remarques sur les Procédés Américains. Arch. Gén. de Méd., 1862, 5th series, vol. xix., p. 48. Des Fistules Vésico-vaginales d'un Abord Difficile, Moyens Propres à Surmonter cette Complication. Bull. de Thérapeutique, 1862, vol. lxii., pp. 442-498. Bourguet, d'Aix: Procédé Simple pour Abaisser la Cloison Vésico-vaginale. Bull. de Thérapeutique, 1862, vol. lxii., p. 72. Horaud, of Lyons: Remarques sur l'Opération de la Fistule Vésico-vaginale par la Méthode Américaine, Suture Moniliforme de M. Desgranges, Trois Succès. Bull. de Thérapeutique, 1863, vol. lxix., pp. 61, 113, 207. Courty, of Montpellier: Six Opérations de Fistules Vésico-vaginales par la Méthode Américaine, Toutes Suivies d'une Guérison Immédiate, 1865. Six Nouvelles Opérations, etc., 1867.

31. For description of American methods consult: Fl. Churchill: Traité pratique des Maladies des Femmes, French transl., Paris, 1871, p. 967. A. Le Blond: Traité Élémentaire de Chirurgie Gynécologique, Paris, 1878, p. 405 et seq.

32. Baker-Brown: Surgical Diseases of Women, pp. 112-174, London, 1861.

33. Simpson: Clinical Lectures on Diseases of Women, pp. 21-40, Amer. edit., Philadelphia, 1863.

34. Simon: Ueber die Heilung der Blasenscheidenfist. durch blutige Naht, Rostock, 1862. Deutsche Klinik, 1868, Nos. 45 and 46.

35. Vidal de Cassis: Oblitération de l'Orifice du Vagin pour le Traitement de la Fistule Vésico-vaginale. Annales de la Chirurgie Franç. et Étrang., 1844, vol. ii., p. 208. This surgeon thought the failure of the fistula operation was due to the diminished capacity of the bladder, and in order to furnish the urinary reservoir a sort of supplementary cavity he proposed to suture the labia majora. He failed. A. Bérard likewise had a failure by retention, followed by death. The communication to the Academy of Medicine provoked a lively discussion. Comp. A. Bérard: De l'Oblitération du Vagin Appliquée au Traitement de la Fistule Vésico-vaginale; Méthode de Traitement par Infibulation ou Oblitération du Vagin. Bull. de l'Acad. de Méd., vol. x., p. 407. Meeting of February 4th, 1845. Discussion, meetings of February 18th and 25th. and March 4th. Ibidem, pp. 413, 427, 455. Vidal de Cassis: Exposé de la Discussion Académique sur l'Oblitération du Vagin pour Guérir les Fistules Vésico-vaginales, Méthode Indirecte. Annales de la Chir. Franç. et Étrang., 1845, vol. xiv., p. 5.

36. Quoted by Hegar and Kaltenbach, loc. cit. (5), p. 500.

37. Amabile: La Fistola Vesico-vaginali, Naples, 1876; Considérations sur le



Traitement des Fistules Vésico-vaginales, Gand, 1876. For a detailed description of the methods see Le Blond: *Traité Élémentaire de Chirurgie Gynécologique*, Paris, 1878, p. 389 et seq.

38. For an illustration of Bozeman's couch see Le Blond, loc. cit., p. 418.

39. Neugebauer, Jr. (*Arch. f. Gynäk.*, 1889, Band xxiv., p. 147, Heft 3, pp. 411 and 421) illustrates the apparatus used by his father; he always operated in the genu-pectoral position.

40. Courty: *Gaz. des Hôp.*, May 26th, 1877.

41. Blasius: *Handbuch der Chirurg.*, i., p. 460, 1839-42. Many authors wrongly attribute the invention of the method of splitting to Maurice Collis (Dublin Med. Journal, May, 1861), whose treatise was reviewed by Azam (*Journal de Médéc. de Bordeaux*, August, 1861, p. 356). L. Tait (*Amer. Journ. Obstet.*, October, 1889, p. 1,044) declares that he was ignorant of this paper when he invented his procedure. The method was first employed in Germany, after Blasius, by von Herff (*Zur Behandlung der Harnröhren-Scheidenfisteln in Der Frauenarzt*, 1887, Heft 1).

42. Duboué, of Pau: *Mémoire sur l'Emploi d'un Nouveau Procédé Autoplastique, ou à Lambeaux, dans l'Opération de la Fistule Vésico-vaginale*. *Mémoires de la Soc. de Chir.*, 1864, vol. vi., p. 417.

43. Von Herff (loc. cit. [41]) also first repaired a urethro-vaginal fistula. Säger: *Einige geschichtliche und technische Bemerkungen zur Lappenperineorrhaphie*. *Centr. f. Gynäk.*, 1888, No. 47. Fritsch: *Ueber plastische Operat. in der Scheide*. *Centr. f. Gyn.*, 1888, No. 47. G. Walcher: *Die Auslösung der Narben als Methode der Plastik*. *Centr. f. Gyn.*, 1889, No. 1.

44. Lannelongue: *Nouveau Procédé de Traitement des Fistules Vésico-vaginales*. *Bull. Soc. de Chir.*, 3d series, vol. ii., pp. 106-111, March 5th, 1873.

45. Houzel, of Boulogne-sur-mer: *Gaz. Médicale de Paris*, January 14th, 1888.

46. Polaillon: *Communication faite à la Société Obstet. et Gynéc. de Paris*, May 9th, 1889. *Archives de Tocologie*, 1889, p. 474.

47. Fritsch: *Ueber Plastik der weiblichen Harnröhre*. *Centr. f. Gyn.*, 1887, No. 30. In cases of complete destruction of the urethra, he reconstructed this canal by utilizing two flaps taken from the labia minora, whose pedicles corresponded to the crura of the clitoris.

48. Simon, of Heidelberg (Simon, having successively taught at Rostock and Heidelberg, is quoted by different authors as of one or the other of these cities): *Historisches über den operativen Verschluss der Scheide durch Vereinigung der Scheidenwandungen (Kolpokleisis)*, etc. *Goschen's Deutsche Klinik*, 1868, Nos. 45 and 46.

49. Fritsch: *Centr. f. Gyn.*, 1888, No. 49.

50. Neugebauer: *Centr. f. Gyn.*, 1883, No. 9. The calculus was extracted and the vagina again closed. Bergmann: *Centr. f. Gyn.*, 1888, No. 50. Case of phosphatic calculus. Death of uræmia due to an interstitial nephritis. Baas: *Centr. f. Gyn.*, 1889, No. 21. The phosphatic calculus, first developed in the obliterated vagina, had subsequently passed into the bladder, through the large fistula which had necessitated the colpocleisis. It was extracted after dilatation of the urethra.

51. See Malgaigne and Le Fort: *Manuel de Méd. Opér.*, 9th ed., 1889, 2d part, p. 747.

52. *Ibidem*.

53. Rose: *Ueber den plastischen Ersatz der weibl. Harnröhre*. *Deutsche Zeitschr. f. Chir.*, Bd. ix., pp. 122-137.

54. Cazin: *Contrib. à l'Etude des Fistules Vésico-vaginales; Création d'une Fistule Recto-vaginale avec Occlusion de la Vulve*. *Arch. Gén. de Méd.*, March, 1871.

55. See Bröse: *Sitzungsbericht der Berl. Gesell. f. Geb. u. Gyn.*, April 27th, 1883.



56. Fritsch: Ueber plastische Oper. in der Scheide. *Centr. f. Gyn.*, 1884, No. 49.
57. Hegar and Kaltenbach: *Loc. cit.* (5), French ed., pp. 507, 508.
58. A. Martin: *Zeitschr. f. Geb. und Gyn.*, Bd. iv., p. 320.
59. Neugebauer: *Arch. f. Gyn.*, 1889, Bd. xxxv., Heft 3, p. 280.
60. Emmet: *Princ. and Pract. of Gyn.*, London, 1880, p. 634 et seq.
61. Hegar and Kaltenbach: *Loc. cit.* (5), p. 524.
62. Hofmeier: *Manuel de Gyn. Opérat.*, French ed., p. 106.
63. Neugebauer: *Loc. cit.* (59).
64. Zweifel: *Obst. Soc. of Leipsic*, December 19th, 1887. *Centr. f. Gyn.*, 1888, p. 378.
65. Sänger: *Ibidem.*
66. Follet, of Lille: *Fistule Vésico-utérine; Nouveau Procédé de Cystoplastie.* *Bull. de la Soc. de Chir.*, May 26th, 1886, p. 445.
67. Wölfler: *Oest. ärzt. Vereins-Zeitung*, 1887. *Memorabilien von Fr. Betz*, Heilbronn, 1887, xxxii. Jahrg., 2 Heft, p. 99.
68. Champneys: *Obstetrical Society of London*, October 3d, 1888. Analyzed in *Annales de Gyn.*, Nov., 1888, p. 376.
69. Simon: *Wiener med. Wochenschr.*, 1876, No. 28, p. 692.
70. Landau: *Archiv f. Gyn.*, Bd. ix., p. 426.
71. Bandl: *Zur Entstehung und Behandl. der Harnleiterscheidenfist.* *Wiener med. Wochenschr.*, Nos. 30 and 32, 1877.
72. Schede: *Cent. f. Gyn.*, 1881, No. 23.
73. Trélat: *Bull. Soc. de Chir.*, February 27th, 1887, p. 117. Desprès (*Bull. Soc. de Chir.*, Feb. 27th, 1888, p. 608) describes under the name of "suture à distance" the freshening I have just explained according to Schede; he has used it successfully for the cure of fistulæ of the trachea, the urethra, and of vesico-vaginal fistula (without implication of the ureter).
74. S. Pozzi: *Fistule Utéro-Vésico-vaginale guérie par la Colpoplastie.* *Bull. Soc. de Chir.*, February 23d, 1887, vol. xlii., p. 114.
75. Hergott, of Nancy: *Un Cas de Fistule Vésico-utéro-vaginale avec Mortification d'une Portion de l'Uretère Gauche; Opération; Guérison.* *Annales de Gynécol.*, June 1888, vol. xxix., p. 408. This case was reported to the Academy of Medicine, May 22d, 1888.
76. Parvin (*Western Journ. of Med.*, Oct., 1887) succeeded with a procedure which had nothing methodic about it, seemingly by a lucky accident. He first established a vesico-vaginal fistula, then, a few days later, by freshening a very large vaginal surface, he could invert it so as to place the ureteral orifice in the bladder.
77. A case is on record by Duclout (*Gaz. Méd. de Paris*, 1869), in which hysterocleisis was successfully performed, after temporary occlusion of the cervix by laminaria tents had shown that no uræmic symptoms would result and hence that the ureter still communicated with the bladder. But the diagnosis is doubtful; possibly there was merely a vesico-cervical fistula.
78. Hahn: *Berl. klin. Woch.*, No. 27, 1879.
79. Kehrer: *Centr. f. Gyn.*, 1889, No. 32. In this case the uretero-vaginal fistula was the result of an operation upon the cervix for the removal of a fibroid.
80. Zweifel: *Ein Fall von Ureteren-Uterus-Fistel geheilt durch die Extirpation einer Niere.* *Arch. f. Gyn.*, Bd. xv., 1878.
81. B. Credé: *Nephrectomie wegen Ureteren-Uterus-Fistel.* *Arch. f. Gyn.*, Bd. xvii. Fritsch: *Centr. f. Gyn.*, 1886, No. 1. Bardenheuer: *Berlin. klin. Wochens.*, 1886. Jules Böckel: *Bull. Soc. Chir.*, June, 1884.
82. A. Van der Weerd (assistant of Prof. Treub, of Leyden): *Fistula Uretero-uterina.* *Nederl. Tijdschr. v. Verlosk en Gyn.*, Jahrg. i., Heft 2. For the bibliog-

raphy and the report of a case see Josephson, of Stockholm. *Hygiea*, 1887, Bd. xlix., Nos. 5 and 6.

83. Verneuil : De la Létalité des Fistules Vésico-vaginales. *Annales de Gyn.*, January, 1877, vol. viii.

84. Jobert de Lamballe had 26 deaths in 147 cases.

85. Courty: *Traité Pratique des Mal. de l'Utérus*, 3d edit., 1881, p. 1,406.

86. Horteloup: *Bull. de la Soc. de Chir.*, May 5th, 1869.

87. Möricke : *Zeitschr. f. Geb. und Gyn.*, Bd. v., p. 324.

88. Pawlik : *Beiträge zur Chirurgie der weiblichen Harnröhre*. *Wiener med. Wochenschr.*, Nos. 25 and 26, 1883.

89. Février: Des Fistules dans le Rétrécissement du Rectum. *Thèse de Paris*, 1877.

90. Verneuil, cited by Picqué : *Encycl. Intern. de Chir.*, French edit., vol. vii., p. 832.

91. Saucerotte: *Mélanges de Chirurgie*, p. 530.

92. Michon : *Thèse de Concours*, 1841, p. 224.

93. Demarquay : *Annales de Gyn.*, 1875, vol. iii., p. 851.

94. Baker-Brown: *Lancet*, March 26th, 1864.

95. Richet : *Annales de Gynéc.*, 1876, vol. v., p. 401. Richet's ideas have been developed since 1888 by one of his pupils, Serres : *Thèse de Paris*, 1868. Richet's first operation dates back to 1859.

96. Simon : *Monatschr. f. Geb.*, Bd. xiv., p. 439. *Prager Vierteljahrschrift f. prakt. Heilk.*, Bd. xvi., O. A., p. 1.

97. Rizzoli : *Mémoires de l'Académie de Bologne*, 1874. Ch. Monod : *Annales des Malad. des Org. Génito-urinaires*, 881, p. 46. Labbé, Le Dentu : *Bull. de la Soc. de Chir.*, 1881.

98. I shall confine myself to the mention of entero-uterine fistulæ which are exceedingly rare, and whose symptomatology is still ill defined. Regarding the study of this subject I refer to the treatise of L. H. Petit, quoted hereafter.

99. MacKeever : *Practical Remarks on Laceration of the Uterus and Vagina, with Cases*, London, 1824, pp. 41 and 58.

100. Roux : *Bull. de l'Acad. de Méd.*, April 10th, 1828. *La Clinique des Hôpit.*, vol. ii., No. 33, 1828.

101. Casamayor : *Journal Hebdomadaire de Médecine de Paris*, vol. iv., p. 170.

102. Ashwell : *Journal Hebdomad.*, 1829, vol. iv., p. 163.

103. Demarquay : *Gazette Méd. de Paris*, 1867, p. 341.

104. L. H. Petit : Anus contre Nature Iléo-vaginal et Fistules Intestino-utérines. *Annales de Gynéc.*, 1882, 1883, vols. xviii., xix., and xx.

105. Breitzmann : *Preuss. Ver. Zeitung*, 1884, No. 26.

106. Dahlmann : *Archiv f. Gyn.*, 1880, Bd. xv., p. 122.

107. Breisky : *Die Krankheiten der Vagina*, 1886, p. 202.

108. Roux (quoted by L. H. Petit, loc. cit. [104], obs. xi.) performed laparotomy, resected the intestine from the vaginal cul-de-sac, and meant to suture the superior end to the descending colon, obliterating the inferior end of the small intestine. But, owing to bad operative technique (the abdominal incision measured only three inches), he mistook the superior end of the colon for the inferior and turned into each other the two stomachal extremities of the digestive canal, which fact was verified at the autopsy.

109. Casamayor : *Journal Hebd. de Méd. de Paris*, vol. iv., p. 170.

110. L. H. Petit : Loc. cit. (104).

## CHAPTER XVI.

### VAGINISMUS.

*Definition, Classification.*—Vaginismus or vaginodynia (Simpson), spasmus vaginæ (Kiwisch), consists in an abnormal hyperæsthesia of the external genital organs which may induce spasmodic contraction of the constrictor (sphincter) of the vagina and of the other muscles of the pelvic floor. There are three distinct classes of the malady, or, better, three particular types.

1st. Hyperæsthesia with contraction.

2d. Hyperæsthesia without contraction.

3d. Contraction without hyperæsthesia.

The first of these three is by far the most frequent, and the last the most rare.

An attempt has been made to base the classification on the seat of the malady, and to distinguish inferior vaginismus from spasm of the sphincter vaginæ, and superior vaginismus from spasm of the most interior and the most inferior of the fibres of the levator ani (Hildebrandt<sup>1</sup>). I do not think that this distinction should be preserved clinically, for contraction of the lower part of the vagina is very unusual. As to essential or idiopathic vaginismus, it probably does not exist; only the point of origin of the reflex may remain unknown.

*Historical Review.*—Though Marion Sims drew the most complete clinical picture of vaginismus and gave it the name which it still bears,<sup>2</sup> it would be unjust to give him the entire credit for its recognition.<sup>3</sup> In 1834 Huguier<sup>4</sup> devoted many pages to the study of spasmodic action of the sphincter vaginæ and established an analogy between it and similar conditions of the anus. Certain valuable notes on the affection are scattered through the writings of many authors—Dupuytren,<sup>5</sup> Lisfranc,<sup>6</sup> Hervez de Chégoin,<sup>7</sup> Scanzoni,<sup>8</sup> Kiwisch,<sup>9</sup> and Simpson.<sup>10</sup> All of these writers have described hyperæsthesia of the vulva and spasmodic contraction of the vaginal sphincter, but their vague ideas have now no precise nosological value.

Since Sims' description, many papers have appeared, relating to

both the etiology and the treatment of the affection; among which I will particularly mention those of Debout and Michon,<sup>11</sup> Charrier,<sup>12</sup> Scanzoni,<sup>13</sup> Visca,<sup>14</sup> Putegnat,<sup>15</sup> Lutaud,<sup>16</sup> Trélat,<sup>17</sup> Daude,<sup>18</sup> Gallard,<sup>19</sup> Budin,<sup>20</sup> Verneuil,<sup>21</sup> Leroux,<sup>22</sup> etc.

*Etiology, Pathogeny.*—Two conditions are necessary for the production of vaginismus: (1) great nervous excitability, and (2) some irritation of the external genitals which serves as a starting-point for the exaggerated reflexes on the part of the sensory and motor nerves, thus producing hyperæsthesia and contraction. The majority of women affected with vaginismus are young, nervous, and at times hysterical, but it is false to conclude that hysteria is a necessary condition without which vaginismus cannot exist.<sup>23</sup> The irritation of the external genitals has its origin for the most part in the beginning of the conjugal relation and the first attempts at intercourse. Schröder has described a peculiar condition of the vulva in certain women, where it is placed far toward the front of the symphysis, so that the urethra and the navicular fossæ are directly presented to the penis and are hence compressed against the bone during the first efforts of coitus. In some cases the urethra becomes dilated, and its orifice so enlarged that an imperfect copulation becomes possible through it. Excoriation results, and the hyperæsthesia becomes so acute that the lightest contact is excessively painful.

There are other women where the hymen, though normal, is particularly rigid; and others where its orifice is large enough for the introduction of the penis without laceration. In any of these cases where there is a pushing back or dilatation of the membrane it thickens, inflames, and becomes very sensitive. Loss of erection in the male or premature ejaculation may be causes of vaginismus, for they also interfere with the destruction of the hymen.

Vaginismus in women after defloration may be due to inflammation of the carunculæ myrtiformes from some irritation, and is also noticed where the vulva presents fissures.

Small polypoid tumors of the urethra or hernia of the urethral mucous membrane, irritated by coitus, produce the same effects. Fissure of the anus may at times cause a sphincteralgia of the vagina from irradiation of the pain and reflex contraction. It has also been asserted that an affection of the uterus, especially erosion of the cervix, might have the same result;<sup>24</sup> and cases of superior vaginismus from disease of the uterus and ovaries have been described.<sup>25</sup> I think that this is a veritable abuse of language, and that the name

hyperæsthesia has often been wrongly attributed to the simple phenomenon of pain without either hyperæsthesia and to the movements of contraction which result therefrom.

In the preceding lecture we saw in the usual type of *neurasthenia* where the hyperæsthesia is accompanied by contraction. In other and rarer cases this latter symptom is wanting. This is observed especially in young ladies who have never attempted coitus, but where the sensation of analism is not wholly absent. *Comelin*<sup>2</sup> has collected cases where the hymen was very sensitive. *E. Martin, Sr.*<sup>3</sup> attributes great importance to gonorrheal infection transmitted to young women in their first intercourse.

*Pathology.* As is usual where the nervous system is chiefly involved, the symptoms are usually out of proportion to the lesions. In this respect, *hyperæsthesia* resembles *hysteria* in fact. Most often we find signs of inflammation about the vulva, the hymen or its caruncles. There may be fissures, syphilitic or otherwise, of the anal and vulvar orifices, gonorrhea or vascular tumors of the urethra. At times there is nothing to be found. The dilatation of the urethra which is occasionally present is the result of attempts at heterologic coitus.

*Hymenoplasia.* In the ordinary type of the affection there is hyperæsthesia with contraction. The origin of the symptoms is most often at the moment of intercourse, which has been performed either in a brutal or on the contrary in a hesitating and clumsy manner. There are, however, many cases where the symptoms appear very late, after the woman has been married a long time. The pain is the principal symptom and has given to the affection the name of neuralgia, neurosis, or hyperæsthesia of the vulva. It is at times limited to exact points or zones which are relatively restricted to the internal surface of the labia minora, the fourchette, or to certain caruncles in the vicinity of the urethral orifice; in other cases the sensitive area comprises the whole of the vulvar surface.

There is no doubt that there exists a clinical type where there is hyperæsthesia without contraction, but such cases are rare. The sensitiveness of the parts may reach such a degree that the simple touch of a feather is insupportable; more often, however, the little finger may be introduced, and it appreciates that there is a spasmodic contraction provoked by the pain, but this is not always present. The spasms may involve the adjacent muscles; the anal sphincter especially may become so hard as to be taken for a tumor by the patient (*Sims*). *Verneuil*<sup>28</sup> admits that the contraction is not in the



sphincter vaginae, whose fibres seem too scattered and feeble, but in the transverse perineal muscle and in the whole muscular mass of the perineum, and it may also extend to the urethra.<sup>29</sup> A sensation of weight and pain in the perineum renders the effort of walking difficult. The centre of the tetanic contraction is at the entrance of the vagina or a little above, but the levator ani may also be involved, and then the cramp extends deeply.

Coitus is impossible, and sterility is hence the rule, yet fecundation has been observed, the semen thrown upon the vulva making its way into the vagina by capillarity. The spasm may cease during pregnancy and reappear after delivery. Benecke<sup>30</sup> has reported a case where parturition was difficult because of the spasm; but labor usually produces the complete disappearance of all the morbid phenomena.

Neuralgic pains have been observed at many other points of the body. The general condition suffers by the continuance of the pain and the moral preoccupation, so that these patients rapidly become hypochondriac.<sup>31</sup>

*Diagnosis.*—Vaginismus should not be confounded with simple pain on intercourse, or dyspareunia (Barnes), which is a phenomenon of almost all diseases of the genital organs.

Imperforate hymen and atresia of the vagina are easily recognized on inspection, and they also coexist with absence or retention of the menses.

Simpson and Hildebrandt<sup>32</sup> have described under the name of "penis captivus" a contraction of the levator ani, which a woman occasionally has the power of producing voluntarily. It is only a physiological curiosity, and altogether different from vaginismus. When this contraction assumes the character of a pathological process, it has been called superior vaginismus. It is most often a contraction without hyperæsthesia, and has been ascribed, without proof, to opposition to fecundation.

*Treatment.*—The indications are to diminish the morbid hyperæsthesia and to destroy the lesions which are its immediate cause. The first care of the physician should be to remove every incentive of sexual excitement. Then an antispasmodic treatment may be begun, and here hydrotherapy and bromide of potassium render efficient service. With these may be joined the local application of cocaine, suppositories of opium and belladonna, etc. But the capital indication is to abolish the local affection which is the starting-point of the reflexes. Vulvitis should be treated with sitz baths, frequent appli-

## BIBLIOGRAPHY.

1. Hildebrandt : Arch. f. Gyn., Bd. iii., p. 221. Revillout : Gaz. des Hôpit., Aug., 1874. Budin : Le Releveur de l'Anus chez la Femme. Prog. Méd., No. 2, 1881.
2. Marion Sims : Obst. Trans., London, vol. iii., 1862, p. 356. Amer. Medical Times, Nos. 22 to 25.
3. H. Leroux : Article Vaginisme. Dict. Encycl. des Sciences Méd., 1881.
4. Huguier : Constrict. Spasmod. du Sphincter du Vagin. Paris Thesis, No. 310, 1834.
5. Dupuytren : Article Fissure à l'Anus. Clin. Chirurg., 2d edit., 1839.
6. Lisfranc : De l'Exces de Sensibil. des Org. Génit. de la Femme, in Clin. Chir. de la Pitié, 1842, vol. ii., p. 263.
7. Herves de Chégoin : De la Fissure à l'Anus. Union Méd., May 8th, 1847.
8. Scanzoni : Wien. med. Woch., 1867, Nos. 15 to 18.
9. Kiwisch : Klin. Vortr., ii., p. 472, 1849.
10. J. Y. Simpson : Med. Times, April 2d, 1859. Edin. Med. Jour., Dec., 1861. Diseases of Women, 1872, p. 284.
11. Debout and Michon : Bull. de Thérap., 1861, Nos. 3, 4, 7.
12. Charrier : Contr. Spasm. du Sphincter Vag. Paris Thesis, 1862.
13. Scanzoni : Lehrbuch d. Krankh. der weibl. Sexualorg., 1875, p. 704.
14. Visca : Du Vaginisme. Paris Thesis, 1870.
15. Putegnat : Du Vaginisme. Paris Thesis, 1874.
16. Lutaud : Du Vaginisme. Paris Thesis, 1874.
17. Trélat : Assoc. Franç. pour l'Avanc. des Sciences, Nantes, 1875.
18. Daude : Contrac. du Constrict. Vulvaire. Paris Thesis, 1879.
19. Gallard : Leçons Clin. sur les Malad. des Femmes, 1879.
20. Budin : Progrès Médic., August, 1884.
21. Verneuil : Gaz. Méd. de Paris, July, 1884.
22. Leroux : Loc. cit. (3).
23. Stoltz : Gaz. Méd. de Strasbourg, 1871-72, Nos. 16, 17, 20. Scanzoni : Loc. cit. (8).
24. Decraud : Hystérie Grave Compliq. de Vaginis., etc. Gaz. Méd. de Paris, 1878.
25. Trélat : Loc. cit. (17).
26. Hildebrandt : Loc. cit. (1).
27. Gosselin : Hyperæsthésie Vulvaire, in Clin. de la Charité, vol. ii., 1878.
28. E. Martin : Ueber die sogen. Vaginis. Berlin. klin. Woch., 1871, No. 15.
29. Verneuil, cited in Visca's Thesis, 1870 (14).
30. Dolbeau : Gaz. des Hôpit., 1868, p. 263.
31. Benicke : Zeit. f. Geb. und Gyn., Bd. ii., p. 262.
32. Arnolt : Berlin. klin. Woch., 1870, No. 28.
33. Simpson : Edinburgh Med. Journ., December, 1861. Hildebrandt : Ueber Krampf des Levator Ani beim Coitus. Arch. f. Gyn., 1872. Revillout : Le Vaginisme Super., etc. Gazette des Hôpit., 1874. Budin : Remarques sur la Contract. Physiol. et Pathol. du Relev. de l'Anus, etc. Progr. Médical, Aug., 1881.
34. Lomer : Zwei Fälle von Vaginis. geheilt durch den galvan. Strom. Centr. f. Gyn., 1889, No. 50.

## CHAPTER XVII

### LACERATION OF THE PERINEUM.

*Etiology, Pathogeny.*—The perineum is a resistant fibro-muscular floor which closes in the abdominal cavity below and supports the weight of the contained viscera. Viewed from within it has the appearance of a very wide funnel with attachments to the pelvic wall, pierced eccentrically at its anterior part by the orifice for the passage of the vagina. Viewed from without, it is reduced to the space comprised between the fourchette and the anus, forming the base of a triangular pyramid; its base answering to the skin and the intercrossing of the sphincter muscles of the anus, the constrictor vaginae and the transversus perinei, while its apex is lost in the recto-vaginal septum. Along one of its sides runs the vagina, its lower portion re-enforced by the hymen or its vestiges, while the other side is tangent to the rectum. The lateral parts of this perineal prism have for their support the deep internal borders of the levator muscles of the anus attached to the side of the rectum, and forming by their intricate arrangement a support for the whole region.

At the time of parturition the vulva gives passage to a foetus, whose diameters are in excess of the canal through which it passes. This could not happen were it not for two factors, the thickening and softening of the tissues caused by the marked venous congestion toward the end of pregnancy, and the elasticity of the muscular and cutaneous planes. When one of these elements is absent, the perineum either gives way or tears. This accident may be due to various circumstances: To exceptional rigidity of the tissues in a woman who becomes a mother at an advanced age, or who presents especial narrowness of the vulva; excessive volume of the foetal head or a posterior position which has not been reduced; too rough passage of the head and shoulders; narrowness of the pubic arch; a too perpendicular position of the sacrum, which allows the head to be carried backward, as in the flat or rachitic pelvis; ill-applied forceps; too hasty version, etc. Traumatism of different forms may be the cause of perineal laceration, but this is not a common origin for the accident.

In parturition it is not the cutaneo-mucous investment of the vulvar commissure which forms the chief obstacle to distention of the part, but the fibres of the muscles which lie immediately beneath. These fibres, according to Olshausen, are the constrictor of the vulva; according to H. A. Kelly, they are the most internal portion of the levator ani at their insertion into the rectum; Budin<sup>1</sup> attaches less importance to the muscular fibres, and sees in the hymen the chief cause of rigidity of the vulva. The laceration of the hymen may play the rôle of a scissor cut in tearing cloth (Pajot), but it does not seem that the tear in the superficial soft parts can be the initial phenomenon; it is more likely, I think, to be subcutaneous rupture of the muscles. This deep rupture may be the only one if it permits the parts to dilate sufficiently, and, instead of a visible tear of the perineum, there is only that loss of power which plays so important a part in the production of genital prolapse.<sup>2</sup> When the fourchette is not elastic enough, even after the rupture of the muscular fibres below, it gives way in its turn, and the visible laceration is produced. This happens most often on the left side very near the median line, and varies in extent from a simple tear in the integument to a division of the anal orifice, reaching up to a high point on the recto-vaginal septum.

The mechanism of central ruptures, which are very rare, is similar: The head is badly directed, and passes backward to the middle of the perineum, which it distends and causes to tear; then after the delay of a few minutes which follows the momentary diminution of the distention, it reascends a little and then directs its passage toward the vulvar orifice, in passing through which it may cause another rupture of greater or less extent. At times the child may pass by the central opening, as in a case of Simpson's.<sup>3</sup>

*Pathology.*—The following description is applicable only to old and cicatricial lacerations.

The laceration is most often found at the fourchette and a little to the side of the median line, and is called incomplete when it does not involve the anal sphincter.

There are two degrees of incomplete laceration, in one of which the fourchette alone is torn, while in the other the tear is deeper and involves the muscular planes, without rupturing the sphincter ani. The vulva appears to be elongated posteriorly, and is wide open, and at the fourchette there is a soft cicatricial surface. If the lesion is of long standing, there is almost always a slight degree of cystocele and uterine prolapse.

by the action of the levator ani, and on the sides there may be a small depression corresponding to the stump of the sphincter.

There are two degrees of complete rupture, according as the sphincter and the anal orifice alone are torn or the recto-vaginal septum is also divided (G. Thomas). This distinction is of value to the operator, for the repair of the septum requires a special modification of the surgical treatment.

It is usual to find deep ruptures of the cervix with complicating metritis accompany those of the perineum, and Thomas claims that the vagina also remains in a condition of subinvolution.<sup>4</sup> Cystocele and uterine prolapse are often observed in this condition.

*Diagnosis.*—Examination by touch and speculum reveals the deformities which I have described. To practise this exploration, the patient should be placed first in the dorso-sacral and then, if necessary, in the genu-pectoral position, and the region displayed by means of a large anterior blade and lateral separators.

*Symptoms.*—The rational signs vary according to the extent of the laceration. In the incomplete form all the symptoms are attributable to the gaping of the vulva, which favors the formation of cystocele, uterine prolapse, and also metritis. It is not uncommon to see these patients suffer from great difficulty in walking, and vague pains which are due to the enteroptosis, and are to be referred to the disturbance of the uterine equilibrium from loss of the perineal support.

In complete laceration there is incontinence of gas and liquid fæces, even when the solid portions of the intestinal contents are well retained. Certain patients, however, are able to retain the gas when they are in the horizontal position,<sup>5</sup> even when the entire sphincter has been ruptured.

*Prognosis.*—This lesion is a serious one, although the patient may not suffer from destruction of the sphincter, for it renders her incapable of exertion, easily fatigued, and predisposed to prolapse of vagina and uterus, and the development of metritis.

*Treatment. Recent Lacerations of the Perineum.*—Should the repair of the injury be left to nature, which is capable of accomplishing it in many circumstances; or should we aid and direct this healing process, which is often defective or insufficient, by immediate suture? This matter has been much disputed, especially during the time when ignorance of the benefits of antisepsis and asepsis rendered success very doubtful. In certain cases it is better not to inter-



OLD LACERATIONS OF THE PERINEUM. *Historical Review.*—

The first operation for the repair of the perineum with sutures was performed by Guillemeau, a French surgeon, in the seventeenth century.<sup>9</sup> In the following century La Motte, Smellie, Noel (of Rheims), Mureña, and Saucerotte<sup>10</sup> attempted it with more or less success. More recently, Dieffenbach, in Germany<sup>11</sup> advocated a method which has served as a model for many procedures, and has been perfected and introduced into France by Roux.<sup>12</sup> The characteristic of Dieffenbach's method consists in a large denudation of the surfaces to be united, and in liberating incisions, of which we find a trace in Mercier's,<sup>13</sup> and Baker Brown's<sup>14</sup> division of the sphincter; the capital point of Roux's method was the quill suture, employed for a wound which was much larger than those customarily closed in this manner. With Langenbeck a new method arose, called perineo-synthesis, based upon a combination of denudation and autoplasmic division, which has given birth in France to the methods of Demarquay,<sup>15</sup> Richet,<sup>16</sup> Le Fort,<sup>17</sup> Marc See,<sup>18</sup> and Polaillon;<sup>19</sup> and in Germany to those of Simon,<sup>20</sup> Wilms,<sup>21</sup> Staude,<sup>22</sup> Bischoff,<sup>23</sup> Hegar,<sup>24</sup> Hildebrandt,<sup>25</sup> Freund,<sup>26</sup> and others.

In America, Marion Sims in the year 1855 applied to the repair of the perineum the same simple and precise principles which had guided him in the treatment of vesico-vaginal fistula. Freeing the operation from all useless complications, especially the different planes of suture, he repeated the procedure of Roux, carried the denudation higher up, and employed metallic sutures. This was a great improvement, preceding and preparing the way for his pupil and friend Emmet.<sup>27</sup> The originality of the latter's method consists in the suture employed, which has for its object the exact coaptation of the wound surfaces as one closes a purse, and also in the care with which the sphincter is reunited by a special suture of its divided ends, by the application of a sub-sphincteric thread very deeply and obliquely from behind forward. This procedure, which is derived from Marion Sims' and improves it, has been generalized in France by Judes Hue<sup>28</sup> and adopted by Verneuil,<sup>29</sup> Trélat,<sup>30</sup> and the majority of surgeons.

It might be thought that the operative technique had arrived at the highest point of simplicity; but Lawson Tait<sup>31</sup> perfected the method of John Duncan and Simpson,<sup>32</sup> and reduced the operation to a rapid division or splitting of the recto-vaginal septum followed by the application of a few sutures, which altogether requires only from five to

ten minutes to accomplish. This has been quickly adopted in both America and Germany, with or without modifications.<sup>33</sup>

I shall not attempt to describe each of these various methods, but shall limit myself to the principal ones, giving references enough to the literature of the subject, so that the other methods may be readily found.

*Incomplete Lacerations.*—All of the procedures of colpo-perineorrhaphy which I have described in the chapter on Genital Prolapse

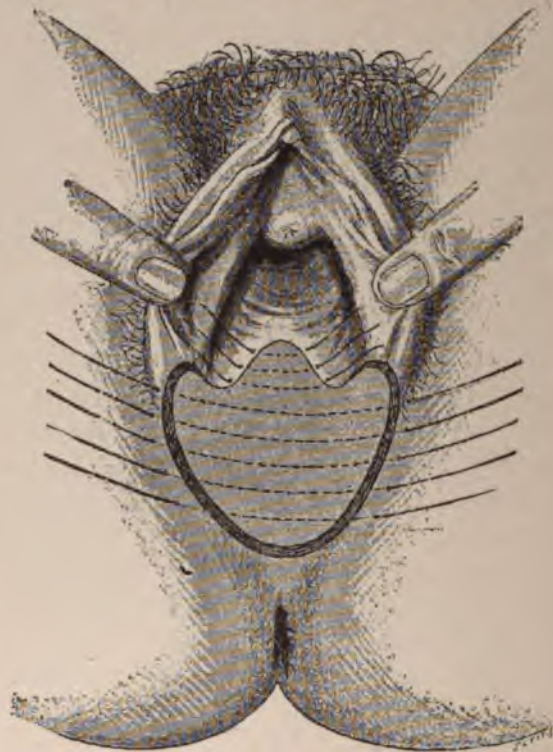

FIG. 102.—INCOMPLETE RUPTURE OF THE PERINEUM; PERINEORRHAPHY. Simon's method.

find here their special application. There is only a difference in degree and great similarity between relaxation of the perineum, which is one of the most important elements in the production of prolapse of the vagina and uterus, and these incomplete lacerations. In the first case the skin resists and there is no external cicatrix, while in the second the opposite is true; but there is one factor common to both: the tone of the deep muscular plane has been strained, the fibrous framework of the parts has been irremediably over-distended, and the static condition of the uterus has been similarly modified. Relaxation



tion in normal equilibrium. When the fascia gives way, the vessels lose their support, no longer continue tortuous, become engorged, and give rise to the symptoms well known to accompany cases of neglected laceration.

To understand the mechanism of laceration it is necessary to recall certain points in the arrangement of the perineal muscles. On the outer side of each levator-ani muscle, and extending along its attachment, the transverse perinei are inserted and extend backward and outward to the ischia. Normally their action binds more firmly together the muscular floor of the pelvis; but as soon as the levators are separated in front, the transverse perinei can only draw them more apart, as curtains may be drawn apart below, while united above. In injuries to the pelvic floor, a force comes into play by which the fascia is torn and the levator-ani muscles in front widely separated; this may occur without injury to mucous membrane or skin. Consistent with this belief, the object of Emmet's operation is to catch up the retracted fascia at such a point and manner as to take up its slack throughout the pelvis. By his procedure the posterior vaginal wall is lifted upward and forward in contact with the vesico-vaginal septum, the everted tissues at the vaginal outlet are rolled in and the separated levator muscles brought together so that the woman becomes apparently perfectly normal.

The first step in the operation is to determine, as closely as may be, the degree of retraction of the fascia along the sulcus on either side of the vagina. With the patient on her back, the limbs flexed, find a point in the middle of the projecting mass within the vagina, pick it up with the tenaculum, draw it forward and upward toward the neck of the bladder, and two folds will be seen leading up to a point within the sulcus on each side. These points indicate the limit of retraction, and show clearly that the portion of the vagina above is still properly supported. This triangular-shaped tongue or portion of rectocele drawn forward by the tenaculum forms, after the operation, the posterior wall of the vagina; and all the mucous surface below it is to be denuded. The tenaculum holding it is to be replaced by a stout thread to form a landmark and be held by an assistant. Then a tenaculum is hooked into the caruncle on either side, and lateral traction made by assistants. A gutter-shaped, triangular surface is thus formed on either side of the canal, with its apex running into the lateral sulcus. Then drawing down with a third tenaculum hooked into the centre of the posterior vaginal wall at the muco-

cutaneous junction, you have the whole surface to be denuded clearly shown. By approximating the crest of the rectocele and the two caruncles, you see how the parts will be brought together when the sutures are introduced.

In inserting the sutures, begin at the apex of the triangle in each sulcus, and put them in about a quarter of an inch apart until the loop in the centre of the rectocele is nearly reached. Then a suture is inserted just behind the caruncle on the right side, dipped into the denudation in the rectocele, and brought out at a corresponding point on the left. This "crown suture" draws the crest of the rectocele near the caruncles, closes the sides of the vaginal outlet, and brings together the levator-ani muscles. Three or four other sutures are passed in a similar direction below this, as in an ordinary perineum operation. Emmet prefers sutures of silver wire. They are tied in the order of their insertion. The line of union when all is complete is like a rounded letter Y, the branches of which are completely hidden in the vagina, while the stem bends over at a little more than a right angle, on the external perineal surface.]

*Lawson Tait's Method for Incomplete Ruptures.*—The description here given follows that of Sanger, who has made some unimportant modifications in it;<sup>86</sup> the method is also applicable to simple relaxation of the perineum, although open to the objection that it then leaves a pouch behind the reconstituted perineum.

Sanger advises that the rectum be first tamponed with cotton, sponge, or iodoform gauze covered with vaselin and furnished with a thread; in this way the posterior vaginal wall is pushed forward. Two fingers are also placed in the rectum while an assistant stretches the operative field as much as possible, by drawing the sides of the vulva toward the ischial tuberosities; thus the posterior vaginal wall is displayed to a very large extent. To form the flap, Tait uses pointed scissors, elbowed like those of Roux. One point is inserted from before backward in the median line of the posterior commissure of the vulva at the muco-cutaneous junction, and the recto-vaginal septum split to the depth of about a half or three-quarters of an inch, first on the left side and then on the right. At the ends of the transverse incision thus formed two vertical cuts are made up to the point where he wishes the posterior commissure to be; the three incisions roughly have the form of a quadrilateral which lacks its upper side [or better a semicircle following the muco-cutaneous junction]. The horizontal side is from 2 to 3 cm., and the two vertical sides from 3

to 5 cm. When the flap is sharply drawn upward by tenacula and the edges of the wound well separated, such bands as still need to be divided in order to give a smooth and sufficiently large wound are readily seen and cut. The vivified surface then has the form of a quadrilateral with obtuse angles; surrounded on three sides by the skin, it gives insertion by its fourth to the mucous cap resulting from

the splitting of the recto-perineo-vaginal septum. That the flap may not be too thin, the septum must be split exactly in the middle, which is facilitated by the control of the fingers placed in the rectum. On the borders the incision is carried deeply into the cellular tissue of the perineum and the labium majus. The denudation may be com-

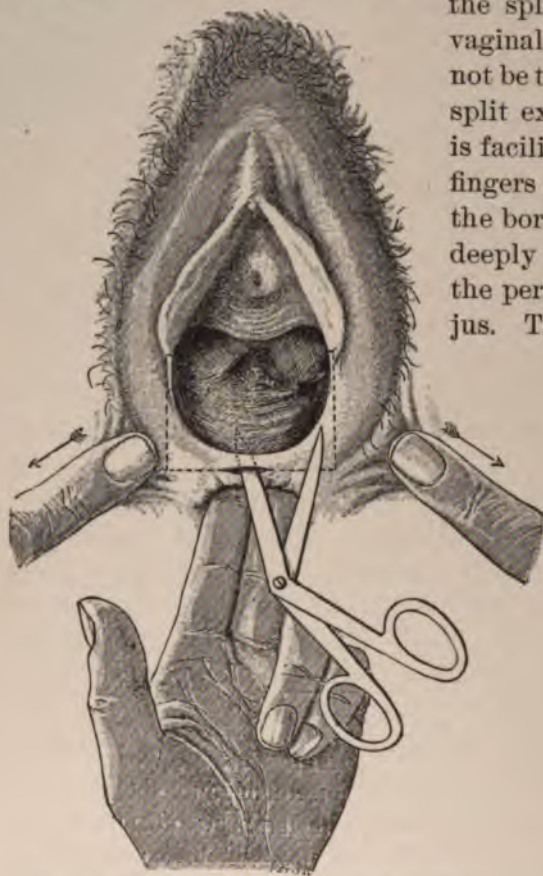

FIG. 103.—INCOMPLETE RUPTURE OF THE PERINEUM; PERINEORRHAPHY. Tait's method.



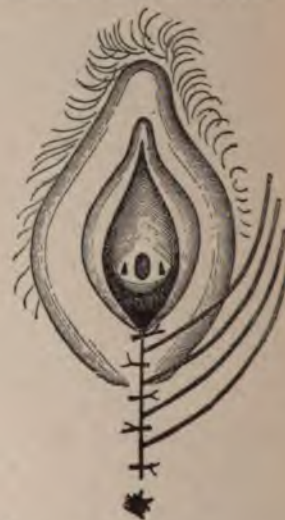

FIG. 104.—INCOMPLETE RUPTURE OF THE PERINEUM; PERINEORRHAPHY. The Tait-Sänger method, suture.

pleted in about half a minute; and if the surface so obtained is not smooth, but covered by small irregularities, these may be removed by the scissors.

The bleeding is ordinarily quite free but is venous; when small arteries are cut, they merely require forceps and torsion. Säger never employs ligatures. Occasionally he has tied the bleeding points



with fine catgut when torsion and forcipressure were not sufficient; but the apposition of the lips of the wound is sufficient usually to assure control of the hemorrhage.

The sutures are passed under the control of the index and middle fingers of the left hand placed in the rectum; the point of a Peaslee's needle enters the tissues within the left border of the wound, and passes transversely across to emerge at the corresponding point on the other side, the skin not being included at either point; a silver suture is introduced into the eye of the needle, which is then withdrawn in the usual manner. Four are enough, and they should penetrate the recto-vaginal septum a little beyond the point where it has been divided; they are tied between the flaps of the wound after it has been carefully washed with sublimate solution (1 in 1,000) and the rectal tampon has been removed. The edges of the wound are then brought together; but as the sutures of silver are obliged to emerge through the line of union, it is not exactly rectilinear, although between them the apposition is perfect. Toward the anus there often remains a fold which corresponds to the lower transverse border of the denudation on the vaginal surface, the layer of mucous membrane forming an open fold or crease anteriorly, or a small rosette.

Tait does not use any superficial sutures. Sanger thinks it better to employ them; for if one operates antiseptically there is no need, he says, of keeping the external opening for drainage, as Tait is accustomed to do. The silver wires are cut short, and their ends are fastened with a shot, which is crushed over them.

[Silkworm gut, which possesses many advantages over silver wire, is now commonly employed, and the sutures are entered about one-eighth of an inch from the skin margin, but otherwise as described above. They are tied in the same order that they are inserted, from the sphincter upward. A few superficial catgut sutures are usually needed to insure perfect coaptation of the skin edges and of the remains of the flap at the new posterior commissure.]

The dressing consists of insufflation of iodoform and iodoform gauze which envelops the silver sutures; the iodoform is applied twice a day until there is a thick layer of it below which the wound remains perfectly dry. During the first three days the catheter must be used; on the seventh, the superficial sutures are removed, and on the fourteenth the deep series; then the patient may leave her bed. [See also after-treatment of complete laceration, p. 385, many details of which are applicable here.]

Starting from the points *n, n*, a curved incision is made, convex forward, directed upward and outward, reaching to the points *a, b*, which when united form the new fourchette; these points are situated on the internal border of the labium majus at the level of the lower caruncles. From here the incisions *ac* and *bd* are traced, from 3 to 4 cm. in length, which by their union form the raphé of the new perineum; these incisions are directed downward toward the point where the anus will be formed, and from this point the lines *ce* and *de* are bent inward; they are best made with the scissors. The edges of the flap thus marked out are freed with the bistoury by cutting about 3 mm. with the knife, held flat, and the portion of tissue so circumscribed is then dissected off and the denudation completed.

Along the lateral portions of the wound there are many important veins which are at times injured, and the hemorrhage is then quite

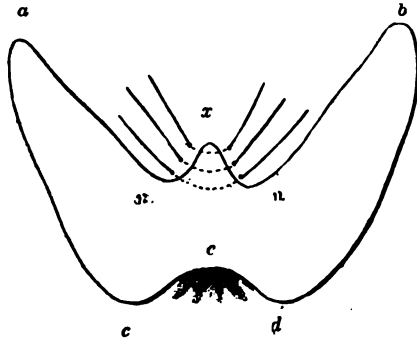

FIG. 105.—COMPLETE LACERATION OF THE PERINEUM; PERINEORRHAPHY. Simon-Hegar method, denudation.

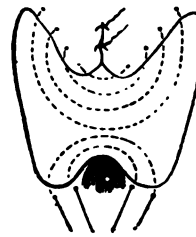

FIG. 106.—COMPLETE LACERATION OF THE PERINEUM; PERINEORRHAPHY. Simon-Hegar method, vaginal and rectal sutures.

free; the bleeding points may be compressed with a small tampon of wet cotton, or if necessary by forceps for a few minutes; it is seldom necessary to tie them. When forcipressure has been employed, the portions of tissue which have been compressed between the jaws of the forceps should be cut away before tying the sutures, the exact apposition of the flaps sufficing to stop the hemorrhage completely.

As Hegar remarks, when the operation is performed for the first time, the fault is usually committed of making the denuded surface too large, which uselessly extends the wound surface and increases the difficulties of exact reunion. The other fault, of denuding the surface to be united in such a way that the points *c, d* are situated too far outward, should also be avoided, for then there is great difficulty in bringing the lines *cd* and *ec* exactly together (Fig. 105).

The vagina is a muscular canal, the walls of which are composed of three layers: the innermost layer is the mucous membrane, the middle layer is the muscularis, and the outermost layer is the connective tissue. The mucous membrane is highly folded, forming the rugae, which are responsible for the elasticity of the vagina. The muscularis is composed of two layers of smooth muscle, the inner layer being the circular muscle and the outer layer being the longitudinal muscle. The connective tissue layer is the outermost layer and is composed of dense connective tissue.

The vagina is a highly elastic organ, capable of stretching to accommodate the passage of the fetus during childbirth. The elasticity is due to the presence of the rugae in the mucous membrane and the ability of the muscularis to contract and relax. The vagina is also highly sensitive to touch and pressure, which is due to the presence of numerous nerve endings in the mucous membrane. The vagina is a highly important organ in the female reproductive system, and its proper function is essential for the health and well-being of the female.

The vagina is a highly important organ in the female reproductive system, and its proper function is essential for the health and well-being of the female.

The vagina is a highly important organ in the female reproductive system, and its proper function is essential for the health and well-being of the female.

The vagina is a highly important organ in the female reproductive system, and its proper function is essential for the health and well-being of the female.

The vagina is a highly important organ in the female reproductive system, and its proper function is essential for the health and well-being of the female.

recently Simon regards it as of great benefit to apply the deep sutures from the rectum, and those which are more superficial from the vagina. Hegar prefers deep sutures on both rectum and vagina, although he does not limit their application wholly to these surfaces; the capital point, he says, is to leave no space where the walls are not exactly in apposition and where fluids might collect.



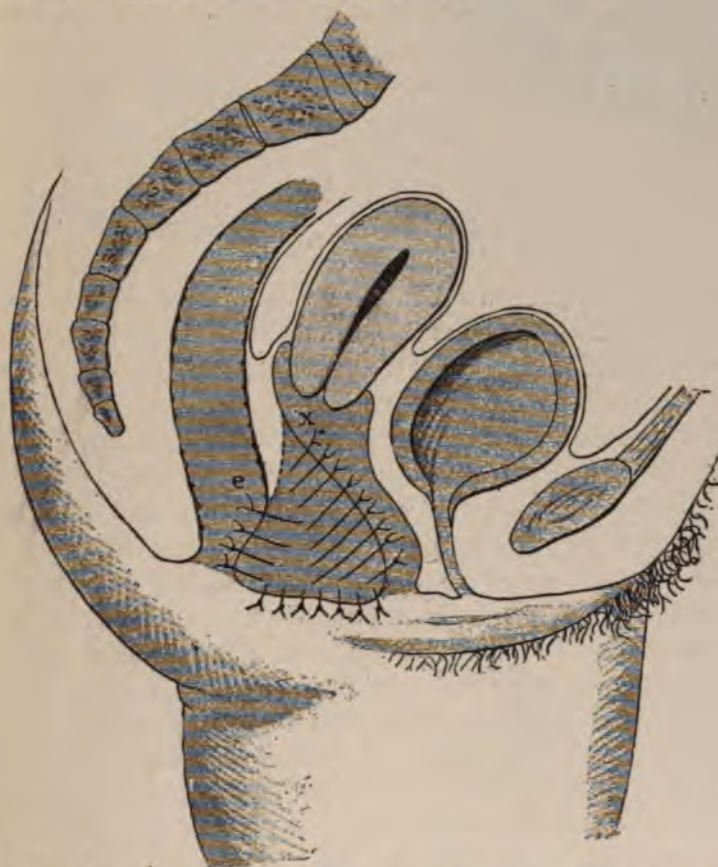

FIG. 107.—COMPLETE LACERATION OF THE PERINEUM; PERINEORRHAPHY. Simon-Hegar method general disposition of the sutures.

When the laceration is very extensive, Hegar modifies his usual procedure. If the laceration reaches up the rectum more than four centimetres, the denuded surfaces on the recto-vaginal septum are so narrow that a single series of sutures will be sufficient, which embrace the whole thickness of the partition and are tied upon the vaginal surface; if two series be employed, they may not include a sufficient amount of tissue. On the other hand, with a single series we might

*b a b' x.* Freund incises the posterior column of the vagina in such a case at a certain distance from its extremity, and at the sides of this column carries the bistoury backward toward the point *b b'* (Fig.



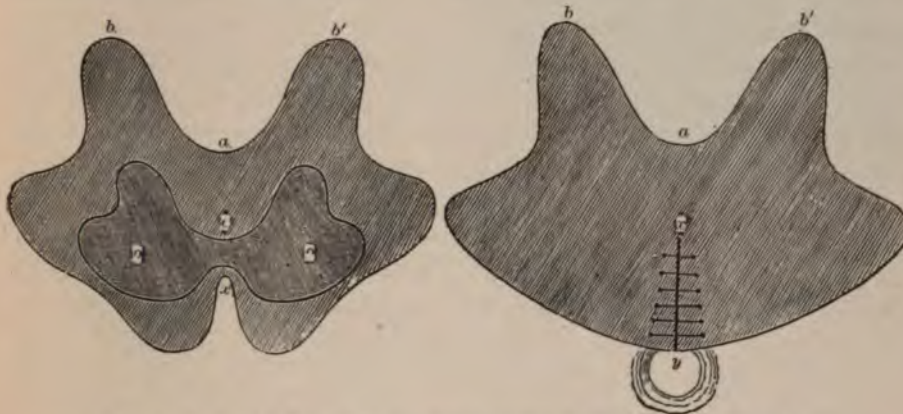

FIGS. 108 AND 109.—FREUND'S METHOD OF PERINEORRHAPHY. Area of denudation.

108) in such a way that he circumscribes the cicatrices on the vaginal surface and on the labia majora, and completes the denudation in the ordinary manner. He sutures the line *x y* (Fig. 109),



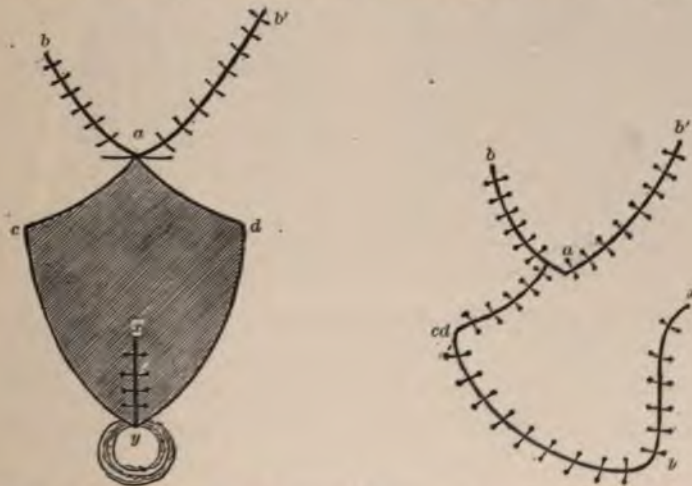

FIGS. 110 AND 111.—FREUND'S METHOD OF PERINEORRHAPHY. Disposition of sutures.

which corresponds to the rectum; then he unites each edge of the posterior vaginal column to the external lip of the denuded surface on the lateral portion of the posterior vaginal wall, forming the lines *a b* and *a b'* (Fig. 110). There remain then only the incisions *a c* and



membranes are sufficiently coapted, he diminishes the depth of the wound posteriorly by a few more hidden sutures, and then completes the perineum with silver wire (Figs. 115 and 116).

*Martin's Method of Suture.*—Martin denudes the part in the same manner as Simon, but employs a method of suture which is very rapid and completely prevents the imperfect apposition for which Hildebrandt and Heppner have invented their ingenious but complicated procedures. He makes a continuous catgut suture, starting as for colporrhaphy at the superior angle of the wound, closing the rec-

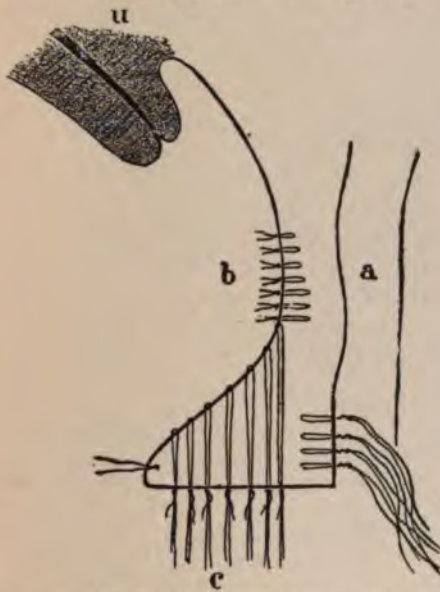

FIG. 113.—HILDEBRANDT'S METHOD OF PERINEORRHAPHY. General disposition of the sutures. *u*, Uterus; *a*, rectum; *b*, vagina; *c*, perineum. (Vertical section.)



FIG. 114.—HEPPNER'S METHOD OF SUTURE IN PERINEORRHAPHY.

tum first by a few points which start from the intestinal mucous membrane, penetrate the bleeding surface, and come out again in the rectum. When the intestinal suture is complete up to the anus, with the same thread, but in a contrary direction, a first plane of suture is placed in the wound itself, going up to the superior angle in the vagina, from which the suture first started. If this one plane is sufficient, the lips of the vaginal wound are united, and then the perineum; but if the bleeding surface is of great extent, a second plane of suture is employed before uniting the edges (Fig. 117).

*Le Fort's Method*<sup>41</sup> resembles Demarquay's, from which it was derived, although with a number of ingenious modifications.

It is applicable to complete lacerations which involve the entire length of the recto-vaginal septum. After separation of the sides of

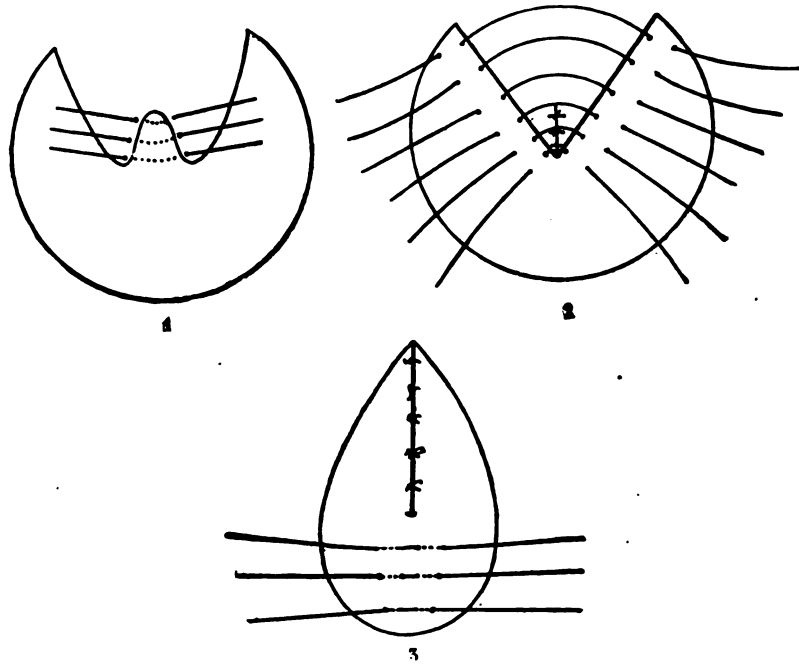

FIG. 115.—INCOMPLETE LACERATION OF THE PERINEUM; LAUENSTEIN'S SUTURE. 1, Suture of the anterior angle by the usual method; 2, submucous suture of the vaginal wall; 3, buried sutures in the depth of the wound.

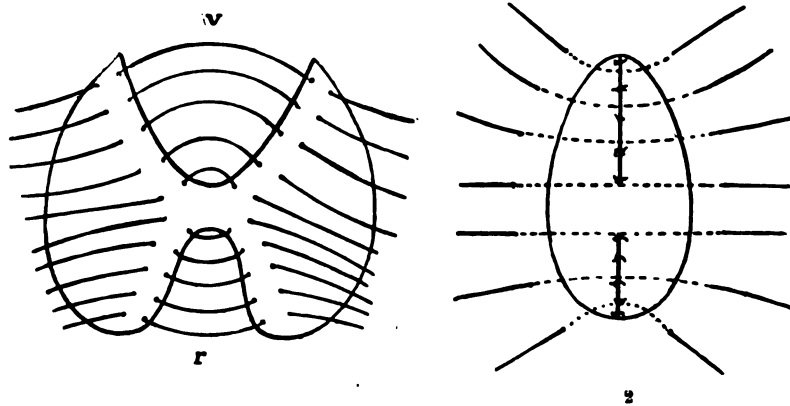

FIG. 116.—COMPLETE LACERATION OF THE PERINEUM; LAUENSTEIN'S SUTURE. 1, Introduction of the sutures which coapt the vaginal and rectal mucous membranes; 2, introduction of the perineal sutures after the vaginal and rectal have been fastened.

the vulva, an incision is made in the central intact portion of the septum at the point C (Fig. 118, 1), one centimetre in length, and including only the vaginal aspect of the septum; then a slightly convex

incision is made from C, following the lines C, D, E, and rising to the point E; from the same point C another incision CG is carried along the rectal portion of the remains of the septum, but without involving the rectal mucous membrane, to the sides of the anus.

These two incisions are separated by an acute angle; their extremities are united by a third curved incision EIG, which with them describes the triangle H, over which area the skin and cicatricial tissue are removed, so that there is a freshened triangle on each side. At this point of the operation the vaginal part of the septum is seized at the edge of the incision CDE with toothed forceps, and split as far as



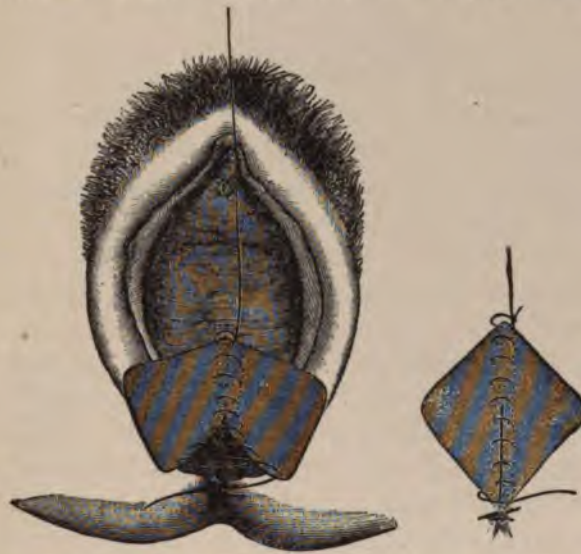

FIG. 117.—COMPLETE LACERATION OF THE PERINEUM; PERINEORRHAPHY. Martin's method. *a*, Deep plane of continuous suture; *b*, passage from the deep to the superficial.

the dotted line CE, which liberates the vaginal layer D, destined to be united by its deep and bleeding surface to the similar layer from the other side. This union is made in three planes as regards the septum: a rectal plane, formed by the suture of the two rectal edges; a vaginal plane, consisting of the two small flaps D; and a large intermediate plane formed by the junction of the two denuded triangles H.

To repair the rectal portion, a series of interrupted sutures is placed along the lines C, G, beginning at the flap C; the needle is introduced on the left border and passed from the rectum toward the vagina, then in the right flap (Fig. 118, 2) from the vagina toward the rectum. When the first suture has been drawn tight, a second is

placed in the same manner, then a third and a fourth, until the anterior wall of the rectum is wholly reconstructed down to the anus, although the separation from the vagina is by a very thin partition. Next the intermediate portion of the septum is formed, by adjusting the triangles H; the first thread is introduced outside of the line CE (Fig. 118, 3), at the point where the small triangle is inserted. The needle passes from above downward and from right to left in the thickness of the tissues, turns at the median line, ascends at the same depth in the substance of the opposite side of the wound, to emerge at one-half centimetre from the line CE; three or four such threads are passed in the same manner through the part which is to be the deepest portion of the septum. During this entire step of the operation the finger is kept in the rectum to serve as a guide and prevent the sutures from entering the cavity of the rectum; the sutures are placed, but not tightened until those for the perineum and the sphincter are in position; these are three or four in number according to the dimensions of the perineum. For the perineal series the needle enters at one and one-half centimetres from the perineal border of the denuded triangle H (Fig. 118, 3) penetrating to the depth of 1 cm.; the first suture being introduced near the point E, the second at G, and if necessary a third between the preceding. The ends of the three are united on either side by a quilled suture formed with a piece of rubber tube pierced with holes. The action of these sutures is exerted upon the deeper portions of the denuded surface and tends to bring the recto-vaginal septum toward the surface of the perineum. Before applying the rubbers and tying the sutures, the vaginal sutures are drawn tight, and in proportion as this is done a few superficial stitches are taken in the small vaginal flaps D, D; when the sutures are complete, Le Fort makes Dieffenbach's incisions if there is much tension.

*Richet's Method.*—This procedure is derived, like the preceding, from Demarquay's, but it presents many points which are original. It has been well described by Picqué,<sup>42</sup> from whom I take my description.

In the first step a curved incision is made a little distance from the free border of the recto-vaginal defect, circumscribing it, and permitting the division of the vaginal wall from the rectal portion of the septum. This incision is prolonged upward on each side at the mucocutaneous border as far as the cicatricial surface caused by the laceration extends, which is then denuded in the form of a butterfly. When



the incision and the denudation have been performed, Richet splits the septum in such a way that the area of surface thus exposed increases in proportion to its vicinity to the perineum, but even at its broadest portion the denuded surface does not exceed 8 to 10 mm. In this condition when the two portions of the divided perineal body are finally united, the flaps of the horizontal laceration are pressed together and form a projecting median fold.

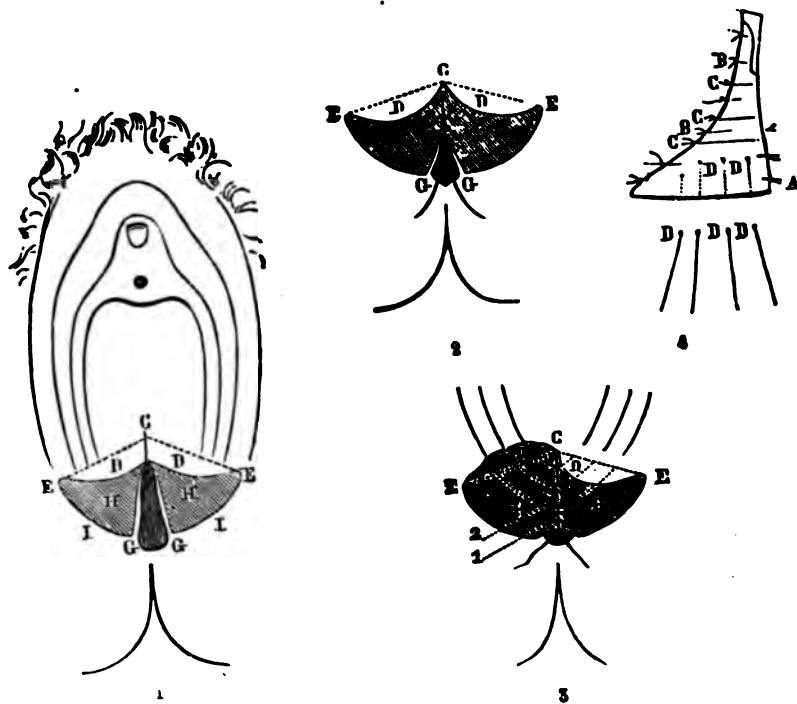

FIG. 118.—COMPLETE LACERATION OF THE PERINEUM. Le Fort's method. 1, Lines of incision; 2, repair of the rectal wall, line of the sutures; 3, repair of the vaginal septum; 4, vertical section showing the disposition of the sutures.

In the second step the borders of the vaginal flap are brought together by their bleeding surfaces and secured with a few sutures whose ends are laid over the mons veneris. The posterior sutures are placed first. The anterior sutures should not be completed before the perineum is united, except where the defect is of small extent. The apposition of the flaps by their bleeding surfaces produces a projecting median fold.

The third step includes the formation of the perineal body by the union of the lateral denuded surfaces by three or four quill sutures deeply placed to secure as perfect apposition as possible. Richet



septum and makes it project forward, rendering the vivification of the median part more easy; during the dissection on the lateral portions it is equally necessary to have the assistant draw the part under the knife tense by gentle traction outward. When the required surface has been prepared, the field of operation should be cleared of blood and all oozing stopped by the application of a cold antiseptic solution (weak boric or carbolic acid or bichloride). Then the suture is begun, which is the special point in Emmet's method. The sutures

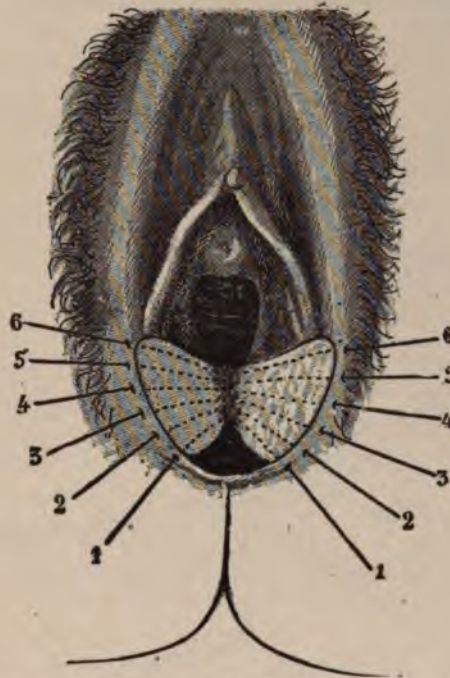

FIG. 119.—COMPLETE RUPTURE OF THE PERINEUM; PERINEORRHAPHY. Emmet's method; the freshened surface and the sutures in place.

are placed with a needle mounted on a handle and strongly curved (Fig. 19, Vol. I.), or with a large Hagedorn needle firmly held by my holder (Fig. 21 and Fig. 24, 3, Vol. I.), and medium-sized silver wire is used; they are passed from behind forward. On the left side of the perineum the operator inserts the point of the needle held in the right hand, about 1 cm. external and posterior to the posterior margin of the anus. It then traverses the lower part of the recto-vaginal septum, to emerge on the right side of the anus at a point exactly opposite its insertion. If the tissues are very thick, it is better to pass the needle in two motions, penetrating first to the septum, withdraw-

ing it and reintroducing it so that it exactly reaches its point of exit. During the whole of this step the introduction of the finger into the rectum is absolutely indispensable; it stretches the septum, guides the needle, and prevents its issue in the cavity of the rectum. This manœuvre of passing the sutures demands great attention on the part of the operator, and should be performed with a certain gentleness, in order that the needle may not enter the rectum or lose itself in the tissues, and emerge at a point which is not symmetrical with its insertion. Four or five sutures are placed in this manner. Intro-

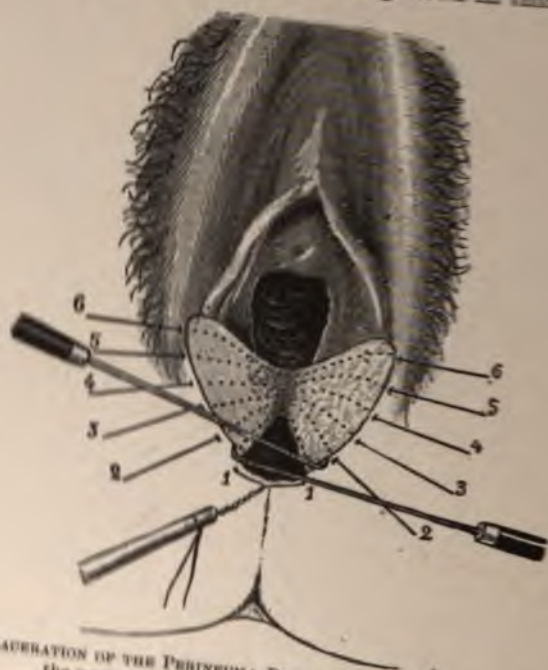

FIG. 120.—COMPLETE LAUBRATION OF THE PERINEUM; PERINEORRHAPHY. Emmet's method; tightening the posterior suture, which includes the sphincter.

duced 1 cm. from the line of denudation, they pass parallel across the septum at the distance of about  $\frac{1}{2}$  cm. from each other, and appear on the opposite side of the perineum.

It is of great importance to pass the first suture in an exact manner, as it unites the severed ends of the sphincter and restores the anus as nearly as possible to its former condition. It should penetrate the bleeding surface very near its posterior border, and pass deeply in the angle of division of the septum, where it is to secure its supporting point. Generally five or six deep sutures are all that are necessary. If the region of the fourchette is not accurately ad-

justed, a superficial suture at this point will be necessary. The same is true if the skin flaps of the perineal incision are not brought into perfect apposition, when a few complementary sutures will be required superficially. The operation is terminated by a careful cleansing of the parts with an antiseptic solution, after which the dressing is applied.

As is evident from the preceding description, Emmet's procedure for complete rupture is a method of a single series of sutures, except in unusual cases. Here there is no rectal suture and no vaginal, all the stitches are passed on a single plane, from the skin through the recto-vaginal septum or the vaginal wall, thus producing a great simplification of the operation. But that is not the principal object. What was proposed, according to Emmet and Thomas, was to pass the lower suture in such a way that the extremities of the retracted sphincter

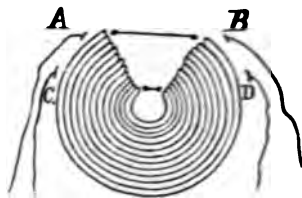

FIG. 121.—DIAGRAM OF THE SUTURE OF THE SPHINCTER BY EMMET'S METHOD.

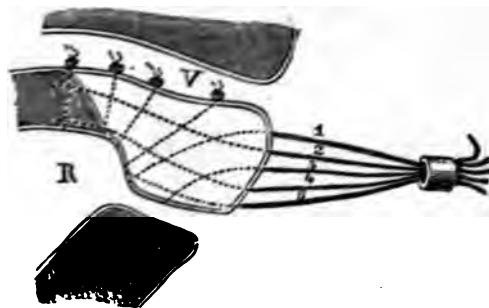

FIG. 122.—COMPLETE LACERATION OF THE PERINEUM AND THE RECTO-VAGINAL SEPTUM; PERINEORRHAPHY. EMMET'S METHOD. (Vertical section showing the plan of the sutures.)

would be drawn forward and the muscular ring restored to its normal form and function. However that may be, the application of this posterior suture demands careful attention. When the operation has been finished, the surgeon should pass his finger into the rectum to assure himself that this suture has not contracted the calibre of the rectum, for in that case there would not be an easy exit for the gas and fæces.

A great advantage of this method is that, by closing the defect in the recto-vaginal wall by a constricting suture, the solution of continuity is obliterated as one shuts a purse by drawing its strings; and as the septum is brought lower, the isolated suture of the vagina may be dispensed with. Thus is realized the exact occlusion of the vaginal wound and the protection of the line of union which Lan-



greatest endeavor to obtain by his anteroposterior flap, and the use of the rectal suture diminishes the risk of infection.

If a very high division of the septum renders the same necessary, Emmet freshens only the vaginal surface of this incision, and puts his sutures under the bleeding area in its whole extent, uniting the intestinal canal, fastening them by leaden shot in the interior of the vagina (Fig. 122). But this supplementary operation is also necessary, and the type of the method remains that of the single perineal suture.

*Lawson Tait's Method.*—This procedure differs but little from that applied to partial lacerations (page 303). The surgeon begins by

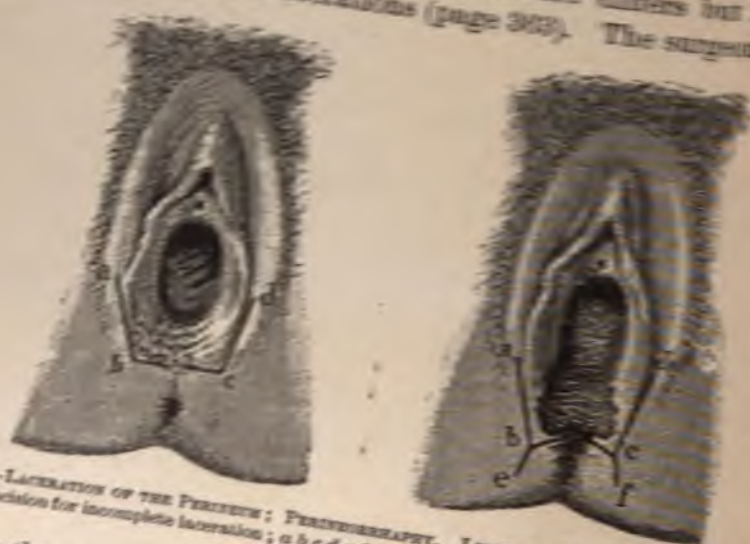

FIG. 122.—LACERATION OF THE PERINEUM; PERINEORRHAPHY. LAWSON TAIT'S METHOD. *a b c d e f*, line of incision for complete laceration.

splitting the recto-vaginal septum and thus forming a rectal and a vaginal flap, the extent of this depending on the size of the laceration; according to Säger, it is best made with the bistoury. Laterally this division of the septum is carried to the vertical lines which unite the labia minora to the labia majora, which is sufficient in partial laceration; and to these lines a posterior incision may be added which with them produces a figure like the letter "H," the transverse bar which joins the two sides being nearer to the lower part of the letter (Fig. 123). On these lateral portions the bistoury may be replaced by the scissors. Then the vaginal flap of the septum is carried upward and the rectal downward, so that the mucous surfaces may be carefully liberated by the scissors between the angles of the lines of section.

The two flaps, vaginal and rectal, when they are separated, form a quadrilateral, at the bottom of which is the intact portion of the septum (see Plate III.); laterally they are attached to the soft parts by a thick margin, which must be divided. The transverse division of the septum is accomplished when the bistoury passes deeply inward to cut the lateral portions, whose section should be thorough.

Great care should be employed in placing the first suture to see that it traverses the ends of the sphincter, whose situation may be recognized before the denudation by the small dimple on each side of the cicatrix. This suture is made by Tait and Mundé of silkworm gut, but by Sānger of silver, as in partial laceration. All the sutures



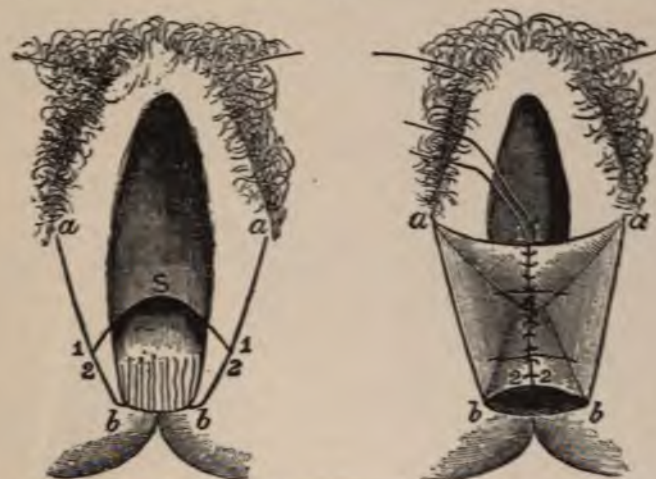

FIGS. 124 AND 125.—COMPLETE LACERATION OF THE PERINEUM; PERINEORRHAPHY. Simpson's method; vivification; sutures.

appear on the perineum and none are tied in the rectum. Tait does not include the skin in the deep series; Mundé advises to do so; Martin employs the continuous catgut suture on superposed planes.

Iodoform in powder is used for the dressing, and the sutures are removed on the seventh and fourteenth days.

*Simpson's Method.*—From the chronological standpoint this procedure should be described before the preceding, which it much anticipated; but as it is less important, I will treat it as an appendix. It resembles Tait's in the manner of denuding the tissues, but differs from it in the sutures; my description is taken from Hart and Barbour.<sup>46</sup>

The first incision starts from the end of the recto-vaginal septum, enters both rectum and vagina, follows the internal face of the labium

majus from within outward, and emerges at the point 1; another incision is made from the point *a*, parallel to the orifice of the vulva, passing by the external extremity of the first incision and stopping at *b*, at the end of the sphincter. This is repeated on the other side. The two triangular flaps thus obtained are dissected (Fig. 125); the flap *aIS* is lifted forward on each side, so that the angles marked 1 in the first figure reunite with each other in the second. The vaginal flaps are sutured with silver or silk, taking care to tie them on the vaginal surface; the ends are left long, and hang out of the vagina. In the rectum it is better to employ catgut and cut the ends short.

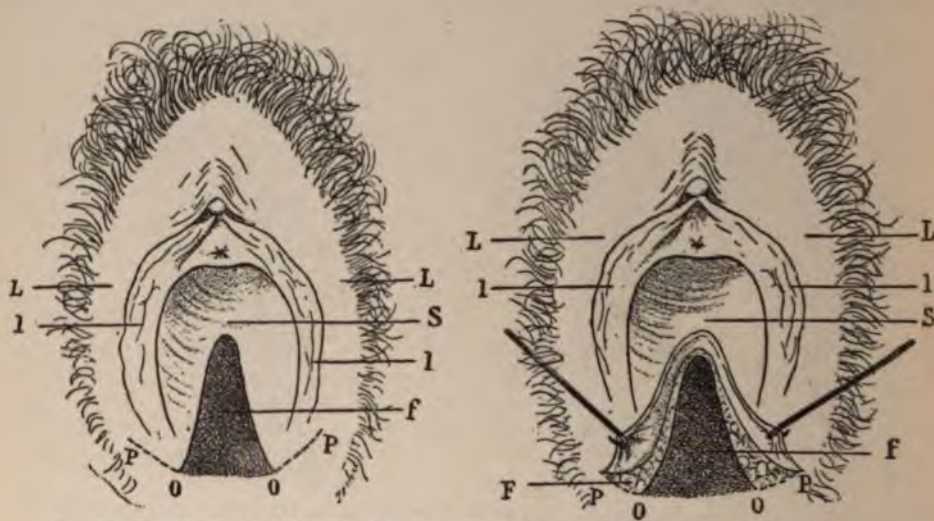

FIG. 126.—LACERATION OF THE RECTO-VAGINAL SEPTUM; METHOD OF SPLITTING (FRITSCH-WALZBERG). S, Recto-vaginal septum; *f*, laceration of the same; L, labium majus; *l*, labium minus; P, perineum; F, rectal portion of the septum.

To close the bleeding cavity which results, two deep perineal sutures are passed, and tied over metal plates. A few superficial stitches complete the operation.

*Fritsch's Method.*<sup>47</sup>—This procedure still more closely resembles Tait's, and like it is based on the principle of splitting the septum, instead of denuding the tissues, with the object of avoiding the formation of new cicatricial tissue. Fritsch detaches the rectum from the vagina in the partial lacerations, and adds to this a lateral incision for the sphincter when its ends are retracted; he unites these by a provisional stitch, which serves during the operation to restore the shape of the orifice and permit the regular process of reunion. He then sutures the rectal mucous membrane with separate catgut points



placed in the vagina and tied at the bottom of the wound. To avoid infection of the wound, according to Lauenstein's teaching, these sutures should not penetrate the rectum. The same sutures close the vagina without penetrating it. The perineum is then completed by a series of buried sutures on superposed planes, which Fritsch prefers to the continuous catgut suture in terraces.

If the laceration of the septum extend very far upward, it may be necessary to split it and suture it according to Walzberg's <sup>48</sup> plan (Fig. 127).

*After-Treatment.*—The dressing includes great cleanliness and the local application of iodoform powder. It is well also to catheterize the patient for the first few days, to avoid having the vulva soiled.

A very important question is whether the patient shall be kept constipated during the first few days. It is certain that the contact

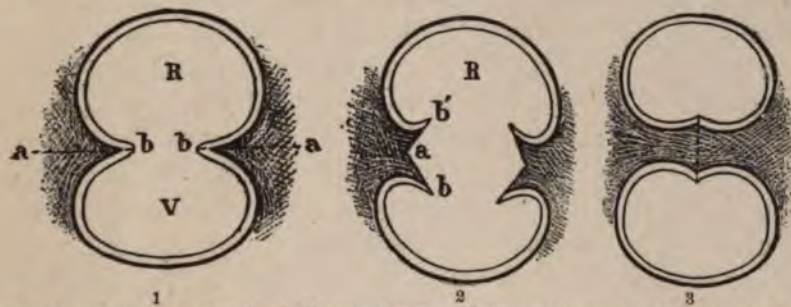

FIG. 127.—LACERATION OF THE RECTO-VAGINAL SEPTUM; METHOD OF SPLITTING (FRITSCH-WALZBERG).  
Diagram. R, Rectum; V, vagina; a b', incision; 1, incision; 2, division; 3, reunion.

of fecal matters will infect the wound, especially if the sutures traverse the mucous membrane; but, on the other hand, the passage of hardened masses is apt to tear the uniting surfaces apart. Constipation not only presents a mechanical danger, but is also harmful by the trouble which it causes in the general condition of the patient, thus interfering with the process of repair. It is well, I think, to put the patient on a fluid diet for the first week, and to administer a gentle laxative at about the fifth day. When one or two stools have been produced, no attempt should be made to excite others, and if the simple laxative effect has been exceeded, give a little opium; four days afterward a new evacuation may be provoked. During the first few days the patient is apt to be tormented by intestinal gas; if that is the case, a soft rubber tube is carefully passed into the rectum several times a day to the depth of three to four inches.

The thighs should be placed close together and lightly tied, and

the patient should not be allowed to assume the sitting posture before the third week. The greatest cleanliness must be maintained, the vulva and the perineum being washed after each act of micturition or defecation.

The temperature must also be carefully watched, fever announcing the infection of the wound or the formation of an abscess. This occurs when part of the wound surface has not been exactly coapted and there remains a dead space for the accumulation of blood or serum in the deeper portions of the perineum, which furnishes an excellent nidus for the development of bacteria introduced during an operation which was not sufficiently aseptic or along the sutures. The part then becomes tense, painful, and œdematous, and the sutures sink deeply into the swollen tissues. If not quickly relieved, the inflammation becomes more intense and causes the total disunion of the flaps; at times, by an opportune removal of one or two sutures, the inflammatory process may be limited to a small area and the disunion is only partial. If this occurs in the perineal aspect of the part, only a portion of the wound fails to unite by first intention; but if it involves the recto-vaginal septum, there is great danger of the formation of fistula. If the perforation is very small, it may be obliterated by the granulation with the aid of cauterization; but if it is more extensive, it persists, and necessitates a new operation, which should not be undertaken before a month after the perineorrhaphy. The pathognomonic symptom of this deep separation is incontinence of gas, complained of anew by the patient.

In general, the perineal sutures of silver, silkworm gut, or silk are removed on the tenth or twelfth day, when they begin to cut and irritate the tissues; if there is no sign of local inflammation, we may wait a little longer, especially when silver has been used. The vaginal sutures are removed the last; catgut may be left alone.

The patient may begin to walk at the end of two months, and the sexual relation be resumed at the end of six.

*Prognosis and Results of Perineorrhaphy.*—The operation is not really a grave one. There is no fear of great hemorrhage or of septicæmia; the cases of the latter complication are all, with rare exceptions, of very ancient date.

The results are also very much better since we ceased to fear supuration. Before that, the absence of antiseptics and the multiplication of sutures in the rectum and the vagina made infection of the wound almost a certainty; and when the union was complete superfi-





—



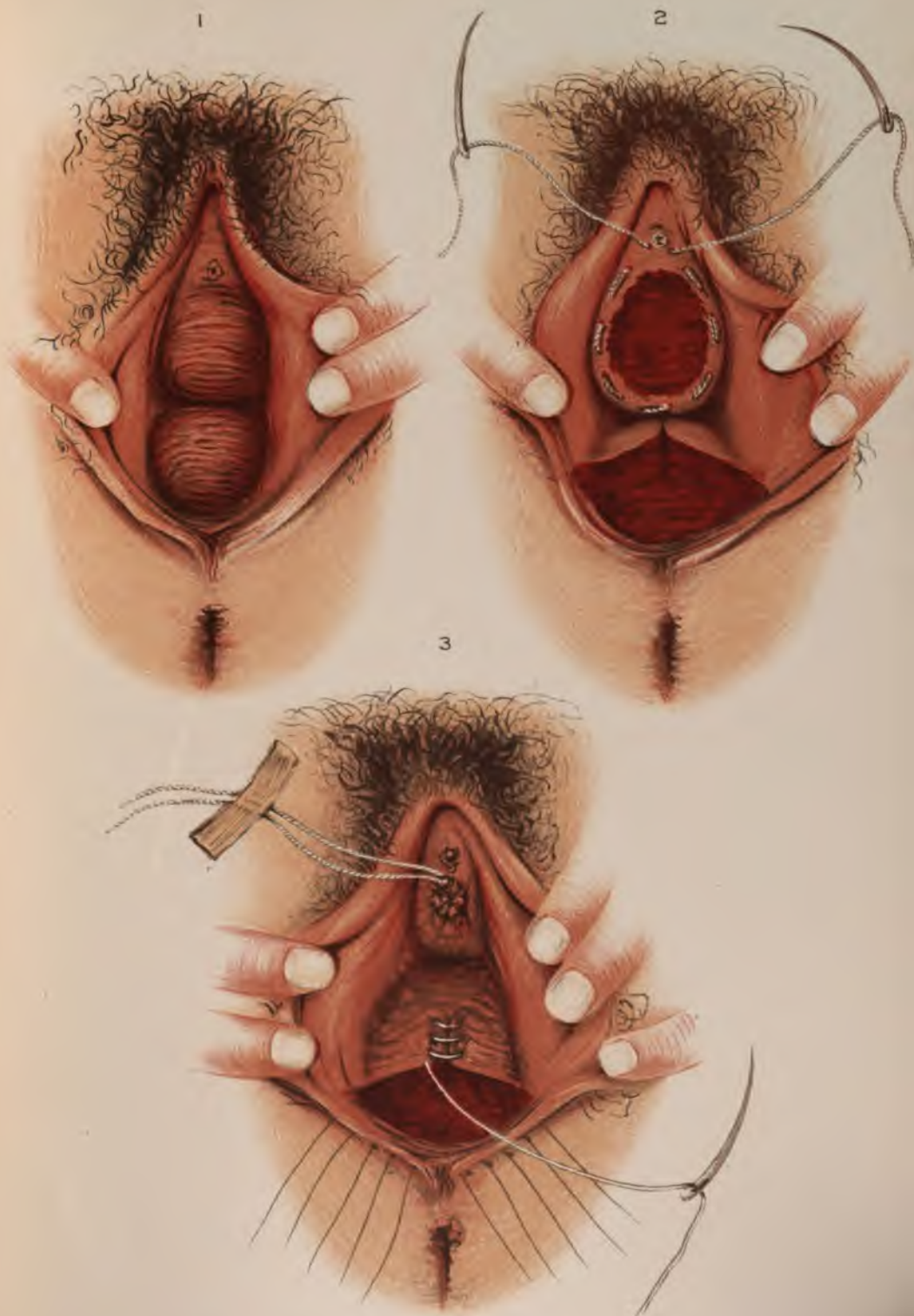

STOLTZ'S OPERATION FOR CYSTOCELE.  
HEGAR'S OPERATION FOR RECTOCELE.

LINTNER, EDDY & CLAUDE, LITH. N. Y.

1889, No. 6. Mendes de Leon of Amsterdam: *Centr. f. Gyn.*, 1889, No. 23. On the other hand, the method of Tait has been opposed in Germany by Hirschberg of Frankfurt, Schatz and Hegar: 3d Congress of German Gynecologists, Freiburg, June, 1889. *Centr. f. Gyn.*, 1889, No. 30.

34. Zweifel: *Die Krankh. der äusser. weibl. Genit.*, etc. *Deutsch. Chir.*, Lief. 61, p. 116, 1885.

35. Emmet: *Amer. Jour. Obst.*, December, 1891.

36. Sänger: *Loc. cit.* (31). For the technique of the procedure, see also Mundé: *My Experience with the Flap-splitting Operation*. *Amer. Jour. Obst.*, July, 1889. N. Macphatter: *Tait's Operation for Lacerated Perineum*: *Ibid.*, Nov., 1889.

37. A. Martin: *Ueber die Lappen-Dammoperat.* *Berlin. klin. Wochens.*, 1889, No. 6. See on this subject the discussion at the Obstet. and Gyn. Soc. of Berlin, Jan. 11th, 1889. *Centr. f. Gyn.*, 1889, No. 9. Riedinger (*Wien. klin. Woch.*, 1888, No. 26) also employs the continuous suture. Obrik (*Hospitals Tidende*, 1888, Bd. vi., Nos. 35-47), terrace suture with silk.

38. C. Lauenstein: *Die Vermeid. der Stichkanäle in Scheide*, etc. *Centr. f. Gyn.*, 1886, No. 4.

39. This danger of infection from sutures which enter the natural cavities had already been noticed by Kraske: *Ueber einen tödlichen Zufall nach der Gastrotom.* *Centr. f. Chirurg.*, 1881, No. 3.

40. Werth: *Centr. f. Gyn.*, 1879, No. 23.

41. Le Fort: *Manuel de Méd. Opérat. de Malgaigne*, 9th edit., vol. ii., p. 716. His method was practised for the first time on November 25th, 1868, and published March 2d, 1869, preceding by a few days, he says, the similar operation of Richet. Demarquay's method dates from the year 1858.

42. Picqué: *Encyclop. Internat. de Chir.*, French edit., vol. vii., p. 753. The procedures of Le Fort and Richet may be compared to those of Marc Sée and Polaillon (*Bull. Soc. Chir.*, 1885, p. 242). They differ only in details. The procedure of Terrillon (*Annal. de Gyn.*, 1879, and *Bull. Soc. Chir.*, April 15th, 1885) resembles Emmet's in the manner of suture, but he makes his first superficially and his second deeper, like Roux and Trélat.

43. J. Hue: *Bull. Soc. Chir.*, 1886, p. 710. Kirrison: *Dict. Sci. Méd.*, Art. *Perineorrhaphy*. Picqué: *Encycl. Inter. de Chir.*, vol. vii.

44. Le Fort: *Man. de Méd. Opér.*, etc., p. 726.

45. H. T. Hanks: *Medical Record*, New York, July 1st, 1882. Mundé: *Minor Surg. Gyn.*, 1885, p. 501-502.

46. Hart and Barbour: *Man. de Gyn.*, French trans., 1886, p. 600.

47. Fritsch: *Die Krankh. der Frauen*, 3d edit., 1886. *Ueber Perineoplast.* *Centr. f. Gyn.*, No. 30, July 23d, 1887.

48. Walzberg: *Ueber Dammbildung vermit. Spalt.*, etc. *Arch. f. klin. Chir.*, Bd. xxxvii., Heft 4, 1888.

## CHAPTER XVIII.

### INFLAMMATION, OEDEMA, GANGRENE, ERYSIPELAS, ECZEMA, AND HERPES OF THE VULVA.

**VULVITIS.**—*Pathology.*—The vulva is formed of parts which are very distinct anatomically, comprising: Cutaneous folds, the labia majora; mucous folds, the labia minora and the hymen; and orifices of canals, the urinary meatus and the ducts of Bartholin's glands.

The inflammations which affect these various parts have very diverse characters, and the attempt has been made to indicate the chief differences by the use of the term sebaceous vulvitis for an inflammation which is localized in the integument, and mucous vulvitis where it is internal. But commonly all the parts found in this region are involved together by a diffuse inflammation. The sebaceous and sudoriparous glands in the skin are most frequently the starting-point for the inflammation of acne and furunculosis of the labia majora (Verneuil). On the other hand, the orifices of the excretory ducts of Bartholin, the mucous crypts which are found about the meatus and which Skene has described as glands, and the meatus itself are the principal foci for inflammation on the mucous surface. Inguinal adenitis is a frequent consequence of vulvitis of the cutaneous type. It is rarely seen unless in the puerperal state there has been suppuration of the labia majora in their loose cellular tissue; but it often attacks the vulvo-vaginal glands.

*Symptoms.*—A sharp local pain, which is increased by walking and the contact of the urine, is the first sign which the patient notices. A fairly abundant and at times fetid discharge bathes the region, irritates the internal surfaces of the thighs and, in children, the intergluteal fold. On the grayish floor of these erosions there may appear ganglionic engorgement which resembles syphilis. The mucous membrane of the labia minora and the fourchette is red and swollen; pus mingled with smegma accumulates between the labia; the latter become oedematous and present very small pustules at the bases of the hairs; the larger of these resemble furuncles, and circumscribed abscesses may result.



Huguier has described a cutaneous form of this affection under the name of vulvar folliculitis, which presents three periods—eruption, suppuration, and decline.<sup>1</sup> The affection may terminate by induration, the small tumor which results resembling sebaceous acne; this is the *acne varioliforme* of Bazin and the vulvar exdermoptosis of Huguier. The small buttons thus formed are of the size of a hemp-seed, and although indurated have no inflammation about them; the skin between is completely healthy.<sup>2</sup>

The intensity of the inflammation varies. When it is very acute, it may cause fever, and there is then usually a complicating lymphadenitis of the inguinal region, with suppuration. Probably it is to this lymphangitis that suppuration of the labium majus, or phlegmonous vulvitis has always been attributed; it is rarely observed. Inflammation of the meatus provokes dysuria. If the inflammation involves the glands of Bartholin, it is manifested by the tumor which forms, and the pus which may be expressed from its duct.

*Diagnosis.*—It is easy to recognize vulvitis, but the important point is to determine the complications of the urethra, the vulvo-vaginal glands, and the vagina.

The etiology is very obscure in certain cases. It must not be forgotten that, in lymphatic infants who are deprived of all hygienic care, a very intense vulvar catarrh may arise without any contagion, by simple decomposition of the smegma, and cause erosions and even ulceration. In a medico-legal examination, therefore, we should not too hastily assume either violation or contagion in the absence of other proof. Phlegmon of the labium majus may be distinguished from abscess of the vulvo-vaginal gland by the situation of the tumor and the fluctuation toward the external or cutaneous aspect of the part.

*Etiology.*—Of all the causes of vulvitis, the most frequent is certainly gonorrheal contagion. This is the cause even in those cases where we hesitate to make the assertion, as in the epidemics of vulvitis and vulvo-vaginitis which are observed where a number of children are herded together in boarding-houses and hospitals. For the details I refer to the chapter on vaginitis. There is no doubt, on the other hand, that saprogenic microbes may develop independently of the gonococcus in children and poorly nourished women, and cause attacks of vulvitis which might be termed sordid. Small lymphatic children and obese women are particularly disposed to this form, especially in the poorer classes. With children the *oxyuris* may also share in the production of the affection.

Gangrene of the vulva<sup>4</sup> may be caused by traumatism during parturition, when to this local cause there is added the influence of a general infection, as puerperal fever. Other forms of septicæmia may have the same result; typhoid, scarlatina, variola, etc.

Weak and scrofulous infants have gangrene of the vulva as they have noma of the mouth; this may also be epidemic and fatal.

The treatment consists in maintaining the vagina aseptic and keeping its walls separated to prevent the formation of adhesions.

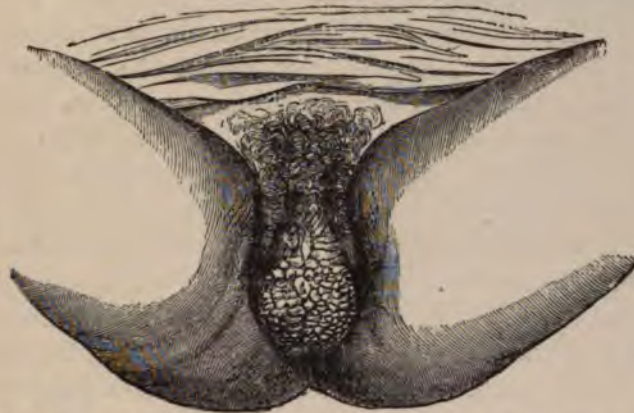

FIG. 128.—HARD HYPERTROPHIC OEDEMA OF THE LEFT NYMPHA, FOLLOWING A SYPHILITIC LESION, MacClintock.

**ERYSIPELAS.**—Primary erysipelas of the vulva appears quite often in the new-born, just as it occurs also at the umbilicus; it is very serious and frequently ends in death.

In menstruating women there is often an attack of erysipelas which appears periodically at the time of the catamenia, and it has even been observed at the menstrual epoch in the absence of the flow, for which reason a supplementary character has been attributed to it.<sup>5</sup> It is probable that the microbes persist in the part, but are latent until aroused each month by the catamenial molimen.

As regards treatment, the local application of oxide of zinc in powder and bandaging with ethereal tincture of camphor, may give some relief. Hüter and Boeckel recommend the injection of one or two syringefuls of carbolic solution (2 or 3 in 100) hypodermically about the edges of the inflamed area, repeated night and morning. Lücke prescribes friction with turpentine.<sup>6</sup>

**ECZEMA.**—This affection may occur on the labia majora or the mons veneris as an acute or chronic inflammation.

In the acute form its onset is sudden, manifested by heat and followed by swelling and an intensely red color. Small transparent vesicles form, of the size of the head of a pin, scattered over the skin, but at times they are difficult to distinguish, as the scratching removes them; to discover them, the skin should be inspected by oblique light. There is often some disturbance of the stomach and catarrhal fever. The eruption is produced in the rheumatic especially in spring. At the end of about a fortnight the acute stage is over, and the patient passes to the chronic stage.

Chronic eczema most often appears as eczema rubrum (Hebra). In the acute form it is chiefly the labia majora which are attacked, but from here the inflammation spreads to the thighs, the perineum, and the anus. The labia are swollen, the vulva is patulous, and, as it is bathed in pus, at the first sight it resembles gonorrhœal vulvitis. The heat and itching are intolerable; painful fissures are produced at the fourchette, anus, and genito-crural folds, and to the excoriation succeeds the formation of crusts.

According to Hebra, in the majority of these cases there are complicating menstrual troubles, and the same fact has been mentioned for herpes by Lagneau. The influence of diabetes mellitus has been suggested; that of the rheumatic diathesis is unquestionable.

The excoriations and fissures which follow chronic eczema must be distinguished from syphilitic lesions. Herpes differs in the disposition which presents toward the collection of large vesicles, and the derma is thicker in eczema. Simple pruritis vulvæ causes no eruption.

The treatment in the acute stage requires the application of poultices and frequent laxatives; spices and pork should be forbidden. In the chronic form, bichloride lotions (1 : 1,000) are advantageous, and also inunctions with the following:

R	Iodoformi,	.	.	.	.	.	.	.	1.00 gm.
	Zinci oxidi,	.	.	.	.	.	.	.	2.00
	Lanolini,	.	.	.	.	.	.	.	30.00
M.	ft.	ung.							

The general treatment of the arthritic or scrofulous diathesis, or of diabetes if it be present, should not be neglected.

HERPES.—This affection is characterized by the formation of small transparent vesicles of the size of a pin's head to that of a pea, and either very few in number or multiple, from which fact it is divided

into discrete and confluent. A very rare form is solitary herpes (Fournier), which appears as a single erosion of large extent at times, resulting from the excoriation of a single group of vesicles.

At first herpes always causes a sensation of heat and smarting.

It begins as an area of redness either diffuse or confined to one spot, which soon covers itself with agminated vesicles; many of these patches fuse and produce a large pemphigoid bulla. When the vesicle is fully formed, it remains as a red or pale vesication, looking as if covered with a false membrane; the edges of the ulcer are scalloped; the whole is covered with a crust under which cicatrization goes on after eight to fifteen days. When this falls, the skin is rosy and turgid and sometimes resembles a syphilitic papule. The inguinal ganglia are often engorged, but they seldom suppurate. They are also painful, which distinguishes them from the subacute adenitis of syphilis.

Gastric disturbances occur with fever in the confluent form of the affection. The eruption usually appears two days before the menses. With some women this is repeated every month, and it often occurs in pregnancy. The congestion of the genital organs is then evidently the predisposing cause.

Any irritation of the vulva may produce an accidental herpes; such as gonorrhœal and syphilitic infection and neglect of ordinary cleanliness; the affection may also be constitutional, according to classic language; that is, caused by some trifling local irritation in a herpetic individual.

*Diagnosis.*—Fournier warns against confounding solitary herpes with chancre, and the ulcerations which follow discrete and confluent herpes with mucous plaques. But the syphilitic chancre presents more of the character of an erosion than of an ulceration; its surface is smooth, varnished, and of a deep red color. Sometimes, however, its centre is slightly excavated; it is then called the ulcerative form. But in the erosive form the principal lesion seems to be constituted not so much by an actual loss of substance, as by the formation of a small indurated plaque resembling parchment, which may be at once recognized by grasping it between the finger and the thumb, at a certain distance from the lesion and parallel with its surface. The indolent engorgement of the ganglia, in the form of the Pleiades, is characteristic, and there is neither itching nor smarting with chancre. The evolution of the herpetic lesions in a typical manner every eight to fifteen days, and the coexistence of other characteristic symptoms,



## CHAPTER XIX.

### LUPUS (ESTHIOMENE) OF THE VULVA.

*Definition.*—The name of esthiomene (*ἔσθιεν*—to devour) or lupus of the vulva has retained since the days of Huguier,<sup>1</sup> who first described it, a purely clinical signification. It is applied to lesions of a variable nature which present the common characters of a tendency to hypertrophy and a slow ulceration which has a progressively de-

FIG. 129.—LUPUS OF THE VULVA (THIN). Section vertical to the external surface. *a*, Normal epithelium; *b*, blood-vessel; *c*, infiltration of small cells about the *d*, fusiform connective-tissue cells.

structive effect on the vulvar region. This affection has been justly compared to lupus of the face on account of its appearance and course; but the demonstration of the tuberculous nature, as in lupus of the face, has yet to be made for the vulvar affection.

*Pathology.*—As every ulceration whose borders had a tendency to hypertrophy has been called lupus, it is not astonishing that the most diverse histological changes have been encountered in this disease, comparable to elephantiasis at one time and to tubular epithe-



the process of repair may build up a part several times, only to be broken down again. The ulceration is called serpiginous when it sends out prolongations toward the vestibule, and perforating when it produces deep excavations.

The discharge which comes from the ulcerations is not very abundant. Deep perforation and fistula of both rectum and bladder may be produced; and partial cicatrization of an ulcerated surface may cause retraction of the urinary meatus.

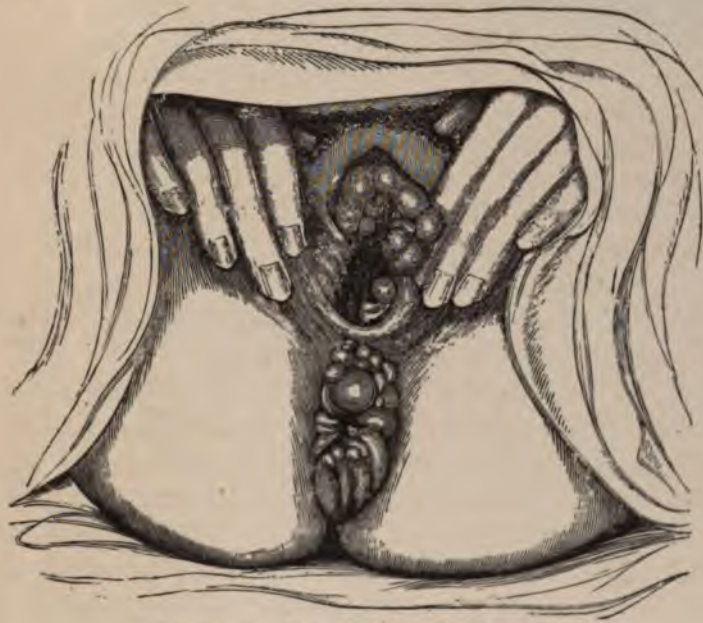

FIG. 131.—LUPUS OF THE VULVA (MACCLINTOCK).

2. *Hypertrophic Form.*—The hypertrophy, which is never absent even in the preceding form, assumes here very great importance; the nymphæ and the prepuce of the clitoris may become of double or triple their normal size, seeming to be infiltrated with œdema which gives them a firm and elastic consistency; in many other points in the adjacent skin there are tubercles or hypertrophic nodules which may invade the whole surface of the perineum; the surface is polished and glossy, of a red or violet color. In certain cases the hypertrophy of the labium majus reaches such a development that it suggests the idea of elephantiasis. These indurated parts are seldom painful, except when they are inflamed, while urethral caruncles are ordinarily very sensitive (Duncan).

These two forms are at times isolated, but usually they are found together.

*Diagnosis.*—The slow course of the affection, its accompanying hypertrophy, and the absence of any great engorgement of the ganglia serve to distinguish it from phagedænic chancre, tertiary syphilis, and cancer. It can be confounded with elephantiasis only where there is no marked induration of the tissues or spontaneous ulceration.

*Prognosis.*—The disease is a grave one, although it has such a slow course that it may progress eight or ten years. Death may occur from extension to the rectum or from peritonitis.

*Etiology.*—Lupus of the vulva is a rare affection. It is most often observed between the twentieth and the thirtieth year and in the lower classes, especially prostitutes. A predisposing cause of great importance is tuberculosis, of which it is often the cutaneous manifestation, although this has not yet been demonstrated anatomically. But it may be noted that two of Bernutz's patients, two of Fiquet's, and one of Le Fort's<sup>4</sup> had very evident tuberculous antecedents. Whatever causes an abnormal physiological condition, like privation, excess, hereditary syphilis, etc., predisposes to lupus.

*Treatment.*—This consists essentially in cauterization of the ulcers and excision of the hypertrophied portions. The actual cautery is preferable to potential cauteries, such as nitric acid (E. Martin), caustic potash (G. Veit), and sulphuric acid (Guillaumet). As to the scarification and scraping with the curette which have rendered such service in lupus of the face, they are of benefit here only in the erythematous form. Dressing with iodoform<sup>5</sup> and application of tincture of iodine have also been successful.

#### BIBLIOGRAPHY.

1. Huguier : Mém. de l'Acad. de Méd., 1849, p. 507.
2. Cornil : Arch. de Tocolog., vol. i., and Bull. Soc. Anat., 1874.
3. Leroy des Barres : Bull. Soc. Anat., January, 1870. Histological examination made by Cornil. J. M. Duncan : On the Ulceration or Lupus of the Female Generat. Organs, etc. Trans. London Obstetr. Soc., 1885, vol. xxvii., pp. 19 to 157 and 230 to 249. Histological examination by Thin.
4. Fiquet : Essai sur l'Esthiomène de la Région Vulvo-anale. Paris Thesis, 1876.
5. Siredey : Soc. Méd. des Hôp., July 22d, 1876.

## CHAPTER XX.

### TUMORS OF THE VULVA.

**VARICOSE TUMORS.**—During pregnancy it is not uncommon to see varices of the labium majus, which may reach a great size. Holden in one case found the labia majora of the size of the foetal head; the patient died of phlebitis.

Usually such tumors produce only a feeling of discomfort and weight in walking. They are of a bluish color, which becomes violet on the mucous surface. When they rupture, under the effect of some effort, or from traumatism, or spontaneously, they cause serious<sup>1</sup> or fatal hemorrhage.<sup>2</sup>

The varicose region should be sustained and lightly compressed with a T-bandage. [The patient should also wear an abdominal corset to lift the uterus and lessen the pressure on the pelvic veins, and should dress loosely, and with no constriction about the waist.]

**HÆMATOMA or *Thrombus*.**—The subcutaneous rupture of a varicose vein, often unrecognized before the accident, causes thrombus of the vulva. It occurs usually during labor, after violent manœuvres, exaggerated efforts, or the sudden issue of the head. In the non-pregnant condition it has been observed as the result of a blow or a fall, and its dimensions are then very much smaller.

Most commonly but one labium is distended with blood; it then presents a violet color, and may assume the proportions of the foetal head. It is a grave complication of parturition; in one hundred and twenty cases collected by Girard<sup>3</sup> there were twenty-four deaths.

The tumor thus formed may rupture and cause death, or suppurate and produce septicæmia. To avoid this complication the parts about the tumor should be incised, the cavity cleaned out, and, if necessary, a permanent forceps placed on the bleeding vessel, and the pouch stuffed with iodoform gauze. When, however, the tumor is very small, it may be trusted to nature to be absorbed, and all that is required is to keep the vagina aseptic.

**SIMPLE VEGETATIONS.**—This affection is also known under the name of papilloma or condyloma.



These mountains have been found to be built by the deposition of the  
 sedimentary materials of groups of different systems, beginning



Fig. 10. Generalized map of the Alps, showing

the general course of the ranges. They are surrounded by a wall of  
 and between ranges, and the influence of weathering may also be seen  
 and in the same position. The general course is indicated by the  
 line connecting the peaks of the ranges.

The general course of the ranges is indicated by the line



VOL. 5



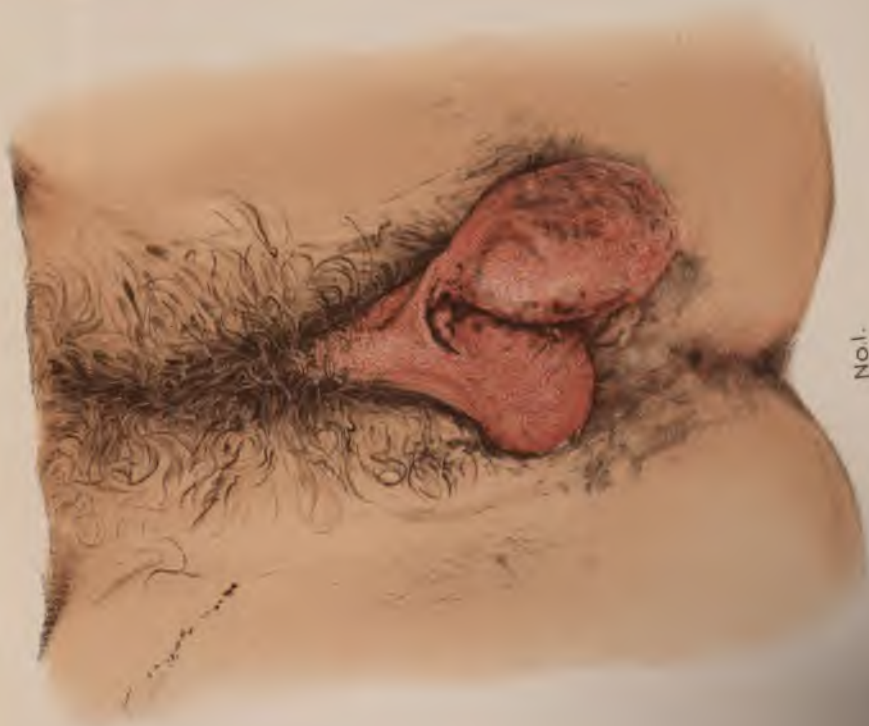

No. 1.



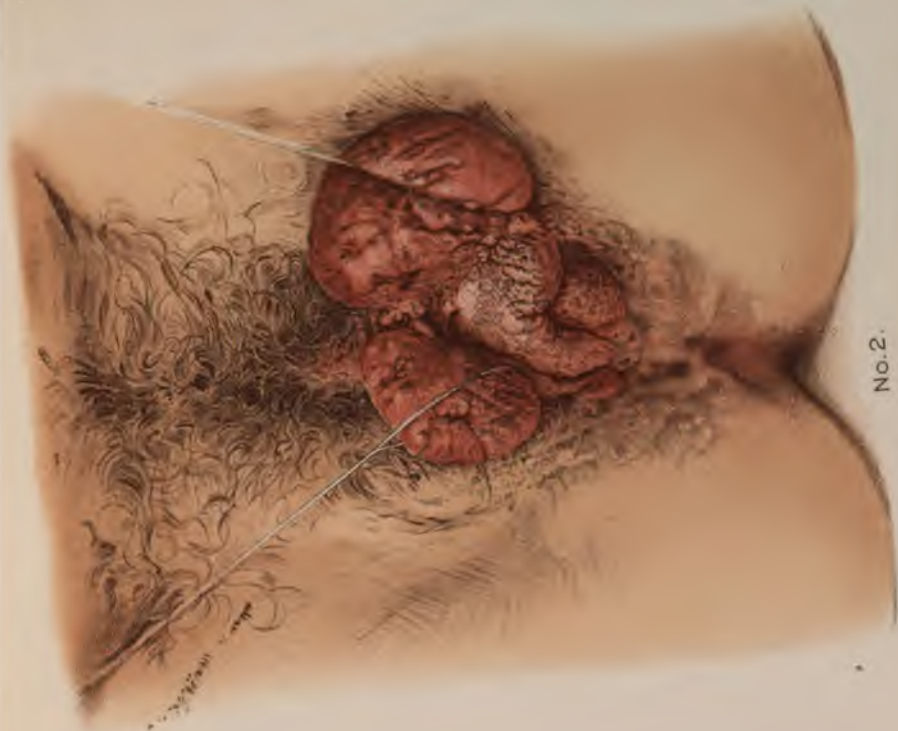

No. 2.

FIBROMATA OF LABIA MINORA

LACROIX, 1897 & CLAUDE, 1874, p. 1

1. In the first the entire derma is hypertrophied and returns to the embryonic condition. In the midst of this transformed tissue there are vast dilatations of the lymph spaces, comparable to those which are found in lymphangioma.

2. In the second form, which often succeeds to repeated œdema, the engorgement of the tissues extends over a large area, there is a stagnation of the lymph in the capillaries, larger trunks, and lacunæ of the lymph system; and particularly in this variety, the ganglia become the seat of fibrous alteration.

3. The third variety is chiefly remarkable for the enormous increase in the thickness of the derma. There is an abundant proliferation of all the elements of the derma, involving the connective tissue, the elastic fibres, and the smooth muscular cells, and, as in the other two forms, the lymph spaces are notably dilated. The obliteration of the lymphatics by proliferation of the endothelium has also been described. Certain pathologists have considered that the stagnation of the lymph, and its great abundance, play an important part in the pathogeny of the affection, as if it caused hypertrophy of the elements which it bathed. However that may be, there is no doubt that, in whatever form we consider it, the constant and predominant lesion is a wide dilatation of the lymph-vessels.

*Symptoms.*—The principal symptom is the tumefaction, which may reach such a degree that both walking and urination are interfered with. Ulceration may also be produced by friction, but the ulcers have a natural tendency to heal. The thickening of the tissues may invade the entire vulvar, perineal, and anal regions, and form enormous tumors, but usually without pain. Amenorrhœa is often observed.

The elephantiasis is called glabrous when the skin is smooth, verrucous when it is covered with warty projections, papillomatous when the papillæ are very much hypertrophied, hard when its consistency is firm, and soft when it yields to pressure, leaving an indentation as in œdema.

*Diagnosis.*—There are no great difficulties in determining the nature of the affection; the hypertrophic tumefaction of lupus always accompanies ulceration, and is confined within very narrow limits. Papillary vegetations are situated on the skin, while the thickening of elephantiasis involves also the framework of the derma. Pedicled fibromata and myxomata, which are sometimes called elephantiasis by an abuse of language, are always isolated and circumscribed tumors, while elephantiasis is essentially diffuse.

*Etiology.*—This affection is very rare in our climate, but is common in the Antilles and particularly in Barbadoes. In these countries the period of onset is often marked by acute lymphangitis and intense fever. Traumatism has been observed in some cases (Verneuil).

*Treatment.*—The only rational treatment is ablation with the bistoury, which I prefer to either écraseur or thermo- or galvano-cautery. Care must be taken to have the wound unite by first intention, as suppuration would here be peculiarly dangerous, on account of the number of the lymphatics and their great dilatation.

FIBROMA — *Fibromyoma* — *Myxoma*.—These tumors ordinarily occur in the labium majus, although they may be found in the nymphæ or the perineum. They are made up of fibrous tissue alone or in varying proportions with smooth muscular fibres or myxomatous tissue. They are at times of a soft consistency, forming when they are large one of the varieties of molluscum pendulum (Wilan<sup>5</sup>), or what has recently been described as molluscum simplex.<sup>6</sup>

These tumors are benign and of slow course; they may be enucleated or their pedicles may be cut, without danger of hemorrhage.

LIPOMA.—Lipoma of the vulva arises in the fatty tissue of the mons veneris, and may reach such a development that it appears more like elephantiasis. Stiegele<sup>7</sup> operated on one which weighed ten pounds; in one of Bruntzel's<sup>8</sup> cases the tumor increased greatly in size during pregnancy.

On section of the tumor, it is seen to be made up of lobuli, traversed by strong bands of fibrous tissue. The tumor is easily extirpated.

ENCHONDROMA.—Enchondroma of the vulvar region is a pathological curiosity. Cartilaginous tumors of the clitoris have been seen as large as the fist, furnished with a pedicle and presenting portions which were calcified (Schneevogt).<sup>9</sup> A case of pretended ossification of the clitoris reported by Beigel<sup>10</sup> is of this class, and also the curious case of Bartholin, so often cited, of the Venice courtesan who wounded her paramours with her ossified clitoris.<sup>11</sup>

NEUROMA.—I have found only two cases of this tumor in medical literature. One was a case of Simpson's,<sup>12</sup> where there was a painful nodule near the urinary meatus; the other is reported by Kennedy,<sup>13</sup> where there were tubercles which could be appreciated by touch, but could not be seen by a magnifying glass; this latter case is not indisputable.

CYSTS OF THE VULVA.—I will describe the cysts of Bartholin's









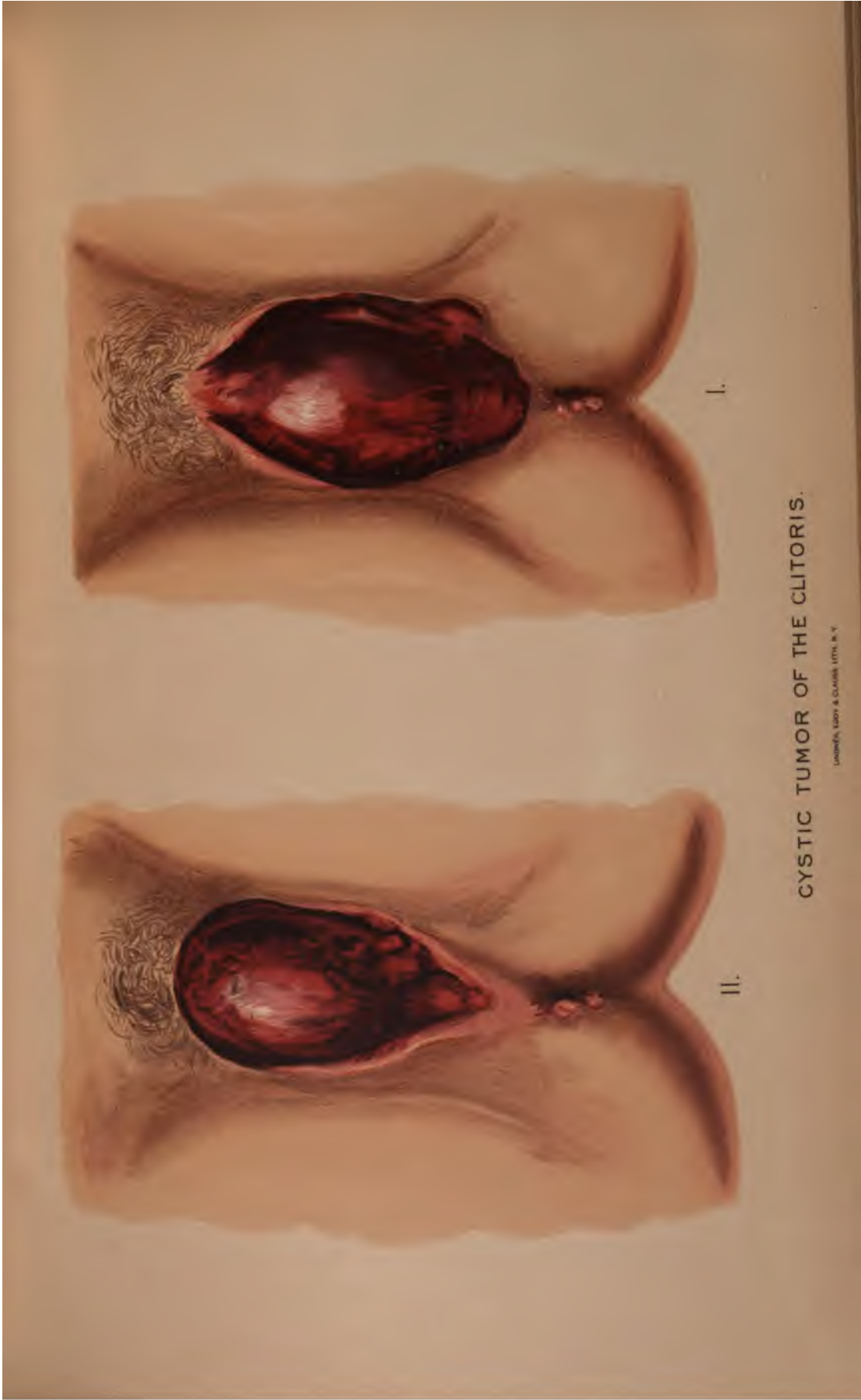

CYSTIC TUMOR OF THE CLITORIS.

LAUREN, LLOYD & CLARKE, LITH. N. Y.



they are due to the fusion of the two layers of the hymen, and has seen them in the process of formation, resembling a similar cystic development in the vagina.<sup>24</sup>

VASCULAR TUMORS OF THE URINARY MEATUS.—As I have endeavored to demonstrate,<sup>25</sup> the hymen is not an isolated structure, but only the greater portion of a hymeneal apparatus which comprises:

1. The masculine frænum vestibuli.
2. The ring inclosing the urinary meatus.

3. The hymen. If the meatus of a young girl is closely examined by drawing the hymen downward, the upward prolongation of this membrane is clearly seen to surround the external orifice of the urethra by a ring, which forms the superior portion of a figure of eight, of which the hymen forms the inferior and far larger part; this upper ring is surmounted by a thin vertical band, the masculine frænum, which starts from the meatus and loses itself in the upper third of the vestibule. This arrangement of the urethra in some women forms a decided projection, upon whose lower portion we may see a small tongue which lies detached within the urethra like a uvula. This appendage to the hymen is at times so distinct that it might be called a urethral hymen. Like the same structure in the vagina, it may be a continuous membrane, and cause imperforate urethra, or it may present an erectile structure which corresponds to its homology with the corpus spongiosum of the penis, of which the hymen represents the undeveloped matrix tissue, the fibro-elastic framework which has not become erectile. These considerations throw a certain light on the pathogeny of vascular tumors of the urethra and meatus.

*Pathology.*—First described by Morgagni<sup>26</sup> and noted by Boyer<sup>27</sup> and other authors, these tumors, which are for the most part pediculated and polypoid, have been for the first time made the subject of histological examination by G. Simon<sup>28</sup> and Verneuil.<sup>29</sup> The latter author has given them the name of papillary polyps and lays great stress upon their vascularity. To these tumors the term urethral hemorrhoids<sup>30</sup> has been applied, and Wedl<sup>31</sup> compares the vessels of the pathological tissue to the vasa vorticosa of the choroid. According to Virchow, the difference between these tumors and ordinary telangiectasis consists in the fact that the vessels are not dilated nor are their walls thickened. Jondeau<sup>32</sup> found, in two tumors of this class which he examined, connective tissue of the adult type mingled with elastic fibres, and between the trabeculæ were dilated vessels,





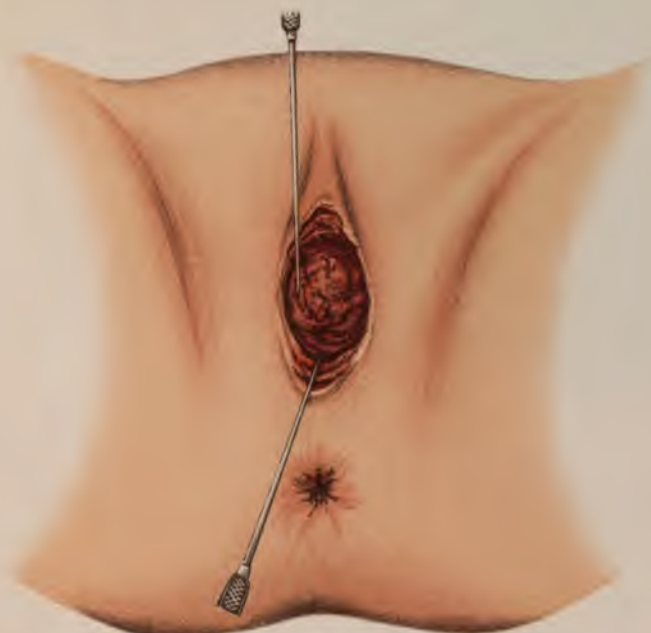

PROLAPSE OF THE URETHRA.



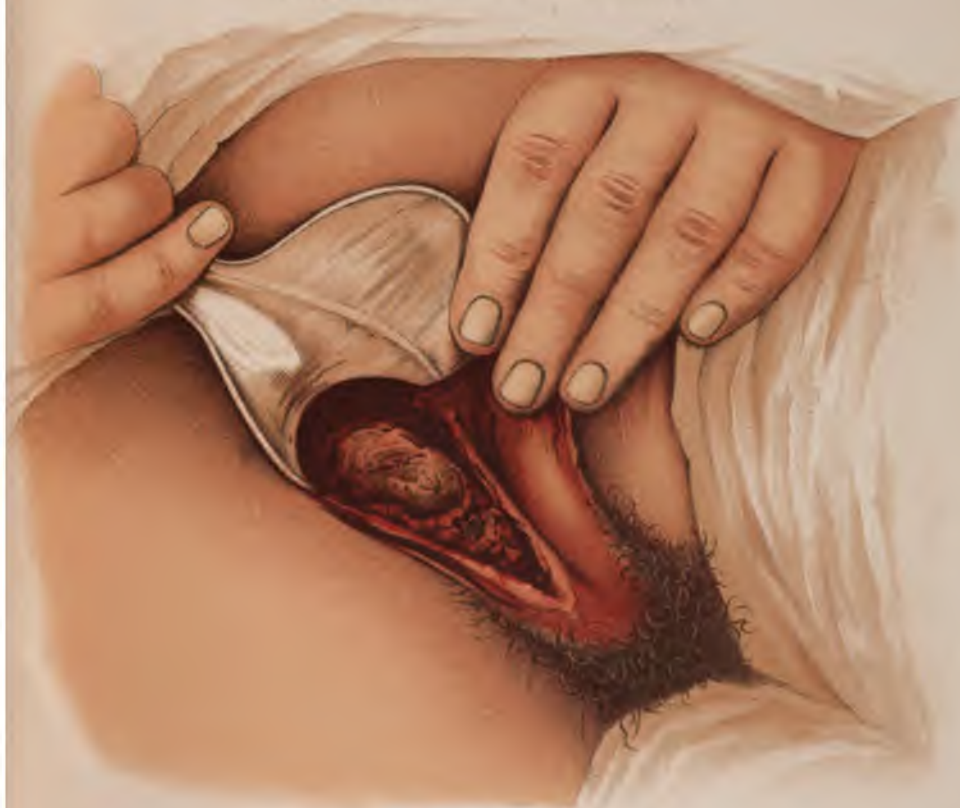

TRUE CYSTOCELE.



The most frequent seat of the tumor is in the lower portion of the meatus, where is found the uvula which I have described as normal in some cases, and its insertion is apt to be broad; but it may be pedicled or constricted at the base. The color of these tumors is often violet or wine-color, and pressure turns them pale and also diminishes their volume. The surface is smooth, easily torn, and bleeds with great freedom. General prolapse forms a cylindrical tumor, which occupies the normal place of the meatus and presents at its end an opening which is at times difficult to discover; it is seldom reducible. (See Plate VIII.) These tumors cause pain spontaneously and at the moment of urination or coitus, and they may be the origin of vaginismus;<sup>38</sup> there are also occasionally crises of dysuria and retention by reflex action.

*Diagnosis.*—The painful nature of the complaint, in the absence of a local examination, would suggest either cystitis, vaginismus, or metritis. From the character of the tumor it is impossible to mistake it for epithelioma. Prolapse of the urethral membrane is not an essentially distinct lesion; it is the diffuse and less vascular form of the tumor whose circumscribed type is the polyp.<sup>39</sup>

*Treatment.*—When the tumor is well pedicled, its base may be ligated with an elastic band, and its mortification thus produced. But the simplest and least painful treatment is excision, with cauterization, after applying cocaine. When the thermo-cautery is employed, there is no need of fearing hemorrhage, which may be annoying if a cutting instrument is used. The meatus will not be abnormally contracted if we do not cauterize the entire circumference of its orifice, which is unnecessary even when the prolapse of the membrane occupies the whole of the opening. The ablation of two segments and their cauterization is sufficient, even in the latter case; hemorrhage is easily controlled by a catgut suture.

**CANCER OF THE VULVA.**—*Pathology.*—Primitive cancer of the vulva is rare, especially as compared with the same affection of the uterus. In 7,479 women who suffered with cancer, Gurtl<sup>40</sup> found 72 cases of cancer of the vulva, about 1%; this proportion seems too large, for it is probable that many of these cancers were secondary.

Cancer of the external genitals in the female presents many histological and anatomical forms. Histologically there may be epithelioma, either pavement or tubular, or sarcoma with its variety melano-sarcoma. Topographically there are two types, according as the neoplasm is developed in the clitoris or nymphæ, forming the variety

a hard cylinder. The ulceration has uneven borders covered with scales and crusts from the concretions of the discharge, and the adjacent skin is infiltrated and hard from oedema, presenting the appearance and consistency of orange peel; the pubic hair may fall out completely, and thus the vulva becomes entirely smooth. The secretion is serous or purulent; hemorrhage is rare. The ganglia of the groin rapidly swell and show all the signs of cancerous infection; from here the disease may become general, and death is hastened by some complication, as phlebitis or pleurisy. The vagina, the rectum, and the bladder are finally involved, and the pain caused by inflammation of these parts is then very severe.

*Course.—Progress.*—The latent period of simple pruritus may be quite long, but as soon as the ulceration is established the various accidents succeed each other very rapidly; in melano-sarcoma the course is a little slower. In general, death occurs by the end of the second or third year. Cases where the patient has lived from ten to twenty years are of doubtful diagnosis (Deschamps<sup>46</sup>). Cornil's case where the tumor was a tubular epithelioma and a portion of it was eliminated, and the loss of tissue restored by a cicatrix, seems to belong to the class of lupus of the vulva, although the histological characters were those of epithelioma.<sup>47</sup>

*Diagnosis.*—Papillary vegetations of the vulva do not resemble cancer in the least, and in the case of polyp of the meatus the absence of ulceration would be a certain criterion.

Chancre occurs as a superficial ulceration or as an eroded and slightly projecting papule with very little discharge; and the early swelling of the ganglia in the characteristic form, together with other specific manifestations, will render the diagnosis clear.

Syphilitic papulo-erosions are multiple, flattened, and form a kind of rounded plateau looking like a small pastil placed upon the skin<sup>48</sup> and varying in size from that of a pea to that of a franc piece; the surface is denuded, moist, and secreting like a blistered part; and under the influence of local and general treatment they disappear rapidly—a circumstance which may be used to distinguish them in doubtful cases.

When the papules are confluent, they may form plates of from 6 to 8 cm. in diameter, covering the whole vulvar region and encroaching upon the perineum. At first sight this lesion appears like that of total infiltration of the derma with cancerous process as in the so-called "cancer en cuirasse," but attentive examination will quickly



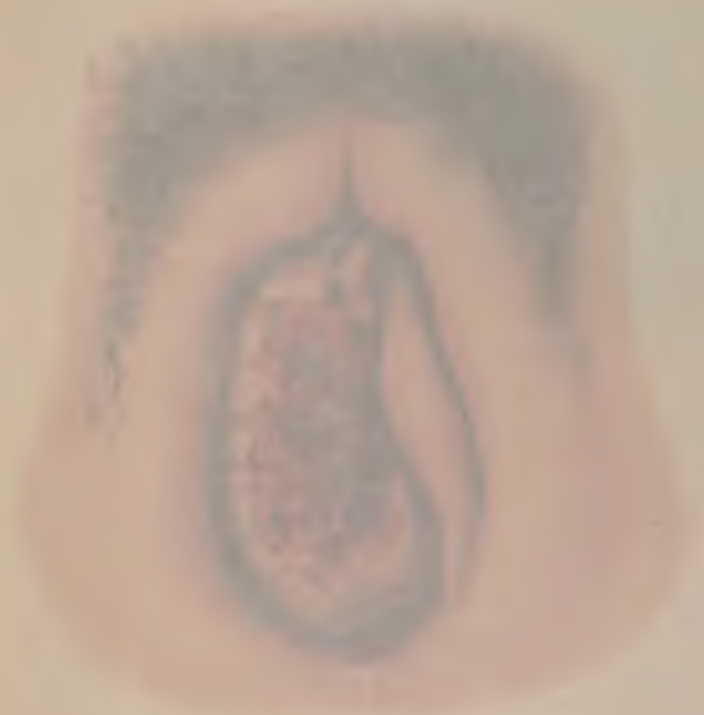

1 EPITHELIOMA OF UTERINE MUCOSA  
2 EPITHELIOMA OF VAGINA.





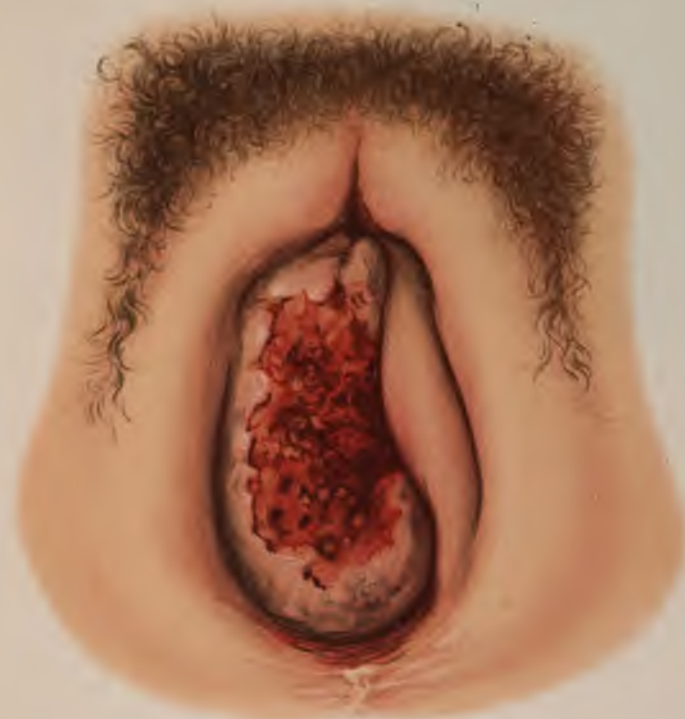

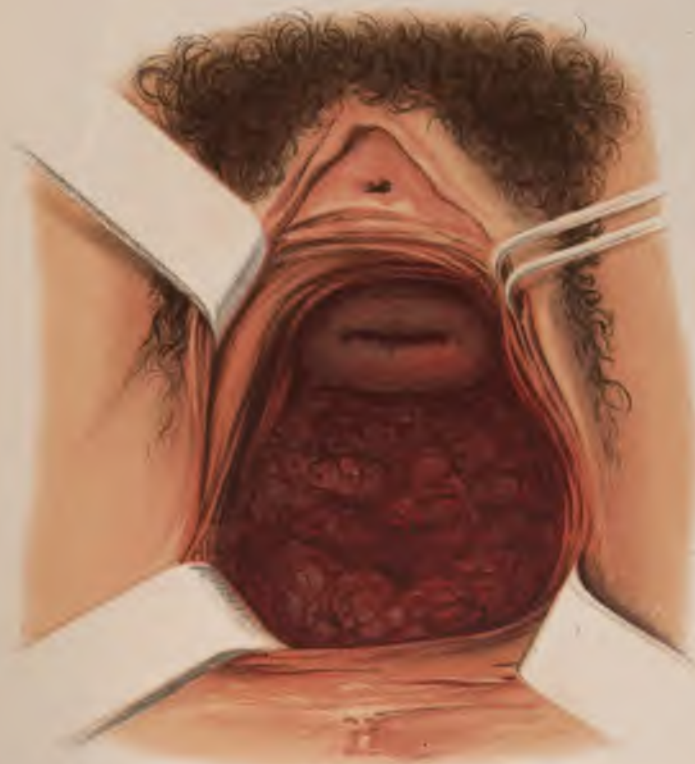

1 EPITHELIOMA OF LABIUM MAJUS.  
2 EPITHELIOMA OF VAGINA.



cases we may employ the method proposed by Krause,\* who suggested covering the ulcerated surface with healthy skin to render the course of the disease slower and the symptoms less painful. For this purpose the part to be treated should be first scraped carefully, and then the flaps of healthy skin swung over and applied to the denuded surface.

[TUMORS OF THE CLITORIS are extremely rare. They may be the result of simple hypertrophy, elephantiasis or other benign growths, or of malignant degeneration. The study of their pathology and histology is very incomplete. In most of the cases noted the growth has followed erythematous infection or eczematous or other chronic inflammatory conditions of the adjacent tissues. The tumors are often accompanied by warty excrescences and vegetations, are usually pedunculated, are accompanied by singularly insignificant symptoms, and, except where carcinomatous, seldom recur after removal by surgical measures.]

## BIBLIOGRAPHY.

1. Heine: Berlin. klin. Zeitung 1842, No. 45.
2. Budin: Thèse 1890. Moutonard. Des Tumeurs de la Vulva etc. Paris Thèse. 1890.
3. Girard: Contribution à l'Étude des Tumeurs de la Vulva etc. Paris Thèse. 1874.
4. Krause: Centr. f. med. Wissen., 1887. Peters and Grütz: Berlin. klin. Woch. 1875. Report on the point of cases which are not carcinoma.
5. Bazin: Leçons sur les Affect. Cutan., 1892.
6. Martin: Arch. de Turgot, 1892.
7. Strieper: Zeit. f. Chir. und Geburt., Bd. ix., p. 242, 1886.
8. Brunzel: Centr. f. Gyn., 1892, p. 406.
9. Schmeisser: Verhandl. van het Genoot. ter Bevordering der Genees en Heelk. te Amsterdam, ii., 1885, p. 67.
10. Beigel: Die Krankheiten der weibl. Geschlechtsorg., Bd. ii., p. 726, 1872.
11. Bartholin: Hist. Anat. Cent., iii., hist. 46.
12. Simpson: Med. Times, October, 1870.
13. Kennedy: Med. Press and Circular, June 7th, 1874.
14. Winckel: Lehrbuch d. Frauenk., 1896, p. 26.
15. Dupuy: Collect. Séances de l'Acad., Paris Thèse. 1865.
16. Koyje: Zur Genese und klin. Deut. der Vulvarcysten. Centr. f. Gyn. 1887, No. 40.
17. Weber: Centr. f. Gyn., 1887, No. 21.
18. Werth: Zur Anat. der Cyst. der Vulv., Centr. f. Gyn., 1878, p. 322.
19. Klob: Path. Anat., p. 465.
20. Klets: Handbuch etc., 1872, p. 967.
21. Kocke: Arch. f. Gyn., 1892, Bd. xl., p. 487.
22. Skene: Treatise on Diseases of Women, 1896, p. 614.
23. Winckel: Lehrbuch, 1896, p. 54. The first two cases observed during the

## CHAPTER XXI.

### INFLAMMATION AND CYSTS OF BARTHOLIN'S GLANDS.

*Etiology and Pathogeny.*—The glands of Bartholin,<sup>1</sup> which Huguier proposed to call the vulvo-vaginal, have also been termed Duverney's or Cowper's glands, and the latter name has the advantage of suggesting their analogy with similar structures in the male. They are of the size of a bean and are situated deeply on the internal aspect of the labium majus, where they may be felt in a thin patient. The excretory duct is about 2 cm. in length and opens immediately in front of the hymen near the middle of the side of the vulva, and it admits the point of a Pravaz syringe.

The pathology of these glands may be almost said to have been created by Huguier.<sup>2</sup> Since his time but little has been added to the descriptions which he gave, but we have learned that nearly all the lesions of the part, whether cysts or inflammation, are due to one great cause, namely, gonorrhœa. Breton<sup>4</sup> was the first to demonstrate that this malady might remain for a long time dormant in the excretory duct of the gland after the vagina was free from it, and, starting from this point, renew its infection; Zeissl<sup>5</sup> confirmed these statements. Suppuration of the duct is the rule in vaginitis, as is easily seen by pressing on the part after carefully cleaning it and thus obtaining a drop of pus from the opening of the gland, which is surrounded by a purple-red areola, which resembles a flea-bite and has been called the gonorrhœal macule by Sânger. To cure this inflammation, the duct should be opened with a Weber knife such as is used in division of the lachrymal puncta, following it with the nitrate of silver crayon or a weak solution of chloride of zinc (1 in 50).

The intense infection which is propagated to the entire gland or some of its acini causes abscess; the obliteration or constriction of the duct produces cysts, among which are distinguished, arbitrarily and without anatomical proof, cyst of the duct, which is superficial, small and transparent, and cysts of the gland. These expressions are no more justifiable than that of abscess of the duct applied to

simple suppuration of the canal, which I have mentioned as the initial lesion in this group.

*Cysts.—Symptoms.*—The cyst may be single or multilocular; that is, formed at the expense of the whole gland or of one of its lobules, the rest being pushed aside. Its form is ovoid and its surface smooth; it is seldom transparent. Its contents are viscous, colorless or yellow, or at times mixed with blood and of a chocolate hue; in size it may vary from a nut to an egg. The tumor is usually unilateral, and on the left side elongated in the axis of the greater lip, whose posterior portion it occupies nearer to the mucous than the cutaneous surface; on pressure it is elastic and compressible rather than fluctuating.



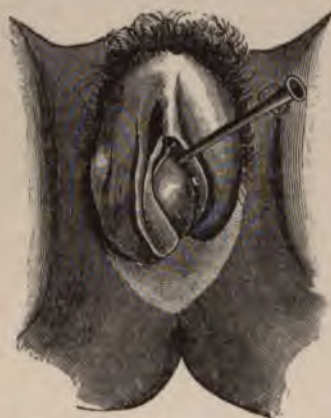

FIG. 134. — CYST OF BARTHOLIN'S GLAND.  
A sound has been passed into the urethra.

Cysts cause some discomfort in walking, but more in coitus, and they have a tendency to inflame and suppurate.

Since the time of Huguier all authors have distinguished two varieties—those of the duct and those of the gland proper. In the absence of any demonstrative dissection we ignore a distinction which refers to different parts of the gland in the production of the cyst, but clinically we know that there are two distinct types of the affection.

In the case of so-called cyst of the duct, which might better be termed the superficial variety, the tumor is generally very small, of the size of a nut, situated on the base of the labium minus, which it stretches out, making a projection in the vagina, and apparently placed directly under its mucous membrane, which glides freely over it; sometimes the tumor is transparent. The opening of the duct in certain cases remains pervious and a small stylet may be introduced or pressure may force out a little viscous fluid; it seems then that the alteration in the consistency of the excretion plays here the double rôle of temporarily obstructing the duct, and also of contracting it and thus producing the cyst.

In the case of cyst of the gland itself, which I prefer to call deep cyst, the tumor is large and is situated behind the labium majus, between the entrance of the vagina and the ascending ramus of the ischium, elevating both labia. The duct is not permeable, and the fluid contained is often discolored by old extravasation. The case

reported by Hoening,<sup>6</sup> where the tumor reached into the pelvis, appears to me to belong to cysts of the vagina rather than to those of the labium majus; it was undoubtedly of Wolffian origin, and, being developed at the entrance of the vulva, it projected into the greater labium.

*Diagnosis.*—Reducible tumors should be first eliminated, and we should determine whether we have a solid or a fluid swelling to deal with. Fluctuation and transparence are not sufficient to indicate the nature of the affection certainly, as in case of similar collections in the scrotum. Transparence is usually absent in deep cysts of the labium majus, and fluctuation may also be lacking if the tumor is very tense; or the partial softening of a solid tumor, as, for instance, a fibroma, may simulate it.<sup>7</sup> In doubtful cases, puncture with the aspirating needle will decide the question if we are unwilling to wait till the moment of exploratory incision, which constitutes the first step of the extirpation in any case. After ascertaining that the tumor is liquid, we should then determine its exact situation. Hydrocele in the female, or cyst of the labium majus apart from the vulvo-vaginal gland, which has given rise to so much theoretic discussion,<sup>8</sup> occupies the upper part of the labium; fluid collections, which may be either blood or serum, are reducible from the clinical standpoint to a few varieties, whose brief description will suffice to make clear the diagnosis (see the chapter on Tumors of the Round Ligament).

1. Small cysts of the size of an almond which enter and emerge from the more or less dilated inguinal canal, or even retire within the abdominal cavity under gentle pressure and come out as readily; sacculated cysts of old hernial sacs which have become obliterated and filled with fluid.

2. More voluminous cysts, not reducible, situated in the upper part of the labium majus, containing serum or a brownish fluid mixed with blood, which has given them the name of hæmatocele; at times furnished with a pedicle, which is continued into the inguinal canal. According to some authors, these are hydroceles of the canal of Nuck,<sup>9</sup> or cysts arising in the thickness of the round ligament,<sup>10</sup> or sacculated cysts of old hernial sacs.

3. Occasionally a cyst may develop in front of a hernia which is retained by a truss, from the friction, but this clinical curiosity has nothing in common with the subject under discussion.

There remain the solid tumors, and among them the irreducible epiploceles, whose pasty consistency and lobulated form are easily

recognized. The best sign is furnished by the presence of a pedicle, which may be felt by drawing down the tumor as much as possible, and palpating at the external ring. If there is no sign of a connection at this point between the tumor and the contents of the abdomen, the case is not one of hernia; and the diagnosis will be confirmed if the impulse of coughing can be felt at the ring but not in the tumor. As to reducible enterocoele, it is very rare in this region, and its sonorous percussion note is characteristic. A difficulty in diagnosis may be caused by the presence of fluid in the sac; and when there are both a hernia and a tumor of the labium majus in the same case, the diagnosis becomes enormously complicated. Ovarian hernia into the labium majus has been seen, although it is usually arrested at the level of the ring; the gland preserves its usual form and sensibility and pressure on the anterior face of the uterus causes a retraction of the tumor; but if there is a layer of fluid about an ovary which is atrophied and pressed against the wall of the sac, the case is very obscure.<sup>11</sup>

*Treatment.*—If the contents of the sac are merely emptied, they reappear very quickly, and consequently the cyst cavity should be modified in some way, for which purpose a number of methods have been proposed. The injection of from ten to twelve drops of chloride of zinc solution (1 in 10) with a Pravaz syringe, after aspiration of a quantity of the fluid equal to the amount injected, has been successful,<sup>12</sup> but the inflammation thus produced may be so extreme as to cause suppuration. Free incision followed by tamponing with iodoform gauze until the cyst wall exfoliates is a very sure method, but also very long. Extirpation of the cyst with immediate suture of the wound is to be preferred. To facilitate the dissection, which is rendered very difficult as soon as the cyst is opened, I apply to the operation my procedure of injecting spermaceti.<sup>13</sup> The cyst is first punctured with a trocar as in the case of hydrocele, washed with hot water, and the melted paraffin introduced at a low temperature. When the cavity is distended, ice is applied, and at the end of a few minutes we obtain a mass which is very easily extirpated with the anæsthesia of the cold and cocaine if necessary.

*Abscess.—Symptoms.*—Suppuration of Bartholin's glands may supervene after inflammation of a cyst or originate *de novo*. The swelling and peripheral œdema are considerable and extend over the posterior portion of the vulva or even to the anus; the pain is acute, lancinating; and there is always a certain degree of fever and at times



retention of urine. The fluctuation is apparent first on the inner surface of the labium majus, and the purulent matter is voided by one or many openings situated below the orifice of the duct. The pus is abundant and fetid as is usual in the neighborhood of the natural canals, and the presence of the gonococcus may often be determined. The fistulæ persist for a long time after the inflammation has disappeared, communicating with distinct foci which correspond to the different lobules of the gland (Huguier's "abcès granuleux"). But more often the whole of the gland and the adjacent tissues are involved by the suppuration (Huguier's "abcès parenchymateux"), and the many fistulæ which result open into a common cavity. Exceptionally they open on the perineum or into the rectum, giving rise to recto-vulvar fistulæ.<sup>14</sup> If the integument has been destroyed, there is a vast ulcerating surface on the inner aspect of the labium.

To the acute form the chronic may succeed; it is clinically distinct from the other, and has been well described by Hamonic<sup>15</sup> and Fauvel<sup>16</sup> as an obstinate seat of gonorrhœa. Huguier has applied the term of purulent hypersecretion to this condition. There are no signs of inflammation, no tumor, but only a simple hypertrophic induration of the gland, whose duct gives vent on pressure to a milky or greenish pus, which also escapes spontaneously by the fistulous openings. It is the last refuge of the gonorrhœal inflammation, a frequent and unsuspected source of infection for the man, and capable of lighting up anew an ascending specific inflammation of the genital canal of the woman after labor or abortion.

*Diagnosis.*—A fecal abscess from the margin of the anus and extending to the posterior part of the labium majus may be distinguished by the greater disturbance on the part of the rectum and the wider diffusion of the inflammation. Phlegmon of the labium majus, which is often of angiolucitic origin, is situated usually on the external and cutaneous surface of the part, while abscess of the vulvo-vaginal gland occupies the internal and mucous surface. Furuncles are found in the skin and present a special appearance and evolution. Ulceration of a part of the wall of a purulent focus must not be confounded with soft chancre; merely mentioning it is enough to prevent the error.

*Treatment.*—Free incision of the cyst should be practised as soon as the inflammation appears; the bistoury is plunged in at the junction of skin and mucous surfaces within the free edge of the labium majus; care should be taken, by making the opening large enough,

## CHAPTER XXII.

### PRURITUS VULVÆ—COCCYGODYNIA.<sup>1</sup>

**PRURITUS VULVÆ.**—*Definition.*—The sensations of itching and heat which accompany eruption of the vulva or the irritating leucorrhœa of vaginitis, metritis, and cancer, and also, especially in children, symptoms of oxyuris, constitute only a symptom and not a disease; the characteristic of idiopathic pruritus is the absence of every lesion which could explain the intolerable itching which drives these patients to scratch and excoriate themselves.

*Etiology.*—In the absence of all apparent causes, certain authors have supposed the existence of a central origin.<sup>2</sup>

The arthritic diathesis, which G. de Mussey<sup>3</sup> considered a cause and whose influence is incontestable, produces no alteration of the derma which can be determined clinically.

As there are many cases where there is no lesion of any of the genital organs, so there are also many where the uterus or the ovaries are involved, and seem to act by a sort of reflex on the vulva; it is thus that vesical calculus causes acute itching of the glans penis.

Diabetes<sup>4</sup> is one of the most frequent causes of this affection, but it is difficult to decide whether it acts by the local irritation of the abnormal urine or by the central nervous system. Pregnancy also favors the appearance of pruritus, especially at the end and at the beginning of the period, when the congestion of the genital apparatus is most annoying.

*Symptoms.*—The itching sensation may be continuous or intermittent, returning at certain hours, especially during the night, when the heat of the bed aggravates it. Cases are also cited where it appeared every two or three days. Many women suffer from it at the menstrual periods, others only when they are pregnant. The seat of the sensation is most often over a large surface comprising the clitoris, the mons veneris, and the labia majora, or the clitoris may alone be involved.<sup>5</sup> The patient scratches, and the excoriations thus produced become the source of new itching. Finally, the friction of the parts leads to onanism (masturbation), and the profound excitement of the



mobility of the bone, due perhaps to torsion or luxation during parturition, with ankylosis, abnormal length, or osteitis of the part (Nott).

The influence of labor seems beyond doubt. Scanzoni in 34 cases of his own which he collected found no case where the woman had not borne children; in 9 cases the pain appeared during the labor, and 5 were delivered with forceps; it is natural to suppose that the bone was luxated in these cases. It is interesting to notice that Hyrtl<sup>11</sup> found 34 cases where there was some vestige of luxation and subsequent ankylosis in 180 pelves which he examined for the purpose; we must then admit that the lesion is both very frequent and not very painful. It evidently does not constitute the only explanation of pain, for cases of coccygodynia are far more frequent than cases of luxation. Gräfe<sup>12</sup> observed 6 cases in women who had had unusually easy labors, and attributes no importance to luxation; in 2 of these cases the pain appeared at the end of pregnancy, and he thought that it was due to the pressure of the foetal head upon the terminal portion of the sacral plexus, causing a neuritis.

Though the importance of coccygeal lesions may be slight, it must, however, be admitted. In a young girl observed by Zweifel the pain followed a fall which had probably fractured the bone; it disappeared at the end of a year. Scanzoni had two cases where riding horseback was of some influence. Zweifel and Courty have observed the affection in virgins, and Beigel in children; these latter cases are altogether exceptional.

*Symptoms.*—The capital symptom is pain limited to the coccyx and the parts immediately adjacent. It is intense, is worse on pressure, on sitting, in coitus, defecation, and all other efforts. Everything which jolts the part increases the pain, which is at times so intense that Scanzoni compares it with dental neuralgia. To assure one's self of the anatomical condition of the coccyx, rectal touch may be practised, and the bone seized between the index and thumb after local anæsthesia with cocaine.

*Treatment.*—The cure of concomitant disease, especially of retroflexion, will often cure the pain also. To diminish the suffering, hypodermic injection of cocaine may be employed (1 cgm.). Morphine injections and belladonna suppositories are also of benefit.

When there is no lesion of the bone, Gräfe recommends faradization, and has had good success with this means. He places one elec-

## CHAPTER XXIII.

### WOUNDS OF THE VULVA AND VAGINA. ATRESIA AND STENOSIS. FOREIGN BODIES.

WOUNDS OF THE VAGINA AND VULVA.—*Etiology*.—Most frequently lacerations of the vulva and vagina result from coitus or parturition; they have also been observed after traumatism.

Coitus brutally performed at the first voluntary approach, or with violence, may lacerate the hymen, or even tear it off entirely; at other times the tear extends beyond the insertion of the membrane toward the nympha or vestibule; the vaginal wall is less often involved, but cases have been published where the posterior wall of this canal was ruptured by violence. Sabin<sup>1</sup> has reported a case where the recto-vaginal septum was lacerated from the vulva to the cul-de-sac of Douglas; and Barnes<sup>2</sup> mentions a specimen in the museum of St. George's Hospital where the vaginal laceration penetrated the peritoneum; it had been produced by coitus with an aged woman whose vagina was probably the seat of atrophic contraction. Breisky<sup>3</sup> cites a case, followed by cure, which may also be attributed to senile involution.

During parturition the hymen is often ruptured, for Budin observed it thirteen times in seventy-five primiparæ where it had been intact up to the end of pregnancy;<sup>4</sup> and this rupture may extend to the perineum (see the chapter on Laceration of the Perineum). The vagina has been torn during labor by the forceps and the cephalotribe.

Surgical traumatism which may cause the rupture of the vagina may be: violent manœuvres to reduce an old inversion of the uterus, extraction of a large fibroma, etc. The most frequent accidents observed are injuries by the horns of animals, falls upon a pointed object, the rough introduction or the long sojourn of foreign bodies.

*Symptoms*.—The seat of the laceration varies with the cause which has produced it.

The hemorrhage, which is at times very serious in laceration of the hymen, may be attributed to the occasional presence of erectile tissue



when they fall, either fecal or urinary; if only a portion of the thickness of the wall has been destroyed, the cicatrix which succeeds may undergo retraction, and often the parts in contact unite by immediate secondary union.

It is possible that the cicatrix may be due to injury by a foreign body which has violently penetrated the vagina and transfixed it, or by its long sojourn has caused ulceration, as in the case of forgotten pessaries.<sup>11</sup> Cauterization for surgical<sup>12</sup> purposes or to produce abortion,<sup>13</sup> eschars due to gangrene in an infectious disease, lupus of the vulva and syphilitic ulceration, suppuration in the lower pelvis (phlegmonous dissecting peri-vaginitis), may all be the causes of contraction by cicatrices. Vaginitis alone, both in children (Simpson<sup>14</sup>) and adults (Hildebrandt<sup>15</sup>), may produce a fusion of the walls of the canal.

There is a rare cause which acts almost wholly on the upper portion of the vagina in the neighborhood of the cervix, namely, senile atrophy. The canal contracts, becomes infundibuliform, and at the bottom of the cone thus formed the atrophied cervix may be perceived with difficulty. It is at times hard to distinguish these cases from those where the contraction is the result of cicatrices or cancer.<sup>16</sup> This contraction is seen only in women who have not been accustomed to coitus; I have seen one curious case.

*Symptoms.*—The cicatrices may occupy the entrance of the vagina when they are the result of traumatism, or of gangrene in young children, but the great majority of these adhesions and contractions are the effect of wounds received during parturition, and hence their situation is deeper, actually in the vagina. The disturbance which results is developed very slowly and at times for a long while retarded by the constant dilatation of coitus; a slight degree of permeability suffices for the escape of the menstrual fluid and the performance of coitus. It may thus happen that the patient has had a very pronounced lesion without having her attention attracted to it. If, however, the orifice is very narrow, there may be dysmenorrhœa of the variety which is termed obstructive.

If the obliteration is complete (atresia), the menstrual blood accumulates above the obstacle and distends the vagina in whole or in part, as well as the uterus and the tubes (hæmatocolpos, hæmatometra, hæmato-salpinx). (See Retention Accidents following Atresia of the Genital Passages.) On the contrary, accidental obstruction of the genital canal has occasionally produced amenorrhœa—a fortunate circumstance which prevents serious results.<sup>17</sup>



The stenosis may present as an annular cicatrix forming a sort of diaphragm, whose projection acts as an obstacle to the escape of the uterine secretions which accumulate above it. The ring is often incomplete, in the form of a falciform band stretching across the external os, which it may altogether conceal, so that it is inaccessible to the touch except through the cicatricial membrane.

Certain deviations of the uterus seem to be due to this cause, as I have frequently observed. At the same time there is almost always metritis, produced no doubt by the presence of an obstacle to the ordinary drainage of the uterine cavity. The contraction may be so narrow that the orifice which gives passage to the menstrual flow is discovered only with difficulty.



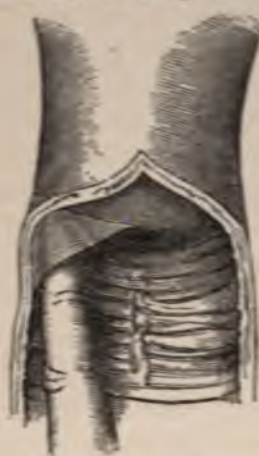

FIG. 135.—FALCIFORM CICATRICIAL BAND FROM THE VAGINAL WALL TO THE CERVIX (BAENES).

The treatment of the acquired atresiae resembles that of the congenital; an artificial vagina may have to be created either to permit coitus, or for the remedy of grave retention effects.

Cicatricial bridles which produce simple contractions or stenoses may require the interference of the surgeon in three different sets of circumstances; when the uterus is not gravid, during pregnancy, and at the moment of parturition.

1. *In the non-Gravid Condition.*—It is not only to destroy an obstacle to the performance of the conjugal relations that the affection requires treatment, for these bridles form the starting-point of abnormal reflexes, like

foreign bodies, producing pain and metrorrhagia.

The simplest method of dividing them consists in removing them with the finger without the aid of the speculum, but depressing the cervix and adjacent parts if necessary with forceps; then they may be cut in successive strokes with the long scissors, taking great care not to wound the vaginal wall.<sup>18</sup> This section may be accomplished in several sessions, each followed by dilatation; at first by tamponing with iodoform gauze, then with cylinders of rubber or Bozemann's dilators, which are used in the preliminary treatment of vesico-vaginal fistula. Later it is well to introduce a Dumontpallier or Hodge pessary to keep the vaginal walls separated. If the cicatrix is very thick and of great extent, it is better to excise it, and cover the loss of sub-

stance by a healthy flap of mucous membrane dissected from the immediate vicinity.<sup>19</sup>

With vaginal cicatrices which contract the canal, there may also exist a rectal or vesical fistula; where this is the case, the destruction of the former may enlarge the fistula, and this fact may lead the surgeon to decide in favor of indirect treatment by obliterating the vagina by colpocleisis.

2. *During Pregnancy.*—Contractions and stenoses of the vagina in the gravid female raise serious questions as to operation—whether to provoke abortion or premature labor, or simply to destroy the obstacle, and allow the pregnancy to proceed. Oldham in a case of this sort<sup>20</sup> caused premature labor and saved his patient; Doherty<sup>21</sup> could not bring himself to adopt this plan, and his patient died. Churchill<sup>22</sup> declares in favor of such interference with the object of preventing rupture of uterus and vagina, which is frequently the result of temporizing. But progressive section of the bridges may allow sufficient dilatation, and at the time of labor the parts are so much softened that a cicatrix is rendered very elastic, which before seemed inextensible.

3. *At the Time of Parturition.*—It may happen that the condition of the vagina has been ignored until the labor has begun, and we find ourselves in the presence of the obstacle. Where spontaneous dilatation is manifestly impossible, Churchill and Doherty recommend vaginal incisions, taking the risk of seeing them extend to become lacerations and cause fistulæ; after that, craniotomy must be employed. These measures of necessity in a very narrow and easily torn vagina are not free from danger, and I consider Porro's operation preferable,<sup>23</sup> for it eliminates new risk to the woman and thus is better than the Cæsarean section. Porro's operation is absolutely indicated if the contraction is so complete that the escape of the lochia is impossible, and especially, as in a case of Levy's, if contraction over a large extent has occurred during pregnancy.<sup>24</sup>

FOREIGN BODIES.—The list of foreign bodies introduced into the genital passages, and left there, includes pessaries, sponges, tampons, spools, pomade jars, boxes, bottles, pencils, hairpins, etc.; intestinal worms and insects have also been found there.

*Etiology.*—Children will at times pass various objects into the genital canal in play, but most often it is some instrument which serves for masturbation which escapes the fingers, and glides into the deeper parts of the canal; occasionally broken canulæ or frag-



memories of the patient are never trustworthy. Exploration with a sound, aided by vaginal touch and at times rectal palpation, will be found of great service.

The treatment consists first in removing the foreign body, and then in curing the lesions which it has caused.

Small free objects in the vaginal pouches, like insects, intestinal worms, etc., are extracted without difficulty by irrigation through a wide speculum which separates the walls freely. If there is a contraction of the vagina below a hard round body, it may be expelled by pressure through the rectum. It is usually advisable not to employ the speculum in extracting the object after its situation has been determined with the aid of this instrument, but sometimes a short blade is useful to depress the fourchette.

The forceps are passed along the finger which is held close to the object to be removed, and, if there are bridles, they should be cut with the scissors, using the finger as a guide more than the sight. Hair-pins are an important class by themselves, and are almost always found with their points directed forward, so that they must first be disengaged and then removed. If the foreign body is large and covered with asperities, no effort of extraction should be made unless the vaginal wall is protected with retractors, and the object has been seized with a lithotomy forceps. If the object is very large and hard, it may be extracted with Segond's instrument for polypi; if stony, it may be crushed with the instruments used for large vesical calculi.

The vagina should be carefully disinfected with antiseptic solutions, especially where the object was lodged, and the metritis which is almost always present treated by the curette.

#### BIBLIOGRAPHY AND NOTES.

1. Cited by L. H. Petit : Article Vagina (Pathologie) in Dict. Encycl. des Sci. Méd., 1886.
2. Barnes : *Traité Clin. des Mal. des Femmes*, French trans., Paris, 1876, p. 727.
3. Breisky : *Die Krank. der Vagina*. Deutsch. Chirurg., Lief. 60, 1886.
4. This case does not prove absolutely that the tear in the hymen was made then for the first time, for lacerations of this membrane may cicatrize (Brouardel).
5. Aschen : *Prag. med. Woch.*, 1889, No. 3.
6. In a case reported by Stanley (*Lancet*, 1839-40, vol. i., p. 248), there persisted an opening in the vagina which communicated with the peritoneum, a veritable peritoneo-vaginal fistula, which permitted the issue of a loop of small intestine and its reposition.
7. Hofmann : *Lehrbuch der ger. Med.*, Wien, 1877.
8. Maschka : *Handb. der ger. Med.*, 1882, vol. iii., p. 164.
9. Colombat : *Traité des Malad. des Femmes*, vol. ii., p. 424. Ruhfus : *Gräfe's*

## CHAPTER XXIV.

### MALFORMATIONS OF THE VULVA, AND HERMAPHRODISM.

THE genital organs of the two sexes have the same origin, being developed from the Wolffian body, Müller's ducts, and the genital glands.

The organ of Wolff or of Oken, or the primordial kidney, is a temporary organ which is already well developed by the thirty-fifth day, but disappears at the end of the second month. It extends from the summit of the thorax to the pelvis on either side of the vertebral column. It consists first of two longitudinal ducts, and then there develop a series of straight tubes which afterward become flexuous, and empty into the two primitive conduits; these are situated in front of the glandular mass and outside of it, and seem to be the excretory ducts. They end posteriorly in the lower part of the genito-urinary sinus, a large depression which later becomes the vulva, the perineum, and the margin of the anus. On the inner portion of the Wolffian body, there appear in the fifth and sixth months the genital glands which develop into either ovaries or testicles; as they increase, the Wolffian body lessens, atrophies, and is finally shut off by a fold of peritoneum.

The permanent kidneys develop behind the Wolffian body, and remain independent of the rest of the genital apparatus; their excretory ducts, formed from a diverticulum of the Wolffian duct, open into the bladder, and this viscus, as also the urethra, is formed at the expense of the allantois, which is a process derived from the rectum in the foetus. That portion of the allantois which extends from the upper part of the bladder to the umbilicus forms the urachus and becomes the superior ligament of the bladder. Two other ducts are formed parallel with those of the Wolffian body, situated above and external to them, which are called Müller's ducts; they fuse below and open into the inferior part of the allantois below the vesical dilatation at the place where the urethral canal is formed. The cavity

leave only a vestige of their lower extremity, fused and opening into the uro-genital sinus, to become the prostato-membranous portion of the urethra; they open at this point by a common orifice, terminated by a cul-de-sac, the prostatic utricle or uterus masculinus. At the same time the median portion of the Wolffian body forms the head of the epididymis and the tail of that organ, the vas deferens and ejaculatory ducts coming from the Wolffian ducts; the genital gland is transformed into the testicle (Fig. 136, 1 and 3).

If the individual is to be of the feminine sex, the genital gland becomes the ovary, Müller's duct persists, the Wolffian body and canal atrophy and almost entirely disappear, leaving only the organ of Rosenmüller as their vestige in the broad ligament.

The upper portion of Müller's ducts forms the Fallopian tube,



FIG. 137.—DEVELOPMENT OF THE EXTERNAL GENITAL ORGANS (ECKER). 1. Lower portion of an embryo at the eighth week; hermaphrodite stage, enlarged two diameters. *e*, Glans at the summit of the genital tubercle; *f*, genital groove ending behind at the anus and thus forming part of the cloaca; *hl*, genital folds; *s*, extremity of the body of the embryo; *n*, umbilical cord. 2. Embryo at about the tenth week, female. *a*, Anus; *ug*, uro-genital sinus; *n*, edges of genital furrow or labia minora. 3. Embryo a little younger than the preceding, to show the stage which precedes the indication of the sex. 4. Male embryo at the end of the fourth month.

the middle and lower parts blend and constitute the vagina and uterus; this union begins at the inferior portion, and the short conduit so formed communicates with the cloaca. At the end of the second month the two Müllerian canals are in apposition but still separated throughout their whole extent, except at the orifice, by a septum which results from their junction, and which persists at the upper part until the fourth month.

The round ligament is formed from the ligament of the Wolffian body, and is inserted at the junction of the superior with the middle third of Müller's duct; this point is important for the appreciation of arrested development (Fig. 136, 2).

The external organs are developed at the expense of the genital tubercle, which appears, according to Kölliker, at the sixth week of foetal life, and is well developed at the end of the two following weeks.



masculinum vestibuli, which I have already described and which Kobelt terms the intermediate plexus.

To appreciate the homology between the external organs of the two sexes, it is only necessary to suppose the penis split from the meatus to the bulb; the section of the urethra in the male just where it enters the bulb exactly represents the urinary meatus of the female surrounded by the bifurcation of the frænum masculinum, which is a vestige of the corpus spongiosum of the male. To complete the symmetry, the penis may be considered as elevated and applied to the pubic symphysis, placing the glans in the same subpubic situation that the glans clitoridis occupies. It is then easy to recognize the following homologies, which I have sought to establish since 1884: \*

Glans clitoridis.	Glans penis.
Prepuce of clitoris.	Upper part of prepuce.
Corpora cavernosa of clitoris.	Corpora cavernosa of penis.
Frænum masculinum and intermediate plexus of Kobelt.	Cylindrical portion of corpus spongiosum of urethra.
Hymen and bulb of vagina.	Veru montanum and bulb of urethra.
Frænum of clitoris.	Frænum of penis.
Labia minora.	Deeper layer of scrotum.
Labia majora.	Superficial layer of scrotum and sheath of penis.
Vestibule and small portion of vagina behind hymen (1 to 2 mm.).	Membranous and prostatic portions of urethra to prostatic utricle, which is analogous to the Müllerian vagina.
Bartholin's glands.	Cowper's glands.

The uro-genital sinus is at first relatively long, and is directly continuous with the allantois, that is, with the urethral canal. Later in the course of the development there remains only a vestige of it as a very short canal, which might be called the vulvar canal, which prolongs the vestibule immediately behind the hymen (Fig. 138, 4 and 5). This space, which almost wholly disappears in the adult female, is still very noticeable in the young girl, and to that fact is due the deeper situation of the hymen in children, as described by Budin. The unequal development of these various parts completely hides their primitive relations after birth; it is thus that the vulvar or ves-

uro-genital sinus being open and communicating freely with the rectum, which does not reach the anus but appears to end in the vagina; this form is called ano-vulvar, vestibular, and ano-vaginal atresia (*atresia ani vestibularis, seu ani vaginalis*,<sup>4</sup> Fig. 138, 3). In reality it is not into the vagina that the rectum opens, but into the uro-genital sinus, which receives also the vagina, at times imperfectly separated from the rectum by a septum, and the urethra. This renders the homology difficult to establish, and the relations of the parts have been subordinated to their dimensions, which are altogether

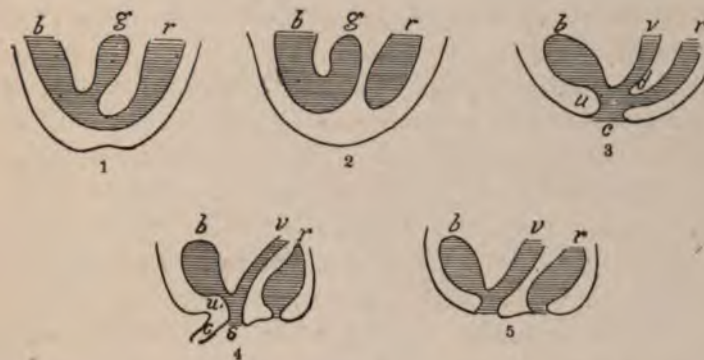

FIG. 139.—MALFORMATIONS OF THE EXTERNAL GENITAL ORGANS. Diagrammatic. (Schröder.) 1. Complete atresia of the vulva. *r*, Rectum; *g*, genital canal; *b*, bladder, communicating with both. 2. Complete atresia of the vulva; *r*, rectum separated from the allantois; *b*, bladder, and *g*, genital canal, distended with urine. 3. Atresia of vagina and anus. *d*, Perineum, incomplete; *b*, bladder; *v*, vagina, and *r*, rectum, open by a common cloaca. 4. Hypospadias in the female. First degree coincident with hypertrophy of the clitoris. *s*, Persistent uro-genital sinus, to which succeeds the long vestibular canal; *u*, urethra, and *v*, vagina, opening into the vestibular canal; *c*, hypertrophied clitoris. 5. Hypospadias in the female, properly so called; the allantois wholly transformed into a bladder which opens directly, without the intermediate urethra, into the uro-genital sinus; that is, into the vestibule.

accessory. The malformation may be simply a congenital ano-vaginal fistula.<sup>5</sup>

Hypospadias in the female corresponds to an analogous arrest, though not so pronounced. The perineum has developed normally, but the uro-genital sinus has preserved its embryonic condition. In certain cases of the first degree of this malformation, the vulvar or vestibular canal is long and narrow, like the urethra, and receives high up the urethra and vagina. This condition has wrongly been considered only a simple opening, at a high level, of the urethral canal into the vagina, retracted below; hypertrophy usually involves the clitoris in this malformation (Fig. 139, 4).

Hypospadias proper occurs when the uro-genital sinus has regu-



velopment if the original bud on the Wolffian canal appears not near its lower end, but high up in the uro-genital sinus, and thus the ureter loses its normal relations; it does not empty high enough, but follows the course of the Wolffian duct, which descends to the vestibule,<sup>11</sup> and confounds its origin with the vestiges of that embryonic organ.<sup>12</sup>

Total absence of the vulva is characterized by the simple opening of the uro-genital sinus at the vulvar region, although none of the parts constituting that region have been formed. This malformation may coincide with the normal development of the other genital organs according to many cases cited by the older authors, but the fact is not beyond question. Foville<sup>13</sup> reports one case which seems to be explicable by the fusion of the labia majora rather than by their non-development. There is generally an absence of all projection of the vulvar region in those infants, usually still-born, which present total atresia of the vulva and urethra, but the first part of this malformation is wholly accessory.

Absence of the greater labia is the rule in cases of ectropion of the bladder, and it may also be observed independently of all other anomalies, as I have myself seen. The nymphæ may also be absent,<sup>14</sup> and this condition is often related to incomplete development of the clitoris. It is more frequent to see them hypertrophied. At times they form two or more juxtaposed leaflets, or they may exceed the labia majora in size, and project beyond them. This condition, which is common in certain tribes, has been termed the "Hottentot apron."<sup>15</sup> Absence of the clitoris coincides at times with epispadias.

The infantile condition of the vulva is observed in certain weak patients, and also in imperfect development of the uterus and tubes. According to Freund, this state of the tubes predisposes to inflammation. The indications furnished by examination of the vulva have then a certain clinical value.

Hypertrophy of the clitoris is unusual in our climate, but quite frequent in the tropics. It may render the sex uncertain when it co-exists with apparent occlusion of the external genitals. Hypertrophy of the clitoris has also been observed as an accessory malformation in certain cases of hypospadias and division of the genital canal (Fig. 144). Union of the nymphæ appears to be always a congenital anomaly, but it may result from a process like that which joins prepuce and glans in phimosis in little boys; thus in very young girls the nymphæ may be found united up to the urethra in such a way as to

impede micturition. These adhesions may be easily separated by simple traction.<sup>16</sup> The labia majora may also be united over a certain extent anterior to the fourchette.

*Development and Malformation of the Hymen.*—The hymen develops slowly in the female embryo; it is only at the nineteenth week that we notice a fold about the vulvar opening at the anterior extremity of the vaginal canal, which is formed above by the fusion of the Müllerian ducts and below by the remains of the vestibular canal of the uro-genital sinus. At first there are two linear projections which advance to the median line, where they meet; the hymen is at this time a double fold, and the band which forms each

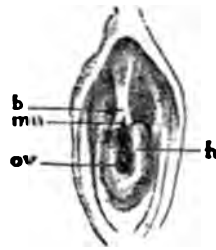

FIG. 140.—INFUNDIBULIFORM HYMEN AND FRÆNUM MASCULINUM IN THE NEW-BORN. *h*, Hymen; *ov*, vulvar orifice; *b*, frænum; *mu*, meatus.

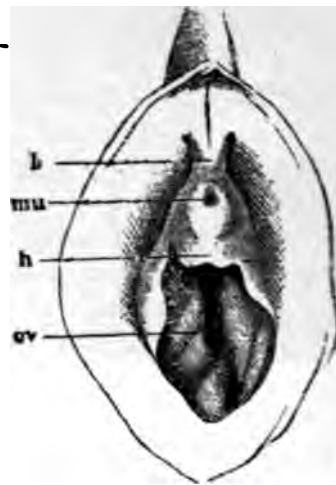

FIG. 141.—REMAINS OF THE HYMEN AND FRÆNUM IN A WOMAN WHO HAD BORN CHILDREN. *b*, Frænum; *mu*, meatus; *h*, hymen; *ov*, vulvar orifice.

side of the opening extends from meatus to the base of the clitoris. When the vulvar orifice and the hymen are formed, this band surrounds both openings, forming at the first the collar of the hymen, and at the second a ring, which is very plain in children, continuous with the hymen below, and above with the median projection analogous to the frænum in masculine hypospadias. The hymeneal apparatus thus comprises the hymen, the ring about the meatus, which is sufficiently marked to merit the name of urethral hymen, and the frænum masculinum of the vestibule. Anomalies of development may involve all three of these divisions; and their intimate connection, until now unrecognized, permits us to explain all the difficulties which occur.<sup>17</sup>



This theory of the origin of the hymen is contrary to that which is generally accepted.<sup>18</sup> Since the teachings of Blandin in France and of Henle in Germany it has been supposed that the hymen was only a projection from the vagina.<sup>19</sup>

*Infantile Hymen.*—In the infant at birth the entire hymeneal apparatus is well developed and its three portions are very distinct. The hymen presents a considerable size, so that it may be mistaken by the inexperienced for the nymphæ, and the erroneous conclusion may be drawn that the hymen is absent or destroyed; this error might be of importance in medico-legal inquiries.<sup>20</sup>

The usual form of the hymen is the labiated (Brouardel), although it may be found as a projecting collar, more prominent at its lower part, or like a purse folded in the form of a tobacco pouch. In the labiate form an antero-posterior opening separates the two valves which go from the bulb of the vagina to the posterior part; in the new-born a bougie of 9 mm. may be passed in; this form persists throughout life. In the infant of seven years a bougie of 10 mm. may be passed, and in the marriageable woman the end of the finger may be introduced with little effort.

The left lip of the hymen may project posteriorly, and the other anteriorly; there is then an intercrossing like the crura of the diaphragm, and this disposition on different planes forms an orifice which enters the vagina obliquely from right to left.

Brouardel's remarks on the medico-legal importance of the hymen in little children are very weighty. If the thighs are widely separated, the hymen is stretched, and will not permit the passage of the finger; but if the limbs are brought together, it folds in a gusset and its posterior valve is depressed, leaving a large orifice which permits a great deal of stretching. Penetration of this opening offers no difficulty, and it is well to note that there was no more obstacle to the penis of the accused person than to the finger of the expert.

It often happens that the crescentic portion of the membrane which is inserted near the anterior column of the vagina suffers an arrest of development, and the free border then presents notches; two of these are fairly constant, being situated nearly symmetrically at the junction of the superior with the middle third of the structure, and 2 or 3 mm. in extent. In certain cases there is but a single notch, and the other branch is intact. More rarely there are four of these impressions, two situated behind at the junction of the inferior third with the upper two-thirds, and the others as above anteriorly;



so that the membrane of the hymen is formed by two projections posteriorly, two more on the sides, and two smaller ones anteriorly. The seat of these notches and the integrity of their free borders when unfolded permits us to distinguish an arrest of development from lacerations.

Injury to the hymen as the result of coitus is not constant. Penetration may be accomplished without laceration of the membrane, especially if the woman consents. Budin has seen the hymen in its normal condition thirteen times in seventy-five primiparæ.

Brouardel and Laugier have shown that laceration of the hymen may heal completely in a few days after it has been torn by intercourse, but attentive examination will suffice to discover the white fibrous cicatrices.

On the other hand, the normal furrows of the part are often mistaken by the inexperienced for old lacerations; this error may be avoided by introducing the finger and tracing the cicatrix.

In little girls there are other morphological peculiarities of congenital origin, with which the physician should be familiar in order to prevent serious mistakes. The small white points which resemble grains of hemp, caused by hypertrophy of the sebaceous glands, are not, as has been asserted, the proof of masturbation. Dolbeau has described a special deformity of the vulva which depends on attempts at coitus with too narrow genital passages. He applies the term vulvar canal to the infundibulum or false passage, made by the penis above the fourchette; a very similar vestibular canal is found in the abnormally developed fœtus, and at times is a family characteristic. Brouardel reports a case where he had found a vulvar canal in a little girl into which he could pass the thumb. The mother accused the father of attempting intercourse with his daughter while she was absent with another child. Brouardel examined both children and found the same condition, which was evidently a family peculiarity.

*Anomalies of Situation.*—In the child at birth the hymen is placed far more deeply than in later years, the vestibule being sunken (Budin), and this condition is very pronounced in the negro race.<sup>21</sup> In the adult the hymen may be placed very high, Krimer having found it in one case, where the woman was twenty years old, at a depth of 2 cm., the vulvar orifice seeming on first sight to lack the membrane altogether.<sup>22</sup>

*Anomalies in Number.*—Cases are reported in the literature of

where atresia was claimed, and has described an excellent example. Schröder<sup>33</sup> expressly mentions this error, and has discovered at the lower portion of the obturating membrane the opening of the hymen for which it was mistaken. There are cases, however, where the hymen forms a complete septum, as in one reported by Godefroy,<sup>34</sup> where the mucus which accumulated behind it in the vagina of an infant of two months had produced compression of both rectum and urethra.

Cases of the greatest interest have been published which show very clearly the close relation between the different parts of the hy-

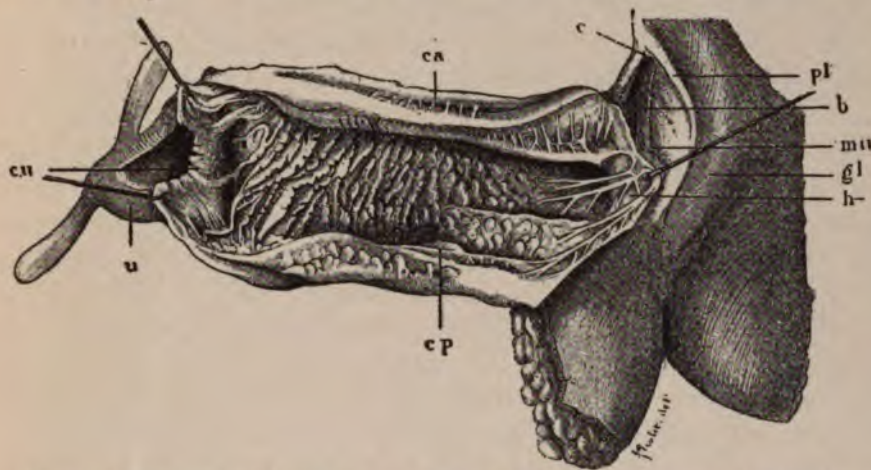

FIG. 143.—VULVA AND VAGINA OPENED ON THE SIDE IN A FŒTUS OF EIGHT MONTHS. The vaginal folds are seen to be continuous with those on the cervix and the posterior surface of the hymen. *ca*, Anterior column of the vagina; *cp*, posterior column; *c*, clitoris; *b*, frænum vestibuli; *pl*, nymphæ; *gl*, labia majora; *mu*, urinary meatus; *h*, hymen; *u*, uterus; *cu*, cervix uteri.

men, and the ring which surrounds the meatus. In the normal condition there is often a prolongation in the form of a valve or uvula which covers the meatus in part, and cases have been observed where there was a very distinct hymen provided with fringes covering the meatus;<sup>35</sup> and at times the hymen has entirely covered this orifice, causing a retention of the urine in the new-born.<sup>36</sup> This is a superficial atresia which might be called imperforate urethral hymen.<sup>37</sup> It should not be confounded with aplasia of all or a part of the urethra which may exist by itself, or with persistence of the urachus which permits the evacuation of the urine.<sup>38</sup>

*Anomalies of Structure.*—The hymen is usually thin and membraniform, apparently formed by the simple apposition of the two lamellæ covered with pavement epithelium, at times fused, at



times perfectly distinct. The variations in structure which it presents are: 1. Increase in thickness, which renders it fleshy without augmenting its tenacity; and 2. A peculiar rigidity, which gives it a sclerous consistency and renders its division with the knife imperative, intercourse in the natural manner being impossible. According to Budin,<sup>39</sup> this rigidity may be the principal factor in laceration of the perineum posteriorly, and an obstacle to the progressive dilatation of the vulva; and on the other hand, the hymen may be so elastic that no laceration can be discovered in it after labor;<sup>40</sup> it has been found intact after abortion at the sixth month;<sup>41</sup> 3. Excessive vascularity of the membrane has caused grave and even fatal hemorrhage at the time of the first coitus.<sup>42</sup> Such cases, difficult of comprehension if we suppose that the hymen is only a fold of the vaginal membrane, become easily understood when we consider it as the organ of the corpus spongiosum (urethro-penile mucous membrane of the male), which has persisted in the embryonic state, and may by anomaly present in the female an erectile tissue like its homologue in the male. Henle has removed all doubt from the latter case, for he found exceptionally an erectile tissue in the hymen.<sup>43</sup>

*Congenital Absence.*—The older observations of the entire absence of the hymen should be received with doubt; they are all probably erroneous from causes which I have mentioned. Devil-liers,<sup>44</sup> Tardieu, and Brouardel<sup>45</sup> have never seen such a case among the large number of infants which they have examined for medico-legal purposes.

*HERMAPHRODISM.*<sup>46</sup>—True hermaphrodisism would be constituted by the presence in one person of the organs of both sexes in a condition of perfect function; I will discuss the pretended cases of this kind further on, and demonstrate their folly. But the appearance of a double sex may arise from malformations of the genitals or their arrest in the embryonic phase in the male, or their excessive development in the female. The individuals of the first category are far more numerous than those of the second, and the great majority of the pseudo-hermaphrodites which have been described have been males with hypospadias. The criterion of the sex in a doubtful case is the presence of the testicles or ovaries, and the great difficulty in determining the sex on the living person is the impossibility of deciding what is the nature of the genital gland placed in the inguinal canal, or hidden within the abdomen.

To present the complete classification of hermaphrodisism, it seems









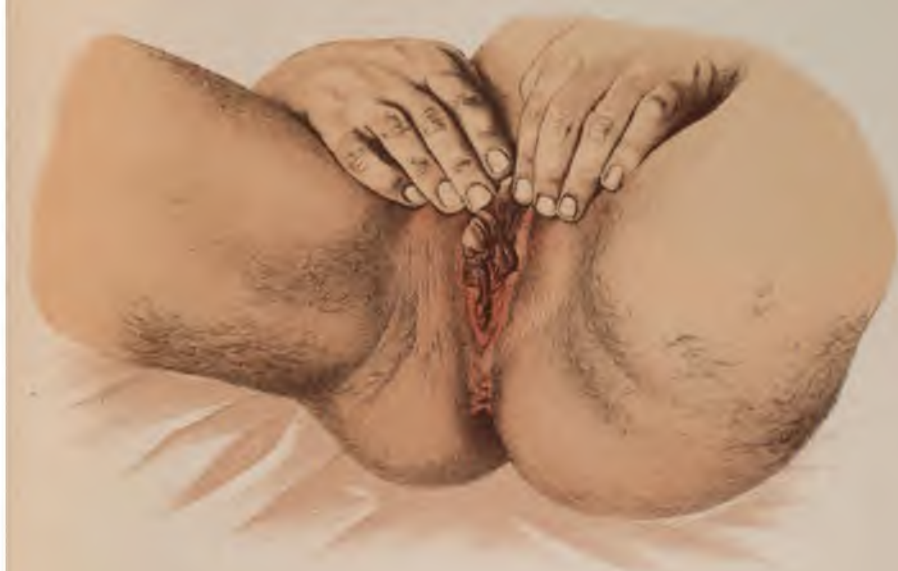

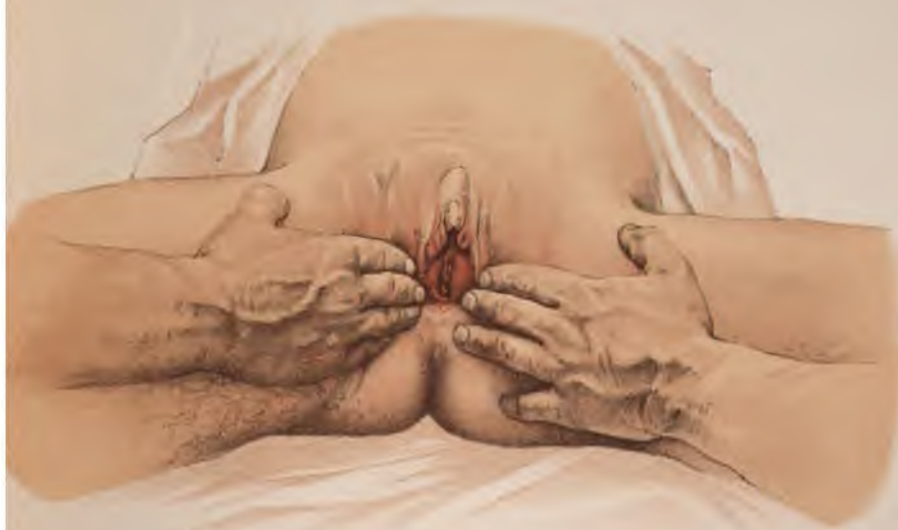

PSEUDO EXTERNAL BILATERAL  
HERMAPHRODISM.

LINDNER, EDDY & CLAUDE, LITH. N. Y.

useful to establish the following divisions on a practical basis rather than on a theoretical:

1. Partial pseudo-hermaphrodisism; certain parts of the sexual organs of both sexes with evident predominance of one. This comprises two varieties, gynandry and androgyny, according as the individual is really male or female.

2. Pseudo-hermaphrodisism proper, due to perineo-scrotal hypospadias; the external organs have the embryonic disposition, hence resemble the female; presence of testicles decisive.

3. True hermaphrodisism.

*Partial Pseudo-hermaphrodisism.*—A. *Gynandry.*—The external genital organs of the fe-



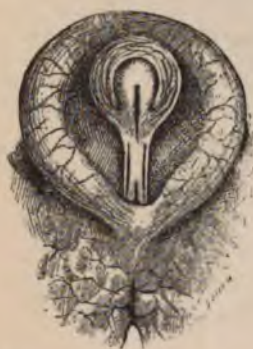

FIG. 144.—PARTIAL HERMAPHRODISM IN A FEMALE BY HYPERTROPHY OF THE CLITORIS (GYNANDRY). The external genitals of a child of three weeks, natural size; specimen deposited in the Museum of Legal Medicine at Vienna, by Hofmann. The integuments show the effects of long action of alcohol. The projecting labia majora surround the clitoris and conceal the vulvar opening. The frænum vestibuli is very large.

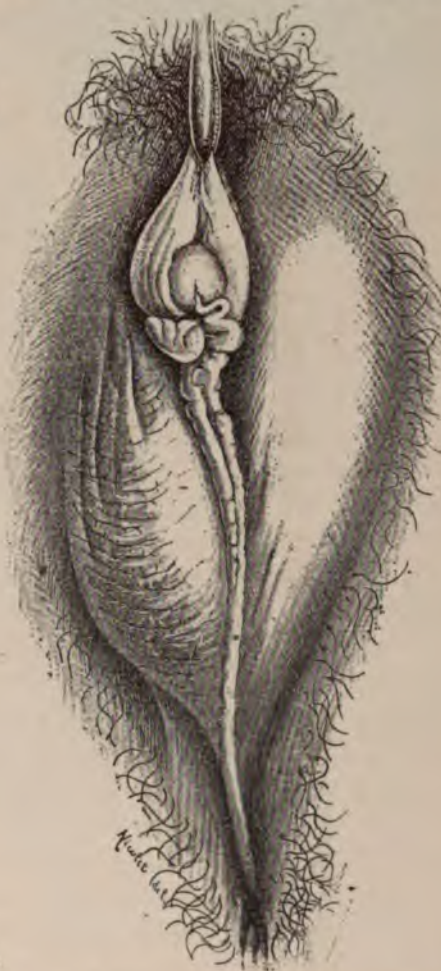

FIG. 145.—PARTIAL PSEUDO-HERMAPHRODISM IN THE MALE (ANDROGYNY). Hypertrophy of the frænum and prolongation along the raphe, with bifid projection simulating the nymphæ. This young subject, named Jan—, presented also hypertrophy of the breasts; the left testicle was atrophied and retained in the ring.

male seem to resemble those of the male when there is hypertrophy of the clitoris (see Krug's<sup>73</sup> case, Plate IX.) with fusion of the labia majora, and perhaps also of the nymphæ, simulating the scrotum and concealing the vulvar opening (Fig. 144). The resemblance is



portion of the urethra, as well as a uterus and oviducts, both well developed. Zweifel cites a case where at the autopsy of a child of six months there was found a hypospadias with testicles, but also Müllerian canals completely developed into vagina, uterus, and tubes.

Ahlfeld has collected several similar cases. It is in the interior of

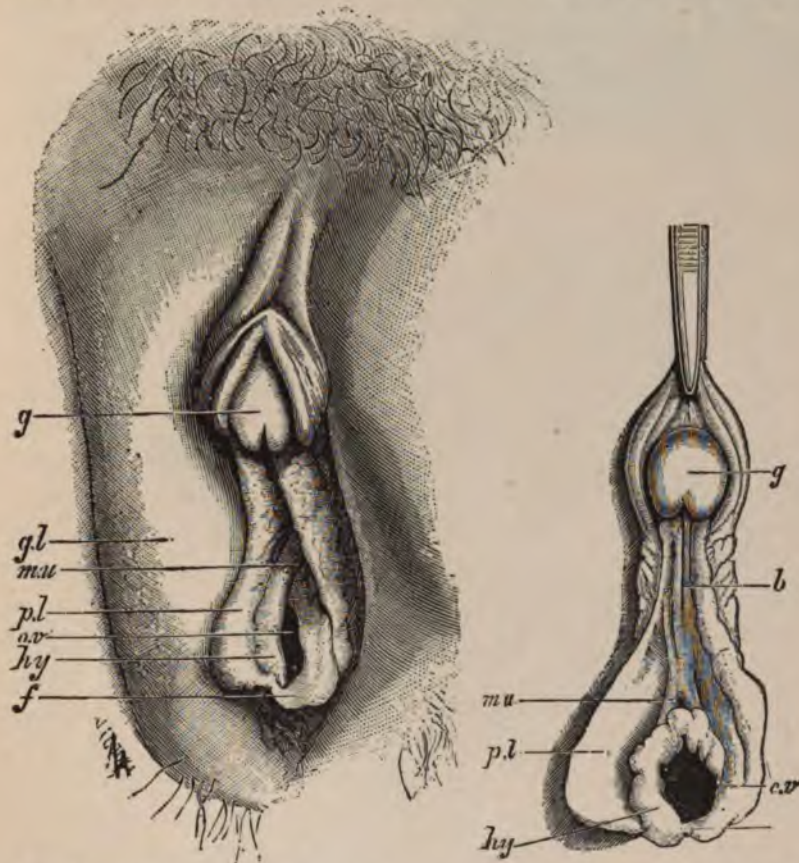

FIG. 148.—PSEUDO-HERMAPHRODISM PROPER, BY PERINEO-SCROTAL HYOSPADIAS. External organs of Julie D. (man).

FIG. 149.—DETAILS OF THE HYMEN AND FRÆNUM VESTIBULI IN THE SAME SUBJECT. *g*, Glans; *gl*, labia majora; *pl*, nymphæ; *mu*, meatus; *ov*, vulvar orifice; *hy*, hymen; *f*, fourchette.

this canal that ejaculation occurs at the moment of orgasm.<sup>57</sup> During erection the penis is held in a curved position by the bridle.

The prepuce is open below and is disposed as in the case of the clitoris; there are rudimentary labia minora and well-marked labia majora. The testicles are always rudimentary and secrete a semen which is sterile like that of cryptorchids; at times they descend, at other times they remain at the ring or within the abdomen.

These individuals are of feeble spirit or, if intelligent, are not well balanced;<sup>58</sup> their antecedents are often marked by nervous phenomena; and the coincidence of similar deformities in the same family has been observed.<sup>59</sup>

*True Hermaphrodisism.*—Although admitted without hesitation by the older writers, who have instanced a number of examples, the existence of true hermaphrodisism is to-day strongly contested.

Klebs offers the following theoretic classification of true hermaphrodites:

1. Bilateral, where there is a testicle and an ovary on each side; also termed vertical hermaphrodisism.
2. Unilateral, where there is a testicle and an ovary on but one side.
3. Lateral, where on one side there is a testicle and on the other an ovary.

The first two varieties may be quickly dismissed; no case of unilateral hermaphrodisism has ever been seen; only two cases of the bilateral have been observed, and these are more than doubtful; the third variety has received the credence of late writers, it seems to me unnecessarily, and therefore shall be considered at length.<sup>60</sup>

A real importance can be accorded to a case only when it has been controlled by autopsy; the case of Katharina Hohmann,<sup>61</sup> so often cited, was not thus controlled, as has been wrongly asserted. It is easily seen by the details of the case that it was one of pseudo-hermaphrodisism by perineo-scrotal hypospadias. The right testicle alone had descended into the labium. The subject claimed to have a regular menstrual discharge, but it was discovered too late that the pretended menses were the result of a trick.<sup>62</sup> Rokitansky, thus deceived, concluded that the menstruation was real, and imagined the presence of ovaries and Graafian follicles—in other words, supposed that he had found a case of true hermaphrodisism. The breasts in this case were developed like a woman's.

The well-known subject of Heppner's, of St. Petersburg,<sup>63</sup> has been cited as conclusive proof of the existence of true hermaphrodisism by the partisans of this idea, and at first sight it seemed incontestable, but on close examination the doubt was removed. The case was one of an infant of two months with the external organs of the female or of perineo-scrotal hypospadias. The uterus, tubes, and ovaries were well developed on each side, and there was an additional gland which resembled a testicle. Between the fundus and the ovary there was a parovarium or the shrivelled Wolffian body attached to the sup-



and almost the rule in the toad; but it is rare in the higher vertebratæ. True hermaphrodism has, however, been found in the goat<sup>67</sup> and the pig;<sup>68</sup> hypospadias with pseudo-hermaphrodism has been observed more frequently, and I have seen an excellent example in the dog.

*Treatment.*<sup>69</sup>—These various malformations which I have mentioned are of more interest for the anatomist than for the surgeon, and interference is seldom opportune.

The fusion of the labia may be remedied by traction or the knife.

Hypertrophy of the labia and clitoris may require amputation of the excess of tissue, especially if the friction of the clothing is painful. The operation may be performed under cocaine with the knife, and the hemorrhage controlled with the hæmostatic suture or forcipressure or the thermo-cautery applied to the corpus cavernosum of the clitoris.

In epispadias, the parts may be sutured after freshening their edges according to the shape of the orifice, as Roser,<sup>70</sup> Schröder, Richelot,<sup>71</sup> and Dohrn<sup>72</sup> have done. In one case Testelin occluded the canal which existed above the urethra by means of caustic potash, but it is not advisable to adopt this method.

Malformations of the hymen may require incision or partial excision.

Pseudo-hermaphrodism may perhaps give rise to surgical indications. In one case which I saw, the erection of the penis was much interfered with by the frænum, and the patient requested me to destroy it. A simple section seemed insufficient, and I decided upon excision of the bridle and autoplasmic repair; but when I proposed to perform the operation, the patient refused to allow it.

#### BIBLIOGRAPHY AND NOTES.

1. Rathke: Abhandl. zur Entwickel., 1832, vol. i., p. 57. The formation of the perineum entirely by the median fold was first described after the plan of development of the rabbit. The existence of a raphé which is prolonged to the scrotum and the sheath of the penis is in favor of Rathke's ideas. Kölliker (Embryologie, French transl., 1882, p. 1,040) and Mihalkovics (Journ. Intern. Mens. d'Anat. et d'Histol., vol. ii., p. 310) admit the mixed formation at the expense of both median fold and lateral portions. Tourneux (Journ. de l'Anat. et de la Phys., Sept., Oct., 1888, and Bull. Soc. de Biolog., Feb. 8th, 1890, p. 75) adopts the theory of the vertical perineal fold exclusively. His researches were made on the embryo of the sheep. He distinguishes two stages in the descent of the perineal fold: 1st, the depression of the median fold within the cloacal cavity; 2d, the gliding of the cloacal loop along the cloacal plug (Tourneux thus designates the large epithelial mass which is formed by the union of the ectoderm with the entoderm, limiting the cavity of the cloaca anteriorly). The cloacal cavity becomes obliterated finally

by the fusion of this cloacal plug with the anterior surface of the perineal projection. E. Ritterer (Bull. Soc. Biol., Jan. 4th, 1880, p. 3; Journ. Anat. et Physiol., 1890) has reached different results from the study of pig and rabbit embryos, employing celloidin as in M. Duval's method, to preserve the natural position of the parts. The cloacal fold descends, as many observers have asserted, but this results from the median fusion of the two lateral folds from the cloaca. The single fold owes its existence solely to the union of the lateral folds and forms the urethro-rectal septum—a process like that of the closure of the medullary furrow by the apposition and fusion of the medullary folds. Thus the cloacal closure and the formation of the perineum may be as described by Rathke, but instead of the five folds admitted by this author, the whole process is reduced to the two lateral folds.

2. The corpora cavernosa develop in intimate connection with the bones of the pelvis and are at first absolutely double. The prepuce appears toward the sixth month. According to Bokai, the glans and the prepuce are at first adherent, which accords with congenital agglutination of the labia minora in the female as sometimes occurs. The prostate appears at the third month and by the end of the fourth has become very prominent. It represents at first only a thickening where the urethra and the genital cord meet at the commencement of the uro-genital sinus; the glands are formed during the fourth month.

3. S. Pozzi: *Annal. de Gyn.*, April, 1884. *Cong. Internat. des Scien. Méd. de Copenhague*, *Comp. Rend.*, 1884, vol. i., p. 67. See on the same subject Guinard: *Paris Thesis*, 1886. Picqué: *Encycl. Internat. de Chir.*, French edition, vol. vii. Issauriat: *Le Sinus Uro-génital*. *Paris Thesis*, 1888, No. 319.

4. Deutsch: *Neue Zeit. f. Geb.*, Bd. xxx. Heppner: *Petersb. med. Zeit.*, 1870, Bd. i., p. 204. Rizzoli: *Dell' Ano Vulvara*. *Mem. dell' Acad. d. Sci.*, Bologna, vol. v., 1875. Massari: *Wien. med. Woch.*, 1879, No. 33. Rovillain: *Contrib. à l'Étude Vices Conform. de l'Anus*, etc., Amiens, 1872. Winternitz: *Prag. med. Wochens.*, 1883, Bd. vii. Aveling: *Lancet*, 1884, vol. ii. Jacobowitz: *Arch. f. Kinderk.*, 1886, Bd. viii. Hadra: *Berlin. klin. Woch.*, Bd. xx.

5. Cases where the rectum and anus are normal and yet communicate with the vagina are very rare. Joseph: *Beitr. z. Geb. und Gyn.*, Band iii. Caradec: *Gaz. des Hôpit.*, 1863, No. 7. In the latter case the fistula is described as opening below the vulva, but this is probably an error in interpretation; it was more likely a second vagina, rudimentary and communicating with the rectum, as L. Mayer remarks (*Beitr. z. Geb. und Gyn.*, Bd. iii.). See also P. Reichel: *Die Entwickel. des Dammes und ihre Bedeutung*, etc. *Zeit. f. Geb. und Gyn.*, Bd. xiv., Heft 1, 1887. A. V. Rosthorn: *Unvollkom. Kloakenb.* *Wiener klin. Woch.*, No. 10.

6. Mosengeil: *Archiv f. klin. Chirurg.*, 1870, Bd. xii., Heft 2. Lebedeff: *Ueber Hypospad. beim Weibe*. *Arch. f. Gyn.*, Bd. xvi., p. 290, 1880.

7. Gosselin: *Gaz. des Hôp.*, No. 37, March, 1851. A. Herrgott: *De l'Estrophia Vésicale*, Paris, 1874. Kleinwächter: *Monat. f. Geb.*, Bd. xxxiv., p. 81. Testelin: *Gaz. Méd. de Paris*, 1861, No. 46. Nunez: *Paris Thesis*, 1882. Guinard: *Paris Thesis*, 1886. Emmet: *La Pratique des Malad. des Femmes*, French trans., Paris, 1887. Richelot: *Union Méd.*, March, 1887. Dohrn: *Zeit. f. Geb. und Gyn.*, 1886, Bd. xii., Heft 1. Möricke: *Zeit. f. Geb. und Gyn.*, Bd. v., p. 324, 1880. R. Frommel: *Ibid.*, Bd. vii., p. 430.

8. Klebs: *Handbuch d. Path. Anat.*, Bd. i., Abth. i. Ahlfeld: *Die Missbild. der Mensch.*, Abth. 2, p. 222. Schröder: *Zeit. f. Geb. und Gyn.*, Bd. v.

9. Henle: *Zeitschr. f. rat. Med.*, Bd. vi., p. 343. Albrecht: *Sur la Signification Morphol. du Pénichisis*, etc., in 15th Congress of German Surgeons, Berlin, 1886. This author presented considerations full of originality and of great importance from the standpoint of philosophical anatomy, as regards the interpretation of malformations, noticing the analogies of atavism with the normal disposition of



the parts in the lower vertebrates, *e. g.*, the two half penes in the selachians; and proved also that the terms ventral and dorsal as applied to the penis should be reversed.

10. Sécheyron: Abouche. Anorm. de l'Urèt., etc. Arch. de Tocol., April, May, 1889. The ureter may also open into the rectum; see Jeannel: Rev. de Chirurg., April, 1887.

11. Debierre: Sur les Canaux de Gärtner. Compt. Rendus Soc. Biolog., May 22d, 1885.

12. The ureter may in this case remain imperforate (Sécheyron) when it is probable that the kidney will be atrophic or cystic.

13. Foville: Bull. Soc. Anat., February, 1856.

14. De Villiers: Arch. de Tocol., May, 1890, p. 272. A case of total absence of the nymphæ, the clitoris covered with a fibrous adhesion from the labia majora, which were very atrophic. See also Auvard: Travaux d'Obst., 1889, ii., p. 533.

15. R. Blanchard: Étude sur la Steaopygie, etc. Bull. Soc. Zool. de France, 1883, pp. 15-75.

16. Bokai: Ueber Atresia der Schamspalte bei Kind. Jahrbuch f. Kinderk., N. F., Bd. v., pp. 26 and 163, 1872.

17. S. Pozzi: De la Bride Masc., etc. Bull. et Mem. Soc. Biolog., January 26th and February 16th, 1884. Gaz. Méd. de Paris, February 23d, 1884. Annal. de Gyn., April, 1884. Sur une Partic. Méconnue des Organ. Gén., etc.; Cong. Intern. des Sci. Méd., Copenhagen, 1884; Comptes Rendus, vol. i., p. 67. I insist on these dates on account of the singular omission that they are not cited in the analysis of a memoir published after many of mine by O. Küstner of Jena: Das Analogon des Corp. cavern. ureth. beim Weibe, read May 23d at the Soc. of Med. and Nat. Hist. of Jena. Centr. f. Gyn., January 10th, 1884.

18. Ledru: De la Memb. Appelée Hymen. Paris Thesis, 1855. F. Roze: De l'Hymen. Strasburg Thesis, 1865. Henle: Handb. der Anat.; Eingeweidelehre. Budin: Recherches sur l'Hymen, etc. Bull. Soc. Biol. and Prog. Méd., 1879.

19. One proof of the independence of vagina and hymen is the fact, many times observed, of the existence of this membrane in total absence of the vagina. How shall the part exist if the whole be suppressed? It is, therefore, unjust to challenge, as Dohrn did (Die Bildungsfehler des Hymens, in Zeitsch. f. Geb. und Gyn., Bd. xi., Heft 1, 1884), the case of Hofmann's (Gericht. Med., p. 115) relative to a hymen provided with three openings found in a case of total absence of the vagina; as also in my own experience, where there was a perfectly developed circular hymen and no vagina (Bull. Soc. Biolog., Feb. 16th, 1884). Since then numerous cases have been published. See Grohe's Institut (Greifswald) cited by Winkel: Lehrb. der Frauenkr., 1856, p. 80. Bruns: Centr. f. Gyn., 1888, p. 366. Zweifel: Obstet. and Gyn. Soc., Leipsic, January 21st, 1889. Centr. f. Gyn., 1889, No. 25. Las Casas de Santos: Zeitschr. f. Geb. und Gyn., Bd. xiv., Heft 1, pp. 151 and 153. The latter author observed three cases of absence of the vagina with a well-formed hymen, in Schröder's service. These later cases should no more be neglected than the two early ones which Dohrn challenged. As I will show farther on, the hymen has been found in the hypospadias of the male and its connection with the subpenile bridle, the result of the aplasia of the corpus spongiosum, rendered its true affinities evident.

20. A. Doran: Handbook of Gyn. Operations, 1887, p. 4.

21. Turnipseed: Amer. Journ. of Obstet., 1877, vol. x. According to Bischoff (Abhand. der K. bayer. Akad., 1879), the hymen is lacking in the anthropomorphic apes, and the vestibule is very deep.

22. Krimer: Hufeland's Journ., Sept., 1834.

23. Breisky: Deutsch. Chir., Lief. 60, 1886.

24. Säger (Arch. f. Gyn., Bd. xxxvi., Heft 3) has observed obliteration of the vagina at its lower third, by a membrane situated 4 cm. above the hymen, in which a very small opening was discovered with difficulty; the woman was seven months pregnant. The membrane was excised and the pregnancy continued.

25. Friso: Gaz. des Hôpit., 1861, No. 96.

26. The corpus spongiosum of the urethra is formed by the erectilization of the deep layer of the urethral mucous membrane. Now with what has been said of the homology of the organs in the two sexes, and of the method of displaying the same by splitting and elevating the penis, it is evident that the mucous membrane of the pendulous portion of the penis should extend in the female from the meatus to the clitoris, which is precisely the situation of the frænum of the vestibule which has been considered as the exact homologue of the superior part of the penile portion of the urethra in the male; of the same fibro-elastic structure also. I have employed the term "organ of the corpus spongiosum" in order to have a common name for the organ from which are formed the erectile tissue of the corpus spongiosum in the male and the bulb in the female, which are similar organs in the two sexes. It would be interesting also to find the mode of erectilization of the bulb of the vagina in the female embryo and its connection with the hymen.

27. J. Heitzmann: Abnorme Bildung des Hymens. Wien. med. Presse, 1884, xxv., p. 242. Dohrn: Die Bildungsfehl. des Hymens. Zeit. f. Geb. und Gyn., 1884, Bd. xi., Heft 1. Courty (loc. cit. [35], p. 112) reproduces many figures from the theses of Roze and Ledru.

28. Luschka: Zeit. f. rat. Med., Bd. xxvi.

29. Other observations are still more convincing and demonstrate the independence of the Müllerian ducts and the hymen, even where there is a septum. Breisky has seen traces of a vaginal septum which was altogether separate from the hymen. Corazza (Schmidt's Jahrb., cxlviii., p. 148) in a case of double vagina observed a single hymen placed 1 mm. in front of the septum. Winckel (Lehrb. der Frauenk., p. 246, 1886) reports an analogous case.

30. O. Schaeffer: Bildungsanomal. weibl. Geschlechtsorg. Arch. f. Gyn., 1890, Bd. xxxvii., Heft 2.

31. Corazza: Schmidt's Jahrbuch, cxlviii., p. 148.

32. Duncan: Trans. Obst. Soc., vol. xxiv., 1882.

33. Schröder: Mal. des Org. Génit., French trans., 1886, p. 46.

34. Godefroy: Gaz. des Hôpit., 1856, p. 142. In the fœtus the vagina is filled with epithelial débris.

35. See the figure given in Gallard, of one of Luschka's cases (Leç. Clin. sur les Malad. des Fem., 1879, p. 113), and of a case of Ledru in Courty (Traité Prat. des Mal. de l'Utér., 1879, p. 112).

36. Bohmer: Observ. Anat. Rar., Fasc. ii. M. N. Tucker: Die regelwidr. Geb., 1826, p. 235. C. Robin: In Diet. of Nysten, article Membrane, 1855.

37. S. Pozzi: Soc. Biolog. and Copenhagen Cong., 1884, as cited. O. Schaeffer: Loc. cit.

38. Cabrol operated in 1555, at Beauchaire, on a young girl who presented this anomaly. See also Middleton: Amer. Jour. Med. Sci., Jan., 1868, p. 79.

39. Budin: Sem. Méd., March 9th, 1889.

40. Budin: Deux Petit. Fis. de l'Hymen dans une Primip., etc. Prog. Méd., 1887, No. 48.

41. Tolberg, cited by Dohrn: Loc. cit.

42. Winckel: Lehrbuch der Frauenk., 1886, p. 80. L. Aschen: Ein Fall von hochgrad. Blutung, etc. Prag. med. Woch., 1889, No. 3. The bleeding was very abundant; arrested by tampon; caused by laceration of the hymen slightly involving the left nympha and the navicular fossa.



43. Vide 26, remarks on the corpus spongiosum; also Guinard: *Comp. des Org. Génit. Ext. dans les deux Sex.* Paris Thesis, 1886.

44. C. Devilliers: *Nouv. Recherch. sur la Memb. Hymen, etc.* *Revue Méd.*, 1840, vol. ii.

45. Brouardel: *Causes d'Erreur et Régles Expert. dans les Affair. d'Attentat à la Pud.* *Gaz. des Hôpit.*, Sept., 1887, p. 381. *Memb. Hymen, son Examen, etc.* *Ibid.*, p. 901.

46. The word hermaphroditism would be more correct.

47. Eschricht: *Müller's Arch. f. Anat.*, 1836, Heft 2. Bouillaud and Manec: *Jour. Univ. Hebdom. de Méd. et de Chir.*, etc., Paris, 1833; with an autopsy. Debout, in *Le Fort: Vices de Conform. de la Vulv.*, etc. Paris Thesis, 1863. J. Marzo: *Annal. d'Hyg. et de Méd. Lég.*, 2d series, vol. xxv., 1866; doubtful case. J. Simpson (*Collected Works*, vol. ii., p. 407) describes a little girl with apparently male organs observed by Ramsbotham, *Med. Gaz.*, xiii., p. 184; with demonstrative autopsy; Hart and Barbour: *French trans.*, 1888, p. 584. Hofmann has published (*Wien. med. Jahrbuch*, 1877, Heft 3, p. 24) a case analogous to that given in fig. 144. The latter is deposited in the Museum of Legal Medicine at Vienna, labelled "excessive development of the clitoris"; from a child of rachitic constitution who died at three weeks of capillary bronchitis; internal genitals normal; no other deformity.

48. Jeannel (*Bull. Soc. Chirurg.*, 1887, p. 505) reports a case where there was a bicorn uterus and a hypertrophied clitoris. In the autopsy of Bouillaud's case, made by Manec, the presence of a prostate is spoken of about the end of the vagina which received and contracted the vagina, which did not open by itself in the vulva; this condition is essentially masculine, but the absence of a microscopic examination leaves us in some doubt as to the nature of the pretended prostate. The interpretation of the case is defective in another point: it was not the vagina which opened in the urethra, but the urethra and the vagina together opened into the vestibular canal, a vestige of the uro-genital sinus (see fig. 139, 4).

49. S. Pozzi: *Note sur deux Nouv. Cas de Pseudo-hermaph.* *Mém. Soc. Biol.*, 1885, pp. 21-29, case No. 1.

50. Transverse hermaphrodisia has been described as the term applicable to cases where the external organs belong to the one sex (almost always female) and the internal to the other. They usually are cases of perineo-scrotal hypospadias in the male.

51. On hypospadias in the male see Bouisson: *Tribut à la Chir.*, 1868, vol. ii., p. 500. Guyon: Thesis, 1863.

52. S. Pozzi: *Bull. Soc. Biolog.*, January 26th, 1884. *Mém. Soc. Biolog.*, 1884, and 1885, pp. 21-29. *Bull. Soc. Anthropolog.*, December 5th, 1889, vol. xii., 2d ser., p. 602.

53. Case of Ernestine G., presented by Magitot (*Bull. Soc. Anthropol.*, 1881) and of Adele H., which I presented before the same society (*ibid.*, December 5th, 1889, p. 602).

54. S. Pozzi: *Loc. cit.* (52). Säger presented before the *Obstet. and Gyn. Soc. of Leipsic*, January 21st, 1889 (*Centr. f. Gyn.*, 1889, No. 25), a pretended female who was remarkably large and, although married, had all the attributes of masculine hypospadias, as Zweifel declared; at the vulvar orifice there were the remains of a crescentic hymen.

55. Marchand: *Ein neuer Fall von Hermaphrod.* *Virchow's Archiv*, Bd. xcii., p. 286. On the uterus masculinus see Ahlfeld: *Missbild.*, ii. Ab., p. 250, and an important autopsy published by A. Pozzi and P. Grattery (*Pseudo-hermaph.*, in *Prog. Méd.*, 1887). One of the interesting features of the case is the structure of the frænum; under a mucous investment there was erectile tissue.



duce two uteri and two vaginae opening by two distinct orifices into the vestibule. At other times the two vaginae, though separate by their median portions and distinctly two canals, fuse at their upper parts, and receive the two uteri and also at the lower end, which opens into the vestibule (halmaturus).<sup>2</sup> Traces of the internal division of the genital canal into two exist more or less clearly in all animals with the exception of man and monkeys. In many rodents, the hares, for example, there is thus a double uterus and a double vagina; in others, like the mice, the septum is found only at the superior part of the canal uterus.

The preceding considerations are of the greatest interest in appreciating the malformations of the vagina and the uterus, for they complete and explain the facts of human embryology. It is not only in comparative anatomy that phylogeny and ontogeny should be associated, but also in teratology; and thus we are able to account for the arrest of development which the parts may undergo, by understanding the various stages of their growth.

The Müllerian ducts are disposed side by side in the genital cord and fuse except at their lower extremity at the end of the third month. At this time the genital canal shows no trace of a division into its uterine and vaginal portions, and it is lined by the primitive epithelium of the Müllerian ducts. The whole lower portion of the genital canal is still imperforate, and the walls of the future vagina are fastened together, as are also the glans and prepuce and the eyelids and eyeballs at the same period.<sup>3</sup>

At the end of the third month the lumen of the duct at the vestibule begins to enlarge and increase steadily as it advances from that point; the two Wolffian canals burrow under the utero-vaginal conduit, and open into the vestibule behind the urethra. This canal, which is separated by a septum into two halves up to the vestibule, becomes single by the disappearance of the partition which progresses from below upward and is complete about the fifth month. The differentiation of the canal into vagina and uterus begins at the end of the third month by the appearance of the cervix, which is completed one month later.<sup>4</sup>

The internal surface of the uterus remains uneven and folded during the entire foetal period; the furrows of the arbor vitæ apparently reaching to the fundus because the fundus is not yet developed, but is formed later by the thickening of that portion of the organ which is situated between the insertion of the tubes; these latter structures



upon the posterior surface of the hymen, which seems to confirm the opinion that these two membranes are absolutely one. This continuity of the investment of parts which have a different origin is not unusual in embryology and is a secondary fact of development. The constitution of the hymen is essentially different from that of the vagina—for instance, in the absence of smooth muscular fibres in it. O. Schaeffer has shown the primitive form of the two independent lamellæ which unite only after the fifth month. Only the superior layer is a prolongation from the vagina; and certain teratological facts tend to prove that the portion of the canal situated immediately above the hymen, which it covers and binds to the vagina, is really of ectodermic origin and formed the upper portion of the vestibule.<sup>10</sup>

At birth the uterus still preserves an appearance which is very different from its adult form. The cervix constitutes its major part, and the fundus seems to be wholly secondary; the length of the cervix is double that of the body, and its walls are much thicker. The external os is large, the anterior lip exceeding the posterior; and this disposition, like the muzzle of the tapir, is often found in the adult as a vestige of the embryonic condition. If the two walls are separated, there is found on each a ridge directed longitudinally which serves as the axis of the oblique folds which run from above down and out; these ridges, which begin near the vaginal orifice of the cervical canal, reaching to within a half-centimetre of the fundus of the uterus, fit into a furrow on the opposite side formed by the transverse folds of the arbor vitæ; the anterior axis is to the right, the posterior to the left.<sup>11</sup> I insist on this disposition, as it has been employed in the decision of the variety of malformations and arrests of development when there is no real advantage in separating them; the uterus is called foetal where the arbor vitæ has the aspect which I have described, and infantile when it ceases at a great distance from the fundus or where there is a clear demarcation between the cavity of the cervix and that of the body. These distinctions are interesting from a purely theoretic point of view, but of no practical importance.

During the first years of life the uterus does not appear to participate in the growth of the body; its life remains latent until the moment of puberty. Then, however, the change is rapid in both form and volume. It is the fundus especially which undergoes this increase, and the result is that it becomes far more prominent than the cervix, which becomes only an appendage of half the size and less than half the thickness; at the same time the folds in the uterine



cation was described first by Le Fort.<sup>17</sup> After him many cases were published.<sup>18</sup> Fürst contributed much to the exact definition of the embryonic epoch which corresponded to each of the anomalies.

What is the initial cause of anomalies in the genital organs? Is it arrest of development, or shall we suppose a higher cause, namely, atavism, reproducing sporadically in one species the forms of some other by the effect of what Darwin terms reversion? I will not do more than indicate this interesting view.

The predisposing causes are very obscure. There is no doubt that heredity plays some part, although it is paradoxical to suppose that total absence of the uterus may be thus explained. Squary mentions the cases of three sisters who had never menstruated, three of whose aunts were sterile.<sup>19</sup>

The immediate cause, the anatomical condition of the malformation,\* in the great majority of the cases is a simple arrest of development in the morphological evolution or the organic growth of the parts, but it is important to make a clear distinction between the facts of these two categories. In the first the organ may have the adult dimensions, but the type is embryonic; in the second, which may exist alone or combined with the first, an organ of the adult type is affected with aplasia and remains too small in whole or in part.

Finally, there are cases which we can explain only by supposing that there is a pathological process which has produced adhesions during the period of foetal life. Of this order are certain vaginal bridles, and also the peritoneal bridle, which passes between the posterior wall of the bladder and the anterior wall of the rectum, which is often found in cases of bicornate uterus. But we must employ such comparisons sparingly, for they lead only to the neglect of all other investigation. The pathological influence which has been mentioned has been strongly questioned, and the vaginal adhesion explained by an arrest of development at the time when there is as yet no lumen in the canal; as to the peritoneal bridle, it is natural to admit that it is the effect of the malformation of which I have suggested the cause.

Malformations of the uterus and vagina are frequently solid, there may be complete absence of one of the segments of the canal with incomplete partition of the other. But as these may exist separately, it is of clinical value to describe them in distinct chapters.

MALFORMATIONS OF THE VAGINA.—*Complete Absence or Rudimentary Development.*—*Pathology and Symptoms.*—Anatomically



is well formed and there is a funnel-shaped depression behind the well-developed nymphæ, and the hymen may also be perfectly normal (Fig. 152). The urethra is at times dilated by coitus.

There are two important varieties to be distinguished according as this complete absence or rudimentary development involves the whole length of the canal or only one of its parts. The vagina is formed from the Müllerian ducts, and the process always goes on from above downward.<sup>22</sup> It is therefore difficult to understand why it is the lower portion of the vagina which most frequently exists in these cases of arrested development. It seems to me that it is the normal elongation of the vestibular canal which persists, the anterior portion of the uro-genital sinus; this ectodermic opening, which is insignificant in the normal condition, takes on a new importance, predominating as it did in the embryo before the development of the Müllerian ducts exceeded it. This pouch, which is often found in the absence of the vagina and the uterus, may be 2 or 3 cm. in length and wide enough to admit the finger; but efforts of coitus increase these dimensions very considerably. The vestibular cul-de-sac is closed by a pearly, reticulated membrane with a cicatricial appearance.

The vagina may be absent in its middle portion, and its two ends are then separated by a membrane of variable thickness which is at times perforated; there is then without doubt an arrest of development in the Müllerian portion and a compensatory increase in the vestibular canal which endeavors to reach the upper part and fuse with it. These two segments have been seen to impinge upon each other without union of their canals. To suppose that in such cases one of the ducts of Müller is lacking in its lower part, and the other in its upper part, is to formulate a very improbable theory.<sup>23</sup> My explanation seems more natural.

Rectal touch with the vesical sound, or even with the finger in the bladder, should always be carefully employed in such cases, and the expansion of the urethra produced by attempts at intercourse still more widely dilated by Hegar's bougies if necessary. The fibrous cord which exists in the case of rudimentary development will thus be felt, and will serve as a guide during operation. When the uterus is absent or rudimentary, rectal touch permits the sound to be felt both below and above it. The ovaries should be sought with care by bimanual palpation combined with rectal touch. The examination should always be made under anæsthesia.

*Treatment.*—The absence of all or a part of the vagina offers dif-

ferent indications according as the uterus is developed; if this is normal, the phenomena of hæmatometra occur at puberty and require interference, as I will describe later.

If there is no uterus, and the ovaries are well developed, the ful dysmenorrhea which appears at the time of ovulation may be a sufficient reason for the performance of castration, which has been done several times with success.<sup>24</sup>

Where there is only a deformity which renders the person sexually incompetent, and the woman demands the creation of a vagina simply for the purposes of coitus, are we justified in operating? Are there accidents from retention? The question has been answered in various ways. Schröder, Hegar, and Kaltenbach are inclined to the negative, considering the danger and the risk of injury to the adjacent organs when there is no uterine tumor to serve as a support. But Le Fort<sup>25</sup> justly remarks that there are circumstances where the operation of complaisance might become one of necessity. The first was first performed by Amussat.

If we decide to make an artificial vagina, we proceed with the greatest precaution to the liberation of the septum at the bottom of the vulvar depression, using the fingers chiefly in the division of the soft parts, and proceeding step by step by combined tearing and incision, the finger of the operator or an assistant being kept in the rectum and a sound in the bladder.

When the depth of 6 to 8 cm. has been reached, the second stage of the operation should be performed, which is the investment of the funnel so created with integument to prevent cicatricial contraction. For this purpose the skin and mucous membrane of the adjacent parts may be employed; and the first incision must therefore be carefully made in the form of a transverse cut with two lateral branches, like the letter H. After the sutures have been applied, the artificial canal should be packed with iodoform gauze, and this treatment continued until cicatrization is complete; then a Gariel pessary may be substituted.

In spite of every care in the operation, of which Picqué<sup>26</sup> has published an excellent example, the primary result is not maintained without difficulty, for the angle which forms the bottom of the cavity is hard to cover with the graft, and, even when the graft has adhered well, there is an invincible tendency to draw the flap outward and gradually fill up the canal. Fortunately the surgeon's efforts are of an auxiliary in the daily practice of coitus, which in certain cases has given results which surpassed hope (Richet).



Polaillon,<sup>27</sup> who was able to reach to the uterus in one case, operated in two sessions after an interval of three weeks; and this method of several operations was advised by Amussat, who was the first to create an artificial vagina.

Le Fort<sup>28</sup> has obtained remarkable success with electrolysis in a case where there was a uterus and the menses were replaced by vicarious hemorrhages. He made a cylinder of boxwood, furnished with a copper end, which was connected to a six-element battery of Morin sulphate-of-copper cells, and a metallic plate placed on the abdomen with some wet compresses interposed, made the connection; this apparatus was used during the night. After a short time the cylinder had created a canal of about 8 cm. depth, which Le Fort enlarged progressively, at first with a forceps like a glove-stretcher one of whose branches was tipped with copper, and afterward with a wooden dilator. The result was satisfactory, but we do not know whether it was permanent.

*Unilateral Vagina.*—It is probable that in this case but one of Müller's ducts serves to form the vagina, although this anomaly of development may not be apparent; it is certainly the case in the one-horned uterus. It might be suspected from the narrowness of the canal. In cases of partially double vagina, there is an incomplete development of one of the ducts, and the vagina is partly unilateral, but it is better to class these cases with the following.

*Double Vagina.*—When there is a septum which divides the entire vagina, the uterus is also double or divided. The hymen may be furnished with two openings, as mentioned above (p. 446), simulating a double hymen; or it may have the annular form, separated from the septum by a decided interval. The septum is generally placed in the middle in such a way that one of the canals is situated a little anterior to the other; when coitus is practised, it is by the larger of the two conduits.

An important variety of this condition is seen in what may be termed lateral vaginal atresia, constituted by the rudimentary development of one of the halves, whose lower end remains closed, but whose superior extremity receives one cervix of the double uterus; this condition is almost always found on the right side (20 times in 28, Puech). Thus, there is a blind pouch by the side of the principal vagina, which may remain unnoticed until it becomes filled with blood at puberty, or with pus from an infection through a weak part of the septum; thus occur peculiar cases, which for a long

present, may be atrophied, flattened, and shrunken; but they may also be perfectly developed (Figs. 153, 154).

Ovulation occurs in such cases, but causes no molimen as a general rule, and there is no menstruation. As to the rest of the genital organs, the vagina is most often wanting in whole or in part, through-



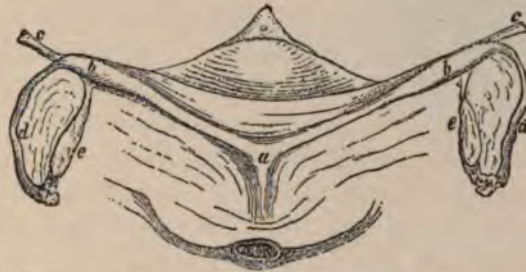

FIG. 153.—RUDIMENTARY UTERUS (VEIT). *a*, Imperforate uterus; *b b*, rudimentary cornua; *c c*, round ligaments; *d d*, tubes; *e e*, ovaries.

out its entire Müllerian portion, its place being taken below by a short vestibule; the external parts are well formed.

In rare cases, however, the vagina is completely developed, of which I have seen one example,<sup>40</sup> and Mundé<sup>41</sup> and Leopold have also observed one. Another case which is quite certain, where castra-

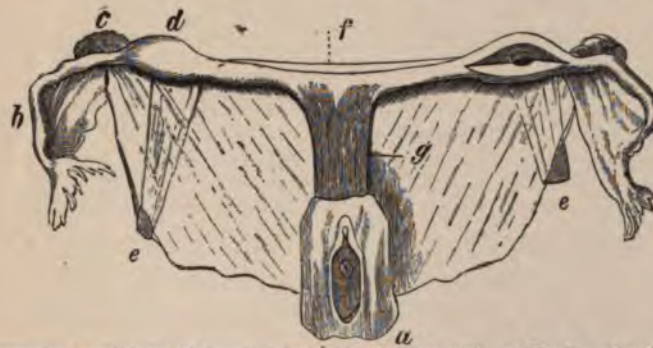

FIG. 154.—RUDIMENTARY UTERUS, VARIETY BIPARTITUS (ROKITANSKY). *a*, Vagina, closed; *g*, cervix; *d*, rudimentary cornu; *b*, Fallopian tube; *c*, ovary; *e*, round ligament.

tion was performed for the pains caused by ovulation, belongs to Max Strauch.<sup>42</sup>

Women who present these anomalies have nothing externally which would lead one to suspect it; the form of the body, the voice, and the psychical characteristics are those of a well-made person, and the development of the breasts is normal. Usually they have relations with the other sex, and the result is to deepen the cul-de-sac



the vestibule till it becomes a large canal; at other times it is the *thra* which serves the purposes of copulation.

The diagnosis between a normal and an atrophied uterus is made by the aid of bimanual palpation and rectal touch, the combined with the sound or the finger in the bladder. At the time the abdominal parietes should be strongly depressed above pubes by an assistant. To determine upon the living patient whether the uterus is rudimentary or wholly absent is generally impossible.

Breisky has established a particular class for cases of absent atrophy of the cervix, which often coexists with absence of the upper portion of the vagina. The uterus is atrophied, but differs from a rudimentary organ by the presence of a cavity where menstruation occurs, constituting *hæmatometra*. The cervix is wholly lacking

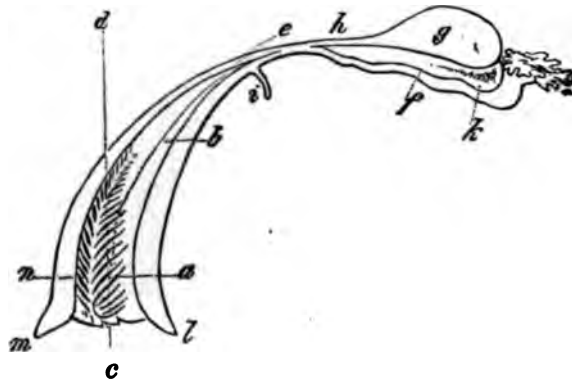

FIG. 155.—DIAGRAM OF AN INFANTILE UTERUS WITH ONLY THE LEFT CORNU (P. MÜLLER). a, fundus; b, fundus; cd, longitudinal axis of the body of the organ; f, tube; g, ovary; h, ovarian ligament; i, ligament; k, parovarium.

represented by a small fold. If there is no effusion of blood into the uterine cavity, the symptoms do not differ from those of a rudimentary uterus; in the contrary case there is *hæmatometra*.

II. *Unicorn Uterus*.—The uterus is developed from only one of the Müllerian ducts, the other being atrophied; starting from the cervix the organ is elongated and strongly curved toward the tube, to which it is directly continuous, and of which it is simply the inferior expansion; its summit sustains the ovary. There is actually only a small part of the fundus of the organ, and its cavity is small relative to that of the cervix; the vagina is very narrow (Fig. 156). On the opposite side there may be no vestige of the other Müllerian canal, in which case the uterus is absolutely unicorn.

An important variety is constituted by the presence of a rudimentary

tary body. This may be formed of a band of compact muscular tissue, or it may be hollow with a small cavity which communicates with the larger cornu and forms a diverticulum from it. The rudimentary



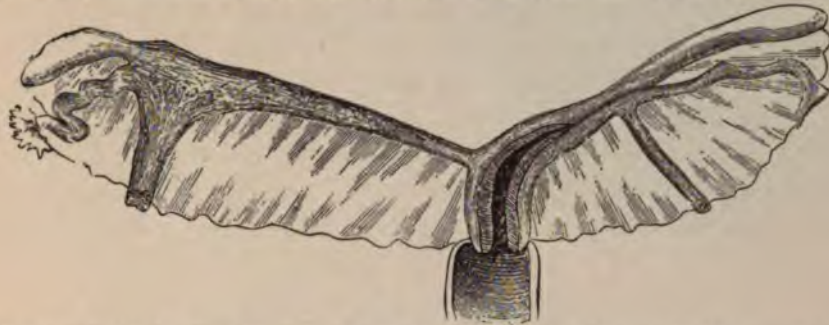

FIG. 156.—UNICORN UTERUS (SCHRÖDER). The left cornu is developed normally and in communication with the uterine cavity; the right cornu presents only an elongated band whose junction with the tube is indicated by the insertion of the hypertrophied round ligament.

cornu is inserted at the level of the internal os (for in such cases the fundus does not exist), and is very long, as if drawn out, and subject to many variations of form.

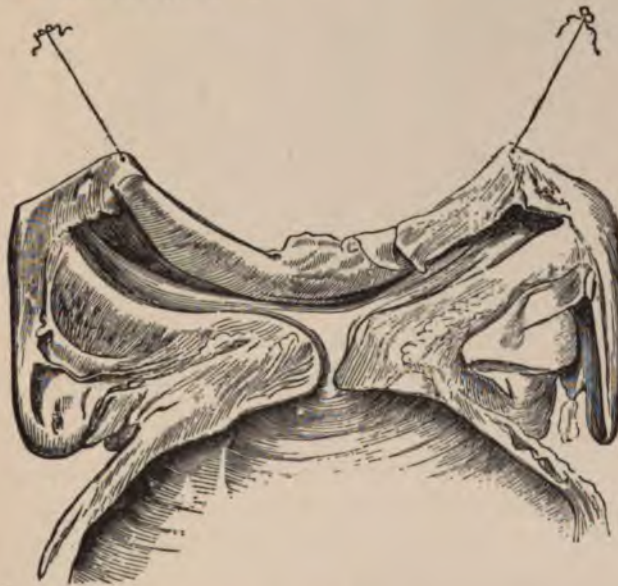

FIG. 157.—DOUBLE BICORN UTERUS (BARNES).

The unicorn uterus is an organ which is mutilated in its origin, but, when it arrives at the adult state, it functionates as a normal uterus; menstruation is regular, and pregnancy is accomplished with.

coalescence is more pronounced, the cervix presents no trace of a septum, but is very large; this is the unicervical bicorn uterus (*uterus bicornis unicollis*). Finally, when the two uterine segments are almost complete, and this bifid condition is manifested only by a depression at the fundus, we have the arched bicorn uterus (*uterus arcuatus*), which is a transition form and the last stage before the normal organ (Figs. 157, 158, 159).

Usually the left cornu is directed forward in such a way that the uterus is twisted round its vertical axis. Frequently there is a bridle



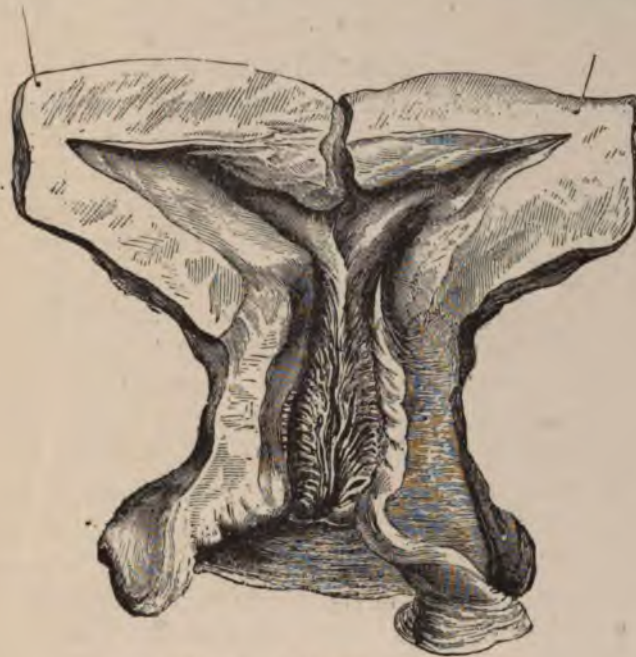

FIG. 159.—ARCULATE BICORN UTERUS (BARNES).

which goes to the anterior face of the rectum from the posterior aspect of the bladder above the notch in the fundus of the uterus; this is the result of a malformation; its importance is very great in pregnancy, for it may be the cause of dystocia.

The two portions of the uterus are seldom equal, and there are many transitions between the unicorn and the bicorn varieties; the less developed side is apt to be the seat of a hæmatometra. The external organs and the breasts present no peculiarities, but the vagina is often double, and on one side there may be hæmatocolpos.

If both sides are developed equally, menstruation may occur in



each segment, and pregnancy then interrupts the menstrual flow on one side.<sup>43</sup>

Pregnancy follows its normal course and the foetus reaches term, the hypertrophy of the non-gravid side keeping pace with that of the other, and membranes have been expelled from it; during labour both cornua contract.<sup>44</sup>

Gontermann has reported a case where the pregnancies occurred alternately in either side.<sup>45</sup> Twin pregnancies have been observed where there was a foetus in each cornu; at other times two children will be developed in the same segment of the uterus. In the arcuate form of the organ, transverse positions are frequent. Malformation of the uterus, like all the others, may be a cause of a vicious attachment of the placenta; rupture of the organ has also been observed.

The vesico-rectal bridle may present an obstacle to the passage of the foetal head. At times it is sufficient to alter the obliquity of the gravid portion and allow the patient to lie on the opposite side; at other times it may be necessary to perform podalic version and extract the foetus. Bands in the vagina should be divided, and, if there is lateral hæmatometra, it should be evacuated. Finally, it is well to notice that often an anomaly of the uterus passes unrecognized through pregnancy and parturition, to be discovered much later; the septum is mistaken by the touch for the wall of the vagina or uterus.

2. *Bilocular Uterus* (*Uterus Bilocularis*, *Septus*, *Bipartitus*). The characteristic feature of this variety consists in the normal external configuration of the organ, while its cavity is separated into two by a median partition. This division may be complete or incomplete inferiorly, forming the uterus subseptus; or the septum may be pierced with openings which leave only a number of bands across the cavity. The vagina may be either single or divided, and in the latter case each of its cavities corresponds to one of the segments of the uterus (Fig. 161). Corazza<sup>46</sup> has reported an exceptional case in which the vagina was divided, and the uterus was not.

What has been said of the bicorn uterus as regards menstruation, pregnancy, and atresia of the segments, with hæmatometra, also applies to the bilocular variety of malformation.

3. *Didelphic Uterus* (*Uterus Duplex*, *Separatus*, *Diductus*). In these cases there are actually two uteri, separated as far as the cervix and including it, and not two bodies more or less divergent as in the case of the bicorn variety. Here each segment presents

appearance of a complete uterus, and may be said to be two unicorn uteri equally developed and apposed without fusion. It was thought that this malformation occurred only in non-viable embryos with deformities of a serious nature affecting other organs, and it has been seen with ectropion of the bladder, atresia of the anus, and persistence of the cloaca. Cases observed in adults are of comparatively recent date; but it is probable that many of the older cases of bicorn uterus ought to be revised and placed in this class.<sup>47</sup> The most conclusive case of the didelphic uterus in the adult is that of Olivier,<sup>48</sup> where at the autopsy of a woman of forty-two years, the mother of six chil-

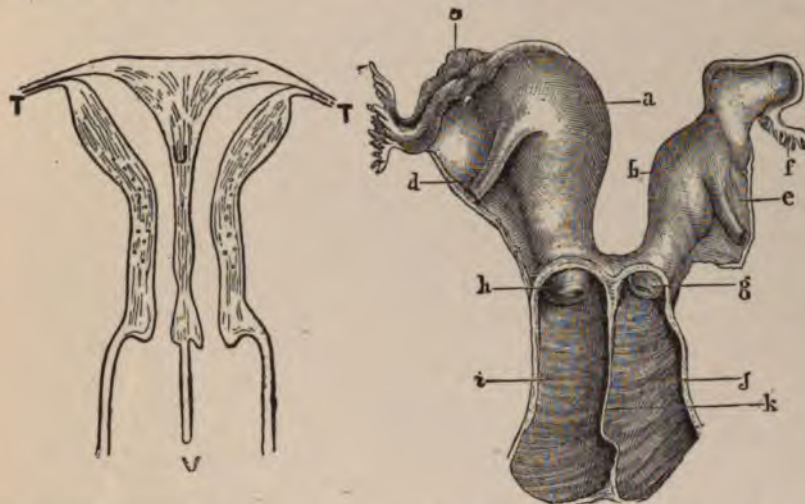

FIG. 160.—BILOCULAR UTERUS AND VAGINAL SEPTUM; VERTICAL SECTION (KUSSMAUL). *U*, Partition which divides the uterus into two halves; *T*, tubes; *V*, vagina divided by the uterine septum prolonged.

FIG. 161.—DIDELPHIC UTERUS AND DIVIDED VAGINA (OLIVIER). *a*, Right segment; *b*, left segment; *c d*, right ovary and round ligament; *f e*, left ovary and round ligament; *g j*, left cervix and vagina; *k*, vaginal septum; *h i*, right cervix and vagina.

dren, this malformation was discovered. Heitzmann<sup>49</sup> reported a case of a young woman of twenty-three years where the vagina was double, with a septum which divided the cervix; and a sound in the two uterine cavities proved that they diverged from their cervical union and became two distinct and movable organs.

The recto-vesical ligament which so often passes above the bicorn uterus has not been described with the didelphic form.

In clinical examinations it is always difficult to decide whether the case is one of complete bicorn or of didelphic uterus; it can be certainly decided only on anatomical examination. The clinical histories of the two forms seem to be the same in each case, as far as we

can judge by the few specimens of the didelphic form which possess.

Atresia of one of the segments may produce lateral hæmorrhage;<sup>50</sup> pregnancy may occur in each side simultaneously.<sup>51</sup>

IV. *Fœtal or Infantile Uterus*.—This anomaly is produced when the uterus is completely developed in its general formation, but remains stationary and preserves the proportions and nearly the dimensions which it had at birth. A subtle distinction has been drawn between the fœtal type which represents the last stage of the embryonic evolution, with the mucous folds extending even into the fundus of the organ, and the infantile type where the organ resembles the uterus



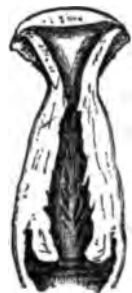

FIG. 162.—INFANTILE UTERUS (SCHROEDER).

of the new-born child with the folds only in the cervix. It is but a refinement of anatomy which deserves mention merely; from all other points of view, the two varieties are identical. The characteristic of both is the unequal development of the cervix and the fundus, producing the fœtal type. The cervix is twice or three the length of the body, and, while its walls are relatively thick, those of the fundus are thin or even membranous. The whole length of the cavity does not exceed 4 cm; the cervical orifice is small, and the cervix is conical or tapiroid (in the shape of the tapir's muzzle). The vagina is usually short and narrow; the external organs may be well developed and the breasts small. There is complete amenorrhœa.

If the uterus is atrophied, the condition may be easily recognized on bimanual palpation with the aid of rectal touch. To distinguish the fœtal from the pubescent uterus, which presents the same reduced dimensions and occasionally the same amenorrhœa, we may be guided theoretically by the size of the cervix. In the uterus of the fœtal type, the cervix is quite firm, especially in its supra-vaginal portion; in the pubescent uterus, on the contrary, the cervix is thin and relaxed. As a matter of fact, however, these distinctions are clinically without practical value, and are also a little illusory.

*Minor Uterine Anomalies*.—It is convenient to describe under this head a number of slight malformations which do not belong in the classes already treated.<sup>52</sup>

*Congenital Obliquity and Latero-Position of the Uterus*.—This condition is due to asymmetry of the organ where one part predominates and causes a distortion of the other, inclining it toward the well-developed side; the result is a relative shortening of the broad liga-



ment. In the cases where this is not very pronounced, a simple latero-version is found, which may be compared to congenital ante-version. When well marked, this anomaly might be confounded with the unicorn uterus if we were not apprised of the possible error.

*Duplicity of the External Os (Uterus Biforis).*—A double os may be found where the uterus itself is single.<sup>53</sup> This anomaly has been the cause of accidents during delivery, but usually the bridle is either torn or pushed aside; serious bleeding has followed its laceration. If the physician is not aware of this deformity, he may easily be perplexed by it; if he recognize it, he will attempt to keep the band on one side and disengage the foetal part which presents, or, if this fails, he will cut it between two ligatures.<sup>54</sup>



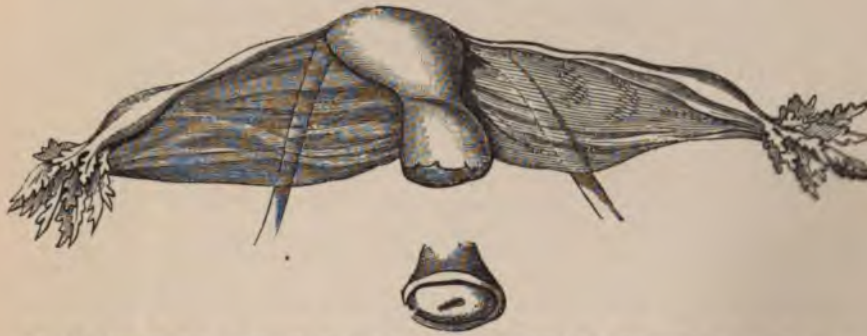

FIG. 163.—CONGENITAL OBLIQUITY OF THE UTERUS; INCOMPLETE DEVELOPMENT OF THE RIGHT SIDE (TIEDEMANN).

*Incomplete Transverse Division of the Cervix.*—P. Müller<sup>55</sup> described for the first time the presence of a transverse fold in the cervix which projected into its cavity. After dilating the part he found a second cervix fitted into the first one. Breisky has also seen this anomaly, but his case is not published. In both these cases, observed in the non-gravid uterus, the band appeared to be the cause of hemorrhages, acting like a fibroma or a polyp, and its excision caused the cessation of the symptoms.

Such bands may be an obstacle to delivery. Bidder<sup>56</sup> has published a very instructive case of this kind. Recently Bodin<sup>57</sup> has again drawn attention to the subject by reporting two persons where the septum was not a cause of dystocia, and two cases Henry's where the bands were situated at the internal os | about 2 cm. above it in the other, in the lower segment of

cavity. Two similar cases are reported by E. Blanc.<sup>55</sup> These bands may disappear with the labor or persist after it.

This anomaly has been compared with the transverse bands which exist normally in the genital canals of certain animals, as I have mentioned in the case of vaginal bridles (p. 475).

#### BIBLIOGRAPHY AND NOTES.

1. In the human fœtus the uterus is bicorn until the third month (Meckel, Müller); but even at this time we can see a space where the developing organ will absorb and efface the horns. At the end of the fourth month the distance between the insertions of the round ligaments is 4 mm., although the fundus itself does not measure more than 2 mm. Tourneux and Legay: *Mém. sur le Dévelop. de l'Utér.* etc. Jour. Anat. et Phys. Norm., etc., 1884.

2. The obstacle to the fusion of the ducts in the marsupials results from special disposition of the ureters which pass between the Müllerian ducts, instead of embracing the genital cord, and thus prevent their fusion.

3. Geigel: *Ueber Variabilität in der Entwickel. Geschlechtsorg.*, etc., 1883.

4. Dohrn: *Zur Kenntniss Müller'schen Gänge*, etc. Sitzungsber. Ges. Naturwissenschaft zu Marburg, 1865. The development of the cervix begins in the thirteenth or sixteenth week, a rounded prominence starting forward to form the anterior lip and from this another progressing backward for the posterior. Tourneux and Legay (loc. cit. [1]) claim, on the contrary, that the external os is not formed by the thickening of the internal wall of the genital canal, but by a budding of the stratified pavement epithelium of the canal which carves out the port vaginalis by a kind of sculpture.

5. Hofmann: Cong. of Germ. Nat. and Phys. Centr. f. Gyn., 1878, No. 21.

6. Tourneux and Legay: Loc. cit. (1).

7. The signification of the words uro-genital canal has undergone certain modifications at the hands of various authors. J. Müller (*Bildungsgeschichte d. Genit.*, Düsseldorf, 1830) thus describes the anterior portion of the cloaca which is detached from the tubular intestine behind and receives by its upper extremity, and very near each other, the ureters, the Wolffian and the Müllerian ducts. Valentin (*Handbuch der Entwickel.-Gesch. der Mensch.*, Berlin, 1835) proposes to replace the word uro-genital sinus by uro-genital canal, which is certainly more correct. Kölliker (*Traité d'Embry.*, French trans., 1882) and his pupils, apply the term to the inferior portion of the canal which is common to the urethra and the utero-vaginal canal in the female. C. Legay (*Dévelop. de l'Utér.*, etc.; Lille Thesis 1884) advances the name of vestibular canal.

8. Dohrn: Loc. cit. (4).

9. The opinion which represents the hymen as the analogue of the veru montanum approaches my conception, for the veru montanum is the non-erectile portion of the matrix tissue, a dependence of the urethral mucous membrane, at the expense of which the organ of the corpus spongiosum is developed. The homology of the hymen and the veru montanum has been supported by H. Meckel: *Zur Morpholog. der Harn- und Geschlechtswerkzeuge der Wirbelth.*, Halle, 1848; and also by Leuckart: *Wagner's Physiologie*, vol. iv., 1853.

10. A circular hymen has been found situated 1 mm. below a double vagina and wholly separate from the vertical septum; in many cases the absence of the lower opening of the vagina is mistaken for atresia of the hymen even when there is an intact hymen apposed to the obstructing membrane, which evidently corresponds to the imperforate terminal portion of the Müllerian canals. The hymen is



essentially different, relating to hypospadias in the male with pseudo-vagina (of Ricco, Steglenger, Giraud, Chambers). The single case of Leopold seems to be one of a woman with no uterus but a normal vagina; the ovaries, which Lox took for testicles, were at the entrance of the vagina. In Mundé's case there was double inguinal hernia, and after reduction, two ovoid bodies were found in the labia majora which Thomas supposed were ovaries, and Mundé, without considering testicles, which made the case one of hermaphroditism. Nothing in the external conformation resembled hypospadias, as should have been the case if the subject were a male and if the bodies in the labia majora were testicles and prolapsed ovaries.

42. Strauch: Zur Castration wegen funct. Ovarien, etc. *Zeitschr. f. Geb. und Gyn.*, Bd. xv., Heft 1, p. 138.

43. Henderson: *Glasgow Med. Journ.*, April, 1883.

44. On the diagnosis of anomalies of the uterus during pregnancy, see Likus: *Beitrag zur Frage über die Anomalien*, etc. *Zeitschr. f. Geb. und Gyn.*, xvi., Heft 2.

45. Gontermann: *Geschichte eines Uterus bicorn.* *Berl. med. Woch.*, 1871.

46. Corazza: *Schmidt's Jahrbuch*, Bd. cxlviii., p. 148.

47. The exact classification still contains uncertainties; thus Heppner's (Schmidt's *Jahrbuch*, Bd. cli.) considered by Schröder as a didelphic uterus, formally rejected by Breisky (*loc. cit.*, p. 268) on the ground that it is a rudimentary bipartite form.

48. A. Olivier (*Compt. Rend. Soc. Biologie*, in *Gaz. Méd. de Paris*, 1872) compares this case to another observed by Bonnet, in a woman of 25 years, cited by Le Fort. Fredenberg (*Zeit. f. Geb. und Gyn.*, Bd. v., p. 384) reports of a didelphic uterus where the right side was closed; Benicke (*Zeit. f. Geb. und Gyn.*, Bd. vi., p. 366), case of labor where the fetus was placed in the left segment of a didelphic uterus.

49. Heitzmann: *Spiegelbilder der gesund. und krank. Vaginalport.*, 1 Abt., 1883.

50. Staude: *Zeit. f. Geb. und Frauenkrankh.*, Bd. i., 1876.

51. Satchana: *Moscow Med. Gazette*, 1878, No. 25; analysis in *Centr. f. Gyn.*, 1879, No. 6.

52. The pubescent uterus has been described under the head of congenital atrophy of the cervix (Book vii., pp. 577, 578). Congenital hypertrophy is treated with precocious menstruation (Book viii., pp. 584 and 585).

53. This is the normal condition in the ant-eater.

54. Mekos: *Centr. f. Gyn.*, 1889, No. 13.

55. P. Müller: *Zeit. f. Gyn.*, Bd. iii., p. 159.

56. E. Bidder: *Aus der Gebäranstalt des k. Erziehungshauses zu St. Petersburg*. *Med. Bericht f. die Jahre 1877-1880*.

57. Budin: *Du Cloisonnement Transversal*, etc. *Prog. Méd.*, April, 1889, Nos. 14 and 16.

58. E. Blanc: *Du Cloisonnement Transversal*, etc. *Arch. de Toccol.*, May, 1889, p. 359.

## CHAPTER XXVI.

### RETENTION ACCIDENTS FROM GENITAL ATRESIA.

HÆMATOMETRA: HÆMATOCOLPOS: HYDROMETRA: PYOMETRA:  
PYOCOLPOS: HÆMATO-SALPINX.

*Etiology and Symptoms.*—I have described in what conditions the genital canal may be closed by atresia situated at different parts of its course from the hymen to the distant portions of a rudimentary uterus. This occlusion may completely obstruct the canal, entirely closing one of the portions which are derived from its division, or may simply shut off a diverticulum which has arisen from defect in the conformation of its parts. However that may be, at the time of puberty, if the ovaries and the mucous membrane of the tubes permit the appearance of the menstrual phenomena, the blood which is voided from the tubes into the uterus may find no way of escape; it therefore accumulates in the closed spaces, which retain it, and distends them in various situations.

Hæmatocolpos occurs in imperforate conditions of the hymen and the lower portion of the vagina, under the form of a tumor which fills the cavity and exerts pressure on the rectum and bulges forward the membrane which limits it at the vulva. The uterus is pushed upward and at first only the cervix is distended, the cavity of the fundus resisting for a long time. Bimanual palpation and rectal touch perceive fluctuation, but the small hard tumor which surmounts the collection, which is the non-dilated portion of the uterus, often causes hesitation in diagnosis (Fig. 164).

When the inferior portion of the vagina is lacking, the collection is limited to the part about the cervix, but here also the uterus is not at first dilated, and if it become so it is only after the lapse of some time. When the pouch is opened and the fluid removed, the finger perceives no demarcation between the vagina and the distended cervix.

That hæmatometra may develop, the cavity of the uterus must alone receive the blood which accumulates; this occurs when the entire vagina is absent or the os is occluded. Then the

uterus becomes transformed into a pouch with fairly thick walls, fundus thinned, where fundus and cervix are continuous. If the atresia is at the internal os, the fundus alone may dilate and the cervix preserve its normal proportions (Fig. 165). In all cases of hæmatometra and in many of hæmatocolpos, the tubes also are dilated, and have hæmato-salpinx. The blood in the tubes does not come from reflux from the uterus, as is proved by the fact that there may be communication between the two collections and that the former may be found by itself.<sup>1</sup> We cannot refuse to admit that the blood in the tubes has come from the mucous membrane of the part, for its discharge coincides with that from the uterus during menstruation. As the walls of the tubes are thinner, they may be widely distended



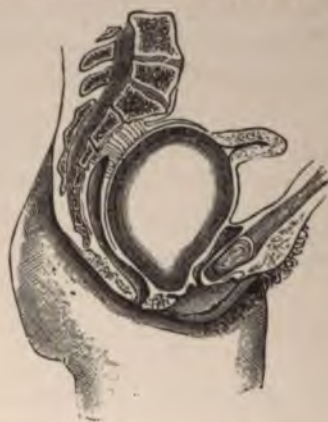

FIG. 164.—HÆMATOCOLPOS FROM ATRESIA OF THE HYMEN (SCHRÖDER).



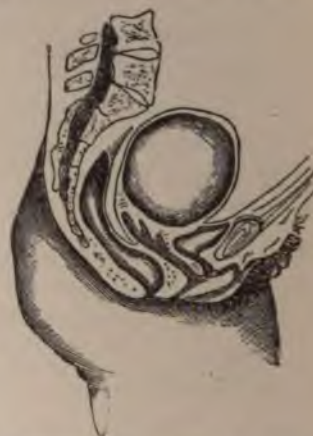

FIG. 165.—HÆMATOMETRA FROM ATRESIA OF THE INTERNAL OS.

when the pressure in the genital canal increases by the occlusion of the lower portion of the vagina, while the thick walls of the uterus resist for a long time.

These irregular and twisted tumors of the tube may acquire an enormous size. Small quantities of blood escape from time to time by the abdominal end, and produce attacks of pelvic peritonitis (perimetro-salpingitis). If the amount of blood in the perineal cavity is large, it may not be absorbed, and then we have pelvic hæmatocele which may coexist with general peritonitis.

The contents of these pouches, formed by the retention of the menses, will generally be thickened blood of a chocolate-color and syrupy consistency like tar, with its red corpuscles very much distorted. After puncture, the pouch may suppurate and transform the

case into one of pyocolpos or pyometra;<sup>2</sup> decomposition of the fluid may produce gases and physometra.

Besides the tumor which appears at puberty and gradually enlarges, we usually find pain at the time of menstruation in the form of colic, which is attributed to the distention and the escape of blood into the peritoneum. The pain becomes more frequent and then constant, causing the exhaustion of the patient.

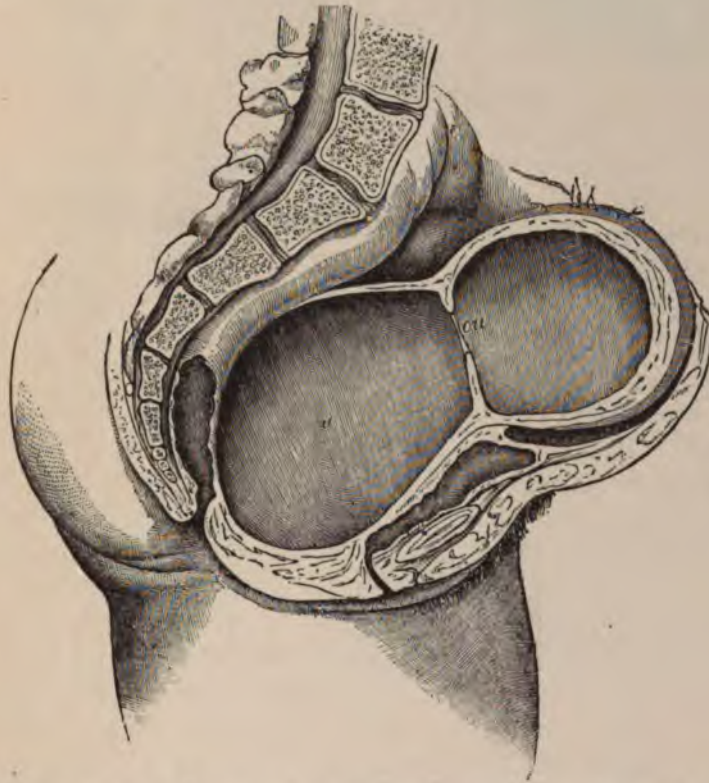

FIG. 166.—HÆMATOCOLPOS AND HÆMATOMETRA FROM ATRESIA OF THE INFERIOR PORTION OF THE VAGINA (BARNES). v, Distended vagina; ou, internal os.

In certain cases, where the flow of blood is probably very slight owing to particular conditions of the ovaries, and of the mucous membrane of the uterus, the accumulation of blood is slow and the principal symptom is the pain.<sup>3</sup> The menses may be supplied by vicarious hemorrhages taking place at different points, and thus preventing the formation of hæmatometra.<sup>4</sup> Finally, the obliteration of the genital canal has at times coincided with a real or apparent amenorrhœa; certain patients suffer only at the menstrual periods,



ture I consider very dangerous, and prefer exploratory incision if necessary in a doubtful case.<sup>5</sup>

*Prognosis.*—Left to themselves, collections of blood from atresia of the genital canal are very serious.<sup>6</sup> Spontaneous evacuation does not produce a cure, but only a temporary relief, followed later by a return of the retention symptoms aggravated by suppuration. The spontaneous perforation is also generally insufficient, and quickly closes after permitting a partial evacuation and also the infection of the sac. When, as seldom happens, the accumulation is voided through an adjacent organ, like the intestine or even the stomach, the

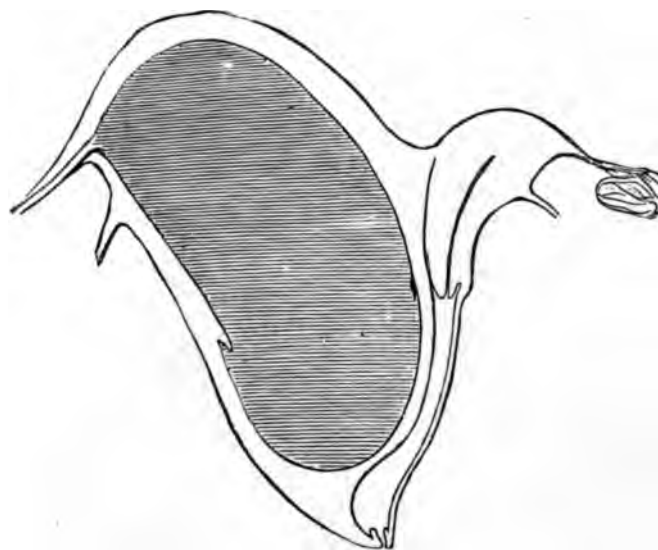

FIG. 167.—LATERAL HÆMATOCOLPOS AND HÆMATOMETRA, WITH DOUBLE UTERUS AND VAGINA, FROM COMPLETE ATRESIA OF ONE OF THE VAGINÆ AND IMPERFORATE SEPTUM IN THE GENITAL CANAL; DIAGRAMMATIC (MARTIN).

result is not the less fatal; renewed menstruation fills the pouch again and the patient succumbs. Death occurs from septicæmia after spontaneous rupture of the sac or from peritonitis after opening into the peritoneum.

In atresia of a single segment of a double canal, the prognosis is not so grave; lateral hæmatocolpos frequently terminates by rupture into the permeable vagina at the intra-cervical septum. But the suppuration of this cavity, which generally occurs, causes a pyocolpos which may be fatal if the opening is not freely enlarged. In partial hæmatometra of a rudimentary segment, the accumulation of blood may cease and the tumor remain stationary.



Before the period of antiseptics, opening a large collection of blood in the genital canal was frequently followed by septicæmia, when the operation was a free incision without sufficient cleansing of the sac afterward, or a simple puncture with the idea of preventing entrance of the air, which was held responsible for all accidents, to avoid the hasty removal of the pressure, which was considered a cause of internal rupture. These accidents are, as a matter of fact, produced by other causes, either primarily by too violent exploration, or, secondarily, from alteration in the wall of the sac as the result of septicæmia. The gravity of the operation has been considered

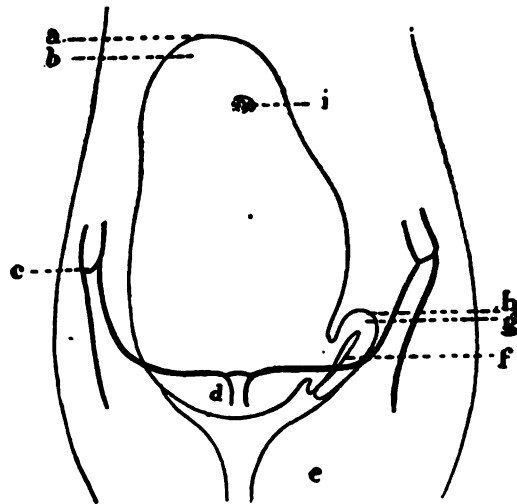

FIG. 168.—LATERAL HÆMATOMETRA IN A SEGMENT OF A DOUBLE UTERUS; DIAGRAMMATIC (STRAUBE).  
b, Insertion of the right tube and round ligament; c, iliac bone; d, symphysis; f, uterus; g, A, insertion of left tube and round ligament; i, umbilicus.

so great that Boyer, Dupuytren, and Cazeaux have advised against it and within recent years interference was strongly opposed.<sup>7</sup> But many successful cases prove that it is not an operation which is necessarily fatal if we proceed boldly and antiseptically; consequently the therapeutic prognosis is completely changed.

*Treatment.*—1. *Total Hæmatocolpos and Partial (Cervical Hæmatometra; Atresia at the Hymen or Behind it.*—Simple puncture not followed in the same session by incision appears to be a prudent operation, but it is really very grave and rash as it exposes to suppuration.<sup>8</sup> We should therefore begin by slowly evacuating the fluid by a very small opening, a simple puncture with the bistoury, letting it escape gently for a half or a whole hour; then the incision should

lection without opening the peritoneum where there was the of immediate rupture. But the penetration of the urine into and its possible infection from cystitis, which the altered blood produce, constitutes an actual danger.

The parasacral or pararectal incision might be utilized in cases.

3. *Total Hæmatometra ; Atresia of the Uterine Cervix.*—The oration may be at the external or at the internal orifice. In the case we begin by dilating the cervix with laminaria tents, and tempt to introduce a sound. If this fails, or if there is atresia external os, we should puncture with a trocar first, and then use the bistoury or the scissors to enlarge the opening. After re-washing with a feeble antiseptic solution with the aid of an uterine catheter, the cavities of the cervix and the fundus should be tamponed with iodoform gauze, and thus an exaggerated degeneration maintained for a few days. Afterward a glass cannula or cross-shaped rubber tube should be left in the uterus for some time. When the uterus returns to its normal dimensions, the method which is the consequence of the first lesion should be treated by curette.

4. *Lateral Hæmatocolpos and Hæmatometra ; Atresia of Part of a Double Canal.*—All these lesions which I have passed in review exist in one half of a double genital canal. No special indication is found; the precepts already formulated apply here also.

In lateral hæmatocolpos, Schröder advises not to excise the septum too freely so that the penis may not pass into the vagina which is occluded, to avoid a pregnancy on that side; such a precaution is to me illusory, for the spermatozoa find their way into the small openings. It appears to me preferable to excise the septum as far as possible and transform the double vagina into a single canal.

There is a great difficulty in the treatment, as in the diagnosis where there is an accumulation in a rudimentary cornu with a pedicle which is often elongated, thus forming a tumor which appears independent of the uterus. It has been advised to reach the collection through the vagina, and Hegar recommends the practice, either by cauterization or by incision of the cul-de-sac and iodoform tamponing carried up to the tumor to provoke adhesions. This seems to me more dangerous than laparotomy followed by the ablation of the cornu and the corresponding tube, which is distended by the blood.<sup>14</sup> If extensive adhesions render the ablation too dangerous, we may suture

cumbed immediately after operation, apparently from internal hemorrhage, from rupture of hæmato-salpinx caused by long manœuvres (two hours) and pressure over the abdomen; the tumor (hæmatometra in left segment of bicorn uterus) was very large and full of solid clots.

17. John Homans: Boston Med. and Surg. Journ., Sept. 8th, 1885.

18. Fuld: Die Salpingotomie wegen Hämatosalpinx, etc. Archiv f. Gyn., Bd. xxxiv., Heft 2. Leopold: Ueber Blutansammlung in verschlos. uterovagin. Kanale, etc. Ibid., Heft 3.

19. Aman: Ein Fall von Atresia hymenal., etc. Münchener med. Woch., 1888, No. 52. Spontaneous disappearance of the hæmato-salpinx after evacuation of the hæmatocolpos and hæmatometra.

20. Sutugin: Wratsch, 1888, No. 24, p. 466, Observ. 24. Chapman: Edinb. Med. Journ., 1884-85, vol. xxx., p. 204. Terrillon: Revue de Chir., 1887, vol. vii., p. 71; and Bull. de Thérapeut., 1887, p. 390. These surgeons, cited by Fuld a little inappropriately for his purpose, have operated on hæmato-salpinx after acquired contractions and not in congenital atresia. Leopold: Archiv f. Gyn., 1889, Bd. xxxiv., Heft 3. Case of prophylactic salpingotomy in a case of bicorn uterus, where there was interstitial hypertrophic salpingitis producing pain. Such dissimilar cases should not be compared.

from some cervical lesion; at the present day, however, the tendency is toward belief in an infectious element (diplococcus) introduced through the urethra. The frequent use of the catheter easily explains the entrance of microbes into the bladder.

Puerperal cystitis may be of slight or of great intensity. Of small importance during pregnancy, if developed after labor it is usually of a severe type and obstinate as regards treatment. Exceptions to this rule, of course, exist.

All practitioners will recall the vesical complications attending retroversion of a gravid uterus, the cystitis sometimes going on to gangrene. With the catheter a few drops only of urine are obtainable; the flow stops, interfered with by sphacelated tissues thrown off through the urethra as gray membranous shreds. Hypogastric pain, chills, fever, and prostration accompany this process.

One of the marked characteristics of cystitis in women is its chronic course and the difficulty with which it yields to treatment.

*Symptoms.*—Cystitis is, as a usual thing, described under two heads—the acute and the chronic form. A careful study of the symptoms and the development of the two conditions show that in reality there is but one disease. Sometimes the onset is sudden, while at other times it may be slow and insidious, the disease becoming established for a shorter or longer period without passing through an acute stage. Be this as it may, we shall for convenience' sake preserve the time-honored classification.

*a. Acute cystitis* is ushered in by pains which are most pronounced during micturition. In the intervals, the patient is conscious of a heaviness and sense of fulness, which, ill defined at first, soon becomes marked and urgent in character. If an effort be made to retain the urine, the perineum and anus become the seat of violent shooting pains; after a while the urine escapes, a spasmodic contraction seizing all the muscles which participate in the effort.

Painful rectal tenesmus is superadded to this vesical tenesmus, while a burning, lancinating pain, compared by some patients to the touch of a red-hot iron, is felt in the urethra. The intensity of the symptoms gradually subsides, but malaise and lassitude continue. At the end of an hour, or much less in severe cases, another severe attack of pain comes on. The intervals between these attacks are sometimes so short that the pain seems continuous.

Palpation, rectal and vaginal touch, are exceedingly painful; they reveal a slight distention of the bladder.

The quantity of urine is diminished. If allowed to stand, a great cloudiness may be observed at the bottom of the vessel. When cystitis is very acute and intense, the urine becomes of a dark red color and is found to contain pus, mucus, blood, and crystals of uric acid.

The endoscope may aid us in acquiring a knowledge of the internal lesions found in cystitis. The mucous membrane is congested and in places mottled by petechial spots. The local condition is often accompanied by serious general phenomena, such as nervous excitement, insomnia, and anorexia, and, if the patient neglect rational treatment, emaciation and loss of strength. The older writers lay great stress upon fever as being constantly concomitant to cystitis. Guyon, on the other hand, asserts that uncomplicated cystitis, however intense it may be, never gives rise to elevation of temperature.

Complete or partial retention is of frequent occurrence. In the former case distention of the bladder causes paroxysmal pain; in the latter the diagnosis is often overlooked, because the patients urinate frequently, without, however, emptying the bladder.

Incontinence of urine is never met with in acute cystitis.

The course and duration of the attack are variable. Sometimes the symptoms described subside at the end of a few days; sometimes they continue for weeks, with exacerbations and remissions. Generally speaking, it may be said that the course and the method of termination of the disease are different in each variety of cystitis.

*b. Chronic cystitis* is merely a cystitis which is of protracted duration, and which does not yield readily to treatment. The symptoms are the same as those described above, but somewhat modified. The pain is less severe, more pronounced at the beginning of micturition, and preceded by a sense of heaviness just above the pubis. It is usually of short duration, but in cases of long standing may last for a while after micturition. A temporary suspension of treatment will cause an attack of acute cystitis to engraft itself, as it were, upon the chronic form. Micturition becomes increasingly frequent, but is often attended with some difficulty; large flakes of mucus float in the urine, obstructing the flow.

If the catheter be introduced (which should be done with the utmost precautions), it will be seen that the urine when first passed is clear, and gradually becomes more and more cloudy and thickened, until it has the aspect and consistency of pus. If the affection have been of long standing, blood, pus, and crystals of uric acid are found in addition to the mucus.



A microscopic examination demonstrates the presence of leucocytes in varying numbers, and epithelial cells. If the urine be allowed to stand, a yellowish-gray deposit will soon form at the bottom, but the supernatant fluid does not become quite limpid; the slight cloudiness is probably due to an admixture of mucus, or to some renal complication. The urine undergoes an alkaline fermentation, due to the action of bacteria.

These local phenomena may sooner or later react upon the general condition. The patient is easily tired, then loses her appetite; emaciation and cachexia follow. Repeated inflammatory attacks greatly aggravate the condition; fever, chills, and diarrhœa supervene, profuse sweating, and finally death. As a usual thing, however, cystitis alone rarely leads to a fatal result, which is generally due to infectious pyelo-nephritis.

The diagnosis of chronic cystitis is not difficult; it will be recognized by the frequent micturition with accompanying pain, by the alkaline reaction of the urine, and the presence of muco-pus. In simple cystalgia, we find frequent micturition and pain, but the urine is clear, there being no pus, blood, nor excess of mucus.

Pyelo-nephritis may be mistaken for cystitis; to clear the diagnosis, the bladder should be carefully washed out, a catheter introduced, and the urine be allowed to pass through it drop by drop. In cystitis the fluid will be clear, in pyelitis or pyelo-nephritis it will, on the contrary, have already become altered in quality.

The establishment of a diagnosis is not sufficient; the cause and the variety of the cystitis must be known. The gynæcologist must bear in mind the various chronic inflammations of the bladder.

*Gonorrhœal cystitis* due to a transmission of the virus through the urethra may follow the careless use of the catheter, but is more often the sequela of a gonorrhœal urethritis; it rarely appears in the early stage of infection, and usually reaches its maximum of intensity only after a certain length of time, several weeks, even. The three chief symptoms—frequent micturition, pain, and change in quality of the urine—are present in an aggravated form. In acute attacks the pain is agonizing and the necessity for evacuation urgent, while hæmaturia is almost a constant symptom; the blood is rarely profuse, however. Gonorrhœal cystitis does not often assume this severe type, the symptoms are usually milder and often limited to tenesmus. The urine contains fragments of muco-pus, due to concomitant urethritis; the microscope will reveal the presence of the gonococcus.

of the disease will be more rapid, especially should there be suppurative fistulæ, or any of the accidents attending pyelo-nephritis.

The course of cystitis accompanying the growth of tumors depends altogether upon the condition of the walls of the bladder. In cases of benign tumors, it may be extremely slow. If the ureter and pelvis of the kidney are involved, rapidly developed symptoms of uræmia will follow. As the disease advances, the patient becomes cachectic in proportion as the tumor develops a malignant character, and as hæmaturia becomes more abundant.

The course of calculous cystitis depends upon the growth of the calculus, the mode of life and diet of the patient, but, even outside of these special conditions, the vesical lesion and the partial retention of urine will finally determine renal complications and general intoxication.

The prognosis of cystitis is doubtful as regards perfect cure; more so in some of its varieties than in others, but it always demands careful treatment.

The results to be aimed at in treatment are the following:

1. Removal or amelioration of the cause when it can be found.
2. Relief of pain.
3. Improvement of the general condition.

To meet these indications, various means may be resorted to.

If cystitis is caused by metritis, uterine displacement, or peri-uterine inflammation, treat the cause.

If the inflammation is a symptom of gonorrhœal infection, give diuretics: oil of birch, borage, triticum. Wash out the bladder frequently with antiseptic solutions, as a four-per-cent solution of boric acid, or nitrate of silver 1:500. In obstinate cases the instillation of from twenty to thirty drops of a solution of nitrate of silver, 1:50, will be useful. Suppositories of belladonna or other antispasmodics will ease the pain. In the tubercular form, a free evacuation of the urine and rest to the bladder are to be aimed at. To accomplish these results, dilatation of the urethra or vaginal cystotomy may be resorted to.

Forcible dilatation of the urethra is done by the fingers or by instruments, such as Hegar's bougies, or branched dilators. Great care is to be exercised, whatever the method chosen, and it is a good plan to precede the operation with the insertion of a catheter, leaving it in place for two or three days, and giving antiseptic injections.

Dilatation of the urethra often fails and frequently causes rup-

ture, lacerations, and hemorrhage. At the present day, colpocystotomy is generally preferred, and is done in the following manner:

The patient being anæsthetized and placed in the dorsal position, the posterior commissure of the vulva is drawn down and the vesico-vaginal septum is made to bulge forward by means of a grooved catheter introduced through the urethra. The assistant holds this catheter in the median line, so as to avoid wounding the ureter, and the surgeon makes an incision into the vaginal wall about one centimetre behind the neck of the bladder, guiding himself by the index finger of the left hand, which is placed upon the catheter.

To prevent union of the lips of the wound, the vesical and vaginal mucous membrane may be sutured together.

Cystotomy is a useful operation, especially in cases where pain is a prominent symptom.

Quite lately M. Bazy has endeavored to cure obstinate cases of cystitis, complicated by the formation of pseudo-membranes and abundant secretions, by the two popular operations of modern gynecology, curetting and swabbing out of the cavity. He uses a lithotrite with fenestrated jaws, which he opens so as to leave a space about one centimetre between the jaws, and inserts it into the base of the bladder, carrying it upon the lateral walls, and by oscillatory motions endeavoring to scrape the posterior wall. He claims to have obtained most excellent results from this procedure. Where there is much mucus present, Bazy prefers swabbing out the cavity, and uses an instrument of his own devising, which consists of a catheter with a slight curvature, at the vesical end of which are two large openings from which protrude the meshes of a cloth mop.

2. TUBERCULOSIS OF THE BLADDER.—*Etiology.*—This affection may be the primary manifestation of infection by the bacillus, or it may simply be an additional symptom to the chief phenomena of the disease. It is met with at all ages, and in men more frequently than in women.

*Pathology.*—Inflammations of the bladder, calculi, and gonorrhoeal urethritis create a soil favorable to the development of the bacillus, but it is difficult to estimate the exact moment when simple cystitis becomes tubercular. Authorities differ as to the manner in which the organism reaches the bladder. Some (Verneuil, Verchère) believe the genital organs or the urethra to be the source; others claim that the bacillus circulating in the blood reaches the glomeruli of the kidneys and finally the urinary tract. It may remain quiescent for a

long time, and be started into activity by the inflammation of some organ, which speedily becomes the seat of tuberculosis.

*Pathological Anatomy.*—The bladder is usually small, shrivelled behind the pubis, about the size of an egg, and contains a few gram of urine. The muscle and connective-tissue fibres of the vesical wall are hypertrophied; sometimes sclerosis causes atrophy of the muscular fibres, in which case the bladder loses its flexibility, elasticity and power of expansion.

By the side of the lesions found in Lientaud's triangle, which are in the form of grayish granulations, isolated or in groups, are found some which have undergone caseous degeneration or ulceration. They may be in the neck, the trigone, or at the openings of the ureters, and are sometimes small, superficial, and surrounded or covered by little grayish granulations, sometimes so deep as to expose the muscular layer. In some cases the lesions are so extensive as to involve the ureters, the pelves, the calyces, and even the substance of the kidneys themselves. The kidney is then enlarged, indented, and contains cavities in the substance of the pyramids.

The peri-vesical cellular tissue may become the seat of tubercles; small cavities are found filled with pus which gradually extend to neighboring organs.

The symptoms are very characteristic. One of the earliest to appear is frequency in micturition, which may go so far as to prevent all sleep or rest; every change in position causes the desire to pass urine, which is due to the contact of the fluid with the diseased mucosa of the neck of the bladder. The bladder becomes irritable, and will tolerate but a small quantity of urine at a time, whence the necessity for frequent evacuation; at the same time a violent spasm of the neck of the bladder greatly impedes the emission of urine. Pain may persist after micturition, so as to become continuous, the patient complaining of a sensation of disturbance accompanied by burning. Pressure on the hypogastrium, walking, and driving aggravate the discomfort.

At the end of an evacuation of urine the pain is excessive, and a few drops of blood are passed; sometimes the urine is turgid with blood throughout, and there may even be formation of clots, which, of course, might lead to a retention of urine. Contrary to what has been noticed in the case of cystitis due to calculi, the hæmaturia does not disappear as a result of rest, and may last days or weeks with intermissions.

When the tubercular disease of the bladder is established, hæmaturia is less frequent, but the urine becomes clouded with pus, which may appear at any time during micturition. It increases in amount with the progress of the lesions. Polyuria may set in, due to reflex irritation or to degeneration of the kidney, the latter occurring toward the end of the disease.

The physical signs to which vesical tuberculosis gives rise are the following:

Palpation or light pressure of the hypogastrium causes sharp pain.

In some patients pain is produced only when the hand is removed very suddenly after light pressure on the abdominal wall.

Terrillon considers polypoid excrescences about the urethral orifice to be characteristic of vesical tuberculosis.

Vaginal examination will give information as to the condition of the vesical wall, its thickness, induration, and sensitiveness. Examination of the urine shows the presence of red corpuscles, leucocytes, cells whose origin is the mucosa of the bladder, ureters, and pelves, and sometimes the bacillus.

The course of tuberculosis of the bladder is irregular. When it is a primary manifestation, the general health often remains good for an extended period, but a time comes when micturition becomes more and more frequent, painful, and accompanied by hæmaturia. When cystitis complicates the original disease, the general condition rapidly deteriorates. In the cases where tuberculosis of any important organ become complicated by secondary tuberculosis of the bladder, the lesions of the latter organ develop with great rapidity.

The duration of the disease may be approximately estimated at from one to two years, but cases have been known in which it lasted from five to ten years without affecting the general health.

Prognosis, then, is bad for secondary tuberculosis of the bladder, and relatively better for the primary affection.

*Diagnosis* would be easy were the bacillus always to be found in the urine; as it is, we are obliged to depend upon the symptoms to distinguish tuberculosis of the bladder from the other varieties of inflammation. The differential diagnosis from gonorrhœal cystitis is often difficult. The absence of pain in the intervals of micturition will serve to distinguish it.

In cystitis from calculi, the patients suffer pain and lose blood only after fatiguing efforts, or jolting, as from riding.



In the case of neoplasms of the bladder, the discharge of blood is not attended by pain; it is only toward the end of the disease that the patient suffers.

*Treatment* should be both medical and surgical. Cod-liver oil and creasote may be administered, pain is to be met by subcutaneous injections of morphine and by antispasmodics, hæmaturia by injections of tannin and by ice. If these means fail, the urethra and neck of the bladder may be dilated, and, if necessary, an incision can be made.

3. VESICAL CALCULI.—*Etiology*.—It is estimated that calculi are met with in the female five times to every hundred times in the male. The greater size of the female urethra partially explains this disproportion, the evacuation of the calculi being relatively easy. Besides these purely anatomical considerations, it is not unlikely that woman's mode of life and more moderate habits have an influence upon the predilection of calculi for the male sex.

They may be found at any age. According to Guyon's experience, up to fifty years of age the proportion is ten per cent; from fifty to seventy years, seventy per cent; above seventy years, twenty per cent.

The local causes are the retention of urine which finally brings about cystitis, and foreign bodies forming the nuclei of solid concretions.

*Pathological Anatomy*.—Calculi generally occur singly, but it is not unusual to see two, three, or more, in which case each one is of a smaller size than the single calculus. The latter sometimes reach a large size. Some claim to have seen them as large as a turkey's or ostrich's egg. In Dolbeau's work upon the size and form of calculi he mentions a case, which must be considered unique, of a stone weighing six pounds.

The shape is variable—ovoid, rounded, spherical, or polyhedral; the last-named variety occurs chiefly when there are several calculi present.

The surface is smooth or granulated; sometimes there are nipple-like or even pointed projections.

The concretions formed by oxalate of calcium are rounded and nodular; those of uric acid and the urate of ammonium are ovoid and slightly flattened, with a smooth or sometimes a granulated surface; the phosphatic stones are more irregular in shape.

The color of calculi is also influenced by their chemical composition.

tion: Phosphatic concretions are a grayish-white; oxalate of calcium, slate-colored; and uric-acid, yellow.

The consistence is likewise variable, and calculi may be found so soft as to be almost fluid, or as hard as marble. Soft stones (triple phosphate of ammonium and magnesium, and the urate of ammonium) are reduced to powder by desiccation. In hard calculi, the oxalate of calcium predominates.

*Interior Structure of Calculi.*—These concretions are always formed of a central nucleus and surrounding cortex. The former may consist of mucus, blood, fibrin, débris of normal or pathological tissues, and contains all the precipitated elements of the urine—uric acid, oxalates, and phosphates. A calculus cut across will often show a central cavity bounded by a black line, and within this cavity a small, solid nucleus, or one which becomes pulverized at a touch. The cortex varies greatly, being at times a mass of granulations, crystals agglutinated by a soft organic substance (granulated calculi) or formed of distinct lamellæ between which are openings and cavities that greatly diminish the consistence of the concretion (lamellated calculi).

*Method of Formation.*—According to Scherer, the primary cause of a precipitation of the salts consists in the two varieties of fermentation of the urine: the one decomposing the urates and setting free uric acid; the other decomposing urea into the unstable compound, carbonate of ammonium. W. Ord holds that under the influence of various colloid substances (mucus, coloring matters) or of albumin, sugar, blood, and pus, the substances held in solution are agglomerated and form calculi. However that may be, the calculus once formed grows in the following manner: The various solid substances dissolved in the urine are precipitated in the form of grains or of tiny scales around the nucleus, which may be a blood clot, a foreign body, etc. Some calculi grow much more rapidly than others; the phosphatic variety, for instance, may in a few months attain to a large size, while oxalic and uric acid calculi, especially if compact, may take months and years to reach even a medium size.

*Lesions of the Urinary Tract Accompanying Calculi.*—The shape of the bladder is often atypical; it may possess prolongations and diverticula which favor the growth of calculi. Hypertrophy of the walls has also been noticed. The internal surface of the bladder is usually altered in color, and has scattered vegetations and vascular arborizations; in rare cases the walls are perforated and the calculus

is found beneath the serous covering of the bladder. Solid concretions are usually situated upon the base of the bladder. Other lesions, such as the encysting of multiple calculi in circumscribed compartments formed by the muscular columns of the vesical wall, are found almost exclusively in males suffering from urinary disorders of long standing (hypertrophy of the prostate, stricture).

*Symptoms.*—These are pain, disorders of micturition, hæmaturia, sudden interruption of the flow.

Pain rarely appears spontaneously, but usually as the consequence of jumping, walking, or a long carriage drive. Micturition becomes a cause of suffering as follows: So long as the bladder contains fluid the stone is separated by it from the vesical walls, and its presence is scarcely appreciated. When the bladder is empty, however, the walls are approximated and push the calculus down upon the neck, which being exquisitely sensitive, causes reflex and painful contractions. The sensitiveness extends, until finally, instead of a mere feeling of discomfort at the perineum and end of the urethra, there is actual pain in the groin and in the lumbar region. Guyon has known a case in which the pain extended to the legs, soles of the feet, and great toe, simulating neuralgia and gout.

Micturitions are frequent; the stone may fall into the neck and cause a sudden cessation of the flow. This sign has been considered pathognomonic of calculus, but cannot be depended upon as a symptom, being very infrequent. The calculus may also penetrate into the urethra and prevent evacuation of the bladder, causing retention of urine, which disappears when the stone is displaced. Hæmaturia is a valuable symptom. As a result of a walk or a carriage drive, the patient passes a certain amount of blood intimately mixed with the urine, and this constantly occurs upon repetition of the cause.

The urine does not undergo profound alteration until the calculus has been in existence long enough to provoke cystitis. The character of the changes has already been described.

*The physical signs* are of great value. By vaginal touch, the calculus may often be felt if it have attained an appreciable size. Combined with palpation of the hypogastrium, it is of real service. Intra-vesical exploration is the best of all resources. A curved probe or a sound may be used, and, once inserted into the bladder, may be pushed back to the posterior wall, and, with its tip leaning to one side, drawn toward the neck again, by gliding it upon the internal surface of the bladder. The manœuvre is repeated upon the opposite side.

After that, the tip of the instrument is carried downward to explore the base of the bladder.

When the instrument comes in contact with a calculus, a rubbing, grating sensation is transmitted to the hand, and a clinking sound may be distinctly heard.

The course of the disease depends upon the condition of the bladder and the whole urinary tract. A calculus may remain *in situ* for a long time without causing any grave symptoms, and may finally be spontaneously expelled.

*Prognosis and Treatment.*—The prognosis is far better than in the male, and the treatment correspondingly easier. The shortness of the urethra and the possibility of reaching the bladder through the vagina permit of special interference.

But vesico-vaginal incision and lithotripsy are not the only resources at hand. Dilatation and incision of the urethra are also practicable.

Dilatation may be carried to quite an extent. Paul Hybord proved that the urethra could be dilated to the diameter of four-tenths of an inch without injury; but Simon and Spiegelberg have shown that a diameter of an inch may be reached. [Dilatation may usually be safely carried to a diameter of seven-eighths of an inch. If more space is necessary vesico-vaginal incision should be preferred.]

The process may be gradual or rapid.

Gradual dilatation is accomplished by means of some substance which will swell under the influence of heat and moisture, as a laminaria tent, for instance, which can easily be rendered aseptic. The process is both painful and troublesome.

Rapid dilatation is done in one of two ways:

Simon introduces into the urethra a series of hard-rubber dilators. Reliquet opens the meatus by means of three small incisions, carries into the bladder a three-branched dilator, or else the dilator of Dolbeau [or any moderately curved uterine dilator, as Palmer's], which he gradually opens out. As soon as dilatation is complete, he introduces his finger, and with it guides the forceps which seize and withdraw the calculus.

Lithotripsy upon the female is called an easy operation. The fact is beyond dispute, says M. Guyon. But if the introduction of the instrument is easy, the same cannot be said of the crushing of the stone.

The female bladder is large and flaccid, and the instrument gropes



nence of urine, which is temporary in some cases, permanent in others. In young girls under fifteen years of age, dilatation is contra-indicated by the approximation of the ischio-pubic rami. Urethral incision may cause lesions of the vagina and incontinence of urine. Vesico-vaginal incision should be done only in women in whom the hymen has been destroyed. Hypogastric incision gives a wide field for the necessary manœuvres, but is difficult of execution. Rapid lithotrity is the operation to be depended upon in the majority of cases. The only contra-indication is the resistance which may be offered by the stone and prevent its crushing.

4. FOREIGN BODIES.—These are introduced into the bladder in several ways. The careless use of a catheter may result in its breaking and leaving fragments of glass within the organ, or, if of silver, in leaving one of its disjointed segments. Women sometimes, from insanity or venereal excitement, introduce needles, pencils, pins, keys, fruit-seeds, etc.

The symptoms caused by foreign bodies in the urethra are the following: There is usually sharp abdominal pain, especially at the end of micturition. Sometimes, however, the foreign body is well tolerated, and the patients do not complain of its presence for several days, and then only occasionally feel pain during the passage of the last drops of urine. At the end of a certain time, the foreign bodies become incrustated with phosphate of magnesia; and the walls of the bladder often become the seat of an inflammation, which may go on to ulceration and perforation, as the result of the irritation set up by the rarely aseptic substances. Vaginal touch, hypogastric palpation, and the use of the sound will determine the position and relations of the foreign body. Occasionally it is spontaneously expelled, but more often it causes retention of urine, hemorrhages of some severity, and even perforation of the vesico-vaginal wall. Given a certain size of the foreign body, the lesions may extend as far as the recto-vaginal wall.

*Diagnosis* is definitely established only when the substance has been found. It is well to begin with vaginal touch, which will sometimes suffice to reveal the presence and situation of the foreign body, but this should be followed by an examination of the canal, for which purpose Skene's endoscope will be of use. [An efficient vesical examination of the urethral canal and bladder can be made by the aid of a test tube large enough to admit the smallest post-nasal mirror, illumination being secured by light reflected from the concave head-mirror.]



*Treatment* consists of dilatation of the urethra to facilitate spontaneous expulsion of the foreign body. When the latter is an aspirator may be used; if friable, it may be crushed; if hard persistent, an attempt should be made to remove it in sections.

Foreign bodies placed transversely in the bladder, and which be seized only in the centre, are of difficult extraction. Various ingenious instruments have been devised to change its position which has once been grasped; it is well always to guide such instrument by means of a finger in the vagina. In some cases, a pointed and curved at the end will be all that is necessary for extraction, and dilatation of the urethra.

5. TUMORS OF THE BLADDER.—Neoplasms of the bladder are comparatively rare occurrence, met with in man chiefly between ages of fifty and seventy years, in woman before the age of forty and in young children in the first years of life. Their frequency five times greater in man than in woman.

*Pathological Anatomy.*—Tumors of the bladder may be divided into two distinct classes: benign and malignant.

Pousson includes in the first class—

1. Papilloma, whether smooth or villous; 2, myxoma; 3, fibroma; 4, myoma.

In the second—

1. Epithelioma; 2, carcinoma (encephaloid, scirrhus, colloid); 3, sarcoma.

Cysts, enchondromata, etc., have been described, but are mere curiosities. Papillary, fibrous, myomatous, epithelioid, and encephaloid tumors are the only ones of interest.

The usual position of these tumors is the base of the bladder; the posterior wall is next in frequency; then the neck; and finally the anterior and lateral walls.

The pelvic and lumbar lymphatic ganglia are unaffected, because of the absence of lymphatics in the vesical wall. The tumors, therefore, do not extend, and the general health may remain in good condition for a long time. Usually the bladder contracts in size as those parts of the wall not invaded by the tumor become hypertrophied. If there be cystitis, it is not uncommon to find phosphatic concretions. The kidney shows the lesions of interstitial and pyelonephritis.

The most important symptom is hæmaturia, which is absent only in very exceptional cases. It comes apparently without cause.

and of its nature. The character of the hæmaturia is the chief factor to be depended upon in reaching a decision. Touch and palpation show the seat of the tumor, the condition of the vesical wall and of neighboring parts.

*Treatment.*—In most cases the intervention of surgery can save the patient's life enduring. At an advanced age, however, the risk of mortality from operation is increased. Operations are difficult and of questionable value when the vesical walls are the seat of extensive infiltration, when neighboring organs are affected, and when there are kidney lesions.

It will be readily granted that a pediculated tumor of the bladder does not require the same methods of treatment as a mass which projects to the surface of the organ by a wide base. Friable tumors require different manoeuvres for their removal than neoplasms composed of firm tissue. In most cases, the operation may be performed through the natural openings.

If a pediculated tumor projects through the urethra, it may be drawn out with the forceps, and the pedicle seized by a wire écarteur or a serre-nœud; it may then be cut with a bistoury or a pair of scissors. To prevent hemorrhage, the pedicle may be ligated. If the neoplasm be within the bladder, the urethra is first to be dilated, and then digital exploration resorted to. If the tumor be sessile and friable, the curette may be used, introduced carefully on the index finger in order to avoid contact with the healthy tissues. During the process, the cavity of the bladder should be washed out several times with a boric-acid solution, to rid it of clots and débris of the tumor. In case of a solid tumor, a thread of gauze is thrown around the pedicle, and the effort made to draw it out. If this be impossible, several resources remain. Urethro-vaginal incision is one of them, laying open the whole urethral canal and a part of the anterior vaginal wall. Simon advises a T-shaped incision: the vertical portion following the median line of the vesico-vaginal wall, stopping a little distance from the cervix, the transverse portion passing across the anterior end of the first incision, and extending about an inch and three-quarters on either side. This would be of difficult application in cases where the whole internal surface of the bladder is covered by pediculated or sessile tumors. With this class of lesions, hypogastric incision is to be considered. The results of the operation are relatively good. Pousson estimates the mortality at 5.55% in women.

cretory canal: Anterior and posterior displacements of the uterus; pregnancy; compression by the fœtal head.—*b*. Within the substance of the walls: Tumors of the urethra; tumors of the bladder projecting into the urethra; constrictions; atresia; spasm of the neck of the bladder.

*Treatment* should be adapted to the cause. If retention has already lasted several hours, and is causing pain, the bladder should be emptied at once. When it is the result of cerebral or spinal disease, the catheter is the chief resource. In a patient suffering from cystitis, the catheter is not to be introduced until the patient is put into a bath. If the use of the catheter be impossible, hypogastric puncture of the bladder should be resorted to. An aspirator (Potain's or Dieulafoy's) should be used, rendered thoroughly aseptic, and entered in the median line about a finger's breadth above the pubis.

*Incontinence of Urine.*—This means simply the involuntary and unconscious passing of urine, but is a symptom which in some cases constitutes in itself a veritable disease. Generally speaking, it occurs in one of three forms:

1. The bladder is full, but the urine flows continuously, drop by drop. This is incontinence from overflow. Any obstacle to the free egress of the urine may cause this variety (uterine prolapse, retrodisplacement, tumors of the urethra, etc.).

Urine is continually dropping from the ureters into the bladder, which distends as much as it can, and then causes the desire for evacuation. If the patient is unable to respond, the distention soon reaches its limits, and the urine presses upon the sphincter, which, after some resistance, is obliged to yield. The neck opens slightly, and allows the overflow to escape drop by drop. The escape of urine becomes involuntary and unconscious, occurring by day as well as by night.

2. The bladder is empty, and the urine passes out almost immediately after its entrance; this is true incontinence from deficiency of the sphincter. This is a rare variety. The bladder is completely empty, the neck is unable to entirely close, and an opening is left through which there is a constant dribbling.

The causes of this condition are many: (1) Fragments of calculi, polypi, cancer of the bladder drop into the neck and keep it mechanically distended. (2) Ulceration of tubercular or cancerous origin may destroy a part or the whole of the sphincter, and thus allow the continuous flow of urine.



The mere presence of a dark red coloration of the urine is not decisive. Other signs are more important. Urine containing blood rapidly decomposed, and becomes alkaline. If allowed to stand, a deposit forms which resembles a clot; boiling gives the same result. Microscopic examination will show red corpuscles suspended in the fluid or contained within the clots.

Hæmoglobinuria is more difficult of detection. The spectroscope will show dark bands in the yellow-green portion of the spectrum. Moreover, all the rays starting from the blue and indigo are obscured.

2 and 3. What is the source of the blood, and the cause of the hæmorrhage?

Urine may contain menstrual or lochial blood. To clear the diagnosis, the genitals should be carefully washed, and the urine then withdrawn with a catheter.

Generally speaking, it may be said that if the blood makes its appearance during the first part of micturition, or flows continuously, the hæmorrhage is from the urethra; the blood is unmixed with urine, and its appearance is not preceded by a desire for evacuation or efforts at urination. This may also occur when a large amount of blood is in the bladder, and is therefore not an absolutely diagnostic sign. If by the action of some obstacle to a free emission of urine (tumor or constriction) the blood from the urethra flows backward into the bladder, its origin may be suspected but not positively affirmed.

When blood is discharged at the end of micturition, it is usually caused by cystitis. We have already spoken of the character of the urine in inflammatory affections of the bladder; the blood is generally mixed with pus. Gonorrhœal, tubercular, and calculous cystitis are the varieties which usually give rise to hæmorrhage, which is more abundant in the first than in the others. The discharge of blood from neoplasms and calculi may be so large as to be of serious moment.

*Treatment* should be based upon the diagnosis, it being self-evident that the hæmorrhage from neoplasms requires different treatment from that due to calculi, etc. Patients suffering from calculi should be ordered absolute quiet and the recumbent position in case of hæmorrhage. Heat is not to be applied in the case of hæmorrhage from tuberculosis or neoplasms. Tonics and anodynes should be administered (quinine, iron, chloral, opium, and morphine). Tannin

in doses of from three to nine grains is sometimes of great use. I cups may be applied to the lumbar region, the sides, or the hypogastrium. The rectum should be free, to prevent or remove pelvic congestion.

Clots may form in the bladder and cause retention of urine, which case intra-vesical injections of some antiseptic solution (for per-cent boric acid) or some astringent (two per cent of tannin) may be used, but with the utmost care. If the clots do not escape spontaneously, the effort must be made to break them up with a sound; failing in this, aspiration may be tried, and finally hypogastric or better yet, vaginal incision.

*Pyuria.*—The urine, examined shortly after its evacuation, is cloudy in appearance, and separates into two distinct layers. The deposit at the bottom of the receptacle is greenish-white, sometimes yellowish or turgid with blood. The microscope and chemical reactions will reveal the presence of salts, pus, or semen. Urine derived from an inflamed bladder undergoes ammoniacal fermentation.

What is the origin of the pus?

If it appear suddenly, we must endeavor to ascertain whether there is inflammation in the pelvic cavity (phlegmon of the broad ligament, pelvic peritonitis, etc.). To determine whether the pus is discharged at the beginning, end, or during the course of micturition the patient should be told to pass her urine into three different receptacles.

1. If pus be contained only in the first receptacle, it must come from the urethra or from the neighborhood of the neck of the bladder. In this case, leucocytes and the gonococcus will be found as well, and, if the inflammatory process be very acute, traces of desquamation of epithelium.

2. If pus is found only in the last receptacle, its source is the upper part of the urinary tract, or the bladder. Examination of the epithelial debris is useful; and a study of the symptoms will aid in determining the etiology.

Treatment is addressed to the cause.

*Examination of Urine.*—The normal amount of urine passed in twenty-four hours is about three pints. The reaction is acid, the specific gravity 1.015 to 1.030. It is of a reddish or amber tint, and possesses a characteristic odor and bitter, slightly saline taste. It contains water, chloride of sodium, sulphates, phosphates, urates, hippurates, urea, and extractives (creatin, creatinin, hypoxanthin, etc.).



*Urea* is eliminated at the rate of six to eight drachms in the twenty-four hours, the ratio being increased by an excessively albuminous diet and by fever, and decreased by a low diet. Urea is a white, crystalline body, with a cooling taste, soluble in water and alcohol. Its presence in the urine is shown by the addition of nitric acid, resulting in a precipitate of crystals of nitrate of urea.

*Uric Acid*.—Slightly soluble in water, it is found in urine in the form of urates, which are decomposed by hydrochloric acid, and characterized by a pink or red tinge.

*Abnormal Constituents*.—Blood will be recognized by microscopic and spectroscopic examinations. Urine containing blood becomes of a greenish tint upon the addition of liquor sodæ. This test is valueless if the patient have taken senna, rhubarb, or santalin. *Biliary Substances*.—These are found by placing urine in a glass receptacle, and slowly adding nitric acid, which is allowed to pour down the side of the glass so as to accumulate in the lower portion, where it forms a distinct layer. If bile be present, we shall see the formation of bluish-green, violet, and red layers above the nitric-acid zone. Iodine is found by the addition of a little starch, followed by a few drops of nitric acid. The blue iodide of starch is formed. Carbo-lic acid causes a gradual greenish-brown coloration upon exposure to the air. If the amount be too small for this reaction, perchloride of iron may be added, which will cause a violet tint to appear. Salicylic acid and antipyrine, however, give the same result with this reagent.

Albumin is found by the following tests: 1. Nitric acid, added drop by drop, gives a precipitate which does not disappear upon boiling. 2. Heat.—If the urine is neutral or alkaline, a few drops of acetic acid are added to restore the normal reaction; the urine is then slowly heated to the boiling-point.

Sugar is recognized by the use of the tartrate of copper and potassium solution (Fehling's). This should be tested before using, by diluting it with several times its volume of water, boiling for several minutes, and then allowing it to cool for several hours. If there be no trace of a deposit, the reagent may be considered reliable. Urine is to be put into the test-tube, with half its volume of the reagent, and heated until ebullition takes place in the lower part of the tube. The presence of sugar is shown by a reddish precipitate.

there may possibly be displacement at this point. Lower down, the mesorectum disappears, the peritoneal covering limiting the colon only in front. Laterally, the rectum is bounded by cellular tissue. Below the cul-de-sac of Douglas, there is no peritoneal covering whatever, the rectum being in direct relation anteriorly to the vagina, posteriorly with the coccyx and the levator ani, laterally with the cellular tissue.

It is important to bear in mind the intimate relation of vagina and rectum, as a rectal examination may often give valuable information as regards the condition of vagina and uterus; and because during operation upon the posterior wall of the vagina there is always the danger of wounding this portion of the intestine.

As to its structure, the rectum, outside of the peritoneum which, as has been seen, forms but an incomplete covering, consists of a double layer of unstriped muscular tissue, the outer of which is composed of longitudinal fibres, of which some are reflected over the levator ani and are attached to the walls of the pelvis (sacrum and ilia), the rest being either lost in the fibres of the levator ani or in the integument about the anus. Below the longitudinal fibres is a second layer of circular fibres, which terminate at the anus by the formation of the internal sphincter, which is entirely separate from the external sphincter formed of striped muscular tissue.

Between the muscular coat and the mucosa is a layer of cellular tissue analogous to that of the rest of the intestine, and permitting a certain amount of mobility on the part of the mucous lining; this becomes pathological in cases of rectal prolapse.

The mucosa, which contains no papillæ, is covered with cylindrical epithelium, and is rich in tubular glands; at the junction of the inferior and middle third is Houston's valve, which can be reached by the examining finger.

*The Anus.*—This forms the termination of the digestive tract. Its description includes that of the orifice and the two sphincters surrounding it.

The anal orifice is in reality a canal, circular in shape, with its circumference puckered into folds. Normally, and when not subjected to strain, it is closed. A number of folds radiate from the circumference toward the centre, and may be seen by gentle traction upon the edges of the orifice. The mucous lining is rose-colored, and upon close examination is seen to be thrown into a few vertical folds, called the columns of the rectum. Between these are valvular folds,

comparable to the aortic valves, their free border being directed ward. These little pouches may be the starting-point of suppuration, due to the irritation caused by the temporary arrest of foreign bodies.

The external sphincter is found surrounding the orifice at a radius of about an inch. Its fixed attachment corresponds to the fibrous band which passes from the anal orifice to the tip of the coccyx; its movable point anteriorly to the superficial perineal fascia; its fibres blending with those of the constrictor vaginæ to form the fig. 8 muscle which surrounds vagina and anus.

The internal sphincter is formed by the inferior circular fibres of the rectum, arranged more compactly than in the superior portion. It is a trifle over an inch and a half in breadth, and is overlapped by the external sphincter which extends beyond it inferiorly.

*Physiology.*—When at rest, the sphincters keep the orifice closed, but any lesion of the spinal cord in its lower portion (dorsal vertebrae) will cause them to relax, and bring about incontinence of feces.

Normally, defecation has its origin in a vague sensation of heaviness, caused by pressure of fecal matter upon the anus; this causes a reflex contraction of the muscular coat of the rectum, tending to drive the accumulated matter toward the anus. If the sphincters offer resistance, an antiperistaltic movement is initiated, pushing the fecal matter to the upper portion of the rectum. Should the mass of feces, however, reach sufficiently high in the rectum, this opposition of the sphincters will be overcome, but straining is usually necessary to accomplish this result.

**WOUNDS OF THE RECTUM.**—These may be due to traumatism or to surgical interference. Generally speaking, they are of rare occurrence, this portion of the intestine being deeply seated, and protected posteriorly by the sacrum.

The causes of these wounds are various. They may be produced by falling from a height upon a pointed body which reaches the anus and the rectum through the soft parts of the buttocks or perineum; or they may be due to the careless use of the sound, the tip of a syringe, etc. In some cases, perforation or, rather, rupture seems to occur spontaneously, as, for instance, during the expulsion of a foetus. Straining at stool may also cause partial rupture of the rectal or vaginal wall. It must not be forgotten that the prolonged sojourn of a metallic or hard-rubber pessary may cause a fissure and finally a wound of the septum.



The extent and depth of these wounds vary from slight and superficial lesions to those of considerable extent.

The symptoms are sufficiently marked to allow of diagnosis. Localized pain, a discharge of blood, and later of muco-pus first attract the attention of patient and physician. If, in addition, fecal matters are ejected through the vagina, or urine through the rectum, there is no room for doubt as to the nature of the affection. Hemorrhage may be alarming, inasmuch as it is difficult to check it: the loss of blood may be so excessive as to cause syncope. Peritonitis sometimes complicates wounds of the rectum. If the inflammation extend very gradually, it may be circumscribed and not prove serious; but if the instrument inflicting the injury first wound the peritoneum and draw it into bladder or rectum, the peritonitis induced is very acute in character, and the patient succumbs at the end of forty-eight or seventy-two hours. Peri-rectal phlegmon is a less serious complication, and usually ends in the formation of a fistula.

The older authors mention a condition which is surely rare—namely, emphysema—which following perforation of the rectum may reach alarming proportions. In a case reported in the *Lancet* of 1860 (Vol. 1, p. 89) it extended through the whole of the inferior portion of the abdomen.

Prognosis depends upon the situation, dimensions, and depth of the wound; as a rule, recovery ensues.

Treatment should be directed to the pain and any possible peritoneal complications; opium is the chief resource. Should suppuration occur in the peri-rectal tissue, free incisions should be made, followed by antiseptic irrigation.

The hemorrhage at the time of the accident may be so great as to necessitate rectal tamponade.

**FOREIGN BODIES.**—These belong to one of three classes, according to whether they (1) are introduced through the anus, (2) are ingested and reach the rectum after traversing the whole intestinal tract, (3) are formed in the rectum.

1. Foreign Bodies Introduced into the Anus.—Depraved habits and mental alienation play a part in the history of this condition. Badly fitting pessaries have been known to ulcerate through the recto-vaginal wall, and act as foreign bodies; sounds or other instruments used as therapeutic measures have also perforated the wall. The size and shape of the objects introduced into the rectum are of great variety, and the length has been known to reach twelve inches

and a sense of weight in the rectum. Neighboring organs, as the bladder and uterus, are often involved, and inflammation soon sets in. If the foreign body have been introduced with great violence, the peritoneum may be injured. We can therefore readily see that more serious complications than simply lesions of the rectum, anus, and vagina may arise. A prolonged sojourn of the foreign body may cause inflammation, gangrene of the walls, peri-rectal inflammation (ischio-rectal fossa), pelvic cellulitis, hypogastric phlegmon, abortion, and intestinal obstruction.

In favorable cases, the foreign body becomes covered over by a layer of calcareous deposit, either remaining within the rectum or being expelled at the cost of pain and straining. The latter occurs only in case the substance be of small size.

*Diagnosis* is often difficult, especially in the absence of a history; a rectal examination should always be made when patients complain of obstinate constipation with pain in the rectum, perineum, and abdomen. In certain cases the introduction of the whole hand, according to Simon's method, will demonstrate the presence of a foreign body as high as the sigmoid flexure.

*The prognosis* is usually favorable, but may be serious if a foreign body introduced through the anus be breakable, rough, or sharp in character.

*Treatment* varies with the case; the surgeon will often have to exercise his ingenuity in devising appropriate methods of extraction of the offending substance. Forceps, hooks, the fingers, or hand may be used in turn; forcible dilatation may also be resorted to.

If the foreign body be out of reach, laparotomy may be necessitated; the intestine may be opened and afterward sutured, or the hand may be introduced into the abdominal opening and by pressure upon the intestine push the foreign body toward the anus.

Occasionally posterior rectotomy will accomplish the purpose.

**RECTITIS.**—Inflammation of the rectum is usually consecutive to that of the large intestine. It may, however, occur independently, in either the acute or chronic form.

The causes are many, and besides those already mentioned include inflamed hemorrhoids, mucous patches of the anus, and gonorrhœa, the use and abuse of drastic purgatives, obstinate constipation, the presence of foreign bodies (pins, fish-bones, biliary concretions, etc.), the oxyuris vermicularis, pæderasty, gonorrhœa, and the extension of inflammation from the anus.



ignorance of the real cause. It is probable that many of these abscesses are due to tuberculosis which may develop locally. Others originate from ulceration of the inferior portion of the rectum, from rectitis, cancer, constrictions, inflamed internal hemorrhoids (phlebitis), the excision of condylomata, hemorrhoids, or other tumors. These affections all give rise to deep-seated abscesses, while those mentioned first occasion only the superficial variety.

*A. Superficial Inflammations.*—This includes superficial and phlegmonous abscesses.

1. Superficial abscesses give the following symptoms: There is usually a projecting tumor about the size of a walnut, slightly reddened and with hardened base. It is found to be superficial and strictly limited. At the end of a few days, during which it gives rise to pain of a more or less acute type, it softens, and fluctuation is felt; the skin becomes red and breaks, giving egress to pus. Tension being then relieved, the pain ceases, and a small spot of induration only is left.

The diagnosis of these abscesses is easy, if we bear in mind the foregoing signs.

As to the prognosis, the affection is not dangerous, and usually disappears rapidly. The same cannot be said of small abscesses developed at the expense of tubercular tissue; a small fistula usually persists, through which is discharged a serous or sero-purulent fluid.

Treatment consists in the application of poultices of starch sprinkled with laudanum, and in incision so soon as fluctuation is established.

2. Phlegmonous abscess, or phlegmon of the anus properly so called, is the form generally met with. Its usual seat is in the subcutaneous cellular tissue, but instead of being circumscribed it has a tendency to spread. At the end of a certain time, the patient is aware of a sensation of tension in the vicinity of the anus; later the increase in size is sufficiently marked to make the sitting posture and defecation exceedingly painful. Pressure over the tumefaction will presently yield the sensation of fluctuation, especially if a finger be introduced into the rectum, the other hand making pressure externally.

The development of these collections of pus has a direct bearing upon the history of fistulæ, as we shall see later.

The prognosis is serious.

Treatment consists of an extensive and deep incision, the bistoury

being carried in upon a grooved director in the direction of the rectum; the abscess sac to be washed out with a strong carbolic solution or a solution of chloride of zinc. If the phlegmon have partially opened into the rectum, the director may be entered through the opening and carried through the anus; the incision may then be made through all the tissues, including the anus.

*B. Phlegmon and Abscess of the Ischio-Rectal Fossa.*—The onset of this affection is usually insidious, but is soon made manifest by a large collection of pus in the perineal region, reaching from the anus to the ischium, and from the anterior portion of the perineum to the coccyx. The skin becomes hard and thickened under the influence of the inflammatory processes, and the pus burrowing into the deep tissues destroys the cellular tissue and the aponeuroses, and spreads toward the labia majora, the rectum, and the tuberosities of the ischium.

As in all suppurations in the vicinity of the levator ani, the pus is extremely fetid. This muscle and the thickened skin preventing its further progress, it may destroy the external layers of the rectal wall and accumulate just below the mucous membrane. In the case of a burrowing abscess (*abcès en bissac*), the prolonged contact of the pus with the levator ani eventually destroys the muscle, and the suppuration invades the superior pelvi-rectal fossa.

Inflammation may extend to the ischio-rectal fossa of the other side, forming what is known as the circular or horse-shoe abscess. Pressure upon either side will cause fluctuation in the other. In some cases the pus discharges externally.

The inflammation is accompanied by fever, the temperature often running very high, the pulse is rapid, there is excitement, and delirium or else collapse, terminating fatally within a few days.

Gangrenous phlegmon of the ischio-rectal fossa is not infrequently met with, and may usually be traced to the penetration of fecal matter or of urine into the cellular tissue, which becomes rapidly and extensively sphacelated. The skin darkens and becomes mottled with bluish spots and vesicles, then yields to the pressure beneath, and fetid pus mixed with gas is discharged. In some cases of especial severity the rectal wall also becomes gangrenous; prostration, delirium, a dark tongue, and a profuse and fetid diarrhœa are the symptoms, and the patient usually succumbs. A few cases have been known to recover.

The diagnosis presents little difficulty; rectal touch will be of

assistance in establishing it. The peri-rectal induration does not go beyond the levator ani.

Prognosis is serious, complications being liable to occur and cause rapid death.

Treatment should be prompt and energetic, and consist of a deep incision by means of the thermo-cautery, followed by irrigation with strong antiseptic solutions or cauterization with the chloride of zinc.

*C. Phlegmon and Abscess of the Superior Peri-Rectal Fossa.*—

Having studied the inflammations of the cellular tissue situated below the levator ani, we will now describe the variety of phlegmon whose anatomical situation corresponds to the space filled with celluloadipose tissue bounded above by the pelvic peritoneum, and below by the aponeurosis covering the upper surface of the levator. The anatomical relations of the bladder, uterus, and rectum explain the existence of abscess of this superior pelvi-rectal space, some of them depending directly upon affections of the genital organs, and others upon ulcerations of the rectum and anus, or the inflammation of hemorrhoids. Caries of the anterior surface of the sacrum, and sometimes sacro-iliac arthritis may be the starting-point of pelvic suppurations.

The symptoms of suppuration in this region are unfortunately not well defined. The onset is insidious, the patients complaining of a sense of heaviness or even pain in the pelvis, which they are unable to localize. Constipation and painful defecation, malaise, and fever exist.

The course of the disease varies; usually the pus destroys or pushes aside the muscular fibres of the levator ani and spreads into the ischio-rectal fossa, where it forms a pocket (*abcès en bissac*), which later discharges externally. The fistulous tract thus formed is from three to six inches long. Or the pus may be discharged into the rectum, causing a symptomatic diarrhœa, which forms a sharp contrast to the earlier symptoms. Patients who complained of obstinate diarrhœa and painful stools are attacked by diarrhœa, fluid in its nature from the products of the inflammation of the cellular tissue, and followed by a copious discharge of pus. The opening is usually too small to allow of complete evacuation, and the phlegmon is very apt to become chronic in character. In some cases the pus burrows beneath the pelvic aponeurosis and is discharged into the vagina or bladder.

The diagnosis of this variety of abscess is difficult; rectal touch may be of some assistance.

Treatment consists in a large incision through the rectum to evacuate the pus.

**HEMORRHOIDS.**—By hemorrhoids we understand varicose dilatation of the veins of the anus.

*Pathology.*—Anatomy teaches us that the veins of this region are numerous and of a good size; that the superior hemorrhoidal veins empty into the inferior mesenteric, a branch of the portal; and that the inferior hemorrhoidal veins belong to the general venous system through the hypogastric.

Duret established the fact that the superior hemorrhoidal veins have their origin in some small ampulla-like dilatations near the anus, in the submucous cellular tissue. From this situation several transverse branches are given off to the internal and external sphincters, anastomosing in the vicinity of the latter with branches of the portal system and the inferior vena cava.

It can readily be seen that, since the greater part of the blood has to pass between the fibres of the sphincters, circulation is not free in this region; when we consider, in addition, the effects of constipation, distention of the bladder, and the intermittent contraction of the sphincters and levator ani during defecation, it is easy to see why venous stasis sooner or later leads to dilatation or even rupture of the hemorrhoidal veins. Thus is explained the formation of the varicose dilatations which sometimes attain such enormous dimensions, and the frequent intermittent hemorrhages which occur. These dilatations are ampulla-like; they may become fused together, or connected by additional ampullæ formed by dilatation of the capillaries. By the repeated breaking down of these vesicles, the ampullæ are converted into blood cysts. If the blood coagulates, the hemorrhoid becomes hard, sometimes even containing phleboliths, which by irritation of the adjacent connective tissue cause the production of more or less extensive sclerosis, and of small indurated tumors called *mariscae* by the older authors.

*Etiology.*—Hemorrhoids are of frequent occurrence in men, and still more so in women; they are met with especially in those who are gouty or rheumatic diathesis, and are aggravated by an excessive nitrogenous diet, alcoholism, and sedentary habits.

Habitual constipation, the abuse of purgatives, and venereal excesses may be mentioned among the predisposing causes. Hemorrhoids may also be due to cirrhosis, mitral lesions, emphysema, and forms of ovarian cyst, tumors of the uterus or pelvic walls, etc.

*Symptoms.*—These vary, in some cases consisting of a sense of discomfort or weight; in others of pricking or sharp pains, or of an intolerable burning sensation, which prevents walking or the sitting posture—the patients lie upon their side or abdomen, afraid to move, and keeping all their muscles in a state of absolute rest. Constipation of course follows, causing headache, vertigo, and buzzing noises in the ear, the patients becoming pale and emaciated. These symptoms gradually increase in severity, until a veritable crisis is reached, after which the tension in the hemorrhoidal ampullæ decreases, the



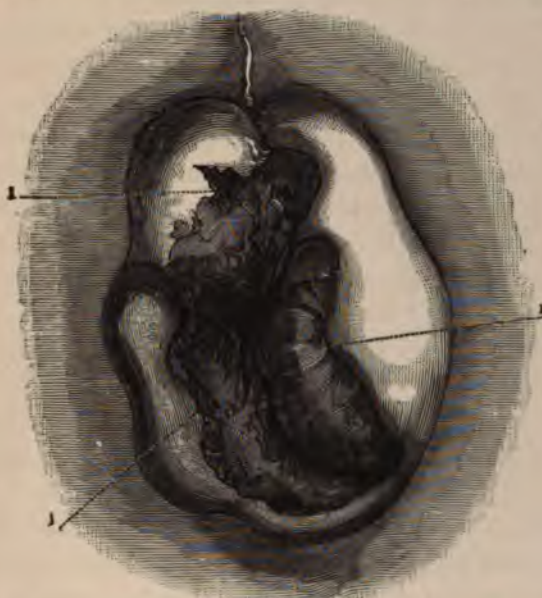

FIG. 169.—PROLAPSED INTERNAL HEMORRHOIDS SHOWING (AT 1) LINE OF JUNCTION OF THE SKIN AND MUCOUS MEMBRANE (CURLING).

pain disappears, and a stage of comparative comfort is reached. This is usually due to the rupture of the varices or to the erosion of the ano-rectal mucous membrane by the passage of a large hardened mass of fæces, determining a more or less abundant hemorrhage.

A local examination will show varying conditions according to the case. At times the hemorrhoid is a scarcely perceptible rounded or slightly elongated projection, more or less soft, and smooth, and containing no blood; this is the *disque* hemorrhoid; it may become tense, resistant, and painful. In some situations the skin and mucous membrane covering the hemorrhoid may become thickened, the small tumor becoming indurated, indolent, and taking on the appearance of



They do not differ in their etiology or pathology from vulvar tumors of the same nature.

*Symptoms.*—These growths, if situated near the anus, will cause sharp pain during defecation, and the fetid discharges to which they give rise often determine intertrigo and eczema of an exceedingly painful nature. Fatigue and over-exercise will cause hemorrhage and even sloughing.

The diagnosis is not difficult, except that they may be confounded with the moist papules of syphilis; the latter, however, will give rise to additional and characteristic symptoms; vegetations never attain so large a size as condylomata, but may otherwise resemble them.

*Treatment* is the same as for vegetations of the vulva.

CONDYLOMATA AND SYPHILITIC GROWTHS.—The character of a syphilitic eruption varies greatly according to its seat; in the vicinity of the ano-genital region it becomes prominent and tumefied and secretes a viscid fluid possessing a penetrating odor. In the early stages of a syphilide, it is a small dark red spot the size of a freckle. From the effect of friction and perspiration, the surface becomes grayish and diphtheritic and gradually ulcerates. In some cases, instead of molecular destruction, there is a formation of embryonal cells followed by that of connective tissue; the growth then becomes about the size of a bean, and has a lobulated surface.

Condylomata are usually found where two cutaneous surfaces are in contact, as the ischio-rectal fossæ and anal region. The symptoms vary from a feeling of irritation to sharp pain, especially during defecation; perspiration and other secretions cause intertrigo and erythema, and give rise to the formation of new moist papules.

The course depends largely upon the care given: where cleanliness is neglected, the papules encroach farther and farther, and finally form extensive ulcerations. Under suitable treatment, the secretion diminishes, the papules dry and atrophy, leaving a copper-colored spot or a small cicatrix.

POLYPI OF THE RECTUM.—These are benign tumors, characterized by a pedicle and insertion upon the mucous membrane.

*Pathological Anatomy.*—Rectal polypi are rarely multiple in the adult; they are usually small, but may attain to the size of a plum or even of a hen's egg, their variations in this respect being accounted for by the richness of their capillary system. They are round in shape, pediculated, with a smooth or granulated surface, somewhat hard in consistency, and of a reddish color. They are usually situ-

*Symptoms.*—These polypi may be present for a long time without being suspected; sometimes the patient is unaware of their existence until they protrude through the anus. In another class of cases, however, they cause a marked train of symptoms. Discomfort and pain are felt during defecation, and aggravated by a spasm of the sphincter, becoming lancinating in character and radiating throughout the pelvis. Discharges also occur of glairy mucus, of blood, or of mucus turgid with blood. The general health is usually unaffected, but frequent hemorrhages will produce anæmia, with vertigo and a tendency to syncope. Fissure, prolapsus, and even fistulæ oftentimes complicate rectal polypi. The course of the disease is slow. Some authorities claim that polypi disappear spontaneously. The pedicle may break, and the polypus be expelled.

*Diagnosis* is usually easy, and, if the polypus protrude from the anus, can be made simply by inspection. If the tumor be hidden, exploration of the rectum by the finger will be necessary. Chassaignac used to extract the polypus by the introduction of a small empty air-bag, which he then inflated and attempted to withdraw, the polypus being drawn down at the same time. With the tumor in sight, the differential diagnosis can readily be made. Hemorrhoids, it will be remembered, are ampulla-like dilatations surrounding the anus, and more or less turgid. In rectal prolapse, however extensive, a central orifice admitting the finger may always be found, and there is no trace of a pedicle. As to malignant tumors, they may always be recognized by the inguinal and lumbar adenitis, the fetid discharges, and the deterioration of the general health. The prognosis is favorable.

*Treatment* is of various kinds. Some operators seize the polypus, stretch the pedicle, and then twist it. Should the traction be too forcible, prolapse of the rectum might occur. Cauterization, and “*écrasement linéaire*” used to be in vogue, but are no longer used. The elastic ligature is still used, and when the pedicle is large a double thread is carried through it and each half tied off. The best and most rapid method consists in putting a silk ligature upon the pedicle, drawing out the polypus and excising it, leaving the ligature in place.

**RECTAL PROLAPSE.**—The laxity of the cellular tissue between the mucous lining of the rectum and its muscular wall allows the mucosa to slip over the subjacent tissues and protrude from the anus. A very slight straining effort will bring the mucous membrane temporarily into sight; should this straining be extreme, not only th

mucosa, but sometimes all the coats of the intestine, will protrude forming a tumor as deep as from one to three and a half inches.

If the tumor be small, a round opening is seen in the centre of the inferior extremity, and if large it may be drawn into horse-shoe shape by the traction of the meso-rectum.

The peritoneal cul-de-sac is usually dragged down, and a portion of the small intestine may even fall into the species of infundibulum formed. The ovary also may prolapse into it. Special circumstances are needed to bring about this condition of things, and not merely the natural tendency to glide possessed by the tissues. Diarrhoea and chronic dysentery, polypi or hemorrhoids, repeated pregnancies, tumors of the sacrum, and attacks of coughing in chronic bronchitis may cause the condition.

*Symptoms.*—Simple prolapse consists in the early stage in a slight eversion of the mucous membrane, which partially disappears when the straining efforts cease; later, it protrudes constantly, and becomes deeper and deeper, until it forms a cylindrical projection one and half to two inches in depth. The surface is wrinkled, soft, pink, and shining; in the centre is the orifice with puckered margins leading into the intestines, while near the periphery the mucosa is continuous with the skin. This slight degree of prolapse may readily be reduced by pressure, but even at this stage the patients begin to experience discomfort upon walking. Later, the cylindrical tumor becomes lengthened, and the mucosa, losing its pinkish tinge, becomes congested, darkened, and painfully sensitive to touch. The mucus is gradually replaced by pus or a grayish glaze, which may hide a few superficial ulcerations. The mucosa loses its flexibility and sensitiveness, and takes on the character of integument, the transverse folds upon its surface gradually disappearing. The tumor may reach to the size of an orange, and is reduced with difficulty on account of the sclerotic and thickened condition of the submucous tissue. The stretched and dilated sphincters lose their tonicity and present no obstacle to the discharge of fecal matter.

Complete prolapsus may attain enormous dimensions. The tumor becomes globular, and is of a pink or red color, its external surface showing traces of the transverse folds when the mucosa adheres to the muscular coat beneath. At the inferior portion is found the orifice leading into the intestine; the base (upper portion) is surrounded by the anus. Some authors speak of a deep groove which separates the anus from the invaginated portion, but this groove

not constant, and is found only when the inferior portion of the rectum has remained in place, the upper part prolapsing.

The portion of intestine forming the hernia swells and becomes the seat of an inflammatory process which may go on to the formation of a slough. Sometimes repeated hemorrhages threaten life; at other times peritonitis forms an alarming complication, or symptoms set in like those of intestinal strangulation.

The course of the prolapse is usually slow and progressive; if neglected or badly treated, the discomfort becomes great, so that walking or even sitting is painful.

*Diagnosis* presents no difficulty. Hemorrhoids are formed of small ampullæ, more or less independent, and separated by little grooves which in no wise resemble anything found upon the surface of a prolapsed rectum. Polypi are smooth tumors which are more or less indurated, and which are pediculated. Epithelioma will never be mistaken for prolapse, the latter being neither indurated nor of cauliflower appearance, nor giving rise to the ichorous discharge of malignant growths.

*Prognosis* varies according to the degree of the prolapse.

*Treatment* differs according to the gravity of the lesion, which is distinguished as reducible or strangulated and irreducible.

*a. Reducible Prolapse.*—The causes of the condition are to be sought for and removed. As a curative method, the thermo-cautery is available; three or four applications may be made to the projecting mucosa or to the point of juncture of the anus and skin. Bismuth and an opiate are then to be administered to cause constipation, which on the eighth or ninth day may be overcome by a purgative.

*b. Irreducible Prolapse.*—Many methods of treatment have been suggested, some purely palliative, as a sustaining bandage, others with the purpose of exciting the contractile power of the pelvic floor and whole rectal apparatus, as the administration of nux vomica, strychnine, and hypodermatic injections of ergotin.

Dupuytren, with the idea of causing cicatricial retraction of the anus, snipped off with the scissors from two to six of the pendulous flaps of skin surrounding the orifice. At a latter date, posterior recto-perineorrhaphy was performed, in order to produce plastic cicatrization of the orifice, Duret removing from the posterior wall of the rectum a triangular flap whose base included a portion of the sphincter, and Schwartz freshening a large surface on the anterior portion of the anus and rectum.

Mikulicz endeavors to shorten the rectum in the following manner:

The intestines are thoroughly washed out, and opium given to check peristalsis; the patient is then placed in the dorsal position and the operating field antiseptically prepared, after which the rectum is fixed and held by two loops of thread. The next step consists in incising transversely the anterior half of the external cylindrical layer, from three to six-eighths of an inch from the margin of the rectum. Sometimes, upon reaching the peritoneum, a hernia of the small intestine will be perceived and will have to be reduced (should the sphincter prevent the reduction, it may be cut) and the peritoneal folds united. The interior cylinder is then incised layer by layer, every vessel met with being tied, and the two are reunited by interrupted sutures carried through all the coats, the threads being long enough to serve to steady the rectum during the remainder of the operation. The dissection and suture of the posterior half is then performed, all the threads cut short, and the wound powdered with iodoform.

Vernieuw devised an operative procedure which he called *perineorrhaphy*, designed to supplement the supporting powers of the levator ani, meso-rectum, and consisting of three steps.

1. Upon each side of the anus an incision is made about an inch and a half in length, obliquely from above downward and outward, the portion of the anal circumference included between the anterior extremities of these incisions corresponding to the port of contraction. They begin at the point of junction of the skin with the mucous membrane; from their posterior extremities start two small incisions which meet at the coccyx. The included flap is then dissected from behind forward, the posterior fourth of the sphincter being removed at the same time, with care not to injure the rectal wall.

2. The second step consists in the insertion of four sutures of worm gut, introduced by means of a curved needle transversely through the posterior wall of the rectum, being careful not to injure the mucous membrane. When the threads are drawn toward the sac it will be seen that the cavity of the rectum is made decidedly narrower, and the posterior wall immobilized to a great extent. To render this result permanent, a needle is introduced through the skin between the sacro-coccygeal articulation, about an inch from the median line, and brought out in the ano-coccygeal wound. The corresponding



rectal walls diminish its calibre, but careful examination will show that the stenosis is only apparent.

Careful digital exploration will reveal the nature of the constriction, and the shape and seat of the tumor. Should a fungous, uneven, lumpy mass, bleeding readily upon touch, not sharply limited, and of rapid growth be found, it may very possibly be cancer of the rectum. But if the finger come in contact with a hard, inextensible, fibrous band, evidently situated in the rectal wall, and surmounted by a dilated and perhaps slightly ulcerated portion of intestine, the diagnosis of cicatricial retraction will probably be correct.

The *prognosis* is grave, as may be surmised from what has been said in regard to the course and symptoms of the disease.

The *treatment* depends upon the degree of contraction. In slightly marked cases, laxatives and enemata may suffice. In syphilitic cases, general treatment should be instituted and rigidly adhered to. Curative methods may be classed under four heads—dilatation, cauterization, incision, and extirpation. Cauterization is no longer used, and extirpation is reserved for cases of cancerous origin.

Dilatation may be gradual or rapid. The former method is well known and extensively used in spite of its relatively ancient origin. Graduated bougies and rubber canulæ are used; they must be carefully introduced into the rectum, whose anatomy should constantly be borne in mind.

The length of time that they are to be left in place in order to accomplish any good result is a matter upon which authorities differ. Some advise that they should be inserted in the evening, and remain all night and several hours of the following day. Trélat considered so prolonged a contact of the bougie with the mucous membrane injurious, and advised its introduction several times during the day, leaving it in place from one to two hours at a time.

The form and calibre of the bougies also vary. To reach constrictions seated high in the rectum, long, narrow sounds with an olive-shaped end have been used. Loss of tissue and ulceration form a contra-indication to the use of these instruments. The results are, moreover, not brilliant. If this be the case with gradual dilatation, much more is it true of rapid dilatation, which is not only uncertain in its effects, but dangerous, as liable to lead to extensive phlegmon of the peri-rectal cellular tissue, abscess, fistula, and even peritonitis.

When dilatation is of no avail, incision or rectotomy may be resorted to. Internal rectotomy, applied to the constriction alone and

leaving the sphincter untouched, has been abandoned, because of the danger of infiltration of fecal matter. Better results are obtained with external rectotomy, in which both the constricted portion and the sphincter are divided with a bistoury from before backward. Verneuil recommends the Chassaignac *écraseur* instead of a bistoury, the chain loop being passed into the rectum and behind the constriction and the sphincter.

**CANCER OF THE RECTUM.**—*Pathological Anatomy.*—The usual seat of rectal cancer, especially if it be primary, is in the inferior portion. It may, however, develop in the middle or the upper portion, and, when of secondary development from a uterine lesion, is found about four inches above the anus. It may be upon the lateral wall only, or be annular in shape, or again it may occur in the form of scattered nodules. The recto-vaginal wall is often invaded, and even perforated at an advanced stage of the disease, and the cervix uteri rarely escapes infection. Invasion of the perineum and external genitals is far more rare.

Cancer may occur in the form of a vegetative growth, a tumor, an ulcer, or a retraction of tissue.

Vegetations are of the cauliflower variety, soft, and easily bleeding; when in sufficient numbers and closely aggregated, they form veritable tumors.

Ulceration is frequently met with, especially when the anal region is the seat of the disease. The base is infiltrated and not well defined. Vegetative growths may often be seen upon the borders of the ulceration.

The development of cancer leads inevitably to retraction, which may even go so far as to almost obliterate the lumen of the anus. Complications analogous to those caused by cicatricial contraction may of course occur, phlegmon, abscess, and fistula being perhaps even more frequent.

Histologically, two varieties of epithelioma are recognized: Lobulated epithelioma is usually situated at the anal orifice, and appears first as a small hard spot, which gradually attains the size of a large pigeon's egg. Under the microscope it is seen to be composed of a mass of pavement cells, in the midst of which may be seen a few of the spherical epidermic nests characteristic of the lesion. Cylindrical-celled epithelioma has been described, which is characterized by the adenoid arrangement of the cells. These are, however, not the only cancerous growths of the rectum, the scirrhus and colloid

variety having also been described. Scirrhus cancer has the appearance of cicatricial tissue. Beginning in the submucous connective tissue, long fibrous bands are seen extending toward the surface and enclosing the large cells characteristic of carcinoma. Colloid cancer is also of frequent occurrence. Ulceration taking place early causes a loss of substance, which at first increases the calibre of the rectum. In the discharges may be found shreds of mucous membrane, which under the microscope are seen to be formed of globular masses surrounded by concentric layers.

The *symptoms* are insidious at the onset; nevertheless it is easy to see that the patient's general condition is affected. There are ill-defined disorders of digestion, such as a certain slowness of the digestive function, a repugnance for certain articles of food, especially meat, or constipation alternating with diarrhoea. The stools may be like soot or coffee grounds. If a rectal examination be omitted, one might at first be led to suspect cancer of the stomach, but soon symptoms appear referable to the lower portion of the digestive tract, such as a sense of weight and discomfort, spasmodic contractions, straining, tenesmus. Defecation becomes painful, and may be accompanied by a loss of blood and glairy mucus. As the disease advances, the various symptoms described under the head of Stricture of the Rectum appear; constipation lasting days or even weeks alternates with profuse and exhausting diarrhoea. This constipation may cause profound general disturbance, as stercoræmic, toxæmia; add to this the effects produced by the absorption of the destroyed neoplastic tissue, and the gravity of the condition will be apparent. The ever-present danger of intestinal occlusion, the continuous burning pain radiating through the pelvis, and the impossibility of taking the sitting posture or of getting any rest, soon render life intolerable. Rectal touch and palpation of the inguinal and lumbar glands are indispensable. The finger recognizes the lateral or annular position of the growth, the cauliflower vegetations, or flat indurations already mentioned under the head of pathological anatomy. Upon withdrawing the finger, the surgeon will be impressed with the extremely fetid odor of the discharge, and will perceive blood and epithelial débris.

What will be the course of cancer of the rectum? That will depend upon the nature of the growth, the age and condition of the patient, and most of all upon the presence or absence of complications. If there be extension toward the perineum and external ge

tal organs, the patient will rarely live longer than a year. Phlegmo-stercoraceous abscess, purulent cystitis, and peritonitis cause a speed and fatal issue in a patient already weakened beyond the point of resistance by hemorrhages, pain, and the absorption of septic material.

The *diagnosis* of cancer of the rectum is rarely attended by any difficulty. The index finger should be introduced as deeply as possible into the rectum, and the endeavor made to ascertain the form, extent, and variety of the growth. The vulva, vagina, culs-de-sac, and cervix should also be subjected to close scrutiny.

As to the differential diagnosis, it is well to bear in mind the various errors to which tumors developed at or near the anus have given rise.

Polypi are sharply limited, smooth, pediculated tumors growing upon a normal mucous membrane. Fibrous cicatricial constrictions are regular, more circumscribed, more sharply limited, and never present the large vegetations so frequent in carcinoma. Nevertheless it must be acknowledged that it is often extremely difficult to distinguish scirrhus cancer from fibrous constrictions, the course of the disease only deciding the diagnosis. Hemorrhoids will rarely be a source of error. They are small ampullar tumors, smooth, round, and sharply limited, and even when they are the seat of ulceration the latter are so small as to be mere excoriations. As to condylomata, they are so hard, so little friable, and have so furrowed surface that they cannot easily be mistaken for epithelioma. The general condition also will prevent such an error.

*Prognosis* is always grave, and even radical operations can only bring about a temporary cure.

*Treatment* will vary according to the condition. If the disease progress rapidly, the general health be poor, and there be signs of extension of the cancer, surgical interference will be useless. The only indications will be to quiet the pain by suppositories or injections of morphine, and to combat constipation by laxatives. A easily assimilated diet will be prescribed, especially milk, boiled fish, the lighter meats, etc., prohibiting anything which might irritate the intestines.

Dilatation by means of bougies is not to be recommended.

Rectotomy consists in making an incision in the median line posteriorly, to include all the soft parts from the anus to the coccyx, and is done with the view of facilitating the evacuation of fecal matter and preventing obstruction. It is but rarely indicated.

The creation of an artificial anus is useful in diverting the fecal matter from the diseased rectal walls, and in averting the danger of intestinal obstruction. The opening may be made near the sigmoid flexure or even the descending colon. This method of treatment is especially indicated where the cancer is extensively spread out and has already invaded a large portion of the intestines. When, on the other hand, the epithelioma is limited to the immediate neighborhood of the anus or the inferior portion of the rectum, the best operation will be extirpation. Thanks to our present methods of hæmostasis, the bistoury may be freely used without danger. The thermo-cautery, preferred by some surgeons, has the disadvantage of causing by radiation an extensive destruction of tissue, whose subsequent suppuration and elimination greatly retard recovery. The simplest procedure consists in making two elliptical incisions which meet anteriorly and posteriorly, then dissecting out the included portion of rectal wall, and having brought it down in excising the diseased surfaces, suturing the newly made end of the rectum to the integument.

**FISSURES AROUND THE ANUS.**—By these we mean small, superficial excoriations situated between the radiating folds of the anus, which cause sharp pain and spasmodic contraction of the sphincters.

*Etiology.*—Habitual constipation seems to play an important part in the production of fissures, the hardened fæces being unable to pass the anus without causing erosions or lacerations of the mucous membrane. Sometimes coexisting hemorrhoids, eczema, and erythema are found which quite possibly have been the cause of reflex contraction of the sphincters, and the constipation which has occasioned the fissures. Some authorities refer to a congenital narrowing of the anus.

*Symptoms.*—Oftentimes fissures, called by Gosselin tolerated fissures, are not known to exist until discovered during examination. Again, they may cause exceedingly sharp pain which reaches its maximum during defecation; a period of relative calm may follow, but in twenty or twenty-five minutes the acute, lancinating pains reappear, with a sensation of tension, pricking, and burning at the anus, radiating to the groins, thigh, and lumbar region. The painful crisis may last six, eight, or even ten hours. The patients sometimes lie immovable, afraid to make the slightest change of position; at other times they assume strange postures in the effort to cause pressure upon the anus. Those most careful of themselves take enemata



tulæ due to a suppuration of the adipose layer of the superior pelvi-rectal space—superior pelvi-rectal fistulæ. 3. Fistulæ whose source is a lesion of the bone—osteopathic fistulæ. The first and second varieties are the only ones which here concern us.

1. *Inferior Pelvi-Rectal Fistulæ*.—These are the ones most frequently met with in daily practice. There are three subdivisions of the variety. If the fistulous tract be just beneath the integument, and do not involve the sphincters, it is called subcutaneous; if the fibres of the sphincters are perforated, we call it a deep or intramuscular fistula; and if its course is above the sphincters, it is the supra-muscular fistula.

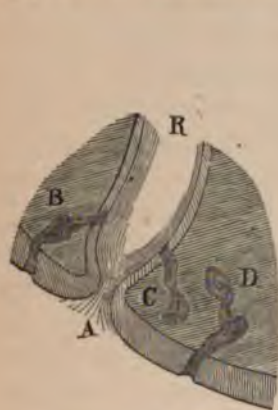

FIG. 172.—RECTAL FISTULÆ. A, Anus; R, Rectum; B, complete fistula; C, blind internal fistula; D, blind external fistula.



FIG. 173.—A, B, Deep submuscular track, resulting from an ischio-rectal abscess; A, I. submucous track running up and down the bowel.



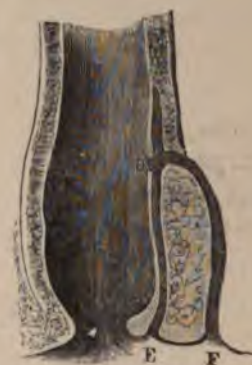

FIG. 174.—D, E, Subtegumentary and submucous fistula, with internal and external opening; D, F, deep submuscular track having same internal, but separate external opening.

A description of a fistula includes that of the external and internal orifice, and the canal between.

**External Cutaneous Orifice.**—This is usually single, and may be found on either side. In the subcutaneous variety, it is usually a few millimetres from the anus or in the midst of the radiating folds. In the case of deep fistulæ, it is some little distance from the anus. It may be seen as a narrow opening at the summit of a small red elevation, or may be hidden in the base of an ulceration. Sometimes upon the apex of an elevation are seen a number of openings, which may lead to one canal only or to a number of them.

**Internal or Mucous Orifice.**—This is often situated just above the point of juncture of skin and mucous membrane, but sometimes is

thema or eczema sooner or later appears in the ischio-rectal fossæ. The external orifice sometimes becomes obliterated, in which case there is retention of pus, and turgescence of the tissues interfering greatly with the sitting posture.

An examination of the anal region will show either one small orifice, or a number of them resembling the rose of a watering-pot. In the case of blind internal fistulæ, the pus is discharged through the anus, but there is turgescence through the whole peri-anal region.

*Diagnosis.*—For an examination of the anus, it is advisable to put the patient in the lateral position, with one thigh extended and the other flexed; the upper buttock is then lifted up and the anal region explored. Some surgeons prefer the dorsal decubitus, with the lower limbs uplifted. While inspection is sufficient to reveal the existence of a fistula, its extent and nature can be shown only by a digital examination. With a probe introduced through the external orifice and a finger in the rectum, the condition of things can be well appreciated.

In the case of blind internal fistulæ the digital examination causes pain, and a small amount of pus is discharged; the finger meets no ulceration, fungoid growth, nor induration in the rectum, which permits the elimination of cancer, polypus, cicatricial constrictions, and syphilis; a certain feeling of induration around the anus will point to a probable blind internal fistula.

*Prognosis* is always somewhat grave, for, though the fistula itself may not be of an alarming nature, it reveals a bad general condition, favorable to the development of the tubercle bacillus.

*Treatment.*—Some surgeons still use the elastic ligature. A probe in which is an elastic thread is carried into the external orifice and out through the anus; the ligature is then tightly drawn and tied. By degrees the thread cuts through the tissues, cicatrization following in its wake, until it is eliminated. Oftentimes, after the thread has been discharged, the fistula still persists, because the diseased tissues have not been removed, and their morbid development continues. Incision followed by the thermo-cautery is more efficacious. A grooved director is introduced into the fistula, while a finger passed into the rectum feels for the end of the instrument. The soft parts are then cut through upon the director, the base of the tract cauterized with the thermo-cautery, iodoform powder is dusted over the wound, and the whole covered with iodoform gauze. The best method of all consists in incision of the fistulous tract with the bistoury, in scraping it

tation of the anus under chloroform, may all be resorted to in the hope of alleviating the condition.

**DIAGNOSIS OF TUMORS OF THE INTERNAL SURFACE OF THE PELVIS.**—In a study of the nature and situation of these tumors, it is absolutely necessary to know the family and personal history of the patient, the latter being of prime importance. Syphilis and pregnancy are known to have a marked effect upon the development of tumors in general and pelvic tumors in particular. The patient should also be closely questioned as to whether there have been violent traumatism, fractures, luxation, etc. If there be pain, its nature must be ascertained.

These points having been established, the usual methods of examination may be resorted to. By palpation we will ascertain the form, relations, mobility and consistence of the tumor, and the existence of pulsation and crepitation. Puncture might in certain cases throw light upon the nature of the neoplasm. Touch is, however, our chief reliance in ascertaining whether we have to do with a tumor of the pelvis or with an affection of one of the organs contained therein (uterus, rectum, bladder, etc.). If it be well established that the tumor is pelvic, digital touch will enable us to ascertain its position and consistence, and will give us other information in regard to its relations and probable consequences. Another less usual method of exploration is equally important. Neoplasms of the posterior surface of the pubis and ischio-pubic ramus may be complicated by a retention of urine or by dysuria. In these cases the use of the catheter may incidentally throw light upon the direction and calibre of the urethra.

If the tumor be hard, bony, and of equal consistency throughout, the question will be as to whether it is an exostosis or an enchondroma. These two varieties of tumor have some points in common. Both have a predilection for the ischio-pubic, the sacral, or the sacro-iliac region; they are of slow growth, very slightly painful, and cause pressure phenomena only when they are at an advanced stage of development. Exostosis is uniformly hard throughout; enchondroma, on the contrary, becomes covered with nodules more or less projecting, and more or less dense. Some remain hard, some become elastic, and some present fluctuation.

The diagnosis between a promontory projecting into a rachitic pelvis and an exostosis of the sacrum is often difficult; the history and the existence of other rachitic deformities will assist in solving

more or less fluctuation. They may be mistaken for chronic abscess, but the presence of a rough and friable bony rim indicating an alteration in the structure of the bone should clear the diagnosis. Exploratory puncture will be of little value, the fluid contents of a cyst usually undergoing marked alteration. These tumors are often found near the coxo-femoral articulation, rarely in the vicinity of the sacrum or pubis.

Sacro-coxitis may give rise to the formation of pus, which will gather in front of the sacro-iliac articulation. Diagnosis is difficult; pressure upon the anterior and posterior superior spines, a digital rectal examination, and an attempt to draw the two iliac bones toward each other causing sharp pain at the diseased articulation may decide the diagnosis.

## GENERAL INDEX.

---

- ABDOMINAL** bandages, 185  
     girdle, 422  
     palpation, simple, 91  
     palpation, sources of error in, 93  
     pregnancy, 245
- Abscess of Bartholin's gland, 418**  
     diagnosis, 419  
     symptoms, 418  
     treatment, 420
- Abscess, pelvic, 54, 58, 63**
- Accidents after the use of the curette, 199**  
     of enucleation of fibromata, 264
- Acquired atresia of the cervix, 532**
- Acute metritis, 134, 177**  
     septic metritis, 137
- Adeno-lymphitis, 54**
- Adeno-phlegmon, juxta-pubic, 54**
- Adenoma of the uterus, 396**
- Adhesions caused by cysts, 115**
- Air cushion, perineal, 494**
- Albumin in the urine after chloroform, 36**
- Alcohol for cleaning the hands, 2**
- Alexander's operation, 453**  
     mortality, 455  
     reposition of the uterus in, 453  
     results, 455
- Alquié-Alexander-Adams operation, 452**
- Amenorrhœa, 547**  
     cutaneous eruptions in, 551  
     etiology, 547  
     pathology, 547  
     primary, 550  
     secondary, 550  
     symptoms, 551  
     treatment, 552
- Amenorrhœa "distilane" in cystic oöphoro-salpingitis, 41**
- Amputation of the cervix, conical incision, 207**  
     in chronic metritis, 205
- Amputation of the cervix, intra-vaginal, 354**  
     Schröder's operation, 208  
     with a single flap, 209  
     with two flaps, 207
- Anæsthesia, effects of prolonged, 35**  
     in examinations, 33  
     in gynæcology, 31  
     mixed, 33  
     position of patient during, 37
- Androgyny, 450**
- Anteflexion, acquired, 424**  
     amenorrhœa in, 427  
     congenital, 424  
     diagnosis, 428  
     dilatation of the cervix in, 430
- Anteflexion, dyspareunia in, 428**  
     etiology, 423  
     hypertrophy of the cervix in, 425  
     infantile, 425  
     pathology, 423  
     stem pessaries in, 431  
     symptoms, 427  
     treatment, 429  
     varieties, 424
- Anteversion of the uterus, 419**  
     pessaries, 421
- Antiphlogistic tamponade, 80**
- Antisepsis, beta-naphthol in, 7**  
     in gynæcology, 1  
     in laparotomy, 17  
     in operations through natural passages, 1  
     in passing the uterine sound, 108  
     of external genitals, 3  
     of the cervix and uterine cavity, 12
- Anus, abscess, 534**  
     anatomy, 529  
     condylomata, 541  
     fissures, 553  
     fistula, 554

References to Volume I. in *Italics*.



- Anus, fistula, treatment, 557  
     phlegmon, 534  
     pruritus, 561  
     syphilis, 541  
     varices, 538  
     vegetations, 540  
     wounds, 530
- Apostoli's treatment of fibroma, 250  
     uterine electrodes, 251
- Appendages, uterine (see Salpingitis).  
     indications for extirpation of, in salpingitis, 30  
     inflammation of, 1  
     palpation of, 22
- Applicator, Sims' slide, 190
- Artery, uterine, ligation of, in uterine dilatation, 117
- Artificial dilatation of the uterus, 111
- Ascites caused by cysts, 115
- Atomizer, Collin's rotary, 20
- Atresia and stenosis of vulva and vagina, 426  
     acquired, 426  
     deviations of uterus due to, 428  
     etiology, 426  
     symptoms, 427  
     treatment, 428  
         in non-gravid condition, 428  
         during pregnancy, 429  
         at time of parturition, 429
- Atresia, congenital, of vagina, 475  
     genital, cause of retention accidents, 489  
     of hymen, 446  
     of the cervix, 532
- Atrophy of the cervix, 532, 538  
     of the glands in interstitial metritis, 142  
     of the uterus, acquired, 540  
     congenital, 538
- BACTERIA in metritis, 159
- Bandages, abdominal, 185
- Bartholin's glands, abscess, 418  
     cysts, 415  
     inflammation, 415  
     suppuration, 418
- Bath speculum, 186
- Batley's operation, influence of, on menstruation, 549
- Bed-pan, Baker's, 9  
     French pattern, 8
- Beta-naphthol, 7
- Bichloride solution, Laplace's experiments with, 6
- Billroth's forceps, 67
- Bimanual exploration, 96  
     reduction of retroflexion, 441
- Bladder, calculus, 510  
     hemorrhage, 512, 517  
     inflammation, 500  
     tuberculosis, 507  
     tumors, 516
- Bloodless method of dilating the uterus, 112
- Bozeman-Fritsch catheter for intra uterine injections, 14
- Breslau obstetrical clinic, use of creolin in, 6
- Brewer's speculum, 102
- Broad ligament, cysts within, 112  
     enucleation of cysts within, 759  
     forceps for compression of, in vaginal hysterectomy, 368  
     ligation of, in vaginal hysterectomy, 365  
     micro-cysts, 106  
     phlegmon, 54, 66  
     tumors, 187
- Bromide of ethyl in local anæsthesia, 1
- Budin's horseshoe catheter for intra uterine injections, 15
- Bumm, creolin in Breslau obstetrical clinic, 6
- Calculi, vesical, 510  
     symptoms, 512  
     treatment, 513
- Cancer of the cervix, 333  
     anatomical forms, 334  
     cardiac lesions, 341  
     cauterization, 336  
     causes of death after vaginal hysterectomy for, 372  
     complicating fibroma, 339  
     complicating pregnancy, 345, 388  
     diagnosis, 345  
     drainage after hysterectomy, 370  
     dressing after hysterectomy, 366  
     eating, 335  
     etiology, 349  
     exceptional cases, 347  
     extending to vagina and bladder, 38  
     extension, 338  
     histological varieties, 336  
     hysterectomy, 360

- Cancer of the cervix, infiltrated, 335  
 invading the vagina, 333  
 local predisposing causes, 352  
 modifications of hysterectomy, 367  
 mortality after hysterectomy, 371  
 metastasis, 342  
 nodular form, 335  
 palliative treatment, 334  
 papillary, 334  
 parenchymatous, 335  
 pathology, 333  
 prognosis, 349  
 statistics, 350  
 statistics of hysterectomy, 374  
 survival after hysterectomy, 374  
 symptoms, 343  
 treatment, 353  
 uræmia, 344  
 vaginal form, 335  
 with cyst of the ovary, 390  
 with deep extension, 333
- Cancer of the entire cervix, statistics, 353
- Cancer of the entire cervix, treatment, 356
- Cancer of the fundus uteri, 396  
 anatomical forms, 398  
 diagnosis, 404  
 etiology, 405  
 Freund's operation, 411  
 histology, 400  
 statistics of hysterectomy, 413  
 symptoms, 402  
 treatment, 410  
 uterine syndrome, 402
- Cancer of the uterus, adenopathy, 342  
 cauliflower, 334  
 Kraske's operation, 380  
 lymph ganglia, 342  
 metastasis, 342  
 renal disease, 339
- Cancer of vulva, 409
- Cancerous degeneration of fibroma, 228
- Canula, Laroyenne's, 70
- Canulæ for vaginal injections, 8
- Carriage for transporting patients, 35
- Casamayor's operation for entero-vaginal fistula, 342
- Castration, evisceration, 321  
 for fibroma, 316  
 for fibroma, mortality, 323  
 for fibroma, results, 323  
 for fibroma, statistics, 323
- Castration for fibroma, unilateral, 323  
 for metritis, 212  
 ligature of the vessels, 323
- Catarrhal metritis, 177  
 salpingitis, 7
- Catgut, preparation and preservation of, 25
- Catheters for the ureters, Pawlik's, 125
- Catheterism of the ureters, Pawlik's method, 123  
 Simon's method, 127
- Caustic applications in metritis, 188  
 injections in metritis, 193
- Cauterization, intra-uterine, 191  
 of wounded surfaces, 214
- Cervical cavity, cancer of the, 335
- Cervical fistulæ, 323  
 accidents during operation, 330  
 direct obliteration, 326  
 gravity of operation for obliteration, 330  
 incontinence of urine after operation, 332  
 indirect obliteration, 329  
 intra-cervical, 324  
 juxta-cervical, 322  
 Landau's operation, 327  
 operation by splitting, 328  
 Pawlik's operation, 332  
 Schede's operation, 327  
 Simon's operation, 326  
 vesico-utero-vaginal, 323
- Cervical metritis, 147  
 scarificators, 187  
 stenosis, diagnosis, 535  
 stenosis, stomatoplasty, 538  
 stenosis, treatment, 535  
 ulceration, treatment, 200
- Cervix, amputation, in chronic metritis, 205  
 antisepsis, 12  
 atresia of the, 532  
 atrophy of the, 532  
 bilateral division, in uterine dilatation, 117  
 bilateral section, in fibroma, 256  
 cancer, 333  
 cancer, complicating pregnancy, 333  
 cancer, extending to vagina and rectum, 384  
 cancer, prognosis, 349  
 cancer, symptoms, 343  
 congenital atrophy, 538

- Cervix**, conoidal amputation, 486  
 cylindrical epithelioma, 336  
 dilatation in fibroma, 256  
 ectropion, 152  
 Emmet's operation for laceration, 209  
 erosion, 150  
 fibroma, surgical treatment, 257  
 fibroma, 219  
 follicular hypertrophy, 153  
 granulations, 150  
 hypertrophy, 532  
 hypertrophy, in antelexion, 425  
 laceration, 154  
 malformations, 533  
 mucous polypi, 153  
 pavement epithelioma, 336  
 rapid dilatation, 116  
 stenosis, 533  
 stenosis, diagnosis, 535  
 subdivisions, 486  
 tuberculosis, 198  
 ulceration, 150
- Chadwick's table**, 86
- Chamberland filter**, purity of water filtered through, 23
- Chloroform**, administration, 33  
 albumin in urine after administration of, 36  
 in ovariectomy, 36
- Chronic glandular metritis**, 142  
 interstitial metritis, 141  
 metritis, 137  
 painful metritis, 178, 203  
 polypous metritis, 143
- Cicatricial fistulæ of vagina**, 297
- Classification of pseudo-metritis**, 131
- Cleansing of the uterus in metritis**, 189
- Cleveland's operating-table**, 88  
 self-retaining speculum, 105
- Clitoris**, hypertrophy, 441
- Cocaine in local anæsthesia**, 31  
 objections, 32
- Coccygodynia**, 422
- Coitus**, excessive, as a cause of metritis, 162
- Collin's catheter for intra-uterine injections**, 14  
 needle-holder, 43  
 rotary atomizer, 20  
 tumor forceps, 259
- Colpocleisis**, 507  
 results, 510
- Colpo-hysterectomy for fibroma**, 273  
 for retro-deviations, 456  
 in cancer of the cervix, 360
- Colpo-hysteropexy**, pelvic, in retro-deviations, 458
- Colpo-perineoplasty by Doléris' method**, 502  
 by flap-splitting, 502
- Colpo-perineorrhaphy**, after-treatment, 510  
 by Martin's method, 501  
 in genital prolapse, 498  
 results, 510
- Colporrhaphy in genital prolapse**, 497
- Columnization in metritis**, 204
- Complete bilateral division of the cervix in uterine dilatation**, 117
- Condyloma of vulva**, 401
- Congenital atresia of the cervix**, 53  
 atrophy of the cervix, 538
- Conoidal amputation of the cervix**, 486
- Construction of instruments**, 2
- Continuous irrigation during operation**  
 16  
 local anæsthesia from, 32  
 with long nozzle during operation, 1
- Course of metritis**, 130
- Cowper's glands**, cysts, 415
- Crayons**, Von Hacker's, 13
- Creolin**, Bumm's report on, 6
- Croupous vaginitis**, 282
- Curettage**, 194
- Curette**, accidents after the use of the  
 199  
 perforation with, 199
- Curettes**, cutting, 385
- Curetting**, exploratory, 119  
 in fibroma, 256  
 in hemorrhagic metritis, 203
- Curetting in salpingitis**, 26  
 in the treatment of metritis, 134
- Cusco's speculum**, 102
- Cutter's treatment of fibroma**, 251
- Cylindrical speculum**, 101
- Cyst forceps**, dentated, 270
- Cystic oöphoro-salpingitis**, 34  
 amenorrhœa distilane in, 41  
 course, 44  
 diagnosis, 42  
 duration, 44  
 prognosis, 44  
 termination, 44  
 treatment, 45

**Cystic pachy-vaginitis, 277**

- acute, 501
- calculous, 505
- chronic, 502
- etiology, 500
- from drugs, 505
- gonorrhœal, 503
- prognosis, 506
- symptoms, 501
- treatment, 506
- tubercular, 504, 507

**Cystocele, 481**

- Stoltz's tobacco-pouch operation for, 508

**Cysts of Bartholin's glands, 415**

- complicated by pregnancy, 171
- dermoid, of ovary, 96
- follicular, of ovary, 85, 106
- in the hymen, 406
- in labia majora, 406
- in urinary meatus, 406
- in vestibule, 406
- micro-cysts of broad ligament, 106
- mixed, of ovary, 100
- of corpus luteum, 85, 109
- of Duvernay's glands, 415
- of Morgagni's hydatid, 105
- of round ligament, 188
- of vulva, 405
- of vulvo-vaginal glands, 415
- ovarian, 84
- parovarian, 102
- retro-peritoneal, enucleation, 159
- supra-tubal, 105
- tubo-ovarian, 110
- vaginal, 285
- within broad ligament, 112

**DANGEROUS zone, Winter's, 160****Dastre's experiments on mixed anæsthesia, 34****Decidua menstrualis, 179****Depressor, Sims', 105****Dermoid cysts of ovary, 96, 105**

- parovian cysts, 105

**Development of genital organs in the fœtus, 433**

- results of arrested, 438

**Development, rudimentary, of uterus, 476****Deviations of the uterus, treatment, 420**

- symptoms, 420

**Didelphic uterus, 482****Dilatation of the cervix for stenosis, 535**

- of the uterus, 111
- of the uterus, immediate progressive, 115
- of the uterus, incision of external os in rapid, 116

**Dilator, uterine, Goodell's, 115**

- uterine, Palmer's, 115

**Diphtheritic metritis, 146****Diphtheritic vaginitis, 282****Disinfection of instruments, 3****Disorders of menstruation, 547****Displacements of the uterus, 416**

- anterior, 419
- ligaments of the uterus, 416
- classification, 417
- diagnosis of posterior, 435, 439
- etiology of anterior, 419
- etiology of posterior, 434
- pathology of posterior, 435
- positional reduction of posterior, 440
- posterior, 434
- salpingitis in posterior, 438
- treatment of posterior, 435, 439
- upward, 473
- uterine syndroma in posterior, 438

**Dissecting phlegmonous vaginitis, 282****Divulsion, 114****Döderlein's studies on germs in the lochia, 159****Dolériss' écouvillon, 191****Double uterus, 480****Drainage, indications, 71**

- in metritis, 189
- intra-uterine, 77
- lampwick, 74
- of peritoneal cavity, 69
- of wounds, 68
- tube, Tait's aspirator, 73
- tubes, 28

**Dressing forceps, 200****Duck-bill speculum, 102****Dumontpallier's ring pessary, 422****Duplicity of external os uteri, 485****Duvernay's glands, cysts of, 415****Dysmenorrhœa, 555**

- diagnosis, 556
- influence of the menopause, 559
- inter-menstrual, 556
- membranous, 138, 179
- obstructive, 534
- opiates, 558
- ovariotomy, 560

- Dysmenorrhœa**, symptoms, 556  
 technique of ovariectomy, 561  
 treatment, 558  
 vaginal ovariectomy, 561
- ECHINOCOCCI** in the pelvis, 188
- Écouvillon, Doléris'**, 191
- Ectropion** of the cervix, 152
- Eczema** of vulva, 390, 393
- Eiselsberg's** researches on substances for cleaning the hands, 1  
 experiments on iodoform gauze, 11
- Elastic abdominal girdle**, 422  
 ligature, 28, 60  
 ligature, dropped, in supra-vaginal hysterectomy, 292  
 ligature forceps, 59
- Electricity** in extra-uterine pregnancy, 253  
 in salpingitis, 27
- Electrolysis** in fibroma, 249  
 in stenosis of the cervix, 537
- Elephantiasis arabum** of vulva, 403  
 diagnosis, 404  
 etiology, 405  
 forms, 404  
 pathology, 403  
 treatment, 405
- Elytrorrhaphy**, 501  
 anterior, 506
- Embryonal development** of genital organs, 433
- Emmet's** method of perineorrhaphy, 361, 378
- Emmet's** operation compared with Schröder's, 202
- Emphysematous vaginitis**, 277
- Enchondroma** of vulva, 405
- Endometritis** (see Metritis)  
 acute, 138  
 chronic polypous, 143  
 post abortum, 147
- Engorgement**, uterine, 151
- Enucleation** of cysts, 159  
 within broad ligament, 159  
 accidents, 167  
 after-treatment, 164  
 dressing of wounds after, 164  
 of glandular cysts, 160  
 gravity of operation, 168  
 insanity following, 171  
 marsupialization, 162  
 menstruation after, 171
- Enucleation** of papillary cysts, 160  
 of parovarian hyaline cysts, 159  
 pregnancy after, 171  
 results, 170  
 wounding of ureter during, 160
- Epithelioma** of broad ligament, 187  
 of ovary, 182  
 of ovary, pathological anatomy, 1  
 of ovary, symptoms, 183  
 of ovary, treatment, 183
- Epithelioma** of the body of the uterus, 398  
 of the cervix, 336  
 of the fundus uteri, 400  
 of the fundus uteri, diagnosis, 40.  
 of the fundus uteri, pathology, 39
- Epispadias**, 440
- Erosion**, complicated by laceration of the cervix, 200  
 of the cervix, 150
- Eruptions**, cutaneous, in amenorrhœa, 551
- Erysipelas** of vulva, 390, 393
- Esthiomene** of vulva, 397
- Ether** as general anæsthetic, 33
- Examination** by speculum, 100  
 anæsthesia in, 33  
 gynæcological, 84
- Exfoliating endometritis**, 179
- Exploration**, bimanual, 96  
 of the ureters, 120  
 of ureters, Narkalla's method, 126  
 of ureters, Pawlik's method, 123  
 of ureters, Simon's method, 127
- Exploratory curetting**, 119  
 incision, uterine, 119
- External genitals**, antisepsis, 3  
 os, cancer of the, treatment, 353  
 os, division of the, in stenosis, 536
- Extra-peritoneal hæmatocele**, 233  
 etiology, 234  
 pathological anatomy, 234  
 symptoms, 234  
 treatment, 235
- Extra-uterine pregnancy**, 238  
 abdominal, 245  
 anatomical changes consecutive death of foetus, 247  
 classification, 238  
 diagnosis, 249  
 electricity, 253  
 embryonal period, 249  
 etiology, 238



- Extra-uterine pregnancy, extraction of**  
 fœtus, 254  
 extraction by laparotomy, technique, 259, 261  
 extraction by elytrotomy, 262  
 fœtal period, 250  
 fœtus, 247  
 hemorrhage in extraction by laparotomy, 259  
 infection of peritoneum in extraction by laparotomy, 260  
 interstitial, 242  
 morphine injections, 253  
 ovarian, 243  
 pathological anatomy, 239  
 prognosis, 251  
 in rudimentary horn of uterus, 245  
 symptoms, 247  
 treatment, 252  
 tubo-abdominal, 242  
 tubo-uterine, 242  
 uterus, 246
- FALLOPIAN tubes, can uterine sound be**  
 passed into the ? 109  
 tubes, tumors of, 186
- Fenestrated canula for injection, 8**  
 speculum for injections, 8
- Fibroma, ascites from, 243**  
 cancerous degeneration, 228  
 cardiac pressure effects, 234  
 castration, 316  
 castration, operative technique, 318  
 cauterization, 273  
 clinical classification, 236  
 colpo-hysterectomy, 273  
 complicating cancer of the cervix, 329  
 complicating pregnancy, 327  
 complicating pregnancy, treatment, 328  
 compression symptoms, 233  
 connection of, with the uterine tissue, 221  
 connections with adjacent organs, 224  
 course, 243  
 cure, after castration, 324  
 curetting for hemorrhage, 256  
 cystic, origin, 227  
 degenerations, 225  
 destruction of, through the vagina, 273  
 diagnosis, 232, 236
- Fibroma, encapsuled, intra-peritoneal**  
 enucleation, 281  
 enucleation, 260  
 accidents, 264  
 mortality, 265  
 trans-vaginal, 266  
 etiology, 232, 245  
 gangrene, 228  
 hæmostatic operations, 256  
 hemorrhage, cure of, after castration, 324  
 incarcerated in the pelvis, treatment, 256  
 inflammation, 228  
 influence on menopause, 225  
 intra-ligamentous, 241  
 decortication, 300  
 surgical treatment, 300  
 intra-uterine scarification, 257  
 medical treatment, 247  
 morcellation, 266  
 mortality, 271  
 of abdominal evolution, 239  
 treatment, 277
- Fibroids of broad ligaments, 187**  
 of Fallopian tubes, 186  
 of ovary, 178  
 diagnosis, 179  
 pathological anatomy, 179  
 symptoms, 179  
 of round ligaments, 189  
 of vulva, 405  
 of the cervix, 219  
 metritic type, 236  
 subvaginal portion of the uterus, 221  
 of vaginal evolution, 237  
 pedicled, myomectomy, 280  
 pelvic, treatment, 300  
 variety, 221  
 physical signs, 235  
 prognosis, 243  
 pseudo-cysts, 226  
 results of electrolysis, 253  
 secondary lesions, 229  
 spontaneous extrusion, 244  
 structure, 222  
 submucous, of the fundus, 360  
 suppuration, 228  
 surgical treatment, 257  
 symptoms, 232  
 treatment by electrolysis, 249  
 ergot, 247

- Fibroids, treatment by hydrastis, 248**  
     uterine, 216  
     vaginal hysterectomy, 272  
     with multiple nuclei, treatment, 283
- Fibro-myoma of vulva, 405**
- Fibro-sarcoma of the fundus uteri, 408**  
     diagnosis, 409  
     etiology, 410  
     pathology, 408  
     symptoms, 409
- Fibrous tumors of vagina, 391**
- Fixation forceps, 111**  
     of the uterus, 109
- Fistulæ, anal, 554**  
     caused by tuberculosis, 197  
     cervical, 333  
     entero-vaginal, 333, 339  
     fecal, 333  
     intra-cervical, 324  
     recto-vaginal, 333  
     uretero-cervical, 326  
     uretero-vaginal, 326  
     vesico-utero-vaginal, 323  
     vesico-vaginal, 297
- Flexible uterine sounds, 107**
- Fœtal period of extra-uterine pregnancy, 250**
- Fœtal uterus, 484**
- Fœtus, extraction in extra-uterine pregnancy, 254**
- Follicular hypertrophy of the cervix, 152**
- Follicular ovarian cysts, 85, 106**
- Folliculitis, 140**
- Forceps, dentated cyst, 270**  
     fixation, 111  
     for elastic ligature, 59  
     Hegar's, for cauterization after castration, 321  
     Museum's, 197  
     prehension, for vaginal hysterectomy, 361
- Forcippresure, 61**
- Foreign bodies in vagina, 425, 429**  
     etiology, 429  
     symptoms, 430  
     treatment, 431
- Foster's experiments in cleaning the hands, 1**
- Foulis, on turpentine for cleaning the hands, 2**
- French bed-pan, 8**
- Freund method of perineorrhaphy, 370**
- Freund, operation for cancer of the fundus, 412**  
     operation, ligation and section the broad ligaments, 412
- Fritsch method of perineorrhaphy, 38**  
     on cervical amputation, 210
- Fundus uteri, cancer, 396**  
     diffuse sarcoma, 406  
     fixation in retro-deviations, 463
- Fürbringer, alcohol for cleaning the hands, 2**
- GANGLIA, lymph, in cancer of the uterus, 342**
- Gangrene of vulva, 390, 392**
- Gangrenous metritis, 146**
- Gastro-hysteropexy, historical review, 460**  
     prognosis, 467
- Gauze sponges in laparotomy, 21**
- Gehring's pessary for cystocele, 496**
- General anæsthesia by chloroform, 33**  
     by ether, 33
- Genital atresia, cause of retention accidents, 489**
- Genital nerves of the infant, 174**
- Genital prolapse, 480**  
     abdominal hysteropexy, 512  
     Alquié-Alexander operation, 511  
     Byford's procedure, 514  
     choice of treatment, 516  
     colpo-perineorrhaphy, 498  
     elytrorrhaphy, 497  
     episiorrhaphy, 497  
     etiology, 480  
     Hegar's operation, 498  
     hysteropexy, 512  
     Martin's operation, 499, 501  
     pathology, 481  
     shortening the round ligaments, 1  
     summary of the treatment, 516  
     surgical treatment, 496  
     therapeutic indications, 515  
     treatment, 493  
     vaginal hysterectomy, 515  
     ventro-fixation of the uterus, 512
- Genu-cubital position, 91**
- Genu-pectoral position, 90**
- Germont's experiments on ligating the ureters, 339**
- Germs in the female genital tract, Stieck's observations, 10**  
     Winter's observations, 9

- Germs in the lochia, 159  
 Glandular metritis, 142  
 Glass reel for silk or catgut, 27  
 Gonorrhœa as cause of salpingitis, 8  
 Gonorrhœal infection in the female,  
     Steinschneider, 158  
 Goodell's uterine dilator, 115  
 Granular vaginitis, 276  
 Granulations of the cervix, 150  
 Gynæcological examination, 84  
 Gynæcology, anæsthesia, 31  
     antisepsis, 1  
 Gynandry, 450
- HAGEDORN'S needles, 42  
 Hands, experiments in cleansing the, 1  
 Hæmatocele, circum-uterine, 222  
     extra-peritoneal, 222  
     intra-peritoneal, 222  
     peri-hysteric, 222  
     pelvic, 222  
     peri-uterine, 222  
     retro-uterine, 222  
     uterine, 222  
 Hæmatocolpos, 489, 494  
 Hæmatoma, 524  
     of vulva, 401  
 Hæmatometra, 489  
 Hæmato-salpinx, 34, 489, 497  
     varieties of, 37  
 Hæmostasis, 40, 53  
     curetting in, 203  
 Hæmostatic forceps, Kœberlé's, 66  
     suture of pelvic floor, 362  
     tamponade, 79  
 Hegar's dilators for the uterus, 116  
     forceps for cauterizing the pedicle  
         after oöphorectomy, 321  
 Hemorrhagic metritis, 177, 202  
 Hemorrhoids, 538  
     diagnosis, 540  
     pathology, 538  
     symptoms, 539  
     treatment, 540  
 Heppner's method of suture in perine-  
     orrhaphy, 372  
 Hermaphroditism, 433, 448  
     androgyny, 450  
     bilateral, 455  
     gynandry, 450  
     lateral, 455  
     partial pseudo-, 449  
     pseudo-, 450  
 Hermaphroditism, treatment, 457  
     true, 449, 455  
     unilateral, 455  
 Herpes of vulva, 390, 394  
 Hetero-infection in metritis, 159  
 Hewitt's cradle pessary, 423  
 Hildebrandt's method of perineorrhaphy, 372  
 History of bimanual palpation, 97  
 Homology between external genital organs of both sexes, 437  
 Horseshoe catheter for intra-uterine injections, Budin's, 15  
 Hospital bed-pan, Baker's pattern, 9  
 Huguier's conoidal amputation of the cervix, 486  
 Hyaline parovarian cysts, 103  
 Hydatids of pelvis, 560  
 Hydrometra, 489  
 Hydro-salpinx, 34, 37  
 Hymen, anomalies in form, 444  
     number, 445  
     situation, 444  
     structure, 447  
     atresia, 446  
     congenital absence, 448  
     development, 442  
     infantile, 443  
     malformations, 442  
 Hypertrophy of clitoris, 449  
     of the cervix, follicular, 152  
         simple, 532  
     in genital prolapse, 483  
     of the uterus, 542  
 Hypnotic suggestion as local anæsthetic, 32  
 Hypospadias, 439  
 Hysterectomy, mixed method of suturing the pedicle after, 295  
     for cancer of the cervix, modified operations, 366  
         mortality, 371  
         survival, 374  
     for cancer, operative accidents, 370  
         French statistics, 376  
     for fibroma, hæmostasis, 280  
         indications, 279  
         synonyms, 278  
     in cancer of the fundus, 410  
         para-sacral, 479  
         tamponade of peritoneum, 76  
         through the sacrum, 381  
     supra-vaginal, for fibroma, 283

- Laparotomy, care of peritoneum, 22**  
 gauze sponges, 21  
 in treatment of perimetro-salpingitis, 71, 73, 74  
 preparation of patient, 18  
 preparation of room, 19  
 table of Mme. Horn, 19
- Laplace's experiments with bichloride solution, 6**
- Latent microbism of Verneuil, 161**
- Latero-abdominal position, 89**
- Lauenstein's method of suture in perineorrhaphy, 372**
- Le Fort's method of closure of the vagina, 507**
- Le Fort's method of suture in perineorrhaphy, 373**
- Leg-holder, Clover's, 87**  
 Ott's, 88  
 Robb's, 90
- Lesions of chronic metritis, 140**
- Ligation in mass, methods, 55**  
 silk, 54  
 of inverted uterus, elastic, 528  
 of the uterine artery in uterine dilatation, 117  
 in Freund's operation, 412  
 preservation of materials, 24
- Ligature, elastic, Hegar's forceps, 59**
- Lipoma of broad ligaments, 177**  
 of vulva, 405
- Local anæsthesia in gynecology, 31**
- Lochia, germs in the, 159**
- Lourcine-Pascal, operating-room of, 5**
- Lupus of vulva, 397**  
 diagnosis, 400  
 etiology, 400  
 hypertrophic form, 399  
 pathology, 397  
 prognosis, 400  
 symptoms, 398  
 treatment, 400  
 ulcerative form, 398
- Lymphangiectatic myoma, 266**
- Lymphatics of uterus, 3**
- MALFORMATIONS of the cervix, 533**  
 of uterus, 464  
 of vagina, 464, 469  
 of vulva, 433
- Mania and menstrual disorders, 557**
- Martin's method of suture in perineorrhaphy, 373**
- Martin's needle-holder, 44**
- Massage in chronic metritis, 205**  
 in salpingitis, 27  
 internal genital organs in perimetro-salpingitis, 77
- Materials for suture and ligation, 44**  
 preparation, 24  
 preservation, 24  
 for tampons, 81
- Meatus urinarius, tumors, 407**
- Median fixation, direct, in retro-deviations, 463**
- Membranous dysmenorrhœa, 138, 179**
- Menopause, influence on dysmenorrhœa, 559**
- Menorrhagia, 553**  
 etiology, 553  
 general causes, 553  
 local causes, 553  
 pathology, 553  
 symptoms, 552  
 treatment, 553
- Menstrual disorders and epilepsy, 557**  
 disorders caused by ovarian cysts, 128  
 neuroses, 557
- Menstruation, absence, 547**  
 disorders, 547  
 early appearance, 547  
 ectopic, 552  
 influence of removal of the ovaries on, 549  
 normal, conditions necessary, 549  
 precocious, 547  
 protracted, 547  
 regularity in, conditions, 449  
 tardy, 547  
 uterine mucous membrane during, 135  
 vicarious, 552
- Methods of dilating the uterus, 112**  
 of gynecological examination, 84  
 of suture, 46  
 of suture and hæmostasis, 40
- Metritis, 130**  
 acute, 134  
 acute septic, 137  
 bacteria, 159  
 castration, 212  
 caustic injections, 193  
 cauterization, 191  
 cervical laceration as a cause, 164  
 chronic, 137

- Metritis, chronic, amputation of the cervix, 205**  
 chronic glandular, 142  
 chronic painful form, 203  
 classification of, 131  
 copulation, excessive, as a cause, 162  
 cough, 173  
 course, 180  
 diagnosis, 169, 180  
 diathesis as a cause, 166  
 diphtheritic, 146  
 drainage, 189  
 dysmenorrhœa, 172  
 dyspepsia, 172  
 etiology, 162  
 exanthemata as a cause, 166  
 gangrenous, 146  
 general condition, 175  
 hemorrhagic, 202  
 herpetic, 166  
 hetero-infection, 159  
 infection, 159  
 interstitial, 141  
 leucorrhœa, 170  
 menstruation as a cause, 162  
 methods of examination, 176  
 metrorrhagia, 172  
 mineral waters, 186  
 of the cervix, 147  
 pain, 169, 170  
 parturition as a cause, 163  
 pathogeny, 157  
 pathology, 133  
 physical signs, 175  
 prognosis, 180  
 reflex symptoms, 172  
 respiratory reflexes, 173  
 scrofulous, 166  
 sweeping and curetting, 190  
 symptoms, 169  
 traumatism as a cause, 165  
 treatment, 184  
 uterine cough, 173  
   leucorrhœa, 171  
 vaginal hysterectomy, 212  
   leucorrhœa, 170
- Meyer's soft-rubber pessary, 422**
- Minor hæmostatic operations in fibroma, 256**
- Mittelschmerz, 556**
- Mixed anæsthesia, 33**  
 advantages, 34  
 history, 34
- Morcellation of fibromata, 266**
- Morphine injections in extra-uterine pregnancy, 253**
- Mortality of castration for fibroma, 32**
- Mounted needles, 41**
- Mucous membrane of the uterus, power of regeneration, 196**  
 polypi of the cervix, 153
- Multivalve specula, 102**
- Museux's forceps, 197**
- Myoma, lymphangiectatic, 226**
- Myomectomy, 277**  
 for pedicled fibroma, 280  
 synopsis of published results, 330
- Myomotomy, vaginal, 266**  
 vaginal, mortality, 271
- Myxoma of vulva, 405**
- NABOTH, ovules of, 149**
- Narkalla's method of exploring the uterus, 128**
- Needle-holders, 40**
- Needles, 40**  
 Hagedorn, 42  
 mounted, 41
- Neuralgia of genital origin, 173**
- Neuroma of vulva, 405**
- Neuroses of genital origin, 173**
- Noeggerath on cervical laceration, 164**
- Normal placenta, 136**
- OBSTRUCTIVE dysmenorrhœa, 534**
- Edema of vulva, 390, 392**
- Oliver's catheter for intra-uterine injections, 14**
- Oöphoralgia, 557**
- Oöporrectomy by median incision, 319**  
 treatment of the pedicle after, 320
- Oöphoro-epilepsy, 557**
- Oöphoro-mania, 557**
- Oöphoro-salpingotomy in salpingitis, 1**  
 in cystic oöphoro-salpingitis, 46
- Operating-room of the Lourcine-Paschal, 5**  
 surroundings, 3
- Operating-table, Chadwick's, 86**  
 Cleveland's, 88
- Operations through natural passage**  
 antiseptics in, 1  
 under hypnosis by suggestion, 33
- Ovarian cysts, 84**  
 abdominal stage, 126  
 adhesions caused by, 115



- Pelvic hæmatocele, diagnosis, 230**  
 etiology, 222  
 historical outline, 222  
 incision, 231  
 laparotomy, 233  
 pathological anatomy, 226  
 prognosis, 231  
 symptoms, 228  
 treatment, 231  
 hæmatocele, extra-peritoneal, 234  
 etiology, 234  
 pathological anatomy, 234  
 symptoms, 234  
 treatment, 235  
 peritonitis, 54  
**Pelvi-rectal fistulæ, 555**  
**Pelvis, diagnosis of tumors of internal surface, 558**  
 exostoses, 559  
 enchondroma, 559  
 hydatids, 560  
 osteo-sarcoma, 559  
**Perforation of the uterus with the curette, 199**  
**Perimetritis, 54**  
**Perimetro-salpingitis, 54**  
 diagnosis, 62  
 etiology, 61  
 historical sketch, 54  
 incision in treatment, 70, 71  
 laparotomy in treatment, 71, 73, 74  
 massage of internal genital organs in treatment, 77  
 pathological anatomy, 56  
 pelvic method in treatment, 71, 72  
 perineal incision in treatment, 71  
 prognosis, 67  
 puncture in treatment, 69  
 sacral method in treatment, 71, 72  
 serous, 56  
 suppurative, 58  
 symptoms, 62  
 treatment, 68  
**Perineal air cushion, 494**  
 incision in treatment of perimetro-salpingitis, 71  
**Perineal laceration, 354**  
 complete, 356  
 diagnosis, 357  
 etiology, 354  
 incomplete, 355  
 old, 359  
 pathology, 355  
**Perineal laceration, prognosis, 357**  
 symptoms, 357  
 treatment of recent, 357  
**Perineal pad, Kelly's, 85**  
**Perineauxesis, 499**  
**Perineoplasty, Bischoff's method, 50**  
**Perineorrhaphy, 360**  
 after-treatment, 385  
 choice of methods, 387  
 Emmet's method, 361, 378  
 Freund's method, 370  
 Fritsch's method, 384  
 Heppner's method of suture, 372  
 Hildebrandt's method of suture, 372  
 in complete rupture, 366  
 in partial rupture, 360  
 Lauenstein's method of suture, 373  
 Le Fort's method of suture, 373  
 Martin's method of suture, 373  
 prognosis, 385  
 results, 385  
 Richet's method, 377  
 Simon-Hegar method, 366  
 Simon's method, 360  
 Simpson's method, 383  
 statistics, 511  
 supplementary operations, 504  
 Tait's method, 361, 363, 382  
 Tait-Sänger's method, 364  
**Peri-rectal fossa, plegmon, 537**  
**Peritoneal absorption of bone, etc., 5**  
 cavity, drainage, 69  
 drainage, tubes, 73  
**Peritoneum, care of, in laparotomy, method of tamponing, 75**  
**Peritonitis after use of curette, 199**  
 from ovarian cysts, 117  
 pelvic, 54  
 tubercular, 210  
**Permanent uterine dilatation, 118**  
**Perrier's knot-tier, 528**  
**Pessary, annular, in retroflexion, 444**  
 Borgnet's, 405  
 cradle, in retro-deviation, 449  
 cup-shaped, 494  
 Fehling's, 431  
 figure-of-eight, 449  
 for nullipara, in retro-deviations, 451  
 Fritsch's, 451  
 Galabin's, 423  
 Gehrung's, 496  
 Hewitt's cradle, 423  
 Hodge's, in retroflexion, 444

- Pessary, Landowski's, 449  
 Mundé's, for retroflexion, 446  
 Roser-Scanzoni, 495  
 Schultze's, 449  
 Smith's, in retroflexion, 445  
 Meyer's soft-rubber, 422  
 Thomas' anteversion, 423  
 Pessaries for anteversion, 421  
 in genital prolapse, 493  
 in retroflexion, 445  
 stem, 431  
 Phlegmon of broad ligaments, 54, 66  
 Physical signs of metritis, 175  
 Placenta, 136  
 Polypi, complicating pregnancy, 328  
 "enormous," 259  
 mucous, of the cervix, 153  
 treatment, 258  
 Polypous metritis, chronic, 143  
 Portable vaginal irrigator, 7  
 Portion of the ureters accessible to touch, 121  
 Position of patient in anæsthesia, 37  
 Posterior displacements, 434  
 Pozzi's elastic ligator, 61  
 enucleator, 262  
 method of sterilizing water for operations, 23  
 needle-holder, 43  
 tongue forceps, 38  
 Pregnancy, abdominal, 245  
 complicated by cancer of the cervix, 345, 338  
 extra-uterine, 237  
 fibrous tumors complicating, 327  
 in horn of uterus, 245  
 interstitial, 242  
 ovarian, 243  
 tubo-abdominal 242  
 tubo-uterine, 242  
 Preparation of materials for ligation and suture, 24  
 Preservation of materials for ligation and suture, 24  
 Procidentia of genital organs, 480  
 Prognosis of metritis, 180  
 Progressive dilatation of the uterus, 115  
 Prolapse of the genital organs, 480  
 acute, 490  
 course and prognosis, 493  
 physical signs, 491  
 resistance, 489  
 Prolapse of the genital organs, suture of the uterus to the abdominal wall for, 512  
 symptoms, 490  
 treatment, 493  
 Proligerous or proliferous ovarian cysts, 86  
 Prolonged anæsthesia, effects of, 35  
 Pruritus ani, 561  
 Pruritus vulvæ, 421  
 Pseudo-metritis, 131  
 Puerperal infection as cause of salpingitis, 9  
 Puerperal infection in metritis, 160  
 Puncture of ovarian cyst, 138, 146  
 for perimetro-salpingitis, 69  
 Pyelitis, uretero-, 519  
 Pyocolpos, 489  
 Pyometra, 489  
 Pyo-salpinx (see Salpingitis), 34, 36  
 Pyuria, 526  
 RAPID dilatation of the cervix, 116  
 Rectal touch, 95  
 Rectocele, 481  
 Recto-vaginal fistulæ, 333  
 after-treatment of operation, 338  
 etiology, 333  
 diagnosis, 335  
 operation by perineum, 337  
 by rectum, 337  
 by vagina, 337  
 pathological anatomy, 334  
 prognosis, 335  
 symptoms, 335  
 treatment, 335  
 Rectum, abscess, 534  
 anatomy, 528  
 cancer, 550  
 diagnosis, 552  
 symptoms, 551  
 treatment, 552  
 diseases of, 528  
 fissure in ano, 553  
 fistula, 554  
 diagnosis, 557  
 symptoms, 556  
 treatment, 557  
 foreign bodies, 531  
 inflammation, 533  
 malignant growths, 550  
 phlegmon, 534  
 physiology, 528

References to Volume I. in *Italics*.

- Rectum, polypi, 541**  
 prolapse, 543  
   amputation, 546  
   colpexie, 547  
   rectopexie, 546  
   symptoms, 544  
   treatment, 545  
 stricture, 547  
   prognosis, 549  
   symptoms, 548  
   syphilitic, 547  
   treatment, 549  
 wounds, 530
- Recurrent catheters for intra-uterine injection, 14**
- Reduction of the inverted uterus, gradual, 527**
- Reels for silk or catgut, 27**
- Reposition of the uterus, forcible, 526**
- Retention accidents from genital atresia, 489**  
 diagnosis, 492  
 etiology, 489  
 prognosis, 493  
 symptoms, 489  
 treatment, 494
- Retractor, vaginal, 103**
- Retro-deviations, fixation of the fundus, 463**  
 direct lateral fixation, 463  
 direct median fixation, 463  
 hysteropexy, 462  
 indirect fixation of the uterus, 463  
 Nicoletis' operation, 458  
 suture of the round ligaments, 453
- Retroflexion of the uterus, 435**  
 choice of operation, 471  
 pessaries, 445  
 reduction, 440
- Retroversion of the uterus, 434**  
 indications for hysteropexy, 469
- Richet's method of suture in perineorrhaphy, 397**
- Ring pessary, Dumontpallier's, 422**
- Rotary atomizer, Collin's, 20**
- Round ligaments, in Alexander's operation, 45**  
 tumors, 188
- Rules for vaginal injections, 7**
- SALPINGITIS, acute catarrhal and purulent, 7**  
 chronic parenchymatous, 7
- Salpingitis, course, 25**  
 curetting, 26  
 cystic oöphoro-salpingitis, 6, 34  
 diagnosis, 22  
 electricity, 27  
 etiology, 7  
 gonorrhœa as cause, 8  
 hæmato-salpinx, 34  
 hydro-salpinx, 34, 37  
 indications for extirpation of appendages, 30  
 in posterior displacements of the uterus, 438  
 lesions of ovary, 19  
 lesions of tubes, 10  
 massage, 27  
 non-cystic, 7  
 oöphoro-salpingotomy, 28  
 pathological anatomy, 10  
 pathology, 7  
 perimetro-salpingitis, 54  
 prognosis, 25  
 puerperal infection, cause, 9  
 pyo-salpinx, 34, 36  
 removal of appendages by vaginal incision, 28  
 symptoms, 21  
 treatment, 28
- Sarcoma, diffuse, of the fundus uteri, 398**  
 diagnosis, 407  
 etiology, 407  
 symptoms, 407  
 diffuse, of the uterine mucous membrane, 406  
 fibrosum, 408
- Sarcoma of broad ligaments, 187**  
 of ovary, 179  
 of vagina, 292
- Scarificators, intra-uterine, in fibromyoma, 257**
- Scarificators for the cervix, 187**
- Schede's operation for uretero-cervical fistula, 327**
- Schultze's method in reduction of retroflexions, 442**
- Scissors, Küchenmeister's, 117**
- Schröder's operation for amputation of the cervix, 208**  
 operation compared with Emmet's, 201
- Schücking's operation for retro-deviations, 457**

- Self-retaining speculum, Cleveland's, 105  
 Semi-prone position, 89  
 Senile atrophy of the uterus, 540  
 Septic metritis, acute, 137  
 Sexual life, suspension of the, 547  
 Silk ligatures and sutures, 24  
 Silkworm-gut, 28  
 Silver wire, 28  
 Simon's method of perineorrhaphy, 360  
   method of ureteral catheterism, 127  
   speculum, 103  
 Simon-Hegar method of perineorrhaphy, 366  
 Simpson's method of suture in perineorrhaphy, 363  
 Sims' depressor, 105  
   slide applicator, 190  
   speculum, 104  
 Solid caustics in metritis, 191  
 Sounds, uterine, 106  
 Spasmus vaginæ, 348  
 Special treatment of metritis of the various forms, 186  
 Speculum, Brewer's, 102  
   Cusco's, 102  
   cylindrical, 101  
   duck-bill, 102  
   examination by, 109  
   for vaginal injections, fenestrated, 3  
   multivalve, 102  
   self-retaining, Cleveland's, 105  
   Simon's, 103  
   Sims', 104  
   types of, 101  
   univalve, 103  
 Sponges in laparotomy, 21  
 Steffek, observations on germs in the female genital tract, 10  
 Steinschneider's studies on the seat of gonorrhœal infection, 158  
 Stenosis of the cervix, 532  
   electrolysis in, 537  
   sterility from, 535  
 Stenosis of vagina, 475  
   of vulva and vagina, 426  
 Sterility caused by ovarian cysts, 128  
 Sterilizing oven, Wiesnegg's, 26  
   water for operations, Pozzi's method, 23  
 Stillicidium uteri, 557  
 Stoltz's operation for cystocele, 308  
 Straus and Germont, experiments of, on ligating the ureters, 339  
 Suggestion, hypnotic, as local anæsthetic, 32  
 Suppuration with ovarian cyst, 130  
 Supra-vaginal amputation of gravid uterus, 330  
 Surroundings of operating-room, 3  
 Suture, catgut, 25  
   continuous, in layers, 49  
   interrupted, 46  
   intestinal, 45  
   materials, 44  
     absorption of, 58  
   methods of, 40, 46  
   mixed, 50  
   preservation of materials for, 24  
   quilled, 52  
   secondary infection of silk, 46  
   silk, 124  
   silkworm-gut, 28  
   silver-wire, 28  
   simple continued, 48  
 Syndroma, uterine, 169  
   in epithelioma of the fundus, 402  
   in retroflexion, 438  
 TAIT'S cupping glass for aspiration of drainage tube, 73  
   method of perineorrhaphy, 363, 362  
 Tait-Sänger's method of perineorrhaphy, 364  
 Tampon, materials for, 81  
   in metritic bleeding, 203  
   in metritis, 190  
 Tamponade, antiphlogistic, 80  
   hæmostatic, 79  
   of the peritoneum after hysterectomy, 76  
   of the vagina, 79  
 Tents, laminaria, 112  
 Tents, tupelo, 113  
 Terrillon's hysterometer, 318  
 Thomson's experiments with suture materials, 58  
   forceps, 68  
 Thrombus of vulva, 401  
 Tobacco-pouch operation for cystocele, Stoltz's, 508  
 Tongue forceps, 38  
 Touch, intra-uterine, 111  
   rectal, 95  
   vaginal, 94  
   vesical, 96  
 Trachelorrhaphy, 209

Uterine inversion, treatment, 525  
   mucous membrane during menstruation, 135  
   parenchyma, sarcoma of the, 408  
   prolapse, 483  
   sound in reduction of retroflexions, 443  
   sound, rules for passing, 108  
   sounds, 106  
     flexible, 107  
   supports, elasticity of the, 489  
   syndroma, 169  
     in uterine deviations, 420  
 Uterus, absence, 476  
   acquired atrophy, 540  
   adenoma, 396  
   after hysteropexy, influence of pregnancy on, 467  
   anterior deviations, 419  
     pathology, 419  
     treatment, 421  
   artificial dilatation, 111  
   bicornis, 480  
   biforis, 485  
   bilocular, 482  
   cancer of the body of, 396  
   carcinoma of the body of, 398  
   didelphic, 482  
   diagnosis of inversion, 524  
   displacements, 416  
     upward, 473  
   double, 480  
   duplicate external os, 485  
   elastic ligation for inverted, 528  
   epithelioma, 400  
   fœtal, 484  
   forcible reposition, 526  
   fixation, 109  
     after reposition, 445  
   forward deviations, 419  
   gradual reduction of the inverted, 527  
   gravid, myomectomy on the, 330  
     supra-vaginal amputation, for fibroma, 330  
   hypertrophy, 542  
   hypoplasia, 539  
   immediate progressive dilatation, 115  
   infantile, 484  
   infra-traction, 109  
   inversion, 520  
   inverted, ligature-holder for removal, 529

Uterus, malformations, 484  
   minor anomalies, 484  
   obliquity, 484  
   posterior displacements, 434  
   prolapse, 483  
   pubescens, 539  
   retroflexion, 435  
   retroversion, 434  
   rudimentary development, 476  
   sarcoma of the body, 398  
   senile atrophy, 540  
   subinvolution, in posterior displacements, 436  
   symptoms of deviations, 420  
   symptoms of inversion, 524  
   tuberculosis, 203  
   unicorn, 476  
   ventro-fixation, 513

VAGINA, atresia and stenosis, 425  
   cancer, 292  
   cervical fistulæ of, 297  
   closure, by Le Fort's method, 507  
   cysts, 285  
   double, 473  
   diseases, 272  
   fibrous tumors, 291  
   malformations, 464, 469  
   operations through, antiseptis in, 1  
   polypi, 291  
   sarcoma of, 292  
   tamponade of the, 79  
   tuberculosis, 196  
   tumors, 285  
 Vaginal cancer, 292  
   etiology, 292  
   nodular form, 292  
   papillary form, 292  
   pathological anatomy, 292  
   cysts, 285  
   diagnosis, 289  
   etiology, 285  
   pathogenesis, 285  
   pathological anatomy, 287  
   symptoms, 288  
   treatment, 290  
   fistulæ, 297  
     after-treatment of operation, 318  
     diagnosis, 301  
     direct obliteration, 307  
     history of operations, 306  
     indirect obliteration, 320



- Vaginal fistulæ**, Neugebauer's needle-holder for operation, 318  
 Neugebauer's speculum for operation, 308, 309  
 operative indications, 306  
 operative technique in cure, 309  
 pathological anatomy of, 308  
 preparatory treatment for operation, 307  
 prognosis, 303  
 symptoms, 300  
 folds, Pawlik's, 125  
 hysterectomy in cancer of the cervix, 360  
 for metritis, 212  
 for retro-deviations, 456  
 prehension forceps for, 361  
 incision for removal of appendages in salpingitis, 28  
 injections, canulæ for, 8  
 in metritis, 204  
 rules, 7  
 irrigator for suspension, 7  
 portable, 7  
 malformations, 469  
 absence of, 470  
 congenital stenosis, 475  
 double vagina, 473  
 pathology, 470  
 rudimentary development, 470  
 symptoms, 470  
 transverse bridles, 475  
 treatment, 473  
 unilateral vagina, 473  
 prolapse, 481  
 retractor, 103  
 spasm, 348  
 touch, 94  
**Vaginitis**, 272  
 croupous, 282  
 cystic pachy-, 277  
 diagnosis, 279  
 diphtheritic, 282  
 dissecting phlegmonous, 282  
 emphysematous, 277  
 etiology, 272  
 gonorrhœal, 272  
 granular, 276  
 prognosis, 279  
 senile, 277  
 simple, 277  
 symptoms, 278  
 treatment, 280  
**Vaginitis**, types, 275  
**Vaginismus**, 348  
 classification, 348  
 diagnosis, 351  
 etiology, 349  
 historical review, 348  
 pathology, 350  
 symptoms, 350  
 treatment, 351  
**Vaginodynia**, 348  
**Varicocele**, parovarian, 188  
**Varicose tumors of vulva**, 401  
**Vascular tumors of urinary meatus**, 4  
 diagnosis, 409  
 etiology, 408  
 pathology, 407  
 symptoms, 408  
 treatment, 409  
**Vegetations of vulva**, 401  
**Ventro-fixation in retro-deviations**,  
**Verneuil's latent microbism**, 161  
 method of intra-vaginal amputation of the cervix, 354  
**Vesical calculi**, 510  
 touch, 96  
 trigone, Pawlik, 124  
 tumors, 516  
 treatment of, 518  
**Vesico-vaginal fistulæ**, 297  
**Vicarious menstruation**, 553  
**Von Hacker's crayons**, 13  
**Vulva**, atresia, 425  
 cancer, 409  
 condyloma, 401  
 cysts, 405, 406  
 eczema, 390, 393  
 elephantiasis arabum, 403  
 enchondroma, 405  
 erysipelas, 390, 393  
 esthiomene, 397  
 fibroma, 405  
 fibro-myoma, 405  
 gangrene, 390, 392  
 hæmatoma, 401  
 herpes, 390, 394  
 inflammation of, 390  
 lipoma, 405  
 lupus, 397  
 myxoma, 405  
 neuroma, 405  
 œdema, 390, 392  
 papilloma, 401  
 pruritus, 421

Vulva, stenosis, **425**  
  thrombus, **401**  
  tuberculosis, **196**  
  tumors, **401**  
  varicosities, **401**  
  vegetations, **401**  
  wounds, **425**  
Vulvar cancer, **409**  
  course, **411**  
  diagnosis, **411**  
  etiology, **410**  
  symptoms, **410**  
  treatment, **412**  
Vulvitis, **390**  
  diagnosis, **391**  
  etiology, **391**  
  pathology, **390**  
  symptoms, **390**

Vulvitis, treatment, **392**  
Vulvo-vaginal glands, cysts of, **415**  
  
WATER for operations, Pozzi's method  
  of sterilizing, **23**  
Wiesnegg's sterilizing oven, **26**  
Winter, observations on germs in female  
  genital tract, **9**  
  studies on bacteria in the uterus, **160**  
Wölfler's forceps, **72**  
  experiments with cocaine in local  
  anæsthesia, **31**  
Wounded surfaces, cauterization, **24**  
Wounds, drainage, **68**  
  of vulva and vagina, **425**  
  
ZINC chloride for cervical ulceration, **200**  
Zuckerkandl's hysterectomy, **379**

References to Volume I. in *Italics*.

1

1

1

1







LANE MEDICAL LIBRARY

To avoid fine, this book should be returned on  
or before the date last stamped below.

--	--	--

